



This is a digital copy of a book that was preserved for generations on library shelves before it was carefully scanned by Google as part of a project to make the world's books discoverable online.

It has survived long enough for the copyright to expire and the book to enter the public domain. A public domain book is one that was never subject to copyright or whose legal copyright term has expired. Whether a book is in the public domain may vary country to country. Public domain books are our gateways to the past, representing a wealth of history, culture and knowledge that's often difficult to discover.

Marks, notations and other marginalia present in the original volume will appear in this file - a reminder of this book's long journey from the publisher to a library and finally to you.

Usage guidelines

Google is proud to partner with libraries to digitize public domain materials and make them widely accessible. Public domain books belong to the public and we are merely their custodians. Nevertheless, this work is expensive, so in order to keep providing this resource, we have taken steps to prevent abuse by commercial parties, including placing technical restrictions on automated querying.

We also ask that you:

- + *Make non-commercial use of the files* We designed Google Book Search for use by individuals, and we request that you use these files for personal, non-commercial purposes.
- + *Refrain from automated querying* Do not send automated queries of any sort to Google's system: If you are conducting research on machine translation, optical character recognition or other areas where access to a large amount of text is helpful, please contact us. We encourage the use of public domain materials for these purposes and may be able to help.
- + *Maintain attribution* The Google "watermark" you see on each file is essential for informing people about this project and helping them find additional materials through Google Book Search. Please do not remove it.
- + *Keep it legal* Whatever your use, remember that you are responsible for ensuring that what you are doing is legal. Do not assume that just because we believe a book is in the public domain for users in the United States, that the work is also in the public domain for users in other countries. Whether a book is still in copyright varies from country to country, and we can't offer guidance on whether any specific use of any specific book is allowed. Please do not assume that a book's appearance in Google Book Search means it can be used in any manner anywhere in the world. Copyright infringement liability can be quite severe.

About Google Book Search

Google's mission is to organize the world's information and to make it universally accessible and useful. Google Book Search helps readers discover the world's books while helping authors and publishers reach new audiences. You can search through the full text of this book on the web at <http://books.google.com/>

2 45 0224 2077



LANE MEDICAL LIBRARY STANFORD

LANE

MEDICAL



LIBRARY

GIFT

Dr. Otto Barkan

AMERICAN BOOK CO. NEW YORK

Altho Barkau.
Trinity College.
Oxford. 1905.

2209 Laguna St.
San Francisco.
1909.

STÖHR'S HISTOLOGY

ARRANGED UPON AN EMBRYOLOGICAL BASIS

BY

DR. FREDERIC T. LEWIS

ASSISTANT PROFESSOR OF EMBRYOLOGY AT THE HARVARD MEDICAL SCHOOL

FROM THE TWELFTH GERMAN EDITION

BY

DR. PHILIPP STÖHR

PROFESSOR OF ANATOMY AT THE UNIVERSITY OF WÜRZBURG

Sixth American Edition

With 450 Illustrations

PHILADELPHIA

P. BLAKISTON'S SON & CO.

1012 WALNUT STREET

1906

2
1

COPYRIGHT, 1903, BY DR. ALFRED SCHAPER

COPYRIGHT, 1906, BY ESTATE OF DR. ALFRED SCHAPER

PRESS OF
WM. F. FELL COMPANY
1220-24 BANSOM STREET
PHILADELPHIA, PA.

VIA

5551
S871L
1956

NOTE.

In the new edition of the American translation of my hand-book a number of additions and changes have been made by the translator with my permission. It is therefore reasonable that I should not take the same responsibility for the translation as for the text of the German original, and I would ask those of my colleagues who wish to question the correctness of my assertions in their papers, to convince themselves, by making comparisons with my last German edition, that the paragraphs in question were written by me.

PHILIPP STÖHR.

80784

PREFACE.

The need of a text-book of histology arranged upon an embryological basis has long been felt. At the Harvard Medical School this need has been urgent. There Professor Schaper, the editor of the five previous American editions of *Stöhr's Histology*, planned such a book, and after his return to Germany its preparation was begun. It is greatly to be regretted that at the time of his death the work was only commenced, for there was promise of a notable production.

When the writer was informed that Professor Stöhr had given generous permission to adapt a new edition of his Histology to American needs it was decided to rearrange the book upon an embryological plan. This has been accomplished with the loss of some characteristic features of the German edition, for which the added material will, it is hoped, make compensation. Thus in order to have space for describing the controlling developmental features of the organs, and for presenting their adult structure somewhat more fully, the directions for preparing sections have been reduced to the minimum. These may be supplemented by directions in the class room; and for the small proportion of students who intend to practice elaborate microscopical methods, a special text-book may be recommended. It is not essential that a physician should be familiar with the details of many staining processes, but the structure of the adult organs and the developmental possibilities of their constituent tissues must be known.

The nomenclature adopted is that published by the committee of the German Association of Anatomists in 1895 (*Arch. f. Anat. u. Phys.; Anat. Abth.; Supplement-Band*), and which is now widely used. It is founded upon the sound principle that the name of a structure should be the simplest possible descriptive Latin term or phrase. Since the Latin names may be translated into the various modern languages the nomenclature is international. Moreover a large number of the names are commonly used in their Latin forms. Personal names have been discarded (except *Wolffian* and *Müllerian*), thus greatly assisting the student. It is obviously easier to learn *intestinal glands*, *duodenal glands*, *parotid duct*, etc., rather than Lieberkühn's glands, Brunner's glands, Stenson's duct, and the like. It has been estimated that five thousand synonyms have been rejected and are to be removed from the anatomist's vocabulary as soon as possible. In the following pages the more common of the rejected names have been placed in square brackets, []. However difficult it may be for the older

anatomists to conform to this nomenclature, it seems clearly a duty to the overworked medical students to adopt it.

Excellent as the German nomenclature is, as a whole, it is not beyond improvement, and it may be desirable for a committee of the Association of American Anatomists to publish in their English forms a corresponding list of names.* As few changes as possible should be made, but it is certain, for example, that the *ventral* surface of the body will not be called *anterior*, or the *dorsal* surface *posterior*. In the following pages anterior always means toward the head. Common general terms should be made even more specific. For instance, it is questionable whether *follicle* (Latin, a small leather bag, a husk or shell) should be applied to anything other than closed cysts like the follicles of the ovary and thyroid gland. Its application by the Germans to the sheath of the hair and by many Americans to solid nodules of lymphoid tissue may lead the student to wonder if "follicle" is not a colloquial rather than a scientific term.

The attention of all students should be called to the *American Journal of Anatomy*, the quarterly publication of the Association of American Anatomists, which contains the results of current American anatomical and histological investigations. It probably affords the most satisfactory means by which a physician may keep in touch with these sciences.

The writer has many acknowledgments to make for help received. Messrs. P. Blakiston's Son & Co., and Mr. William T. Oliver, the artist who has drawn the more elaborate of the new figures, have rendered all the assistance possible. Members of several departments at the Harvard Medical School have given valuable advice, and Dr. G. H. Wright, Assistant in Dental Histology, has arranged a considerable portion of the section on the teeth. It is a privilege to present for the first time in a textbook, the discoveries of Dr. James H. Wright regarding the origin of blood plates. His remarkable conclusion that they are fragments of pseudopodia of the giant cells seems established beyond doubt by an examination of his specimens.

Finally it is a pleasure to record that after studying histology and embryology under Professor Charles S. Minot, the writer has for several years enjoyed the closest association with him in his scientific work. The results of such unusual privilege should be found reflected in this edition of Professor Stöhr's Histology.

FREDERIC T. LEWIS.

Cambridge, Massachusetts,
September, 1906.

* The writer has since been informed that Messrs. Blakiston's Son & Co. have in press such a list prepared by Professor Barker and entitled "Anatomical Terminology." The orderly arrangement of these descriptive names makes the Latin list—and undoubtedly their English version also—an excellent means by which students may review anatomy.

CONTENTS.

PART I.

MICROSCOPIC ANATOMY.

I. CYTOLOGY.

	PAGE		PAGE
THE CELL,	1	VITAL PHENOMENA,	7
Protoplasm.		Amoeboid Motion.	
Nucleus.		FORMATION AND REPRODUCTION OF	
Centrosome.		CELLS,	9
Cell Wall.		Mitosis.	
FORM AND SIZE OF CELLS,	7	Amitosis.	
		CYTOMORPHOSIS,	15

II. GENERAL HISTOLOGY.

HISTOGENESIS,	18	NERVE TISSUE,	90
Segmentation and the Formation of		Development of,—	
the Germ Layers.		The central tract.	
The Fundamental Tissues.		The spinal ganglia.	
EPITHELIA,	26	The ventral roots.	
Origin.		The sympathetic system.	
Shapes of Epithelial Cells.		The cerebral nerves.	
Number of Layers.		Structure of,—	
Differentiation.		Nerve fibers and nerves.	
Processes of Secretion.		Sensory endings.	
The Nature and Classification of		Motor endings.	
Glands.		Ganglia.	
MESENCHYMAL TISSUES,	38	The spinal cord.	
Reticular Tissue.		VASCULAR TISSUE,	124
Mucous Tissue.		Blood Vessels.	
Connective Tissue.		Development.	
Tendon.		Capillaries.	
Cartilage.		Arteries.	
Bone.		Veins.	
Joints.		The heart.	
Teeth (including the Ectodermal		Lymphatic Vessels.	
Enamel Organs).		Blood.	
MUSCLE TISSUE,	77	Red corpuscles.	
Smooth Muscle.		White corpuscles.	
Cardiac Muscle.		Blood plates.	
Striated Muscle.		Plasma.	
		Lymph.	

III. SPECIAL HISTOLOGY.

	PAGE		PAGE
BLOOD FORMING AND BLOOD DESTROY- ING ORGANS,.....	152	FEMALE GENITAL ORGANS,.....	285
Bone Marrow.		Development.	
Lymph Nodules and Lymph Glands.		Ovary.	
Haemolymph Glands.		Epoophoron.	
Spleen.		Uterine Tubes.	
		Uterus.	
THE ENTODERMAL TRACT,.....	165	Menstruation.	
The Mouth and Pharynx,.....	165	Development of the decidual membranes.	
Development.		Structure of the membranes and placenta.	
Palatine tonsils.		Umbilical Cord.	
Thymus.		Vagina and External Genital Or- gans.	
Thyroid gland.			
Parathyroid glands.		SKIN,.....	312
Glomus caroticum.		Nails.	
Tongue.		Hair.	
Oral and pharyngeal cavities.		Sebaceous glands.	
Glands of the oral cavity.		Sweat glands.	
The Digestive Tube,.....	193	Mammary glands.	
Development.		SUPRARENAL GLANDS,.....	331
Oesophagus.		BRAIN AND SENSE ORGANS,.....	334
Stomach.		Brain,.....	334
Small Intestine.		Development.	
Large Intestine.		Medulla oblongata.	
Rectum and Anus.		Pons.	
The Liver,.....	218	Cerebellum.	
The Pancreas,.....	230	Hemispheres.	
The Respiratory Tract,.....	234	Hypophysis.	
Development.		Pineal body.	
Larynx.		Meninges.	
Trachea, Bronchi.		Eye,.....	353
Lungs.		Development.	
URINARY ORGANS,.....	244	Retina.	
Wolffian Body.		Optic nerve.	
Pronephros.		Lens.	
Kidney.		Vitreous body.	
Renal pelvis and ureter.		Tunica vasculosa.	
Bladder.		Tunica fibrosa.	
Urethra (in the female).		Vessels, chambers, and nerves.	
MALE GENITAL ORGANS,.....	263	Eyelids.	
Development.		Lachrymal glands.	
Testis.		Ear,.....	378
Epididymis.		Development.	
Ductus deferens.		Internal ear,—	
Seminal Vesicles and Ejaculatory Ducts.		Sacculus.	
Appendices and Paradidymis.		Utriculus.	
Prostate.		Semicircular ducts, and	
Urethra and Penis.			

CONTENTS.

ix

Brain and Sense Organs— <i>Continued.</i>	PAGE	Brain and Sense Organs— <i>Continued.</i>	PAGE
Cochlea.		Nose,.....	395
Middle ear.		Respiratory region.	
External ear.		Olfactory region.	

PART II.

THE PREPARATION AND EXAMINATION OF MICROSCOPICAL SPECIMENS.

FRESH TISSUES,	PAGE 400	STAINING AND MOUNTING,.....	PAGE 408
ISOLATION.		GENERAL STAINS.	
SECTIONING FRESH MATERIAL.		SPECIAL STAINS.	
FIXATION.		THE MICROSCOPE.	
DECALCIFICATION.		DRAWINGS.	
IMBEDDING.		RECONSTRUCTIONS.	

PART I.

MICROSCOPIC ANATOMY.

I. CYTOLOGY.

THE CELL.

Since 1839 it has been known that all plants and animals are composed of small structural elements called cells (Latin, *cellula*; Greek, *κῆτος*). The lowest forms of animals and of plants are alike in being single cells throughout life. The more complex organisms are groups of cells which have been derived, by process of repeated division, from a single cell, the fertilized ovum. Thus the human body, which begins as one cell, becomes in the adult an aggregation of cells variously modified and adapted to special functions. Since the liver is a mass of essentially similar cells, the problems of its functional activity are the problems of the functions of a single one of its cells. The diseases of the liver are the result of changes occurring in these cells, which must be restored to a normal condition to effect a cure. As this is equally true of other organs, it is evident that cytology, the science of cells, is a basis for both physiology and pathology.

A cell may be defined as a structural element of limited dimensions which under certain conditions can perform the functions of assimilation, growth, and reproduction.) Because of these possibilities a cell may be considered an elementary organism. It is described as a mass of protoplasm containing a nucleus. A third element, the centrosome, is found in the cells of animals, but not in those of the higher plants. The centrosome becomes prominent when a cell is about to divide. At other times, in many kinds of cells, it has been found as a minute granule which may be in the center of a very small clear spot in the protoplasm. Ordinarily it cannot be seen unless cell division is about to occur. Some authorities regard the centrosome as a temporary structure which forms shortly before division begins and disappears after it is completed. Others

regard it as a permanent and essential part of a cell, which accordingly consists of protoplasm, nucleus, and centrosome.

PROTOPLASM.

Protoplasm is the living substance of which cells are composed. More specifically the term is applied to this living substance exclusive of the nucleus, or to the corresponding dead material, provided that death has not changed its physical properties. It has been proposed to substitute the name *cytoplasm* for protoplasm in the restricted and earlier sense of the term, to call the nuclear substance *nucleoplasm* [karyoplasm], and to consider both cytoplasm and nucleoplasm as varieties of protoplasm. Although these names are often employed, the cell substance apart from the nucleus is ordinarily called protoplasm.

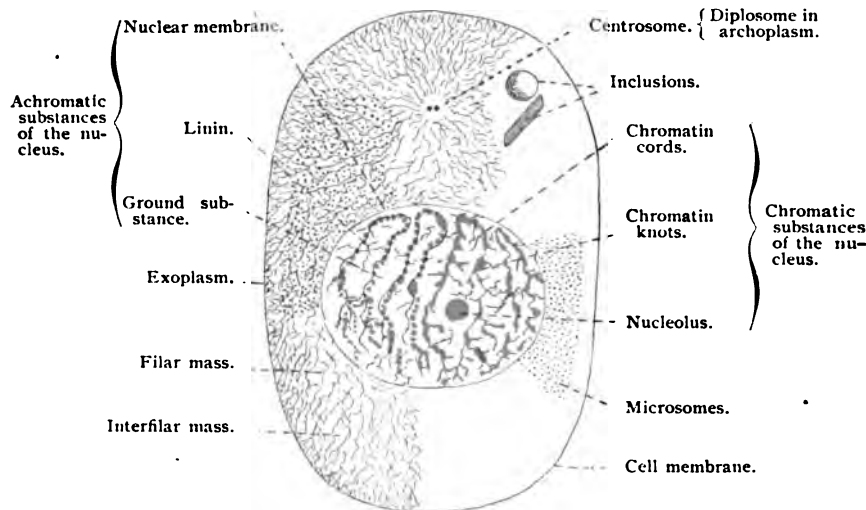

FIG. 1.—DIAGRAM OF A CELL. Microsomes and filar mass only partly sketched.

Protoplasm is a heterogeneous mixture of substances forming a soft, viscid mass of neutral reaction. In distilled water it swells but does not disappear. It consists of water, salts and organic substances, some in solution, and some in a colloidal state. The organic bodies are classed as proteids, glycogen or some allied carbohydrates, and lipoid (fat-like) bodies. Protoplasm may exist in a numberless variety of forms.

On microscopic examination protoplasm is seen to contain small granules, *microsomes*. In different cells these vary in abundance and in character. They may be absent from the outer layer of protoplasm, the *exoplasm*, which is firmer and chemically different from the inner *endoplasm*, and perhaps has a separate function. The microsomes have been

considered both as inert bodies and as the essential living basis of protoplasm. The simplest description of protoplasmic structure is that it consists of a fluid ground substance in which microsomes are embedded.

With high magnification it appears that the protoplasm contains a network of filaments (called *mitome*, or the *filar mass*, from the Greek *μῆκος* and Latin *filum*, both meaning "a thread,"—*spongioplasm* is another synonym). This network is embedded in a more or less homogeneous and chemically different ground substance (*paramitome*, *interfilar mass*, or *hyaloplasm*). Some of the filaments appear as rows of microsomes, but small particles may also be found in the ground substance between the filaments. The conception of protoplasm as fibrillar or reticular has been considered at variance with the "granular theory," yet undoubtedly both fibrils and granules occur in protoplasm.

According to a third interpretation protoplasm has the structure of foam, or of an emulsion,—that is, it consists of minute droplets of one substance completely surrounded by walls of a different substance. This view, which has much in its favor, is not inconsistent with the presence of granules or of fibrils scattered through the mass.

In addition to these general characteristics the protoplasm of particular cells may contain other structures of various significance. These may be grouped as follows:

1. Fibrils. Although an obscure fibrillar network may be characteristic of all cells, a high development and orderly arrangement of fibrils occurs only in certain specialized cells, as for

FIG. 2.—FIBRILS IN A NERVE CELL.

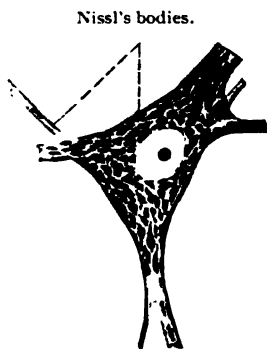

FIG. 3.—CLUMPS OF GRANULES (NISSL'S BODIES) IN A NERVE CELL.

example, in muscle, nerve, and connective tissue cells. These fibrils are of very different sorts and will be described more fully in the section on General Histology.

2. Granules. These are not the microsomes found in all protoplasm, but are larger bodies of definite staining reaction, which often are important secretory products elaborated by the cell. In many gland cells, and in the "granular" white blood corpuscles, these structures are conspicuous. Other granules may be excretory or waste products of the cell, and some of these, which, without being stained, are deeply colored, are called pigment granules.



FIG. 4.—VACUOLES IN YOUNG FAT CELLS.



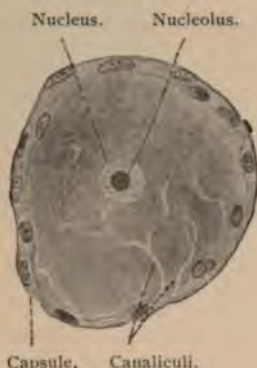

FIG. 5.—CANALS (TROPHOSPONGIUM) IN A NERVE CELL.



FIG. 6.—RETICULAR NETWORK IN A NERVE CELL. (After Golgi.)



FIG. 7.—CRYSTALLOID INCLUSIONS. INTERSTITIAL CELLS OF THE TESTIS.

3. **Vacuoles.** Well defined, round spaces, apparently empty, may occur in the protoplasm due to the formation of droplets of fat or of watery fluids. They vary greatly in size, and one or several of these vacuoles may be found in a single cell.

4. **Canals, of two sorts.** (a) Secretory canals, which occur in protoplasm of gland cells and empty into the gland cavity or lumen; (b) fine tubes which communicate with lymphatic spaces outside of the cell. They are found in all cells of higher physiological importance, but are lacking in most of the supporting tissues and in stratified epithelium. They presumably share in nourishing the cell and have been called the "trophospongium." This name, implying a network, is due to the opinion, not established however, that the little canals are occupied by cell processes extending into the protoplasm from adjoining "capsule cells." Other investigators consider that the trophospongium canals are wholly within the cell and constitute a form of vacuole.

5. **Closed networks,** which do not open at the periphery of the cell. This "reticular apparatus" has been found in nerve, cartilage and many gland cells. Its significance is unknown.

6. **Inclusions.** These are foreign bodies which have been ingested by the cell and are found in the protoplasm. Inert crystalloid substances formed within the cell are also called inclusions. The name "paranucleus" has been applied to various structures, such as a dead cell ingested by a living one, a transformation of the centrosome, or a mass of secretion. Some of the paranuclei are still obscure.

NUCLEUS.

The nucleus (Latin, *nucleus*, "the kernel of a nut"; Greek, *καρυον*, "a nut") is a well defined, refractive body of vesicular form situated within the cell. It consists of a membrane enclosing a mass of ground substance, or nuclear sap, in which there is a fibrillar network associated with some

deeply staining bodies. The ground substance and network are closely related to the corresponding structures in the protoplasm. In fact, at the time of cell division, when the nuclear membrane disappears, the network and ground substance of nucleus and protoplasm are respectively continuous with one another. The ground substance and a delicate, fibrillar portion of the network do not stain readily; therefore they are called *achromatic substances*. The fine achromatic fibrils of the network are further designated as *linin* fibrils. Since the linin fibrils cannot be isolated for chemical analysis, their composition is unknown. There are two deeply staining or *chromatic substances* found in the nucleus. One of these, *chromatin*, is its most essential and characteristic element. Chemically it is a nucleo-proteid, but undoubtedly it exists in several varieties. A portion which responds to acid dyes is called *oxychromatin*, in distinction from the ordinary form which takes the basic stains. Chromatin is distributed as irregular granules or coarse strands along the linin fibrils, thus tending to form a network (Fig. 1, and Fig. 18, p. 16). Often a nucleus presents from one to several large clumps of chromatin, known as chromatin "knots." These are to be distinguished from the round masses of pyrenin, called *nucleoli*, which are found between the meshes of the nuclear network. All nuclei contain chromatin, but many are without nucleoli. The latter are present with great regularity in certain kinds of cells. Usually only one is found in a nucleus, although several may occur (Fig. 18). They differ from chromatin chemically, as is evident from differences in staining, and also functionally, as is seen during cell division. *Pyrenin*, of which the nucleolus is said to be composed, is, however, a cytological rather than a chemical term.

The nuclear membrane is usually described as formed of amphipyrenin, a term of questionable value. The membrane may consist of a distinct chemical substance as the name suggests, or it may be rather a condensation of the nuclear reticulum, in which the linin fibrils terminate. A nuclear membrane may be simulated by a thin superficial layer of chromatin.

Every cell contains a nucleus consisting, as has been shown, of nuclear membrane, ground substance, a network of linin fibrils and of chromatin, with perhaps a nucleolus. Non-nucleated bodies like the mammalian red blood corpuscles, and the dead outer cells of the skin have lost their nuclei in the course of development. Occasionally a single cell contains two nuclei, as is frequent in the liver, or even several nuclei, as in certain bone cells.

CENTROSOME.

The *centrosome* is a minute body consisting of a homogeneous or sometimes reticular mass, the centropasm, which contains a much smaller

body, the *centriole*. Such centrosomes have been observed in the invertebrate animals. The cells of vertebrates are not regarded as favorable for investigations of the finer structure of centrosomes. In them generally both centropiasm and centriole appear as a single small granule, the centrosome. This granule is usually, but not always, surrounded by a zone of protoplasm which is so modified as to form a darker or a lighter area, the *archoplasm* (Fig. 1). (The archoplasm of certain spermatic cells is called the *idiozome*.) The centrosome may be near the nucleus or distant from it, frequently being found between the nucleus and the free surface of the cell. Rarely, as in a few invertebrates and in cancer cells, the centrosome has been found within the nucleus. In many gland cells it lies where the secretion accumulates, the expulsion of which is accomplished by the contraction of the protoplasmic framework between the masses of secretion. In the intestinal epithelial cells which send out motile projections of protoplasm (pseudopodia), the centrosome lies just beneath the place of origin of these projections. If one considers also the relation of the centrosome in the spermatozoa as well as its rôle in cell division, it seems almost certain that the centrosome is the active or passive center of the motor functions. In connection with cell division, the centrosome undergoes a cycle of changes of varying duration. That stage which is continued longest is characterized by a doubling of the centrosome, following the division of the centriole in two. The double body thus formed is the *diplosome*. In many resting cells, or those not actually in the process of division, a diplosome is found, and this is significant as indicating the readiness of the cell for undergoing division without delay.

CELL WALL.

A cell wall or cell membrane is an independent membranous layer covering a cell and being clearly distinct from the underlying protoplasm. It is not an essential constituent of a cell. Often it is lacking, and when present it is either a modification or a secretion of the peripheral protoplasm. If the membrane surrounds the cell on all sides it is called a pellicula; if it is on only one side, covering the free surface, it is a *cuticula*. (The former term is seldom used.) Cells may unite with one another by protoplasmic processes of varying length and width, thus forming cellular networks; or they may completely fuse so that their nuclei appear irregularly distributed through a single mass of protoplasm. Such a formation is a *syncytium* [plasmodium]. This name is applied also to such structures as the striated muscle fiber, due not to the fusion of cells but to the multiplication of nuclei in an undivided mass of protoplasm.

Although cell membranes are usually lacking, or if present are often inconspicuous in animal cells, they are highly developed in plants. Thus cork is a mass of dead cells from which nuclei and protoplasm have disappeared, leaving only the cell walls. In describing cork, Robert Hooke introduced the name "cell," in 1667. He wrote: "I took a good clear piece of Cork and with a Pen-knife sharpened as keen as a razor, I cut a piece of it off and thereby left the surface of it exceedingly smooth, then examining it very diligently with a microscope, me thought I could perceive it to be a little porous. . . . These pores or cells were not very deep but consisted of a great many little Boxes——" In this way one of the briefest and most important of scientific terms was introduced.

FORM AND SIZE OF CELLS.

Cells are regarded as typically spherical in form. Spherical cells are comparatively numerous in the embryo, and in the adult the resting white blood corpuscles which float freely in the body fluids assume this form. Such cells are circular in cross section. When spherical cells are subjected to the pressure of similar neighboring cells they become polyhedral and usually appear six-sided in cross section. Such cells, as a whole, may be cuboidal, columnar, or flat. Certain cells become fusiform (spindle-shaped) or are further elongated so as to form fibers; others send out radiating processes and are called stellate. Thus the form of cells is extremely varied. The shape of the nucleus tends to correspond with that of its cell. It is usually an elliptical body in elongated cells, and spherical in round or cuboidal cells. In stellate cells it is either spherical or somewhat elongated. Crescentic nuclei and others more deeply and irregularly lobed are found in some of the white blood corpuscles and in giant cells.

The size of cells ranges from that of the yolks of birds' eggs—which are single cells at least shortly before being laid—down to microscopic structures four thousandths of a millimeter in diameter. The thousandth of a millimeter is the unit employed in microscopic measurements. It is called a *micron*, and its symbol is the Greek letter μ . The small cells referred to are therefore four microns, 4μ , in diameter. The size of any structure in a section of human tissue may be roughly estimated by comparing its dimensions with the diameter of a red blood corpuscle found in the same section. These red corpuscles are quite uniformly 7.5μ in diameter.

VITAL PHENOMENA.

The vital properties of cells are more fully treated in text-books of physiology. They include the phenomena of irritability, metabolism, contractility, conductivity, and reproduction. Under irritability may

be grouped the response of cells to stimuli of various sorts such as heat, light, electricity, chemical reagents, the nervous impulse, or mechanical interference. Metabolism, in a wide sense, includes the ingestion and assimilation of food, the elaboration and secretion of desirable products, together with the elimination of waste products. Contractility may be manifest in the locomotion of the entire cell, in the vibratile action of slender, hair-like processes, the *cilia*, or in contraction of the cell body. Conductivity is the power of conveying impulses from one part of the cell to another. Reproduction is seen in the process of cell division. Many phases of these activities are observed in microscopic sections and as such they will be referred to in later chapters. A few which are of general occurrence will be described presently.

AMOEBOID MOTION.

The unicellular animal, *Amoeba*, exhibits a type of motility known as *amoeboid*, which has been observed in many sorts of cells in the vertebrate body.



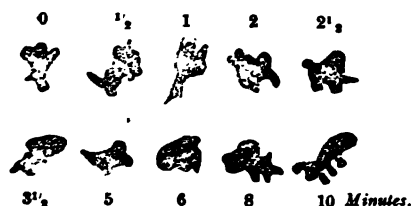

FIG. 8.—LEUCOCYTES OF A FROG. $\times 560$.
Changes in form observed during ten minutes;
0, at the beginning of the observation; $\frac{1}{2}$, a
half minute later, etc.

In marked cases, as in certain white blood corpuscles (the leucocytes), the cell protoplasm sends out fine or coarse processes which divide or fuse with one another, causing the cell to assume a great variety of forms. The processes may be retracted, or they may become attached somewhere and draw the remainder of the cell body after them, the result of which is

locomotion or the so-called *wandering* of the cell. Such wandering cells play an important part in the economy of the animal body. Their processes can flow around granules or cells and thus enclose them in protoplasm. Some of these ingested bodies may be assimilated by the cell as a result of complex chemical and osmotic reactions. Cells which feed on foreign particles and can alter or digest them are known as *phagocytes*. Amoeboid movements take place very slowly. In preparations from warm-blooded animals they may be accelerated by gently heating the object.

Another form of motion, which, however, does not occur in living cells, consists in an oscillation of minute granules within the cell. This may be due to diffusion currents or to the Brownian phenomena. It may often be seen in salivary corpuscles.

FORMATION AND REPRODUCTION OF CELLS.

In the past, two sorts of cell formation have been recognized, namely the spontaneous generation of cells, and the origin of cells through the division of pre-existing cells. According to the theory of spontaneous generation it was once thought that animals as highly organized as intestinal worms came into existence from the fermentation of the intestinal contents. After this had been disproved it was still thought that cells might be formed directly from a suitable fluid, the cytotblastema. Something of the sort may have occurred when life began, and it is the expectation of certain investigators that conditions may yet be produced which shall lead to the formation of organic bodies capable of growth and reproduction. At present, however, only one source of cells is recognized,—the division of existing cells. “Omnis cellula e cellula.” A nucleus likewise can arise only by the division of an existing nucleus. There is no satisfactory evidence that a nucleus may be formed from non-nucleated protoplasm. In cell division the nucleus divides first and then the protoplasm, generally into two nearly equal parts. During the process a special grouping and transformation of the nuclear substance occurs in accordance with fixed laws. The ordinary mode of cell division is called *mitosis* or indirect division [karyokinesis] and the characteristic groups of nuclear material are commonly known as *mitotic figures*. Mitosis is arbitrarily but conveniently divided into three successive phases, the *prophase*, *metaphase*, and *anaphase*, in which respectively the nuclear material prepares for division, divides, and returns to its usual condition. (The final stages of reconstruction are often grouped as a fourth phase, the telophase.) In the details of mitosis there are considerable variations, not only in different animals but also in different kinds of cells in a single species. The account of the process which follows will apply only in a general way to a particular case of cell division which the student may be examining.

MITOSIS.

Prophase. The centrosome and nucleus approach one another until the centrosome is close to the nuclear membrane where it lies surrounded by the clear zone of archoplasm. The archoplasm contributes to the formation of radiating fibrils which extend from the centrosome in all directions, and are known collectively as the centrosphere [astrosphere]. The two parts of the centrosome which had formed in the “resting stage” by the division of one, are in the midst of the centrosphere. They move

Prophase: Monospireme, Chromosomes, Central spindle, spindle fibers, nuclear membrane, nucleoli tissue fibers.
 Metaphase: Metaphase, Division of chromosomes, Spindle -
 Anaphase: 10 Bi spireme - Nuclear membrane, spindle fibers, protoplasm.

HISTOLOGY.

apart, the diplosome thus separating into two centrosomes, and the centrosphere becoming divided into two spheres, each of which contains a centrosome, Fig. 9.

The nucleus meanwhile enlarges and its chromatin stains much more deeply. The branching portions of the chromatin network are withdrawn, so that instead of a net, the entire chromatic material forms one convoluted thread, a *monospireme*, as this mitotic figure is called. The thread is at first more closely coiled than it is later. It divides transversely into a definite number of segments, called *chromosomes*. These bodies may be spherical or rod-like, but generally they are U- or V-shaped. The apices of all the V's may at first point toward the centrosome with their free ends directed away from it as shown in the diagram, Fig. 9. Instead of being arranged in the orderly manner of the diagram, however, the chromosomes

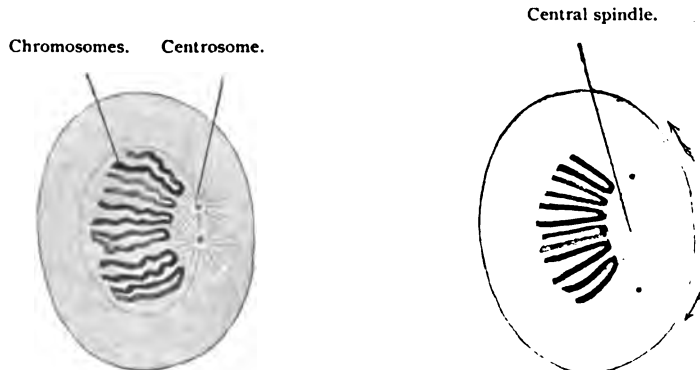

FIG. 9.—EARLY PROPHASE: MONO-SPIREME.

FIG. 10.—LATER PROPHASE: MONO-SPIREME.

are so massed that they can scarcely be counted. This is shown in Fig. 15, representing mitoses in the salamander. In man they are even harder to count and have been estimated both as sixteen and twenty-four. This is of importance, since in any one species the number of chromosomes is believed to be constant for all the cells except the sexual cells. Certain worms in which the chromosomes are only two or four in number and hence can be followed with certainty, have furnished the strongest evidence for this. Except in the sexual cells, the number of chromosomes is always even. Since it has been found that the same number of chromosomes which entered into the formation of the chromatin network of the resting nucleus, will emerge from that net preceding mitosis, the suggestion is made that the chromosomes retain their individuality in the quiescent nucleus. They are regarded as disguised by numerous branches. In the prophase of mitosis the chromatin in many cases does not form a

continuous thread but passes from the network condition directly into that of a group of chromosomes. Such a group is, however, properly called a *monospireme*.

The centrosomes, in moving apart from one another, travel along the nuclear membrane to points 90° from their original position. Thus if before division the centrosome was on one side of the nucleus, now the two centrosomes into which it has divided will be found one at either end of the nucleus. Fine fibrils extend between them as they separate, constituting the *central spindle*. Outside of these, there are other fibrils passing from the chromosomes to the centrosomes (Fig. 10). These fibrils, which are sometimes derived from those of the centrosphere and sometimes from the linin framework of the nucleus, are known as *mantle fibrils*. Toward the end of the prophase the nuclear membrane disappears, together with the nucleoli.

Metaphase. The V-shaped chromosomes become arranged about

Polar radiation. Nuclear spindle.

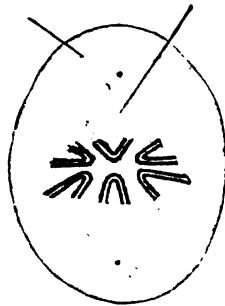

FIG. 11.—EARLY METAPHASE: MON-ASTER.

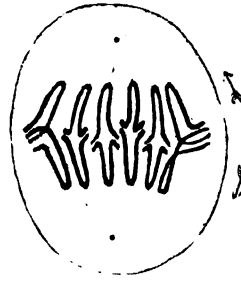

FIG. 12.—METAPHASE: DIVISION OF THE CHROMOSOMES.

the equator of the spindle in such a way that their apices point toward the axis of the spindle and their free ends radiate from it in all directions, Fig. 11. At either apex of the spindle is the centrosome surrounded by the centrosphere, the radiating fibrils of which are now called polar radiations. If the cell at this stage is viewed from one of its ends or poles, the chromosomes together constitute a single star and this mitotic figure is accordingly called the *monaster*. Fig. 15 shows the monaster both in side and polar views.

In the prophase, before the chromosomes have formed, the convoluted thread of chromatin is sometimes seen to be split longitudinally into halves. During the prophase, therefore, each V-shaped chromosome may consist of parallel portions which remain together until the monaster is complete. Then, beginning at the apex of the V, the halves of each

chromosome are drawn apart as if by means of the outer spindle, or mantle fibrils. In an unusual but important form of mitosis, known as *heterotypical mitosis*, the partially divided chromosomes remain for some time united by their ends, in the form of rings. How such ring-shaped chromosomes may occur is shown in Fig. 12. Ordinarily the V's are completely divided, and the separate halves travel, apex forward, toward their respective poles. Two stellate groups are now observed and this stage is called the *dyaster* (Fig. 13). Stretching between these groups are the central fibrils of the spindle, not shown in the drawing. A development of granules in these fibrils along the equatorial plane may take part in forming a new transverse cell wall.

The metaphase is the stage of division of the chromosomes, and by some writers it is considered very brief, the monaster being counted the last of the prophase, and the dyaster being included in the anaphase.

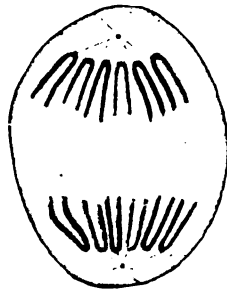

FIG. 13.—LATE METAPHASE: DYASTER.

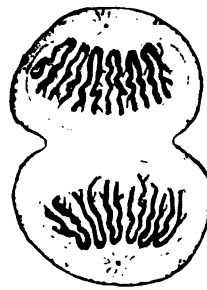

FIG. 14.—ANAPHASE: DISPIREME.

Anaphase. The chromosomes of either portion of the dyaster are the same in number as those of the nucleus from which they came. Each group represents half of the chromatic material. These new chromosomes unite with one another, each group forming a spireme. The mitotic figure thus produced is the *dispireme* (Fig. 14). The centrosphere loses its radiations, becoming reduced to a zone of archoplasm, and the centrosome often divides to form a diplosome. A nuclear membrane forms, beginning at a point opposite the centrosomes. The nucleoli reappear as the chromatin thread returns to a network by sending out branches. Thus two resting nuclei have formed. Meanwhile the protoplasm along the equator constricts, and here, sometimes aided by the granules of the central spindle, the new cell wall develops to complete the process of mitosis.

Summary. The stages described have been successively the reticular quiescent stage, the monospireme, monaster, dyaster, dispireme, and the return to the reticular condition. These terms refer to the arrangement

of the chromatic material. The achromatic structures were successively the centrosome surrounded by archoplasm; the diplosome in a centrosphere; two centrosomes connected by a spindle and each surrounded by polar radiations; the division of this *amphiaster*, as it is called, into two centrospheres each with its centrosome; and, finally, the reduction of the centrosphere to archoplasm. Each new cell ordinarily receives half of the protoplasm, spindle, centrosome and chromatic material of its parent, and becomes a cell of the same sort.

The process of mitosis requires probably about half an hour, but the time is variable and it may last several hours. In the blood cells of amphibia it is said to take two hours and a half. Mitoses will be found

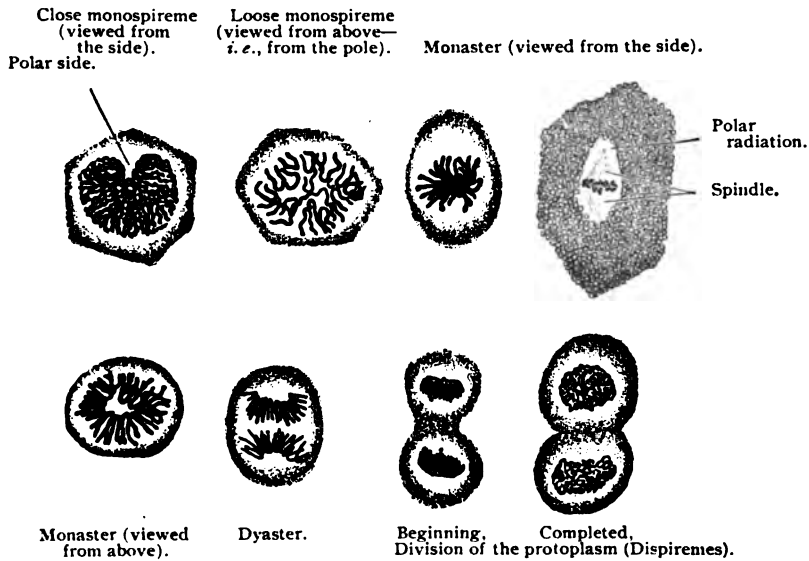

FIG. 15.—MITOTIC FIGURES FROM THE EPITHELIUM OF THE ORAL CAVITY OF TRITON ALPESTRIS. $\times 560$.

in all well preserved, rapidly developing tissues. They are abundant in embryos; and if numerous in tumors they furnish evidence of rapid growth and malignancy. After death, if the tissues are not hardened by cold or reagents, it is thought that mitoses may go on to completion, as they are absent from specimens which are not properly preserved.

Varieties of mitosis. In connection with the formation of sexual cells (the ova and spermatozoa) there occur two successive mitotic divisions of a unique sort. A cell which had itself been formed by ordinary mitosis, in preparing for division converts its chromatic material into *one half of the usual number of chromosomes*. It divides into two cells, each with the reduced number, and these divide once more in the same way. Thus

four cells, each having one half the usual number of chromosomes, arise from the one which first presented this peculiarity. With some modifications but without further division they may become the mature sexual cells. The process of their formation is called maturation, and the two peculiar and final mitoses through which every mature sex cell has passed are called reduction divisions. In the process of fertilization two mature sexual cells, a spermatozoon and ovum respectively, fuse, and the normal number of chromosomes is restored. Thus each parent contributes an equal number of chromosomes to the fertilized ovum and these have been considered bearers of hereditary qualities. The reduction divisions will be further considered under Testis and Ovary.

An unusual form of mitosis is that in which the centrosome divides into more than two parts and the cell correspondingly divides at once into several. These pluri- or multi-polar mitoses are said to occur normally in parts of certain higher plants; they have been induced by injecting

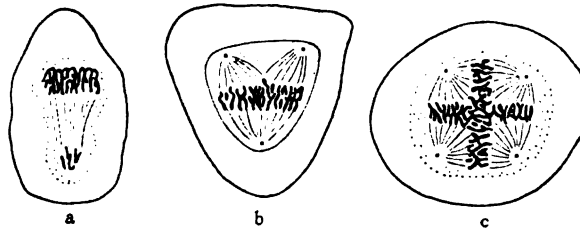

FIG. 16.—MITOSES IN HUMAN CANCER CELLS. (From Wilson, after Galeotti.)
a, Asymmetrical mitosis with unequal distribution of chromatin; b, tripolar mitosis; c, quadripolar mitosis.

drugs into the skin of salamanders; and are sometimes found in human cancer cells and in the rapidly growing connective tissue of scars. They may lead to an unequal distribution of the chromatic material in the cells which they produce.

For further information regarding mitosis, and for definition of the many terms frequently employed but not mentioned in this account, the student is referred to Prof. E. B. Wilson's book entitled "The Cell."

AMITOSIS.

Amitosis or direct cell division takes place without spindle formation or the rearrangement of nuclear material. The nucleolus, nucleus, and cell body successively divide by fission, or by elongation and constriction, into two parts. The rôle of the centrosome has not been determined. This form of division is rare and its significance unknown. The suggestion that it is more primitive than mitosis lacks support. Generally it is regarded as a sign of cell degeneration, since it occurs in old cells—leuco-

cytes and the superficial cells of the bladder—the cell bodies of which often fail to divide following the division of their nuclei. Thus cells with two or more nuclei may be produced by amitosis. It occurs in wounded

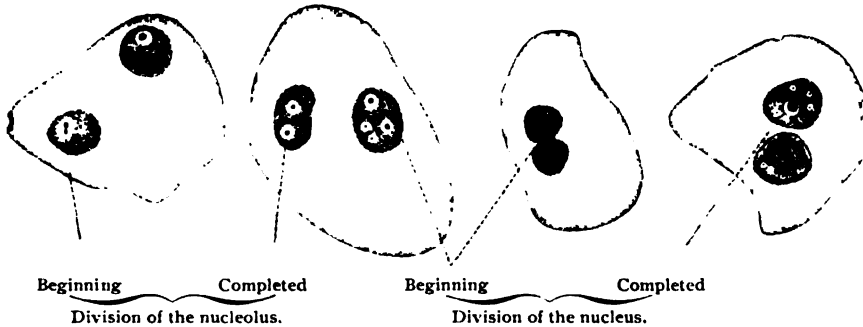

FIG. 17.—AMITOSIS IN EPITHELIAL CELLS FROM THE BLADDER OF A MOUSE. X 560.

tissues where it has been interpreted both as a result of injury and as evidence of activity toward repair. In the egg tubes of certain insects amitosis is a common and normal process.

CYTOMORPHOSIS.

Cytomorphosis is a comprehensive term for the structural modifications which cells or successive generations of cells may undergo from their origin to their final destruction. It implies that the life of a cell is limited, and that during its life it may change in structure by becoming *differentiated*, or adapted to the performance of special functions, and that finally it will pass through regressive changes to its death. Successive generations of cells may represent stages along a certain line of differentiation. The cells resulting from mitotic division begin their specialization where the parent cell left off, and the phenomena of regression are then reserved for the final generations in the series. Four successive stages of cytomorphosis have been recognized: First, the undifferentiated stage; second, that of progressive differentiation; third, the stage of regression; fourth, the removal of dead material. These may be considered in turn.

Undifferentiated cells, as can be seen in sections of young embryos, are characterized by large nuclei and relatively little protoplasm. They have great power for undergoing division. The subsequent increase of cytoplasm which makes functional differentiation possible, retards the rate of mitosis. In the adult, relatively undifferentiated cells are found in many situations, as, for example, in the deep layer of the epidermis. These cells are a source of supply to replace the outer cells as they differ-

entiate, die, and are cast off. Since they can produce only epidermal cells, they are themselves partly differentiated. The fertilized ovum which can produce all kinds of cells must be regarded, in spite of its size and great mass of yolk-laden cytoplasm, as the least differentiated.

The progressive specialization of cells concerns chiefly their protoplasm, yet in the case of the muscle fibers of the salamander it is accompanied also by marked nuclear changes. Typical muscle nuclei from *Necturus* embryos 7 mm. and 26 mm. long, respectively, are shown in Fig. 18. The significance of the differences between them is not known, as

they have been but recently detected. The cytoplasm of muscle cells differentiates its contractile function beyond all others, and becomes filled with contractile fibrils. Many kinds of cells are specially modified for producing secretions which may either be discharged, as from gland cells, or in a somewhat solid state may remain in contact with the cell, thus forming certain of the *intercellular substances*. Small amounts of structureless intercellular substance, such as is sometimes found between epithelial cells, are called *cement substance*, even though it may be fluid. Between connective tissue cells the intercellular substances are formed in such quantity that they far exceed the bulk of the cells which produced them. These

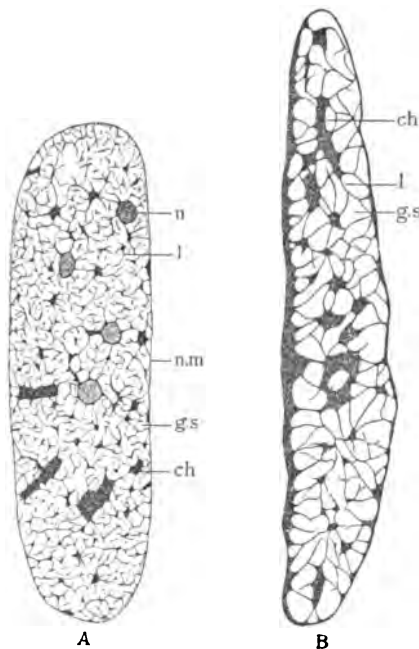

FIG. 18.—NUCLEI OF STRIATED MUSCLE FIBERS FROM YOUNG SALAMANDERS (*NECTURUS*). (Eycleshymer.)

A, From a 7 mm. embryo; B, from one of 26 mm.; ch., chromatin knot; g. s., ground substance; l, linin fibril; n., nucleolus; n. m., nuclear membrane.

ground substances may be homogeneous, or permeated with fibrils and granules, formed either by the exoplasm or by the transformation of the intercellular substance. The remnant of ground substance between the fibrils is another so-called *cement substance*. In cartilage and bone, the cells appear scattered through the ground substance which by their differentiation they have produced.

Regression or degeneration is the manifestation of approaching death. Normally it is not seen in nerve cells and probably not in the voluntary muscle cells. Subtle and unrecognized changes may occur in them in

old age, but they remain active throughout life; if destroyed, they can never be replaced. In many glands, in the blood and in the skin, however, the cells are constantly dying and new ones are being differentiated. In a few organs the cells perish, but no new ones form, so that the organ to which they belong atrophies. Thus the mesonephros (Wolffian body) largely disappears during fetal life; the thymus becomes vestigial in the adult; and the ovary in later years loses its chief function through the degeneration of its cells.

The optical effects of regression cannot at present be properly classified. In a characteristic form, known as "cloudy swelling," the cell enlarges, becoming pale and opaque. In another form the cell shrinks and stains deeply, becoming either irregularly granular or homogeneous and hyaline. The nucleus may disappear as if in solution (karyolysis, chromatolysis), or it may fragment and be scattered through the protoplasm (karyorhexis). If the process of degeneration is slow, the cell may divide by amitosis. It may be able to receive nutriment which it cannot assimilate, and thus its protoplasm may be infiltrated with fat and appear vacuolated. It may form abnormal intercellular substances, for example, amyloid, or the existing intercellular substances may become changed to mucoid masses or have lime salts deposited in them. In short, together with optical changes in the cell substance there is often an impairment or perversion of function.

The removal of dead cells is accomplished in several ways. Those near the external or internal surfaces of the body are usually shed or desquamated, and such cells may be found in the saliva and urine. Those which are within the body may be dissolved by chemical action or devoured by phagocytes.

Every specimen of human tissue exhibits some phase of cytomorphosis. In some sections a series of cells may be observed from those but slightly differentiated, to the dead in process of removal. Because of the similarity and possible identity of this normal, "physiological" regression, with that found in diseased tissues, such specimens should be studied with particular care.

II. GENERAL HISTOLOGY.

HISTOGENESIS.

SEGMENTATION AND THE FORMATION OF THE GERM LAYERS.

The body is composed of groups of similarly differentiated cells, similar therefore in form and function. Such groups are known as *tissues*. Histology (Greek, *hístōs*, "a textile fabric") is the science of tissues, and histogenesis deals with their origin. There are as many tissues in the body as there are "sorts of substance"; thus the liver consists essentially of hepatic tissue, and the bones of osseous tissue. All of these, however, are modifications of a small number of fundamental tissues, the histogenesis of which may now be considered.

It has already been noted that a new human individual begins existence as a single cell, the fertilized ovum, formed by the fusion of two mature sexual cells, the spermatozoon and ovum respectively. The fertilized ovum then divides by mitosis into a pair of cells, Fig. 19, A; these again divide making a group of four, Fig. 19, B; by repeated mitosis a mulberry-like mass of cells results, called the *morula*, Fig. 19, C. Development to this point is known as the *segmentation* of the ovum.

A section through the morula is shown in D. An outer layer of cells surrounds the *inner cell mass*. Soon a cup-shaped cleft, crescentic in vertical section, forms between the outer and inner cells as shown in E, and this enlarges until the entire structure becomes a single-layered, thin-walled vesicle, within and attached to one pole of which is the inner cell mass. This mass gradually spreads beneath the outer layer until it forms a complete lining for the vesicle, which becomes consequently two layered, Fig. 19, G. The inner layer is called *entoderm*, and the outer layer, *ectoderm*.* The entire embryonic structure at this stage is called a *blastodermic vesicle*.

On the upper surface of the vesicle the future axis of the embryo is indicated by a thickened streak called the *primitive streak*. In front of this there is a groove in the ectoderm, also in the axial line of the future body. It is named the *medullary groove*, and just beneath it is a rod

* The ectoderm is in part derived from the superficial cells of the inner cell mass, and in part from the primary outer layer of the vesicle. The former portion is to cover the body of the embryo, and the latter [named trophoblast] covers the fetal membranes. These membranes are to be described in a later chapter. They are omitted in the diagrams of Fig. 19.

of entodermal cells called the *notochord*. These may be seen in cross section in Fig. 19, G and H. In G, on either side of the medullary groove

FIG. 19.—DIAGRAMS SHOWING THE DEVELOPMENT OF THE GERM LAYERS. (A to F, after van Beneden's figures of the rabbit.)

A, Two-celled stage; B, four-celled stage; and C, morula stage of the segmenting ovum, all being surface views. D to I represent sections described in the text. The inner cell mass and entoderm are heavily shaded; the outer layer and ectoderm are light; and the mesoderm is represented by dashes. Coe., coelom or body cavity. Int., intestinal cavity. Neph., nephrotome. Seg., mesodermic segment.

and notochord a third layer of cells appears between the ectoderm and entoderm, and it gradually encircles the vesicle as did the entoderm. It is the *mesoderm*, which has an obscure origin near the primitive streak.

As it spreads out around the vesicle it divides into two layers, one of which is closely applied to the ectoderm (the *somatic* layer) and the other to the entoderm (the *splanchnic* layer). Between them is the body cavity or *coelom*, which in the adult is subdivided into the peritoneal, pleural, and pericardial cavities. The ectoderm and the somatic mesoderm constitute the *somato-pleure*, or body wall; the entoderm and splanchnic mesoderm form the intestinal wall, or *splanchnopleure*. The coelom has appeared in Fig. 19, H, and in I it has attained a full development. On the ventral side of the intestine it crosses the median line. Dorsally the medullary groove, which has now become the *medullary tube* by the fusion of its upper margins, separates the coelom into right and left portions. Fig. 19, I, may be regarded as showing the fundamental relations to be observed in the cross section of an adult, made through the abdominal cavity.

Reviewing the preceding paragraphs it is seen that the fertilized ovum through segmentation forms a morula, and later a blastodermic vesicle composed of three *germ layers*, the ectoderm or outer, the mesoderm or middle, and the entoderm or inner. For studying the transformation of these layers into the organs and tissues of the adult, chick embryos are more available than those of mammals. The structure of a chick embryo of about thirty hours' incubation may therefore be briefly reviewed. Fig. 20, A, represents a dorsal view of such an embryo, various portions of which have been removed, and Fig. 20, B, is a median sagittal section of a similar embryo. On the dorsal side the ectoderm forms a continuous layer covering the embryo, and it becomes a part of the skin,—the epidermis and its appendages. In the figure (A) it has been cut away except a portion folded in under the head and the part surrounding the rhomboidal sinus, rh.s. Besides the epidermis the ectoderm forms the medullary groove, the edges of which unite to form the tube beginning near the head. The union of these edges proceeds in both directions. The *anterior neuropore* is the last portion to close anteriorly (there are two small anterior openings in B), and the *rhomboidal sinus* is the expanded open part behind. Later these openings are closed over and the medullary tube becomes detached from the epidermis. (Its anterior part enlarges to form the brain and the two optic vesicles (*op. v.*), each of which becomes the retina of an eye. Its posterior part forms the spinal cord.)

The entoderm in dorsal view is the deepest layer, exposed by removing the ectoderm and mesoderm. Under the head it forms a broad finger-like pocket, the pharynx (*ph.*). Its relations are seen in the median section. Later its anterior end fuses with an inpocketing of the adjacent ectoderm to form the oral plate. When this plate becomes thin and ruptures, the pharynx opens to the exterior at the mouth. Posteriorly the entoderm

#2 cut H.
note above

envelops the yolk mass which may be regarded as occupying a distended intestine. The entoderm forms the lining of the pharynx and intestine, together with their appendages which include the lungs, liver, pancreas, and bladder. These develop later. The intestine acquires its anal opening by the rupture of an anal plate, formed, like the oral plate, by the meeting of entoderm and ectoderm. The entoderm also gives rise to the

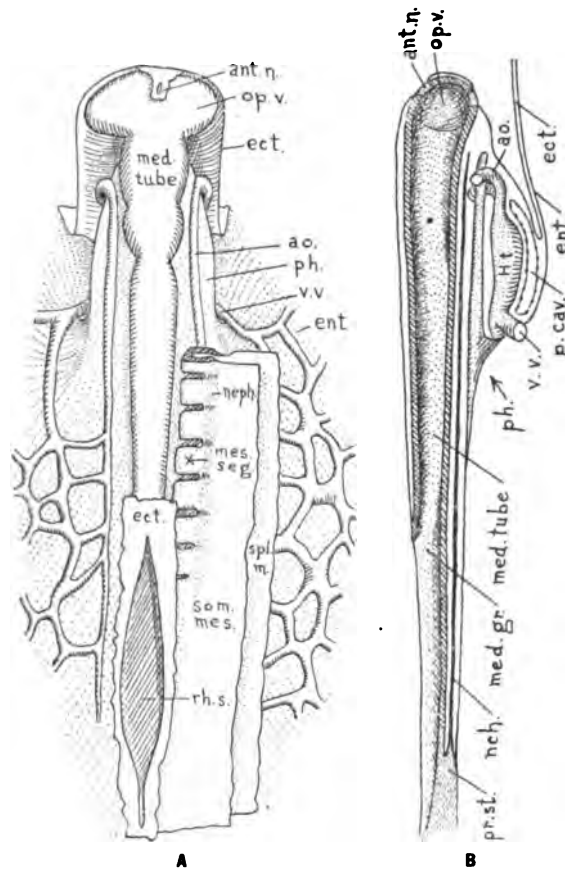

FIG. 20.—DIAGRAMS BASED UPON RECONSTRUCTIONS OF A CHICK OF 30 HOURS.

A, Dorsal view. B, Median sagittal section but with the entire heart. *ant. n.*, Anterior neuropore; *ao.*, aorta; *ect.*, ectoderm; *ent.*, entoderm; *Ht.*, heart; *med. gr.*, *med. tube*, medullary groove and tube; *mes. seg.*, mesodermic segment; *nch.*, notochord; *neph.*, nephrotome; *op. v.*, optic vesicle; *p. cav.*, pericardial cavity; *ph.*, pharynx; *pr. st.*, primitive streak; *rh. s.*, rhomboidal sinus; *som. mes.*, *spl. mes.*, somatic and splanchnic mesoderm; *v. v.*, vitelline vein.

notochord, a supporting rod of cells extending from the anterior end of the primitive streak, along the axial line to the head (B, *nch.*). It is the only skeletal element in some animals. In fishes it is retained as a gelatinous cord running through the bodies of the vertebrae which have formed about it, and expanding in the intervertebral spaces. In man, if it remains at all

it is vestigial in the adult. It sometimes develops abnormally, forming a peculiar tumor.

The mesoderm has been described as forming splanchnic and somatic layers which unite with one another toward the median line. Where the layers come together they are greatly thickened, and the thickened portion, by a series of transverse constrictions, becomes cut into block-like masses called *mesodermic segments* (protovertebrae). They are paired structures bordering upon the medullary tube and increasing in number by the formation of new segments, chiefly posteriorly. A portion of them is seen on the right of Fig. 20, A; the rest have been removed. There is a longitudinal depression separating the segments from the splanchnic and so-

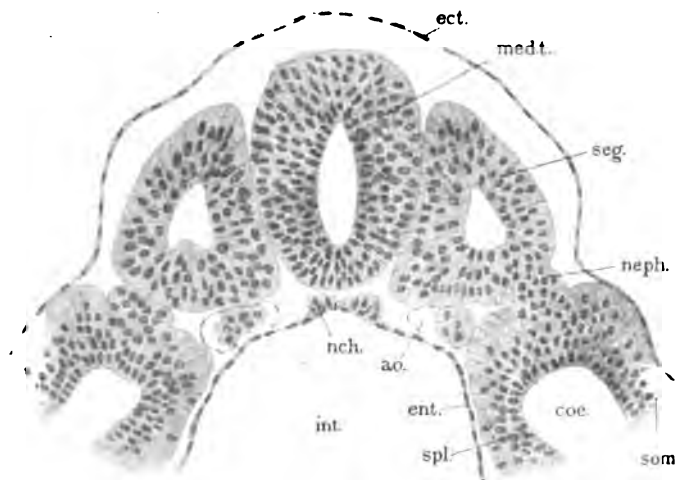

FIG. 21.—TRANSVERSE SECTION OF A 2.5 MM. HUMAN EMBRYO. (After von Lenhossek.)
(Compare this section with the upper part of the diagram, Fig. 19, I.)

Ao., aorta; coe., coelom; ect., ectoderm; ent., entoderm; int., intestinal cavity; med. t., medullary tube; nch., notochord; neph., nephrotome; seg., mesodermic segment; som., somatic mesoderm; spl., splanchnic mesoderm.

matic layers, and the part of mesoderm which crosses the depression is called the intermediate cell mass, or nephrotome. The coelom at first extends through the nephrotome into the segments, as shown in the cross section, Fig. 19, I. Later the segments and nephrotome become separated from the lateral layers and from each other, and lose their cavities. This has occurred in the nephrotome of Fig. 21. From the cells of the segments the voluntary, striated muscles are derived, and from the nephrotomes come the lining layer of the genital and urinary ducts and kidneys. From all parts of the mesoderm certain cells become detached, and then unite with one another by branching protoplasmic processes. Thus they form a network, in the meshes of which is a clear intercellular fluid. Such

tissue is called mesenchyma (Fig. 22). It fills the intervals between the layers already described and surrounds the notochord and medullary tube. Mesenchymal cells, however, do not enter the coelom. In the chick embryo of Fig. 20, A, the greatest accumulation of mesenchyma would be found between the ectoderm covering the head and the medullary tube. Both the cells and the intercellular substance of mesenchyma undergo transformations; the latter may become a more or less solid matrix. Thus mesenchyma produces cartilage and bone, tendon, fascia, and the loose connective tissue through which the vessels and nerves extend, together with smooth muscle fibers and fat.

In the splanchnopleure, between the mesodermal and entodermal layers, a network of blood vessels, lined with very flat cells, appears early in embryonic life (Fig. 23). Its first indication is the formation of irregular dark patches of cells, called blood islands, which surround the embryo as a mottled layer. The islands consist of cells which form the blood corpuscles, and perhaps also the lining of the blood vessels which surround them. So distinct is this vascular layer that it has been called the angioblast,

and regarded as a separate germ layer. Usually it is considered to be derived from the mesenchyma. After the angioblast has once been developed it sends prolongations into the embryo to form the blood vessels. The latter thereafter never arise from mesenchymal spaces, but always as sprouts from the pre-existing vessels, growing through mesenchyma like roots through the soil. In single sections the lining of the vessels may appear inseparable from the cells around them, as in Fig. 22, but by following

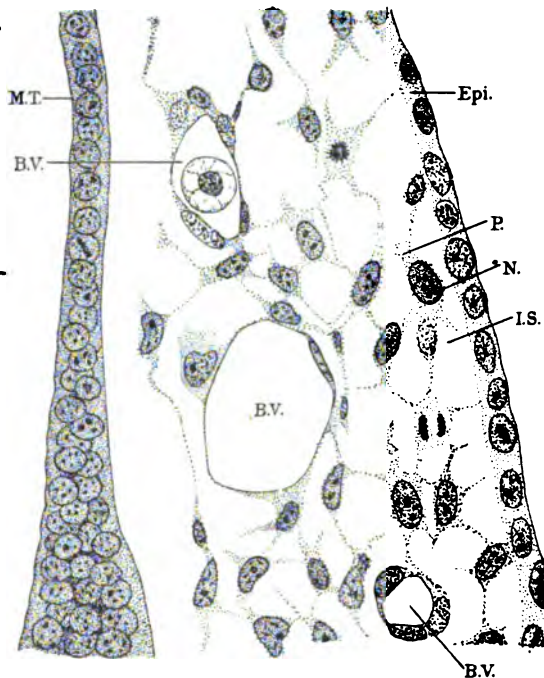

FIG. 22.—SECTION FROM THE HEAD OF A RABBIT EMBRYO OF 10½ DAYS, 4.4 MM., TO SHOW MESENCHYMA.

Epi. and M. T., Ectodermal epithelium of the epidermis and medullary tube, respectively. N., nucleus; P., protoplasm; and I. S., intercellular substance of a mesenchymal cell. Two of these cells show mitotic figures. B. V., Blood vessel, lined by endothelium. One of the blood vessels contains an embryonic red blood corpuscle.

the vessels from section to section they will be found to be branches. The red blood corpuscles of the adult are thought to be descendants of those which form the blood islands. They multiply in places to which they have been carried by the circulating blood, for example in the liver in later embryonic life, and in the red bone marrow of the adult. The white corpuscles may be derived from the same parent form as the red, or they may have several origins. The corpuscles pass out between the cells of the vessel walls into the mesenchyma, where they wander about. Whether some of them are formed by the transformation of mesenchymal cells is still discussed. Their earliest origin like that of the vessel walls is obscure.

The vascular system in the chick embryo (Fig. 20) consists of the network in the splanchnopleure just over the yolk, from which nutriment is received by the blood. This is conveyed by the *vitelline veins*, one on

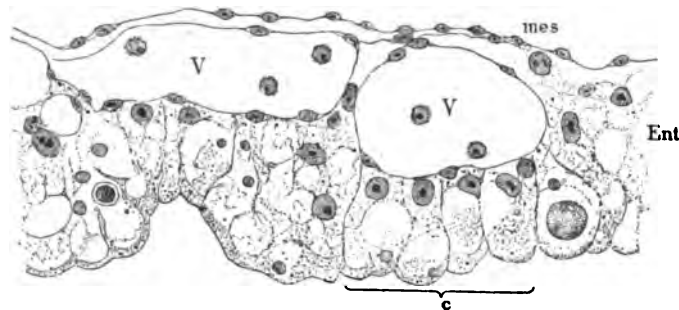

FIG. 23.—WALL OF THE YOLK SAC (INTESTINE) FROM A CHICK OF THE SECOND DAY OF INCUBATION. (Minot.)

Mes., Splanchnic mesoderm; Ent., entoderm, four distinct cells of which are shown at c; V. V., blood vessels containing a few young blood cells.

either side, to the heart, a single median vessel under the pharynx made by the junction of the veins (Fig. 20, B). The heart divides into two *aortae* which pass around the anterior end of the pharynx to its dorsal side and then extend through the body posteriorly, lying under the segments. Their branches pass off laterally to the vitelline network, thus completing the circulation. All future vessels in the body are branches of this simple system.

THE FUNDAMENTAL TISSUES.

It has been said that there are two fundamental tissues, epithelium and mesenchyma. Epithelium is a layer of cells covering an external or an internal surface of the body, having one side free and the other resting on underlying tissue. The epidermis, and the linings of the intestinal tract, of the blood vessels, of the peritoneal cavity and of the joint cavities

are all examples of epithelia. The epidermis is ectoderm; the lining of the intestine is entoderm; that of the blood vessels, called *endothelium*, is from the angioblast; the peritoneal epithelium (*mesothelium*) is part of the splanchnic and somatic layers of mesoderm; and the joint cavities are lined by flattened mesenchymal cells, the cavity being, as it were, a large intercellular space. Thus epithelia are derived from all the germ layers.

Mesenchyma is a non-epithelial portion of the mesoderm, which has just been described as consisting of branched cells, the protoplasmic processes of which form a continuous network. In its meshes is a clear intercellular fluid. Mesenchyma is essentially a tissue of the embryo. In the adult it is represented by connective tissue, bone, and other derivatives which preserve certain of the characteristics of mesenchyma.

Three other forms of tissue depart so far from the epithelial and mesenchymal types that they are naturally placed by themselves. These are muscle, nerve, and vascular tissue. *Muscle tissue* exists in three forms, of which the smooth and cardiac varieties are derived from mesenchyma, and the striated (voluntary) muscles from the mesodermic segments. The epithelial character of the latter is lost. *Nerve tissue* is ectodermal, consisting of an epithelial tube which later becomes essentially non-epithelial, and of detached masses of cells which send processes to all parts of the body, forming the nerves. These are never epithelial. *Vascular tissue* includes the blood and the lymph, which are of obscure origin, perhaps mesenchymal; also the *endothelium* which lines the vessels, provided that the blood and the endothelium have a common origin. It will be convenient to describe the entire blood vessels and lymphatic vessels in connection with their contents.

In the following pages the several tissues will be considered in the order above outlined. In connection with them, certain *organs* may be examined. An organ is a more or less independent portion of the body, having its own blood, lymphatic and nerve supply, and connective tissue framework, together with its characteristic essential cells. Thus an organ should consist of several tissues. The pancreas or lungs are obviously organs. An individual muscle or a particular bone has a connective tissue framework or covering, blood vessels and nerves, besides its essential substance. Thus it is an organ. Even a blood vessel of ordinary size comes within the definition. The organs which are of wide occurrence like the bones, muscles, tendons, nerves and vessels, may be described with their essential tissues. The more complex organs are reserved for the later section entitled "Special Histology."

Before presenting in summary form the derivatives of the germ layers it should be noted that the ectoderm becomes continuous with the ento-

derm at the mouth, anus, and urogenital opening. The line of separation is not that of transition from skin to mucous membrane, but is indicated by the transient membranes (the oral and anal plates) found in young embryos. Nothing in the adult remains to show where the layers join.

ORIGIN OF THE TISSUES FROM THE GERM LAYERS.

The **ectoderm** produces:

1. **EPITHELIUM** of the following organs:—the skin, including its glands, hair and nails; the cornea and the lens; the external and internal ear; the nasal and oral cavities, including the salivary glands, the enamel of the teeth and anterior lobe of the hypophysis; the anus; the cavernous and membranous parts of the male urethra; together with that epithelium of the chorion which is toward the uterus and of the amnion which is toward the fetus.
2. **NERVE TISSUE** forming the entire nervous system, central, peripheral and sympathetic.
3. **MUSCLE TISSUE**, rarely, as of the sweat glands, and perhaps also some muscle fibers of the iris.

The **mesoderm** produces:

1. **EPITHELIUM** of the following structures:—the urogenital organs except most of the bladder and the urethra; the pericardium, pleurae, and peritoneum and the continuation of this layer over the contiguous surfaces of amnion and chorion; the blood and lymphatic vessels; and the joint cavities and bursae.
2. **MUSCLE TISSUE**, striated (voluntary), cardiac, and smooth (involuntary).
3. **MESENCHYMA**, an embryonic tissue, which forms in the adult, connective and adipose tissue, bone (including the teeth except their enamel), cartilage, tendon, and various special cells.
4. **VASCULAR TISSUE**, the cells of the blood and lymph, consequently the essential elements of the lymph glands, red bone marrow and spleen.

The **entoderm** produces:

1. **EPITHELIUM** of the following organs:—the pharynx, including the auditory tube and middle ear, thyroid and thymus glands; the respiratory tract, including larynx, trachea, and lungs; the digestive tract, including the oesophagus, stomach, small and large intestine, rectum, liver, pancreas, and the fetal yolk sac; and part of the urinary organs, namely most of the bladder, the female urethra, and prostatic part of the male urethra.
2. **NOTOCHORDAL TISSUE**, which disappears (?) in the adult.

EPITHELIA.

Epithelium has already been defined as a layer of cells covering an external or an internal surface of the body, having one side therefore free, and the other resting on underlying tissue. Epithelia differ from one another in embryonic origin, in the shape of their cells, in the number of layers of cells of which they are composed, and in the differentiation of these cells. All of these features should be recorded in any complete description of an epithelium, and, except the origin, something of each is to be observed in a single specimen. These four characteristics may be considered in order.)

⊗
4 characteristics

4. Characteristics :
1. Origin
 2. Shape
 3. No. of layers
 4. Differentiation
- EPITHELIA.

27

ORIGIN.

Epithelia arise from all three of the germ layers as described in the section on Histogenesis. The terms which may be applied to adult epithelia indicating their origin are *ectodermal*, *entodermal*, *mesodermal*, *mesothelial*, and *mesenchymal*. *Mesothelium* is a term applied sometimes to all mesodermal epithelia except the mesenchymal. There is a tendency, however, which seems desirable, to limit its application in the adult to the pericardial, pleural, and peritoneal epithelia. *Endothelium* is from the "*angioblast*" and lines the heart, the blood vessels and the lymphatic vessels only. The loose but rather common application of this name to mesothelium and mesenchymal epithelium is much to be regretted. *Mesenchymal* [or false] *epithelia* are formed by flattened mesenchymal cells, developing relatively late in embryonic life. They line the bursae, tendon sheaths, joint cavities, the chambers of the eye, and the scalae tympani and vestibuli of the ear. The table on page 26 indicates to which germ layer the epithelia belong.

SHAPES OF EPITHELIAL CELLS.

Epithelial cells may be grouped, according to their shape, in three classes, *flat*, *cuboidal*, and *columnar*. These names apply to the appearance

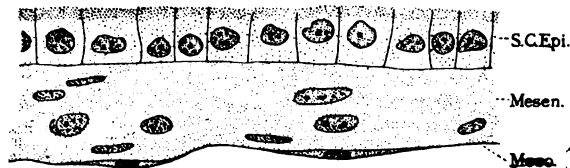

FIG. 24.—AMNION OF PIG. (A FETAL MEMBRANE COVERING THE EMBRYO.)
S. C. Epi., Simple cuboidal epithelium; Mesen., a mesenchymal tissue; Meso., mesothelium, a simple flat epithelium.

of the cells when cut in a plane perpendicular to the free surface. On surface view all three kinds are usually polygonal and often six sided. If the epithelium consists of but a single layer of cells it is called *simple*. Fig. 24 shows along its upper surface a *simple cuboidal epithelium*. The sections of its cells are approximately square. On the lower surface is a *simple flat epithelium*, which, being an extension of the layer lining the coelom, is a mesothelium. A surface view of mesothelial cells on a smaller scale is shown in Fig. 25, A. Endothelium, Fig. 25, B, is quite like mesothelium in appearance; its cells, however, are usually more elongated, parallel with the course of the vessel which they line. It is a simple epithelium, so flat that the thickest part of its cell is that which accommodates

the nucleus. In Fig. 26 there is both a surface view and a section of *simple columnar epithelium*. Often columnar cells are nearly cuboidal and are described as low columnar. Gradations between all the types described are to be expected. (The following synonyms are in common

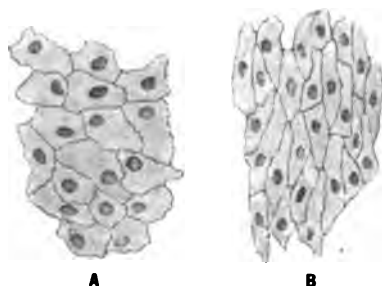

FIG. 25.

A, Surface view of mesothelium from the mesentery; B, surface view of endothelium from an artery.

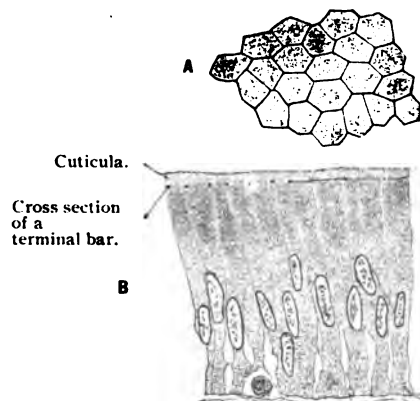

FIG. 26.—SIMPLE COLUMNAR EPITHELIUM FROM THE INTESTINAL VILLUS OF MAN.

A, Surface view; B, vertical section. The prominent cell outlines in A are due to *terminal bars*, shown in cross section at the left of B, and in the view at the right.

use:—cylindrical for columnar; pavement for cuboidal or flat; and squamous, meaning scale-like, for flat.)

NUMBER OF LAYERS.

A simple epithelium may be so arranged that it appears to consist of several layers (Fig. 27). All of the cells start from the connective tissue



FIG. 27.—DIAGRAM OF PSEUDO-STRATIFIED EPITHELIUM.

FIG. 28.—STRATIFIED EPITHELIUM FROM THE HUMAN LARYNX. $\times 240$.

1, Columnar cells; 2, polygonal cells; 3, flat (squamous) cells.

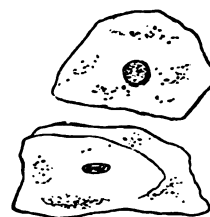

FIG. 29.—DETACHED SQUAMOUS CELLS FROM THE MOUTH.

below, but may fail to reach the free surface. Their nuclei are at different levels. Such *pseudo-stratified epithelium* is found in parts of the respira-

tory and genital tracts. A *stratified epithelium* is one which actually consists of several layers of cells (Fig. 28). In descriptions of stratified epithelia the number of layers should be recorded, especially if few. We may say that it is 2-layered, 4-6-layered, or many layered, as the case may be. The shapes of the cells in the basal, middle, and superficial strata should be noted. The cells are formed in the basal layer, and as they are pushed outward they become changed in shape and character. The superficial cells, for which the entire stratified epithelium is often named, may be columnar, cuboidal, or flat. The flat ones are called *squamous*, especially when they have become detached and are found in urine or saliva (Fig. 29). (Transitional epithelium is an undesirable name for that form of stratified epithelium found in the bladder, ureter, and pelvis of the kidney. It will be described in connection with those organs.)

PERIPHERAL DIFFERENTIATION.

The differentiation of epithelial cells is chiefly along three lines,—first, the transformation of entire cells into cornified masses as in the outer cells of the skin, in the nails, and hair; second, the development of various structures around the borders of the cells, particularly along the free surface; and third, the elaboration of secretion within the protoplasm. The last two forms will be considered in detail.

Cell walls in young epithelia are generally lacking. In the early embryonic skin and in its basal layers in the adult, they are often absent, so that the cells are in very close contact. Later they become separated from one another by "cement substance," probably fluid. This is true of mesothelial and endothelial cells also. Since silver nitrate is precipitated by the intercellular substance, their cell boundaries become very distinct after treatment with this reagent. Lymph corpuscles and leucocytes may pass out from thin-walled blood vessels, between the endothelial cells, into the mesenchymal spaces. They may enter the intercellular substance between the columnar cells of the intestinal epithelium. Here they are prevented from reaching the free surface by *terminal bars*. The diagram, Fig. 30, illustrates

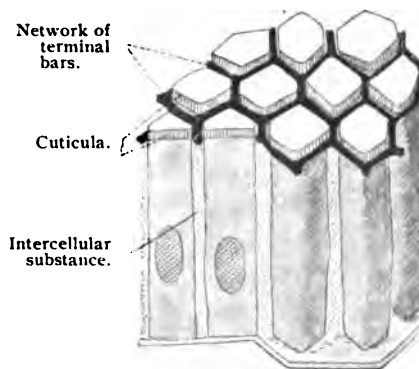

FIG. 30.—DIAGRAM OF THE NETWORK OF TERMINAL BARS.

The two cells on the left are divided lengthwise into halves; the two on the right are drawn as complete cylinders or prisms.

1. Terminal bars-
2. Intercellular bridges
3. Basement membrane
4. Cuticle
5. Cells

1. Intercellular substance

how these bars encircle each cell near its top, binding it to the adjoining cells. The bars are regarded as a form of cement substance. In sections of the intestine, Fig. 26, or of the epididymis, Fig. 33, b, they may be seen with ordinary high power lenses. Occasionally, as in the deeper layers of the skin, the spaces between the cells are crossed by delicate protoplasmic bridges, so that the cells have a spiny appearance (Fig. 31). Fine fibrils may pass from cell to cell through these bridges which are themselves so slender as scarcely to be defined without oil immersion objectives. The spaces are smaller and the bridges shorter in simple than in stratified epithelium. Therefore the spaces have been regarded as canals to convey nutriment to the outer cells. Nutriment comes to epithelia through blood vessels in the tissue just beneath them. (Except possibly in the bladder and renal pelvis the vessels do not enter an epithelium, nor are lymphatic vessels found within it.) (Whatever nutriment the outer cells receive must come through the cells below or through the intercellular spaces.)

FIG. 31.—INTERCELLULAR BRIDGES, AS SEEN IN VERTICAL SECTIONS OF THE GERMINATIVE LAYER OF THE EPIDERMIS.

Intercellular spaces have been said to arise through coalescence of vacuoles in the exoplasm. The fact that the spinous cells, with intercellular substance between them, present a form intermediate between ordinary epithelium and mesenchyma has been emphasized. The basal cells of an epithelium sometimes seem to send out processes which connect with the underlying mesenchymal cells. In glands especially, a thin, well-defined membrane is often found just under the epithelium, and it is called a basement membrane (membrana propria). It is usually homogeneous and without nuclei, often being of elastic substance. Some basement membranes are held to be formed by the basal processes of epithelial cells, but generally they are considered of mesenchymal derivation.

(Along their free surface, epithelial cells often have a thick wall called a cuticular border (top plate, or if very thick, a crusta). Under high magnification some cuticular borders appear perpendicularly striated and consist of protoplasmic processes or pseudopodia, which may be sent out or retracted, thus causing the border to vary in width. This has been observed in the human large intestine, and in the efferent ducts of the testis of a mouse, Fig. 32, a and b. Longer processes which are vibratile but not retractile are known as cilia. They cover the free surfaces of many epithelia either simple or stratified. In the living condition the motion of cilia may be observed in certain unicellular animals, along the gills of fresh water clams or in pieces of oral epithelium from a frog. The stroke

of cilia is effective in one direction only, so that mucus or solid particles may be swept by their action across the surface of the epithelium, for example from the trachea to the mouth. In the lower animals the stroke may be reversed under certain conditions. Ordinarily the student can merely detect the presence or absence of cilia in a given specimen. Under favorable conditions investigators have observed that each cilium is connected with a granule or pair of granules, the *basal body*, near the upper surface of the cell, and several agree that these arise by division of the centrosome. In Fig. 32, a, the cell contains a single diplosome (centrosome) in characteristic position; b has four diplosomes; and c is ciliated with basal bodies similar to diplosomes. Apparently no ciliated cell has been observed in mitosis. Fig. 33, a, is a diagram to show that cilia may extend through the top plate into the protoplasm, and obscure modifications of the upper part of the protoplasm may sometimes be seen with ordinary magnification. The row of diplosomes may appear to form a single or double transverse line.

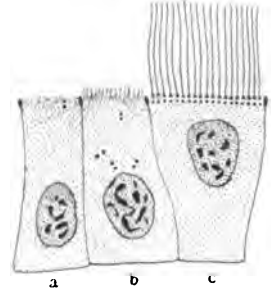

FIG. 32.—CELLS OF THE EFFERENT DUCTS OF THE TESTIS OF A MOUSE. (After Fuchs.) To show terminal bars; cuticular border (in b); diplosomes; and cilia (in c).

The cells known as spermatozoa are each provided with a single, very long, motile process, such as is called a *flagellum*. It develops in relation to the centrosome, as will be described in connection with the testis. Some so-called cilia are non-motile prolongations of the filar mass of the protoplasm, and seem to be concerned with the discharge of secretion. They have no basal bodies and lack the distinctness of true cilia, generally appearing in conical clumps like the hairs of a wet paint brush. Such cilia are found in the epididymis (Fig. 33, b). In certain of the kidney cells there are short, thick, non-motile processes, described sometimes as rudimentary cilia, sometimes as a cuticula, and known as the "brush border." The cells which line the central canal of the nervous system develop processes which are not true cilia. Finally, in what is called *neuro-epithelium*, as in the taste buds, the epithelial cells have one or more slender processes apparently designed to receive stimuli, and the function of the

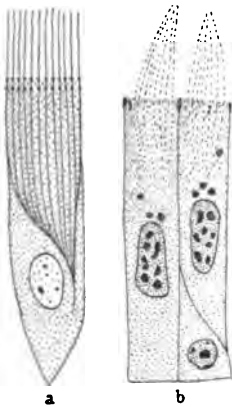

FIG. 33.

a, Diagram of a ciliated cell (after Prenant), showing vibratile cilia; b, cells of the human epididymis (after Fuchs), showing non-motile cilia.

processes which are not true cilia. Finally, in what is called *neuro-epithelium*, as in the taste buds, the epithelial cells have one or more slender processes apparently designed to receive stimuli, and the function of the

neuroepithelial cell is to transmit this stimulus to the nerve fibers which branch around its lower part.

PROCESSES OF SECRETION.

Many cells can elaborate and discharge certain substances which do not become parts of the tissue. Such cells are called gland cells and their products are either used in the body (secretions) or, being of no value, they are removed (excretions). The processes of elaboration and discharge of either secretion or excretion may often be recognized by changes in the form and contents of the cell, indicating that it is empty or full of secretion, as the case may be. A gland cell which is full of elaborated secretion is called "active," and one in which the secretion is not apparent, though it may be in process of formation, is called "resting." The appearances of secretion differ in two types of gland cells, the *serous*, which produce a watery secretion like that of the parotid salivary gland, and the

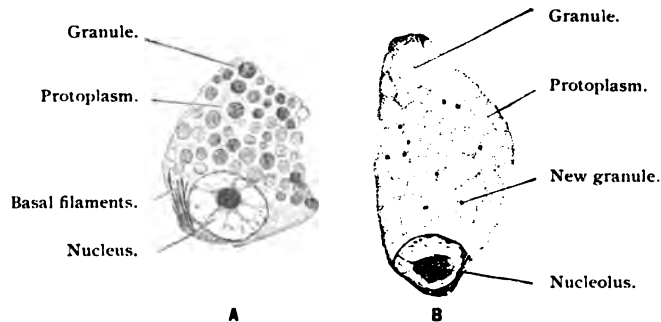

FIG. 34.—TWO SEROUS GLAND-CELLS FROM THE SUBMAXILLARY GLAND OF A GUINEA-PIG. $\times 1260$.
In cell B the granules have passed into the unstainable state; new stainable granules are beginning to develop in the protoplasm.

mucous, which form a thick secretion such as occurs in the nose and throat.

The nucleus of empty gland cells often has a fine chromatin network together with distinct nuclear granules. The granules are lacking when the cell is full of secretion and the chromatin takes the form of coarse fragments. Doubtless the granules pass from the nucleus into the protoplasm, but whether they become true secretion granules is uncertain, since similar phenomena have been observed in nerve cells.

The protoplasm of serous gland cells at the beginning of secretion exhibits distinct granules, coarser than microsomes, staining intensely with certain dyes (Fig 34, A). The granules enlarge, lose their staining capacity, and are transformed into drops of secretion with which the cell becomes charged. As a whole, the cell is larger and clearer than before.

1. In the center
2. Secretory granules
3. Nucleus

The fluid secretion and sometimes the granules are discharged from the free surface.

Such cells are striking examples of the polarity of cells, by which is meant a differentiation of protoplasm along the axis of the cell. The basal portion receives the nutriment to be made into secretion. It often exhibits striations, rods, or

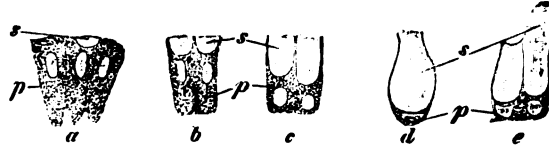

FIG. 35.—EPITHELIAL CELLS SECRETING MUCUS.
From a section of the mucous membrane of the stomach of man. $\times 560$.
p, Protoplasm; s, secretion; a, two empty cells; the cell between them shows beginning mucoïd metamorphosis; c, the cell on the right is discharging its contents; the granular protoplasm has increased and the nucleus has become round again.

filaments known as *ergastoplasm* (Fig. 34, A). The distal portion which contains the elaborated product is obviously of a different nature. Very many kinds of cells give evidence of polarity. The nuclear constituents also may be arranged in relation to this same axis or to another, but nuclear polarity which is manifest during mitosis may be disguised or lost at other times.

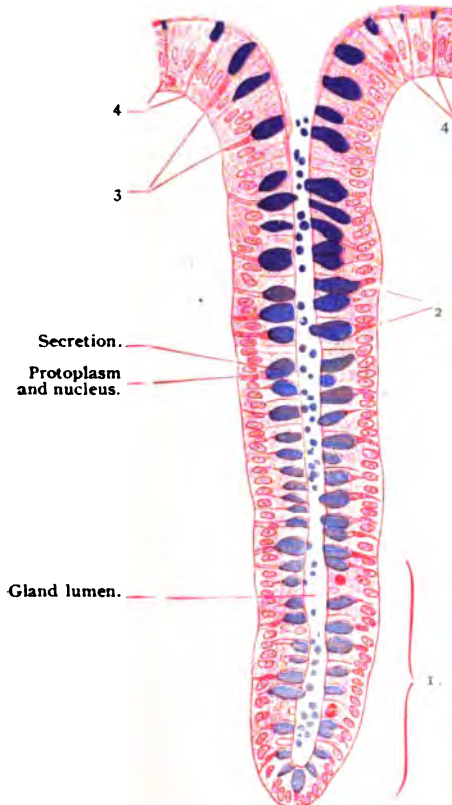

FIG. 36.—INTESTINAL GLAND FROM A SECTION OF THE LARGE INTESTINE OF MAN. $\times 165$.

The secretion formed in the goblet-cells is colored blue. In zone 1 the goblet-cells show the beginning of secretion; that expulsion has begun is evident from the presence of drops of secretion in the lumen of the gland. 2, Goblet-cells with much secretion. 3, Goblet-cells containing less secretion. 4, Dying goblet-cells, some of which still contain remnants of secretion.

In mucous cells as in serous, ^{mucous cells} secretion begins with granule formation. The granules soon change into clear masses of mucus, which accumulate toward the free surface and are more or less sharply separated from the unchanged protoplasm beneath. The mucus is, however, penetrated by strands of protoplasm which contain the centrosome. As elaboration of mucus continues the nucleus is crowded to the base of the cell, and may become round or flattened (Fig. 35). Then the secretion is gradually discharged, apparently with the rupture of the top plate. If the cell is not destroyed the nucleus returns to its

central position and the protoplasm refills the cell now greatly reduced in size. Most gland cells are not destroyed by the discharge of secretion, but may repeat the process several times. In the sebaceous glands, however, cells and secretion are cast off together, and many of the mucus-producing *goblet cells*, such as have just been described, are thought to perish after once filling with secretion. In the large intestine, goblet cells are formed near the bottom of tubular depressions in a simple columnar epithelium, Fig. 36. By the addition of new cells below them, they are pushed toward the outlet of the tube where the oldest cells are found. Mucus is discharged while its formation continues. For a time the secretion develops faster than it is discharged, so that it accumulates within the cell (Fig. 36, 2), but later, as elimination exceeds production, the cell becomes emptied and dies (Fig. 36, 4). In stratified epithelium, mucus may be formed in the deeper cells, but it cannot be discharged until these have reached the surface.

THE DESCRIPTION OF AN EPITHELIUM.

In describing an epithelium the student should record its origin if it is remembered, and should note from observation, first, the number of layers (whether the epithelium is simple or stratified; in the latter case, the number of strata); second, the shapes of the cells (columnar, cuboidal, or flat, and in a stratified epithelium the layers, basal or superficial, in which such shapes occur); finally, the special structures should be sought, including basement membranes, intercellular bridges, terminal bars, striated, brush, or ciliated borders, and forms of secretion within the protoplasm. A detailed description of nucleus and protoplasm should be given of such epithelial cells as are of special importance.

THE NATURE AND CLASSIFICATION OF GLANDS.

A preliminary description of glands may be inserted at this point, since glands in the strictest sense are groups of such secreting epithelial cells as have just been described. Two other classes of structures are called glands, however. In one of these, cells instead of secretions are formed and set free. Cell-producing glands are called specifically cytogenic glands. These include, first, the ovary and testis which produce sexual cells; and, second, the lymph glands, haemolymph glands, spleen, and red bone marrow, all of which produce blood corpuscles. Tissue similar to that of the lymph glands when found in a diffuse form is not called glandular, but merely lymphoid tissue. The term gland, as here employed, suggests a well-defined, macroscopic mass of cell-producing tissue, epithelial in the sexual glands, and non-epithelial in the lymphoid group.

Besides the cytogenic glands, there are epithelioid glands consisting of clumps or cords of cells resembling epithelium, yet having no free surface. These masses of cells, which may be detached from an epithelium or formed from mesenchyma, are generally penetrated by blood or lymphatic vessels into which their secretions are discharged. Secretions eliminated in this manner are called internal secretions. The epithelioid glands can produce only internal secretions. The suprarenal gland is a large example of this class.

Epithelial glands are such as consist of true epithelium, discharging their secretions from its free surface. Most glands are of this nature. In simplest form they are merely the occasional mucous or other secreting cells found scattered over an epithelium. These are sometimes called unicellular glands. Others are simple tubular or saccular depressions in the epithelium, lined with secreting cells as shown in Fig. 36. Glands of this description, perhaps coiled at their lower end, or having a few branches, or consisting of a cluster of saccular secreting spaces, often occur in large numbers as parts of some organ. Thus they are found in the intestine, the uterus, and the skin, where they are named intestinal glands, uterine glands, sebaceous and sweat glands respectively, each kind having its special characteristics. They are named as classes and not as individuals, and have been grouped as the simple glands. On the other hand, there are epithelial glands which occur singly or in circumscribed groups, having their own connective tissue capsule, blood, nerve, and lymph supply. Such forms are considered as separate organs, for example, the liver, pancreas, mammary gland, and prostate, and for this group the name compound glands has been introduced.

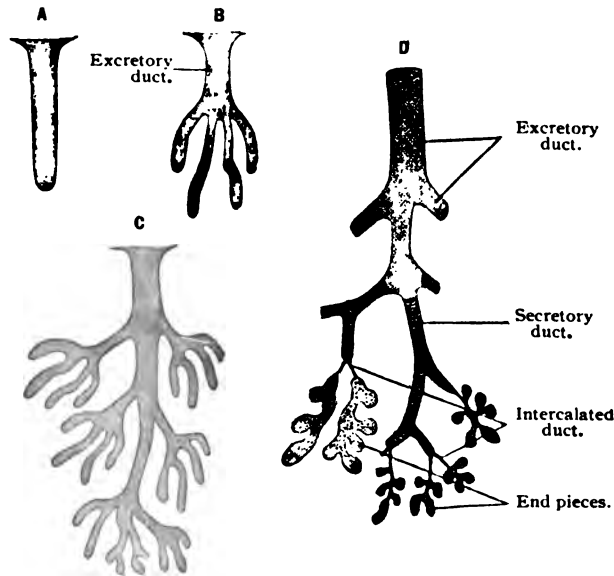

FIG. 37.—DIAGRAM OF THE DEVELOPMENT OF A COMPOUND GLAND. The arrangement of ducts in D is that of the human submaxillary gland.

These glands develop in the embryo generally as a solid downgrowth

of the epithelium. (This divides by branching, and subdivides as shown in the diagram, Fig. 37, A, B, and C. A cavity appears in the cord of cells which then become clearly epithelial. Simple glands, as in the intestine, may remain in the stage A, and be lined throughout with secreting cells; in glands of greater size and complexity only the terminal portions contain the essential secreting cells. The trunk and its main branches serve to convey the products of the "end pieces" to the surface, and constitute the *ducts*. Stage B is permanent in such simple glands as those of the stomach, in which a short duct without branches is formed by the union of a few tubular end pieces. The compound glands generally have branching ducts as in C and D.)

The secreting portions of the gland may be tubular, spheroidal, or of some intermediate shape. A round termination is called either an

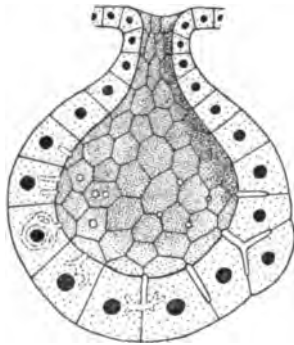

FIG. 38.—DIAGRAM OF A SIMPLE ALVEOLAR GLAND, SHOWING INTERCELLULAR SECRETORY CAPILLARIES OR CANALS ON THE RIGHT, AND INTRACELLULAR CANALS ON THE LEFT.

acinus (Latin, a grape) or an *alveolus* (Latin, a small rounded vessel). The intermediate forms are called *alveolo-tubular* [tubulo-acinar, etc.]. The cavity of these parts is called the *lumen* of the gland, and is directly continuous with the cavity of the ducts. The secretion may pass from the cells directly into the gland lumen, or it may enter extensions of the lumen found either between the cells or actually within their protoplasm. These are the *intercellular* and *intracellular secretory capillaries* respectively. They may be branched or anastomosing,—that is, forming networks by the union of their branches.

The intracellular capillaries have less distinct walls than the others, and are considered transient formations related to vacuoles. The diagram, Fig. 38, represents one half of a simple alveolar gland with intercellular secretory capillaries on the right, and intracellular ones on the left. Both kinds are found in the sweat glands, the liver, and the gastric glands. Intercellular capillaries only are found in the serous glands of the tongue and in the serous portions of the salivary glands, also in the bulbo-urethral, pyloric and lachrymal glands. Secretory capillaries are apparently absent from mucous, duodenal, intestinal, uterine and thyroid glands, and from the kidney and hypophysis.

Having reached the gland lumen, the secretion may pass into a narrow duct lined with simple cuboidal or flat epithelium, the *intercalated duct* of Fig. 37, D. The transition from this to the larger duct, lined perhaps with columnar epithelium, is not as abrupt as in the diagram. In certain

glands the cells here show basal striations, due to rows of granules, which indicate that this portion of the ducts produces a secretion. The terminal part of the ducts of a large gland may be formed of stratified epithelium, perhaps containing mucous cells. The ducts of the liver produce a considerable quantity of mucus, and the bronchi, which from their development and form may be considered the ducts of the lungs, also contain scattered mucous cells and small secondary mucous glands. Important secretions are elaborated by the efferent and some other ducts of the testis. In the kidney there is no terminal secreting portion as in most glands. The duct-like tubules serve rather to transfer selected materials from the blood to the lumen than to form new substances. This is more obviously true of the alveoli of the lung which merely transmit oxygen and other substances through inert modified cells. Morphologically, that is, in their form and development, both the kidneys and the lungs are glands,

Duct's
secret

All epithelial glands arise as outgrowths from an epithelium, as has been described. A few, by the obliteration of their ducts, become separated from their place of origin. This occurs in some small glands associated with the brain and in the thyroid gland. The closed end pieces of the thyroid become filled with a secretion that cannot escape. Derived from or in addition to this, there is an internal secretion which is taken up by the vessels adjacent to the basal surfaces of the cells.

For completely closed epithelial sacs, such as occur in the thyroid gland and in the ovary, the term *follicle* is used (Latin, *folliculus*, "a little bag"). If such closed spaces are pathological or degenerative, they are called *cysts*. Small round *solid* masses of lymphoid tissue, occurring singly or as parts of lymph glands, are called *nodules* (Latin, *nodulus*, "a little knot"). Very often and improperly lymph nodules are called follicles.



In examining sections of glands the student should observe to what class they belong, and should record in case of epithelial glands whether they are unbranched or branched, together with the shape of the end pieces. It is often difficult to determine this shape without resort to reconstructions from a series of sections. The various appearances of the ducts should be studied with the idea of picturing the gland as a whole.

XXX

As a summary of the preceding paragraphs the following tabular classification of glands may be presented:

I. *Epithelial glands, with persistent ducts, producing external secretions.*

1. Unicellular glands.

(2) Simple glands.

a. Ectodermal, e. g., sweat and sebaceous glands.

- b. Mesodermal, *e. g.*, uterine glands.
- c. Entodermal, *e. g.*, gastric and intestinal glands.
- ③ Compound glands.
 - a. Ectodermal, *e. g.*, mammary and lachrymal glands.
 - b. Mesodermal, *e. g.*, epididymis and kidney.
 - c. Entodermal, *e. g.*, pancreas and liver.
- II. *Epithelial glands, with obliterated ducts, producing internal secretion.*
 - a. Ectodermal, pineal body; both lobes of the hypophysis.
 - b. Entodermal, thyroid gland.
- III. *Epithelioid glands, never having duct or lumen, producing internal secretions only.*
 - a. Ectodermal (through their relation to the sympathetic nerves), glomus caroticum; glomus coccygeum; and medulla of the suprarenal gland.
 - b. Mesodermal, cortex of suprarenal gland; interstitial cells of the testis; corpus luteum.
 - c. Entodermal, islands of the pancreas; epithelioid bodies in relation with the thyroid gland; thymus in its early stages.
- IV. *Cytogenic glands, producing cells.*
 - a. Mesodermal, epithelial,—the ovary and testis.
 - b. Mesodermal, mesenchymal,—the lymph glands, haemolymph glands, spleen, red bone marrow, and many smaller structures.

THE MESENCHYMAL TISSUES.

In an early stage the embryo is composed of two tissues, epithelium and mesenchyma. *Mesenchyma* has already been defined as a *non-epithelial portion of the mesoderm composed of branching cells. Their protoplasmic processes anastomose, forming a continuous network of protoplasm,—a syncytium, in the meshes of which is a homogeneous intercellular substance or matrix* (Fig. 22, page 23). Those derivatives of mesenchyma which diverge greatly from this embryonic type will be reserved for later consideration. Such are the vascular systems, smooth muscle and certain epithelioid cells. *Reticular tissue, mucous tissue, connective tissue, tendon, cartilage and bone*, sometimes grouped as the supporting tissues, may now be considered in turn. They are all mesenchymal tissues which have undergone transformations both of their cells and of the intercellular substance.

RETICULAR TISSUE.

Reticular tissue is that form of adult tissue which most closely resembles mesenchyma. It is a network of cells with a fluid intercellular

substance. (The protoplasmic processes, however, have been transformed into stiff slender fibrils containing a substance known chemically as *reticulin*.) Whereas ordinary connective tissue may be made to yield *gelatin*, reticular tissue gives both gelatin and reticulin. Since connective and reticular tissues occur so closely associated that it would be difficult to obtain pure specimens of the latter, the gelatin has been ascribed to a mixture with connective tissue elements. On the other hand, it has been asserted that reticulin is merely a variety of gelatin due to the method of analysis. (Reticular fibers, by their greater resistance to pancreatic digestion and by dissolving in dilute acid, differ from the elastic elements of connective tissue.) They are said to be more resistant to acids or alkalis than the fibrillar part of connective tissue. Such a distinction is hard to establish, especially since some reticular tissues are more resistant than others. (Chemically, therefore, the validity of reticulin is questionable.) Histologically reticular tissue is quite clearly defined by the abundance and fluidity of its matrix. Small round cells, the lymphocytes, which may be scattered through ordinary connective tissue, are always abundant in the meshes of reticular tissue. They are so numerous and closely packed that the delicate reticular fibers are mostly hidden, and can be studied to advantage only after the loose cells have been disengaged from their meshes. This may be accomplished by shaking or brushing the sections, or by artificially digesting the specimen (which destroys the reticular cells along with the others, but leaves the fibers) or by the method of Prof. Mall, used in obtaining Fig. 39. A piece of fresh spleen was distended by injecting gelatin into its substance; then frozen and sectioned. The sections were put in warm water which dissolved out the gelatin, carrying the loose cells with it, and leaving areas of clear reticular tissue. (In ordinary sections the student will recognize reticular tissue by the cells in its meshes, but some of its nuclei and fibers can always be detected upon close examination. It may contain cells other than lymphocytes, for it forms the framework not only of lymph glands, but of red bone marrow and the spleen. A layer of reticular tissue is found under the epithelium of the digestive tract, and it has been reported in many organs.)

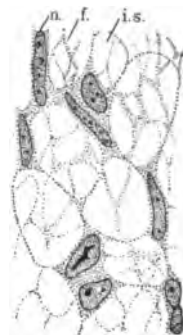

FIG. 39.—RETICULAR TISSUE FROM THE SPLEEN OF THE PIG.
n., Nucleus; f., fiber, of reticulin; i. s., inter-cellular space.

MUCOUS TISSUE.

Mucous tissue forms the substance of the umbilical cord, where it was formerly called Wharton's jelly. There it occurs as a gelatinous

tissue of pearly luster, containing neither capillary nor lymphatic vessels, nor nerves. In the umbilical cords of young embryos it closely resembles mesenchyma. At birth its cells, which retain their protoplasmic connections with one another, appear fusiform (spindle-shaped) or triangular rather than stellate. The intercellular substance consists of fibrils in irregular bundles, embedded in a matrix containing mucus. It has long been debated whether these fibrils originate in the matrix directly, by a sort of precipitation or coagulation, or develop in the outer protoplasm (exoplasm) from which they later become separated. The tendency is toward the latter interpretation. In specimens specially stained, Fig. 40, the protoplasm may present a sharp fibril-like border staining differently from the intercellular fibrils. Chemical changes in the fibrils may occur after they have left the cells. Elastic fibers, to be described under connective

tissue, are not found in the mucous tissue of the umbilical cord.

The *mucins* are a group of compound proteid bodies containing a carbohydrate complex in their molecule and therefore known as glycoproteids. There are many varieties, the mucus of gland cells and of the mucous tissue just described both containing true mucins. Related substances, called *mucoids*, have been obtained from tendon, cartilage and bone. The development of mucus by connective tissue cells does not produce anything corresponding with goblet cells. It is only

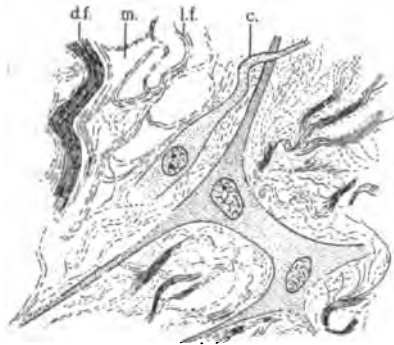

FIG. 40.—MUCOUS TISSUE FROM THE HUMAN UMBILICAL CORD, AT BIRTH. Mallory's connective tissue stain.

d. f., Dense bundle of fibrils; m., mucus-containing intercellular substance; l. f., loose fibrils; c., cell with fibril-like border.

in connection with other sorts of secretion that connective tissue cells are said to elaborate granules which are converted into vacuoles.

All embryonic connective tissues are thought to contain mucus, and a variety of tumor (myxoma) is of this type. The peculiar connective tissue of the cornea, to be described in connection with the eye, contains no elastic fibers and is rich in mucin; nevertheless its structure is very different from that of the substance of the umbilical cord, to which the name "mucous tissue" is particularly applicable.

CONNECTIVE TISSUE.

Connective tissue is that derivative of mesenchyma which consists of cells either connected with one another or disconnected, and of intercellular spaces largely occupied by fibers of two sorts, *white* and *elastic fibers*

respectively. In the dense forms of connective tissue the fiber-bundles tend to be parallel and are closely packed. In loose or *areolar* connective tissue the fibers run in various directions, and among them are cells which have become charged with fat. When these are numerous they constitute *fat tissue* (adipose tissue). Areolar connective tissue ordinarily contains fat cells. In every specimen of connective tissue three features should be examined: the *fibers*, the *cells*, and the remains of the *intercellular substance*.

Fibers. If a small piece of fresh connective tissue, such as envelops the muscles of a guinea pig, be pulled apart on a slide and examined in water, it will exhibit the structures shown in Fig. 41. Most of the specimen may be obscure, but in such parts as were properly spread out the *white fibers* can be seen as pale, wavy bands, without sharp borders. They are faintly striated longitudinally, due to the fact that they are bundles of minute fibrils bound together by a small amount of cement substance. The addition of picric acid causes them to separate into their constituent elements. The white fibers divide, as shown in the figure, by the separation of the fibrils into smaller groups; the fibrils themselves do not branch. If dilute acetic acid is put upon the specimen, these fibers swell,

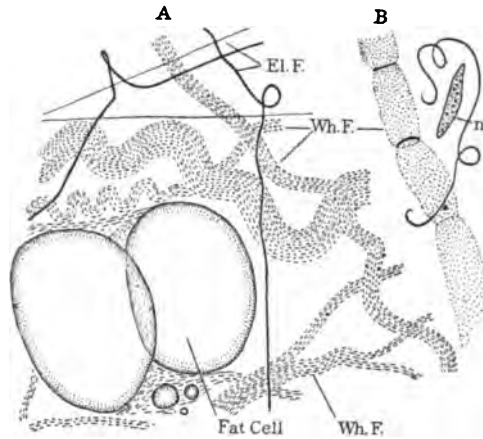

FIG. 41.—FRESH CONNECTIVE TISSUE FROM AROUND THE SHOULDER MUSCLES OF A GUINEA PIG.

A, Before and B, after adding dilute acetic acid. El. F., Elastic fiber; Wh. F., white fiber; n., nucleus of connective tissue cell.

as shown in Fig. 41, B, often presenting a series of constrictions ascribed to the remains of encircling cells, to rings of elastic fiber, or to remnants of a sheath which enveloped the bundle. Ultimately the white fibers disappear in acids or in alkalis. Chemically they are said to consist of *collagen*, an albuminoid body which on boiling yields *gelatin* (glutin, the source of glue). The white fibers are supposed to arise in the exoplasm. Those seen in mucous tissue were of this variety.

Elastic fibers are probably always present in connective tissue, though varying greatly in their abundance. They are said to develop later than the white fibers and are absent from corneal tissue, mucous tissue, and generally, though not always, from reticular tissue. In Fig. 41 they are seen as sharply defined, straight or stiffly bent, homogeneous structures

which are highly refractive,—that is, they so reflect light as to change from bright to very dark objects on varying the focus. They may be extremely fine, or quite broad, but the latter are not divisible into smaller elements or fibrils. Seen in specimens which have

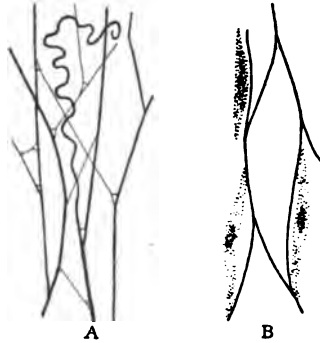

FIG. 42.

A, Elastic fibers of the subcutaneous areolar tissue of a rabbit. (After Schäfer.) B, Cells in relation with elastic fibers, after treatment with acetic acid. Subcutaneous tissue of a fetal pig. (After Mall.)

not been torn apart, the elastic fibers form a network, Fig. 42, A, and the smooth manner in which they fuse at its angles is characteristic. When the net is broken the fibers retract in irregular spirals. The elastic fibers are thought to be of exoplasmic origin, as is suggested by Fig. 42, B. Elastic substance may appear within the cell as filaments, or as granules which later fuse. In some cases the fibers forming the elastic net are wider than its apertures, as shown in the lower part of Fig. 43, A. Here they constitute a perforated elastic plate, called a *fenestrated membrane*, and such occur in many blood vessels. B and C of the same figure present elastic elements from the *ligamentum nuchae*, a structure containing relatively little white

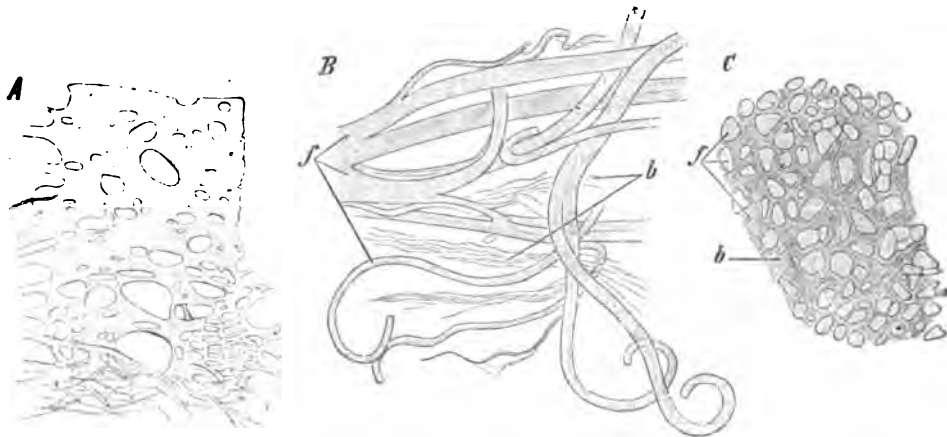

FIG. 43.—ELASTIC FIBERS.

A, Network of thick fibers below, passing into a fenestrated membrane above. (From the endocardium of man.) B, Thick elastic fibers, f, from the ligamentum nuchae of the ox; b, white fibers. C, Cross section of the ligamentum nuchae, lettered as in B.

fiber, and hence used for the chemical analysis of elastic fiber. The stylo-hyoid ligament and the *ligamenta flava* are also elastic ligaments.

Elastic fibers are not destroyed by dilute acids (Fig. 41, B) or alkalis. They consist of *elastin*, an albuminoid body which does not yield gelatin

on boiling. Because of the difference in chemical composition, elastic fibers may be stained with dyes which fail to color white fibers: thus resorcin-fuchsin stains them dark purple, but scarcely affects the white fibers; on the other hand, Mallory's connective tissue stain makes the white fibers deep blue, the elastic elements remaining colorless or pale pink. These special stains are of the greatest importance in studying connective tissue. In ordinary specimens white fibers appear blended in masses and the small elastic fibers are invisible. There may be other sorts of fibers than the white and elastic, such as the *fibroglia* of Prof. Mallory, but these are still very little understood.

Cells. Usually the cells of connective tissue are conspicuous only through their flattened nuclei, which are broadly elliptical on surface view, and rod shaped when seen on edge. The protoplasm forms a wide, thin layer, and since it is closely applied to the fiber bundles which it may encircle, and ordinarily stains like them, very often it can scarcely be distinguished. As a whole, the cells are irregularly polygonal, flattened, and bent to conform with the fibers. In some lamellar tissues these flat cells are in contact with one another along their edges, thus simulating an epithelium. In loose connective tissue they may be widely separated. They possess processes which may or may not unite with those from other cells, and in their protoplasmic bodies there are often a few small fat droplets.

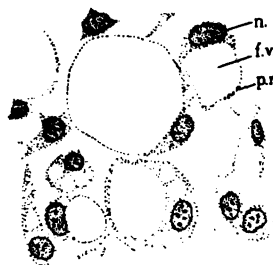

FIG. 44.—DEVELOPING SUBCUTANEOUS FAT CELLS. HUMAN FETUS OF FIVE MONTHS.
n., Nucleus; f. v., fat vacuole; p. r., protoplasmic rim.

Fat cells, as may be seen in the subcutaneous tissue of a five months' fetus (Fig. 44) arise from mesenchymal cells by the development of vacuoles of fat within their protoplasm. The vacuoles enlarge and coalesce, so that the nucleus is crowded to one side, lying in a rim of unaltered protoplasm. Gradually the protoplasmic processes disappear. The resulting form of cell has often been compared with a "signet ring," referring to its appearance when seen in section. The vacuole of fat further enlarges so that the nucleus is flattened and the protoplasmic layer becomes very thin. In fresh cells it cannot be seen. The entire structure appears as a large refractive drop of oil, Fig. 41, spheroidal if occurring singly, or polyhedral if compressed by adjoining cells. Small fat drops may be scattered through the specimen due to rupture of the cells. In order to study fat in sections it is necessary to employ special reagents. The tissue may be preserved either in osmic acid which blackens the fat, or in a formalin solution and afterwards stained with Sudan III or Sharlach R,

which color the fat droplets red and demonstrate them even when minute. In ordinary sections all the fat has been dissolved by treatment with alcohol, leaving the protoplasmic rims enclosing empty spaces. The spaces, however, correspond in size and shape with the droplets of fat which have

Surface view of fat cells, in the nuclei of which fat droplets are visible.



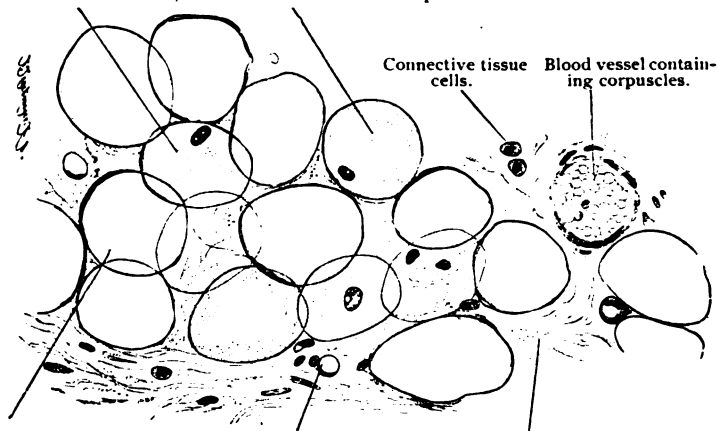

Fat cell and its nucleus in side view. Blood capillary. Connective tissue.

FIG. 45.—FAT TISSUE FROM THE HUMAN SCALP.

been removed. Provided that the cells have not collapsed, they appear as large, round or polygonal structures (Fig. 45). Some are seen in surface view, as if looked down upon, and may show a broadly elliptical nucleus containing perhaps one or two small vacuoles. Most of the cells in thin sections are cut across. The protoplasmic rim, reduced to a line,

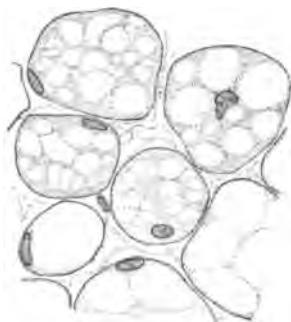

FIG. 46.—FAT CELLS FROM NEAR THE KIDNEY OF A NEW-BORN CHILD.

may be seen to widen and enclose the nucleus, but often no nucleus is found. This is because the fat cells are so large that they may be cut into several slices, only one of which carries with it the nucleus. Filling the spaces between the cells there is more or less connective tissue containing blood vessels. The student should distinguish the nuclei within the fat cells from such connective tissue nuclei as may be closely adjacent to them. In some sections, radiating slender crystals, often ill defined, will be seen within the fat vacuole. These are *fat crystals* [margarin crystals] which formed as the fat cooled and solidified; in the living body fat is fluid.

All fat cells do not contain a single large vacuole. As described by Dr. H. A. Christian there occur both at birth and in the adult such fat

cells as are drawn in Fig. 46. (Their protoplasm contains a number of large vacuoles and the nucleus is sometimes central. Such cells may be found in subcutaneous tissue, but are more often seen in the omentum or around the kidneys. In extreme emaciation the fat cells become flattened and several small vacuoles replace the one large one. These cells are said to produce a mucoid substance appearing both between and in the cells.)

Fat cells develop in the fetus in lobular groups around small blood vessels. They are always found under the skin, behind the eye and in other definite places, so that they have been regarded as secretory *organs*. Like gland cells they take material from the vessels near by, either fat which is stored with but little change, or sugar and probably albuminoid bodies which are transformed into fat by the activities of the cell. The process has been said to begin in or near the nucleus with the formation of granules, which disappear as the vacuoles develop around them. The small vacuoles in the nucleus have been described as containing an alkaline fluid which is not fat, and which is discharged into the protoplasm. They are also described as fat droplets and are observed in cells full of fat rather than in those beginning its formation. Like an internal secretion, fat is taken from the cells into the vessels, though probably not in the form in which it is stored. It should be remembered, however, that most cells take material from the blood and transform it into new substances. They also very generally may effect the body by the products of their activity. Unless the term "gland cell" is to be so extended as to lose its significance, lobules of fat should not be considered glands.

Besides the mesenchymal cells which early become differentiated into fat cells, the cells of adult connective tissue, of cartilage, and the epithelium of the liver all form fat vacuoles which may or may not coalesce. Pathologically fat appears in many kinds of cells, sometimes representing an accumulation of nutrient material which the cells are unable to assimilate, sometimes resulting from the breaking down of the normal combined fats into vacuoles of free fat. (It is customary to speak of such cells as "fatty liver cells," "cartilage cells containing fat," etc., and to restrict the term "fat cell" to those of mesenchymal origin distended with one or a few large vacuoles.)

Pigment cells are cells of mesenchymal type the protoplasm of which contains colored granules. The granules, which are generally unaffected by stains, appear brown or black in sections, and are composed of *melanin* in some of its various forms. The changes of color in the chameleon are largely due to the contraction or extension of the processes of such



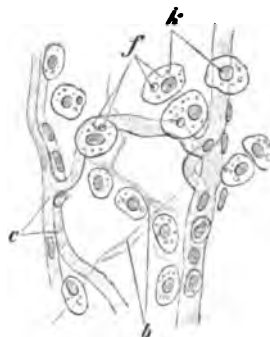

FIG. 47.—FAT CELLS FROM THE AXILLA OF AN EXTREMELY EMACIATED INDIVIDUAL. $\times 240$.

k, Nucleus; f, fat droplets; c, capillary blood vessels; b, connective tissue.

pigment cells. In man this type of cell is of limited occurrence, being found chiefly around the eye (Fig. 48, A). The same sort of pigment may be found in epithelial cells. Thus it appears in the epithelium of that part of the conjunctiva which covers the bulb of the eye in the guinea pig (Fig. 48, B), and as has recently been noted, it occurs there in all human races but the European. The pigment of the skin in the negro races and of the nipple in others is of this sort. It has been discussed whether such pigment arose in epithelial cells or was transferred to them from underlying connective tissue cells, or actually remained in such underlying cells (Fig. 48, C). The retina affords positive evidence that pigment may develop in epithelial cells, and it has even been said that some of these become detached and send out branches. The term "pigment cell" as ordinarily used refers to a branched cell of mesenchymal origin. Others are said to "contain pigment granules," or to be "pigmented epithelial cells." Finally, it should be added that the melanin series of pigments is one of three which give color to the body. The others are the fat pigments, or *lipochromes*, and the blood pigments, or *haemoglobin derivatives*. Cells containing these other pigments are seldom called pigment cells.

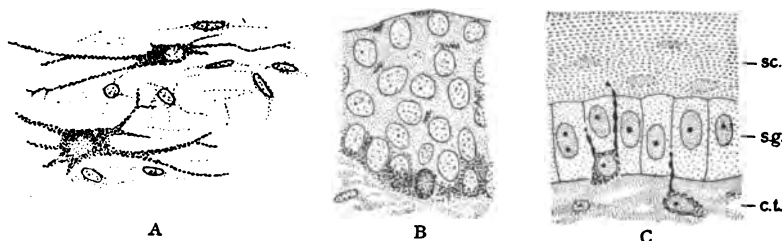

FIG. 48.

A, Two pigment cells from the deep, peripheral part of the cornea of the rabbit. B, Pigmented epithelium from the conjunctiva of the guinea pig. The pigment is chiefly in the basal layer. C, Pigment cells sending processes between the epithelial cells of the skin of an embryo lizard, *Lacerta*. (After Prenant.)

Besides the pigment cells, fat cells, and fiber-producing cells (*fibroblasts*) several other forms occur in the meshes of connective tissue. These are free from one another and are merely lodged in the connective tissue meshes. Some of these cells emigrate from the blood vessels in adult life. Others may be descendants of cells which emigrated from the vessels in the young embryo, or else they may have arisen directly from mesenchyma in the neighborhood of the vessels. A more definite statement concerning them is not justified. The free cells in connective tissue have been recently classed as *lymphocytes*, *plasma cells*, "*resting wandering cells*," *mast cells*, and *eosinophiles*. All of these types except the resting wandering cells are well known and generally recognized.

Lymphocytes (Fig. 49, l) are a form of blood corpuscle consisting of a round nucleus containing block-like masses of chromatin, and of a narrow rim of protoplasm. Plasma cells (Fig. 49, p) are derived from lymphocytes by an increase in their protoplasm which stains deeply with most stains, but especially with basic dyes such as methylene blue. It is a dense protoplasm which contains no distinct coarse granules. A clear area around a diplosome or a group of centrosome granules may be found in favorable specimens. The resting wandering cells (Fig. 49, r. w.) are said also to be derived from lymphocytes. They resemble connective tissue cells (fibroblasts) but do not produce fibers. Their nuclei are smaller, darker, and more irregular. Their protoplasm, which extends in irregular processes, contains scattered coarse granules staining deeply with basic stains. These cells have been called *clasmatocytes*. In amphibia there are connective tissue cells with slender processes full of granules. These are described as producing detached fragments, and so were named clasmatocytes. In mammals the fragmentation has not been observed and the "clasmatocytes" are so different from those of amphibia that the term is scarcely applicable. The resting wandering cells or clasmatocytes have been considered varieties of mast cells. The mast cells (Fig. 49, m) are characterized by coarse protoplasmic granules staining intensely with basic stains. These granules are soluble in water and are poorly preserved in ordinary sections. The nuclei are usually round. Eosinophiles (Fig. 49, e) also have coarse granules, but they do not stain with basic dyes; they have great affinity for acid stains, particularly eosine. Their nuclei are round or indented.

The free cells of connective tissue occur especially along the courses of small blood vessels. They will be better understood by the student after examining blood, for they are closely related to the white corpuscles to be described later. All forms of blood corpuscles are to be found at times in the meshes of connective tissue.

The intercellular spaces of connective tissue are of special importance. Between the fibril bundles, the cells and the elastic network, there remain spaces filled with fluid. They are extensive in reticular, mucous, and loose connective tissue, but are reduced to slender channels in the dense

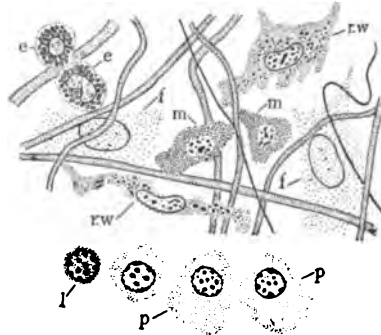

FIG. 49.—THE CELLS OF LOOSE CONNECTIVE TISSUE, THE LOWEST ROW FROM A RABBIT, THE REST FROM A GUINEA PIG. (After Maximow.)

e., Eosinophile; f., fibroblast; l., lymphocyte; m., mast cell; p., plasma cell; r. w., resting wandering cell.

forms. Fluids circulate in them, conveying nutriment from the vessels to epithelial and other cells and conducting waste products back to the vessels. White blood corpuscles pass out between the endothelial cells of the vessels to enter these spaces in which they may travel about or multiply. Some corpuscles may originate in them, formed from adjacent connective tissue cells. The intercellular or *tissue spaces* (lymph spaces) differ from small vessels, either blood or lymphatic, in having no endothelial walls; and the *tissue fluid* which they contain ordinarily differs from either the blood plasma or the lymph. It undoubtedly resembles lymph with which it has been considered identical.

Summary of connective tissue. Connective tissue consists of intercellular spaces and fluid, white fibers, elastic fibers, and cells. It surrounds the various

organs, and through it pass the nerves, blood and lymphatic vessels. Its spaces are intermediate paths between the vessels and the cells of the organs. Its elastic fibers which though varying in size are not divisible into smaller elements, form slender networks or coarse fenestrated membranes, and are of exoplasmic origin.



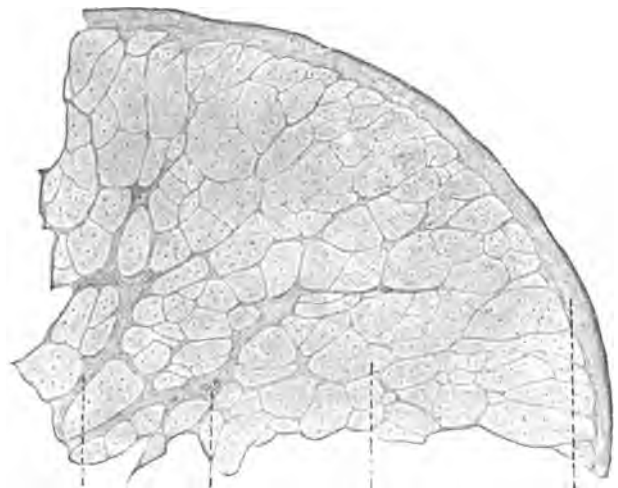

FIG. 50.—FROM A CROSS SECTION OF A TENDON FROM AN ADULT MAN.
X 40.

Its white fibers are bundles of fibrils cemented together, and either densely packed or loose and areolar. Its cells are those which produce the fibers, together with fat and pigment cells, and various forms lodged in the intercellular spaces. These include lymphocytes, plasma cells, resting wandering cells, mast cells, and eosinophiles.

TENDON.

Tendons consist essentially of very dense connective tissue with parallel fibers. The dense tissue as seen in cross section, Fig. 50, is covered by a sheath of ordinary connective tissue, prolongations of which extend into the substance of the tendon. There they unite to form a network

of partitions or *septa*. This ordinary connective tissue contains nerves which supply the tendon, to be further described on page 103; also blood vessels in relatively small number, and lymphatic vessels which are confined to the outer sheath. The septa surround bundles or *fasciculi* of tendon fibers, called "secondary tendon bundles" in distinction from the smaller "primary bundles" of which they are composed. The latter are groups of fibers more or less definitely surrounded by wing-like processes of the tendon cells, which appear as dots in Fig. 50, but are clearly shown in Fig. 51. The tendon cells are characterized by their compressed branches which extend between and around the fiber bundles, anastomosing with similar branches of neighboring cells. The fibers are white, consisting of *collagen* (the gelatin-producing substance) and of *tendo-mucoid* which may be found in the cementing matrix. Elastic elements are said to occur in small quantity especially near the cells and their processes. Intercellular spaces are very small and are not shown in the figure. In longitudinal sections, Fig. 52, the parallel arrangement of the fibers is apparent, and the nuclei are in rows. The protoplasm is often indistinguishable, but in special preparations from delicate tendons it appears as a thin folded layer with plate-like projections, Fig. 53.

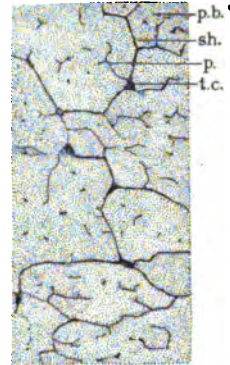

FIG. 51.—FROM THE CALCANEAN TENDON [TENDO ACHILLIS] OF A RABBIT. (After Prenant.)

p. b., Primary bundle; sh., sheath of the bundle; p., process from a tendon cell, t. c., extending into a primary bundle. The entire figure is a portion of a secondary bundle.



FIG. 52.—LONGITUDINAL SECTION OF A CALCANEAN TENDON OF MAN.

FIG. 53.—TENDON CELLS FROM THE TAIL OF A RAT. STAINED WITH METHYLENE BLUE, INTRA VITAM. (Huber.)

The fibrous sheath, *vagina fibrosa*, which surrounds the tendon, may contain a cavity filled with fluid. Such a tendon sheath is called a mucous sheath, *vagina mucosa*. The cavity arises as a cleft in the embryonic connective tissue and its walls are formed of mesenchymal epithelium. The cells have become flattened and the fibers felted together to bound

the space. It contains a fluid like that of the joint cavities, being chiefly water and a mucoid substance (not a true mucin) which renders it viscid, together with proteid and salts. The function of the mucous sheath is to facilitate the movements of the tendon. By its formation the tendon is freed from the local connection with surrounding tissue, and the sheath generally occurs where such connection would especially interfere with motion. The *mucous bursae* are similar structures in relation with muscles or bones. The joint cavities, to be described later, belong in the same class, having a similar origin and function.

Aponeuroses and fasciae are connective tissue formations, resembling tendon in possessing a more or less regular arrangement of cells and fibers. Elastic elements may be abundant.

CARTILAGE.

Cartilage is a derivative of mesenchyma which may develop as shown in Fig. 54, A. The mesenchymal cells multiply and become crowded

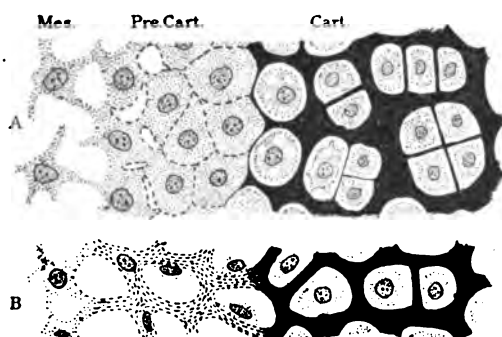

FIG. 54.—DIAGRAMS OF THE DEVELOPMENT OF CARTILAGE FROM MESENCHYMA.

A, Based upon Studnicka's studies of fish; B, upon Mall's study of mammals. Mes., Mesenchyma; Pre. Cart., pre-cartilage; Cart., cartilage.

together so that the intercellular spaces are obliterated. Thus *precartilage* is formed, consisting of large closely adjacent cells separated from one another by thin walls staining red with eosin. Precartilage becomes cartilage by the thickening of these exoplasmic walls which become changed chemically so that they stain blue with haematoxylin.

The endoplasm may shrink from them so that the cell is seen to occupy a little cavity in the exoplasmic matrix. The cavity is a *lacuna* and if the matrix around it appears to form a special wall for the lacuna, the wall is called a *capsule*. The cell is the center of matrix formation, producing it in concentric layers; and the capsule, being that portion of the matrix nearest the cell, is the part most recently formed. The cells consist of a spongy protoplasm due to vacuoles of fat, and to spaces from which *glycogen* has been removed. Within a lacuna the cells may divide by mitosis so that there may be four or eight in one capsule. Ordinarily they move apart, by resorbing the adjacent matrix (Stöhr) or by forming new ground substance which forces them apart (Mall). New exoplasmic walls develop between them, pro-

ducing characteristic groups and rows of cells such as are shown in the diagram. It has been reasserted that some of the cells undergo a mucoid degeneration and become lost in the matrix. Around the entire cartilage of the adult there is a connective tissue envelope, the *perichondrium*, containing undifferentiated cells which by growth and division become cartilage cells. They are added to its surface. The young generations of cartilage cells are therefore at the periphery, and the old are in the center of the cartilage. Between them an interesting series of cytomorphic changes may be seen. The perichondrium contains vessels and nerves. Blood vessels may extend into the cartilage of young embryos, and into cartilages which are being replaced by bone, but ordinarily cartilage is non-vascular, receiving its nutriment by diffusion through the matrix. In surgical operations the preservation of the perichondrium may be of importance, since it can produce new cartilage.

Fig. 54, B, presents Prof. Mall's idea of the formation of precartilage in mammals, differing from that just described which followed Dr. Studnička's work on fishes. In B, by the development of fibrils which are exoplasmic structures staining with eosin, the nuclei and endoplasm become "extruded from the syncytium" and lie in the intercellular spaces. The exoplasm becomes transformed into the matrix of the cartilage. The crowded condition of the nuclei in precartilage makes it difficult of interpretation.

Glycogen, which occurs in cartilage cells, is a carbohydrate resembling starch and known as "animal starch." It is soluble in water, and soon after death is converted into glucose. For these reasons it disappears from ordinary sections. Fresh tissues preserved in strong alcohol, and stained with tincture of iodine, exhibit glycogen as brownish red masses, tending to be round, but often not sharply outlined. Glycogen is abundant in embryos in the epithelium of the skin, in liver cells and striated muscles and in cartilage cells. It is found in similar situations in the adult, especially in well-nourished individuals, but is apparently not as abundant relatively as in the embryo. It occurs also in other cells. Its production, like that of fat, may be considered a nutritive rather than a glandular phenomenon.

The matrix of cartilage chemically is a mixture of *collagen*, *chondromucoid*, *chondroitin sulphuric acid* (in combination), and *albuminoid substances* (albumoid). [The old term "chondrin" really means little else than the matrix of cartilage.] The collagen may occur in white fibers which abound in the matrix of that form of cartilage called *fibro-cartilage*. Elastic fibers predominate in the matrix of *elastic cartilage*. If, however, on ordinary microscopic examination the matrix appears homogeneous,

it denotes a *hyaline cartilage*. Hyaline, elastic, and fibro-cartilages require special examination.

Hyaline cartilage macroscopically is a pale bluish or pearly translucent substance, firm and elastic. It forms some of the cartilages of the larynx, and those of the trachea and bronchi, the nose, ribs and generally

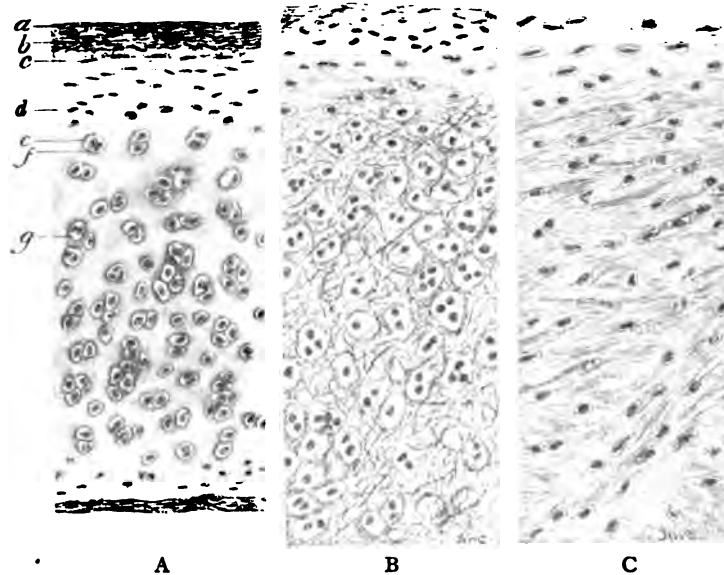

FIG. 55.—THE THREE TYPES OF CARTILAGE: A, HYALINE; B, ELASTIC; C, FIBROUS. (Radasch.)
a, b, Outer and inner layers of perichondrium; c, young cartilage cells; d, older cartilage cells; e, f, capsule; g, lacuna.

the covering of the joint surfaces, together with the cartilaginous skeleton of the embryo. Its matrix, though apparently homogeneous, Fig. 55, A, is actually fibrillar, as shown by its behavior under polarized light, and by its separation into fibers after artificial digestion. Whether its lacunae are connected with each other by small canals as in bone and in the cartilage of some invertebrates, is very doubtful. Such canals as have been observed are ascribed to shrinkage caused by reagents. Sometimes, as in portions of the laryngeal and costal cartilages, the matrix may develop coarse fibers, neither white nor elastic, which have a luster like asbestos. In old age, and even by the twentieth year in the case of some laryngeal cartilages, lime salts may be deposited in the matrix, first as granules but later combining to form shells enclosing the cartilage cells. Calcified cartilage, together with calcified tendon and other structures, should not, however, be regarded as bone.

Elastic cartilage is a pale yellowish structure containing in its matrix

granules, fibers, or networks of elastic material, Fig. 55, B, and Fig. 56. Specific elastic tissue stains are as applicable to cartilage as to connective tissue, and should be used in all cases of doubt as to the nature of the fibers. The elastic elements are found near the cells, but agreement has not been reached as to whether they arise in the matrix or in the exoplasm. Elastic

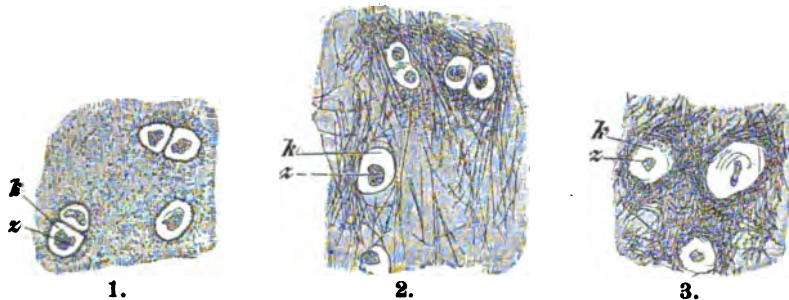

FIG. 56.—ELASTIC CARTILAGE. $\times 240$.

1, Portion of a section of the vocal process of an arytaenoid cartilage of a woman thirty years old; the elastic substance is in the form of granules. 2 and 3, Portions of sections of the epiglottis of a woman sixty years old; a fine network of elastic fibers in 2, a denser network in 3. z, Cartilage-cell, nucleus invisible; k, capsule (?).

cartilage occurs in the external ear and the auditory (Eustachian) tube; also in the epiglottis, the cuneiform and corniculate cartilages, and the vocal process of the arytaenoid cartilages, the last group being parts of the larynx.

Fibrocartilage, Fig. 55, C, appears as a cartilaginous modification of dense connective tissue. A chondro-mucoid matrix forms among the fibers, and the cells which occur singly or in small groups at considerable intervals, are surrounded by capsules. Fibrocartilage is found in the intervertebral ligaments, Fig. 57, in the symphysis pubis, around the mandibular and sternoclavicular joints, at the head of the ulna, in the ligamentum teres of the hip-joint and in other places associated with joints. *Vesicular supporting tissue* is the name given to a tissue found in lower animals, resembling precartilage, and consisting of vesicular cells with firm resistant walls. Such cells may occur singly. They have been described in various tendons, and in the sesamoid bone in the tendon of the human peroneus longus.

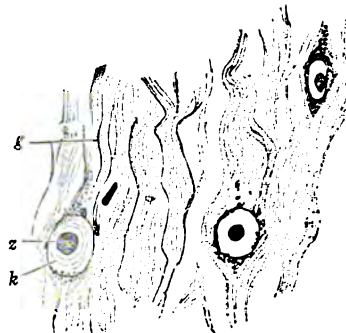

FIG. 57.—FROM A HORIZONTAL SECTION OF THE INTERVERTEBRAL DISK OF MAN. g, Fibrillar connective tissue; z, cartilage-cell (nucleus invisible); k, capsule surrounded by calcareous granules. $\times 240$.

BONE.

Bone develops relatively late in embryonic life, after the muscles, nerves, vessels, and many of the organs have been formed. At this time

the skeleton consists of hyaline cartilages which correspond with the bones of the adult. Around the cartilages, or in some places quite apart from them, the bone is formed in the following manner:

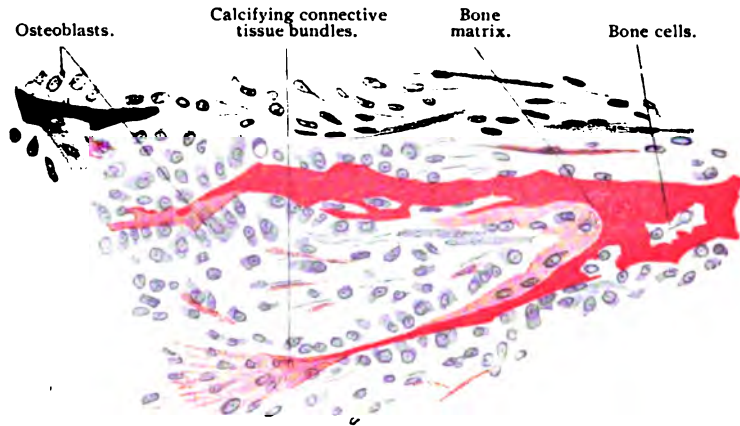

FIG. 58.—FROM A SECTION OF THE MANDIBLE OF A HUMAN FETUS FOUR MONTHS OLD. $\times 240$.

In the embryonic connective tissue certain homogeneous strands become apparent, staining deeply with eosin, Fig. 58. These represent the matrix or ground substance of bone and are considered either transformations of the exoplasm of the neighboring cells, or as secretions of those

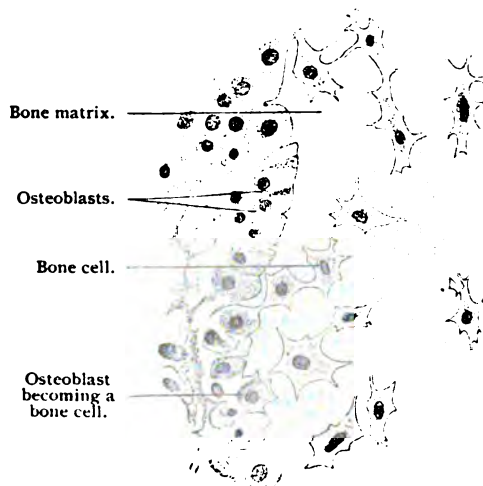

FIG. 59.—PART OF A CROSS SECTION OF THE SHAFT OF THE HUMERUS OF A HUMAN EMBRYO FOUR MONTHS OLD. $\times 560$.

cells, or as modifications of connective tissue fibrils. They blend with the connective tissue as shown in the lower part of the figure. (As these strands become distinct, they are seen to be covered with peculiar cells of mesenchymal origin which tend to form a distinct layer. Since they produce bone they are called osteoblasts. (Blast is a designation for a formative cell, and is used in many combinations with a prefix denoting the structure which it produces.) (Osteoblasts are

shown in Figs. 58 and 59. They are cells with rounded nuclei and abundant protoplasm, varying in shape from flat to columnar, often being

triangular and resting against the strand of bone either by their base or apex. They form bone only along that surface which is applied to the matrix. As the strand of bone grows broader through their activity, it encloses here and there an osteoblast which becomes thereby a bone cell (Fig. 59). Apparently bone cells do not divide, and if they produce matrix, thus becoming more widely separated from each other, it is only to a slight extent and in young bones they are therefore quite inactive. Each bone cell occupies a space in the hyaline matrix, called as in cartilage, a lacuna,

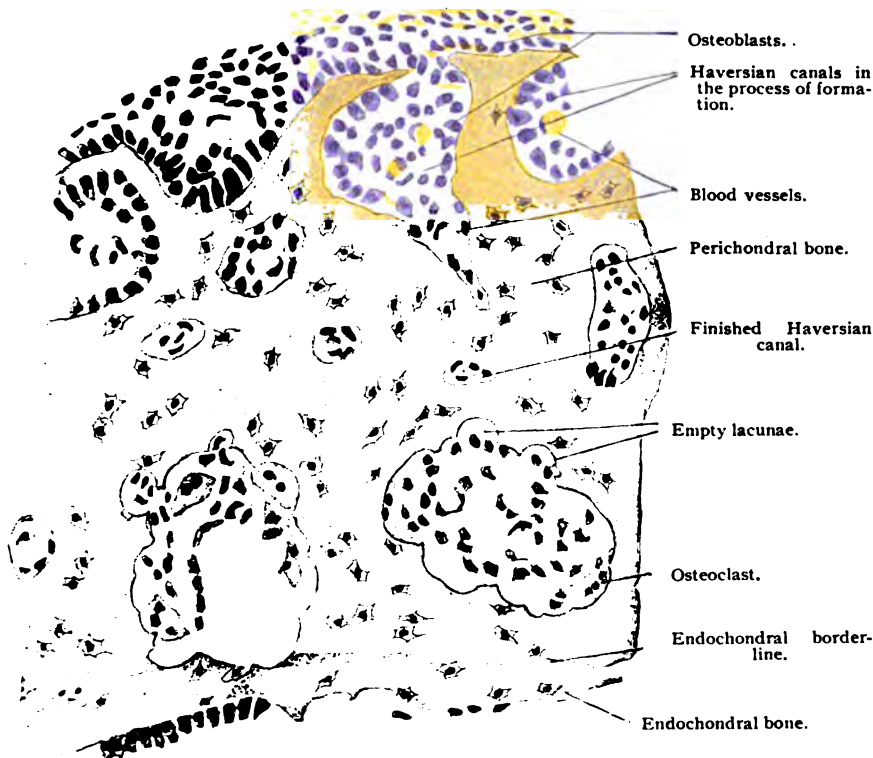

FIG. 60.—PORTION OF A CROSS SECTION OF A TUBULAR BONE OF A NEWBORN KITTEN.

but unlike the lacunae of cartilage those in bone are connected by numerous delicate canals, the *canaliculi*. In ordinary specimens the canaliculi are visible only as they enter the lacunae, which are thus made to appear stellate. The matrix around the lacunae resists such acids as destroy the ordinary matrix and thus may be isolated in the form of "bone corpuscles." The "corpuscles" correspond with the capsules of cartilage. The bone cells nearly fill the lacunae and send out slender processes into the canaliculi. These may anastomose with the processes of neighboring cells, as can be seen in the embryo, but it is considered doubtful if this condition is

osteum, parallel with the surface of the bone, the *periosteal lamellae* [outer circumferential or outer ground lamellæ]. If the bone is hollow, having a marrow cavity, similar lamellae may be deposited over the inner surface of the shaft by a formative layer called the *endosteum*. These lamellae are *endosteal lamellae* [inner ground or circumferential lamellae, marrow lamellae] and they line the marrow cavity. The four sets of lamellae are shown in Fig. 62.

Lamellar bone is compact, differing notably from the spongy network of trabeculae seen in the embryo. *Compact bone* is found in the outer parts of the long and flat bones and as a thin outer layer in short bones. *Spongy bone* is found in the interior of long bones, and of flat bones (where it is called diploë), and it constitutes the greater part of short bones and epiphyses. It is due in part to the persistence of the embryonic trabeculae, and in part to the reduction of compact bone to slender spicules through processes of absorption. Scarcely has bone formed before portions of it begin to be resorbed. The osteoblasts disappear locally and in place of them there are large irregular masses of protoplasm containing several separate nuclei. The idea that these structures arise by the fusion of several osteoblasts is not

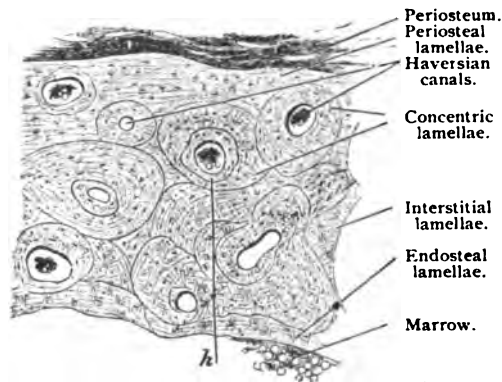

FIG. 62.—FROM A CROSS SECTION OF A METACARPAL OF MAN. X 50.
Resorption line at *h*.

accepted; the nuclei are thought to arise by repeated division within a mass of protoplasm which enlarges but does not divide. The form of giant cell resulting is called an *osteoclast*, from its supposed function of destroying bone. The osteoclasts, Fig. 60, are often seen in hollows which they are thought to have excavated in the ground substance, and which are called *Howship's lacunae*. There seems to be no satisfactory evidence that the osteoclasts are the cause rather than a product of those conditions which lead to the dissolution of bone. The process of resorption is of the greatest importance, since it prevents bones from becoming solid and heavy. While new bone is forming on the periosteal surface, old bone is being dissolved, both around the marrow cavity and in the deeper Haversian canals. This process produces most of the spongy bone of the adult.

Reviewing the preceding paragraphs, it may be said that bone appears first as strands of ground substance produced by osteoblasts derived from

mesenchyma. The osteoblasts may be enclosed by the matrix which they form, thus becoming bone cells. The trabeculae of bone produced in this manner unite in a network, described as spongy bone. By the deposition of new layers or lamellae of bone, which conform with the surfaces on which they are laid down, the spongy bone becomes compact. By resorption of the inner part, the marrow cavity forms and parts of the compact bone become spongy. It remains to consider the substances and appearances of adult bone, and to describe the manner in which the cartilages are replaced by bone.)

The matrix of bone is at first uncalcified and soft, apparently homogeneous, but actually consisting of cemented fibrils.

It consists chiefly of *collagen*—the gelatin-producing substance, and of a mucoid called *osseomucoid*. Through it there may be distributed fine elastic fibers (said to be lacking in the bones of the vertex of the skull) besides the coarser connective tissue bundles of Sharpey. Soon after this organic matrix is established, calcification begins by the deposition of lime salts either in or between the fibrils. Over 80 % of the inorganic matter is calcium phosphate,

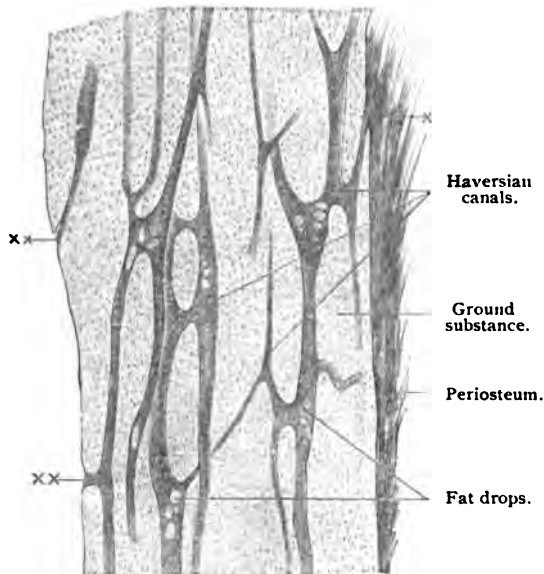

FIG. 63.—FROM A LONGITUDINAL SECTION OF A HUMAN METACARPAL. $\times 30$.

Fat drops are seen in the Haversian canals. At x Haversian canals open on the outer, and at xx on the inner surface of the bone.

$\text{Ca}_3(\text{PO}_4)_2$, the remainder including chlorides, carbonates, fluorides and sulphates of calcium, sodium, potassium, and magnesium. The properties of bone depend largely upon the intimate blending of the organic and inorganic constituents, possibly in chemical combination. The two parts may be separated, however. Acids remove the salts leaving the organic portion as a flexible counterpart of the entire bone. Heat or maceration may be employed to destroy the organic part. Microscopic preparations are made in either way, but usually from decalcified bones. All of the drawings thus far referred to were of such specimens.

The cross section of a decalcified long bone of an adult, Fig. 62,

shows the periosteum on its outer surface. In favorable specimens it is seen to include an outer vascular, rather loose connective tissue layer, and an inner dense fibro-elastic layer, in which elastic elements predominate. Into this layer the tendons are inserted, which means that they blend with it and may contribute to the fibers penetrating the bone. The innermost cellular layer of the periosteum has become reduced to occasional osteoblasts. These may multiply after an injury; in young individuals, if the periosteum is slit and the shaft of bone shelled out, they may produce a new bone. The cross section further shows the contents of the Haversian canals, which include one or two blood vessels, and a few connective tissue or fat cells.

Nerve fibers which are found in the periosteum, where they sometimes terminate in lamellar corpuscles (page 107), have been described as extending into the Haversian canals. They are not easily detected there. Lamellae may be observed as indistinct layers. They are said to be due to the differences in direction of the fibrils which they contain, as shown under polarized light. They may also represent differences in texture, from variations in the food supply at the time of their formation. The lacunae may appear either in or between the lamellae. They are nearly filled by the bone cells, which, however, are seldom well preserved. The cells are generally flattened, parallel with the lamellae, and are provided with processes extending into the canaliculi. They do not fill them and it is supposed that tissue fluids may circulate through the lacunae and canaliculi. Wandering blood cells are too large to enter them. The lymphatic vessels are limited to the superficial layer of the periosteum.

The blood supply of bone is abundant. One or more *nutrient arteries* enter a bone through its periosteum and break into branches which run in the Haversian canals, thus extending through to the marrow cavity in which they ramify freely. The blood vessels and Haversian systems are parallel with the long axis of the bone, so that they are cut across in

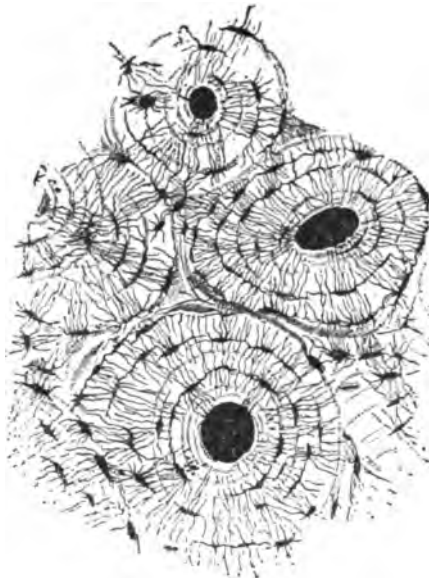

FIG. 64.—CROSS SECTION OF COMPACT BONE, FROM THE SHAFT OF THE HUMERUS, SHOWING THREE HAVERSIAN SYSTEMS AND PART OF A FOURTH. (Sharpey, from Bailey's "Text-book of Histology.")

cross sections. In longitudinal sections they appear as in Fig. 63. Veins pass back from the marrow, through the Haversian canals, emerging through the periosteum. It will be noticed that in longitudinal sections the lamellar systems are scarcely distinguishable. On the marrow side, the endosteum forms a thin fibrous layer containing occasional osteoblasts and osteoclasts. The marrow will be described with the blood-forming organs.

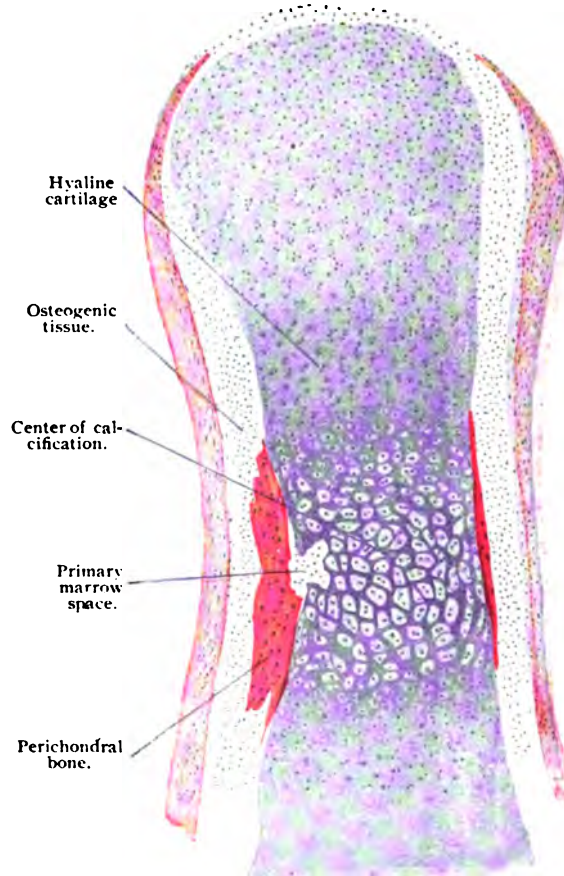

FIG. 65.—FROM A DORSO-PALMAR LONGITUDINAL SECTION OF A PHALANX OF THE LITTLE FINGER OF A HUMAN FETUS SIX MONTHS OLD. $\times 60$.

Preparations from washed and dried bones show only the calcareous framework. Sections made by sawing show macroscopically an arrangement of the spongy bone in arches and trusses to resist compression. Microscopic sections are made by grinding thin sawed slices until they become translucent, and mounting them so that the lacunae and canaliculi remain full of air. Since the air is refractive it appears black. Thus the canaliculi are clearly demonstrated, as in Fig. 64. They extend from one

lacuna to another, connecting the different Haversian systems, and opening into the Haversian canals.

THE RELATION OF BONE TO CARTILAGE.

Some bones develop quite independently of cartilage. These include, besides the teeth, the so-called *membrane bones* [intramembranous, connective tissue or secondary bones]. In the midst of the embryonic connective tissue, spicules of bone are formed in the manner already described, and they unite to form a bone. The membrane bones are the bones of the face, and the flat bones of the skull;—the interparietal or upper part of the occipital, the squamous and tympanic parts of the temporal, the medial pterygoid plate of the sphenoid, the parietal, frontal, nasal, lachrymal, zygomatic (malar), and palate bones, together with the vomer, maxilla, and almost the entire mandible. The remaining bones, being preformed in cartilage, are grouped as *cartilage bones* [primary bones]. They develop like membrane bones except that the matrix is in part deposited in contact with cartilage in the following manner.

(Fig. 65 shows a longitudinal section of a developing phalanx. On either side of the shaft a strip of bone is seen, formed from undifferentiated cells of mesenchymal origin, situated in the perichondrium. It is called perichondral or periosteal bone, and arises like membrane bone. As a whole, it forms a band encircling the shaft of cartilage. Within it, the cartilage cells have enlarged, and divided so that several cells may be in

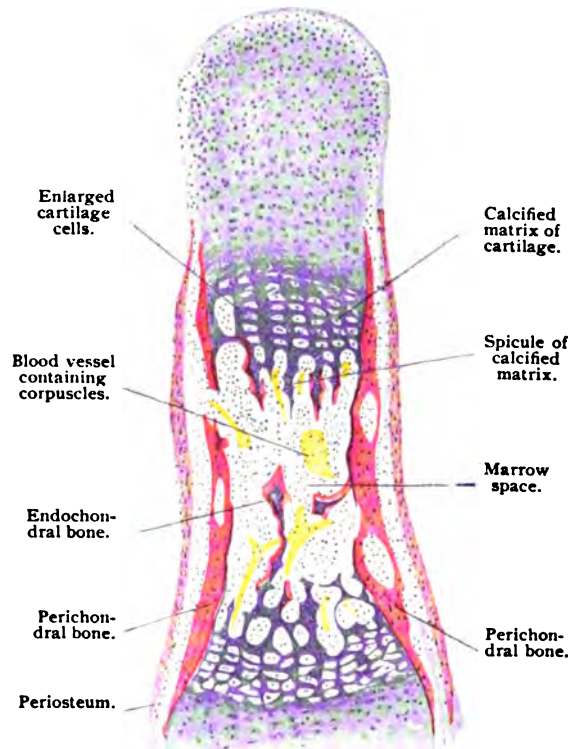

FIG. 66.—FROM A DORSO-PALMAR LONGITUDINAL SECTION OF A MIDDLE-FINGER PHALANX OF A HUMAN FETUS FOUR MONTHS OLD. $\times 60$.

the deposition of lime salts and the formation of a calcified matrix. The calcified matrix is deposited in the form of small, dark, granular particles, which are scattered throughout the matrix. The calcified matrix is deposited in the form of small, dark, granular particles, which are scattered throughout the matrix.

62.

HISTOLOGY.

one lacuna. The lacunae also have increased in size. The matrix in this region stains a deeper blue with haematoxylin than elsewhere, due to the deposition of lime salts within it. On the left a cavity is seen ex-

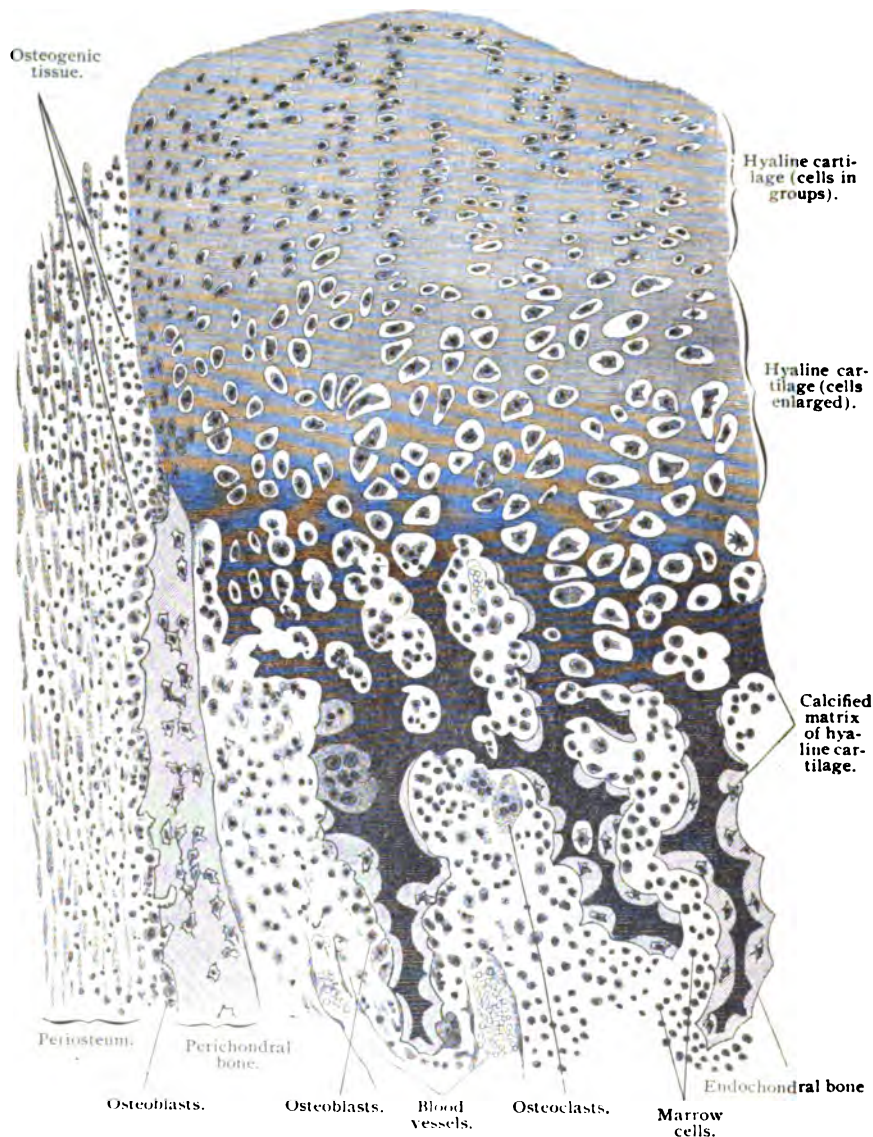

FIG. 67.—FROM A LONGITUDINAL SECTION OF THE PHALANX OF THE FIRST FINGER OF A HUMAN FETUS OF FOUR MONTHS. $\times 220$.

cavated by the perichondral tissue. Several such buds of tissue will form, invading the cartilage from all sides, and uniting in the center of its shaft. The calcified matrix of cartilage dissolves before their advance, setting

free the cartilage cells as the lacunae are broken down. This has occurred in Fig. 66. The tissue which enters the cartilage is a vascular, embryonic connective tissue, containing osteoblasts, and forming the primary marrow. Meanwhile the cartilage has continued to grow, especially in length, and the cells in the calcified region have divided so as to form rows. The transverse walls of the lacunae are dissolved, leaving deep blue spicules of calcified matrix extending from the ends of the cartilage toward its center. Osteoblasts arrange themselves on these spicules and form bone, the matrix of which stains red with eosin. It was formerly thought that

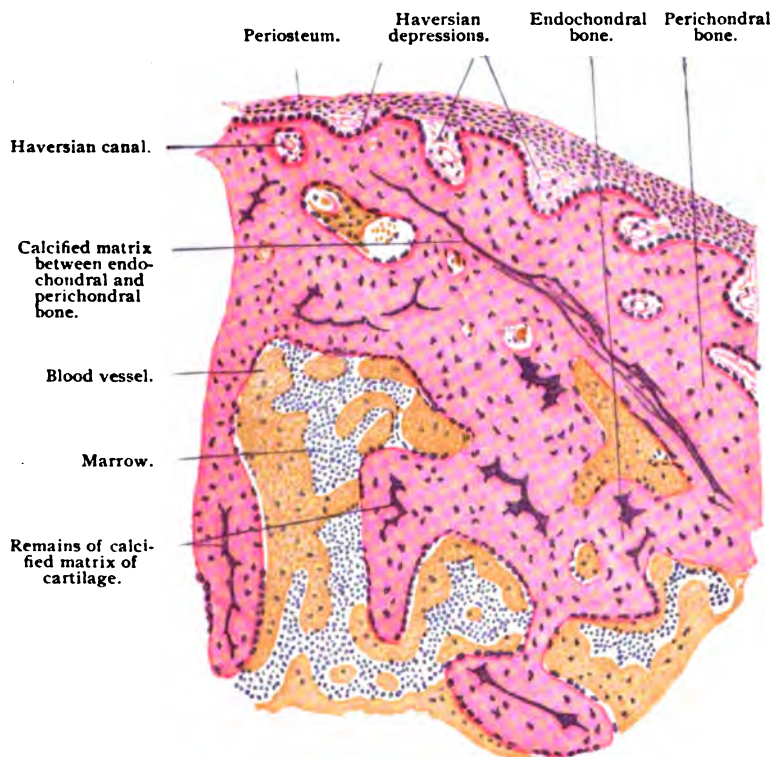

FIG. 68.—FROM A CROSS SECTION OF THE SHAFT OF THE HUMERUS, FROM A FOUR MONTHS' HUMAN FETUS. $\times 80$.

the cartilage cells set free by the absorption of the walls of the lacunae became osteoblasts, but now they are considered as dying cells without further function. The osteoblasts belong with the invading cells. As seen in Fig. 67, both the perichondral bone on the surface of the cartilage and the endochondral bone forming within it, develop like membrane bone. As the bone grows, the older parts which have formed around the calcified cartilage are resorbed, and in the shafts of adult bones probably no trace of the cartilage remains. In the ear bones, however, calcified

cartilage may be found throughout life. Fig. 68 shows a part of the humerus of a fetus in which the calcified cartilage remains, forming in one place a boundary between endochondral and perichondral bone. The vascular tissue within the shaft becomes marrow,—a reticular tissue associated with fat cells, and having developing blood corpuscles in its meshes, to be described later.

In brief review it may be said that cartilage bones are formed by the deposition of perichondral bone on the outside of a hyaline cartilage, and of endochondral bone upon the lining of excavations within the cartilage. The cartilage is not transformed into bone, although the matrix in part becomes calcified and encased in bone. In the long bones this process of ossification produces a shaft of bone tipped with a mass of

cartilage at either end, Fig. 69, A, B, C. The shaft is the *diaphysis*; the cartilage ends are *epiphyses*. At various times after birth, or in the tibia shortly before birth, osteogenic tissue invades the epiphysis and gradually replaces its cartilage by bone. A layer of *epiphyseal cartilage* between the epiphysis and diaphysis, and a layer of *articular cartilage* covering the joint surface persist longest. Until adult life the epiphyseal cartilage grows, chiefly toward the diaphysis, and the addition as fast as it forms is replaced by bone. Thus the epiphyseal cartilage is an essential provision for the lengthwise growth of bones. The epiphyseal cartilages be-

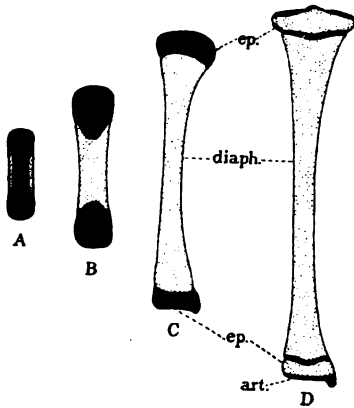

FIG. 69.—PLAN OF OSSIFICATION IN A LONG BONE, BASED UPON THE TIBIA. Cartilage is drawn in black, and bone is stippled. Art., Articular cartilage; ep., epiphysis; diaph., diaphysis.

come entirely calcified at different ages in the various bones, generally from 18 to 22 years, at which time the epiphysis is said to unite with the diaphysis. After that the articular cartilages are all that remain of the original cartilaginous structure which preceded the corresponding bone.

THE JOINTS.

Bones may be joined in two ways, either by a *synarthrosis* which allows little or no motion between them, or by a *diarthrosis* which permits them to move freely upon one another.

In a *synarthrosis* the mesenchymal tissue between the adjacent bones may become a dense connective tissue, either like a fibrous tendon or an elastic ligament, thus forming a *syndesmosis*; or it may become cartilage, usually of the fibrous type, making a *synchondrosis*. The sutures are forms

of syndesmosis in which the serrate borders of bones are connected by short fibrous ligaments. The intervertebral ligaments are synchondroses, each consisting of a fibrocartilage which has at its center a soft mucoid substance containing large groups of cartilage cells. This *nucleus pulposus* is usually interpreted as the remains of the notochord, but some consider that the notochord is entirely absorbed, making the nucleus pulposus an independent formation. The term *ligament*, it will be noted, is applied to bands of various sorts, fibrous, elastic, or cartilaginous.

In a diarthrosis the mesenchymal tissue between the bones remains comparatively loose in texture and a cleft forms in it, containing tissue fluid. This is the *joint cavity*, Fig. 70. It is bounded by mesenchymal cells which spread out and form an epithelium, shown in Fig. 71. The epithelium may fuse with the articular cartilage so that the latter, uncovered by perichondrium, forms a part of the wall of the joint

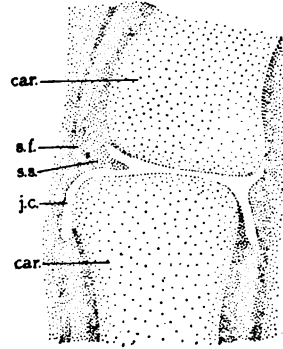

FIG. 70.—PHALANGEAL JOINT FROM A FOUR MONTHS' FETUS.

Car., Cartilage; j. c., joint cavity; s. f., stratum fibrosum; s. s., stratum synoviale.

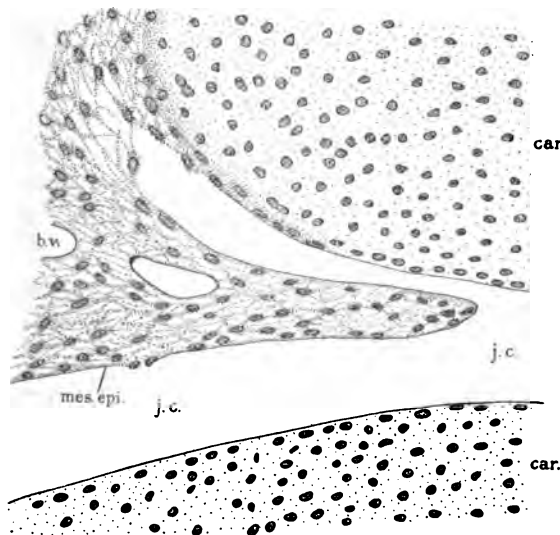

FIG. 71.—AN ENLARGED DRAWING OF THE LEFT PART OF THE JOINT SHOWN IN FIG. 70.
b.v., Blood vessel; car., cartilage; j. c., joint cavity; mes. epi., mesenchymal epithelium.

cavity. Articular cartilages are usually hyaline layers from 0.2 mm. to 5 mm. thick, becoming thin at the periphery. The cells near the joint are flattened parallel with the free surface, and some of the deeper of these

are said to have lobed nuclei. The flat cells are succeeded by groups of rounded ones which are described as having protoplasmic processes. In the deepest layers the cells tend to be in rows perpendicular to the joint surface and the matrix is calcified. In Fig. 72 a line is seen separating the calcified from the uncalcified part.

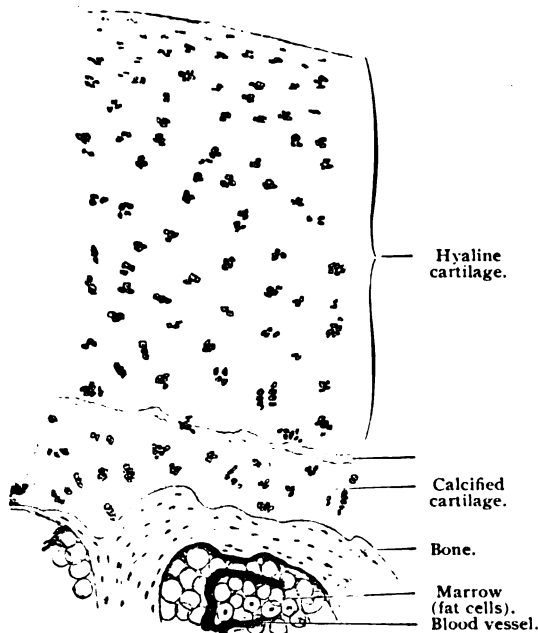

FIG. 72.—VERTICAL SECTION THROUGH THE HEAD OF A METACARPAL OF AN ADULT MAN. $\times 50$.



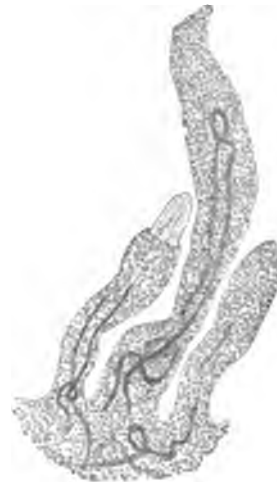

FIG. 73.—SYNOVIAL VILLI WITH BLOOD VESSELS FROM A HUMAN KNEE JOINT. $\times 50$.

The epithelium has fallen from the apex of the left villus, exposing the connective tissue.

The *joint capsule* consists of an outer layer of dense connective tissue, the *stratum fibrosum*; and an inner loose layer of which the mesenchymal epithelium is a part, the *stratum synoviale* (Fig. 70). The fibrous layer is specially thickened in various places to form the ligaments of the joint. It may cover the end of the bone, coming between it and the joint cavity; thus the distal articular surface of the radius is covered with dense fibrous tissue. In other joints, as in the shoulder and hip, such tissue forms a rim, deepening the socket of the joint. These rims are called *labra glenoidalia*. The synovial layer consists of loose tissue, generally with abundant elastic elements, and in places containing fat cells. It has nerves which may terminate in lamellar corpuscles, numerous blood vessels, and lymphatic vessels which extend close to the epithelium. The epithelium is a smooth, glossy layer of connective tissue with parallel fibers and small round or

stellate cells containing large nuclei. They may be spread in a single thin layer, or heaped together, making an epithelium of three or four layers. The synovial membrane may be thrown into coarse folds (*plicae*) or into slender projections often microscopic (*villi*). The synovial villi, Fig. 73, are variously shaped but are usually finger-like; they ordinarily contain blood vessels and impart a reddish velvety appearance to the membrane. The large folds of embryonic tissue projecting into the joint, but always covered with the mesenchymal epithelium, may become dense fibrous *articular discs* such as are interposed in the sternoclavicular and mandibular joints, or they may form the fibrous cartilage-like menisci of the knee joint. Nerves and blood vessels are absent from the discs, menisci, and labra glenoidalia.

Synovia [synovial fluid] is 94 % water, the remainder being salts, proteids, and mucoid substances, together with fat drops and fragments of cells shed from the membrane.

TEETH.

A tooth consists of three parts, *crown*, *neck*, and *root* or *roots*. The crown is that portion which projects above the gums; the root is the part inserted into the *alveolus* or socket in the bone of the jaw; and the neck, which is covered by the gums, is the connecting portion between the root and crown. A tooth contains a *dental cavity* filled with *pulp*. The cavity is prolonged through the *canal of the root* to the *apex of the root* where

it opens to the exterior of the tooth at the *foramen apicis dentis*. The foramen is shown, but is not labelled, in Fig. 74. The solid portion of the tooth consists of three calcified substances, the *dentine* or ivory (*substantia eburnea*), the *enamel* (*substantia adamantina*), and the *cement* (*substantia ossea*). Of these the dentine is the most abundant. It forms a broad layer around the dental cavity and root canal, and is interrupted

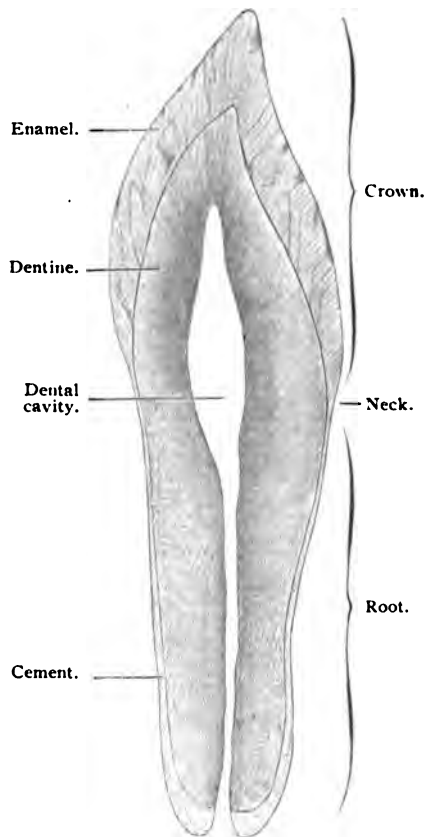

FIG. 74.—LONGITUDINAL GROUND SECTION OF A HUMAN INCISOR TOOTH. $\times 4$.

only at the foramen. Nowhere does the dentine reach the outer surface of the tooth. In the root it is covered by the cement layer which increases in thickness from the neck toward the apex; and in the crown it is enclosed by the broad layer of enamel. The enamel, however, becomes thin toward the neck, where it meets and is sometimes overlapped by the cement. The pulp, dentine, and cement are of mesenchymal origin, the dentine and cement being varieties of bone. *The enamel is an ectodermal formation*, but so intimately associated with the others that it may be described with them.

In the human fetus of about two months the ectoderm covering the jaws is continuous with the entoderm lining the mouth and throat, as shown in Fig. 75, and there is nothing to indicate where they join. Toward the front of the mouth, in either jaw, the epithelium sends a plate-like prolongation into the underlying mesenchyma. This is called the *dental ridge*.

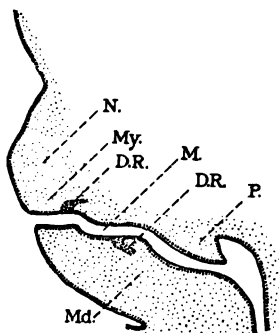

FIG. 75.
Part of a sagittal section of a human embryo, to show the position of the dental ridges. D. R.: M., mouth; Md., mandible; My., maxilla; N., median nasal septum; P., palate.

There is a continuous ridge parallel with the circumference of each jaw, and that it is entirely ectodermal is known from the study of earlier stages when the oral plate is still present. In the diagram, Fig. 76, at A, a part of the ridge in the lower jaw and of the oral epithelium from which it grows, is represented as free from the surrounding mesenchyma. The labial side of the ridge is toward the left and the lingual side toward the right. The ridge later produces a series of inverted cup-shaped enlargements along its labial surface and these become the *enamel organs*. There is an enamel organ for each of the ten *deciduous* or temporary teeth in either jaw.

Within the inverted cups the mesenchyma becomes very dense, producing in each a *dental papilla* from which the pulp and dentine are derived. The enamel organ produces the enamel, and perhaps controls the shape of the tooth. The cement is derived from the surrounding mesenchyma.

Three stages in the formation of enamel organs and papillae are shown in Fig. 76. The dental groove in C is a transient depression which is relatively unimportant. In D the enamel organs are connected with the dental ridges by slender *necks* of epithelial tissue which subsequently become severed. At about eleven weeks all the papillae and enamel organs of the deciduous teeth have formed. The permanent teeth develop from similar organs and papillae which arise later; the first molars are indicated at five months, and in embryos of six months (30-40 cms.) all of the permanent front teeth may be found. Their enamel organs

appear on the labial side of the deep portion of the dental ridge, as shown in Fig. 77, but they are on the inner side of the deciduous teeth. The portion of the dental ridge which is not included in the enamel organs

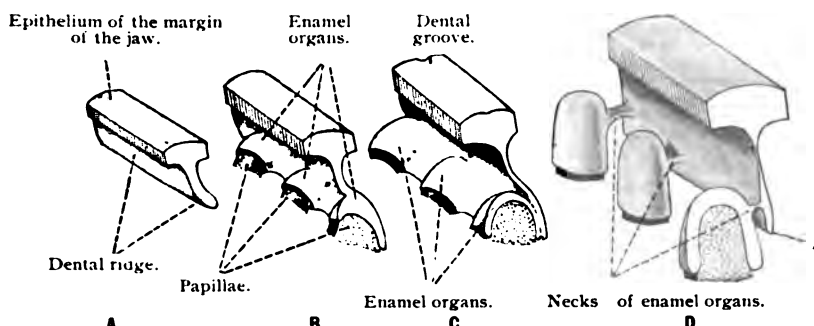

FIG. 76.—DIAGRAMS SHOWING THE EARLY DEVELOPMENT OF THREE TEETH, ONE OF WHICH IS SHOWN IN VERTICAL SECTION.
k, Free border of the dental ridge.

sends irregular projections into the mesenchyma and becomes perforated and detached from the oral epithelium. Its remnants found in the gums at birth have been mistaken for glands. A portion of the ridge extends beyond the necks of the enamel organs for the permanent teeth, and this has been said to indicate the possibility of a third set of teeth,—a possibility never realized in mammals. The second and third molars are formed from a dorsal or backward extension of the dental ridge free from the oral epithelium. The second molars appear in a child of six months, and the third or *late molars* (wisdom teeth) at five years. The latter are not at the extremity of the dental ridge but are on the labial side of it, so that there is a theoretical possibility of fourth molars.

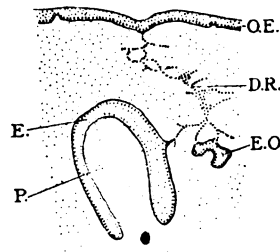

FIG. 77.—TEETH FROM A HUMAN FETUS OF 30 CMS. (Modified, from Röse.)

E. and E. O., Enamel organs of a deciduous and of a permanent tooth respectively; D. R., dental ridge; O. E., oral epithelium; P., papilla.

ENAMEL ORGANS AND ENAMEL.

The enamel organ is at first a mass of undifferentiated epithelial cells, but soon it becomes divisible into three parts as shown in Fig. 78. The *inner enamel cells* are applied to the dense mesenchymal papilla; the *outer enamel cells*, continuous at the rim of the cup with the inner cells, are toward the loose mesenchyma; and the *enamel pulp* fills the space between the outer and inner layers. The outer enamel cells form a single layer of cuboidal cells, with which some flattened cells of the enamel pulp are in close contact. In later stages the layer appears as a feltwork of

flattened elements. It is in close relation with the surrounding vascular mesenchyma, but no blood vessels penetrate it. The enamel pulp is at first a compact mass of ectodermal cells, but by peripheral vacuolization or by the enlargement of intercellular spaces it forms a network considerably resembling mucous connective tissue (Fig. 79). Its slender fibers have been considered as elongated intercellular bridges. The inner enamel cells form a single layer of cylindrical cells separated from the enamel pulp by a cuticular plate, yet connecting with the pulp cells by bridges. Beginning at the summit of the crown the inner enamel cells

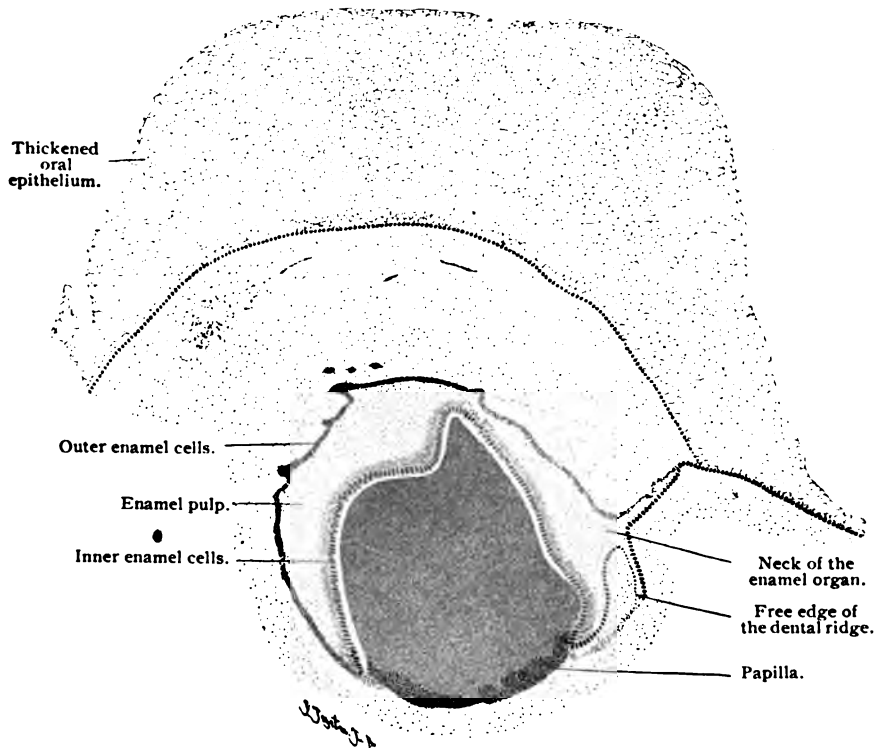

FIG. 78.—FROM A CROSS SECTION OF THE UPPER JAW OF A HUMAN EMBRYO FIVE MONTHS OLD. $\times 42$.

produce cuticular basal plates which become long and slender, and later, calcified. They extend from the enamel cells toward the dental papilla. These are the *enamel prisms*, and the cells which produce them are called *adamantoblasts* [ameloblasts]. The formation of enamel prisms spreads from the summit over the sides of the crown and neck, but although the root is enveloped in the enamel organ, no prisms are formed there. The inner enamel cells of the root flatten and by disappearance of the enamel

pulp they come in contact with the outer cells. The two layers form the epithelial sheath of the root (Fig. 86).

The adamantoblasts are columnar cells with elongated nuclei toward their outer ends. (Since the enamel organ is an inpocketing of ectodermal epithelium, it is clear that the *basal surfaces* of the enamel cells are toward the mesenchyma, and the *outer surfaces* toward the enamel pulp.) Diplosomes have been found near the nuclei. There are terminal bars

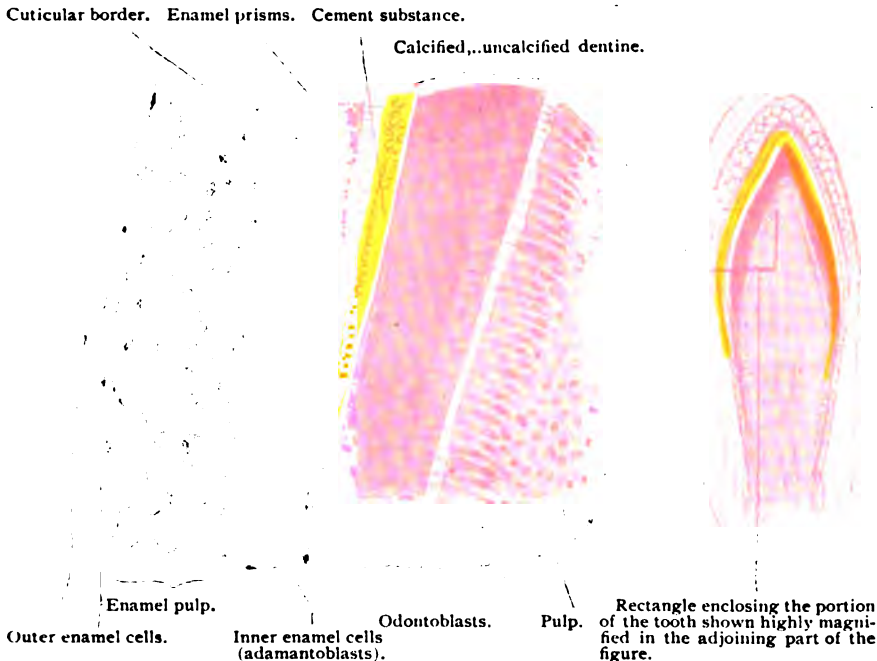

FIG. 79.—PORTION OF A LONGITUDINAL SECTION OF AN INCISOR TOOTH OF A NEWBORN KITTEN. $\times 300$.

In this section the young enamel prisms have been pulled out of their spaces in the cement substance. (The cement of the enamel must not be confused with the cement which covers the root.)

and a cuticular border at the basal surface, toward which the protoplasm contains granules which blacken with osmic acid. Between the cells there is a cement substance. The long columns (prisms) which grow out from the basal surface of the cells are likewise surrounded by cement substance. The columns at first are not calcified [and are often called *Tomes' processes*]; they have a honey-comb structure and tend to split into longitudinal fibers. They may connect with one another by wing-like expansions. Later both the prisms and the cement substance become calcified, the former increasing in diameter at the expense of the cement. Eventually little (2-5 %) or no organic matter remains in the enamel.

The prisms extend across the enamel from its inner to its outer surface.

As they increase in length the enamel layer broadens. Their course does not remain straight. A vertical median section of the enamel shows in its middle part (Fig. 81, c) alternating layers of prisms in cross and longitudinal section. At the borders of these layers the prisms are in transition from one layer to the other. At either end the prisms are said to be perpendicular to the enamel surfaces, but in the midst of their course they bend laterally in opposite directions. Thus they reflect light in such a way as to form alternating light and dark bands (Schreger's lines) which cross the enamel, and are related to the layers of prisms as shown on the right of Fig. 81, c. The lines are seen in reflected light. *Contour lines* (lines of Retzius) cross the prisms obliquely. They are due to pauses in the enamel formation, and in poorly developed teeth especially they are planes along which the enamel may most readily be fractured. Since they often



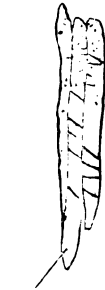

Enamel prisms,
isolated.

FIG. 80.—FROM A CHILD
AT BIRTH.

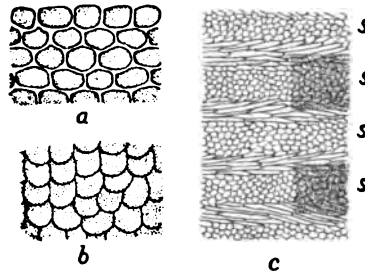

FIG. 81.—**a**, Cross section of enamel prisms (after Stöhr); **b**, cross sections of enamel prisms (after Smreker); **c**, Middle part of the enamel from a ground longitudinal section of a canine tooth (after Kölliker). On the right, seen in reflected light, it shows the light and dark lines of Schreger.

appear brown in sections they have been ascribed to pigment, but it is said that they are air spaces in the cement. They tend to be parallel with the outer surface of the enamel, on which, however, they terminate between the little encircling ridges which may be seen with a hand lens. A few contour lines but no ridges are shown in Fig. 74.

In cross section enamel prisms are shown in Fig. 81. They are from 3 to 6 μ in diameter, sometimes five or six sided, but often are concave on one surface and convex on the other, being grooved by the pressure of adjoining prisms. They are said to increase in diameter from the inner toward the outer enamel surface. Nodular enlargements have been described, and transverse bands appear in isolated prisms treated with dilute acid.

After birth the tooth pushes out through the tissue of the jaw in which it is embedded, so that its crown becomes exposed. In this process

of eruption the outer enamel cells and the enamel pulp are broken through and disappear. That portion of the inner cells which is applied to the enamel prisms remains as an uncalcified but very resistant layer about $1\ \mu$ thick, the *cuticula dentis* [Nasmyth's membrane]. It may be detached by acids which dissolve the enamel but have little effect upon the cuticula. The latter, however, yields readily to mechanical erosion, and is soon worn away. The enamel is the hardest portion of the tooth, surpassing the dentine which is harder than bone.

DENTAL PAPILLA AND DENTINE.

The dental papilla has already been described as a dense mass of mesenchyma enclosed and probably moulded by the enamel organ. Its cells branch and anastomose, producing fibrils. The cells next to the inner

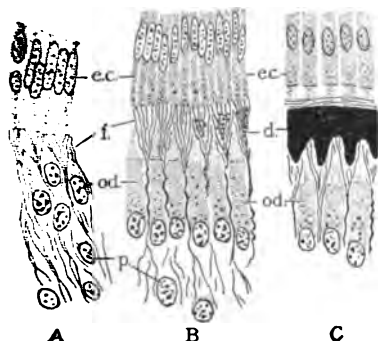

FIG. 82.—THE DEVELOPMENT OF DENTINE IN PIG EMBRYOS. (After v. Korff.)

d., Calcified dentine; e. c., inner enamel cells; f., fibrous ground substance of dentine; od., odontoblasts; p., mesenchymal pulp cells.

FIG. 83.

Six odontoblasts with dental fibers. f. p., pulp processes. From the pulp at birth. $\times 240$.

enamel layer become elongated as shown in Fig. 82, A, and soon constitute a simple epithelioid layer as in B. Between them there are groups of fibrils which spread beneath the enamel layer. Calcareous granules are deposited between the fibrils and produce the matrix of the dentine. The elongated cells which are comparable with osteoblasts are called *odontoblasts*. Unlike the former they never become buried in the matrix, but remain on its inner surface. Long processes extend from the odontoblasts radially through the dentine as seen in the isolated cells in Fig. 83. These processes are lodged in the *dental canaliculi* and are called dental fibers [Tomes' fibers]. As in bone the canaliculi have an incompletely calcified lining which resists acids. [The canaliculi of the teeth have therefore been described as bounded by Neumann's membrane.] They follow a wavy or spiral course from the outer to the inner surface of the dentine, often being S-shaped as seen in median longitudinal sections.

Their diameter increases toward the inner surface where it is from 2 to 4 μ . They branch freely, as shown in Figs. 84 and 85, and terminate blindly or by connecting with neighboring canaliculi. Sometimes they are prolonged into the enamel for a short distance; they may end abruptly as if the terminal part had been destroyed or, in the permanent teeth, the enamel may form knobs invading the dentine. Ordinarily the contact between enamel and dentine is smooth.

The calcification of dentine begins shortly before the formation of enamel and spreads from the crown over the neck and root (Fig. 86). The calcified portion increases in thickness, and contour lines, indicative of stratification, are sometimes seen. Near the enamel there are large irregular spaces of uncalcified matrix which occur in the course of the

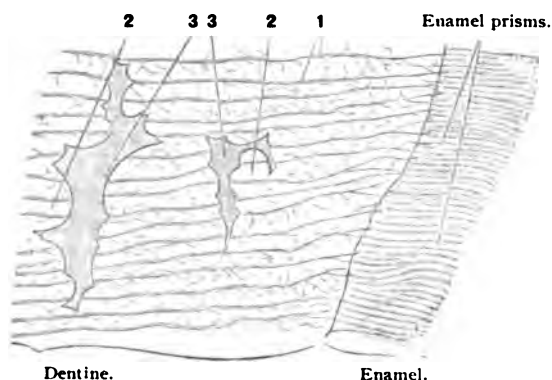

FIG. 84.—FROM A LONGITUDINAL SECTION OF THE LATERAL PART OF THE CROWN OF A HUMAN MOLAR TOOTH. $\times 240$.

1, Dental canaliculi, some extending into the enamel; 2, dental globules projecting toward the interglobular spaces, 3.

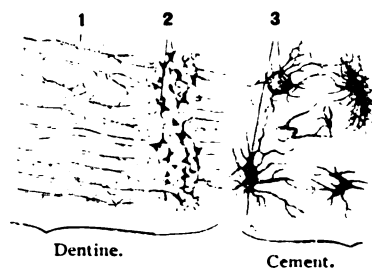

FIG. 85.—FROM A LONGITUDINAL SECTION OF THE ROOT OF A HUMAN MOLAR TOOTH. $\times 240$.

1, Dental canaliculi interrupted by a stratum with many small interglobular spaces, 2, 3, bone lacunae and canaliculi.

contour lines if such are apparent. The spaces, which in section suggest bone lacunae, are bounded by rounded masses of calcified dentine, and are therefore called *interglobular spaces* (Fig. 84). The reason for their persistence is unknown. The interglobular spaces of the root are much smaller and more numerous than in the crown. As seen in Fig. 85 they occur in a layer of dentine not far from its outer surface, and because with low magnification they appear as dots this layer is sometimes named the "granular layer." The compact dentine beyond it is closely joined to the substantia ossea, their canaliculi having been said to communicate. The epithelial sheath which bounded the dentine in early stages becomes reduced to fragments, thus allowing the cement and dentine to unite.

The pulp of the adult tooth is a very vascular connective tissue of embryonic type. It suggests reticular tissue since its fibrils do not form

coarse bundles, and the cell processes remain evident. Elastic elements are absent. The small arteries entering the apical foramen send capillaries close to the odontoblasts, but they do not enter the dentine. There are no lymphatic vessels in the pulp. The medullated dental branches of the

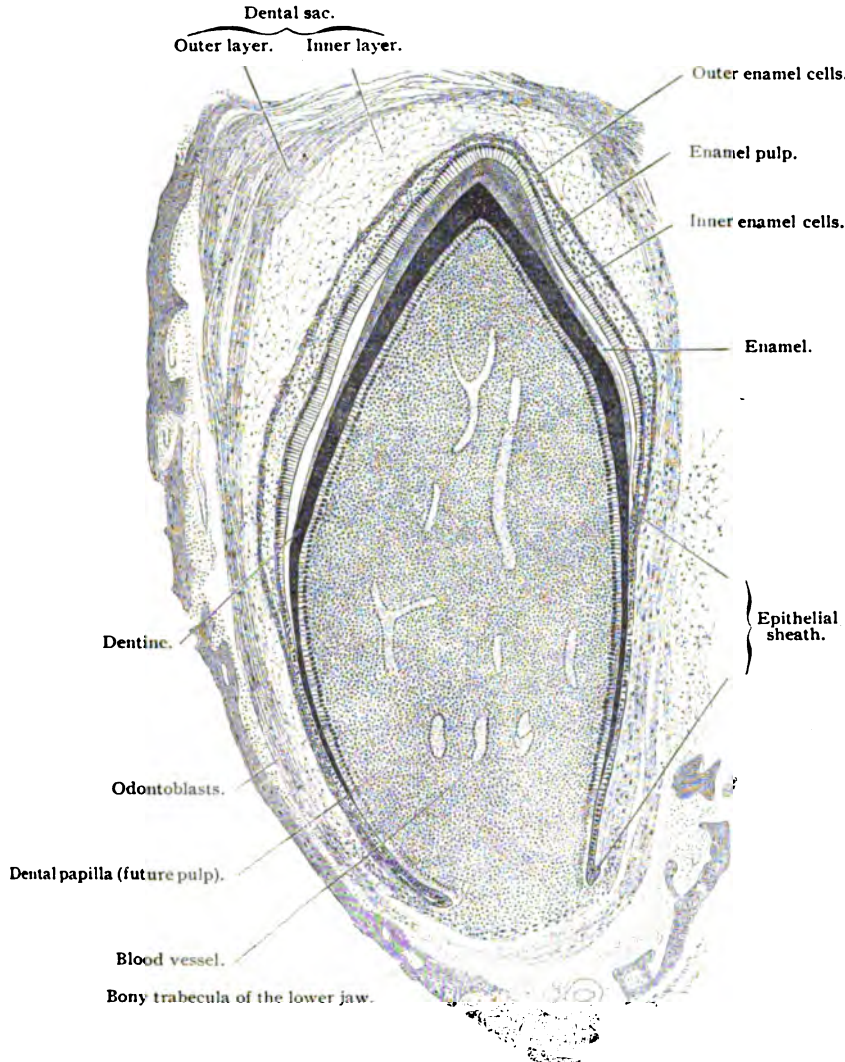

FIG. 86.—LONGITUDINAL SECTION OF A DECIDUOUS TOOTH OF A NEWBORN DOG. $\times 42$.
The white spaces between the inner enamel cells and the enamel are artificial, and due to shrinkage.

alveolar nerves pass through the foramen, lose their sheaths and form a loose plexus beneath the odontoblasts, between which they terminate in free endings. Odontoblasts persist throughout the life of a tooth, and in case of disease or injury they may deposit dentine as a reparative process.

DENTAL SAC, CEMENT AND ALVEOLAR PERIOSTEUM.

The papilla and enamel organ together are surrounded by loose mesenchyma extending to the oral epithelium and to the bone trabeculae of the developing jaws, as shown in Fig. 87. The portion of mesenchyma between the trabeculae and the teeth forms the so-called dental sacs. Toward the enamel organ the sac is a vascular and very loose tissue (Fig. 86) which may form elevations between projections of the outer enamel layer. The peripheral part of the sac is much denser. After birth,

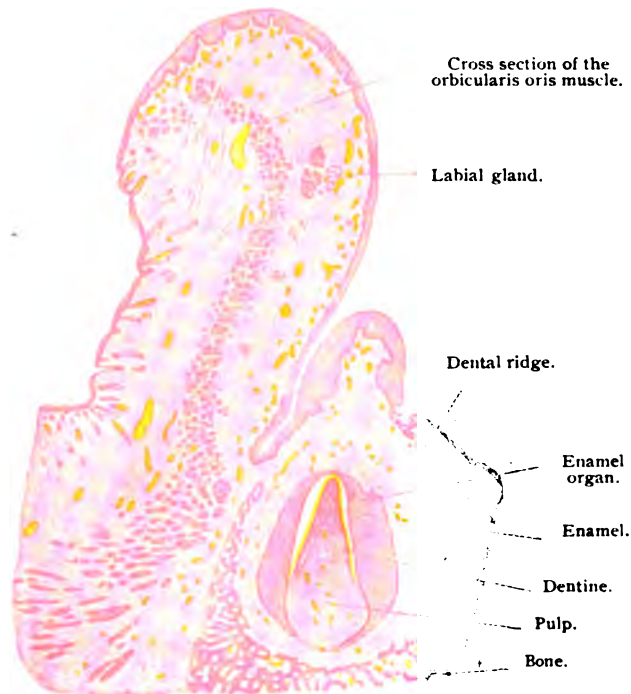

FIG. 87.—VERTICAL SECTION THROUGH THE LIP AND JAW OF A HUMAN FETUS OF SIX AND A HALF MONTHS. $\times 9$.

but before the eruption of the teeth, the sac surrounding the root produces the cement or substantia ossea. This is a layer of bone, containing typical lacunae and canaliculi and penetrated by many uncalcified connective tissue fibers (Sharpey's fibers). These may be so numerous as to suggest the columnar appearance of enamel. Their direction is generally radial. Lamellae in the cement are parallel with the surface of the root. Haversian canals are absent except in the outer part of the cement of old teeth.

As the tooth grows and fills the alveolar socket in the jaw bone, the dental sac is reduced to a vascular fibrous layer, continuous with the connective tissue of the gums at the neck of the tooth. Elastic fibers are

absent. It is a single layer serving as the periosteum of the cement on one side and of the alveolus on the other and being intimately joined to both bones by Sharpey's fibers. It is named the *alveolar periosteum* [peridental membrane]. Its numerous blood vessels are branches of those which enter the apical foramen together with vessels from the gums and perhaps from the mandible and maxilla. Its nerve endings are the terminations of branches from the dental and alveolar nerves. Lymphoid tissue has been found in the gums, but apparently it does not extend into the alveolar periosteum.

MUSCLE TISSUE.

Contractility is a fundamental property of protoplasm. Muscle cells are those in which the contractile function has become predominant. They are elongated cells containing fibrils parallel with their long axes. By the shortening of these fibrillated cells muscular action results. Embryologically muscles arise either from mesenchyma or from epithelium. Mesenchyma produces two types of muscle, *smooth* (non-striated, involuntary) and *cardiac* (the striated, involuntary muscle of the heart). Mesodermal epithelium produces one type, the striated voluntary skeletal muscles, ordinarily called *striated*. In the invertebrates ectodermal and entodermal epithelia also produce muscle cells. In mammals the muscle fibers of the sweat glands are generally recognized as ectodermal, and some in the iris have been described as such; entodermal muscles have not been observed.

The three principal classes of muscles, smooth, cardiac, and striated, may be described in turn.

SMOOTH MUSCLE.

Smooth muscle develops around the large lymphatic and blood vessels; around the intestinal canal, including the principal gland ducts opening into it and the large respiratory tubes; also around the bladder and ureters, the uterus and ducts of the genital system; and, finally, in connection with the hairs, in the capsule of the spleen, and in other minor places. In general terms, it forms the musculature of the viscera.

The development of smooth muscle may be studied in a cross section of an 18 mm. pig embryo (Fig. 88). The stratified entodermal epithelium

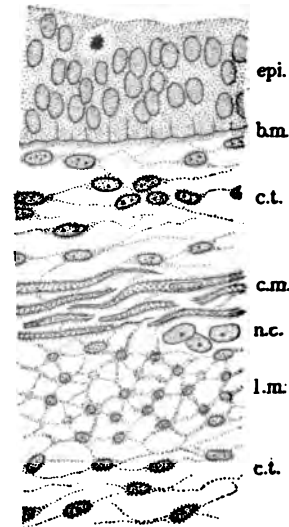

FIG. 88.—FROM A CROSS SECTION OF THE OESOPHAGUS OF AN 18 MM. PIG.

epl., Epithelium; b. m., basement membrane; c. t., connective tissue; c. m., circular smooth muscle cut lengthwise; n. c., nerve cells; l. m., longitudinal smooth muscle cut across.

which lines the oesophagus, a part of which is shown in the figure, is seen to be surrounded by mesenchymal tissue in which the smooth muscle cells are being differentiated. There is a layer, c. m., in which the cells have become spindle-shaped, and since they are parallel and close together, they form a band encircling the oesophagus. Outside of this there is a broader layer of elongated cells, l. m., all running lengthwise of the oesophagus and therefore cut across in this section. This layer of longitudinal muscle passes into mesenchymal tissue on the outside. (The figure illustrates that smooth muscle cells are elongated mesenchymal cells, generally parallel and arranged in layers. In the embryonic stage they are connected by protoplasmic processes.)



FIG. 89.—SMOOTH MUSCLE FIBERS FROM THE SMALL INTESTINE OF A FROG. $\times 240$.

Smooth muscle cells in the adult may occur singly or in the form of interlacing networks. Generally they are in layers and so closely packed that separate cells are hard to follow. Moreover they often extend beyond the planes of the section so that only portions of them are included in the specimen examined. If a piece of fresh tissue is treated with a 35 % aqueous solution of potassium hydrate or 20 % nitric acid, the cells may be shaken apart, and appear as in Fig. 89. They vary in length from 0.02 mm. in some blood vessels to 0.5 mm. in the pregnant uterus; in the intestine they are said to be about 0.2 mm. Their width ranges around 0.005 mm. (5μ). They are fusiform or cylindrical, rarely being branched as has been recorded for muscle cells in the bladder, the ductus deferens, and the aorta (Fig. 156, p. 131).

(The nucleus, situated near the center of the cell, is cylindrical, with its chromatin in a network and in masses lining the nuclear membrane. In favorable preparations it has been observed to contain several nucleoli, and a diplosome has been found just outside of its longitudinal border. When the muscle cell contracts the nucleus shortens and may be bent or spirally twisted, Fig. 90. (Such nuclei have been interpreted as distortions of resting nuclei caused by the contraction of neighboring cells.)

The protoplasm of the smooth muscle cells early produces coarse fibrils called *border fibrils* [myoglia], since they tend to be at the periphery of the cell. They are said to extend from cell to cell, which is made possible by the syncytial arrangement of mesenchyma. In one interesting but unique instance, the fibrils from the mesentery of a salamander showed

FIG. 90. — NUCLEI OF SMOOTH MUSCLE FIBERS FROM THE ARTERY OF A DOG.

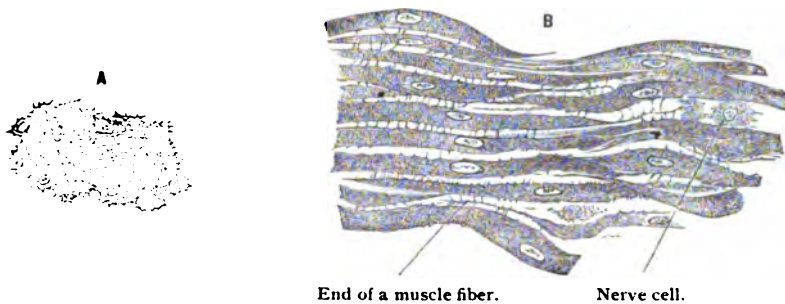

FIG. 91.—APPARENT INTERCELLULAR BRIDGES OF SMOOTH MUSCLE FIBERS.
A, Transverse section of the intestine of a rabbit. B, Longitudinal section of the intestine of a guinea pig. $\times 420$.

alternating light and dark bands, very distinct in photographs. The fibrils of cardiac and striated muscles are always banded in this way. Some investigators consider that the border fibrils are the contractile elements. Others hold that by their elasticity they cause the muscle cells to elongate after contraction, thus being an obstacle to contraction. The elongation of the relaxed muscles, either in the blood vessels or in the intestinal wall, may be accomplished by the pressure of the contents of these organs, or by the elastic connective tissue which is outside of the muscle cells. In the endoplasm of smooth muscle cells, and thus surrounded by the border fibrils, minute *inner fibrils* have been described and said to be contractile. Among them is the unaltered protoplasm. Where the fibrils diverge to pass around the nucleus, that is, at the ends of the nucleus, the granular protoplasm is most readily distinguishable. In the intestine it has been observed to contain pigment. Surrounding the smooth muscle cells there is probably a delicate cell membrane, but the nature of the structures observed is still under discussion. The cell membrane of a muscle cell is called a *sarcolemma*; its protoplasm is named *sarcoplasm*; and the entire cell is called a muscle *fiber*. *Fibril* is applied to the filaments within the fibers.

(Smooth muscle cells are bound together so that they may act in unison. They may be joined end to end by the border fibrils.) Protoplasmic bridges have been described between them (Fig. 91).

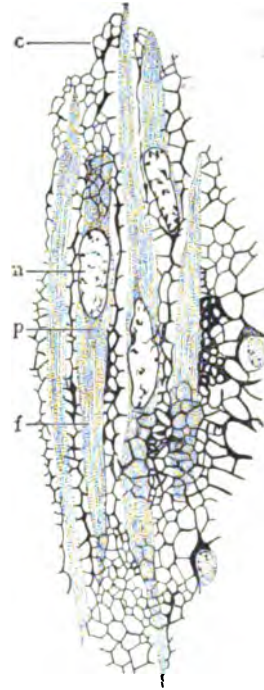

FIG. 92.—FIBROUS TISSUE IN RELATION WITH SMOOTH MUSCLE FIBERS, FROM THE BLADDER OF A PIKE. (After Prenant.)
c., Connective tissue network; n., p., f., nucleus, granular protoplasm, and fibrillar protoplasm of a muscle cell.

They are certainly closely invested by connective tissue membranes or networks (Fig. 92), consisting of white and elastic elements and extending from cell to cell. These may be formed from the protoplasmic processes of the mesenchymal muscle cells, or from distinct interspersed connective tissue cells. Tissue spaces exist in this network between the muscle fibers. The loose muscular coat of the blood vessels in the umbilical cord is a particularly favorable place for the study of fibrous tissue in relation to smooth muscle.

(In ordinary sections the student should recognize smooth muscle by the parallel arrangement of its cells, with which the nuclei correspond, and by the protoplasmic appearance of muscle substance as compared with fibrous connective tissue.) In doubtful cases Mallory's connective tissue stain may be used, making the muscle substance red and the white fiber blue. In cross section smooth muscle appears as in Fig. 93. Since the cells taper the sections near their ends are smaller than the others. Only those cut near their centers show nuclei. Between groups of muscle

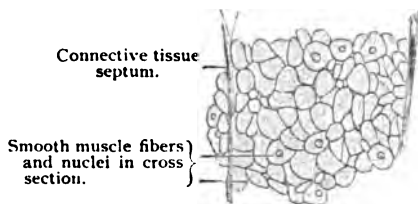

FIG. 93.—SECTION OF THE CIRCULAR MUSCLE COAT OF THE HUMAN INTESTINE. $\times 560$.

cells there are generally bands of connective tissue containing lymphatic and blood vessels, and nerves which terminate in contact with the cells in a manner to be considered later. (In describing smooth muscle the student should always record whether it is circular, longitudinal,

or oblique in relation to the organ of which it forms a part.) This relation is independent of the plane in which the organ has been sectioned, and in many small sections it cannot be determined from observation. He should add the way in which the fibers are cut, whether lengthwise or across, and this depends entirely on the way in which the sections happened to be made. It can always be observed in the specimen. Thus in Fig. 88 the student should observe an inner layer of muscle fibers cut lengthwise and an outer layer cut across. If he knows that the inner layer of intestinal muscles is generally circular, and the outer layer is longitudinal, he infers that Fig. 88 is from a *cross section* of the oesophagus. If the oesophagus had been split, the inner circular fibers would have been cut across and the outer ones cut lengthwise. Being told that Fig. 93 represents the circular layer of muscle, he can state whether it is from a transverse or a longitudinal section of the intestine.

CARDIAC MUSCLE.

Cardiac muscle begins as a mesenchyma with very broad protoplasmic connections between its cells. This syncytial condition is retained in the

Cardiac muscle may be distinguished, at sight, from all other ^{striated} muscle tissue in sections by the central position of its nuclei.

CARDIAC MUSCLE.

81

adult, cardiac muscle being a network of broad protoplasmic bands, in and near the centers of which nuclei are situated at irregular intervals (Fig. 94). The intercellular spaces are reduced to clefts occupied by a small amount of connective tissue, which is either a part of the original

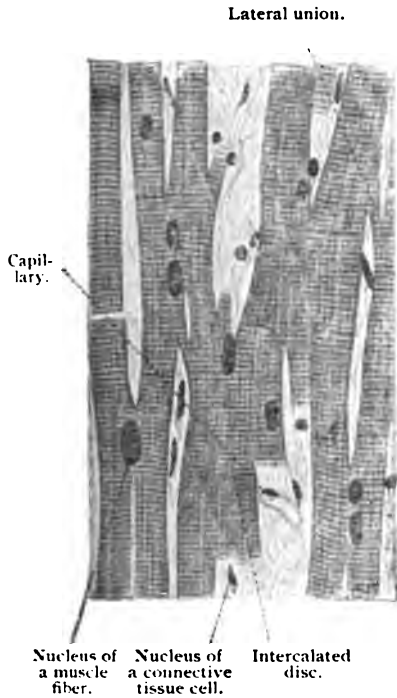

FIG. 94.—FROM A LONGITUDINAL SECTION OF A PAPILLARY MUSCLE OF THE HUMAN HEART. $\times 360$.

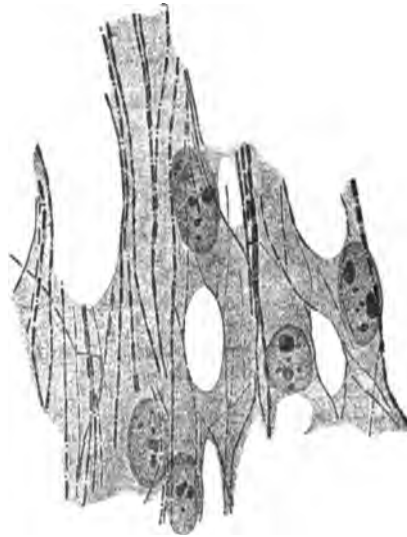

FIG. 95.—PART OF THE MUSCULAR SYNCYTIUM FROM THE HEART OF A DUCK EMBRYO OF 3 DAYS. (M. Heidenham, from McMurrich's "Embryology.")

mesenchyma or a later ingrowth accompanying the blood vessels.

(The protoplasm of cardiac muscle contains longitudinal fibrils.) Early in development they are few in number and situated near the periphery of the bands of protoplasm. They extend for considerable distances through the syncytium regardless of cell areas (Fig. 95). Their origin is a subject for speculation. It has been suggested (1) that they are bundles of ultra-microscopic *molecular fibrils*; (2) that they develop by the coalescence of granules in the hyaloplasm between the reticular network of protoplasm; and (3) that they are parts of this network, supposed to be retractile, which is irregularly arranged in ordinary cells but which in muscle cells has acquired rectilinear meshes. At first homogeneous, they soon become marked by alternating light and dark bands. They increase in number by longitudinal splitting. The protoplasm



FIG. 96.—MUSCLE FIBER OF A FROG. $\times 240$. f., Fibrillae; k., nucleus.

becomes nearly full of these fibrils, so arranged that their light and dark bands appear to form continuous stripes across the muscle fiber (Fig. 94). That the transverse striations are optical effects is shown by the readiness with which they may be broken up by the separation of the longitudinal fibrils (Fig. 96). The dark bands stain more deeply than the light ones, which perhaps is not due to chemical differences but is because they are denser, containing less water. In polarized light the dark bands are "doubly refractive" or *anisotropic* and the light ones are "singly refractive" or *isotropic*.

The finer structure of the fibrils such as occur both in cardiac and in the skeletal muscles, is shown in the diagram, Fig. 97. The light band is bisected by a slender dark one said to be continuous from one side of the fiber to the other, thus connecting the fibrils with one another. Since such a transverse membrane is not present from the first it has been suggested that it forms by lateral outgrowths of the fibrils. It is named the *ground membrane* of Krause, and is always designated by the letter Z. The light band is J. The large dark band seen with ordinary lenses



FIG. 97.—DIAGRAM OF MUSCLE STRIATIONS.

The fibrils consist of alternating dark bands, q, and light bands, j. j is traversed by the ground membrane z, and q by the median membrane m. In the right of the three muscle segments shown in the figure the bands, n, have been drawn. (The portion of j between n and z is designated a.)

is called Q. It grows lighter toward its middle part where it is sometimes crossed by the *median membrane* of Heidenhain, M. This is thought to be similar to the ground membrane Z, but more delicate. The light portion of Q through which it passes is designated H. In some highly developed muscles of insects a dark band N is found in J. It is of uncertain nature. The fiber as a whole is divided by the ground membranes which cross it, into a series of similar compartments called *muscle segments* (*sarcomeres*). Additional sarcomeres may be formed at the ends of muscle fibers; it has not been found that the median membrane can become a ground membrane, thus producing two segments from one.

The contraction of muscles corresponds in its rate with the complexity of the striae. Thus smooth muscles which are non-striated contract slowly. The more rapidly acting muscles of some invertebrates have banded fibrils but lack the orderly arrangement which produces transverse striations. The highest development of striated structure is perhaps in the wing muscles of insects which contract with great rapidity. As the

muscle cell contracts it broadens, and shortens, even to one tenth of its length when at rest (Prenant). The ground membranes approach one another (Fig. 98). It has been said that by a transfer of light substance to the dark the staining reactions are reversed, but this has been denied. The retreat of the protoplasm into capillary spaces between the dark fibrils has been described. The process is known to be most complex, involving physical (electrical) and chemical changes which are but imperfectly expressed in the histological pictures. With prolonged activity the muscle nuclei are said to shrink and to stain less deeply.

In ordinary specimens of cardiac muscles the student will observe only the alternating light and dark bands, with possibly the ground membrane Z. On changing the focus the dark bands may appear light and vice versa, but in the proper focus for adjacent nuclei and connective tissue,



FIG. 98.—FIBRILS FROM THE WING MUSCLES OF A WASP. (Schäfer.)

A, Contracted; B, stretched; C, uncontracted. The dark bands are bisected by the light stripes (H), but they do not show the median membranes (M).

FIG. 99.—INTERCALATED DISC (d) FROM HUMAN CARDIAC MUSCLE, STAINED WITH THIAZIN RED AND TOLUIDIN BLUE. THE GROUND MEMBRANES ARE LETTERED Z. (Heidenhain.)

the bands appear as has been described. At irregular intervals, in cardiac muscle only, transverse lines of another sort may be found, called *intercalated discs* and formerly known as cement lines.—*Kitt & Linnett*.

Intercalated discs are seen in Fig. 94, and as pictured by Prof. Heidenhain, in Fig. 99. He describes them as deeply staining plates almost invariably not as wide as a muscle segment. The segment in the human heart is $2\ \mu$, whereas the intercalated discs vary from 1 to $1.7\ \mu$. A disc may extend straight across a fiber, or it may be interrupted so as to form a succession of steps, usually from two to four. The discs are always

connected with ground membranes. It may be said that here and there within the cardiac muscle two successive ground membranes are closer together than usual and the fibrils in crossing such an interval become expanded and more stainable, thus making an intercalated disc. The discs have been variously interpreted, for example, as locally contracted segments; as lines where the fibrils are inserted and upon which they may pull in contracting; or as places where the fibrils may grow to form new segments, being comparable with the unbanded embryonic fibrils. The older idea that they are cell boundaries, either cement lines, or protoplasmic

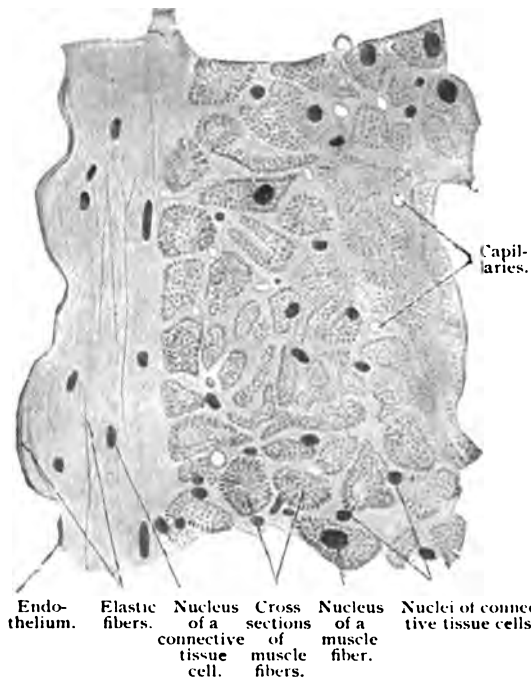

FIG. 100.—FROM A CROSS SECTION OF A PAPILLARY MUSCLE OF THE HUMAN HEART. $\times 360$.

bridges, is supported by the tendency of heart muscle to rupture along their course. They mark off irregular spaces, however, some containing more than one nucleus, and others non-nucleated. Intercalated discs should be distinguished from the cut edges of fiber, made where a branch of the syncytium extending toward the observer, passed out of the plane of section.

The nuclei of cardiac muscle are round or oval and are found near the central axes of the fibers.

As the fibrils spread out to pass around them,

often a considerable quantity of granular protoplasm may be seen, containing fat droplets and pigment granules which increase with age. A delicate membrane (sarcolemma) has been described as surrounding the cardiac fibers, and in it the ground and median membranes are said to terminate. Some of the clefts in cardiac muscle are protoplasmic (sarco-plasmic) intervals between bundles of fibrils. Others, bounded by the sarcolemma, are spaces which contain capillary vessels closely applied to the muscle. Probably always a little connective tissue intervenes between the vessel and sarcolemma. The connective tissue, which is more abundant toward the surfaces of the heart, contains tissue spaces and the nerves

which terminate in contact with the cardiac muscle fibers. Lymphatic vessels are found in the larger layers and bands of connective tissue, but they end before penetrating between the separate fibers.

Although the cardiac muscle fibers form a network, they are in layers, each having one general direction. Since the predominant direction varies in different parts of a single section it is possible to find places where the fibers are mostly cut lengthwise as in Fig. 94, and others where they are cut across (Fig. 100). Here transverse bands and intercalated discs cannot be seen. The nuclei surrounded by some protoplasm are near the centers of the fibers. The fibrils cut across appear as dots which shift about but do not disappear on focusing, since even in thin sections they are not granules but short perpendicular rods. They are arranged in radiating lines, or in clumps known as *muscle columns*. Close to the inner lining of the heart the muscle fibers may be imperfectly developed, containing only a peripheral ring of fibrils. These fibers (of Purkinje) are abundant in the sheep but are infrequent in man.

COMPARISON OF MESENCHYMAL MUSCLES.

Smooth muscles are slender mesenchymal cells containing contractile fibrils which are not banded. The cells, surrounded by a fibro-elastic network, are generally closely associated in layers. If the border fibrils actually pass from cell to cell, as has been said, then smooth muscle, like other muscle, is syncytial in nature.

Cardiac muscle is a syncytium of mesenchymal origin, consisting of broad approximately parallel branches. It contains banded contractile fibrils not limited by cell areas. It is distinguished from smooth muscle by its cross striations and by the width of its fibers; and from striated (voluntary) muscle by its mesenchymal origin, the branching of its syncytium, the central position of its nuclei, and the possession of intercalated discs.

STRIATED MUSCLE.

Striated muscle, as the term is ordinarily used, does not include the striated cardiac muscle, but only the striated muscle which develops from the epithelium of the *mesodermic segments* [protovertebrae]. The segments form a series of paired masses of cells found on either side of the medullary tube. They have been briefly described on page 22. At first they are epithelial structures bounding a part of the coelom or body cavity. Later they lose their connection with the coelom (Fig. 21) and become rounded masses of cells, each mass enclosing a cavity. From the median side of the segment, near its ventral border, a stream of mesenchymal cells is

Summary
X X

given off, which surrounds the notochord and produces the vertebral cartilages and intervertebral discs. It also extends around the medullary tube. This stream of cells is called the *sclerotome*. The rest of the segment becomes flattened and plate like, by the approximation of its lateral and medial walls. Thus the central cavity is obliterated. Fig. 101, 1, shows a cross section of such a segment. Its medial layer is called the muscle plate or *myotome*. Here the cells multiply rapidly by mitosis and become elongated lengthwise of the embryo. They are called *myoblasts* and become the striated muscle cells. The lateral layer of the segment, named the cutis plate or *dermatome*, was supposed to form only mesenchyma which became the deeper part of the skin. It also forms striated muscles, however,

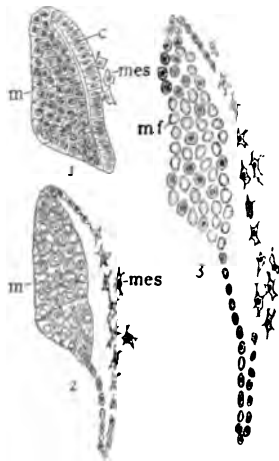

FIG. 101. — THREE MESODERMIC SEGMENTS FROM AMPHIBIAN (SIRENIDON) EMBRYOS, OF SUCCESSIVELY OLDER STAGES. (Diagrams after Maurer.)

m., Muscle plate; c., cutis plate; the former is resolved into muscle fibers, m. f., the latter in part into muscle fibers and in part into mesenchyma, mes.

and in the pig it is said to be concerned only with muscle formation. The elongated cells of the myotome become separated from one another by mesenchyma, containing blood vessels. Thus the myotome is subdivided into layers and groups of cells which shift about in various directions to become the skeletal muscles of the adult. The mesenchyma around them forms fascia and tendon, and connects with the periosteum which is often derived from the sclerotome. In the adult some of the myotomes remain quite clearly defined; thus the muscles of each intercostal space are derived from a single mesodermic segment, the ribs having developed between them. In the abdominal muscles several segments have fused. The muscles of the limbs are supposed to arise from myoblasts which have migrated into

them from the myotomes of the adjacent body wall. Apparently they come directly from mesenchyma. (All the striated skeletal muscles, however, are believed to come directly or indirectly from the epithelium of the mesodermic segments.)

In cross section the myoblasts are of rounded outline (Fig. 102), bounded by a delicate cell membrane or sarcolemma. This membrane is in close relation with processes from the adjacent mesenchymal cells and it has been said that the well defined sarcolemma of the adult is essentially a product of such cells. The myoblasts consist of granular protoplasm (sarcoplasm) with coarse fibrils near the periphery and nuclei in the central part. In a given cross section the nuclei of many of the

myoblasts will not be included. In becoming muscle fibers the myoblasts increase to a diameter of from 10 to 100 μ . (The fibrils multiply by longitudinal splitting so as to form groups of fibrils, or *muscle columns*, which in cross section are called *Cohnheim's areas*.) Fig. 103 shows four adult muscle fibers cut across, in all of which Cohnheim's areas are distinct. Often such areas are not distinguishable, however, and when present they may appear as though due to shrinkage. Between the areas is the sarcoplasm which may show "interstitial granules" of fat or lecithin. (The nuclei of striated muscle fibers, not seen in the figure, are usually flattened and close to the sarcolemma.) The fibers just described belong to the *pale* or *white* type. In the *dark* or *red* form the protoplasm is more abundant and granular, the diameter is less, the fibrils fewer, and the nuclei may be central or imbedded among the fibrils. Clearly this type

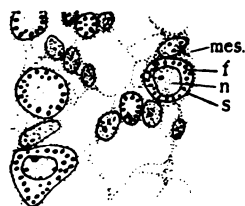

FIG. 102.—CROSS SECTION OF MYOBLASTS AND MESENCHYMAL CELLS FROM AN 18 MM. FIG.

mes., Mesenchymal cell; f., fibril; n., nucleus; s., sarcolemma, of a myoblast.

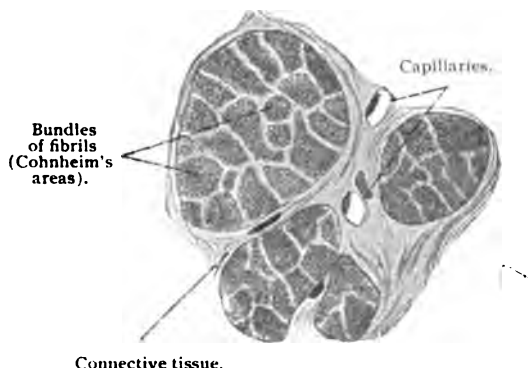

FIG. 103.—CROSS SECTION OF FOUR MUSCLE FIBERS OF THE HUMAN VOCAL MUSCLE. $\times 590$.

is intermediate between the myoblast and the pale form. The dark fibers contract more slowly than the light ones, but are less easily fatigued. They are found in the ocular muscles and in those of mastication and of respiration. In some single muscles both types with intermediate forms may be observed. Ordinarily striated muscle is of the pale type.

The mesenchyma surrounding the myoblasts becomes connective tissue. It envelops each fiber as shown in Fig. 103, and in progressively wider bands it surrounds small bundles of fibers, large groups of these bundles, and the entire muscle as shown in Fig. 104. The connective tissue layer which covers the whole muscle is the *external perimysium*; its prolongations into the muscle form the *internal perimysium*. It contains fine longitudinal elastic elements and sometimes fat, chiefly in the outer layer. Elastic substance is particularly abundant in the dia-

phragm. Lymphatic and blood vessels and nerves extend through the perimysium. The lymphatic vessels end before reaching its smaller

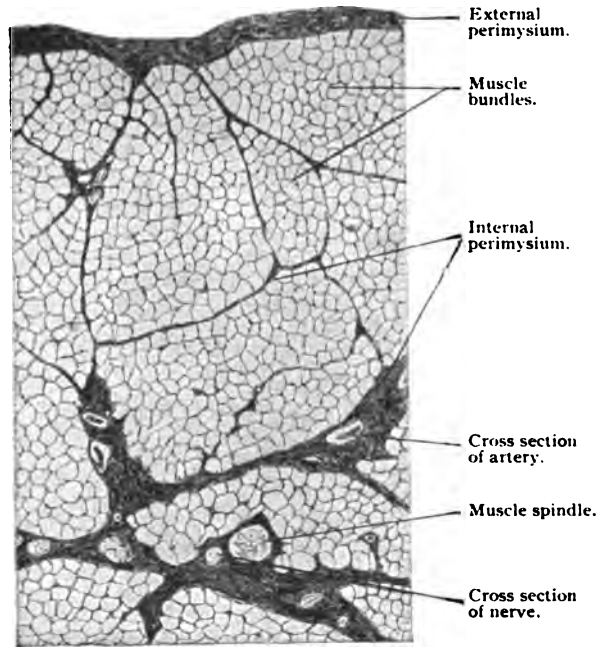

FIG. 104.—FROM A CROSS SECTION OF THE OMOHYOID MUSCLE OF MAN. $\times 60$.

subdivisions. Capillary blood vessels are found between the individual fibers, with which they tend to be parallel. The nerves, chiefly motor, terminate on the fibers. Sensory nerves are associated with the *muscle*

spindles (Figs. 104 and 105) which in cross section are small groups of slender fibers, containing many nuclei. (For further description see page 103.)

Since a adult striated muscle fibers attain a length of from 50 to 120 millimeters, complete longitudinal sections of them are seldom seen. (A single fiber contains

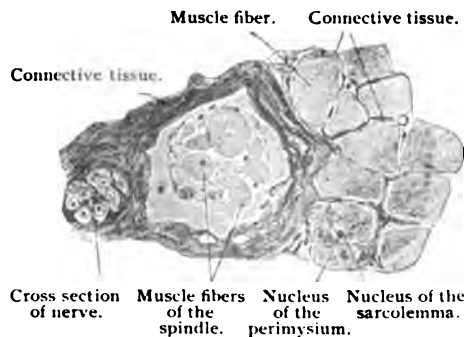

FIG. 105.—THE MUSCLE SPINDLE SHOWN IN FIG. 104. $\times 240$.

very many nuclei (scores or perhaps hundreds), generally flattened oval structures just inside the sarcolemma. Sometimes the nuclear membrane is indented by the adjacent fibrils. The sarcolemma is most clearly seen

in fresh fibers within which the fibrils have been ruptured and have drawn away from the membrane (Fig. 106). It resists acetic acid and has been considered elastic. These fibers arise from myoblasts which at first have single nuclei within their central portions. As the cells elongate their nuclei divide rapidly, at first by mitosis and later, it is said, by amitosis. It is generally denied that the adult fibers are due to a fusion of myoblasts. The first fibrils are homogeneous structures at the periphery of the cells. It has been observed that the activity of certain muscles in living embryos begins at the time that their fibrils appear. As the fibrils multiply and fill the cell the nuclei migrate toward the sarcolemma. The striations which have been described under cardiac muscle, are most perfectly developed in the voluntary muscles. All that can ordinarily be seen of them, however, is shown in Fig. 107, namely, the alternating dark and light bands, the latter bisected by the ground membrane. Sometimes, though rarely, as a result of treatment with alcohol the muscle fiber breaks into transverse discs, called *sarcous elements*, each having the thickness of a muscle segment. These elements are single layers of cuboidal blocks, one for every longitudinal fibril, and these blocks may separate from one another. Neither the elements nor their small pieces are now considered significant.

The extremities of the muscle fibers are rounded or conical, the end toward the tendon being more obtuse than the other. Near the tendon the fiber contains many nuclei both peripheral and deeply placed. They divide by amitosis and provide for lengthwise growth of the fiber. Connection with the tendon is established by the perimysium which is continuous with the tissue of the tendon. The sarcolemma ends with the muscle substance. Such striated muscle fibers as are inserted in the skin or mucous membranes may be pointed or branched (Fig. 108). Their perimysium is prolonged in the form of elastic fibers which blend with the surrounding connective tissue.

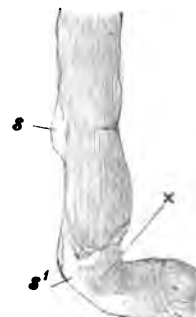

FIG. 106.—STRIATED MUSCLE FIBER OF FROG, TEASED APART IN WATER, BEING TORN AT X, AND SHOWING THE SARCOLEMA AT S AND S'.

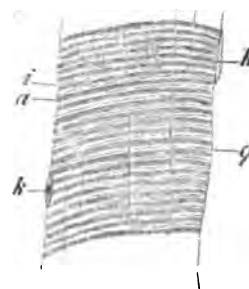

FIG. 107.—PART OF A LONGITUDINAL VIEW OF A HUMAN STRIATED MUSCLE FIBER.

a., Anisotropic; i., isotropic band; k., nucleus; g., ground membrane (Z).
× 560.



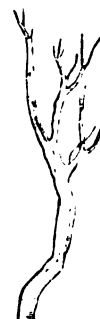

FIG. 108.—BRANCHED STRIATED MUSCLE FIBER FROM THE TONGUE OF A FROG.

The diameter of muscle fibers is greater in large animals than in small ones; it is increased by functional activity; and varies with the general nutrition so that the caliber may become perhaps trebled. It is doubtful, however, if any new striated muscle fibers develop in the adult. Some have said that they are constantly being worn out and that new ones form to take their places, developing from latent myoblasts. It seems to be generally considered that the formation of new fibers ceases in the embryo; muscle destroyed by injury is not restored in the higher animals. The origin of muscle fibers by division of those already formed, rather than by the development from myoblasts, is also generally denied.

Striated muscle occurs not only in the muscles of the limbs and body wall, but also in the ocular and ear muscles, the diaphragm, the tongue, pharynx, larynx and upper half of the oesophagus, and in parts of the rectum and genital organs.

NERVE TISSUE.

Irritability and conductivity have already been mentioned as fundamental properties of protoplasm. Response to particular irritants becomes the chief function of certain cells. Thus some cells in the eye are differentiated to react to light; some in the ear respond to sound; the taste cells of the tongue and olfactory cells in the nose are affected by solutions; tactile cells are influenced by pressure, and muscle cells contract at the stimulus of the nervous impulse. The effects of irritation may be conveyed from one part of the cell to another through its power of conduction. Thus when a muscle fiber is stimulated at one point, a wave of contraction may be transmitted along its whole extent; or when an olfactory cell is stimulated, the effects may be conveyed through a long fiber-like basal prolongation toward the brain. For the purpose of connecting these particularly irritable cells there exists a specially modified median longitudinal tract of ectoderm, the *nervous system*. Some of its cells send out slender prolongations, known as *nerve fibers*, to meet the taste cells, the auditory cells, the processes of the nasal cells, the cells of the muscle spindles or the epithelial cells of the skin, and to branch in contact with them. The effects of stimulating the various irritable cells enumerated, are conducted along these nerve fibers back to the central nervous tract. Such fibers as convey peripheral stimuli to the central system are called *afferent* or *sensory fibers*; they are the outgrowths of *sensory cells*. Another set of nerve fibers grows out from the central tract and branches in contact with muscle cells, smooth or striated. Since they transmit stimuli which cause the muscles to contract they are called *motor fibers*, and

the cells of which they are a part are the *motor cells*. The *efferent fibers*, or those which bear impulses from the central tract to the periphery, include the motor fibers, and also some which pass to the epithelium of glands to control their activity. Besides the afferent sensory and the efferent motor fibers there is a third set of *commissural cells and fibers*, serving to connect the other two. Sensory and motor cells may connect without the intervention of commissural cells, thus providing a path for the simplest form of unconscious reflex action, but often one or more commissural cells are interposed and the brain consists essentially of these cells. As the nervous impulse is transferred from cell to cell, being further removed from the primary stimulus, it is suggested that it becomes "more subjective and personal."

The nervous system, then, is a median longitudinal tract of ectodermal cells, divisible into afferent (sensory), efferent (motor), and commissural cells. The sensory and motor cells send out processes or fibers, which in bundles called *nerves* extend through the mesenchymal tissue to all parts of the body. The central tract is called the *central nervous system* and consists of the brain and spinal cord. The nerves constitute the *peripheral nervous system*. Associated with the nerves there are clumps of nucleated bodies of nerve cells, known as *ganglia*. The afferent and efferent fibers to the viscera and blood vessels, together with numerous ganglia, constitute the sympathetic nervous system. The nervous system, therefore, is composed of central, peripheral, and sympathetic portions.

DEVELOPMENT OF NERVE TISSUE.

THE CENTRAL TRACT. The ectoderm in an early stage forms a flat layer covering the embryo (Fig. 109 A). Along the axial line and extending on either side of it, the ectoderm thickens to form the *medullary plate*. The plate becomes depressed so as to make a longitudinal groove, the *medullary groove* [or neural groove] (Fig. 109 B). The dorsal edges of the groove come together and fuse, transforming it into the *medullary* [or neural] *tube* (Fig. 109 C). Thus the tube becomes separated from the general layer of ectoderm which is to form the epidermis. This medullary tube is the central nervous system. In its anterior part the cavity is transformed into a series of connected dilated spaces or *ventricles*, and its walls become very thick, thus forming the *brain*. The posterior part makes the *spinal cord*; its walls are less extensively but more uniformly thickened than those of the brain, and its cavity remains small, becoming the central canal. This canal is continuous with the ventricles of the brain and a line of division between the spinal cord and brain must be

arbitrarily drawn. The relations of the medullary tube to other structures in the embryo have been shown in Figs. 19-21, p. 19-22.

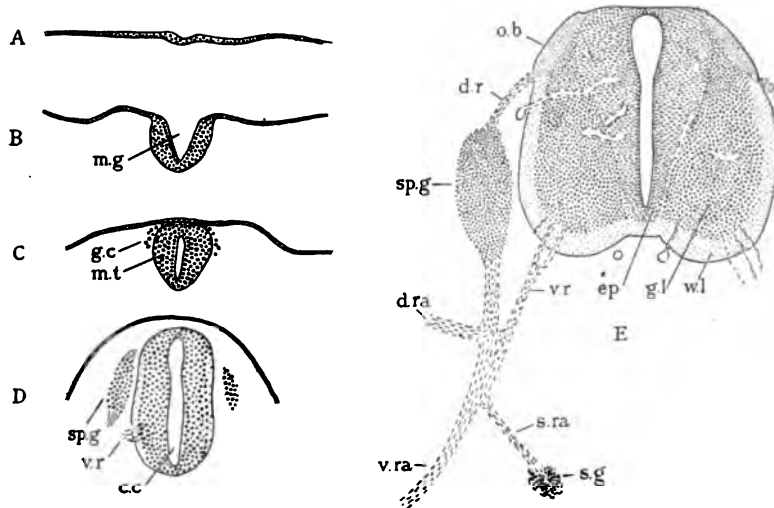

FIG. 109.—THE DEVELOPMENT OF THE NERVOUS SYSTEM AS SEEN IN CROSS SECTIONS OF RABBIT EMBRYOS: A, 7½ DAYS; B, 8½ DAYS; C, 9 DAYS; D, 10½ DAYS; E, 14 DAYS.
c. c., Central cavity; d. r., dorsal root; d. ra., dorsal ramus; ep., endodermal layer; g. c., ganglion cells; g. l., gray layer; m. g., medullary groove; m. t., medullary tube; o. b., oval bundle; s. g., sympathetic ganglion; sp. g., spinal ganglion; s. ra., sympathetic ramus; v. r., ventral root; v. ra., ventral ramus; w. l., white layer.

THE SPINAL GANGLIA. At about the time when the medullary tube separates from the epidermal ectoderm, some cells which are detached from its median dorsal portion pass down on either side of the tube, as shown in Fig. 109 C and D. Through mitotic division these cells accumulate in paired masses corresponding in number with the segments of the body. They are the *spinal ganglia*. A typical cell of a spinal

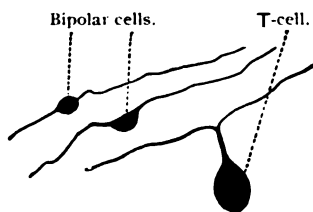

FIG. 110.—SPINAL GANGLION CELLS. THE BIPOLAR FORMS FROM A 6 DAY CHICK EMBRYO.

ganglion is at first round, but later becomes bipolar by sending out two processes, one toward the periphery and the other toward the medullary tube. These processes grow out from opposite sides of the cell (Fig. 110). With further growth the nucleated cell body passes to one side of its prolongations, with which it remains connected by a slender stalk.

These T-shaped cells are characteristic of the spinal ganglia. The fibers which grow toward the medullary tube enter its outer part and fork, sending one branch toward the brain and the other down the cord. There are many of these parallel fibers extending toward the brain so that they form distinct bundles, one on either side of the cord, known as *oval bundles* (Fig. 109, E). Since they receive acces-

sions of fibers from every spinal ganglion, they enlarge as they approach the brain. The fibers of the oval bundle branch freely at their termination and also give off *collateral branches* along their course, which enter the deep substance of the cord. The peripheral fibers from the spinal ganglia elongate through the mesenchyma, and terminate in branches applied to cells in the skin or muscle spindles, in ways to be described presently. The fibers of the spinal ganglia are essentially afferent or sensory, and they proceed from sensory cells.

THE VENTRAL ROOTS. The efferent, motor fibers arise chiefly from cells, the bodies of which remain within the central nervous system. Each of these cells sends out one long process called a *neuraxon* (axone). The neuraxons of the motor cells leave the spinal cord, near its ventral surface, in bundles which are

segmentally arranged so that they correspond with the spinal ganglia. A bundle of motor fibers joins a bundle of peripheral fibers from a spinal ganglion to form a spinal nerve. Every spinal nerve consequently has a dorsal (sensory) root, and a ventral (motor) root. The fibers from the two roots travel in the

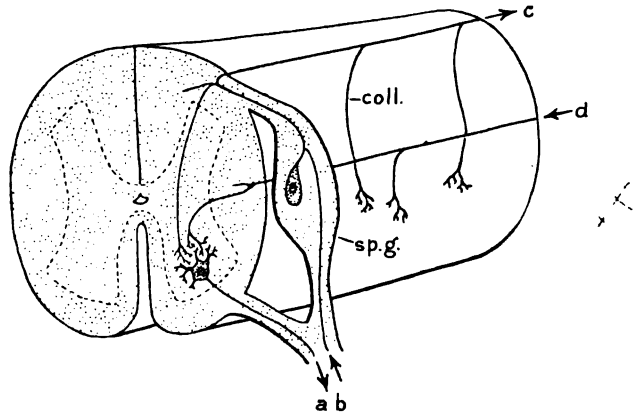

FIG. 111.

Diagram of the spinal cord, showing a motor fiber, a; a sensory fiber, b and c; and a commissural fiber, d, from the brain; coll., collateral fiber; sp. g., spinal ganglion.

same connective tissue sheath, but otherwise they remain entirely distinct. The motor fibers terminate in contact with muscle cells. Soon after a spinal nerve is formed by the junction of its roots, it divides into a dorsal ramus and a ventral ramus (Fig. 109, E). These rami are mixed nerves (containing both sensory and motor fibers) and supply the skin and muscles of the back and of the lateral body wall respectively.)

(Within the cord the motor cells send out a large number of comparatively short branching processes called *dendrites*. By means of the dendrites the motor cell is put in communication with the collateral fibers of the sensory cells, and with fibers of commissural cells coming either from other parts of the cord or from the brain. This arrangement is shown in the diagram Fig. 111. A painful stimulus transmitted along the sensory fiber, b, passes through the spinal ganglion into the cord. Through

collateral branches it may be transmitted to the motor fiber, *a*, causing a muscle to contract involuntarily. This is the reflex path. Or the stimulus from *b* may be conveyed to the brain along the fiber *c*, and be transferred to commissural cells of which *d* is a fiber extending down the cord. This also may stimulate the motor cell *a*, causing the muscle to contract voluntarily.)

The terms dendrite and neuraxon are of wide application. A nerve cell generally has a single process which differs from the others in being clear, non-granular, and sharply defined, often becoming very slender soon after leaving the cell body. It may have collateral branches, usually given off at right angles, but except at its termination its branches are relatively few. It conducts impulses away from the cell body. This process is the neuraxon. (The dendrites, which develop later, appear as granular, protoplasmic processes.) They fork and branch freely, giving the cell a great extent of exposed surface. They may serve in obtaining nutriment, as well as in providing many opportunities for contact with the processes of other nerve cells. Dendrites conduct impulses toward the cell body. In the sensory cells of the dorsal ganglion the single peripheral fiber is a dendrite of unusual form, and the fiber entering the cord is the neuraxon.)

(THE SYMPATHETIC SYSTEM develops chiefly from the visceral or sympathetic branches of the spinal nerves. A spinal nerve typically has one such branch, extending ventrally and medially toward the aorta, and ending in a clump of nerve cells (Fig. 109 E). (These cells, which constitute a sympathetic ganglion, are considered to have migrated along the nerve bundles from the spinal ganglion, or possibly from the spinal cord.) They multiply by mitosis. The successive ganglia become connected by longitudinal nerve fibers so that they form two sympathetic trunks (or cords), one on either side of the vertebral column. The ganglia of the sympathetic trunk are cervical, thoracic, lumbar and sacral. There are only three cervical ganglia, probably because some in this region have fused. (In the adult the sympathetic ganglia are each usually connected with the spinal nerves by two bundles of fibers, the white and gray rami respectively. The smaller gray ramus is said to convey fibers from the ganglion to the spinal nerve. These rami may be subdivisions of the original visceral branch.)

Besides smaller branches from the three cervical ganglia to neighboring vessels and organs, each of these ganglia sends out a large cardiac nerve, the branches of which unite to form the cardiac plexus. From this plexus and the associated cardiac ganglion the fibers continue to the heart muscle which they innervate. In the lower thoracic region the ganglia of the sympathetic trunk send out nerve bundles which unite to

2. form the *splanchnic nerves*. These pass along the sides of the aorta, in front of which they form a large plexus, the *coeliac* [or *solar*] *plexus*, associated with which is the *coeliac* [or *semilunar*] ganglion (Fig. 112). A *plexus* is a net of nerves which allows a transfer of fibers from one bundle to another; the individual nerve fibers probably do not anastomose. In the sympathetic plexuses there are usually nerve cells, called ganglion cells, often found at the angles of the network. In contact with them the nerve fibers may terminate. When these cells are very abundant the plexus becomes a ganglion. From the coeliac ganglion, fibers pass into the intestine and form a ganglionated plexus between the muscle layers, called the *myenteric plexus*. Branches from it innervate the muscles and pass on to make another plexus under the intestinal epithelium, the *submucous plexus*. Finally they come very close to the epithelium itself.

All of the nerve cells of the sympathetic system are believed to be ectodermal, and descendants of those which migrated from the spinal ganglia or central nervous system. All the sympathetic nerve fibers are processes of such cells, and they are found forming plexuses around the blood vessels and organs, including those of the intestinal tract, the bladder, kidney, suprarenal gland and spleen. Two features of the sympathetic system seem fundamental; their fibers supply the viscera, and they are so connected with peripheral ganglion cells that they act more or less independently of the central nervous system.

THE CEREBRAL NERVES. The nerves connected with the brain are not a series of similar structures like the spinal nerves. Four of them possess only ventral motor roots. Four others have dorsal sensory roots provided with ganglia, and *lateral motor roots*. Lateral roots emerge just ventral to, or beneath the dorsal roots. Their fibers are the neuraxons of cells, the bodies of which remain within the central nervous system. Lateral root fibers occur as far down the cord as the sixth cervical ganglion. Instead of entering the corresponding cervical nerves, however, these fibers unite to form a bundle which passes along just outside of the spinal cord, through the foramen magnum into the skull where it becomes the accessory portion of the vagus nerve. Below the sixth cervical ganglion the lateral root elements have not been demonstrated. (It has been suggested that they pass out in the dorsal roots, and that they form parts of the ventral roots.)

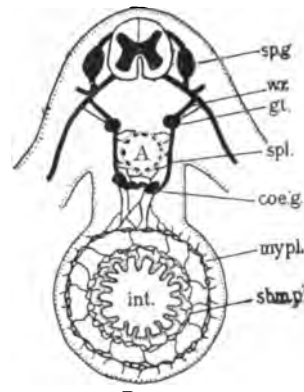

FIG. 112.

Diagram of the sympathetic system in its relation to the intestine. *int.*, aorta; *sp. g.*, spinal ganglion; *w. r.*, white ramus; *g. l.*, ganglion of the sympathetic trunk; *spl.*, splanchnic nerve; *coe. g.*, coeliac ganglion; *my. pl.*, myenteric plexus; *subm. pl.*, submucous plexus.

In the diagram Fig. 113, based upon the nerves in a 12 mm. pig embryo, the roots, ganglia, and fundamental branches of the cerebral nerves are indicated. The ventral roots have been shaded by lines. The *hypoglossal*, *abducens*, *trochlear* and *oculomotor* nerves are ventral roots only, the first going to muscles of the tongue and throat, the other three supplying muscles of the eye. The trochlear nerve is unique in having its neuraxons pass to the upper side of the brain and cross to the opposite side before emerging. Four cerebral nerves are mixed, consisting of dorsal and lateral roots. Beginning posteriorly these are the *vagus* (its motor part being

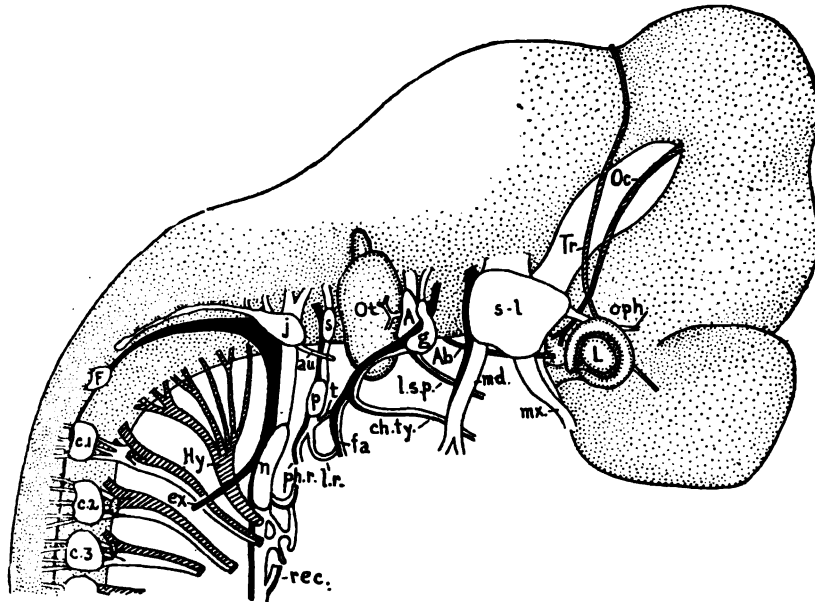

FIG. 113.—THE CEREBRAL NERVES OF A 12 MM. PIG, NAMED IN THE ORDER OF THEIR OCCURRENCE BEGINNING ANTERIORLY, WITH THEIR GANGLIA AND CHIEF BRANCHES.

Olfactory (not developed). *Optic* (fibers in the stalk of the eye, the lens of which is marked L). *Oculomotor* (Oc.). *Trochlear* (Tr.). *Trigeminal*.—semilunar ganglion (s-l); ophthalmic (oph.), maxillary (mx.) and mandibular (md.) branches. *Abducens* (Ab.). *Intermedius*.—geniculate ganglion (g.); its ganglion being later divided into a vestibular ganglion and a spiral ganglion. It supplies the otocyst (Ot.). *Glossopharyngeal*.—superior (s.) and petrosal (p.) ganglia; tympanic (t.), lingual (l.r.) and pharyngeal (ph.r.) branches. *Vagus*.—jugular (j.) and nodose (n.) ganglia; auricular (au.) and laryngeal branches, rec. being the recurrent nerve; the main stem proceeds to the stomach. Its accessory portion has an external ramus (ex.). *Hypoglossal* (Hy.). Frobie's rudimentary hypoglossal ganglion (F.) sometimes sends fibers to the hypoglossal nerve. c.1, c.2, c.3, cervical nerves.

called the accessory nerve), the *glossopharyngeal*, the *intermedius* (its motor part and its largest branch forming the facial nerve), and the *trigeminus*. In the diagram the lateral roots are in solid black and the dorsal roots are not shaded. The accessory nerve is seen passing up the spinal cord to join the vagus. A part of its fibers turn aside in the external ramus, ex, to supply the trapezius and sterno-cleido-mastoid muscles; others remain with the vagus to supply pharyngeal muscles, and to pass down the body to the stomach. The vagus and the glossopharyngeus each have two ganglia,

one above the other. The lower ganglia occur near the epidermis of the embryo in positions said to correspond with the epibranchial sense organs of fishes. These organs do not develop in man, but the ganglia are permanent structures. Closely united with the geniculate ganglion of the intermedius is the ganglion of the acoustic nerve. The latter is a purely sensory nerve to the ear. By some comparative anatomists it is considered a part of the intermedius. In the trigeminus it is to be noted that the lateral root joins the mandibular division only. The peculiar optic and olfactory nerves will be considered with the sense organs.

The sympathetic system in the head supplies the smooth muscles of the blood vessels and iris, together with parts of the pharyngeal mucous membranes and the salivary glands; it sends fibers into the periosteum. The plexuses around the large blood vessels are continuous with the sympathetic plexuses of the neck. Although the cerebral nerves do not have any regularly arranged sympathetic or visceral rami, all of them, except the olfactory, optic, and acoustic, are said to communicate with the sympathetic system. In the head there are four sympathetic ganglia, the *ciliary*, *sphenopalatine*, *otic* and *submaxillary*, all of which are connected with the trigeminal nerve. They develop later than the semilunar ganglion from which their cells may migrate. The sphenopalatine, otic, and submaxillary ganglia are also connected with the intermedius and may receive cells from the geniculate ganglion. The otic further receives the continuation of the tympanic branch of the glossopharyngeus.

STRUCTURE OF NERVE TISSUE.

In the following sections the structure of nerve fibers and of nerves will be considered first; then the sensory and the motor endings; next the ganglia, spinal and sympathetic; and finally the spinal cord as illustrating the tissue of the central nervous system.

NERVE FIBERS. The peripheral processes of nerve cells generally appear as slender homogeneous strands varying in diameter. The smallest are found in connection with the sympathetic system and near the terminations of the spinal nerves; the largest fibers are the portions near the cord of those which have the longest course. There is no characteristic difference in diameter between sensory and motor fibers.

With special methods it has been clearly shown that the nerve fiber consists of longitudinal *fibrils* imbedded in a protoplasmic *neuroplasm*. The fibrils begin in the cell body. At the origin of the neuraxon they may appear as if gathered into one coarse stiff fibril which distally is resolved into a bundle. The fibrils are supposed to divide but presumably they do not form networks. When the fiber branches the fibrils separate into

corresponding groups. They are considered to be the essential conducting element of nerves, but it is known that conduction occurs in protoplasm in which fibrils cannot be demonstrated.

(As the fibers in the embryo grow out from the central nervous system they form bundles, in and around which there are numerous nuclei. Opinions differ as to whether these nuclei belong with the mesenchymal



FIG. 114.—NON-MEDULLATED NERVE FIBERS. X 400.
(After Schäfer.)

cells through the meshes of which the nerve is growing, or with ectodermal cells carried along from the spinal ganglia or cord. In either case they are called *sheath cells*, and are "so closely applied to the fibers that it becomes a matter of judgment to decide whether the fibrils are surrounded by or imbedded in the sheath cells." Therefore some writers have thought that the nerve fiber was not the outgrowth of a single cell, but was produced by the end to end anastomosis of many sheath cells, each of which formed that portion of the nerve fiber which it enclosed. Since the fiber may be a meter long and perhaps ten thousand times the diameter of the cell body from which it comes, such an assumption seems plausible; nevertheless it is not sustained by recent embryological investigations.

The cells applied to the nerve fiber may unite and thus surround it with a delicate homogeneous sheath called the *neurolemma* [sheath of Schwann]. Some fibers in the adult, especially in the sympathetic system, possess only a sheath of this sort, and they are called *non-medullated fibers* (Fig. 114). Other fibers in the sympathetic system and near the nerve terminations may be sur-

rounded only by ordinary connective tissue; these are *non-medullated fibers without a neurolemma* [naked axis cylinders]. (Non-medullated fibers of the sympathetic system are often called Remak's fibers.) The fibers of the spinal nerves are generally characterized by a deposit of *myelin*, found between them and the neurolemma. The fibers with a myelin sheath are called *medullated*, and the fibers themselves within the myelin sheath, whether they are dendrites or neuraxons, are called *axis cylinders*.

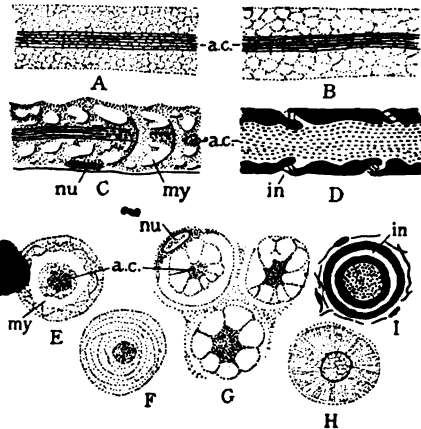

FIG. 115.—MEDULLATED NERVE FIBERS.
A-D, Longitudinal sections; E-I, cross sections. (A, B, after Gedoelst; C, E, F, after Hardesty; D and I, osmic acid preparations, after Prenant and Scymonowicz; G, alcoholic preservation, after Koelliker; H, picric acid preservation, after Schäfer.) a.c., Axis cylinder; in., incisure; my., myelin; nu., nucleus of the neurolemma.

Myelin is a mixture of complex fats and lipid substances, some of which are combined with sugar. Like fat it is dissolved by ether and blackens with osmic acid. It exists as an emulsion, and appears very white macroscopically. Between the myelin globules there is a network of neurokeratin, a substance unstained by osmic acid and not dissolved by ether. Fig. 115, A and B, show the neurokeratin network after treatment with ether, surrounding the axis cylinder, *a.c.* The meshes vary greatly in diameter, becoming coarse with the rapid post mortem coalescence of myelin droplets. Fig. 115, C, shows a heavier framework which toward the right of the figure tends to form conical layers, the axis cylinder penetrating their apices; in E a cross section of C is drawn showing a myelin vacuole, *my*, encircling the fiber. In specimens stained with osmic acid (D), the myelin is very dark and the framework light. The latter is prominent only in oblique lines called *incisures* [or *Lantermann's segments*]. The lines seen on the opposite sides of the fiber are interpreted as optical sections of a cone of neurokeratin. A cross section of D through an incisure would appear as in I. Successive incisures may point in opposite directions. They do not all represent perfect cones, but in that form they are characteristic post mortem figures. Fig. 115, F, G, and H, show other cross sections of medullated fibers in which the neurokeratin is arranged radially or in concentric layers.

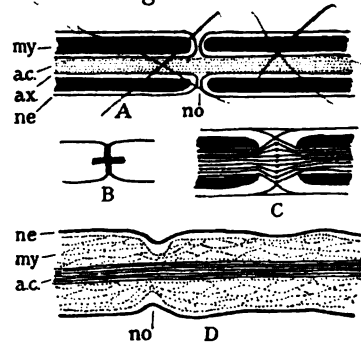

FIG. 116.—NODES.

A, Diagram of the intracellular explanation of myelin; B, the cross obtained with silver nitrate; C, the biconical enlargement (after Geddes); D, intercellular myelin (after Hardesty); a.c., axis cylinder; ax., axolemma; my., myelin; ne., neurolemma; no., node.

At regular intervals the myelin sheath is more or less interrupted by *nodes* [of *Ranvier*]. The intervals vary from $80\ \mu$ to a millimeter, being shorter in growing fibers and in the distal portions of adult fibers. The branching of medullated fibers occurs at these nodes. Fig. 116, A, an osmic acid preparation, illustrates one interpretation of the myelin and nodes, according to which the sheath cells are thought to be wrapped around the axis cylinders, and to contain within them the myelin which develops like fat in the mesenchymal cells. The nodes (A, *no*) are at the junction of two sheath cells, and there the outer cell membrane or neurolemma is continuous with the *axolemma* or inner cell membrane, the latter being in contact with the axis cylinder. It accords with this view that the neurolemma usually has but a single nucleus, found midway between two nodes. Surrounded by very little protoplasm it occupies a depression in the outer surface of the myelin.

(When nerve fibers are treated with a solution of silver nitrate a precipitate occurs at the nodes and spreads along the axis cylinder forming a cross (Fig. 116, B). This has been interpreted as indicating a penetrable intercellular substance at the nodes through which nutriment has access to the fiber.) Silver nitrate sometimes causes a transverse banding of the axis cylinder, which is considered artificial and without significance. In crossing the node the fibrils may spread apart forming a "biconical enlargement." As shown in C, the fibrils in the midst of the enlargement have been said to be thickened. The same figure suggests that the neurolemma is not continuous with an axolemma but passes the node without interruption. (This is clearly shown in D, where the myelin layer also, though constricted, is unbroken. The myelin has therefore been regarded as an exoplasmic part of the axis cylinder. The inter-fibrillar substance

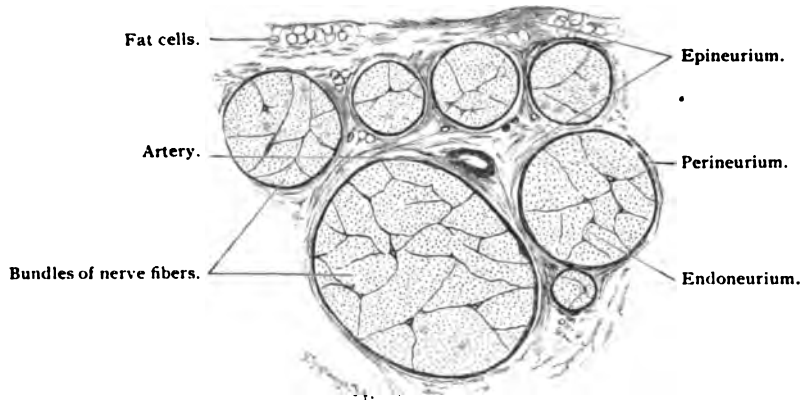

FIG. 117.—MEDULLATED NERVE. PART OF A CROSS SECTION OF THE HUMAN MEDIAN NERVE. X 20.

of the nerve fiber has been said to present many characteristics of myelin. The close relation of myelin to the cylinder is shown in "peripheral degeneration." When a nerve is severed, that portion of the axis cylinder which is cut off from the cell body from which it grew, degenerates by fragmentation. The myelin at the same time breaks up into drops of a different chemical nature which later disappear. The sheath cells multiply. Recently it has been stated that the myelin should be considered an intercellular substance due to a transformation of tissue fluid by the joint activity of the axis cylinder and sheath cells. It first appears in the embryo as vesicles attached to the nerve fiber. These unite to form a nodular or beaded layer which later becomes smooth. The axolemma is considered a condensation of the myelin framework such as occurs also just beneath the neurolemma. The myelin itself is said to be derived from the blood.)

NERVES are bundles of nerve fibers enveloped in connective tissue sheaths. According to the nature of their constituents they are classed as *medullated* and *non-medullated*, a distinction which the student should remember to record.

The spinal and cerebral nerves consist mostly of medullated fibers of varying diameter ($2-20\ \mu$), scattered among which are a few that are non-medullated. Medullated nerves are white in reflected light. They are surrounded by loose connective tissue [the epineurium] which contains lymphatic and blood vessels, and small nerves, and has many elastic fibers. It extends around the entire nerve and between the several well defined bundles of which a large nerve consists (Fig. 117). Each of these bundles is covered by a dense lamellar layer of flattened connective tissue,

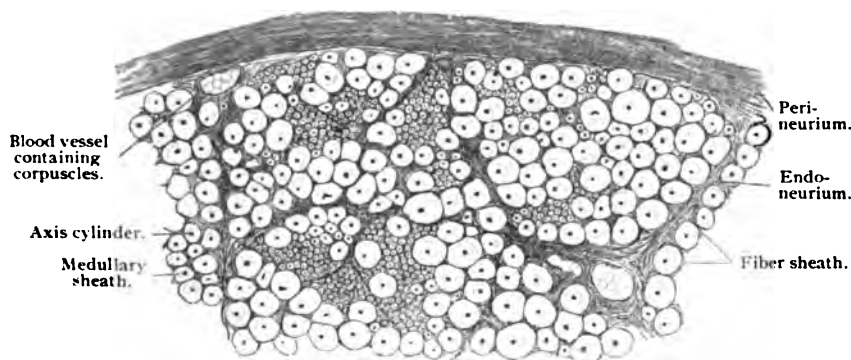

FIG. 118.—MEDULLATED NERVE. PART OF A CROSS SECTION OF THE HUMAN MEDIAN NERVE. $\times 220$.

called the *perineurium* (Fig. 118). The cells in the perineural layers are in contact with one another along their borders so that on surface view they resemble a mesothelium. The perineurium sends septa into the nerve bundle and becomes continuous with the connective tissue which, outside of the neurolemma, surrounds each individual nerve fiber [Henle's sheath]. The inner extensions of the perineurium may be called internal perineurium (or endoneurium). The perineurium contains capillaries, generally parallel with the nerve fibers, and tissue spaces, but no lymphatic vessels. The outer sheaths of the nerves are continuous with the dura mater of the cord and brain.

The large sympathetic nerves vary in color. The splanchnic nerves contain many medullated fibers and are whiter than the nerves of the plexuses. Medullated fibers in the latter are few and very slender. Non-medullated nervous tissue is gray. A part of the medullated fibers of the sympathetic nerves come directly from the spinal nerves, and a part are medullated processes of the sympathetic ganglion cells. Small non-

medullated nerves are shown in Fig. 119; A represents a nerve which is easily recognized by the two large nerve cells which it contains; B is a bundle of fine fibers containing a few nuclei, probably of connective tissue.

The recognition of small nerves in ordinary sections may be facilitated by remembering that they are fibrous bundles extending through con-

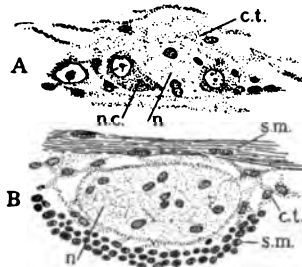

FIG. 119.—NON-MEDULLATED NERVES, FROM A CAT'S INTESTINE.

A, From the submucous and B, from the myenteric plexus. c. t., Connective tissue; n., sympathetic, non-medullated nerve fibers; n. c., nerve cell; s. m., smooth muscle.

nective tissue and found in the same situations as the vessels. The latter are tubes lined with endothelium. Sometimes they are filled with corpuscles (Fig. 118) but the corpuscles never appear fibrous and usually stain unlike anything else in the specimen. Nerves differ in texture from the white fiber of connective tissue, which forms a diffuse network or layer instead of occasional distinct circumscribed bundles.

SENSORY ENDINGS. The way has already been described, in which ectodermal cells become detached from the medullary

tube to form spinal and cerebral ganglia, afterwards becoming bipolar and then T-shaped, sending a long dendrite through the nerve bundle to the periphery. Soon after it leaves the cell body, this process becomes surrounded by the neurolemma and myelin sheath. Its branches are very few until it nears its distal end when it forks repeatedly at the nodes. Finally it loses its sheaths and is resolved into many small fibers which terminate in contact with epithelial, connective tissue or muscle cells. These terminal branches of the dorsal root fibers are the sensory nerve endings. Apart from those of the special sense organs, to be described with the eye, ear, etc., they are as follows.

Free nerve endings. Sensory nerves to the epithelia, such as the epidermis, or that which forms part of the mucous membrane of the mouth, or the corneal epithelium, lose their myelin sheaths and divide repeatedly in the connective tissue just beneath. The un-sheathed slender fibers thus formed pass between the epithelial cells where they ramify further, and terminate with pointed or club-shaped ends (Fig. 120). Such *free endings* are too delicate to be seen in ordinary preparations. Sometimes the terminal fibers in the lower layers of the epidermis expand into crescentic structures called *tactile menisci* (Fig. 121). An epidermal cell, the base of which rests upon a



FIG. 120.—FREE NERVE ENDING, IN EPITHELIUM. GOLGI PREPARATION. (After Retzius.)

meniscus, may thereby be modified so that it is larger and clearer, having a more vesicular nucleus, than those around it. Cells thus differentiated are called *tactile cells*.

(The sensory nerves to muscles similarly may end freely, or may be in special relation with modified muscle fibers.) In the former case (Fig. 131, *sensory fibers*) the nerves become non-medullated and their fibers arborize extensively, terminating in long slender filaments between the muscle cells. The specially modified muscle fibers in contact with which sensory nerves end, constitute the *muscle spindles* (Fig. 105, p. 88). These are bundles of from 3 to 20 muscle fibers, 1 to 4 mm. long, varying in width from 80 to 200 μ . They are surrounded by a thick connective tissue sheath or capsule, continuous with the perimysium and described as divided into an inner and an outer portion by a considerable tissue space filled with fluid. (The muscle fibers of the spindle are distinctly striated toward their tapering and very slender ends.) In their middle

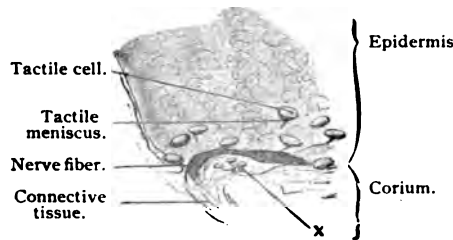

FIG. 121.—FROM A VERTICAL SECTION OF THE SKIN OF THE GREAT TOE OF A MAN TWENTY-FIVE YEARS OLD. $\times 240$.

The outlines of the cells and the nuclei of the epidermis can only be indistinctly seen. x, Tactile cells in the corium, resting upon the ramifications of a delicate nerve fiber.

portions the striations are obscure; there the sarcoplasm is abundant and the muscle nuclei are numerous. Three or four nerves terminate in each muscle spindle. Their connective tissue sheaths blend with the perimysial capsule, and they branch and lose their myelin as they pass through this capsule to the muscle cells. They may encircle the muscle fibers of the spindle, forming spirals or rings (as in the upper part of Fig. 122) or they may form a panicle of branches with enlarged club-shaped ends. Muscle spindles are not found in the muscles of the eye, pharynx, larynx, and oesophagus, the muscles of expression, the diaphragm and the ischio- and bulbo-cavernosus muscles. They are especially numerous in the muscles of the hand and foot. (The nerves of the spindles are stimulated by pressure caused by the contraction of adjoining muscle fibers.)

In tendons there are said to be free nerve endings, but the sensory fibers which terminate in *tendon spindles* are better known. These are small portions of the tendon, from 1 to 3 mm. long, 170 to 250 μ wide,

containing many nuclei and staining more deeply than the surrounding tendon. They are enclosed in sheaths of ordinary connective tissue.

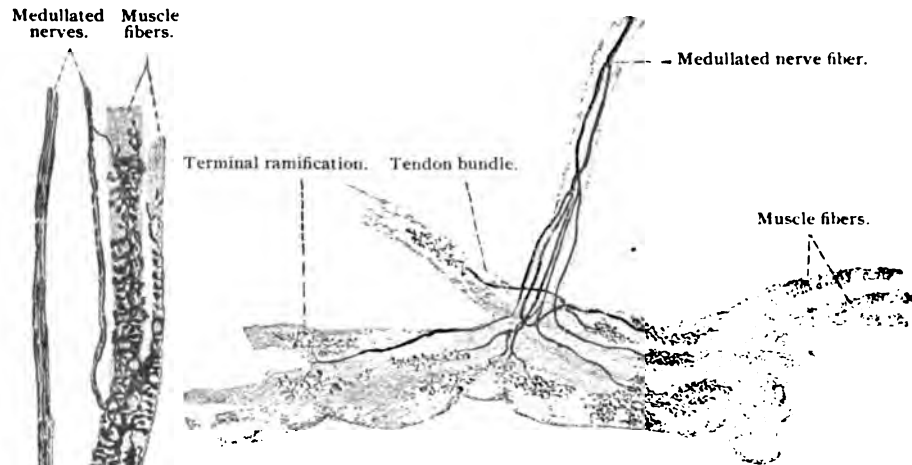

FIG. 123.—TENDON SPINDLE OF AN ADULT CAT. $\times 80$.

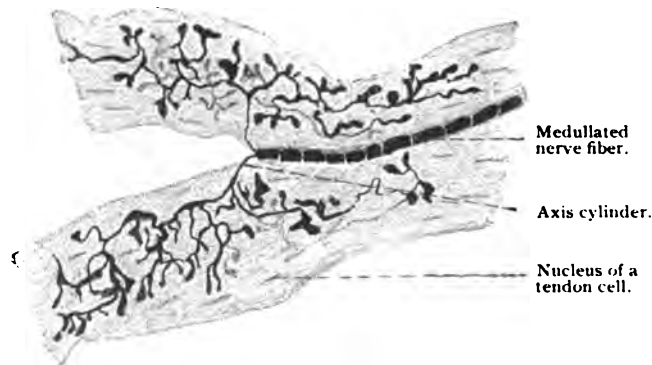

FIG. 124.—THE LEFT PORTION OF FIG. 123. $\times 345$.

The few nerve fibers which terminate in a tendon spindle lose their sheaths and branch freely, ending in club-shaped enlargements (Figs. 123 and 124). They are found in all tendons and serve to transmit the sensation of tension, being active in connection with coördinated movements.

FIG. 122.—MUSCLE SPINDLE OF AN ADULT CAT. $\times 135$.

In connective tissue, sensory nerves may either end free or surrounded with a connective tissue capsule. In the subcutaneous tissue near the coils of the sweat glands, and in the corium of the fingers and toes, there are *terminal cylinders* [of Ruffini] which resemble tendon spindles in the

way that the nerves ramify (Fig. 125). These cylinders lack the distinct capsules which characterize the nerve *corpuscles*.

Terminal corpuscles are nerve endings consisting of a coarse nerve fiber or knot of small branches surrounded by a semifluid intercellular substance (which is granular in preserved tissue) and enclosed in a connective tissue capsule. The terminal ramifications of the nerve show irregular swellings or *varicosities*, such as are found along terminal nerve fibers generally and which are not considered artificial. Some authorities describe the interlacing terminal branches as ending blindly, but others believe that they unite so as to make a network. Often more than one fiber enters a corpuscle and it has been suggested that they include afferent and efferent fibers. Generally the connective tissue sheaths of the entering fibers blend with the capsule of the corpuscle, and the myelin sheaths are lost just inside the capsule. Terminal corpuscles have been grouped as *tactile*, *genital*, *bulbous*, *articular*, (*cylindrical*), and *lamellar*.

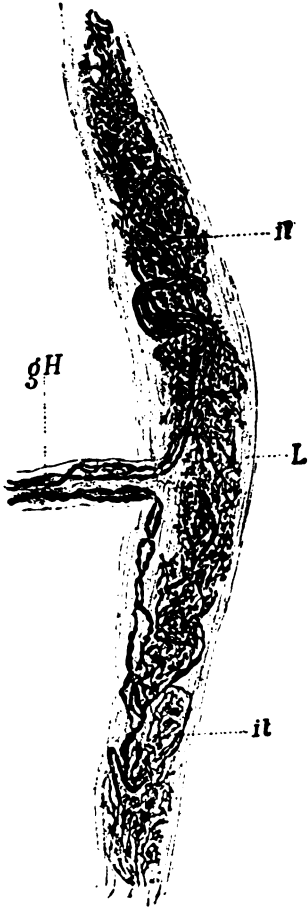

FIG. 125.—TERMINAL CYLINDER. (After Ruffini, from Ferguson's Histology.)

gH, Medullary sheath; il, terminal ramifications of the axis cylinder; L, connective tissue.



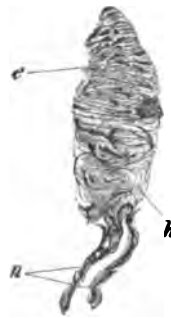

FIG. 126.—TACTILE CORPUSCLE FROM A PERPENDICULAR SECTION OF THE GREAT TOE OF A MAN TWENTY-FIVE YEARS OLD. $\times 560$.

n, Medullated nerve fibers; e, varicosities; h, connective tissue sheath. The nuclei are invisible.

Tactile corpuscles [of Meissner] are elliptical structures, 40–100 μ long and 30–60 μ broad (Fig. 126). They are characterized by transverse markings due to the corresponding elongation of their capsule cells and nuclei. From one to five medullated fibers enter the lower end of a tactile corpuscle, losing their sheaths on entering. Some fibers may pass straight

through the axis of the corpuscle, the others making spiral turns about them before breaking up into numerous varicose branches. Tactile corpuscles are found in certain of the connective tissue elevations (*papillae*) just beneath the epidermis, being especially numerous in the soles and palms (23 in 1 sq. mm.) and at the finger tips; also "in the nipple, border of the eyelids, lips, glans penis and clitoris."

Genital corpuscles are large, round or oval bodies 60-400 μ long

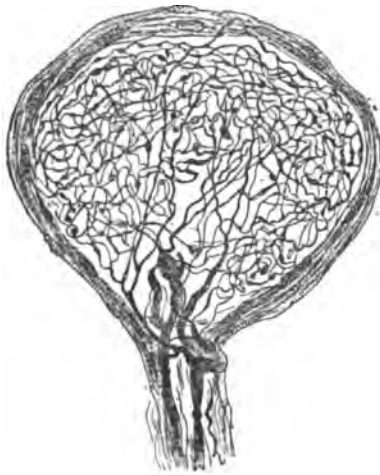

FIG. 127.—GENITAL CORPUSCLE FROM THE GLANS PENIS OF MAN. METHYLENE BLUE STAIN. (After Dogiel, from Böhm and von Davidoff.)



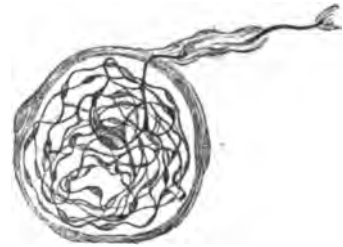

FIG. 128.—BULBOUS CORPUSCLE FROM THE CONJUNCTIVA OF MAN. METHYLENE BLUE STAIN. (After Dogiel, from Böhm and von Davidoff.)

(Fig. 127) which may receive as many as ten nerve fibers. These ramify and send branches to neighboring corpuscles and also to the epidermis. The genital corpuscles are deeply placed beneath the epithelium of the glans penis and clitoris and the adjoining structures.

Bulbous corpuscles [of Krause] are smaller than the genital corpuscles and are most numerous (1-4 in a sq. mm.) in the superficial connective

FIG. 129.—CYLINDRICAL CORPUSCLES, FROM INTERMUSCULAR SEPTUM OF CAT. METHYLENE BLUE STAIN. (Huber.)

tissue of the glans penis and clitoris. Similar structures, either round or oval, are found in the conjunctiva and "edge of the cornea, in the lips and lining of the oral cavity, and probably in other parts of the corium." They vary in length from 20 to 100 μ ; they have thinner capsules and receive fewer nerves than the

genital corpuscles which they resemble (Fig. 128). The articular corpuscles, found near the joints, belong in the same category.

Cylindrical corpuscles [cylindrical end bulbs of Krause] contain a single axial nerve fiber with few or no branches, terminating in a knob-like or rounded extremity (Fig. 129). The fiber is surrounded by a semifluid

substance, sometimes described as an inner bulb, and this is enclosed in a few concentric layers of cells which are continuous with the sheath of the nerve. Cylindrical corpuscles are found in the mucous membrane of the mouth and in the connective tissue of muscles and tendons.

Lamellar corpuscles [Pacinian corpuscles] are macroscopic elliptical structures, 2-4.5 mm. long and 1-2 mm. wide (Fig. 130). They may have as many as fifty concentric layers of flattened capsule cells between which there are spaces containing fluid. A single large nerve fiber enters one end of the corpuscle and loses its myelin as it traverses the lamellae. It extends through the semifluid inner bulb without obvious branches, sometimes being flattened and band-like; it may fork at its further end or form a coil of branches. Special methods have shown that the axial fiber may possess many short lateral branches ending in knobs, and that one or more delicate fibers may enter (or leave) the corpuscles in addition to the large one just described; they form a net surrounding the axial fiber. A small artery may pass into the corpuscle beside the nerve and supply the lamellae with capillaries. Lamellar corpuscles are abundant in the subcutaneous tissue of the hand and foot and occur in other parts of the skin, in the nipple, and in the territory of the pudendal nerve; they are found near the joints (particularly on the flexor side) and in the periosteum and perimysium, the connective tissue around large blood vessels and nerves, and in the tendon sheaths; also in the serous membranes, particularly in the mesenteries. As they are usually cut obliquely or transversely the student should expect to find the lamellae completely encircling the inner bulb.

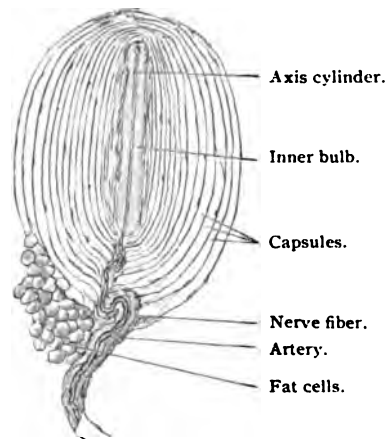

FIG. 130.—SMALL LAMELLAR CORPUSCLE FROM THE MESENTERY OF A CAT. $\times 50$.
The cells lining the capsules can be recognized by their shaded nuclei. The myelin of the nerve fiber may be traced to the inner bulb.

MOTOR ENDINGS. The motor nerve endings are the terminations of efferent nerves in contact with smooth, cardiac or striated muscle fibers. The nerves to the smooth muscles are a part of the sympathetic system. They are non-medullated fibers which branch repeatedly, forming plexuses. From the plexuses very slender varicose fibers proceed to the muscle cells, in contact with the surface of which they end in one or two terminal or lateral nodular thickenings. Probably each muscle cell receives a nerve termination. Except that the nerve endings in heart muscle are a little

larger, often provided with a small cluster of terminal nodules, they are like those of smooth muscle. They belong with the sympathetic system. The accessory fibers of the vagus which enter the cardiac plexuses, are not known to terminate upon the muscle fibers.



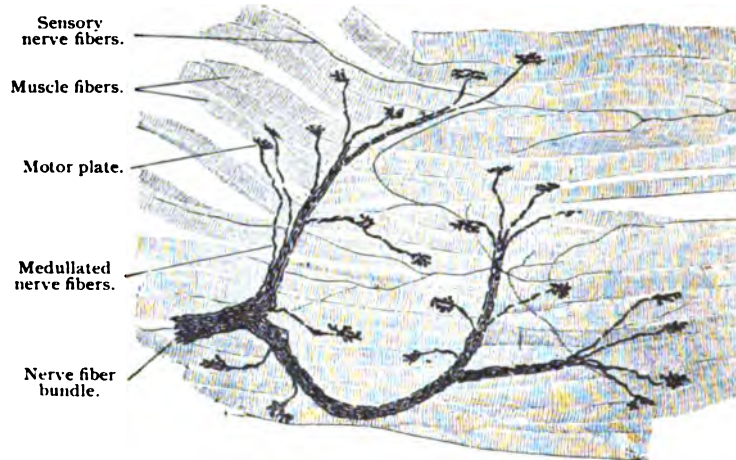

FIG. 131.—MOTOR NERVE ENDINGS OF INTERCOSTAL MUSCLE FIBERS OF A RABBIT. $\times 150$.

Striated muscles are innervated by the neuraxons of the ventral roots, which grow out from cell bodies remaining within the central system. These neuraxons, as medullated fibers, extend through the spinal and certain cerebral nerves to the muscles. They form plexuses of medullated fibers in the perimysium, from which branching medullated fibers pass on to the muscle (Fig. 131). Each muscle fiber receives one of these branches, or sometimes two placed near together.

They are usually implanted near the middle of the muscle fiber. The connective tissue sheath of the nerve blends with the perimysium; the neurolemma is said to be continuous with the sarcolemma, the nerve having become attached to the embryonic muscle fiber before the sarcolemma had developed. Under this

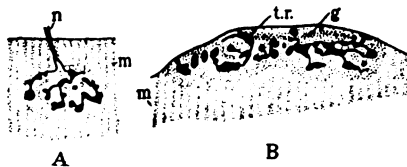

FIG. 132.—MOTOR PLATES.

A, Surface view, from a guinea pig; B, vertical section, from a hedgehog. (After Böhm and von Davidoff.) g., Granular substance of the motor plate; m., striated muscle; n., nerve fiber; t. r., terminal ramifications of the nerve fiber.

membrane the myelin sheath ends abruptly, and the fiber ramifies in a granular mass considered to be modified sarcoplasm. It may contain muscle nuclei. This granular mass with the nerve ending appears as a distinct elevated area, estimated to average from 40 to 60 μ in diameter, and has been named the motor plate. A surface view and a section of a motor plate are shown in Fig. 132.

GANGLIA. The ganglia are enlargements, usually macroscopic, occurring in the course of the peripheral or sympathetic nerves. They always consist of nerve fibers between which there are rows or rounded groups of the bodies of nerve cells. Nerve cell bodies vary in diameter from 4 to 150 μ . Thus they include some of the largest cells in the body. Each has a single round or oval nucleus which appears vesicular because of its small amount of chromatin. It contains usually one large round nucleolus. These nuclei are so characteristic that the student should soon learn to recognize them. Near the nucleus the centrosome has been detected, sometimes represented by a number of granules; but mature nerve cells never divide and if destroyed they cannot be replaced. In ordinary

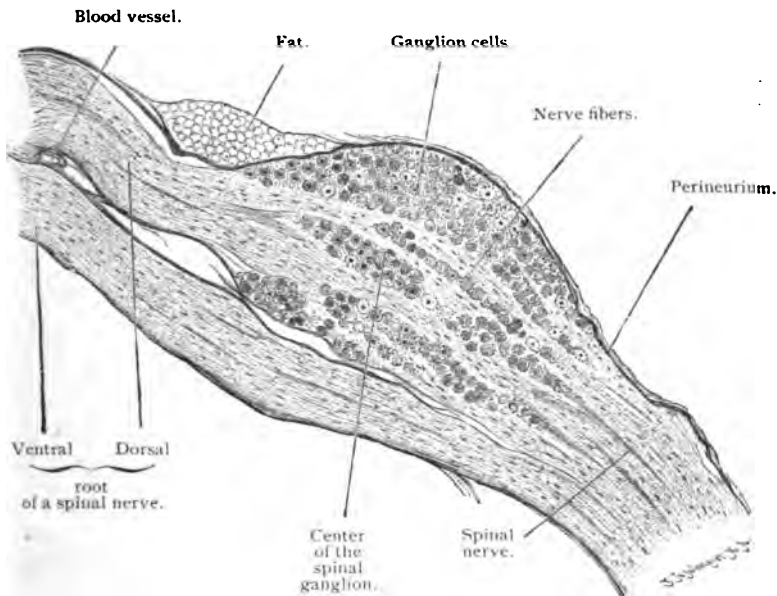

FIG. 133.—LONGITUDINAL SECTION THROUGH A SPINAL GANGLION OF A CAT. $\times 18$.

specimens the protoplasm is densely granular. There is no cell membrane. Except in the embryo, nerve cells all have one or more processes; and according to the number of these, one, two, or several, they are designated unipolar, bipolar, and multipolar respectively. The processes cannot be traced in ordinary specimens because of their thick entanglement with those of other cells. In studying them the special methylene blue and silver (Golgi) methods are employed. If pieces of very fresh nerve tissue are placed in a dilute solution of methylene blue, after an hour or more the processes of certain cells are stained so that they can be followed satisfactorily. By Golgi's silver method a black precipitate occurs in and on

individual nerve cells, following their branches to their smallest subdivisions, whereas similar adjoining cells are entirely unaffected. This extraordinary method is of the greatest value, but it is capricious and the silhouettes produced are in part coarse and artificial appearances.

The ganglia are surrounded by connective tissue sheaths, continuous with the perineurium, which send prolongations into their interior to invest the cell bodies and fibers. They contain an abundance of blood vessels so that a cell body may be surrounded with capillaries. The spinal and sympathetic ganglia will be described in turn.

Spinal ganglia are found on the dorsal roots of spinal nerves; similar

Cross section of medullated nerve fibers.

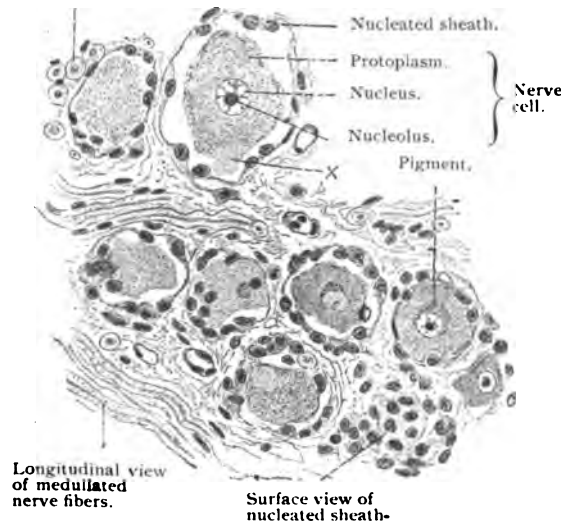

FIG. 134.—FROM A CROSS SECTION OF THE SEMILUNAR GANGLION OF MAN. $\times 240$. The cell processes cannot be seen. At X the protoplasm of the ganglion cell has retracted and simulates a process. In the axis of the transversely cut nerve fibers the axis cylinders are seen in section.

structures occur on the dorsal roots of the cerebral nerves. The general relations of the cell bodies and fibers are shown in Fig. 133, a longitudinal section through the dorsal and ventral roots. Fig. 134, from the semilunar [Gasserian] ganglion of the trigeminus, shows the component structures on a large scale. In the upper part of the figure there are characteristic nerve cells such as have the T-shaped process, the development of which from bipolar cells has already been described. The processes are not seen in the section. Each of these cell bodies is surrounded by a nucleated capsule said to be continuous with the neurolemma of its fiber. Fig. 135 shows one of these cell bodies containing canaliculi which have been regarded as nutritive passages from the exterior, and as secretory or

excretory vacuoles. Fig. 136 is a similar cell containing a reticular network within its protoplasm. Nerve fibers branch over the outer surface of ganglion cells, forming pericapsular and pericellular nets or baskets, and have been said to penetrate the protoplasm. This, however, is denied, and such formations as are represented by Fig. 136 are thought not to pass outside of the cell. Ganglion cells often contain areas of yellow or brown fatty pigment granules which increase with age.

The results of special investigations of the course of the dorsal ganglion fibers, made by the methylene blue method, are shown in the diagram, Fig. 137. The large round cells (1) give rise to a single spirally twisted process which begins at the apex of a conical elevation on the cell body. The spiral fiber has a neurolemma and acquires a myelin sheath. It may give off collateral branches (2). At the first or second node, sometimes further on, it divides into

a *cellulipetal* or afferent branch, which is an axis cylinder with a peripheral sensory ending, and a *cellulifugal* or efferent branch which enters the spinal cord (Fig. 111). The cellulipetal fiber may have a branch in the dorsal ramus and another in the ventral ramus (2); and the cellulifugal fiber may



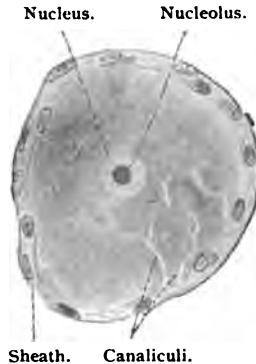

FIG. 135. — SPINAL GANGLION CELL OF AN ADULT CAT. $\times 430$.

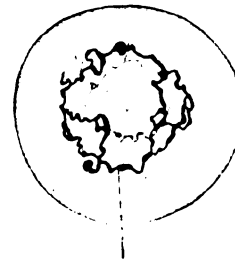

FIG. 136. — SPINAL GANGLION CELL OF A NEWBORN KITTEN. (Copied after Golgi.)

fork near the cell body (3) or at some distance from it (2). Besides the large cells there are similar smaller ones, the fibers from which have little or no medullary sheaths (4). It is to be noted that in all these forms the cell bodies become virtually appended to single fibers, which in relation to the central nervous system are afferent.

A second type of cell, which occurs less frequently, is the round unipolar form (6) the process of which divides into many medullated branches. After losing their myelin these form pericapsular and pericellular ramifications around the cell bodies of the first type. Each of the latter is in relation with branches from several cells of the second type. A third form is a multipolar cell with two medullated fibers which are thought not to pass beyond the limits of the ganglion (7).

Fibers from sympathetic cells enter the ganglion from the periphery and branch about the blood vessels and cells of the second type. Through

the cells of the second type a few sympathetic fibers are put in communication with a large number of T-cells. Apparently in mammals there are no fibers which traverse the spinal ganglion without entering into relation with its cell bodies. The observation that there are types of spinal ganglion

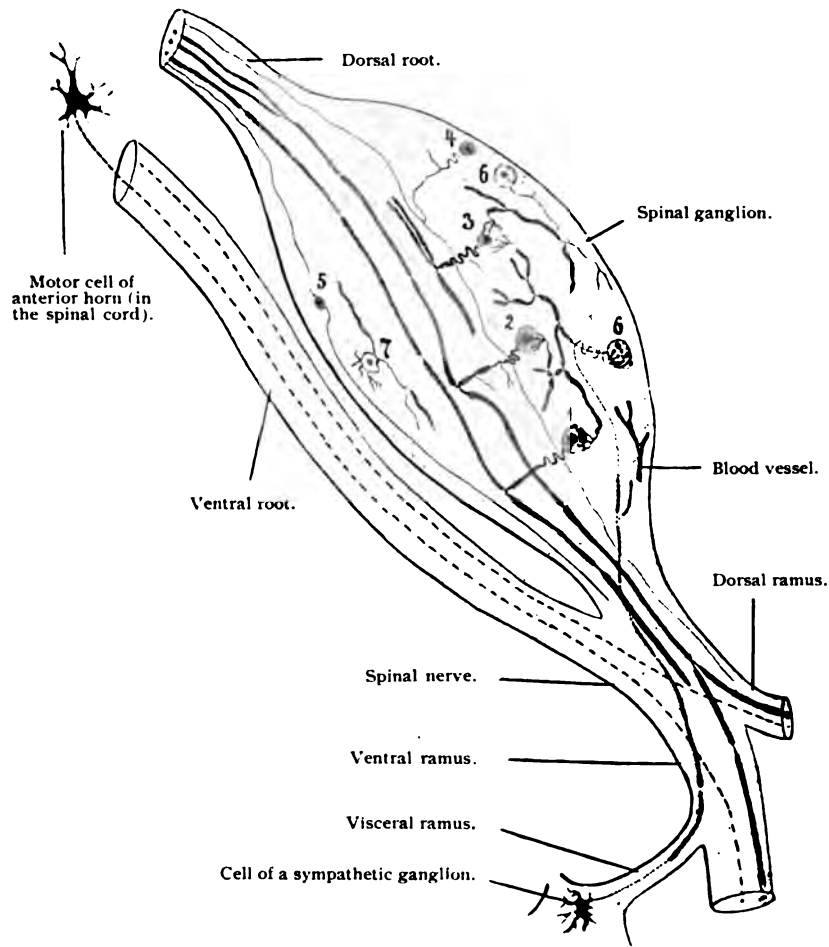

FIG. 137.—DIAGRAM OF THE NERVOUS ELEMENTS OF A SPINAL GANGLION, BASED UPON METHYLENE BLUE PREPARATIONS.

The sensory fibers are represented by continuous lines, the sympathetic fibers by dotted lines, the motor fibers by linear series of dashes. The medullary sheaths of the motor fibers of the ventral root have not been drawn.

cells with processes confined within the ganglion, and that some of the cells have non-medullated fibers, accords with the fact ascertained by counting, that the ganglion may contain about six times as many cells as there are medullated fibers in the dorsal root.

Sympathetic ganglia consist of smaller cell bodies, often pigmented,

and sometimes having two nuclei, and of fibers some of which merely traverse the ganglia. The cells are enveloped in nucleated sheaths. They include three types of multipolar cells shown in Fig. 138. Most of the cells are of rounded oval form, often flattened, having stellate spiny dendrites and a non-medullated neuraxon with very slender collateral

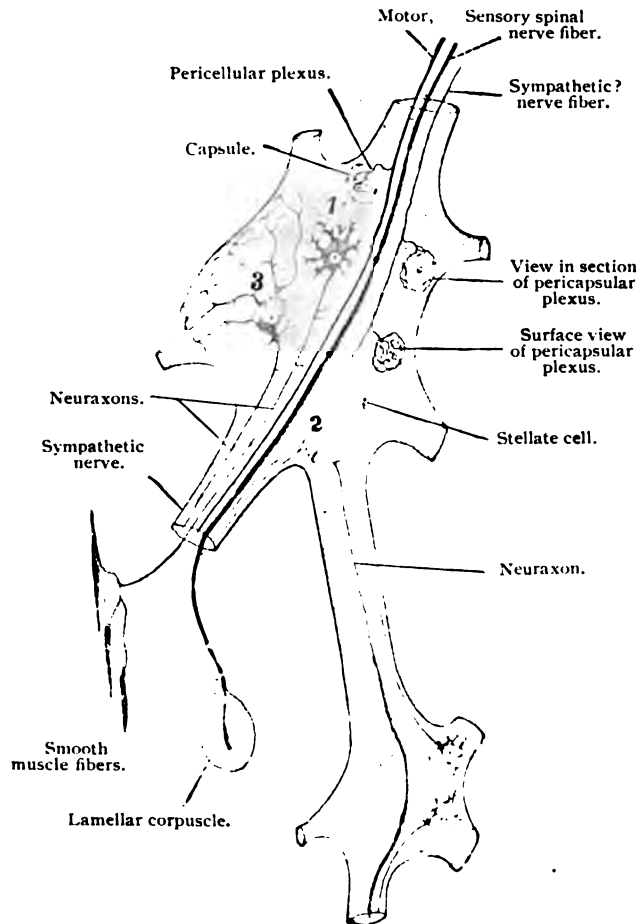

FIG. 138.—DIAGRAM OF THE ELEMENTS OF TWO SYMPATHETIC GANGLIA, BASED UPON METHYLENE BLUE PREPARATIONS.

branches (1). These are motor cells, and their neuraxons terminate in contact with smooth muscle cells. The second type (2), possibly sensory, includes rounded polygonal cells with slender dendrites which extend in the sympathetic nerves even to the neighboring ganglia. Their neuraxons may acquire myelin sheaths at some distance from the cell body or may remain non-medullated. They pass to other ganglia but their termination

is unknown. Cells of the third type (3) are few in the large ganglia and are not found in small ones. They have long dendrites which form a "general peripheral plexus" but do not extend beyond the limits of the ganglion. Their neuraxons enter the sympathetic nerves as non-medullated fibers, the destination of which is unknown. Sympathetic ganglia contain also stellate connective tissue cells, and *chromaffine cells* to be considered presently. The ganglia may be traversed by sensory medullated fibers to lamellar corpuscles, and by medullated motor fibers which lose their myelin sheaths and have non-medullated collateral branches. The motor fibers and their collaterals terminate in rather coarse pericellular ramifications about the sympathetic cells of the motor type. There are other nerve fibers, non-medullated and varicose, which form pericapsular plexuses, and these are considered to be branches of sympathetic cells.

Paraganglia are masses or cords of cells which originate in the embryonic sympathetic ganglia, and are characterized by being colored yellowish brown by preserving fluids containing chromic acid or chromium salts. The cells are therefore called *chromaffine* (meaning that they have an affinity for *chromium*, and not, like 'chromatic material,' for coloring matters generally). The paraganglia are either closely or slightly connected with the sympathetic nerves. In the latter case they are applied to large vessels, and in the fetus, between the branches of the spermatic vessels, to the paroophoron and paradidymis. The *glomus caroticum* at the bifurcation of the carotid artery, and the *glomus coccygeum* associated with the median sacral artery, are knots of vessels both of which contain clumps of chromaffine cells. The organs discovered by Zuckerkandl at the origin of the inferior mesenteric artery may be classed with them. Single chromaffine cells, or small groups of them, occur diffusely in the sympathetic ganglia and nerves. The entire medulla of the suprarenal gland in the higher vertebrates is composed of them. Since the extract of such cells, on intravenous injection, causes a marked increase in the blood pressure, the chromaffine cells are considered to secrete into the blood a specific substance which maintains the normal tonus of the vessel walls.

SPINAL CORD (*Medulla spinalis*). *Development.* The early development of the medullary tube has been shown in Fig. 109, p. 92. The tube at first consists of separate cells but these soon unite to form a syncytium. Those nuclei of the syncytium which border upon the central canal divide repeatedly by mitosis and many of them are forced outward radially. The protoplasm of the syncytium increases more rapidly than the nuclei, and forms a non-nucleated network at the periphery of the tube; this is the *white layer* [sometimes called mantle layer]. The fibers

from the spinal ganglia enter its dorsal portion and grow up and down the medullary tube through its meshes, thus forming the oval bundles. Meanwhile the nucleated layer becomes divisible into two portions, a thick *ependymal layer* composed of undifferentiated cells around the central canal; and a *gray layer* [mantle layer] composed of cells which have moved outward and become partly differentiated. The gray layer is at first triangular, being thick ventrally and narrow dorsally. It consists of two sorts of cells, the *neuroglia cells* (glia cells), which are the cells of the protoplasmic syncytium; and the *nerve cells* (in their young stage, called *neuroblasts*), which are imbedded in the neuroglia network and send out processes to ramify among its meshes. The neuraxons of the motor cells grow out from neuroblasts in the ventro-lateral part of the gray layer; after crossing the white layer, they pass out of the medullary tube as fibers of the ventral roots. This stage of development is shown in Fig. 109, E. Blood vessels are seen growing into the tube under the dorsal roots and near the ventro-median line. They carry some connective tissue cells with them, to mingle with the neuroblasts and neuroglia, both of which are ectodermal.

Fig. 139 represents a later stage in which the form of the adult cord is clearly suggested. The walls of the dorsal portion of the central canal have fused and disappeared so that the canal is reduced in size.

It is surrounded by an ependymal layer which is becoming thinner, since its cells are being added to the gray layer faster than they are replaced by mitosis of the inner cells. The gray layer in the preceding stage showed two ventral protuberances, one on each side. These extend the length of the cord and are known as the *ventral columns* [horns]. In the present stage in addition to these, there are two *dorsal columns* [horns] which have been formed by the dorsal proliferation of the ependymal layer. As a whole the gray is shaped like an H. That portion which extends from side to side beneath the central canal is the *ventral gray commissure*. The white layer has become wider. Its neuroglia network has a predominant radial arrangement. Nuclei are found in its strands of neuroglia which

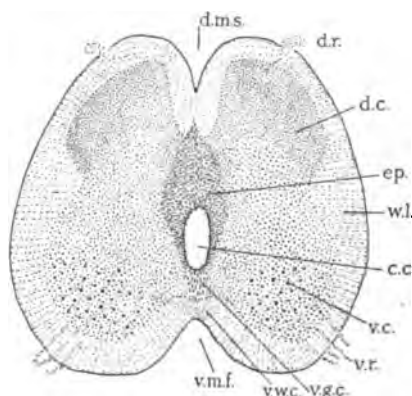

FIG. 139.—SPINAL CORD OF A RABBIT EMBRYO OF 20 DAYS.

c. c., Central canal; d. c., dorsal column; d. m. s., dorsal median sulcus; d. r., dorsal root; ep., ependymal layer; v. c., ventral column; v. g. c., ventral gray commissure; v. m. f., ventral median fissure; v. r., ventral root; v. w. c., ventral white commissure; w. l., white layer (lateral funiculus).

have become fibrous, but it lodges no nerve cell bodies. It is permeated with the processes of nerve cells, the bodies of which remain within the gray layer, or the spinal ganglia. On the outer surface of the cord there are longitudinal grooves which form the boundaries of certain subdivisions of the white layer. These grooves are the *dorso-median sulcus*; the *dorso-lateral sulcus*, along which the dorsal roots enter the cord; the *ventro-lateral sulcus*, along which the ventral roots leave the cord; and the *ventro-*

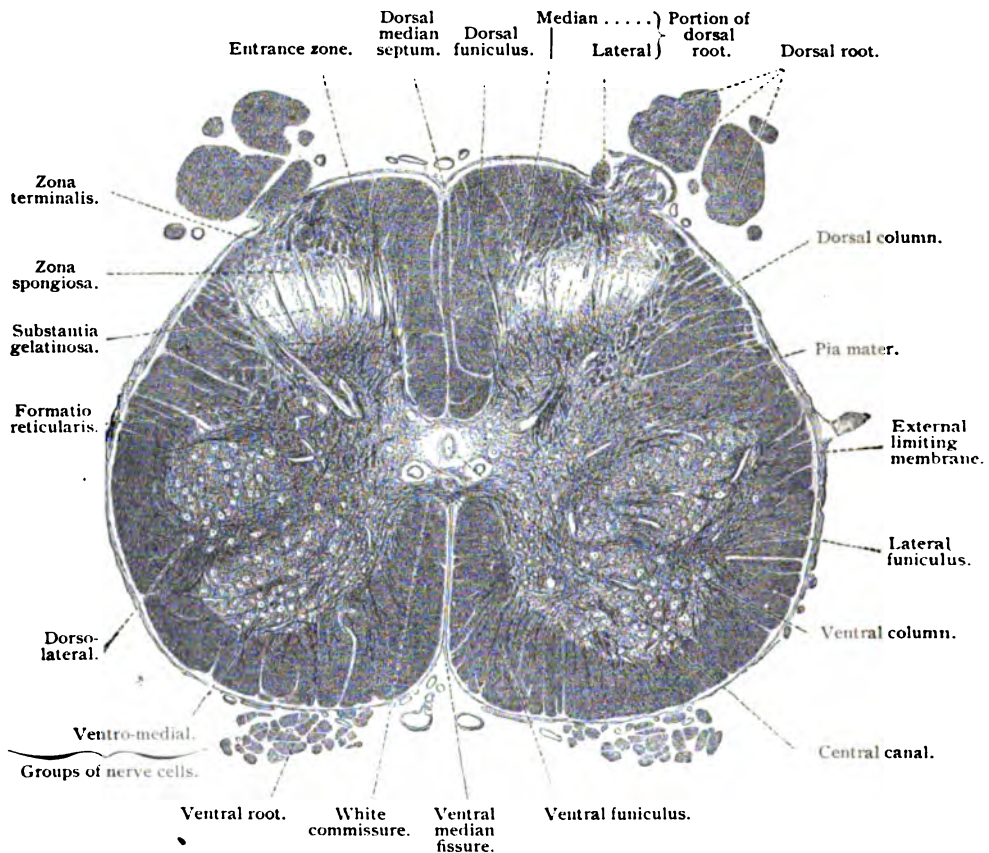

FIG. 140.—CROSS SECTION OF THE LUMBAR ENLARGEMENT OF THE HUMAN SPINAL CORD. $\times 8$.

median fissure, which unlike the others becomes a very deep narrow depression. Between these four grooves the white substance on either side of the cord forms the *dorsal*, the *lateral*, and the *ventral funiculi*. Each dorsal funiculus receives the entering fibers from the dorsal roots on one side of the cord; it represents the oval bundle which has enlarged and been folded in toward the median dorsal line. Later a *dorsal median septum* becomes more evident separating the two dorsal funiculi. Ven-

trally there is a narrow layer of white substance extending from one side of the cord to the other; this is the *ventral white commissure*.

In the adult cord (Fig. 140) the central canal is usually reduced to a cavity 0.5 to 1.0 mm. broad; sometimes it is obliterated. The canal is surrounded by the *ependyma* which appears as a single layer of neuroglia cells. Around the ependyma is the *central gray substance*, containing special neuroglia cells to be described later. In addition to the ventral gray commissure of the younger stage, there is now a *dorsal commissure*, by which the vertical portions of the gray H are united dorsal to the central

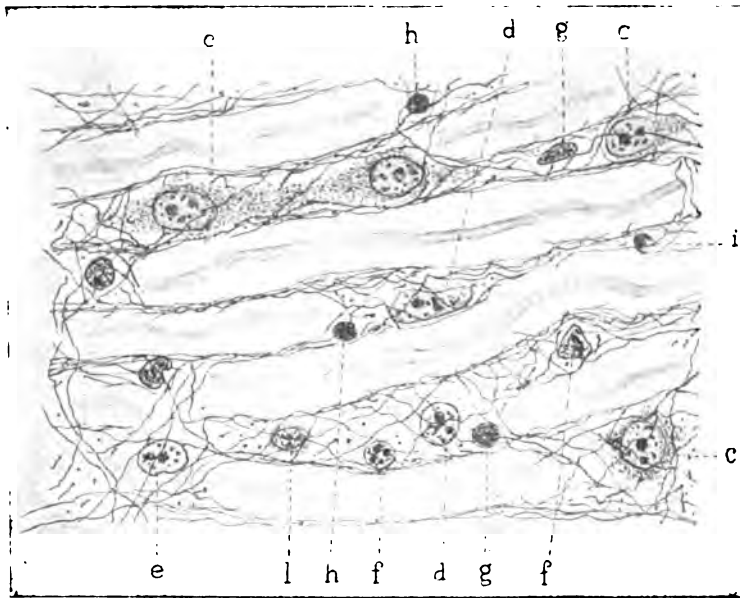

FIG. 141.—NEUROGLIA CELLS AND FIBERS FROM THE SPINAL CORD OF AN ELEPHANT. (*Hardesty*,—from Ferguson's Histology.)

The letters indicate the neuroglia cells. l., a leucocyte. Benda's stain. $\times 940$.

canal. Besides the dorsal and ventral columns, a *lateral column* may now be recognized as a bulging of the ventral column on a line with the central canal. Lateral columns are most evident in the upper thoracic part of the cord. On the lateral side of the dorsal column there is a network of strands of gray substance called the *reticular formation* (formatio reticularis). Near the dorsal commissure in the dorsal column there is an important group of nerve cell bodies named the dorsal nucleus [column of Clark]. ('Nucleus' is a term applied to many such groups of cell bodies in the brain.) The dorsal nucleus extends through the thoracic cord and is well defined in the anterior lumbar portion; it is not wholly absent

from other parts of the cord. Toward the tip of the dorsal column there is a macroscopic, apparently gelatinous mass called the *gelatinous substance* (*substantia gelatinosa*); and dorsal to this there occur successively the *spongy zone*, and the *terminal zone* (*zona spongiosa* and *zona terminalis*). The latter consists chiefly of nerve fibers running lengthwise of the cord. The dorsal median septum, generally described as formed of compressed strands of neuroglia, is well marked; it resembles the ventral median fissure since the walls of the latter have been brought so close together.

Structure of the cord. From the preceding account of the development and topography of the cord, it is evident that there are three layers to be examined, the white layer, the gray layer, and the ependyma; these may be considered in turn.

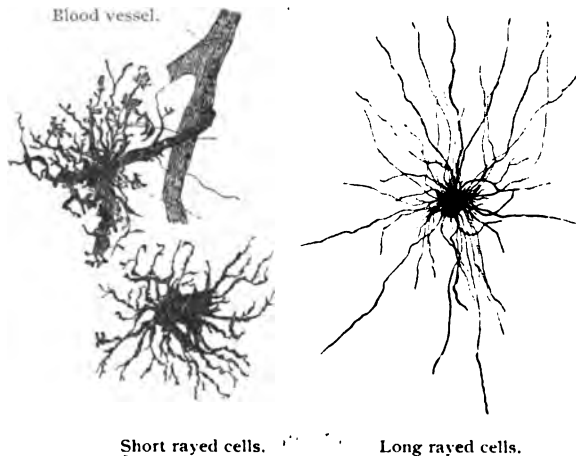

FIG. 142.—NEUROGLIA CELLS FROM THE BRAIN OF AN ADULT MAN. GOLGI METHOD. $\times 280$.

The white substance [matter] consists of a syncytial framework of neuroglia through which pass blood vessels, and nerve fibers mostly medullated. The myelin sheaths of the latter produce the very white macroscopic appearance of this layer when freshly cut. The nature of the neuroglia syn-

cytium is seen in the longitudinal section, Fig. 141. Stiff fibrils have developed in its exoplasm, and they are continuous from one cell territory to another. As the nerve fibers which occupy the neuroglia meshes increase in number, and in size by becoming medullated, the neuroglia nuclei surrounded by protoplasm are compressed into stellate forms (Fig. 144, A). In the Golgi preparations they appear as in Fig. 142, and are described as long rayed, and short rayed or mossy cells. These forms represent clumps of neuroglia fibers, sometimes clogged with precipitate, in the center of which there may or may not be a nucleus. Fig. 143 shows the appearance of the neuroglia net in ordinary sections. Over the outer surface of the cord it makes a dense feltwork, generally free from nerves. It has been called the external limiting membrane. Outside of it is a very vascular connective tissue layer, the *pia mater*. The

figure shows a prolongation of the pia mater, containing blood vessels, into the white substance. It has not been established beyond doubt that such ingrowths of connective tissue may not take part in forming supporting tissue around the nerves.

The nerve fibers of the white substance vary in diameter, the coarsest being found in the ventral and the lateral parts of the dorsal funiculi; the finest are in the median parts of the dorsal and lateral funiculi. Elsewhere coarse and fine ones are intermingled. Their general direction is parallel with the long axis of the cord. Like other nerve fibers they consist of neuroplasm and fibrillae. Most of them are medullated and in cross section the myelin often forms concentric rings. Although a few observers have described nodes it is generally considered that there are no nodes in the central nervous system.

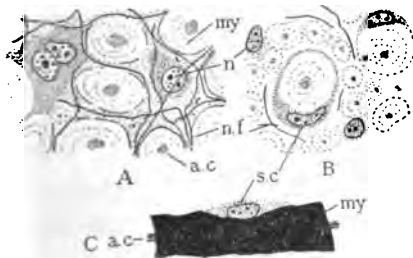

FIG. 144.

A. Neuroglia cells and nerve fibers from a cross section of the spinal cord of an elephant. B. Neuroglia cells, nerve fibers and sheath cells, from the spinal cord of a pig, 2 weeks after birth. C. Isolated fiber from the cord of 21 cm. pig embryo, stained with osmic acid. (After Hardesty.) a. c., Axis cylinder; my., myelin; n., neuroglia nuclei; n. f., neuroglia fibrils; s. c., sheath cell.

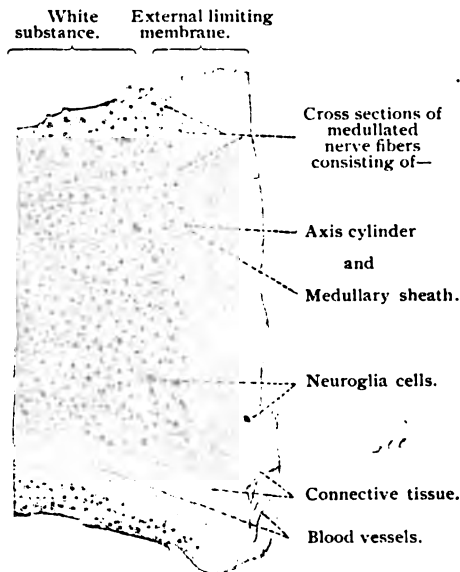

FIG. 143.—FROM A CROSS SECTION OF THE HUMAN SPINAL CORD IN THE REGION OF THE LATERAL FUNICULUS. $\times 150$.

During the development of the myelin, fibers have been found encircled by sheath cells, Fig. 144, B. In longitudinal view, these sheath cells are seen in depressions of the myelin, where they greatly resemble the neurolemma cells of peripheral nerves. With the increase of myelin they become very slender and can seldom be detected in the adult. It is ordinarily stated that the medullated fibers of the central nervous system are without a neurolemma.

The gray substance [matter] is composed of a neuroglia framework containing capillary blood vessels and some larger ones, together with the cell bodies and non-medullated processes of many nerve cells. The

processes run in every direction. It differs from the white substance, therefore, in the absence of myelin, the presence of nerve cell bodies and the confused courses of the nerve fibers.

The cell bodies belong with three types of cells. The largest are the *motor cells*, 67 to 135 μ in diameter, which form a group in the ventral column. (In the cervical and lumbar enlargements of the cord (Fig. 140) the group is divided into dorso-lateral and ventro-medial portions.) Cell bodies like those of the motor cells are represented in Figs. 145 and 146. The former shows the fibrillar structure of their protoplasm, and the latter the groups of granules, *chromatic bodies* (Nissl's bodies) which may occur between the fibrils. These are rounded or angular masses which are not limited to motor cells. They become reduced or disappear with

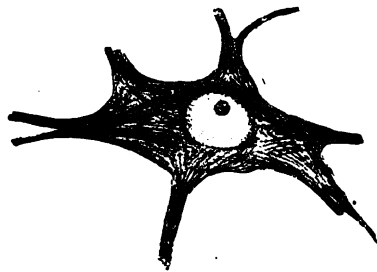

FIG. 145.—NERVE CELL OF THE SPINAL CORD OF A CHILD. $\times 430$.

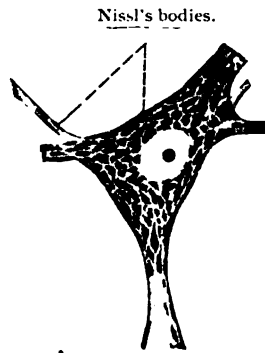

FIG. 146.—NERVE CELL OF THE SPINAL CORD OF A DOG. $\times 600$.

fatigue, in old age, and in certain diseases and poisonings. It is supposed that they are nutritive rather than nervous elements. After preservation in alcohol they may be stained with methylene blue. In the motor cells the fatty pigment may be abundant, but often in ordinary specimens these special features are invisible and the protoplasm seems densely granular. The processes of the motor cells are dendrites, which may extend into the ventral and lateral funiculi, and even into the dorsal funiculi, and neuraxons which leave the cord in the ventral roots and proceed to the striated muscles. The neuraxon begins as a slender non-medullated fiber at the tip of a clear 'implantation cone' and acquires its myelin sheath as it crosses the white layer. Ordinarily it has no collaterals; when present they are very small.

Cell bodies of the second type are more numerous and smaller than the motor cells. They occur singly and in groups throughout the gray substance. Their dendrites are long but with comparatively few branches. Their neuraxons give off many collaterals in the gray substance and enter

the lateral and ventral funiculi, rarely the dorsal. Sometimes they cross to the opposite side of the cord through the gray commissure before entering the white substance (Fig. 147). In the white they fork, sending processes up and down the cord. These give off collaterals which re-enter the cord and branch about the motor cells, the main fiber terminating like its collaterals. These cells put the different levels of the cord in communication. The neuraxons from the dorsal nucleus (Fig. 147) differ from these in that

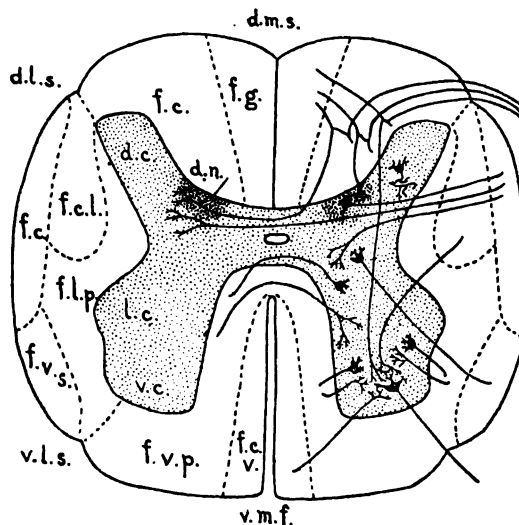

FIG. 147.—DIAGRAM OF THE SPINAL CORD.

The principal fiber bundles are outlined on the left; the predominant courses of the nerves within them are indicated on the right.

Dorsal funiculus:

- f. g., fasciculus gracilis [column of Goll].
- f. c., fasciculus cuneatus [column of Burdach].

Lateral funiculus:

- f. c. l., fasciculus cerebrospinalis lateralis [crossed pyramidal tract].
- f. c., " cerebrospinalis.
- f. v. s., " ventrolateralis superficialis [Gowers' tract].
- f. l. p., " lateralis proprius [ground bundle].

Ventral funiculus:

- f. v. p., fasciculus ventralis proprius.
- f. c. v., " cerebrospinalis ventralis [direct pyramidal tract].

Columns.—d. c., dorsal; l. c., lateral; v. c., ventral.

d. n., dorsal nucleus.

Sulci.—d. m. s., dorsomedian; d. l. s., dorsolateral; v. l. s., ventrolateral; v. m. f., ventromedian fissure.

their neuraxons go to the cerebellum in a bundle called the *fasciculus cerebellospinalis*. The spindle shaped cells of the zona spongiosa are also of the second type.

The third type is characterized by having all of its processes, the dendrites and neuraxon, remain within the gray substance. The neuraxons are much branched, and may cross to the opposite side of the cord.

There are therefore three types of nerve cells in the gray substance, namely, (1) the cells with processes which enter the peripheral nerves;

(2) cells with processes limited to the central nervous system and extending through its white substance from one part to another; and (3) cells with processes limited to the gray substance.

The fibers of the central nervous system are the processes of these three types of cells together with those which enter from the peripheral ganglia. These fibers are arranged in bundles or *fasciculi* as they traverse the white substance. The boundaries of the bundles are not indicated in ordinary sections and are never sharply outlined. They have been determined in various ways, such as cutting certain parts of the cord and observing in sections the path of the fibers which degenerate and lose their myelin in consequence. These results are confirmed by the examination of embryos in which certain fiber tracts develop their myelin sheaths earlier than others. It has been found that each dorsal funiculus includes two large fasciculi, the *cuneate* and *gracile*, respectively. The cuneate fasciculus which is the more lateral, receives the fibers of the dorsal root. In it they divide into ascending and descending fibers and give off the reflex collaterals to the motor cells as shown in the diagram (Fig. 147). The ascending fibers in their course up the cord to the brain approach the median septum thus entering the gracile fasciculus. The manner in which they communicate with the cells of cerebral hemispheres will be considered with the brain.

The lateral funiculus of the cord consists of four fasciculi. (1) The *cerebellospinal fasciculus* consists largely of fibers from the dorsal nucleus ascending to the cerebellum. (2) The *superficial ventro-lateral fasciculus* also contains fibers ascending to the cerebellum. Descending fibers from the cerebellum, together with large numbers of those connecting the different levels of the cord with one another, are found in the *lateral fasciculus* (3). (4) The *lateral cerebrospinal fasciculus* is the descending tract from the cerebral hemispheres to the motor cells, being the path of voluntary motor action. These tracts cross in the brain so that the right tract of the cord is connected with the left hemisphere and vice versa.

The ventral funiculus includes two fasciculi. The *ventral fasciculus* consists chiefly of fibers connecting the lateral halves of the cord and its different levels with one another. The small *ventral cerebrospinal fasciculus* contains descending fibers from the hemispheres, most of which cross through the white commissure to connect with motor cells on the opposite side of the cord. Some, like the fiber shown in the figure, may have crossed at a higher level in the cord. Such fibers as cross in the cord are believed not to cross in the brain so that all the motor cells are thus in communication with the opposite hemispheres of the brain.

The *ependyma* is that part of the neuroglia which lines the central

canal. It appears like a simple cylindrical epithelium but the cell-like bodies are the ends of strands which may extend clear across the spinal cord to the external limiting membrane. A nucleus is generally found in the strand near the central canal; there may be others further away. Although in the embryo strands from the central canal to the periphery are easily traced, in the adult these are largely broken up, giving rise to cells with chief processes either to the periphery or to the central canal; if the radial strand is lost on both sides, stellate neuroglia cells result. These are shown in Fig 148. (The figure also shows the neuroglia cells with concentric fibers characteristic of the central gray substance, and a

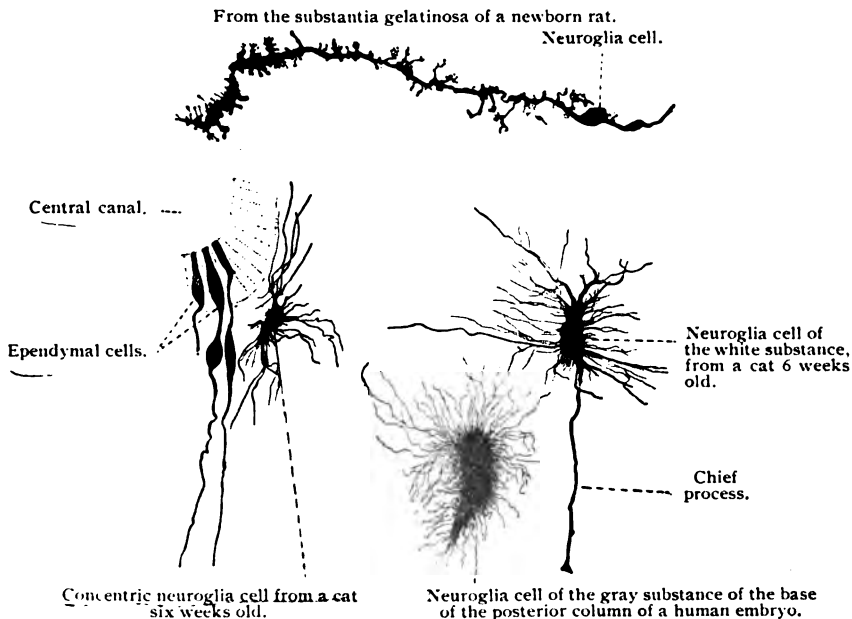

FIG. 148.—NEUROGLIA CELLS FROM THE SPINAL CORD. $\times 280$.

neuroglia strand with very numerous delicate processes from the substantia gelatinosa. These processes are said to be transformed into a granular substance. The gelatinous substance contains a few very small nerve cells, a network of fine nerve fibers and occasional stellate neuroglia cells.) The ependymal 'cells' at birth and for some time afterward possess cilia projecting into the central canal. In the adult they have disappeared. It is questionable whether or not they are motile. Single bodies but not diplosomes have been found at their bases. They have been considered to be more like the cilia of the epididymis than like those of the trachea.

—The neurone theory. Years ago it was thought that the central nervous system was a continuous network of fibers, prolongations of which

formed the peripheral nerves. The dorsal root fibers joined it on entering the cord and the motor fibers arose from it; between the two was a diffuse net. In opposition to this conception, the neurone theory set forth that the nervous system is composed of distinct cells, the *neurones*, which are related to one another 'by contact and not by continuity.' Some even supposed that the nerve fibers were retractile and by breaking their contact produced unconsciousness. In recent years when the syncytial nature of many tissues has been shown and fibrils have been found passing from cell to cell in smooth muscle (?), neuroglia, and some epithelia, it has been reasserted that there is fibrillar continuity between nerve cells. The idea that the nervous system is an intercellular network with formative or nutritive cells appended to it, perhaps comparable with the elastic network in connective tissue, is now rejected. Peripheral fibers are not found to develop by the anastomosis of chains of cells. It is probable but not certain that the connection between nerve cells is merely by the contact of pericellular nets and of spiral terminal fibers wound about the cell bodies.

VASCULAR TISSUE.

The vascular tissues include the blood vessels and the lymphatic vessels, together with the blood and the lymph.

BLOOD VESSELS.

DEVELOPMENT. In an early stage the blood vessels of the embryo form a network in the splanchnopleure. In mammals, as in the chick

(Fig. 20, p. 21), the portion of the net nearest the median line forms, on either side of the body, a longitudinal vessel, the *dorsal aorta*. The part of the net folded under the pharynx constitutes successively the *vitelline veins*, the *heart*, and the *ventral aortae* continuous in front of the pharynx with the dorsal aortae. The heart first appears as two dilated vessels, one on either side, which are parts of the general network. They are brought together in the median line under the pharynx and fuse.

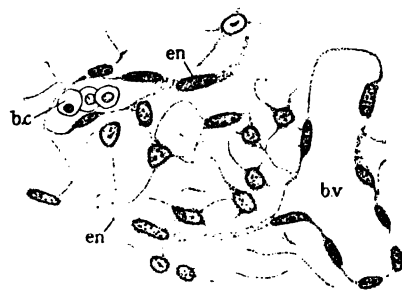

FIG. 149.
Blood vessels from a rabbit embryo of 13 days, developing as endothelial sprouts (en) from pre-existing vessels (b.v.); b.c, blood corpuscle within a vessel.

At first the heart pulsates irregularly, but with the establishment of the circulation, its beats become rhythmical. The blood flows from the net

through the veins to the heart, and thence through the arteries back to the net. (All of the future vessels of the body are believed to be offshoots from the endothelial tubes just described.) They grow out, as shown in Fig. 149, through the mesenchyma with which they are inseparably connected. The sprouts are at first solid but soon become hollow except at the growing tips. They may encounter similar offshoots from the same vessel or from other vessels and fuse with them. Through the anastomosis of such sprouts, networks of vessels of small caliber are produced which have been divided into two types, the *sinusoid* and *capillary* types.

Sinusoids are formed as branches or subdivisions of a single vessel. A vein passing near a developing epithelial organ may send out branches over its surface, and if the organ itself is a ramifying structure its subdivisions may be nearly enveloped by these venous branches. The liver

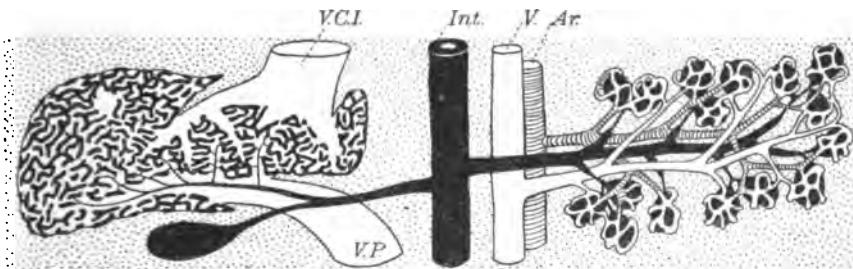

FIG. 150.—DIAGRAM SHOWING ON THE LEFT THE LIVER AND ITS SINUSOIDS; ON THE RIGHT THE PANCREAS AND ITS CAPILLARIES.

The connective tissue is represented by dots. Ar., Artery; Int., intestine; V., veins; V. C. I., vena cava inferior; V. P., portal vein.

is related in this way to the vitelline veins (in which the umbilical veins later come to empty). In the left portion of the diagram, Fig. 150, the liver is shown in heavy black as a branching outgrowth of the intestine. The portal vein (V. P.), which is a persistent part of the vitelline veins, forms a net of small branches, the endothelium of which is quite closely applied to the hepatic tissue. A thin but important layer of connective tissue intervenes, which could not be shown in the figure without great exaggeration. The subdivisions of the portal (vitelline) vein are the sinusoids and they come together to join the inferior vena cava, this part of which is also persistent vitelline vein. A relatively small *hepatic artery* later supplies the connective tissue around the ducts of the liver, but the essential vascular system of the liver is a single large vein which has been resolved into a net of sinusoids. (In the human adult, this is perhaps the only instance of sinusoidal circulation. In the embryo the mesonephros (a renal organ of large size) is supplied by sinusoids derived from the

posterior cardinal veins; the musculature of the heart grows into the cavity of the ventricle in plates and columns covered with endothelium (Fig. 160), thus producing a net of vascular spaces or sinusoids. Although the sinusoidal circulation persists in these organs in lower vertebrates, such as the frog, it is not retained in man. The sinusoids of the heart are reduced to shallow spaces between the columns of muscle seen on its inner surface, and those of the mesonephros disappear with the transformation of that organ into the epididymis and epoophoron in the male and female respectively. Thick walled subdivisions which may occur in the course of a vessel are not sinusoids. (The latter have essentially the structure of broad capillaries, from which they differ in that they arise from a single vessel.) They are therefore wholly venous or wholly arterial.

(Capillary circulation arises by the union of vascular outgrowths from two vessels, the blood in which flows in more or less opposite directions, in other words, from an artery and a vein.) The vessels to the lungs are at first a slender blind branch from a part of the aorta, and another blind outgrowth from the left atrium [auricle] of the heart. These extend through a column of mesenchyma to the epithelial ramifications of the lung, over which they branch and become united. The blood flows to the lung through the pulmonary artery, passes into *capillaries* and returns to the heart through a vein. A similar circulation is shown in the diagram, Fig. 150. It is essentially an arterio-venous circulation. From their mode of development, capillaries have more connective tissue around them than the sinusoids.

(A *glomerulus* is a round encapsulated knot of small subdivisions of an artery which reunite before leaving the capsule, and soon after form capillaries.) Glomeruli occur in the kidney and mesonephros. They are probably to be regarded as encapsulated capillaries rather than as sinusoids.

All the blood vessels of the young embryo, including the aorta and the heart, are merely endothelial tubes. Capillaries and certain sinusoids retain this structure in the adult, but the larger vessels have thick walls formed by transformation of the surrounding mesenchyma. The wall of the larger vessels consists of three coats or layers; the *tunica intima*, which is the endothelium with a thin layer of elastic connective tissue; the *tunica media*, which is chiefly smooth muscle with elastic substance intermingled; and the *tunica externa* [adventitia] which is a dense layer of elastic connective tissue sometimes containing muscle. In the heart the intima is called *endocardium*; the media, *myocardium*; and the externa, which there is covered with the pericardial mesothelium, is the *epicardium*. Capillaries, arteries, veins, and the heart will be described in order.

CAPILLARIES are endothelial tubes of varying diameter, the smallest being so narrow that the blood corpuscles are distorted in passing through them in single file. Their walls are composed of elongated, very flat cells with irregularly wavy margins as shown in Fig. 151, from a silver nitrate preparation. Between the cells the corpuscles, both red and white, may make their way out of the vessel. There are no preformed openings for this purpose, and the endothelial cells come together after the corpuscles have passed out. Two cells form the circumference of small capillaries, 4.5 to 7 μ in diameter, and three or four cells bound the larger ones of 8 to 13 μ . Nerves end in contact with them and it is possible for the endothelial cells to contract. The bulging of their nuclei into the lumen of the vessel, often seen in specimens of capillaries and of larger vessels, is probably an artificial appearance. The lining in life is thought to be smooth. Certain endothelial cells are said to be phagocytic, devouring objects which float in the blood, and some endothelial cells have been described as becoming detached and entering into the circulation. Small capillaries divide without decrease in caliber, and by anastomosis with

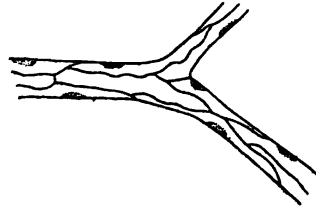

FIG. 151.—CAPILLARY FROM THE TAIL OF A TADPOLE. SILVER NITRATE PREPARATION. (After Koelliker.)



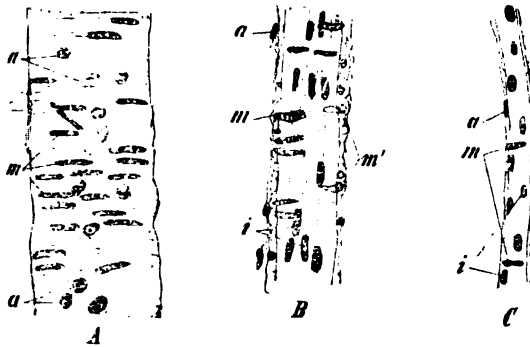

FIG. 152.—SMALL ARTERIES OF MAN.

Nuclei of endothelial cells; m, nuclei of circular muscle fibers, at m' seen in optical cross section; a, nuclei of connective tissue. In A, since the endothelium is out of focus, its nuclei are not seen. $\times 240$.

neighboring capillaries they form networks differing widely in the size of the meshes. The closest meshes occur in the secretory organs and in the lungs and mucous membranes; the widest are in muscles, the serous membranes and the sense organs. The close networks consist of capillaries of large caliber; and those with wide meshes are formed of more slender

vessels. Thus the blood supply of glandular organs is particularly abundant. The sinusoids of the liver are close meshed and large.)

ARTERIES, in approaching their terminal branches, become small (*arterioles*) and as 'precapillary vessels' pass without line of demarcation into capillaries. The smallest arteries are endothelial tubes encircled

by occasional smooth muscle fibers. In Fig. 152, C, the oval nuclei of the endothelium are seen to be elongated parallel with the course of the vessel. As is usually the case, the walls of the endothelial cells are not visible. The rod shaped nuclei of the muscle fibers are at right angles with the axis of the vessel. In the somewhat larger artery, B, the muscle fibers form a single but continuous layer, the media, outside of which the connective tissue is compressed to make the externa. Its meshes tend to be parallel with the vessel. The walls of such an artery are so thick that it is possible to focus on the layers separately; thus in A, the endothelium which with a delicate elastic membrane beneath it constitutes the intima, is not seen, being out of focus. The nuclei of the media and externa are evident.

The structure of the larger arteries is illustrated by the cross section, Fig. 154. The intima consists of endothelium resting on a layer of connective tissue containing flattened cells and a network of fine elastic fibers.

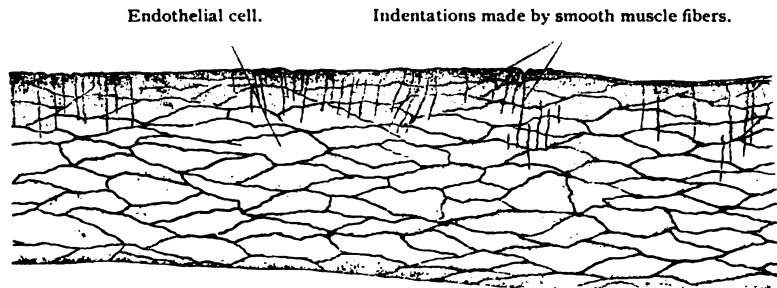

FIG. 153.—ENDOTHELIUM OF THE MESENTERIC ARTERY OF A RABBIT. SURFACE VIEW. $\times 260$.

The meshes of the fibrous and elastic tissue are elongated lengthwise of the vessel and on surface view they present a longitudinally striped appearance. Toward the media, the intima contains a conspicuous *inner elastic membrane* which is fenestrated and usually thrown into longitudinal folds. (Fenestrated membranes have been described on page 42.) In the smaller arteries (those under 2.8 mm. in diameter) the endothelium rests directly upon the inner elastic membrane; and in such large ones as the external iliacs, the principal branches of the abdominal aorta, and the uterine arteries in young persons, the subendothelial connective tissue is said to be lacking. The inner elastic layer is very thick in the larger arteries of the brain, and may be double.

In the media the number of layers of circular smooth muscle fibers increases from the precapillary vessels which have but one, to large arteries like the brachial which have many. (Sometimes the media near the intima contains a few longitudinal fibers;) these have been reported in the sub-

clavian, splenic, renal, and dorsalis penis arteries, and in the umbilical arteries they form a considerable inner layer. They are said to occur especially near the places of branching. Between the circular muscles there is a varying amount of connective tissue with wide meshed nets of elastic fibers. The proportion between the muscle and elastic substance varies greatly. In the aorta and pulmonary arteries the elastic tissue far surpasses the muscular, and it predominates also in the carotid, axillary and common iliac arteries. Muscular tissue is ascendant in the distal arteries. The former group of vessels contains the conducting arteries,

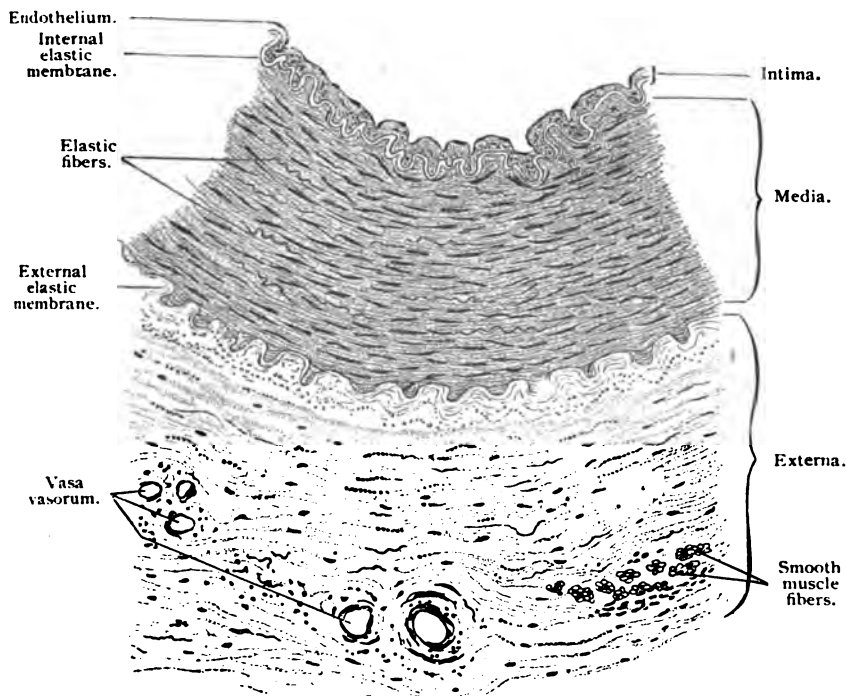

FIG. 154.—PORTION OF A CROSS SECTION OF THE BRACHIAL ARTERY OF MAN. $\times 100$.

which always remain freely open; the latter are distributing arteries which by changing their caliber control the blood supply in their areas of distribution. After death these vessels contract, the muscle nuclei becoming spirally twisted, and the intima thrown into longitudinal folds. The blood is forced on into the capillaries and veins. Then as the rigidity of the muscles passes off, the elastic tissue distends the vessel which remains comparatively empty of blood; for this reason the ancients supposed that arteries contained air. The umbilical arteries are exceptionally deficient in elastic tissue and remain contracted, which aids in preventing haemorrhage when the umbilical cord is ruptured at birth.

The externa consists of connective tissue, which is denser and contains more elastic fibers in its inner portion. A prominent layer of elastic tissue near the media is called the *outer elastic membrane*, and is especially well developed in the carotid, brachial, femoral, coeliac, and mesenteric arteries. It is absent from the basilar artery and most of those within the skull. Sometimes the externa contains scattered bundles of longitudinal muscle. In the larger vessels it contains small nutrient blood vessels, the *vasa*

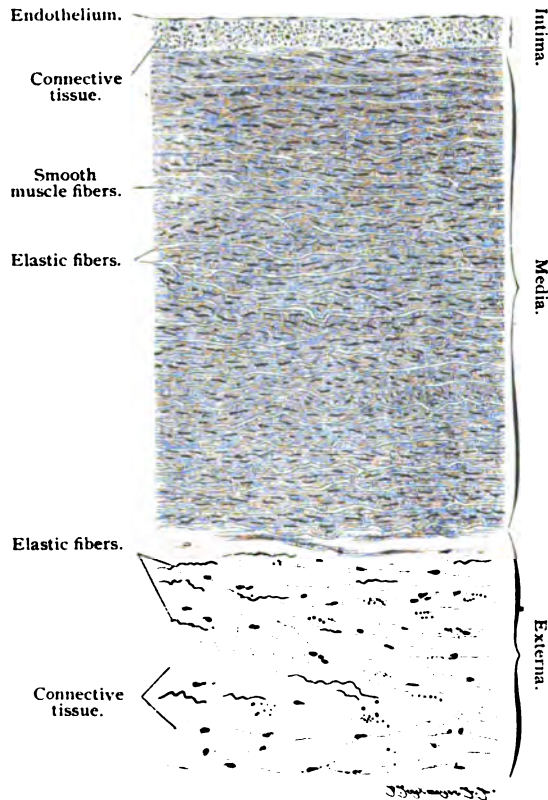

FIG. 155.—FROM A CROSS SECTION OF THE THORACIC AORTA OF MAN. $\times 100$.

vasorum. These may penetrate the outer part of the media. Lymphatic vessels often accompany the blood vessels and have branches in the externa. Their deeper penetration is doubtful, although they have been reported in the intima of certain large vessels. Sensory nerves may terminate in the externa with free endings or in lamellar corpuscles, the latter being numerous in the abdominal aorta; free sensory endings are also found in the intima. (The *vaso-motor* nerves are non-medullated sympathetic fibers which form plex-

uses in the media and terminate in contact with the muscle fibers. These plexuses are said not to contain ganglion cells.)

The largest arteries, the pulmonary and the aorta (Fig. 155), have a broad intima which increases in thickness with age. It consists of an endothelium of cells less elongated than those of smaller arteries, resting on fibrillar connective tissue with flattened round or stellate cells. Its elastic fibers are broader toward the media, but there is no distinct inner elastic membrane. The media consists of very many concentric elastic

lamina connected with one another across the muscle layers which lie between them, by elastic bands. (The muscle fibers of the inner portion have been described as short, broad and flattened elements joined to one another so that they resemble cardiac muscle (Fig. 156). The outer muscle is of a more ordinary form. The elastic elements greatly predominate and on section the fresh aorta appears yellow, not reddish like smaller vessels.) The externa contains no outer elastic membrane. It is relatively and absolutely thinner than the externa in some medium sized arteries.

VEINS. The veins have thinner walls, containing less muscle and less elastic tissue than the corresponding arteries. Since the artery to any structure and the returning vein often are side by side, it is frequently possible to make such comparisons in a given specimen. Because of thinner walls the veins often collapse, or at least are not as circular as the arteries; they may be distended with blood, and frequently have a larger lumen than the contracted artery. (In many large veins the media

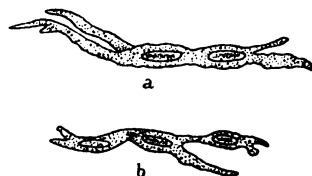

FIG. 156. — BRANCHED SMOOTH MUSCLE CELLS FROM THE THORACIC AORTA OF A CHILD AT BIRTH (a) AND AT FOUR MONTHS (b). (After Koelliker.)

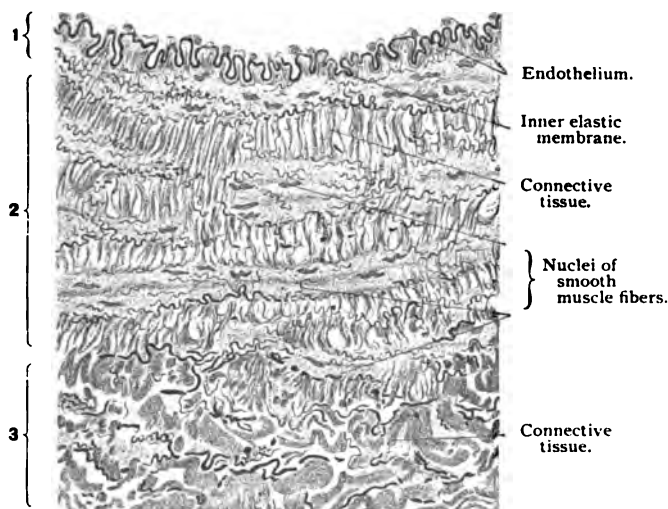

FIG. 157.—PART OF A CROSS SECTION OF A VEIN FROM A HUMAN LIMB. $\times 230$. The elastic elements are drawn very black. 1, Intima; 2, media; 3, externa. (The middle of the 3 objects labelled nuclei of smooth muscle is apparently an elastic fiber.)

is very thin or even absent, and the externa, containing large bundles of longitudinal muscle fibers, becomes the principal muscular coat.)

Venules and precapillary veins are wider than the corresponding arteries. Their endothelial cells are less elongated; the muscle fibers do

not form so compact a layer and their nuclei are oval rather than rod shaped. For some distance from the capillaries muscle fibers are absent although encircling bundles of connective tissue may be present.

In the larger veins (Fig. 157) the intima consists of an endothelium of polygonal cells resting on connective tissue and bounded by the inner elastic membrane. The latter is structureless in small veins but is represented by elastic nets in the larger ones. In the intima of various veins occasional oblique or longitudinal muscle fibers have been found. (These occur in the iliac, femoral, saphenous and intestinal veins, the intramuscular part of the uterine veins, and especially in the dorsal vein of the penis near the suspensory ligament.)

(The media is best developed in the veins of the lower extremity (especially in the popliteal), less developed in those of the upper extremity, and still less in the larger veins of the abdominal cavity.) It consists of circular muscle fibers, elastic networks, and fibrous connective tissue, the last being more abundant than in the arteries. In many veins the media

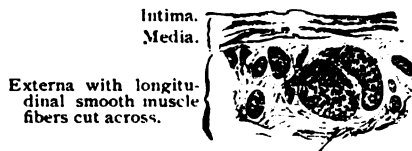

FIG. 158.—PART OF CROSS SECTION OF THE HUMAN RENAL VEIN. $\times 50$.

is represented only by connective tissue, as in the superior vena cava and its principal tributaries; the veins of the retina and of the bones; and those of the pia and dura mater. Thin walled veins of large diameter in the dura and elsewhere are called *sinuses*.

(The externa of veins is their most highly developed layer.) It consists of crossed bundles of connective tissue, elastic fibers, and longitudinal smooth muscle which, as in the trunk of the portal vein and in the renal vein (Fig. 158), form an almost complete muscle layer. The blood and nerve supply of veins is similar to that of arteries. The vasa vasorum are said to be more numerous in veins, into which they empty.

The valves of veins are paired folds of the intima, each shaped like half of a cup attached to the wall of the vein so that its convex surface is toward the lumen. In longitudinal section they appear like the valves of the lymphatic vessel shown in Fig. 164. (The valves are generally found distal to the point where a branch empties into the vein, and they prevent its blood from flowing away from the heart.) The valves do not occur in small veins. They are most numerous in the veins of the extremities, but appear also in the intercostal, azygos and spermatic veins. Elsewhere they are absent. The endothelial cells on the surface of the valve toward the lumen of the vein are elongated parallel with the current, but on the side toward the wall of the vein they are transversely placed. Under the

former there is a thick elastic network; the transverse cells rest on a delicate fibered connective tissue.

THE HEART. Development. The heart has already been described as a median longitudinal vessel beneath the pharynx, formed posteriorly by the union of the vitelline veins and terminating anteriorly in the two ventral aortae. Such a heart from a rabbit embryo is shown in Fig. 159, A. It soon becomes bent like a U, the venous opening being carried forward dorsal to the aortic part as shown in B and C. The ventral or aortic limb of the U at the same time is carried to the right of the median plane (C). The dorsal limb is divided into two parts by an encircling constriction, the coronary sulcus (*s. c.*). Its thick walled portion ventral

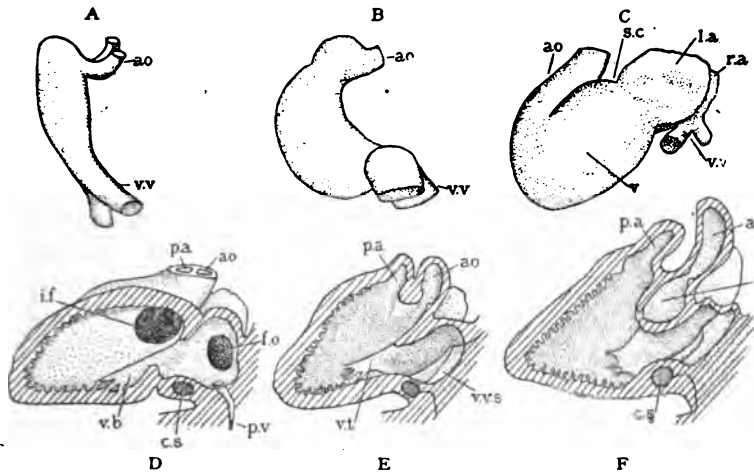

FIG. 159.—EMBRYONIC HEARTS.

A and B, From rabbits 9 days after coitus; C, from a human embryo of 3 (?) weeks; D and E, from a 12 mm. pig (D sectioned on the left of the median septum, and E on the right of it); F, from a 13.6 mm. human embryo, sectioned like E. The hearts are all in corresponding positions with the left side toward the observer, the anterior end toward the top of the page, the dorsal side to the right. *ao.*, Aorta; *c. s.*, coronary sinus; *f. o.*, foramen ovale; *i. f.*, interventricular foramen; *l. a.*, left atrium; *p. a.*, pulmonary artery; *p. v.*, pulmonary vein; *r. a.*, right atrium; *s. c.*, coronary sulcus; *v.*, ventricle; *v. b.*, bicuspid valve; *v. t.*, tricuspid valve; *v. v.*, vitelline vein; *v. v. s.*, valves of the venous sinus.

to the sulcus is to form the *ventricles* of the heart; the thin walled dorsal portion becomes the *atria* [auricles]. In the human embryo of three weeks (C) the atria are represented by a single cavity subdivided into right and left parts only by an external depression in the median plane. The right portion receives all the veins which enter the heart (the vitelline veins and their tributaries) and is much larger than the left portion. The cavities of the atria not only connect with each other but they have a common outlet into the undivided ventricle. From the ventricle the blood flows out of the heart through the aortic limb. In a complex manner, described in text-books of embryology, a median septum develops, dividing the heart into right and left halves.

In the heart of a 12 mm. pig embryo the septum has formed (Fig. 159, D) and has been exposed by cutting away most of the left atrium and left ventricle. The septum between the atria becomes perforated as it develops, so that in embryonic life the atria always communicate. The perforation in the septum is the *foramen ovale*. (The figure shows the blind sprout of endothelium (*p.v.*) growing from the left atrium to form the pulmonary veins.) Between the left atrium and ventricle the median septum forms a flap-like fold; this and a similar fold from the outer wall of the heart constitute the *bicuspid valve* [mitral]. The median septum between the ventricles is never complete. It leaves an *interventricular foramen* through which blood passes to the root of the aorta, which is shown in E, a section of the same heart made on the right of the median septum. The pulmonary artery and the part of the aorta near the heart, develop first as a single vessel; they become separated from one another by the formation of a partition across its lumen. As long as the dividing wall is incomplete, the blood from either ventricle may pass out through either artery as shown in E. In the more advanced human embryo, F, the partition between the aorta and pulmonary arteries has extended so that it joins the interventricular septum, and causes the interventricular foramen to open into the root of the aorta only (*s*).

The figures E and F further show that the veins which empty into the right auricle unite to form the *venous sinus* just before terminating. The outlet is guarded by a valve with right and left flaps. The left is said to assist in the closure of the foramen ovale, which occurs at birth, and leads to the formation of the *fossa ovalis* of the adult. The right flap of the venous sinus forms the *valve of the vena cava* [Eustachian valve] and the *valve of the coronary sinus* [Thebesian valve]. The *coronary sinus*, Fig. 159, F, *c.s.* is the persistent terminal portion of a vein which conveyed the blood from the left side of the embryo to the right atrium. Most of its branches are lost by anastomosis with other vessels so that in the human adult its territory is limited to the heart itself. It is found in the coronary sulcus. Between the right auricle and ventricle is the *tricuspid valve*, similar to the bicuspid in its development. These valves are seen in section in Fig. 160.

(Embryologically the heart is composed of three layers, the *endothelium*, *mesenchyma*, and *mesothelium*.) The endothelium is continuous with that which lines the blood vessels. The mesenchyma which surrounds it, becomes in part differentiated into connective tissue which with the endothelium makes the *endocardium*. In part it forms cardiac muscle, the *myocardium*, together with the tendinous rings (*annuli fibrosi*) between the atria and ventricles. As fibrous connective tissue it extends into the valves,

and in looser form it unites with the mesothelium to make the *epicardium*. The epicardium or *visceral pericardium* is continuous with the *parietal pericardium* in such a way that the two layers form a closed sac which envelops all of the heart except its base, where the large vessels enter and leave it. The pericardial cavity within this sac was originally continuous with the peritoneal cavity, and in the adult the walls of these subdivisions of the coelom have essentially the same structure. It contains the serous pericardial fluid.

Adult structure of the heart.

The endocardium is a connective tissue layer covered with an endothelium composed of irregularly polygonal cells. It contains some smooth muscle fibers, and elastic networks which, in the atria especially, form fenestrated membranes. In the deeper part of the endocardium, partially developed cardiac muscle fibers occur in some mammals, but rarely in the human adult. Such muscle fibers, characterized by containing only a peripheral ring of banded fibrils, are called 'Purkinje's fibers'. They may be transformed into typical cardiac muscle: The valves of the heart are essentially folds of endocardium containing dense fibro-elastic tissue continuous with the annuli fibrosi.

In the atrioventricular valves there are smooth muscle fibers, most abundant near the attached borders; and some blood vessels. The semilunar valves of the pulmonary artery and aorta consist of connective tissue which is denser and more elastic on the side toward the ventricles, and particularly at the periphery and *nodules* of the valves. The nodules are thickenings in the center of the circumference of each segment of the valve, which perfect their approximation when closed. The endocardium contains free sensory nerve endings, associated with modified connective tissue cells, and undoubtedly motor nerves to its few muscle fibers. Lymphatic vessels have been described in it, together with the terminal capillaries

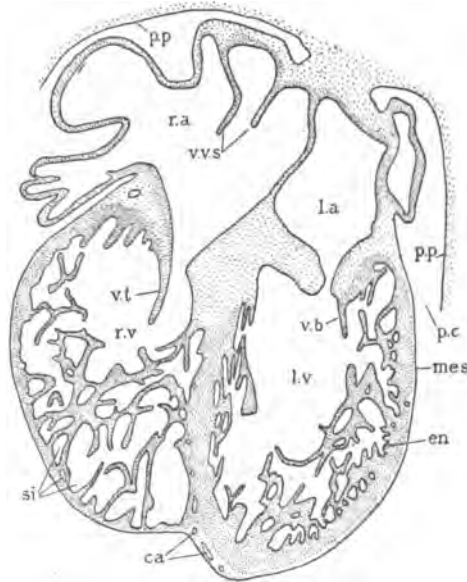

FIG. 160.—SECTION OF THE HEART SHOWN IN FIG. 72, F.

ca., Capillaries; en., endothelium; l.a., left atrium; l.v., left ventricle; mes., mesothelium (of the epicardium, or visceral pericardium); p.c., pericardial cavity; p.p., parietal pericardium; r.a., right atrium; r.v., right ventricle; si., sinusoids; v.b., bicuspid valve; v.t., tricuspid valve; v.v.s., valves of the venous sinus.

of the epicardial blood vessels. The capillaries of the heart are derived from venous outgrowths of the coronary sinus which unite in the epicardium with arterial outgrowths from the root of the aorta. The branches of these vessels invade the myocardium where they form abundant capillary networks and finally reach the endocardium. Some of them, especially in the right atrium, empty into the cavities of the heart as small veins, the *venae minimae* [of Thebesius]. Since under certain conditions the blood may flow from the heart cavity to the myocardium through these vessels, they are of considerable importance. Their embryological history is unknown, so that nothing can be said concerning their possible relation to the sinusoids.

The myocardium consists of cardiac muscle, the structure of which has been described on pages 81-85, together with intervening connective tissue, poor in elastic elements but containing many capillaries, motor nerve fibers, and tissue spaces. Some lymphatic vessels pass through it. The musculature of the atria is not completely separated from that of the ventricles; there is an uninterrupted portion in the median septum. An outer oblique layer of muscle covers both atria extending from one to the other. Each has a separate inner layer of longitudinal bundles, which, as found in the prominent ridges seen in the interior of the right atrium, are called *pectinate muscles*. There are similar but less prominent structures in parts of the left atrium. Besides these two layers, more or less definite, there are irregularly placed cardiac muscle fibers, and some which extend over the terminal parts of the large veins. The annuli fibrosi serve for the attachment of the ventricular muscles. The right annulus is larger than the left. Similar bands of fibrous tissue surround the openings of the arteries. The complex muscle layers of the ventricle may be separated by maceration into bands which arise in the annuli, wind spirally around the heart, and terminate in the opposite ventricle. The deeper layers pass through the septum and are arranged in 8 or S shaped figures. Muscular elevations projecting into the ventricles are called *trabeculae carneae* if columnar, or *papillary muscles*, if conical. The latter may be connected with the margins of the cuspid valves by fibrous prolongations, mostly non-muscular, named the *chordae tendineae*. These structures represent the trabecular framework of the embryonic heart.

The epicardium consists of the single layered, very flat mesothelium and the underlying layer of connective tissue, which contains groups of fat cells. Its elastic fibers are continuous with those in the externa of the large veins, but they cannot be traced beyond the roots of the aorta and pulmonary artery. The epicardium contains lymphatic vessels, the main branches of the coronary blood vessels, and important nerves.

The nerves to the heart are the *cardiac nerves* from the cervical sympathetic ganglia, and certain branches of the *vagus*. Together these form the *cardiac plexus* with the associated *cardiac ganglion* [of Wrisberg] at the base of the heart. Their fibers extend in plexuses containing groups of cell bodies, over the dorsal walls of the atria, along the coronary sulcus, and over the ventricles where, however, cell bodies are less numerous. They lie in the epicardium but extend into the myocardium and appear as bundles of non-medullated fibers. A few medullated fibers, supposed to belong chiefly with sensory nerves, are found with them. Free sensory endings, comparable with those in tendon, are numerous in the epicardium and occur in the connective tissue of the other layers. They include *vagus* fibers, which also terminate in baskets around the cell bodies in the plexuses, but none are believed to pass directly to motor endings. The motor terminations belong with ganglion cells in or near the heart. Fibers from the cervical sympathetic ganglia may end in pericellular baskets like the *vagus* fibers, or may pass directly to the muscles. Their exact termination is not known.

LYMPHATIC VESSELS.

The lymphatic vessels are widely distributed through the body and physiologically they are perhaps quite as important as the blood vessels. They are however far less conspicuous. For this reason they are often neglected by the student, who with some study should be able to find them in a large proportion of the specimens examined. In a rabbit embryo of 14 days and 18 hours, Fig. 161, the lymphatic system consists of several spaces in close relation with the veins, lined with endothelium like that of the blood vessels. The largest sac half encircles the internal jugular vein and sends a considerable branch into the deep connective tissue of the neck. Another large lymph space is near the renal veins; smaller ones are with the mesenteric vessels, the azygos, and the external mammary veins. An examination of younger embryos indicates that these lymphatic vessels are detached branches of the adjacent veins. They are closed endothelial tubes which send out ramifying branches into the subcutaneous and other connective tissue, where they anastomose with one another or end blindly. They do not anastomose with the blood vessels, which they resemble, except for thinner walls and larger lumen. All of the lymphatic structures in the rabbit of 14 days become connected with each other and with similar new lymphatic vessels so as to form a system which empties into the veins at two points, namely, into the subclavian veins near the internal jugulars, on either side of the body. These openings have been described as persistent original connections of the lymphatic vessels with

the veins, but they cannot be detected in the rabbit figured; they may be formed later when the lymphatic system is essentially complete. In the adult the lymphatic vessels from the legs follow the femoral, hypogastric

and common iliac vessels to the aorta, in front of which they form a network. Here they are joined by lymphatics from the viscera, notably from the intestines. The latter vessels were called lac-teals from their milky appearance when filled with fat obtained from the alimentary canal. The net is continued into the thorax as one large vessel, the *thoracic duct*, which may or may not be enlarged at its origin, forming the *cisterna chyli*.

The thoracic duct receives intercostal branches; in places it may be irregularly resolved into several small vessels which reunite. Near its termination in the left subclavian vein the thoracic duct receives subclavian and jugular trunks from the left arm and left side of the head respectively. On the right side there is a *right lymphatic duct* formed by the union of vessels



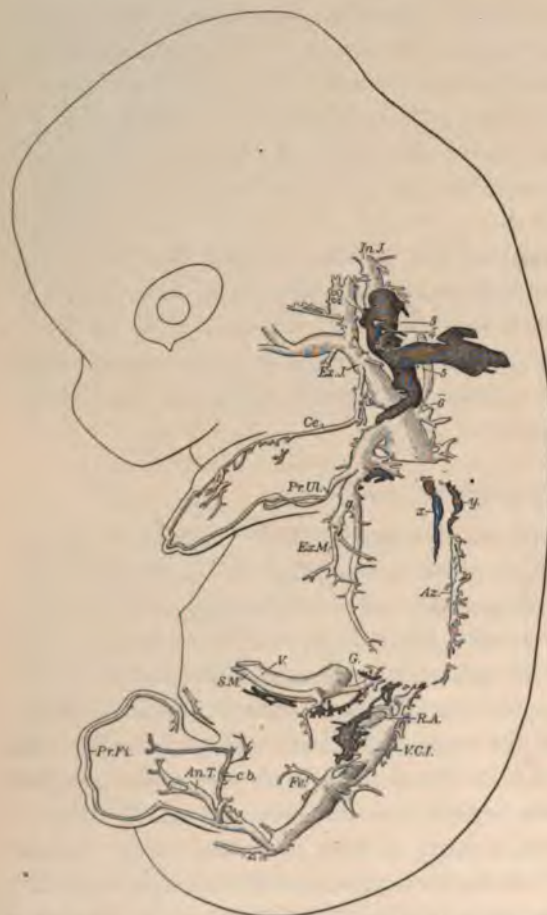

FIG. 161.—LYMPHATIC VESSELS AND VEINS IN A RABBIT OF 14 DAYS, 18 HOURS; 14.5 MM. X 11.5.

The lymphatics are heavily shaded, *x* being along the left vagus nerve and *y* along the aorta. The subclavian vein is formed by the union of the primitive ulnar, *Pr. Ul.*, and external mammary veins, *Ex. M.* The other veins are: *In. J.* and *Ex. J.*, internal and external jugulars; *Ce.*, cephalic; *Az.*, azygos; *V.*, vitelline; *G.*, gastric; *S. M.*, superior mesenteric; *R. A.*, renal anastomosis (left renal vein); *V. C. I.*, inferior vena cava; *Fe.*, femoral; *An. T.*, anterior tibial; *Pr. Fl.*, primitive fibular; *c. b.*, branch to connect with the femoral vein.

from the right arm, the right side of the head and heart, and the right lung. Sometimes the thoracic duct bifurcates in the thorax sending a branch to the right lymphatic duct, or its main stem may be on the right side. Instead of a single opening of each duct into the vein, there may be

two or more. From its development the lymphatic system is a part of the venous system, consisting of endothelial tubes ramifying in connective tissue, anastomosing with each other or ending blindly. Its striking characteristic is that it is wholly afferent; it is like a venous system which has no corresponding arteries. The fluid within it is derived from the intercellular tissue fluids.

The smaller lymphatic vessels may be studied advantageously in sec-

tions of the small intestines from animals in which intestinal digestion is in progress. The lymphatics are then dilated. They appear as spaces in the connective tissue (Fig. 162) which are sharply defined, thus contrast-

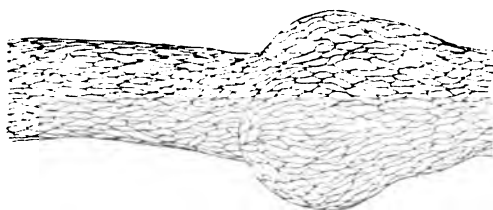

FIG. 163.—SILVER NITRATE PREPARATION OF A LYMPHATIC VESSEL FROM A RABBIT'S MESENTERY, SHOWING THE BOUNDARIES OF THE ENDOTHELIAL CELLS, AND A BULGING JUST BEYOND A VALVE.

ing with the intercellular spaces. Their distinct lining is due to endothelium, the nuclei of which are often seen. They have the structure of capillaries but are of larger size; blood vessels of similar caliber have thicker walls. The lymphatic vessels often appear empty or contain a granular coagulum, whereas red blood corpuscles are to be expected in the blood vessels. A structure containing many red corpuscles may be safely regarded as a blood vessel, but obviously an empty vessel is by no means a lymphatic. Occasional red corpuscles find their way into lymphatic vessels. In silver nitrate preparations (Fig. 163) the lymphatic endothelium is seen to be similar to that of the blood vessels. Valves are numerous even in small lymphatic vessels. They are folds of endothelium such as would result if the distal part of the vessel were pushed forward into the proximal part. The vessels are often distended on the proximal side of



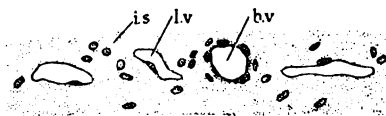

FIG. 162.

Connective tissue from the submucous layer of the small intestine of a cat, showing one blood vessel, b.v.; three lymphatic vessels, l.v.; and numerous intercellular spaces, i.s.

ing with the intercellular spaces. Their distinct lining is due to endothelium, the nuclei of which are often seen. They have the structure of capillaries but are of larger size; blood vessels of similar caliber have thicker walls. The lymphatic vessels often appear empty or

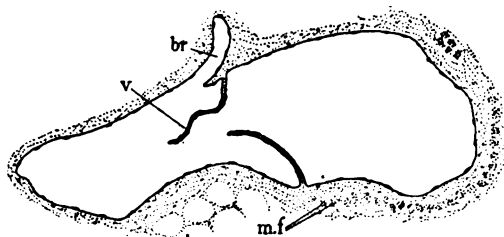

FIG. 164.

Lymphatic vessel from a section of a human bronchus, showing a valve, v.; distal to the branch, br. Bundles of smooth muscle fibers are seen at m.f.

the valve, as may be shown in injected specimens especially. One of these swellings is shown in Fig. 163. The valves of a larger lymphatic vessel appear in Fig. 164.

In lymphatic vessels having a diameter of 0.2–0.8 mm. or more, three layers may be distinguished very similar to those of thin walled veins. The intima consists of endothelium and connective tissue containing delicate elastic nets with longitudinal meshes. The media has circular smooth muscle and but little elastic tissue. The externa has bundles of longitudinal muscle fibers, and similarly arranged connective tissue. The nerve supply is like that of the blood vessels.

Although the present tendency, based upon the similar results of several investigations, is to make a sharp distinction between tissue spaces and lymphatic vessels, it should be noted that these have long been regarded as inseparable. Some authorities still consider that the lymphatic vessels open freely at their distal ends and blend with connective tissue. Lymphatic vessels have also been described as opening into the peritoneal cavity and other parts of the coelom through definite mouths or *stomata*. The stomata are thought to be artificial. The endothelium remains entirely separate from mesothelium so far as is known.

BLOOD.

Blood consists of rounded cells entirely separate from one another floating in an intercellular fluid, the *plasma*. The plasma also contains fragments of cells called *blood plates* or platelets, together with smaller granular bodies. The blood cells or *corpuscles* are of two sorts, (1) *red corpuscles* (erythrocytes) which become charged with the chemical compound, *haemoglobin*, and which lose their nuclei as they become mature; and (2) *white corpuscles* (leucocytes) which are of several kinds, all of them retaining their nuclei and containing no haemoglobin. The redness of blood is not due to the plasma, but is an optical effect produced by superposed layers of the haemoglobin-filled red corpuscles. Thin films of blood, like the individual red corpuscles as seen fresh under the microscope, are yellowish green. Blood has a characteristic odor which has been ascribed to volatile fatty acids; it has an oily feeling associated with its viscosity, an alkaline reaction and a specific gravity said to average in the adult from 1.050 to 1.060.

Red corpuscles. The first cells in the blood are apparently all of one sort, derived from the blood islands. They are large, round cells with a delicate membrane and a pale granular protoplasmic reticulum; their relatively large nuclei contain a chromatin network with several coarse chromatin masses. Haemoglobin develops in their protoplasm giving it

a refractive homogeneous appearance. Stained with orange G or eosin it is clear and brightly colored, generally quite unlike any other portion of the specimen. Often the haemoglobin has been more or less dissolved from the corpuscles which then appear granular or reticular. Meanwhile the nucleus becomes smaller and so dense as to appear a structureless mass, stained nearly black with haemotoxylin. This transformation of the cells is shown in Fig. 165. Cells which are destined to produce red corpuscles are called *erythroblasts*, especially in the stages with reticular nuclei. The later stages when the cells are smaller and have dense nuclei are called *normoblasts*. The nuclei of normoblasts have been seen to be extruded as in Fig. 165. Before they disappear they may become mulberry, dumb-bell, or trefoil shaped, (as in the group in the lower left hand corner of Fig. 174, p. 152) or they may fragment into several dark masses. These are said to be extruded so that they lie free, outside of the cell, where they are devoured by phagocytes. On the other hand it is believed by some that extrusion never occurs as a normal process, but that the nuclei are dissolved within the cell. The question has long been discussed and is not settled. The loss of the nuclei begins in human embryos of the second month; at the third month nucleated corpuscles are still more numerous than the non-nucleated. At birth and afterwards it is unusual to find nucleated red corpuscles in the circulating blood.

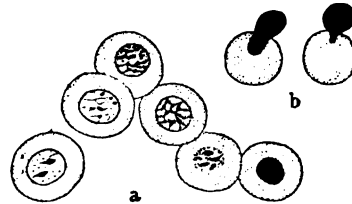

FIG. 165.—THE DEVELOPMENT OF RED CORPUSCLES.

a, Successive stages in the development of erythroblasts, from a cat embryo; b, the extrusion of the nucleus in cat embryos.

The erythroblasts at first divide by mitosis in the blood vessels everywhere. Later they gather about the sinusoids of the liver. Apparently they are not only within the blood vessels but also outside of them, in the reticular tissue between the endothelium and the hepatic cells. Red blood corpuscles both nucleated and non-nucleated are flexible bodies incapable of amoeboid movement; accordingly they pass out between endothelial cells less readily than the leucocytes. The emigration of red corpuscles is called *diapedesis*. In fetal life erythroblasts multiply not only in the liver but also in the spleen. Except in a few mammals the spleen does not normally retain this function in the adult. The red bone marrow becomes the essential permanent location for the production of red corpuscles, and throughout life it contains the multiplying erythroblasts. In certain important diseases normoblasts leave the marrow and occur in the circulating blood, sometimes together with large forms having reticular nuclei, and called *megaloblasts*. The megaloblasts have been regarded as younger erythrocytes than the normoblasts.

(With the loss of the nuclei the red corpuscles become smaller and *cup shaped*; they are convex on one side and concave on the other.) ('Bell shaped,' implying a flaring rim, is a less descriptive term; 'saucer shaped,' signifying that they are often shallow cups, has lately been employed.) The protoplasmic reticulum has disappeared and the mature corpuscle has been said to be a drop of dissolved haemoglobin enclosed in a membrane.) With special methods a granular network has been demonstrated

FIG. 166.—RED CORPUSCLES, SKETCHED WHILE CIRCULATING IN THE VESSELS OF THE OMENTUM OF A GUINEA PIG.

in some apparently homogeneous corpuscles. Others in the same preparation may contain no reticulum. The network has been interpreted as the remains of the original protoplasmic net, and also as an artificial decomposition of haemoglobin. It occurs especially in the newly formed corpuscles (seen in cases of anaemia). Instead of a net there may be rings or round bodies the nature of which is not clear. The existence of a membrane

around the corpuscles is still debated. It does not stain distinctly, and seems to blend with its contents. Sometimes it is described as an exoplasmic, fatty layer. (The osmotic changes in the corpuscles show that they are surrounded by structures which are not composed of haemoglobin, and which act as membranes.)

Cup shaped corpuscles may be observed circulating in the omentum of a guinea pig. The etherized animal should be placed beside the stage

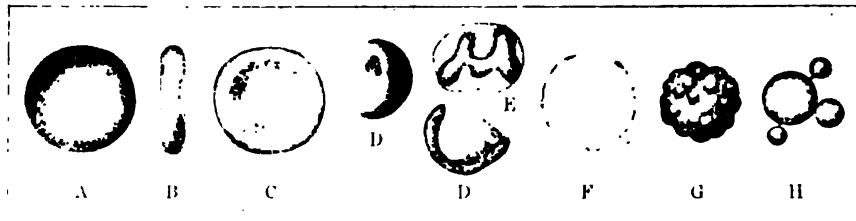

FIG. 167.—RED CORPUSCLES IN VARIOUS CONDITIONS.

of the microscope and the omentum spread over the condenser. A cover glass is put directly upon it, and the corpuscles are examined with an oil immersion lens. Some of them drawn freehand while they were under observation are shown in Fig. 166. If a drop of blood from the finger is spread upon a slide in a thin layer and examined *at once* some cup shaped forms are seen. They soon flatten into biconcave discs, appearing as in Fig. 167, A. Their thin centers appear light in ordinary focus, but become

dark if the objective is raised (Fig. 167, C). The biconcave shape is apparent when a corpuscle is seen on edge (Fig. 167, B). This form of the red corpuscles is still ordinarily described as normal, since it is observed in freshly drawn blood. The making of the thin layer has, however, subjected the blood to very unnatural conditions. Very quickly the corpuscles arrange themselves in rows, or *rouleaux* (Fig. 173), such as are not found within the blood vessels. In most of the sections which the student examines, in preparing which various preserving fluids have been used, cup shaped corpuscles will be seen like those in Fig. 167, D. Often they will show irregular contractions and distortions (E). If the corpuscles are placed in a dilute fluid, their haemoglobin is dissolved out and water enters them. They become mere flattened membranes or *shadows* (Fig. 167, F). Such barely visible structures are sometimes found in urine. In dense solutions, or in ordinary fresh preparations as they begin to dry, water leaves the corpuscle, which shrinks, producing nodular, refractive masses of haemoglobin called *crenated corpuscles* (Fig. 167, G). A 0.6 %



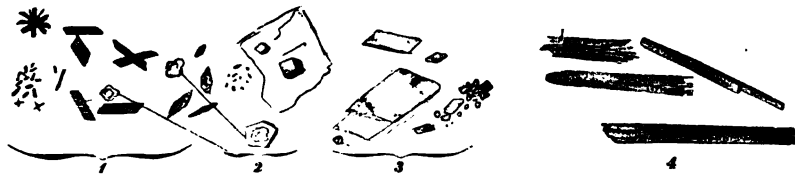

FIG. 168.

1, Haemin crystals and 3, haematoidin crystals from human blood; 2, crystals of common salt ($\times 560$); 4, haemoglobin crystals from a dog ($\times 100$).

aqueous solution of common salt is said to cause the least distortion from swelling or shrinkage. In life, corpuscles presumably change their shape with variations in the plasma and in the nature of the haemoglobin. A small number of spherical corpuscles is said to occur normally. When a drop of blood is heated to excess the corpuscles form small globules united by stalks or entirely separate. This indicates a viscid membrane, but does not prove the entire absence of membrane as has been asserted. In strong picric acid the corpuscles burst, discharging their contents through a rent in a capsule which may be largely due to the reagent.

Haemoglobin is an exceedingly complex chemical substance which combines readily with oxygen to form *oxyhaemoglobin*. To the latter the bright color of arterial blood is due. Venous blood becomes similarly red on exposure to air. Through the *oxyhaemoglobin*, oxygen is transferred from the lungs to the tissues. (Haemoglobin may be dissolved from the corpuscles by mixing blood with ether, and upon evaporation it crystallizes in rhombic shapes which vary with different animals.) Those from the dog are shown in Fig. 168, 4; in man they are also chiefly prismatic. Haemo-

globin is readily decomposed into a variety of substances, some of which retain the iron which is a part of the hæmoglobin molecule; others lose it. *Haematoidin*, considered identical with a pigment (bilirubin) of the bile, is an iron-free substance occurring either as yellow or brown granules, or as rhombic crystals. The crystals (Fig. 168, 2) may be found in old blood extravasations within the body, as in the corpus luteum of the ovary. *Haemosiderin*, which contains iron, appears as yellowish or brown granules sometimes extremely fine, either within or between cells. The iron may be recognized by the ferro-cyanide test which makes these minute granules bright blue. (If dry blood from a stain is placed on a slide with a crystal of common salt the size of a pin-head, and both are dissolved in a large drop of glacial acetic acid which is then heated to the boiling point, a combination of a hæmoglobin product with hydrochloric acid is formed,

called *haemin*. It crystallizes in rhombic plates or prisms of mahogany brown color (Fig. 168, 1). Such crystals would show that a suspected stain was a blood stain, but they afford no indication of the species of animal from which it was derived.)

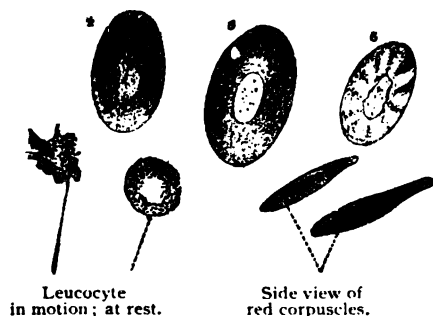

FIG. 169.—BLOOD CORPUSCLES FROM A FROG.
4, 5, and 6, Surface views of red corpuscles, 6 after treatment with water. $\times 600$.

The dimensions of red corpuscles are quite constant. Those in human blood average 7.5μ in diameter and ordinarily vary from 7.2 to 7.8μ . They sometimes surpass these limits. In

biconcave form they are about 1.6μ thick. The cups average 7μ in diameter and are 4μ in depth. Spherical corpuscles are said to be 5μ in diameter. (The blood of mammals other than man also contains cups which become discs. The latter are oval in the camel group but round in all others.) Their average diameters are less than in man (7.3μ in the dog, 7.48μ in the guinea-pig), but the species of animal cannot satisfactorily be determined from the diameter of the corpuscles. It should be noted that the blood of amphibians, reptiles and birds, in the adult contains only nucleated red corpuscles which are oval discs more or less biconvex. They are very large in amphibia (Fig. 169).

(The number of red corpuscles in a cubic millimeter of human blood averages five million for men, and four million five hundred thousand for women.) By diluting a small measured quantity of blood and spreading it over a specially ruled slide, the corpuscles may be counted, and the num-

ber per cubic millimeter calculated. A diminished number is of clinical importance.

The duration of the life of mature red corpuscles is unknown, but is supposed to be brief. They may be devoured intact by phagocytes, but generally they first break into numerous small granules. These may be ingested by certain leucocytes, or by the peculiar endothelial cells of the liver. Their products are thought to be eliminated in part as bile pigment. (The destruction of red corpuscles occurs especially in the spleen and haemolymph glands; to a less extent in the lymph glands and red bone marrow.) Pigmented cells in some of these structures derive their pigment from destroyed corpuscles. Sometimes a 'stippling' or granule formation occurs within the corpuscle, which has been ascribed to degeneration of the haemoglobin. The dissolution of red corpuscles is known as haemolysis and follows the injection of certain poisonous substances into the blood. It occurs in various diseases. The study of the effects of mixing the blood of one species of animal with that of another has provided a very perfect means of distinguishing the species from which a blood stain of unknown origin may have been derived. Such studies are not histological, however.

The account of the mammalian red corpuscles may be summarized as follows. Erythroblasts with large reticular nuclei, cell membranes, and a protoplasmic net, are the first blood cells in the embryo. They multiply by mitosis in the circulating blood, and most of them by acquiring small dense nuclei become normoblasts. Haemoglobin has meanwhile developed in their protoplasm which loses its reticulum. The membrane is no longer well defined. The nucleus after more or less fragmentation becomes either absorbed or extruded from the cell, which thereupon is cup shaped. The cups are flexible and very susceptible to osmotic changes, swelling or shrinking with alterations in the density of the surrounding plasma. They are destroyed by dissolution or fragmentation, and are often devoured by phagocytic cells. From them pigments with or without iron are developed. The red corpuscles in the adult are formed chiefly in the red bone marrow, and are destroyed especially in the spleen and haemolymph glands; some of their products are eliminated in the bile.

White corpuscles. The leucocytes are those blood cells which retain their nuclei and do not contain haemoglobin. About eight thousand occur in a cubic millimeter of human blood. If their number exceeds ten thousand the condition is called *leucocytosis* and becomes of clinical importance. There exists, therefore, normally but one leucocyte for five or six hundred red corpuscles. In the circulating blood the two sorts are said not to be evenly mixed; the leucocytes are more numerous in the

slower peripheral part of the blood stream, near the endothelium. The leucocytes may be divided into three classes according to nuclear characteristics, namely into *lymphocytes*, *large mononuclear leucocytes*, and *polymorphonuclear leucocytes*.

Lymphocytes are large and small. The ordinary small ones are about the size of red corpuscles, 4 to 7.5 μ in diameter. Large ones may double this diameter. Their protoplasm forms a narrow rim, sometimes almost imperceptible, about the dense round nucleus (Fig. 170, A). The chromatin is arranged in a network associated with coarse chromatic masses such as cause a characteristic checkered appearance. Some of the masses rest against the nuclear membrane. Lymphocytes are capable of amoeboid motion but not to the extent of the polymorphonuclear type. They form from 22 to 25 % of all leucocytes.

Large mononuclear leucocytes, sometimes 20 μ in diameter, possess round, oval, slightly indented, or crescentic nuclei, which are *vesicular* and usually eccentric in position. Their chromatin occurs in a few large

FIG. 170.—LEUCOCYTES AS SEEN IN A SECTION OF HUMAN TISSUE PRESERVED WITH ZENKER'S FLUID. A, Lymphocyte; B, large mononuclear leucocyte; C, three polymorphonuclear neutrophils.

granules; as a whole the nucleus is clear and pale (Fig. 170, B). The protoplasm, which is abundant, usually lacks coarse granules or other distinctive features. Sometimes it contains a few neutrophilic granules to be described

presently. These cells are notably phagocytic. They form only from 1 to 3 % of the leucocytes. In certain respects they are intermediate between lymphocytes and polymorphonuclear cells.

Polymorphonuclear leucocytes are cells somewhat larger than red corpuscles, being from 7.5 to 10 μ in diameter. They are characterized by having nuclei with irregular constrictions leading to an endless variety of shapes (Fig. 170, C). The nodular subdivisions may be connected by broad bands or by slender filaments. (It is said that in degenerating cells the nucleus is divided into several separate masses. Such unusual forms can properly be called 'polynuclear,' an abbreviated term which is a misnomer as applied to the ordinary cells; 'mononuclear' as designating the preceding types is also unfortunate since it implies that others have several nuclei.) The irregular shape of the polymorphous nuclei has been ascribed to degeneration, comparable with irregularities in the erythroblast nuclei, and also to amoeboid changes associated with those of the cell body. It has been asserted that the nuclei become rounded when the cells are at rest. The latter explanation appears improbable. In the protoplasm a

centrosome, or a group of its minute subdivisions, has been found in the concavity of the nucleus. (A delicate cell membrane has been described, but membranes are usually considered lacking in all forms of leucocytes.) A fundamental characteristic of polymorphonuclear leucocytes is the development of distinct *granules* in their protoplasm. These are more definite structures than occur in ordinary protoplasm, so that lymphocytes together with the large mononuclear cells are considered *non-granular*. Not only

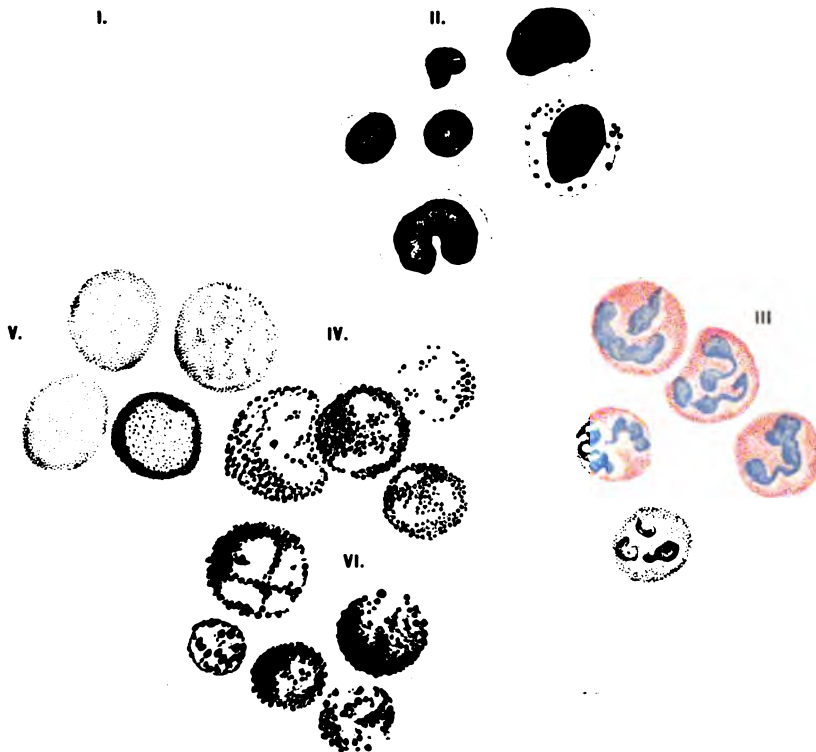

FIG. 171.—THE BLOOD CORPUSCLES. (WRIGHT'S STAIN.) (E. F. Faber, from Da Costa's Clinical Hematology.)

I, Red corpuscles. II, Lymphocytes and large mononuclear leucocytes. III, Neutrophils. IV, Eosinophils. V, Myelocytes (not found in normal blood). VI, Mast cells.

do the granules differ in size but also in staining reaction as may be seen by employing the 'blood stains.' A drop of blood is spread thinly on a cover glass and dried, afterwards being stained with a mixture of acid and basic dyes. The details of nuclear structure are not preserved, but the granules are clearly differentiated. With several of the blood stains the fine granules stain purple or lilac and the coarse ones are red in some cells and blue in others. Only one sort of granule occurs in a single cell. Figure 171 shows corpuscles from such a preparation.

Cells containing coarse blue granules, which often obscure the nucleus, are called *mast cells*. (The German word *mast*, meaning food, was applied to them because of supposed nutritive functions.) They form about 0.5 % of the leucocytes in the blood. Along the blood vessels, especially in the mesentery, mast cells may be found in connective tissue if it is hardened in alcohol and stained with a basic stain like methylene blue. Zenker's fluid, a preservative often used, destroys these granules. (The mast cells of connective tissue are larger than those in the blood, and generally have rounded nuclei. They have been said to arise independently of the "mast leucocytes.")

Polymorphonuclear cells with coarse granules which stain red with eosin, an acid stain, are called *eosinophiles* [oxyphiles, acidophiles]. They form from 2 to 4 % of the leucocytes in the blood, a proportion greatly increased in certain diseases. Eosinophilic cells occurring in connective tissue sometimes have round nuclei. It is questionable whether such forms are derived from the eosinophiles which migrate from the vessels.

The third type of granular cell, unlike the other kinds, contains fine granules, and these stain purple or lilac by taking both stains to some extent. They are called *neutrophiles* and form 70 to 72 % of the leucocytes in the blood. They are actively amoeboid and are the principal wandering cells of the body, leaving the blood vessels more readily than other forms.

The relation of the various leucocytes to one another has not yet been determined. The first forms which appear in embryonic blood have rounded nuclei and are perhaps intermediate between lymphocytes and large mononuclear leucocytes. They resemble the young erythroblasts from which they may be derived. (Many authorities consider it probable that there is a common origin for all the blood cells.) (Like the red corpuscles the leucocytes in the adult are produced in the meshes of reticular tissue outside of the blood vessels; the lymphocytes chiefly in the lymph glands, and the granular leucocytes chiefly in the red bone marrow where the red corpuscles also develop.) The lymphocytes appear in the circulation before the granular leucocytes. An investigator (Engel) of the blood in pig embryos found that well defined leucocytes similar to lymphocytes appeared first in pigs of 8 cms. Another investigator (Sabin) has recorded that in the lymph glands of an 8 cm. pig the lymphocytes are first recognizable. From these independent studies it seems that lymphocytes appear in the lymph glands and in the blood at about the same time. "In the guinea pig there seems to be a connection between the time of the appearance of the polymorphonuclear leucocytes in the marrow and in the blood" (Jolly and Acuna). The granular leucocytes appear in the blood and in the marrow at first as cells with round nuclei. Such cells

in the adult are found normally only in the marrow and are called *myelocytes*. They enter the blood when their protoplasm is full of the granules which develop gradually, and when their nuclei are polymorphous. Only in disease are myelocytes and erythroblasts found in the blood of adults but they circulate normally in the blood of young embryos. The important question, whether the leucocytes arise directly from the mesenchymal tissues of lymph gland and bone marrow, or from cells which have emigrated into them from the blood vessels, has not been determined.

The large mononuclear cells with round nuclei are thought by some to be cells from which both lymphocytes and granular forms arise. The granules may be secretory products. Eosinophilic granules were once thought to be transformations of the neutrophilic, occurring in old corpuscles. Lately they have been regarded as the ingested fragments of red corpuscles, but the fact that they rarely, if ever, are mixed with neutrophilic granules is against this view. The form of granule seems to be determined by unknown factors early in the differentiation of the leucocytes, and to be fixed for a given cell after the first granules have appeared.

In connection with the terms applied to leucocytes it should be noted that those with basophile granules are not called basophiles as would be consistent, but *mast cells*. The non-granular lymphocytes and large mononuclear cells are, however, sometimes called basophiles because their protoplasm takes a pale basic stain. This is undesirable. Mast cells were originally called *plasma cells*, a term now applied to oval cells derived from lymphocytes by an increase in their protoplasm (Fig. 49, p. 47). They have eccentric nuclei, and their non-granular protoplasm stains deeply with basic dyes. Plasma cells occur in connective tissue, but probably not in the blood, they are of pathological importance.

The varieties of leucocytes may be reviewed as follows:

Lymphocytes, 22 to 25 % of the leucocytes, are small (about the size of a red corpuscle) or large (perhaps twice the diameter of a red corpuscle), non-granular, with round checkered nuclei.

Large mononuclear leucocytes, 1 to 3 %, may be two or three times the diameter of red corpuscles. They are non-granular, or with few granules, and have pale vesicular nuclei, round or crescentic.

Polymorphonuclear leucocytes, larger than red corpuscles, are granular, with nuclei variously constricted or bent. They include,—

Mast cells, 0.5 %, with very coarse basophilic granules obscuring the nucleus.

Eosinophiles, 2 to 4 %, with coarse eosinophilic granules.

Neutrophiles, 70 to 72 %, with fine neutrophilic granules.

Blood plates or platelets are round or irregular protoplasmic structures, 2 to 4 μ in diameter. From 245,000 to 778,000 have been estimated to occur in a cubic millimeter of human blood. They are readily reduced to granular debris in ordinary sections but when well preserved and stained with Wright's blood stain it appears that they have dark granular centers and clear peripheral zones (Fig. 172). They have formerly been interpreted as small nucleated cells, and as fragments of leucocytes. Dr. J. H. Wright has recently shown that they are fragments of elongated pseudopodia of the giant cells in the bone marrow. Their peripheral zone is ectoplasm and their inner granular part is endoplasm. Consequently they are non-nucleated. The giant cells are not always producing blood plates. Only certain of them show the pseudopodia, which have been observed extending

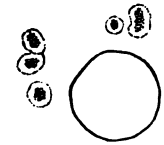

FIG. 172. — BLOOD PLATES BESIDE A RED CORPUSCLE.

into the blood vessels. In the blood the plates exist for some time, as they are found in clots several days old. The function of the plates is unknown. In drawn blood they rapidly adhere to one another forming masses, but not rouleaux. Sometimes they present irregular projections and so have been described as amoeboid.

In the clotting of blood the plasma separates into a solid part, the *fibrin* and a thin fluid, the *serum*. The blood clot or thrombus consists of fibrin with the entangled corpuscles, a mass which contracts after it forms, squeezing out the serum. The fibrin is deposited (precipitated?) in slender threads which radiate from the blood plates and form nets shown in Fig. 173. Therefore the plates have been considered active agents

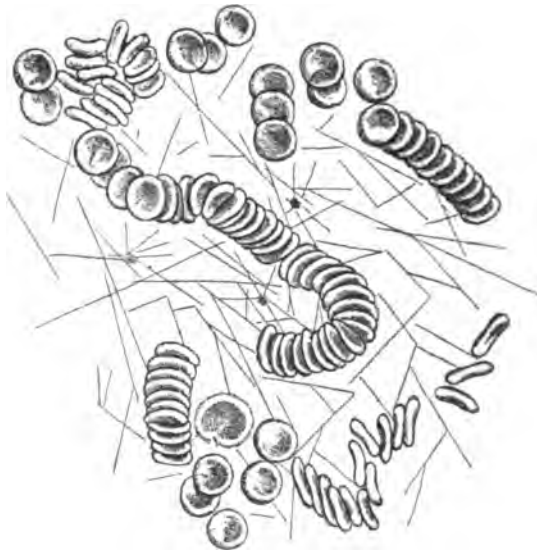

FIG. 173. — RED CORPUSCLES FORMING ROULEAUX. FIBRIN IN FILAMENTS RADIATING FROM BLOOD PLATES. (From Da Costa's Clinical Hematology.)

in the clotting of blood and have been called thrombocytes. In the blood of amphibia, spindle shaped nucleated cells smaller than their red corpuscles possess adhesive properties and are also named thrombocytes. Since

the plates have been shown to be fragments of giant cells they can scarcely be homologous with the amphibian thrombocytes.

Plasma is the fluid intercellular substance of the blood. It contains various granules some of which are small fat drops received from the thoracic duct. Others occurring in variable quantity are refractive particles, not fatty, either round or elongated; they are known as haematomakonia (or haemokonia). In ordinary sections the plasma appears as a granular coagulum.

LYMPH.

The contents of the lymphatic vessels is called lymph. It is a fluid which may contain the various cellular elements of blood in small numbers. Red corpuscles and polymorphonuclear leucocytes are occasional. Lymphocytes are the most abundant cells, and some of them have considerable protoplasm and are phagocytic. (The lymph fluid is not identical with plasma or with tissue fluids, yet all three are similar.) Nutrient material from the plasma traverses the tissue fluids to the epithelial cells, certain products of which pass back into the tissue fluids. They may be taken up by the blood or by the lymph, first passing through the endothelial cells of the vessels. From the intestine much of the absorbed fat is transferred across the tissue spaces to the lymphatic vessels in which it forms a milky emulsion known as *chyle*. (The small lymphatic vessels containing it have been known as lacteals.) This example shows that lymph may exist in more than one form. In the subclavian veins it mingles with the blood plasma.

In ordinary sections lymph appears as a fine coagulum, containing a few lymphocytes, and occasionally other corpuscles.

III. SPECIAL HISTOLOGY.

BLOOD FORMING AND BLOOD DESTROYING ORGANS.

BONE MARROW.

Bone marrow is the soft tissue found within the central cavities of bones. Its source in the embryo is the vascular mesenchyma invading a cartilage which is being replaced by bone. Early in its development it contains osteoblasts and osteoclasts, and these cells may be found in adult marrow where it is in contact with the bone. The greater part of the mesenchyma becomes reticular tissue with fat cells intermingled. The meshes of the reticular tissue are occupied by an extraordinary variety of cells, most of which are called *myelocytes* (marrow cells).

In ordinary sections the marrow appears as a compact tissue of small cells riddled with large round holes. Under high magnification the holes are seen to be fat cells the nuclei of which are here and there included in the section (Fig. 174). The reticular framework of the marrow consists of flattened cells generally seen cut across; their nuclei then appear slender and elongated. The abundant meshwork of fibrils associated with these cells is not apparent in ordinary sections. In the meshes are found *giant cells*; *premyelocytes*; *myelocytes* which are *neutrophilic*, *basophilic* or *eosinophilic*; *erythrocytes*; *lymphocytes*; and mature corpuscles both red and white.

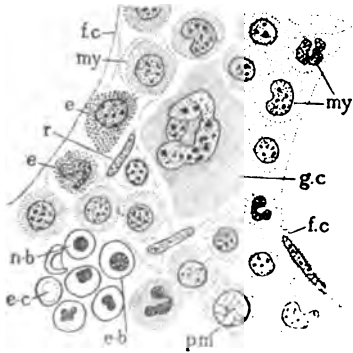

FIG. 174.—HUMAN BONE MARROW.
e., Eosinophilic myelocyte; e-b., erythroblast; e-c., erythrocyte; f.c., part of the protoplasmic rim of a fat cell; g.c., giant cell; my., neutrophilic myelocyte; n-b., normoblast; p.m., premyelocyte; r., reticular tissue cell.

The giant cells of the marrow have a single polymorphous nucleus. They have been named therefore 'megakaryocytes,' in distinction from the multinucleate osteoclasts or 'polykaryocytes.' The nucleus is so large that it may be cut into several slices, and by combining these it has been found that the entire nucleus is a hollow sphere with perforated walls. The nuclei, however, are very irregular and some may be of other forms. With Wright's stain the protoplasm clearly shows an outer hyaline exoplasm and an inner granular endoplasm. It has been said that the latter

is divisible into two concentric zones, which differ from the protoplasm within the nuclear sphere. In ordinary preparations these details are not evident. A large number of centrosome granules (over one hundred) has been found, and pluripolar mitoses have been observed. A phagocytic function has been ascribed to these giant cells, but it has also been denied. Their origin is unknown, but is said to be from the leucocyte series of cells. (The important function of producing blood plates has but recently been established (see page 150).)

Premyelocytes are cells with large round vesicular nuclei containing one or two coarse chromatin masses, and surrounded by basic protoplasm free from specific granules. It is possible that these cells are parents of myelocytes.

2. Myelocytes are cells larger than polymorphonuclear leucocytes, having round or crescentic nuclei and protoplasm containing a varying quantity of specific granules, either neutrophilic, basophilic, or eosinophilic. The young cells have round nuclei and few granules. The oldest become the granular leucocytes ready to enter the blood vessels. Several generations derived by mitosis intervene between the young myelocytes and the mature leucocytes. Most of the myelocytes are finely granular and neutrophilic. Some are coarsely granular and eosinophilic; others contain the basophilic mast cell granules, but these are not well preserved in ordinary specimens. In certain diseases myelocytes enter the circulating blood, and they appear in smears as shown in Fig. 171, p. 147.
3. Erythrocytes are generally found in clusters, some being young with vesicular nuclei, others being normoblasts with dense irregular nuclei such as have already been described. Rarely a nucleus may be found which apparently is partly extruded. Cup shaped corpuscles are seen in the tissue meshes.
4. Lymphocytes are not a conspicuous element of the marrow, yet they are present and sometimes in disease become abundant.

(The relations of the blood vessels to the reticular tissue are of great interest. It has been thought that the endothelium blends with the reticulum so that no sharp distinction can be made between the two. It seems more probable that the endothelium is merely more permeable than usual by a freer separation of its cells. The same problem is presented by the blood vessels and reticular tissue of the lymph glands and spleen.)

(The functions of the marrow are the production and dissolution of the bone, the storing of fat, the formation of granular leucocytes (neutrophiles, eosinophiles, and mast cells), of red corpuscles, and to a less extent of lymphocytes; to these some would add the destruction of red corpuscles as indicated by ingested fragments and intercellular granules.)

Such marrow as has just been described is called *red marrow*. It occurs in the bones of embryos and persists in the flat bones of the adult,—those of the skull, the bodies of the vertebrae, the ribs and sternum, the epiphyses, and the heads of the humerus and femur. The shafts of the long bones contain *yellow marrow* which resembles ordinary fat tissue. Between the fat cells an occasional plasma cell or myelocyte may occur. Yellow marrow is formed from red by the development of true fat cells and not by fatty degeneration of myelocytes. In disease it may resume its blood forming function and become red. In starvation it becomes mucoid like other fat tissue.

LYMPH NODULES AND LYMPH GLANDS.

Lymph glands, haemolymph glands, and the spleen have a similar origin in the embryo. They are at first small dense areas of *mesenchyma* developing near blood and lymphatic vessels. The blood vessels extend into these areas producing a notch on one side of the mass, known as the *hilus*. Here in the adult the arteries enter and veins leave. After the invasion of the blood vessels the dense tissue is transformed into reticular tissue containing lymphocytes. The lymphocytes occur especially in that part which surrounds the arteries. The veins tend to be at the periphery of the compact lymphoid tissue surrounding the arteries and to be associated with a portion of the reticulum which is comparatively free from lymphocytes. Lymphatic vessels spread over the surface and into the substance of the lymph glands, but they are absent from haemolymph glands and from the spleen.

Lymph glands (also called lymph nodes) in early stages of development are shown in Fig. 175, the left half of which represents a younger stage than the right. The left portion shows a mass of reticular tissue and lymphocytes penetrated by an artery and a vein which join through *capillaries*. It is surrounded by a network of lymphatic vessels some of which are afferent and others, toward the hilus, are efferent. Such structures occurring in the adult are called *solitary nodules* [follicles]. They are abundant in the walls of the intestine and respiratory tubes. Each is an area of lymphocyte production characterized by crowded nuclei which stain deeply with haematoxylin. Under low magnification the nodule appears as a mass of dark granules (Fig. 244, p. 216) in the center of which a lighter area is sometimes seen, the *germinative center*. Here the cells are larger, resembling the large mononuclear leucocytes of the blood, and are frequently found in mitosis. They are thought to give rise to lymphocytes. The reticular tissue, which is concealed by the cells

in its meshes, forms a coarser net in the germinative centers than in the peripheral part of the nodule. Blood vessels within the nodule are inconspicuous and the surrounding lymphatic vessels are sometimes absent.

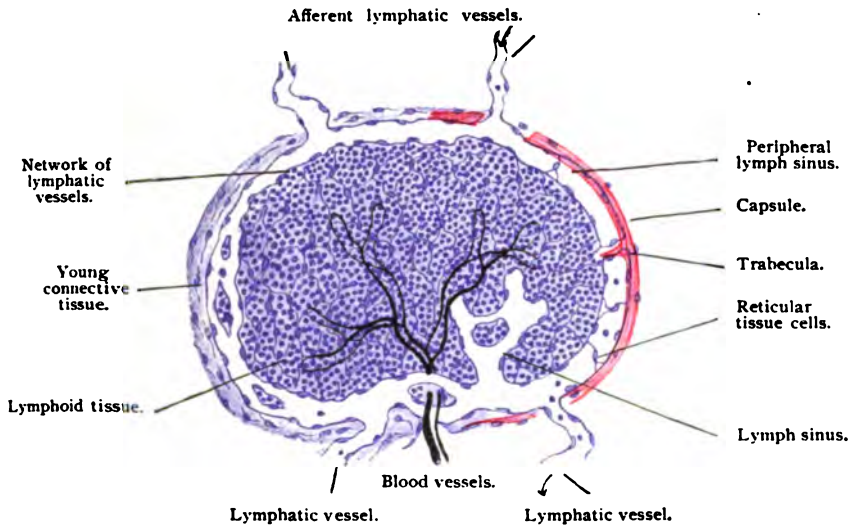

FIG. 175.

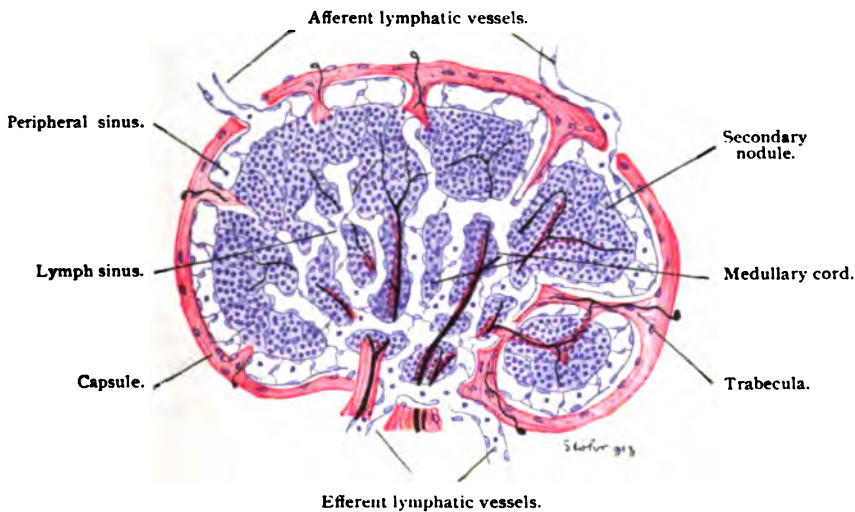

FIG. 176.

DIAGRAMS REPRESENTING FOUR STAGES IN THE DEVELOPMENT OF LYMPH GLANDS.

Certain of the solitary nodules are merely transient local accumulations of lymphocytes which are diffusely distributed in the layer of reticular tissue found beneath the intestinal epithelium.

In the small intestine and in the vermiform process, lymphatic nodules occur side by side, so as to form macroscopic areas visible on the inner surface of the intestine. They are broadly elliptical, and usually from 1 to 5 cms. long though occasionally much longer. From two to forty or more nodules may enter into the formation of one of these aggregate nodules [Peyer's patches] and they may remain distinct though adjacent, as in Fig. 241, p. 213, or they may be confluent. In the latter case they may be recognized by their germinative centers. Their structure is that of the solitary nodules.

The lymph glands are round or bean shaped structures, varying in length from a few millimeters to a few centimeters. (They occur along the courses of the lymphatic vessels,) as is shown in text books of anatomy. In producing a lymph gland, as seen on the right of Fig. 175, a connective tissue capsule forms around the lymphoid tissue, into which it later sends trabeculae and plate-like prolongations. These may unite with similar trabeculae from the region of the hilus, as on the right of Fig. 176, thus making columns of connective tissue extending from one side of the gland to the other. (Such a complete trabecular system is found only in the larger lymph glands.) The capsule consists of connective tissue with elastic elements which increase with age. It contains also scattered smooth muscle fibers; the trabeculae are of similar structure.

(Beneath the capsule and surrounding the trabeculae, there is a reticular meshwork comparatively free from lymphocytes. This is called the lymph sinus.) It is in free communication with the afferent and efferent lymphatic vessels, and is also continuous with the reticulum of the dense lymphoid tissue. Its embryological relation to the lymphatic vessels has not been satisfactorily determined. Some consider that it is a network of endothelial tubes closely investing slender strands of reticular tissue; others believe that the endothelial tubes are penetrated by the reticular tissue; and still others that the endothelium blends inseparably with the reticulum, into which the lymphatic vessels therefore open freely. (It seems justifiable to maintain that endothelium and reticular tissue are distinct, though in close relation.) (All of the functions and appearances of the sinus can be explained if the endothelial lymphatic vessels are regarded as freely permeable in the gland, by separation of their cells from one another.) Fig. 178 shows the trabeculae highly magnified; between them and the dense lymphoid tissue are the lymph sinuses.

(Several organs can be divided into an outer and an inner portion, called *cortex* (meaning bark) and *medulla* (pith) respectively. The lymph gland is one of these. Its cortical part, shown in Figs. 176 and 179, consists of large lymphoid masses resembling nodules and containing germi-

native centers. These are sometimes called secondary nodules. The medullary portion includes cord-like prolongations of the nodules, called medullary cords. The secondary nodules often are incompletely separated from one another and the cords join to form a network. Both the nodules and the cords are enveloped by the lymph sinuses, and the trabeculae if present are in the midst of the sinuses (Figs. 177 and 178). The nodules and cords are both composed of lymphocytes in a close-meshed reticular tissue.

(The blood vessels, of the lymph gland in part enter from various points in the capsule and run in the trabeculae, but the chief vessels enter at the hilus.) The artery divides into several branches which remain in

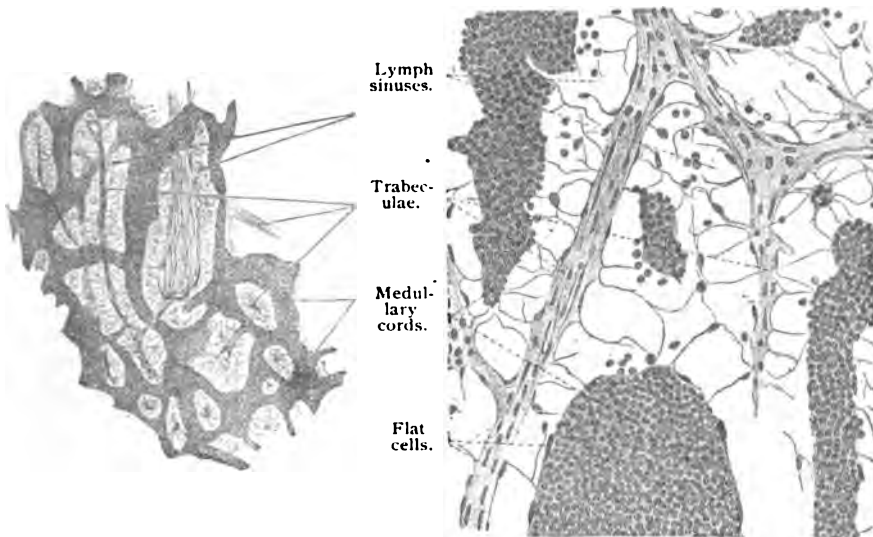

FIG. 177.

FIG. 178.

FROM VERTICAL SECTIONS THROUGH THE MEDULLA OF A LYMPH GLAND OF AN OX.

Fig. 177, $\times 50$, shows the medullary cords and trabeculae cut lengthwise in its upper part, and cut across in its lower part. Both the cords and the trabeculae form continuous networks. Fig. 178, $\times 240$, shows the fine reticular tissue of the lymph sinus, containing a few leucocytes.

the trabeculae for only a short distance, and then cross the lymph sinuses to the medullary cords. They extend through the axes of the cords into the nodules, giving off small branches which form capillary networks and unite in veins found at the periphery of the nodules and cords. The veins soon cross the sinuses and enter the trabeculae in which they travel toward the hilus. (A central artery, surrounded by lymphoid tissue together with peripheral veins, is found not only in lymph glands but also in the spleen.)

The lymphatic vessels penetrate the capsule at several points and become involved in the lymph sinuses. Through these, partly in endothelial tubes, and partly in tissue spaces, the lymph flows toward the hilus which it

leaves in the efferent vessels, fewer in number than the afferent. Lymphocytes are added to the lymph as it passes across the gland.

Nerves to the lymph glands are not abundant. They consist of medullated and non-medullated fibers which form plexuses about the blood vessels, and supply the muscle cells in the capsule and trabeculae. They have not been found in the nodules and cords.

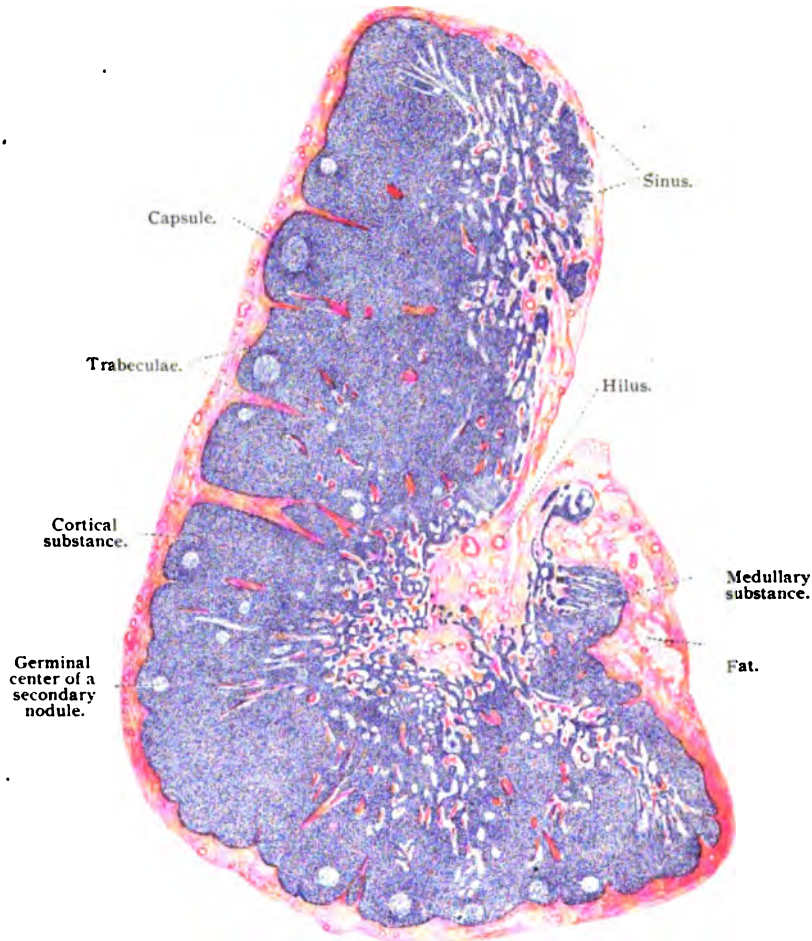

FIG. 179.—LONGITUDINAL SECTION OF A HUMAN CERVICAL LYMPH GLAND. X 12.

The function of the lymph glands is not only to produce lymphocytes which enter the lymphatic vessels, but also to "filter the lymph." If certain poisonous substances, inert particles, or bacteria are brought to the gland in the lymph, they may be removed by phagocytic endothelial or reticular cells. The gland at the same time may become enlarged by congestion, and by multiplication of its cells.

HAEMOLYMPH GLANDS.

Haemolymph glands resemble lymph glands in form and also in size, ranging from that of a "pinhead to an almond." They occur especially in the retro-peritoneal tissue near the origin of the superior mesenteric and renal arteries, but also in the thorax and neck. (They are darker than lymph glands, and on section yield blood in place of lymph. No lymphatic vessels are associated with typical haemolymph glands, and instead of a lymph sinus they possess a similar structure filled with blood, the *blood sinus*.) The lymphoid tissue with its blood supply, together with the capsule and trabeculae, are like the corresponding structures in lymph glands. The capillary blood vessels, however, are readily permeable so that their contents, both plasma and corpuscles, escape into the blood sinus. The haemolymph gland is therefore a blood filter. Many blood corpuscles fragment and are removed from the circulation by phagocytic cells which in consequence become pigmented. Eosinophilic cells which have been found in haemolymph glands have been explained as due to the ingestion of haemoglobin products. Haemolymph glands have as a second function that of producing lymphocytes which may enter the blood vessels.

After accidents accompanied by extravasations of blood, the lymph sinuses of lymph glands may be filled with red corpuscles conveyed to them by afferent lymphatics. Such glands should not be confounded with haemolymph glands which have no lymphatic vessels. It has been said, however, that intermediate forms between the two sorts of glands occur, meaning that some normal lymphatic glands contain blood in their sinuses derived from their own blood vessels. (The embryology of haemolymph glands is unknown but it is not supposed that they are lymph glands which in the course of development have lost their lymphatic vessels. They are regarded rather as structures which are distinct from the outset, and which are closely related to the spleen.)

SPLEEN.

The spleen, being five or six inches long and four inches wide, is much the largest organ of the lymph gland series. It is the first of them to develop, appearing in rabbits of 14 days (10 mm.) as a condensation of the mesenchyma in the dorsal mesentery of the stomach. At this stage the only lymphatic vessels in the embryo are those near the jugular vein. Lymph glands are not indicated until six days later. The blood vessels enter the spleen at its hilus and branch freely. It is unknown whether or not the artery ever connects with the vein. Surrounding the arterial branches there is a zone of lymphoid tissue which is so highly developed

in reptilian spleens that they resemble closely mammalian haemolymph glands. In the guinea pig the lymphoid sheath of the arteries is continuous, though narrow; in man it is so interrupted as to form a succession of spindle-shaped or spherical masses called *splenic nodules* [Malpighian corpuscles].

An arterial branch passes through each nodule. Thus, as compared with the haemolymph gland, the spleen is deficient in lymphoid tissue (Fig. 180).

The bulk of the spleen is composed of *splenic pulp*, which corresponds with the blood sinus of the haemolymph glands. Its framework of reticular tissue is continuous with that of the nodules, and it contains blood corpuscles of all sorts, special phagocytic cells known as *splenic cells*, and the terminal branches of both arteries and veins. There are no lymphatic vessels within the spleen. The capsule and trabecular framework are highly developed as in the largest lymph glands. The following features

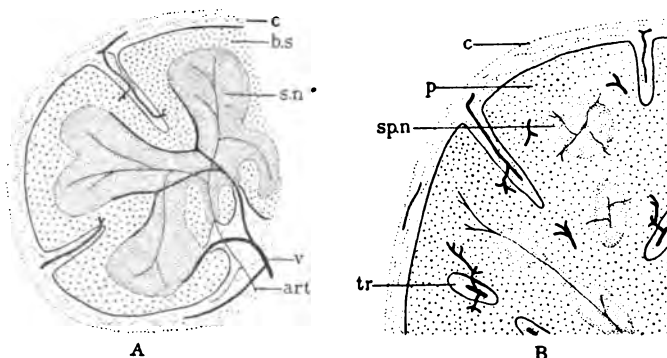

FIG. 180.—DIAGRAM OF A HAEMOLYMPH GLAND, A, AND OF A PART OF THE SPLEEN, B. The arteries are shown as slender lines (art.) and the veins as heavy ones (v.); c., capsule; b.s., blood sinus, corresponding with the splenic pulp, p.; s.n., secondary nodule; sp.n., splenic nodule; tr., trabecula.

of the spleen may be described in turn; the blood vessels, the pulp, the nodules, the capsule and trabeculae, and finally the nerves.

As shown in the diagram, Fig. 181, the splenic artery enters at the hilus and, accompanied by veins, its branches are found in the largest trabeculae. When about 0.2 mm. in diameter the arteries leave the trabeculae in which the veins continue further. The arteries, however, are still surrounded by a considerable connective tissue layer, the outer portion of which becomes reticular and filled with the lymphocytes of the nodules. The nodules occur near where the artery branches. Small arterial twigs ramify in the nodules, in the periphery of which they anastomose before passing on to the pulp. When the main stems are about $15\ \mu$ in diameter they lose their surrounding lymphoid layer and pass into the pulp where they form brush-like groups of branches (*penicilli*). These branches do

not anastomose. For a short distance before their termination the walls of these branches possess ellipsoid thickenings due to a longitudinal ar-

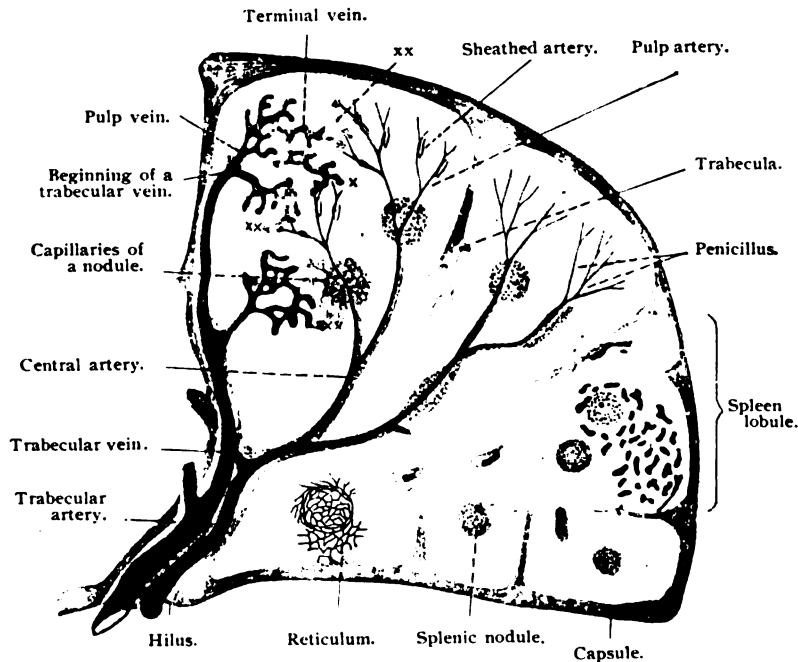

FIG. 181.—DIAGRAM OF THE BLOOD VESSELS OF THE HUMAN SPLEEN. At X is shown the direct connection of terminal arteries with terminal veins (the existence of such a connection has been questioned). At XX and XXX are the free endings of the terminal veins in the pulp and near the nodules respectively.

rangement of closely applied reticular fibers. These 'sheathed arteries' are 6-8 μ in diameter, and have been supposed to regulate the amount of blood which enters the distal portion of the artery. Some authorities state that this distal part connects with the terminal veins, meeting them at an acute angle. According to others such connections are infrequent, and still others believe that the arteries empty only into the reticular tissue. Numerous careful injections have shown the readiness with which the arterial blood mingles with the pulp cells.

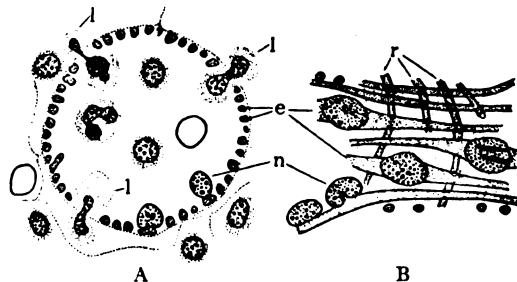

FIG. 182.—CROSS SECTION (A) AND SURFACE VIEW (B) OF TERMINAL VEINS FROM THE HUMAN SPLEEN. e., Rod shaped endothelial cells, with projecting nuclei. n; r., encircling reticular tissue; l., leucocytes passing between the endothelial cells. (After Weidenreich.)

The *terminal veins* begin as dilated structures (sometimes unfortunately called 'splenic sinuses,' or 'ampullae,' the latter term being applied also to the terminal arteries). Their endothelial cells are so long and slender as to suggest smooth muscle fibers, and like certain other endothelial cells they are contractile. Their edges are not closely approximated, so that corpuscles may pass between them freely as shown in Fig. 182. Around them are encircling reticular tissue fibers, and a continuous basement membrane-like structure has been described stretching across the intervals between the endothelial cells. The existence of such a membrane has recently been denied. A peculiar feature of the endothelial cells is their

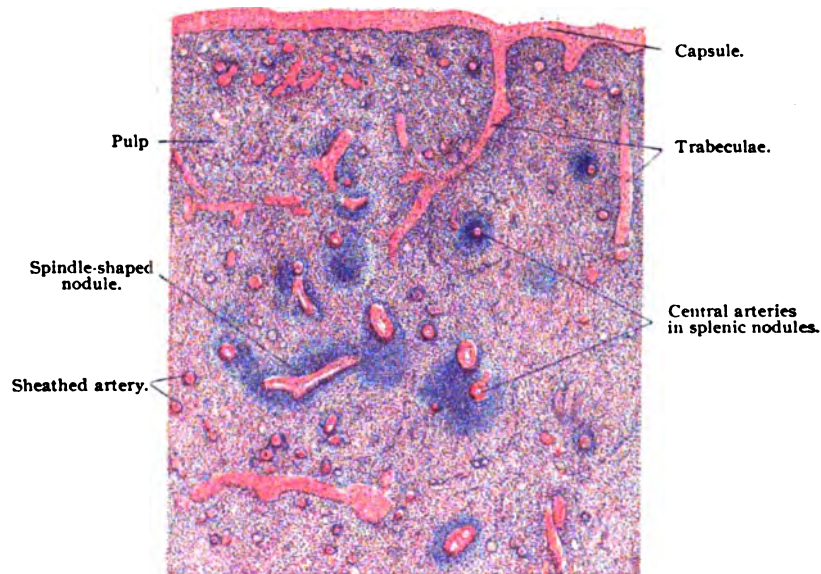

FIG. 183.—PART OF A SECTION OF THE SPLEEN FROM AN ADULT MAN. $\times 15$.

projection into the lumen of the vessel, their nuclei being at the summits of these elevations as shown in Fig. 182. Several terminal veins unite to form a pulp vein which enters a trabecula in which it passes toward the hilus. The trabecular veins join to form the splenic vein.

The splenic pulp consists of a reticular tissue framework such as has been described on p. 39. It supports the terminal arteries and the terminal and pulp veins, and in its meshes are the white and red corpuscles passing between them.

The pulp appears as a diffuse mass of cells infiltrated with red corpuscles, and since the vessels within it are thin walled and hard to follow, likewise containing corpuscles, it is often impossible in ordinary sections to

determine which cells are inside and which are outside of the vessels (Fig. 183). The nodules are not sharply separated from the pulp, so that lymphocytes are abundant in their vicinity. These lymphocytes enter the terminal veins and thus are removed from the spleen. (In the splenic vein the proportion of lymphocytes to red corpuscles is said to be seventy times as great as in the splenic artery.) One for every four red corpuscles has been reported by two investigators, but later estimates are lower. (It seems evident that lymphocyte production is an important function of the spleen. *Function*) Another is the filtration of the blood passing through the pulp. As in haemolymph glands granular debris is found, and there are phagocytic, pigmented, and eosinophilic cells. (The phagocytes are cells with large round nuclei and considerable protoplasm.) They vary in size, but the small forms are most numerous; these are called *splenic cells*. Some are described as multinucleate. Erythroblasts are not found in the normal adult human spleen; in certain blood diseases, however, they occur in it and are normal in some adult mammals, as in the skunk. They are abundant in the spleens of human embryos. Giant cells are numerous in the spleens of young animals but are seldom found in the human adult. They are described as megakaryocytes. The formation of granular leucocytes, which has been asserted, presumably does not occur.

(The splenic nodules are quite like the secondary nodules of lymph glands.) They consist of a reticular tissue framework continuous with that of the pulp, but having coarser meshes. Fine elastic fibers are associated with it. It contains lymphocytes, and near the central arteries germinative centers are sometimes distinct. The nodules have been regarded as varying in shape from time to time, being but transient accumulations of lymphocytes.

(The capsule of the spleen is divided into two layers. The outer is the *tunica serosa* and the inner, the *tunica albuginea*.) The serosa consists of the peritoneal mesothelium which covers the spleen except around its hilus, and of the underlying connective tissue. The albuginea is a dense layer of connective tissue, containing elastic networks and smooth muscle fibers. Similar tissue is found in the trabeculae. The muscle elements are less numerous in the human spleen than in those of many animals. By contraction they force blood from the pulp and cause the circulation to follow more definite channels. (When they are paralyzed the pulp becomes filled with the blood corpuscles. *Contractile* (X) (X))

The nerves of the spleen, from the right vagus and the coeliac sympathetic plexus, are medullated and non-medullated fibers, chiefly the latter. They form plexuses around the blood vessels (Fig. 184) and send fibers into the pulp. Besides supplying the muscles of the vessels and

trabeculae, some of them are thought to have free sensory endings. Lymphatic vessels are said to occur in the capsule and trabeculae, but not in the pulp or nodules of the spleen.

The spleen is a large organ, without obvious subdivisions. On its surface, when fresh, there is a mottled effect due to areas bounded more or less definitely by trabeculae. Such areas, about 1 mm. in diameter, have been described by

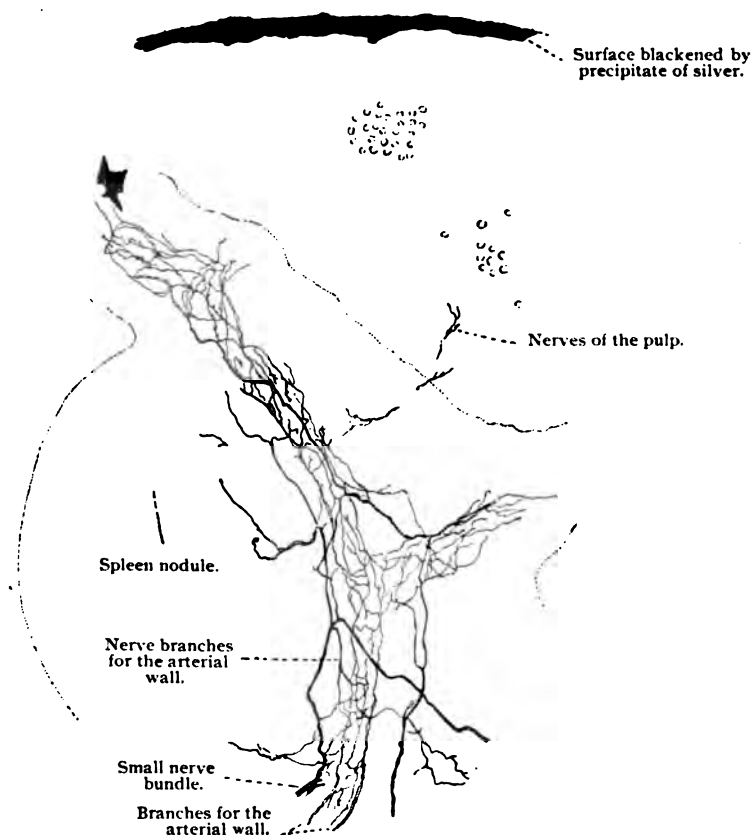

FIG. 384.—GOLGI PREPARATION OF THE SPLEEN OF A MOUSE. $\times 85$.
The boundary between the spleen pulp and the lymphoid tissue is indicated by a dotted line.
The nerves are chiefly in the wall of an artery.

Professor Mall as 'lobules' and he states that they "can easily be seen on the surface of the organ or in sections." A lobule as he describes it, has a central artery, and its base is where the lymphoid sheath of the artery terminates. There are veins in the trabeculae, often three, at the periphery. A lobule is composed of some ten structural (or histological) units, imperfectly separated from one another by branches of the trabeculae. Each unit contains a central terminal artery (branches of the lobular artery) and has peripheral veins (branches of these about the lobule). Apparently, therefore, the lobules shown in the dia-

gram, Fig. 181, except along its lower border, represent groups or pairs of Mall's lobules. Professor Stöhr notes that "a division into lobules in the interior of the spleen is impossible." The arrangement of lobules at the periphery suggests an ill-defined cortex. Lobes have also been described, corresponding with the main branches of the splenic artery, but the lobes are not generally recognized. The spleen may present inconstant subdivisions, which sometimes produce detached portions called accessory spleens.

THE ENTODERMAL TRACT.

DEVELOPMENT OF THE MOUTH AND PHARYNX.

In a previous section the early development of the pharyngeal pocket of entoderm has been described and illustrated (Fig. 20). This 'pharynx' of the young embryo is to produce the fore part of the intestinal tract including the pharynx, oesophagus, and stomach of the adult. Its anterior extremity encounters the ectoderm at the bottom of a depression. The ectoderm and the entoderm there fuse to make the *oral plate* (Fig. 185), which becomes thin, ruptures, and disappears. Just anterior to the plate, in the median line, the ectoderm sends a gland-like projection toward the brain. It branches and becomes detached from the oral ectoderm, lying in the sella turcica of the adult. It is known as the *anterior lobe of the hypophysis*, and it will be described with the brain, from which the posterior lobe develops. The ectoderm in front of the oral plate forms also the epithelium of the lips and of the peripheral part of the mouth including the enamel organs, as has already been described. No line of separation between the ectoderm and entoderm can be found in the adult.

The entoderm of the mouth and pharynx constitutes the epithelium lining a broad cavity flattened dorso-ventrally. It produces a succession of paired lateral out-pocketings which meet corresponding ectodermal depressions. Ectoderm and entoderm fuse where these meet, making plates similar to the oral plate, and in fishes these rupture to produce the *branchial clefts* (gill clefts). Their arrangement in a young dog-fish is shown in Fig. 186. The mouth, *m*, leads into a cavity, the pharynx, which opens freely on the outer surface of the fish through five gill clefts, *g.c.* It also opens to the surface through the *spiracle*, *sp*, a structure similar to the gill clefts but anterior to them and having a more dorsal aperture. Gill clefts and spiracle occur on both sides of the fish. In mammalian embryos

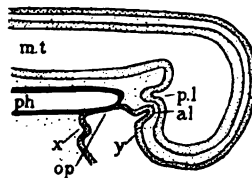

FIG. 185.—DIAGRAM SHOWING THE RELATIONS BETWEEN ECTODERM AND ENTODERM IN THE MOUTH OF A MAMMALIAN EMBRYO.

a. l., and p. l., Anterior and posterior lobes of the hypophysis; m. t., medullary tube; ph., pharynx; o. p., oral plate; x. and y., ectoderm which produces the lip and teeth of the lower and the upper jaw respectively.

epithelium may become that of the tonsil. The upper portion of the depression made by the second pouch probably becomes the *pharyngeal recess* [fossa of Rosenmüller]. The third pouch, near where it meets the ectoderm, sends a tubular diverticulum (*th*) down the neck behind the thyroid gland; it continues into the thorax, lying ventral to the arch of the aorta (Fig. 189). The diverticulum loses its lumen and becomes detached from the pharynx; it forms the *thymus*. (Besides this elongated structure, the third pouch produces a rounded clump of cells which becomes separated from the upper or anterior end of the thymus.) This *nodulus thymicus* has been said to produce the *glomus caroticum*; but the latter is now generally regarded as a vascular mesenchymal structure. The nodulus thymicus has also been said to form a small body attached to the posterior surface of the thyroid gland in the adult, and called the *parathyroid gland*. The origin of the parathyroid glands, of which there may be four in man, two on either side, is still uncertain; and the fate of the nodulus thymicus is obscure. The fourth pharyngeal pouch (4) soon becomes Y-shaped by union with the postbranchial body (*p.b.*). The latter is an independent outgrowth of the pharynx, arising near the fourth pouch, and considered either a rudimentary fifth pouch, or a structure not related to the pouches. It elongates and fuses with the thyroid gland, from the tissue of which it is scarcely to be distinguished. Embryologists differ as to whether it forms any of the adult thyroid gland. The fourth pouch itself produces a nodule of tissue which has been said to form the anterior pair of parathyroid glands, but its fate is still uncertain.

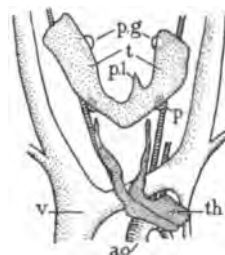

FIG. 189.
The thymus, *th.*, and thyroid, *t.*, of 29 mm. human embryo; *p.*, parathyroid gland [derived from the 3d pouch (?)]; *p.p.*, parathyroid gland [derived from the 4th pouch (?)]; *p.l.*, pyramidal lobe of the thyroid; *ao.*, aorta; *v.*, vena cava superior. (After Verduin.)

(Since the derivatives of the first pouch are to be described with the ear, it remains to consider the palatine tonsils, as related with the second pouch; the thymus, as derived from the third; the thyroid, from the floor of the mouth and from the postbranchial bodies; and the parathyroid glands from the third (?) and fourth (?) pouches.)

PALATINE TONSILS.

The palatine tonsils are two rounded masses of lymphoid tissue, one on either side of the throat, between the arches of the palate. They are covered by the *mucous membrane* or *tunica mucosa*, which throughout the digestive tract consists of several layers. The entodermal *epithelium* rests on a connective or reticular tissue layer, the *tunica propria*. A structure-

less basement membrane beneath the epithelium is called the *membrana propria*. The epithelium, *membrana propria*, and *tunica propria* together form the mucous membrane. Beneath it, and sometimes not clearly separable from the *tunica propria*, is the *submucous layer*, or *tela submucosa*. It is a vascular connective tissue by which the mucous membrane is attached to underlying muscles or bones. All of the layers named are involved in the tonsils which, however, are essentially lymphoid accumulations in the *tunica propria*.

The epithelium of the palatine tonsils is a stratified epithelium of many layers, with flattened cells on its smooth free surface, and columnar

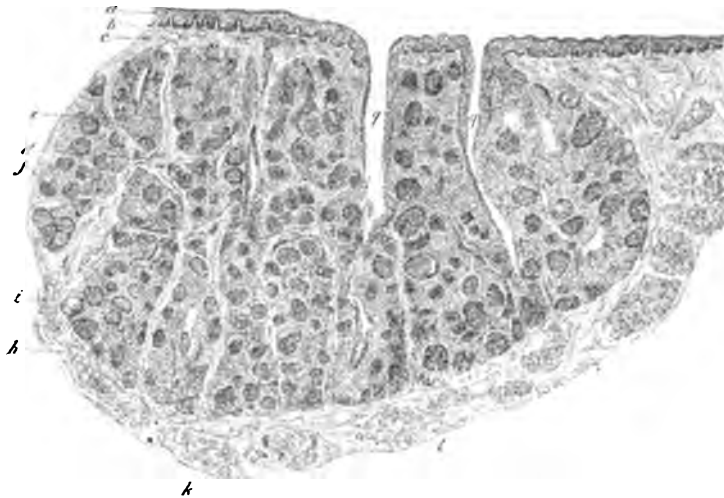

FIG. 190.—VERTICAL SECTION OF A HUMAN PALATINE TONSIL.

a, Stratified epithelium; b, basement membrane; c, tunica propria; d, trabeculae; e, diffuse lymphoid tissue; f, nodules; h, capsule; i, mucous glands; k, striated muscle; l, blood vessel; q, pits. (From Radasch.)

cells beneath. Its attached surface is invaded by connective tissue elevations or papillae so that it appears wavy in sections (Fig. 190). The stratified epithelium lines from ten to twenty almost macroscopic depressions called *tonsillar pits* or *fossulae* (crypts). These are irregularly cylindrical and sometimes branched. Many lymphocytes penetrate between the epithelial cells and escape from the free surface into the saliva, to become 'salivary corpuscles.' In places the tonsillar epithelium is so full of lymphocytes as to appear disintegrated. In the reticular tissue of the *tunica propria*, especially around the pits, there are many lymph nodules, some of which are well defined with germinative centers, but many others are fused in indefinite masses. The lymphoid tissue forms the bulk of the tonsil.

The submucous layer forms a capsule for the organ, into which it sends trabecular prolongations. It contains many blood and lymphatic vessels, together with the secreting portions of mucous glands, and the branches of the glossopharyngeal nerve and of the sphenopalatine ganglion which supply the tonsil. Some of the small glands empty into the pits but most of their ducts terminate in the mucous membrane surrounding the tonsil. They resemble other mucous glands of the mouth which are to be described presently. Beyond the submucosa is striated muscle, belonging to the arches of the palate and to the superior constrictor of the pharynx.

Except that the palatine tonsils lie in depressions which correspond in position with the second pharyngeal pouches, they afford no evidence of their branchial relations. Only their epithelium is entodermal. The lymphoid tissue is mesenchymal. In these respects the palatine tonsils resemble the median *lingual tonsil* which forms the posterior part of the tongue (see page 184) and the more diffuse median *pharyngeal tonsil* on the dorsal wall of the nasopharynx between the openings of the auditory tubes. Irregular enlargements of the latter may obstruct the inner nasal openings, producing the 'adenoids' of clinicians (the adjective adenoid being synonymous with lymphoid). The pits of the pharyngeal tonsil are smaller than those of the palatine.

THYMUS.

The thymus arises from the two tubular prolongations of the third pharyngeal pouches, which meet in the median line as shown in Fig. 189, and become bound together by their connective tissue coverings. The lumen is lost, and the cells proliferate. They form a broad, flat, bilobed mass with a tapering prolongation up either side of the neck. The bulk of the organ is in the thorax, beneath the upper part of the sternum. At birth it weighs generally between 5 and 15 grams (about half an ounce), and is relatively a large organ. It increases in size and weight for some years after birth, probably until puberty, and then slowly atrophies. At 15 years it is said to weigh from 40-50 grams. It is considered an active organ even to the fortieth year, losing its functions with beginning old age (50-60 years). Then it becomes fibrous and fatty. The importance of the thymus has apparently been underestimated.

The thymus is subdivided by connective tissue layers into lobes from 4 to 11 mm. in diameter, and these are similarly subdivided into lobules of about one cubic millimeter each. On either side all the lobules are attached to a cord of medullary substance, 1-3 mm. in diameter, as may

be seen if the gland is pulled apart. The medullary substance extends from the cord into the lobules (Figs. 191 and 192) where it is partially sur-



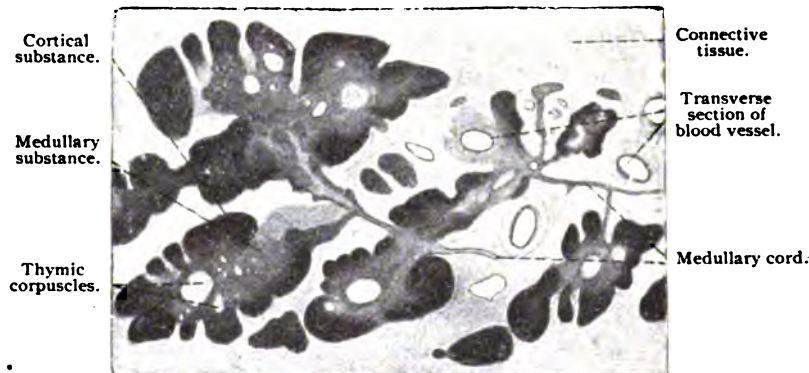

FIG. 191.—FROM A CROSS SECTION OF THE THYMUS OF A CHILD, 1 YEAR AND 9 MONTHS OLD. $\times 21$.

rounded by a denser cortical substance. In places the medulla is in contact with interlobular connective tissue. The cortex and medulla are not

sharply separated from one another.

The cells of the thymus have been variously interpreted. According to a recent investigation (by Dr. E. T. Bell) the thymus is at first a compact mass of entodermal cells. By vacuolization the cells form a reticulum, and certain of them become lymphocytes. The lymphocytes pass into the cortex where they are most abundant, and enter the vessels. The lymphoid transformation of the thymus "is noticeable

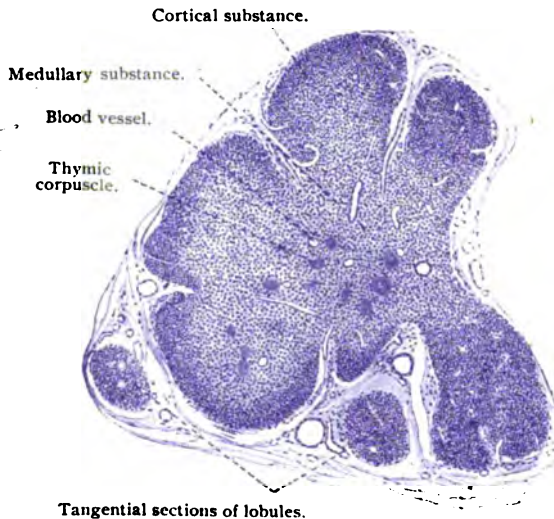

FIG. 192.—PART OF A SECTION OF THE THYMUS FROM A 5 MONTHS' HUMAN FETUS. $\times 50$.

in pigs of 3.5 cms. and is well advanced at 4.5 cms." It has already been stated that lymphocytes are first recognizable in the blood and in the lymph glands of pigs of 8 cms. The possible first appearance of lympho-

cytes in the thymus and their origin from entoderm are of great interest. That the thymus cells are lymphocytes, however, is denied by Professor Stöhr who regards the cortex as composed of round entodermal cells de- *medullary*
ceptively similar to lymphocytes, and as forming a degeneration zone of
 thymus tissue. Of true leucocytes in the thymus he says,—“In the places
 where the medulla is directly in contact with the surrounding connec- *II*
 tive tissue—and such places become constantly larger and more numer-

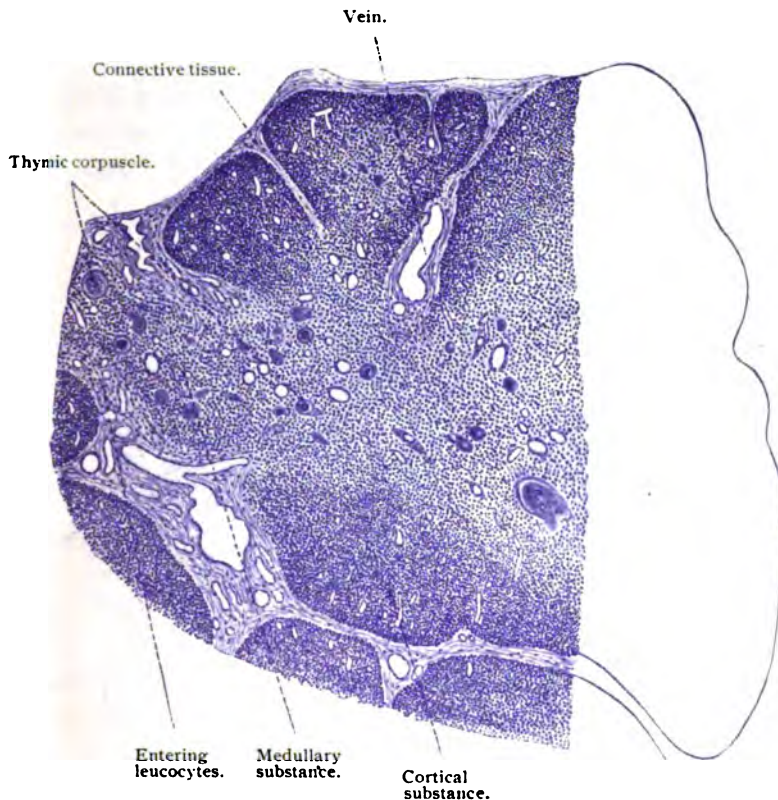

FIG. 193.—PART OF A SECTION OF THE THYMUS OF A CHILD AT BIRTH. $\times 50$.

ous as the organ grows—many leucocytes wander into the medulla; they lie in the connective tissue surrounding the medulla but not in that around the cortex (Fig. 193).” Still another view is that the cortex consists of reticular tissue of mesenchymal derivation, containing lymphocytes arising like those in lymph glands. The original entodermal pouch is thought to become surrounded by dense mesenchyma and to form but an insignificant part of the medulla. The nature of the thymus then must still be considered obscure.

Not only lymphocytes, but other leucocytes, eosinophilic cells, and multinuclear giant cells have been found in the medulla. Erythroblasts are said to occur in its outer portion and in the cortex. (The thymus therefore is considered a blood forming organ.) (In ordinary sections it resembles a lymph gland, from which it may be distinguished by the presence of thymic corpuscles [Hassall's corpuscles] in its medulla.) These corpuscles are found exclusively in the medulla of the thymus. They are rounded bodies, at first few in number and small ($12-20\ \mu$ in diameter), but they increase rapidly in size (to a diameter of $180\ \mu$) and new ones are constantly forming. At birth they are numerous, varying in size as shown in Fig. 193. To produce them, the nucleus and protoplasm of a reticular tissue cell (entodermal) are said to enlarge. The nucleus loses its staining capacity by changes in its chromatin, and a layer of deeply staining hyaline

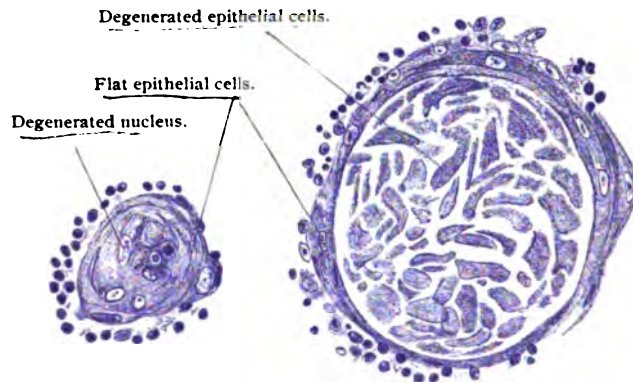

FIG. 194.—THYMIC CORPUSCLES, IN SECTION, FROM A MAN 23 YEARS OLD. $\times 360$.

substance develops in the protoplasm. This increases until it fills the entire cell, often being arranged in concentric layers. The nucleus becomes obliterated. (Neighboring cells are concentrically compressed by the enlargement of this structure, and by hyaline transformation they may become a part of the corpuscle. The larger corpuscles are due to a fusion of smaller ones, or to hyaline changes occurring simultaneously in a group of cells. The central portion of a corpuscle may become calcified. Sometimes it is vacuolated, containing fat. The hyaline substance may respond to mucus stains, but generally it does not; it has been considered similar to the 'colloid' of the thyroid gland. Leucocytes are said to become imbedded in the corpuscles or to enter them and assist in their disintegration. Thymic corpuscles have been regarded as degenerative products of the entodermal epithelium; as concentric connective tissue masses; and as blood vessels with thickened walls and obliterated cavities. Injections show

that they are not connected with the blood vessels. (Although they have recently been described as active constituents of the thymus they are generally regarded as degenerations.)

The arteries of the thymus enter it along the medullary strand and extend between the cortex and medulla, sending branches into both but chiefly into the cortex. The cortical branches empty into veins between the lobules; the others into those within the medulla. There are many interlobular lymphatic vessels beginning close to the surface of the gland, and accompanying the blood vessels. (There is nothing in the thymus to correspond with a lymph sinus. The nerves, chiefly sympathetic fibers, with some from the vagus, terminate on the vessels; a very few have free endings in the medulla.

THYROID GLAND.

(The thyroid gland is a median, entodermal downgrowth from the tongue; its thyreoglossal duct becomes obliterated, leaving the foramen caecum to mark its former outlet. The downgrowth is joined by cells from the postbranchial bodies, which fuse with it. This entire structure comes to lie beside and in front of the upper part of the trachea. It consists of two lateral lobes, each about two inches long and an inch wide, connected by an *isthmus*, about half an inch wide, which crosses the median line ventral to the second and third tracheal rings. An unpaired *pyramidal lobe* extends from the isthmus or adjacent part of the lateral lobe toward the tongue (Fig. 189). Irregular detached portions of the gland such as occur especially along the course of the thyreoglossal duct, are called *accessory thyroid glands*.

(The proliferating mass of entodermal cells forms at first a network of solid cords. This becomes separated into small masses within each of which a lumen may appear. The lumen enlarges and becomes spheroidal; the entodermal cells which surround it form a simple epithelium, either columnar, cuboidal, or flat. Flat cells are said to occur especially in old age, low columnar or cuboidal cells being usually found.) (The mature thyroid gland consists, therefore, of rounded, closed spaces, or *follicles*, bounded by a simple entodermal epithelium (Fig. 195). The follicles vary greatly in diameter. Generally they are rounded, but sometimes they are elongated, and occasionally they branch or communicate with one another. Among them are cords or clumps of cells which have not acquired a lumen.)

(Within the follicles, and forming the most conspicuous feature of the thyroid gland in ordinary sections, is a hyaline material which stains deeply with eosine and is named 'colloid.') Its chemical nature is unde-

terminated. The hyaline material in the thymic corpuscles, the hypophysis, and in the coagulum in the cervical blood and lymphatic vessels, has also been designated colloid. In sections of the thyroid gland it usually does not fill the follicle but has contracted, producing a spiny border. Granules, vacuoles, detached cells, leucocytes, and crystalloid bodies may be found in it. It is a product of the epithelial cells, in the protoplasm of which similar material has been detected. It has been said that it is transferred to the blood and lymphatic vessels.

As has been learned by experiment, the thyroid gland produces an internal secretion which is essential for the normal growth and development of the body. It is, however, not known whether this secretion leaves the basal or free surface of the thyroid epithelium, and its relation to the colloid material is not clear. The finding of two sorts of thyroid cells,

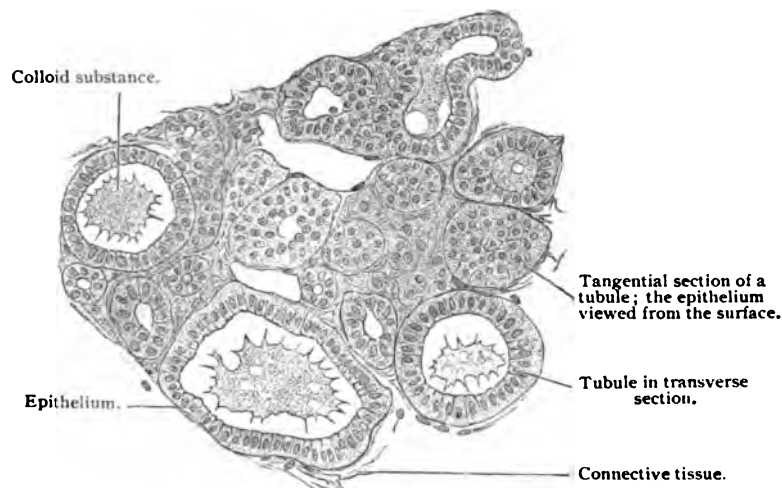

FIG. 195.—SECTION OF A LOBULE OF THE THYROID GLAND FROM AN ADULT MAN. $\times 220$.

one of which produces colloid, and the other does not, lacks confirmation. The cells may exhibit refractive, secretory granules which are larger and coarser toward the free surface. In certain animals other granules of fatty nature have been found, especially near the basal surface. Since the terminal bars are said to be deficient at the angles where the epithelial cells meet, an opportunity is afforded for the contents of the follicles to pass out between the epithelial cells to the vascular tunica propria.

The thyroid follicles are surrounded by loose elastic connective tissue, said to be reticular near the follicles, which contains very many blood and lymphatic vessels. Denser connective tissue forms a capsule and lobular partitions. The nerves from the cervical sympathetic ganglia form peri-

vascular plexuses, and pass to the follicles. A few have been found to end between the epithelial cells.

PARATHYREOID GLANDS.

It is generally stated that there are four parathyreoid glands in man, the anterior or upper pair being derived from the fourth entodermal pouches, and the posterior or lower pair from the *nodulus thymicus* of the third (Fig. 189). Although they have been repeatedly investigated, their origin is not yet established. In the adult they are round or oval bodies, said to measure from 3 to 13 mm., found on the dorsal or tracheal surface of the thyroid gland. They may be imbedded in its capsule or attached to it by pedicles. Sometimes they (the lower pair?) are found in the thy-



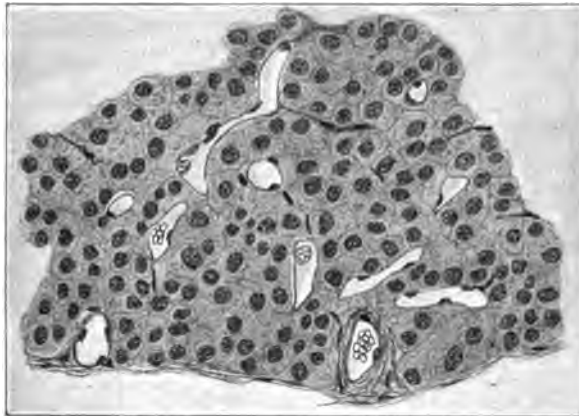

FIG. 196.—SECTION OF A HUMAN PARATHYREOID GLAND. (Huber.)

mus. It is not known that two pairs always occur. The parathyreoid glands may be lacking on one side, where in other cases as many as four have been recorded. Both pairs possess a similar structure unlike that of either the thyroid gland or the thymus, but resembling the corresponding *epithelial bodies* of the lower vertebrates. They consist of masses and cords of polygonal, entodermal cells, containing round nuclei with networks of chromatin. The protoplasm is pale, "almost homogeneous" or "slightly granular," sometimes containing vacuoles. Cell membranes are not prominent. Between these cells and the large thin-walled blood vessels which pass among them (Fig. 196), there is only a very small amount of connective tissue. A capsule surrounds the entire structure. The blood vessels are branches of those which supply the thyroid gland. Little is known of the lymphatics or nerves.

GLOMUS CAROTICUM.

The glomus caroticum [carotid gland] has already been described as a knot of blood vessels at the bifurcation of the common carotid artery. It is a reddish body "5-7 mm. long, 2.5-4 mm. broad, and 1.5 mm. thick." Between its thin walled, dilated capillaries there are strands of polygonal cells said to be chromaffine and prone to disintegrate (Fig. 197). Many



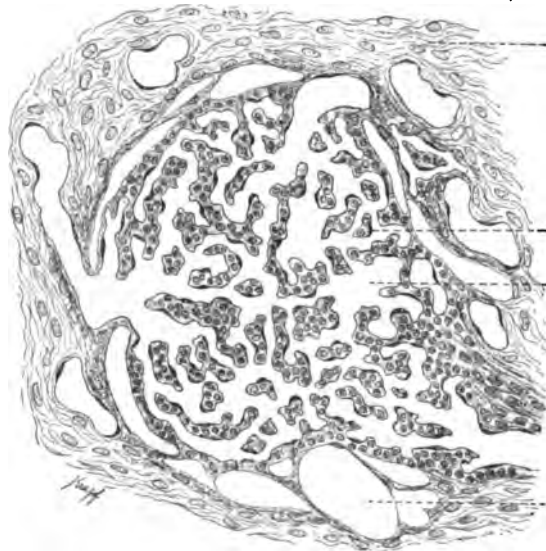

FIG. 197.—SECTION OF A PART OF THE GLOMUS CAROTICUM OF MAN. (After Schaper.)
b.v., Blood vessels; e.v., efferent vein; tr., trabecula; c.t., connective tissue septum.

nerve fibers, medullated and non-medullated, enter the glomus and a few multipolar ganglion cells are associated with them. In its arrangement of cells and blood vessels it resembles a parathyroid gland, and also the *glomus coccygium* which is far removed from entodermal structures. Since the nature of the glomus caroticum is undetermined, the three views regarding it may be mentioned. First, it has been considered derived from

the nodulus thymicus, which is now said to form a parathyroid gland. Recently it has been found that the 'carotid gland' of *Echidna* comes from the second pharyngeal pouch, and the non-entodermal origin of the human glomus is not beyond question. Second, it has been considered ganglionic or paraganglionic in nature, so that it is classed with nervous structures. Third, it is considered essentially a vascular formation, containing strands of modified mesenchymal cells.

DEVELOPMENT AND STRUCTURE OF THE TONGUE.

The tongue consists of two parts, an anterior and a posterior, which differ in origin and adult structure. Separating the branchial clefts from one another there are columns of tissue known as *branchial arches*. They come together in the median ventral line to form the floor of the mouth

as shown in Fig. 198. In this figure the upper jaw and roof of the pharynx have been cut away; the branchial clefts are seen as dark depressions bounded laterally by thin plates. The first branchial arch (I) is between the oral and auditory clefts. In the median ventral line an elevation (tuberculum impar) arises between this arch and the second; it becomes continuous with a larger elevated portion of the mandibular arch to form the anterior part of the tongue (t^1). The second and third arches unite toward the median ventral line and there produce the posterior part of the tongue (t^2). Between the anterior and posterior parts is the opening of the thyreoglossal duct, later the foramen caecum. The epiglottis is an elevated part of the third arch separated from the posterior part of the tongue by a curved groove.

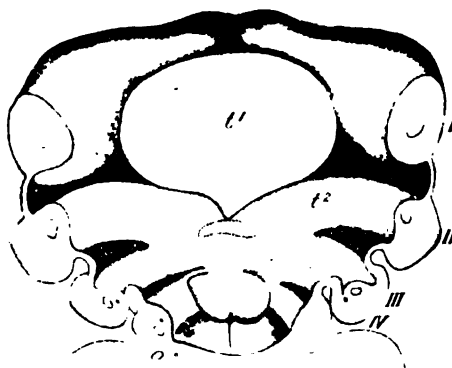

FIG. 198.—FLOOR OF THE PHARYNX OF A 10 MM. HUMAN EMBRYO.

I-IV, Branchial arches; t^1 , anterior part of the tongue; t^2 , second arch, joining the posterior part of the tongue toward the median line. The thyreoid gland is dotted. The epiglottis extends over the 4th arch. (From McMurrich, after His.)

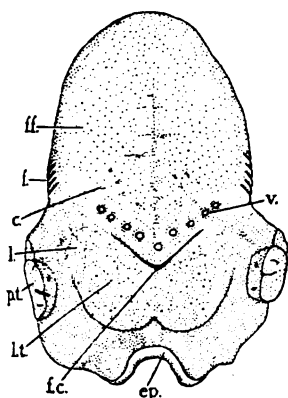

FIG. 199.—THE UPPER SURFACE OF THE ADULT TONGUE.

c., Conical papillae; ep., epiglottis; f., foliate papillae; f. c., foramen caecum; f. c., position of the filiform and fungiform papillae; l., lenticular papillae; l. t., lingual tonsil; p. t., palatine tonsil; v., vallate papillae.

In the adult, Fig. 199, the *dorsum* of the anterior part of the tongue is covered with papillae. These are chiefly the slender *filiform papillae* and *conical papillae*, but knob-like forms, the *fungiform papillae*, are scattered among them over the entire surface. Near the junction of the anterior and posterior parts of the tongue there is a V shaped row of larger papillae, generally 6 to 12 in number, called *vallate papillae*. Their name refers to the deep narrow depression which encircles them. Behind the apex of the V, which is directed toward the throat, is the foramen caecum. On either side of the tongue, as indicated in the figure, there are from 3 to 8 parallel vertical folds (2-5 mm. long) occurring close together; these are the *foliate papillae*. In the foliate and vallate papillae the organs of taste are most numerous. The under sur-

face of the tongue is free from epithelial papillae; its mucosa resembles that which lines the mouth. The posterior part of the tongue contains the lingual tonsil, and has a nodular surface covered with soft epithelium. Laterally there are fold-like elevations called *lenticular papillae*.

The tongue is composed of a mucous membrane (*tunica mucosa*) and a submucous layer, together with the underlying striated muscle which forms the bulk of the organ. Its anterior portion may be described first.

The mucous membrane is characterized by the various papillae. The *filiform papillae* (Figs. 200 and 201) are cylindrical or conical elevations of the *tunica propria*, each with from 5 to 20 secondary papillae at its upper end. They consist of vascular fibrillar connective tissue with numerous elastic fibers and are covered by a thick stratified epithelium. The outer

epithelial cells are flat and cornified,—that is they have undergone a horny hyaline degeneration,—and several slender columns of such cells may extend beyond the secondary papillae. The filiform papillae are from 0.7 to 3.0 mm. tall. Fungiform papillae, (Fig. 201) are rounded elevations with a somewhat constricted base. The entire outer surface of their connective tissue core is beset with secondary papillae. They contain but little elastic tissue; the epithelium is not as thick as in the filiform papillae,

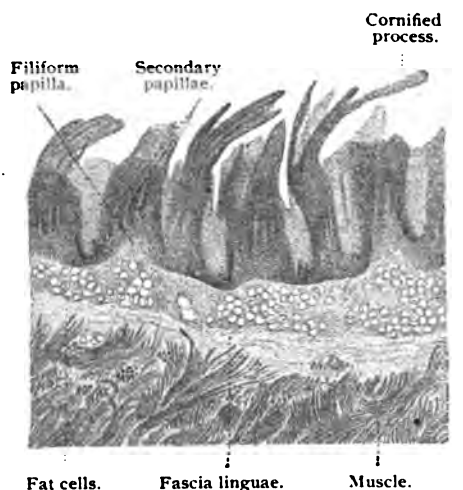

FIG. 200.—FROM A LONGITUDINAL SECTION OF THE DORSUM OF A HUMAN TONGUE. $\times 12$.

and its outer cells are not cornified. In life, fungiform papillae are red since their epithelium transmits the color of the blood beneath. Their height varies from 0.5 to 1.5 mm. The vallate papillae resemble broad fungiform papillae. They are from 1 to 3 mm. broad and 1 to 1.5 mm. tall, each being surrounded by a deep groove (Fig. 202). Their connective tissue often contains longitudinal, oblique, or encircling smooth muscle fibers, the last named being found near the lateral walls. Secondary papillae are confined to the upper wall. Occasionally the epithelium sends branched prolongations into the underlying tissue. These may become detached from the surface and appear as concentric bulb-like bodies such as are generally known as 'epithelial pearls.' There are also branched serous glands which grow down from the epithelium, having ducts which open into the deep grooves (Fig. 202). The foliate papillae are

parallel folds of mucous membrane, in the epithelium of which there are many taste buds. These structures, which occur also in the lateral walls of the vallate papillae, require a detailed description.

Taste buds are round or oval groups of elongated epithelial cells which extend from the inner to the outer epithelial surface; in contact with them the nerves of taste terminate. Their position in the epithelium is shown in Figs. 202 and 203. In the fetus of from 5 to 7 months they are more numerous than in the adult, occurring in many filiform papillae and

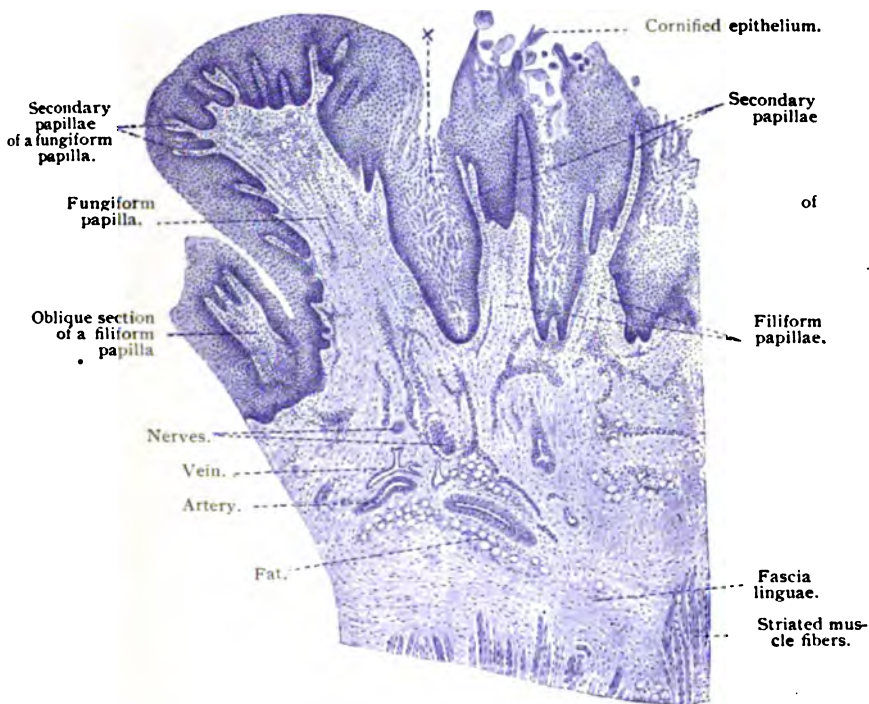

FIG. 201.—FROM A LONGITUDINAL SECTION OF THE HUMAN TONGUE. $\times 25$.
X, Epithelium showing postmortem disintegration.

in all the fungiform, vallate and foliate forms, together with both surfaces of the epiglottis. They are destroyed with an infiltration of leucocytes, except those on the lateral walls of the vallate and foliate papillae, small numbers of those on the anterior and lateral fungiform papillae, and those on the laryngeal surface of the epiglottis. In such places they are found in the adult.

Each bud consists of two sorts of elongated epithelial cells, among which lymphocytes are frequently seen. Most of the cells are *supporting cells*. These may be uniform in diameter or tapering toward the ends.

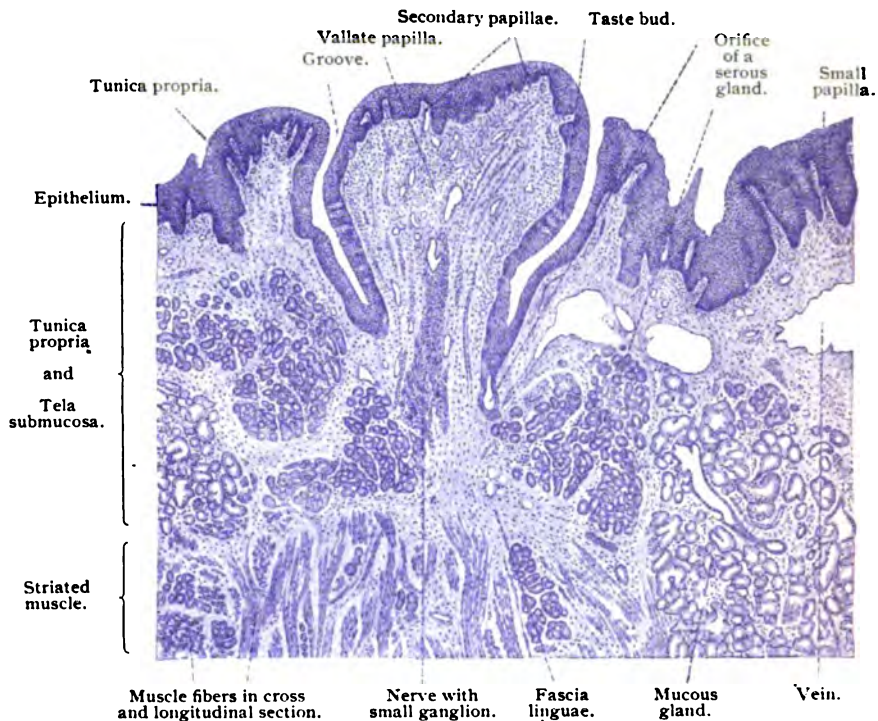

FIG. 202.—VERTICAL SECTION OF A HUMAN VALLATE PAPILLA. $\times 25$.

They are sometimes forked or branched below and at the free surface they may end in a short conical process. The peripheral halves of the cells in a taste bud converge somewhat like the segments of a melon, so that their ends are brought together in a small area.

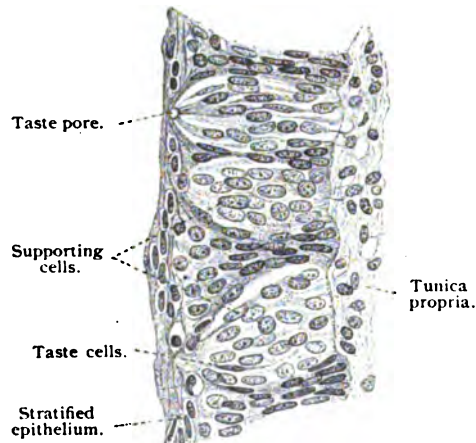

FIG. 203.—FROM A VERTICAL SECTION OF A HUMAN FOLIATE PAPILLA. $\times 330$.

This area is at the bottom of a little pore or short canal found among the outermost flat cells of the epithelium. Sometimes it is bounded by the supporting cells. The taste pore opens freely to the surface, but in oblique sections it may appear bridged as in Fig. 203. Besides the supporting cells which are found at

the periphery of the bud and which terminate around or beneath the pore,

there are more slender forms in the interior of the bud, which reach the pore. There are also a few flat ones confined to the lower half of the bud. The *taste cells* are slender structures, being thickened to accommodate the narrow nucleus. The nucleus is usually in the middle or lower part of the cell. Toward the taste pore these cells generally taper, and they end in a stiff refractive process which is a cuticular formation. These processes extend into the deeper part of the pore but do not reach its outlet. The taste cells may have a triangular base, or end bluntly. Their protoplasm is darker than that of the supporting cells.

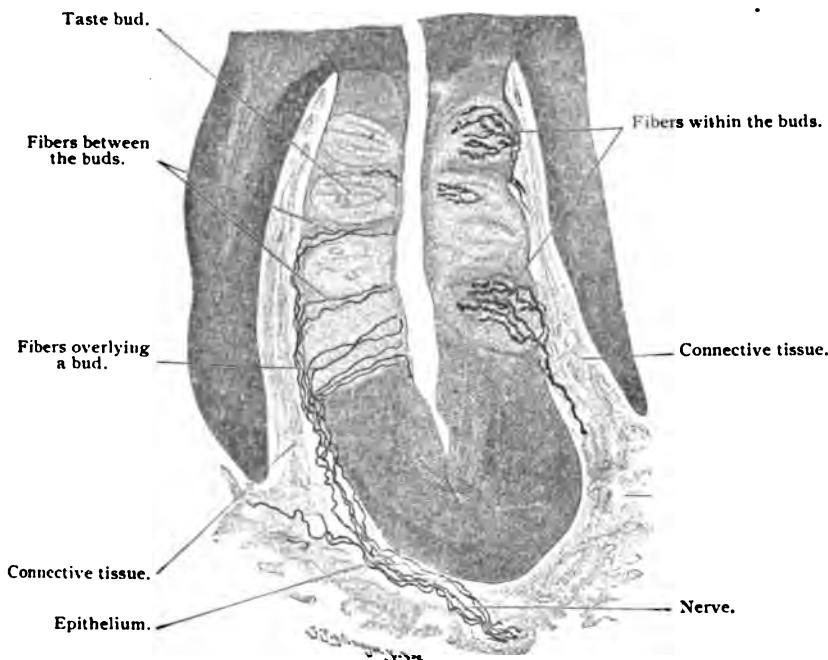

FIG. 204.—FROM A VERTICAL SECTION OF THE FOLIATE PAPILLA OF A RABBIT. $\times 220$.

The nerves to the buds are branches of the glossopharyngeus, associated with microscopic sympathetic ganglia. These nerves, both medullated and nonmedullated, make a thick plexus in the submucous connective tissue. (The terminal branches probably end in part in bulbous corpuscles, but most of them, as nonmedullated fibers, enter the epithelium. Some are found between the taste buds, extending to the outer epithelial cells generally without branching (Fig. 204). Others enter the buds, where they divide into coarse varicose branches which reach almost to the taste pore. They end freely, without uniting with the cells or anastomosing with one another.) The terminal branches are

chiefly in relation with the taste cells; to a less extent they are said to ramify about certain of the supporting cells. The taste cells are believed to transmit to the nerves the stimuli received at the taste pore.

The tunica propria of the mucous membrane, a loose connective tissue layer containing fat, is not sharply separated from the denser submucosa. At the tip, or *apex linguae*, and over the dorsum, the submucosa is particularly firm and thick, forming the *fascia linguae*. Three sorts of glands branch in the submucosa and may extend into the superficial part of the muscle layer. These are the serous glands found near the vallate and foliate papillae; mucous glands occurring at the root of the tongue, along its borders, and in an area in front of the median vallate papilla; and the



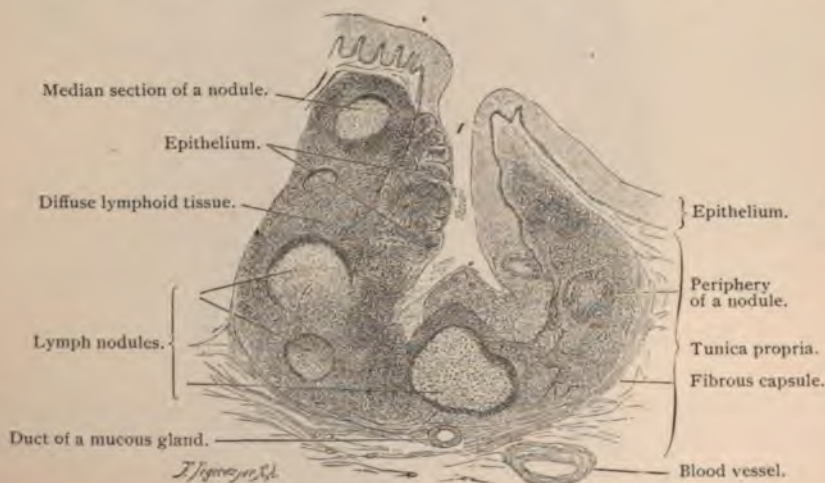

FIG. 205.—FROM A SECTION OF THE LINGUAL TONSIL OF AN ADULT MAN. $\times 20$.

1, Pit containing leucocytes which have infiltrated its epithelium on the left side; that on the right is almost intact.

two mixed *anterior lingual glands*, from half an inch to an inch long, each of which empties by five or six ducts on the under surface of the apex. The appearance of these types of glands will be described in a following section.

Blood vessels are numerous in the *submucosa* and form extensive capillary networks in the tunica propria of both the larger and the secondary papillae. Small lymphatic vessels also form a network in the tunica propria and this is continuous with a coarser net in the submucosa. The nerves (sensory) are the terminations of the lingual branches of the mandibular nerve anteriorly, and of the lingual branches of the glossopharyngeus posteriorly. They contain nerve cells which are grouped in small ganglia, notably beneath the vallate papillae. The glossopharyngeal end-

ings in the taste buds have been described. The others terminate in bulbous corpuscles or in free endings beneath or within the epithelium.

The muscular layer consists of interwoven bundles of striated fibers which are inserted into the submucosa or into the intermuscular connective tissue. Some of these striated fibers are branched. The musculature of the tongue is partly divided into right and left halves by a dense median connective-tissue partition, the *septum linguae*. It begins low on the

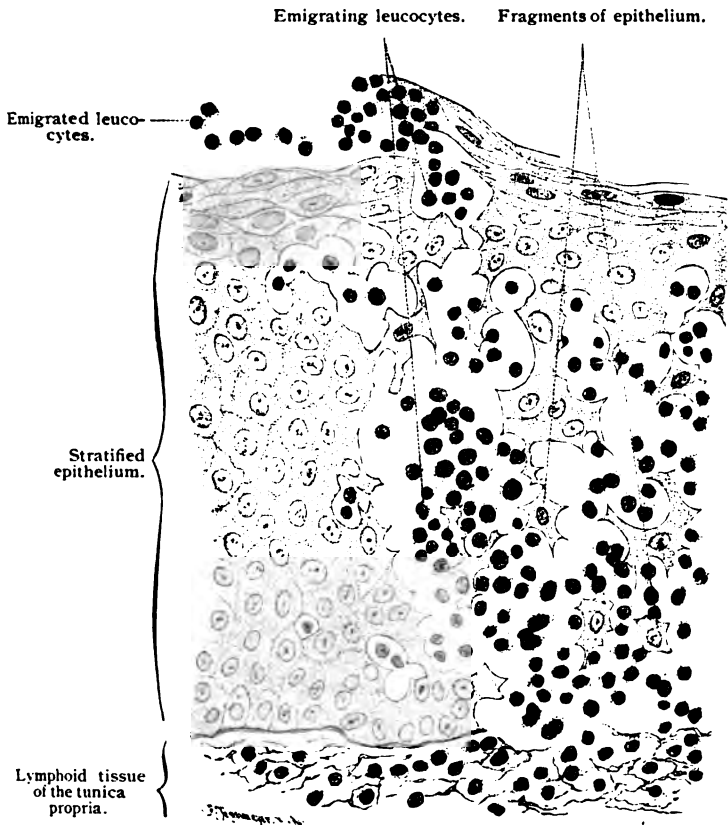

FIG. 206.—FROM A THIN SECTION OF A LINGUAL TONSIL OF A MAN. $\times 420$.

On the left the epithelium is free from leucocytes, on the right many leucocytes are wandering through.

hyoid bone, attains its greatest height in the middle of the tongue, and becomes lower anteriorly until it disappears. It does not extend clear through the tongue since it ends 3 mm. beneath the dorsum. The muscles of the tongue are partly vertical (*genioglossus*, *hyoglossus*, and *verticalis linguae* muscles), partly longitudinal (*styloglossus*, *chondroglossus*, *superior* and *inferior longitudinalis linguae* muscles) and partly transverse (the *transversus linguae* muscle). The *glossopalatine* muscle of the palatine group

also enters the tongue. Some of the muscle fibers are oblique but many of the bundles cross at right angles. In the connective tissue between them, medullated nerves are abundant. Some of these are sensory nerves to the mucosa but many are the lingual branches of the hypoglossal nerve which supply all the tongue muscles except the inferior longitudinal; that one is supplied by fibers from the chorda tympani. Sensory spindles have been found in the lingual muscles.

The posterior part of the tongue is occupied by the *lingual tonsil*, this term being a collective designation for a considerable number of rounded masses of lymphoid tissue. Each of these is from 1 to 4 mm. in diameter, and is situated in the tunica propria so that it causes a low, macroscopic elevation of the epithelium. In the center of the elevation there is a punctate depression, or *pit*, lined with stratified epithelium. Around it the lymphoid tissue is partly separable into nodules with germi-native centers (Fig. 205). The entire lymphoid structure is bounded by a sheath of connective tissue. Numerous lymphocytes enter the epithelium, and pass between its cells to the free surface where they escape into the saliva. The temporary disintegration of the epithelium, due to this cause, is shown in Fig. 206. In all these details the lingual tonsil is essentially like the palatine tonsils.

MOUTH AND PHARYNX.

The lining of the mouth, like the covering of the tongue, consists of epithelium, tunica propria, and submucosa. At the lips toward the line of transition from skin to mucous membrane, hairs disappear from the skin. The epithelium becomes abruptly thicker but more transparent as it crosses the line. Its outer cells are still cornified, but they are not so flat and compactly placed as in the skin. The deeper cells appear vesicular. Within the mouth, except on the tongue, cornified cells are absent. Granules of the refractive horny substance, *keratohyalin*, are said to occur in the outer cells, even in the oesophagus. The outer surface of the epithelium is smooth, but its under surface is indented by many connective tissue papillae, which are particularly long and slender in the lips (Fig. 207) and gums. Cilia occur on the epithelium in the highest part of the nasal pharynx, and in the fetus over the oral part also, and even in the oesophagus. They persist only in the nasal pharynx.

The tunica propria, as is generally the case in the digestive tract, has few elastic fibers. Some of its tissue is reticular and in this, lymphoid accumulations are frequent; they may extend into the submucosa. On the oral surface of the soft palate there is a layer of elastic tissue between the propria and submucosa. A similar layer is found in the oesophageal end

of the pharynx. It increases in thickness upward, at the expense of the submucosa, so that it forms a thick layer in the back of the pharynx in contact with the muscles, among the fibers of which it sends prolongations. This elastic layer, as the *fascia pharyngobasilaris*, is attached to the base of the skull.

In most of the oral region there is no sharp line of separation between the propria and the submucosa. The latter may be a loose layer containing fat, and allowing considerable movement of the mucosa, or, as in the gums and hard palate, it may be a dense layer binding the membrane closely to the periosteum. In the submucosa are the branches of various

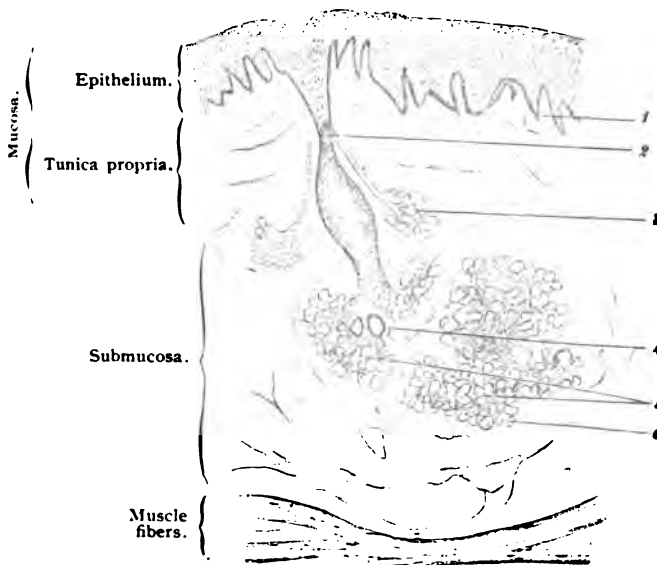

FIG. 207.—VERTICAL SECTION THROUGH THE MUCOUS MEMBRANE OF THE LIP OF AN ADULT MAN. $\times 30$.

1. Papilla; 2, excretory duct; the lumen is cut at only one point; 3, accessory gland; 4, a branch of the excretory duct in transverse section; 5, gland bodies grouped into lobules by connective tissue; 6, a gland tubule in transverse section.

glands. On the inner border of the lips and the inner surface of the cheek there are *sebaceous glands* without hairs, which first develop during puberty. This type is described with the skin. The other oral glands are considered in the following section.

GLANDS OF THE ORAL CAVITY.

In the general account of glands (page 32) it has been stated that *serous gland cells* which produce a watery albuminoid secretion should be distinguished from the *mucous gland cells* which elaborate thick mucus. When examined fresh, serous cells are seen to contain many highly refrac-

tive granules. In fixed preparations they may appear dark and granular (empty of secretion) or enlarged and somewhat clearer (full of secretion), as shown in Fig. 34, p. 32. The round nucleus is generally in the basal half of the cell, not far from its center (Fig. 208). Mucous cells when fresh are much less refractive than serous cells. In fixed preparations they are typically clear since the large area occupied by mucous secretion stains

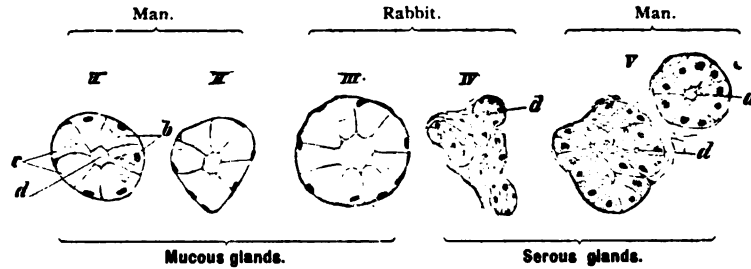

FIG. 208.—SECTIONS OF TUBULES, FROM LINGUAL GLANDS, ILLUSTRATING THE DIFFERENCES BETWEEN MUCOUS AND SEROUS GLAND CELLS.

b, Empty mucous cells; c, mucous cells full of secretion; d, lumen of the tubule. $\times 240$.

faintly. Fully elaborated mucus, however, may be colored intensely with certain aniline dyes, mucicarmine, and Delafield's haematoxylin. In certain types of mucous cells the pale secretion area is large in all stages of activity. When full of mucus, the nucleus is flattened against the base of the cell, and when empty, the nucleus becomes more oval without essentially changing its position (Fig. 208). This differs from the type of mucous cell found in the gastric epithelium in which the secretion area varies considerably with the elaboration and discharge of secretion (Fig. 35, p. 33).

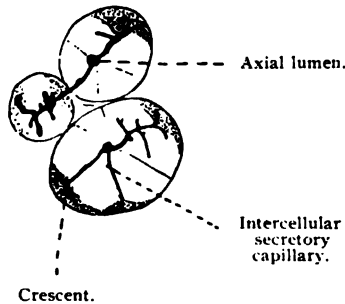

FIG. 209.—FROM A SECTION OF THE SUBMAXILLARY GLAND OF A DOG. $\times 320$.

Glands may consist entirely of serous or of mucous cells, but frequently they include cells of both sorts and are called *mixed glands*. The mixed glands contain some purely serous tubules or alveoli; the rest consist of both mucous and serous cells, so arranged that the latter appear more or less crowded away from the lumen. Often they form a

layer outside of the mucous cells partly encircling the tubule or alveolus and constituting a *crescent* [demilune]. They are shown in Fig. 216. The serous cells of the crescent are in connection with the lumen by means of secretory capillaries (p. 36) which branch over their surfaces, ending blindly, after passing between the mucous cells (Fig. 209). Sometimes

the cells of the crescent are directly in contact with the lumen. Since the serous crescents are always associated intimately and somewhat irregularly with mucous cells, they were naturally interpreted as a functional phase of the latter. (It is probably true that some crescents represent empty mucous cells which have been crowded from the lumen by those full of secretion.) No secretory capillaries lead to such mucous crescents, which moreover are not abundant. Another sort of crescentic figure is made by the basal protoplasm in mucous cells otherwise full of secretion. Finally, in oblique sections, stellate cells associated with the basement membrane may resemble true crescents.

The oral glands include serous glands, mucous glands, and mixed glands to be described in turn.

Serous Glands.

(The serous oral glands are the parotid glands and the serous glands of the tongue [v. Ebner's glands]. The latter are branched tubular glands limited to the vicinity of the vallate and foliate papillae. Generally they open into the grooves which bound these papillae. Their ducts are lined with simple or with stratified epithelium, which is occasionally ciliated. Their small tubules consist of a delicate *membrana propria* or basement membrane, which surrounds the low columnar or conical serous cells. In this simple epithelium, cell walls are lacking. With special stains and high magnification an outer dark granular zone has been distinguished from the clear basal portion of the cell which contains the nucleus. The lumen of the tubules is very narrow and receives the still narrower intercellular secretory capillaries (Fig. 210).

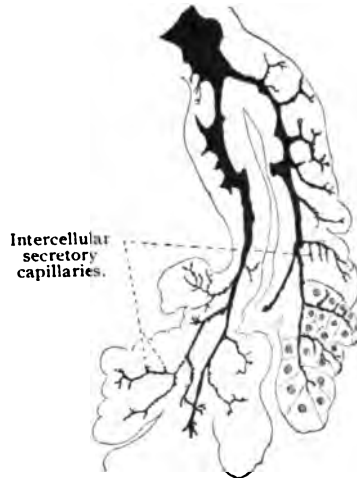

FIG. 210. — SECTION OF A SEROUS GLAND FROM THE TONGUE OF A MOUSE. X 240. Prepared by Golgi's method, a precipitate has formed in the ducts. The right lower part of the figure has been completed by adding the cell outlines.

The *parotid glands* are the largest oral glands. Each is situated in front of the ear and is folded around the ramus of the mandible; its duct, the *parotid duct* [Stenson's], empties into the mouth opposite the second molar tooth of the upper jaw. The parotid gland is an organic, branched serous gland, subdivided into lobes and lobules. The *accessory parotid gland* appears as a lobe separated from the others. The parotid duct is characterized by a thick *membrana propria* and consists of a two layered columnar epithelium with occasional goblet cells. As the duct branches

repeatedly, the epithelium becomes a simple columnar epithelium, after being pseudostratified, with two rows of nuclei (Fig. 27, p. 28). Possibly the epithelium near the outlet of the duct is also pseudostratified. The *excretory* portion of the duct is followed by the *secretory* part formed of simple columnar cells with basal striations, perhaps indicative of secretory activity. As shown in the diagram, Fig. 211, and in the sections, Figs. 212 and 213, the secretory duct becomes slender, making the *intercalated ducts*. They are lined by flat cells, longer than they are wide, and these form a continuous layer with the large cuboidal serous gland cells of the terminal alveoli. The gland cells when empty of secretion are small and

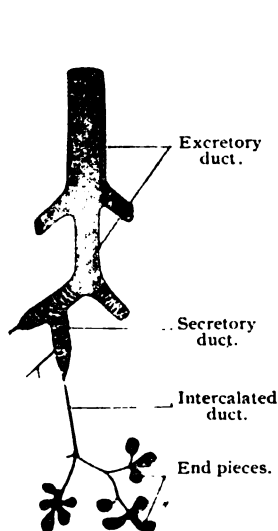

FIG. 211.—DIAGRAM OF THE HUMAN PAROTID GLAND.

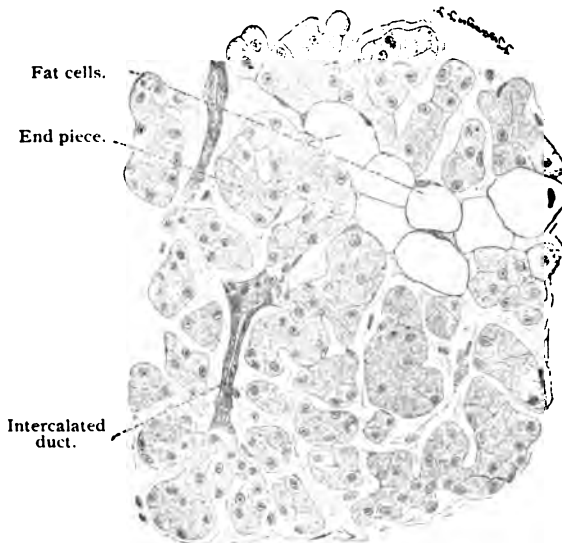

FIG. 212.—SECTION OF THE PAROTID GLAND OF AN ADULT MAN. $\times 252$.
The very narrow lumen of the alveolo-tubular end pieces is not shown.

darkly granular, and when full are larger and clearer. They rest upon a basement membrane containing stellate cells. Intercellular secretory capillaries end blindly before reaching the basement membrane.)

The alveoli of the parotid gland are somewhat elongated, and are branched. Between them there is vascular connective tissue containing fat cells. In denser form it surrounds the lobules and lobes of the gland, and the larger ducts. The ducts which are found in the connective tissue septa are called interlobular ducts, in distinction from those which are surrounded by the alveoli in which they and their branches terminate. The latter are intralobular ducts. They are smaller and have less connective tissue around them than the interlobular ducts, of which however

they are the continuations. The arteries generally follow the ducts from the connective tissue septa into the lobules, where they produce abundant capillary networks close to the basement membranes. The veins derived from these soon enter the interlobular tissue and may then accompany the arteries. Lymphatic vessels also follow the ducts and branch in the interlobular connective tissue where they terminate. Only tissue spaces have been found within the lobules. The nerve supply requires further investigation. (Sympathetic nerves from the plexus around the carotid artery accompany the blood vessels into the parotid, and by controlling the blood supply have an important bearing upon secretion.) The great auricular nerve, from the second and third cervical nerves, enters the gland, and branches of the facial nerve are involved in it, but branches from the otic ganglion are considered the essential nerves to the gland cells. In the other salivary glands which have been more thoroughly studied, nonmedullated fibers from the sympathetic ganglia, either outside of the gland like the otic or from microscopic ganglia along its larger ducts, form plexuses beneath the basement membranes. Fibers from these plexuses penetrate the membranes, within which they form another network before terminating in contact with the epithelial cells. Their endings may be simple or branched, and are varicose. Free sensory endings of medullated fibers are said to occur in the epithelium of the ducts.

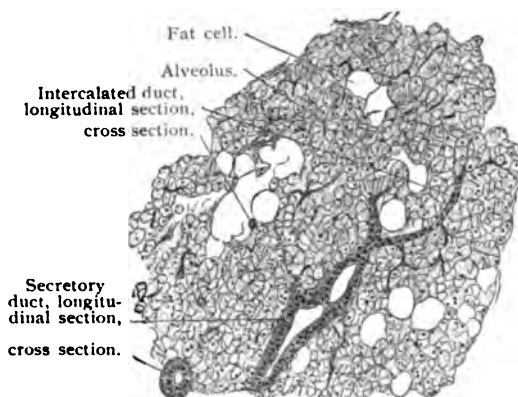

FIG. 213.—SECTION OF THE PAROTID GLAND FROM A MAN OF 23 YEARS. X 80.

Mucous Glands.

(The pure mucous glands of the mouth are simple branched alveolo-tubular glands found only on the anterior surface of the soft palate and on the hard palate (*palatine glands*), along the borders of the tongue (*lingual glands*), and in greater numbers in the root of the tongue. There they may open into the tonsillar pits through ducts lined with columnar epithelium, sometimes ciliated. The wall of the tubules consists of a structureless basement membrane and of columnar mucous cells, varying according to their functional condition as shown in Fig. 208, I-II. The

empty cells are smaller than the others, and the nuclei, though at the base of the cell and transversely oval, are not as flat as in cells full of secretion. Seldom can cells be found completely occupied by unaltered protoplasm. A single gland, or even a single alveolus, may contain cells in different phases of secretion, as is clearly seen when special mucin stains are used. Secretory capillaries are not found in the purely mucous glands.

Mixed Glands.

The mixed oral glands are the sublingual, submaxillary, anterior lingual, labial, buccal, and molar glands. They all possess crescents of serous cells such as are to be described in the largest glands of this group,—the sublingual and submaxillary.

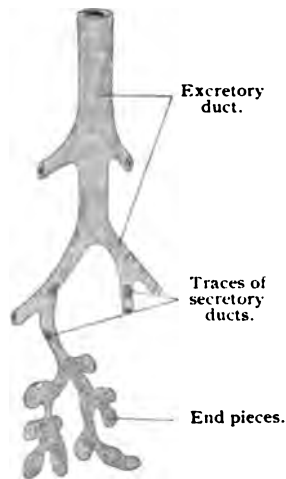

FIG. 214.—DIAGRAM OF THE HUMAN SUBLINGUAL GLAND.

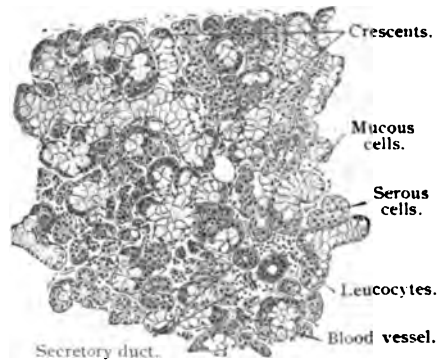

FIG. 215.—SECTION OF THE SUBLINGUAL GLAND FROM A MAN OF 23 YEARS. $\times 80$.

The *sublingual glands* are two groups of glands, one on either side of the median line, under the mucous membrane in the front of the mouth. The largest component is an alveolo-tubular structure emptying by the *ductus sublingualis major* on the side of the *frenulum linguae*. The main stem and the principal branches of the large sublingual duct are lined by a two-layered or pseudostratified columnar epithelium, as in the parotid duct. They are surrounded by connective tissue containing many elastic fibers. Ducts less than .05 mm. in diameter have a simple columnar epithelium, which in a few places becomes low and basally striated to form the secretory ducts (also called salivary ducts). As shown in the diagram, Fig. 214, the secretory ducts are very short, and narrow intercalated ducts are absent. The tubules are surrounded by basement membranes

containing stellate cells, and consist of both serous and mucous cells. The crescents are often very large and include many cells. Only the serous cells are provided with the branched intercellular secretory capillaries. The connective tissue between the tubules and lobules contains many leucocytes. The nerves are arranged as described for the parotid gland. The gland cells are supplied by sympathetic fibers from adjacent sublingual ganglion cells, about which fibers from the chorda tympani may arborize. The latter are said not to proceed directly to the gland cells. Sensory nerves to the ducts may come from the lingual branch of the mandibular nerve.

Besides the gland just described there are from 8 to 20 small separate

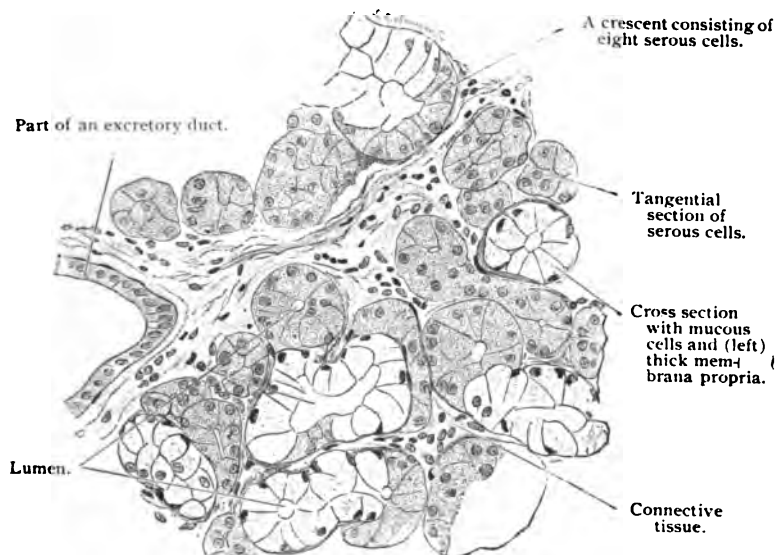

FIG. 216.—SECTION OF A HUMAN SUBLINGUAL GLAND. \times 252.

alveolo-tubular glands closely joined to it, and described as part of the sublingual gland. They open by separate ducts, the *ductus sublinguales minores*. They all (?) consist almost exclusively of mucous cells.

The *submaxillary glands* are branched alveolar glands, in part tubulo-alveolar, found within the lower border of the mandible, each being drained by a *submaxillary duct* [Wharton's] which opens on the sides of the frenulum linguae near its front margin. Its orifice may be lined by stratified epithelium, but this soon gives place to the two layered form. Secretory ducts are well developed (Fig. 217) and their striated cells contain a yellow pigment. The intercalated ducts, which are lined with simple cuboidal epithelium, lead to terminations of two sorts. Most of these consist en-

tirely of serous cells. The others are mixed, but the crescents are small, composed of only a few or even of single serous cells. Secretory capillaries

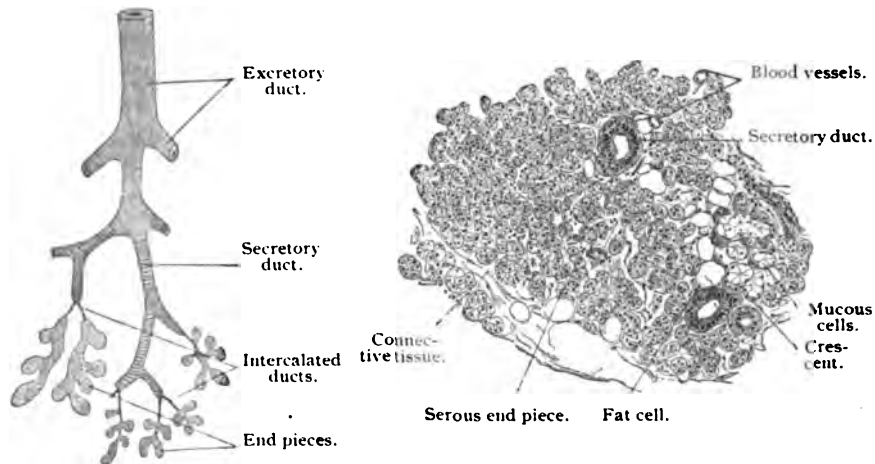

FIG. 217.—DIAGRAM OF THE HUMAN SUBMAXILLARY GLAND.

FIG. 218.—SECTION OF THE SUBMAXILLARY GLAND FROM A MAN OF 23 YEARS. $\times 80$.

such as have already been described, are related only to the serous cells. Elastic tissue surrounding the alveoli has been thought to aid in expelling

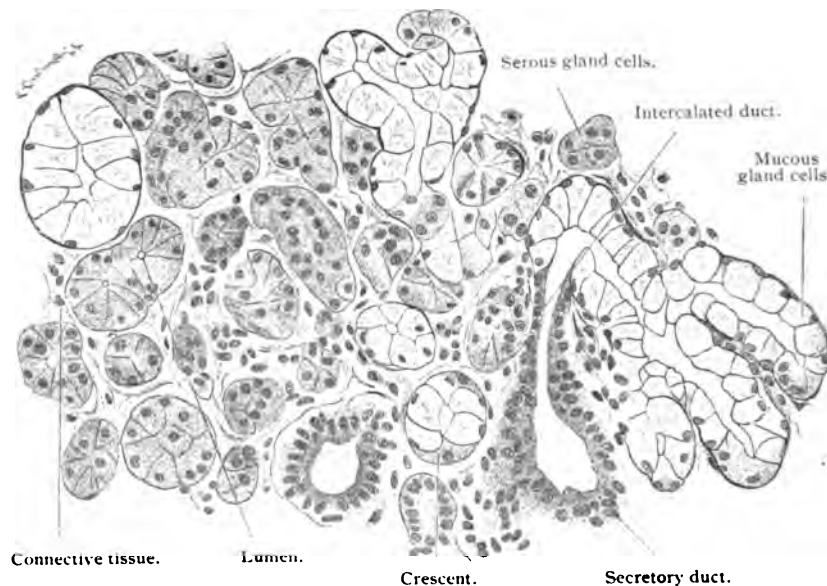

FIG. 219.—SECTION OF THE SUBMAXILLARY GLAND OF AN ADULT MAN. $\times 252$.

the secretion through the ducts. It is known that the secretion is eliminated from the gland cells under high pressure, and so would not be

checked by this action of the elastic membranes. The nerves are sympathetic fibers from the submaxillary ganglion and microscopic ganglia along the ducts. The chorda tympani does not send fibers directly to the gland cells. Sensory nerves may be derived from the branches of the mandibular nerve.

In the oral glands, not infrequently degenerating lobules occur, characterized by abundant connective tissue between tubules with wide lumens and low gland cells. Sometimes they are surrounded by leucocytes.

THE DEVELOPMENT OF THE DIGESTIVE TUBE.

The early development of the entoderm has been described in the section on general histogenesis (page 18). At first it forms a layer lining the blastodermic vesicle. Then by a process of folding and constriction the 'pharynx' develops from its anterior part so that the entire entoderm is shaped somewhat like a chemist's retort. The bulbous expansion is the lining of the *yolk sac*. An analogous stage has been described in the chick embryo (Fig. 20), where, in place of a thin walled *yolk sac*, there is a solid mass of yolk-laden entoderm. From the posterior wall of the *yolk sac* an entodermal outpocketing is produced, which rapidly becomes long and slender. It is called the *allantois* (Fig. 220, *al.*). At first the *allantois* is directed posteriorly but soon it swings ventrally and then, as in C, it passes from the hind end of the digestive tract along the ventral body wall into the umbilical cord. The part within the cord becomes a strand of cells. Within the body, that portion of the *allantois* which is toward the *umbilicus* or navel, becomes subsequently a fibrous remnant, the *urachus*, which leads from the navel to the *bladder*. (The bladder is the dilated lower part of the *allantois*, and is therefore lined with entoderm, being embryologically a part of the digestive tube.)

In mammalian embryos the *allantois* and the intestinal tract connect freely at their posterior ends, and the entodermal area common to both is called the *cloaca*. Here the entoderm comes in contact with the ectoderm and forms the *cloacal membrane*, a structure comparable with the oral membrane. After this membrane disappears there is no apparent line of separation between the ectoderm of the skin and the entoderm of the *cloaca*. In this region in both sexes a conical elevation, the *genital papilla*, is formed, and the *cloaca* with its lateral walls closely approximated is found within it. Gradually the *allantois* becomes divided from the intestinal tract as shown in Fig. 220, B, C, and D. The mesenchymal tissue between them thus comes in contact with the ectoderm to produce the *perineum* which divides the *cloaca* into the *urogenital sinus* ventrally and the *anus* dorsally. In E, the bladder is seen to terminate in the *urethra* which in the male is considered to be chiefly an elongation of the ecto-

dermal part of the urogenital sinus; only the part toward the bladder, which corresponds with the urethra in the female, is described as entodermal. As already noted there is no line of demarcation between the germ layers at this point, and a portion of the female urethra is by some considered ectodermal. The bladder is to be described with the urinary organs and the urethra with the genital organs.

Returning to the intestinal portion of the entodermal tract, it is seen that in early stages, A, the yolk sac extends from the pharynx nearly to the

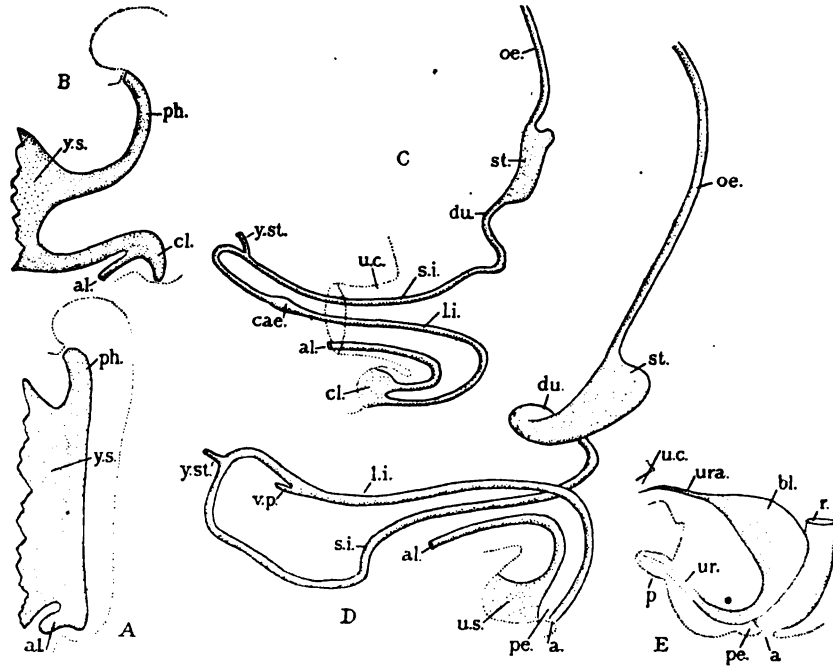

FIG. 220.—STAGES IN THE DEVELOPMENT OF THE DIGESTIVE TUBE. A, Rabbit of 9 days. B, Man 2.15 mm. (after His). C, Pig, 12 mm. D, Man, 17.8 mm. (after Thyng). E, Man, about 5 months.

a., Anus; al., allantois; bl., bladder; cae., caecum; cl., cloaca; du., duodenum; l. i., large intestine; oe., oesophagus; p., penis; pe., perineum; ph., pharynx; r., rectum; s. i., small intestine; st., stomach; u. c., umbilical cord; ur., urethra; ura., urachus; u. s., urogenital sinus; v. p., vermiform process; y. s., yolk sac; y. st., yolk stalk.

posterior limit of the entoderm. With further growth a posterior intestine becomes formed by folding or constriction, comparable with the pharynx in front (B). The connection between the yolk sac and the intestine becomes a slender *yolk stalk*, a part of which is shown in C and D. Later it loses its continuity and the detached yolk sac remains until birth as a small vesicle at the distal end of the umbilical cord, with which it will be described later. The yolk stalk which extends from the umbilicus to the intestine should be completely resorbed. It may persist as a fibrous cord liable to produce intestinal obstruction, or the part near the intestine may

remain as *Meckel's diverticulum*. This is a blind pouch of intestine, usually less than four inches long but sometimes much longer, found on the small intestine some four feet from its termination.

Anterior to the yolk stalk the entodermal tube forms successively the *pharynx*, *oesophagus*, *stomach*, *duodenum*, and the greater part of the *small intestine*; posterior to it, the remainder of the *small intestine*, the *large intestine* and the *rectum*. The rectum terminates at the anus which is formed as an ectodermal inpocketing closed in embryonic life by the anal membrane. Rarely this membrane or the adjacent rectum remains imperforate at birth. A transient embryonic extension of the intestine beyond the anus toward the tail is known as "post-anal intestine." It early disappears, and has not been drawn in Fig. 219. The stomach is a dilated portion of the tube at first vertically placed in the median plane (C) but later so turned that its left side is ventral (or anterior), as in D. The duodenum is a subdivision of the small intestine, the remainder of which is arbitrarily divided into the jejunum (the anterior two fifths) and the ileum (the posterior three fifths). Where the ileum joins the large intestine a blind outpocketing of the latter occurs, consisting of the *caecum* and its slender prolongation the *vermiform process* (*processus vermiformis*). At a certain stage (C) the intestines make a simple loop of which the large intestine forms the posterior or lower limb. To produce the arrangement characteristic of the adult, the loop becomes twisted, as in D, so that the large intestine crosses the small intestine not far from the stomach; thus it is possible for the large intestine nearly to encircle the small intestine which becomes greatly convoluted, without, however, changing its fundamental relations. Besides the vermiform process and caecum, the large intestine includes the *ascending*, *transverse*, *descending* and *sigmoid colon*, the last terminating at an arbitrary line at the rectum. The *rectum* proceeds to the anus, but not straight as its name implies.

The entoderm forms only the epithelial lining of the digestive tube and that of its associated glands. (Besides innumerable accessory glands these include the liver, pancreas, and the lungs.) Around the entoderm, the mesenchyma forms successively the following layers, — the *tunica propria* which contains the reticular tissue and lymph nodules, and the *muscularis mucosae*, a thin layer of muscles. The epithelium, *tunica propria*, and *muscularis mucosae* together constitute the *mucous membrane*. It rests on the *tela submucosa*, a vascular connective tissue layer containing the sympathetic *plexus submucosus*. The submucous layer is followed by the *tunica muscularis*. This consists of two or more layers of muscle fibers between which is the sympathetic *plexus myentericus*. Beyond the muscularis is the connective tissue *tunica adventitia* in case the intestinal tube is

uncovered by peritoneum, or the *tunica serosa* if the peritoneum is present. The following account of the subdivisions of the digestive tube is essentially a description of modifications in these fundamental layers.

OESOPHAGUS.

The oesophagus is a tube about 9 inches long, the several layers of which are continuous anteriorly with those of the pharynx, and posteriorly with those of the stomach. It is lined with a stratified, many layered epithelium like that of the pharynx. The free surface which is smooth but thrown into coarse longitudinal folds, (Fig. 221) is covered with

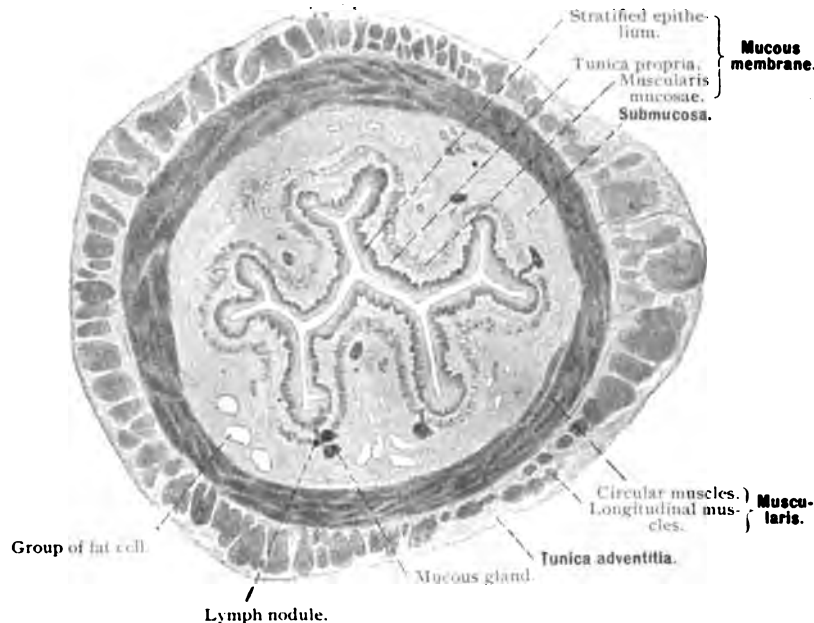

FIG. 221.—TRANSVERSE SECTION OF THE UPPER THIRD OF THE HUMAN OESOPHAGUS. $\times 5$.

squamous cells; the basal surface is indented by papillae of the tunica propria. A muscularis mucosae, consisting of longitudinal smooth muscle fibers, arises at the level of the cricoid cartilage and continues into the stomach. At its anterior end it begins as scattered bundles inside the elastic layer of the pharynx, and as the muscles increase to form a distinct layer, the elastic lamina terminates. Beneath the muscularis mucosae is the submucosa, containing the bodies of the oesophageal mucous glands. They are tubulo-alveolar branched glands, with bodies about 2 mm. long, and closely resemble those of the mouth. Crescents and serous cells are absent, although empty cells may suggest the latter. Their ducts pass

spirally through the muscularis mucosae and tunica propria, entering the epithelium where it projects outward between the connective tissue papillae. The ducts generally slant toward the stomach. The large ones are lined with stratified epithelium, often ciliated, and sometimes they present cyst-like dilatations. The smaller ducts are of simple epithelium. Lymphocytes may be numerous along the ducts, forming solitary nodules near them in the tunica propria, and extending into the submucosa. Sometimes the glands show signs of degeneration. Their number varies greatly in different individuals. Usually they are most abundant in the upper half of the oesophagus.

A second type of oesophageal glands closely resembles the *cardiac glands* found in the oesophageal end of the stomach. The *oesophageal cardiac glands* (Fig. 222) occur in the posterior or lowest 2 to 4 mm. of the oesophagus, and also in small numbers at its anterior end between the levels of the cricoid cartilage and the fifth tracheal ring. The latter group is said to be absent in about 30% of the cases examined.

The bodies of the oesophageal cardiac glands are confined to the tunica propria, and their ducts enter the epithelium at the summit of a connective tissue papilla. Their ducts have many branches, lined throughout with simple columnar epithelium, and this form of epithelium may spread around their outlets in the lumen of the oesophagus. Because of this, when the oesophagus is opened, the anterior cardiac glands may appear macroscopically on its lateral walls as small erosions of the lining. The secreting cells of the cardiac glands contain round nuclei and granular protoplasm. Although

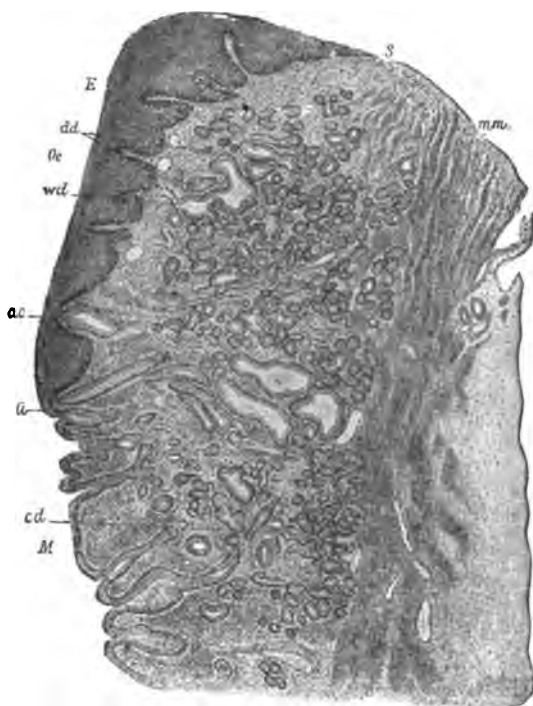

FIG. 222.—LONGITUDINAL SECTION THROUGH THE JUNCTION OF THE OESOPHAGUS AND STOMACH OF MAN. $\times 121$. (Schäffer, from Bailey's Histology.)

Oe., Oesophagus, its stratified epithelium, E., terminating at u; M, stomach; cd, dd, cardiac glands in stomach and oesophagus respectively; ac, wd, dilated ducts of the cardiac glands; S, tunica propria; m. m., muscularis mucosae.

they are not generally considered mucous cells, it has been found that in the stomach their protoplasm responds to concentrated mucin stains, and it is quite possible that they produce a variety of mucin. Occasionally the oesophageal cardiac glands possess a few parietal cells like those found in the stomach. Cystic enlargements and dilated ducts occur, as shown in Fig. 222. No special function has been assigned to the cardiac glands.

Beneath the submucosa is the tunica muscularis, consisting of an inner layer of circular or oblique fibers, and an outer layer of longitudinal fibers. In the anterior or upper part of the oesophagus the longitudinal fibers predominate. The muscles there are chiefly striated and are continuous with those of the pharynx. Gradually they are replaced by smooth fibers so that the striated forms are infrequent in the lower half of the oesophagus. At its lower end the circular fiber layer is said to be three times as thick as the longitudinal. The oesophageal muscles are joined by slips from the trachea, left bronchus, aorta, and other adjacent structures.

Outside of the muscularis is the connective tissue adventitia. It contains branches of the sympathetic nerves and the *oesophageal plexus* of the vagus nerves. From these, the nerves invade the muscularis forming the ganglionated *myenteric plexus* between its layers, and pass on into the submucosa where they constitute a poorly developed *submucous plexus*. The terminal branches include free sensory endings in the stratified epithelium, motor plates on the striated muscles and the simpler motor endings on the smooth muscle. The blood vessels form capillary networks with meshes between and parallel with the muscle fibers. They also branch irregularly in the submucosa, and form terminal loops in the papillae of the tunica propria. Lymphatic vessels are numerous.

STOMACH.

The inner surface of the stomach presents macroscopic longitudinal folds which become coarse and prominent as the organ contracts. There are also polygonal areas from 1 to 4.5 mm. in extent, bounded by shallow depressions under which the gastric glands have been said to be fewer and shorter than elsewhere. The depressions are also ascribed to the contraction of the muscles in the mucous membrane. Toward the *pylorus*, or duodenal end of the stomach, there are small leaf-like elevations of the mucous membrane, called *plicae villosae*. They may connect with one another to form a network. The gastric mucosa is pinkish-gray since its epithelium is thin enough to transmit the color of the blood beneath; this is not true of the oesophagus, the lining of which appears white.

The epithelium of the stomach is simple and columnar, the transition from the stratified epithelium of the oesophagus being abrupt (Fig. 222).

Its cells produce mucus and may be divided into a basal protoplasmic portion containing the elongated, round, or sometimes even flattened nucleus;

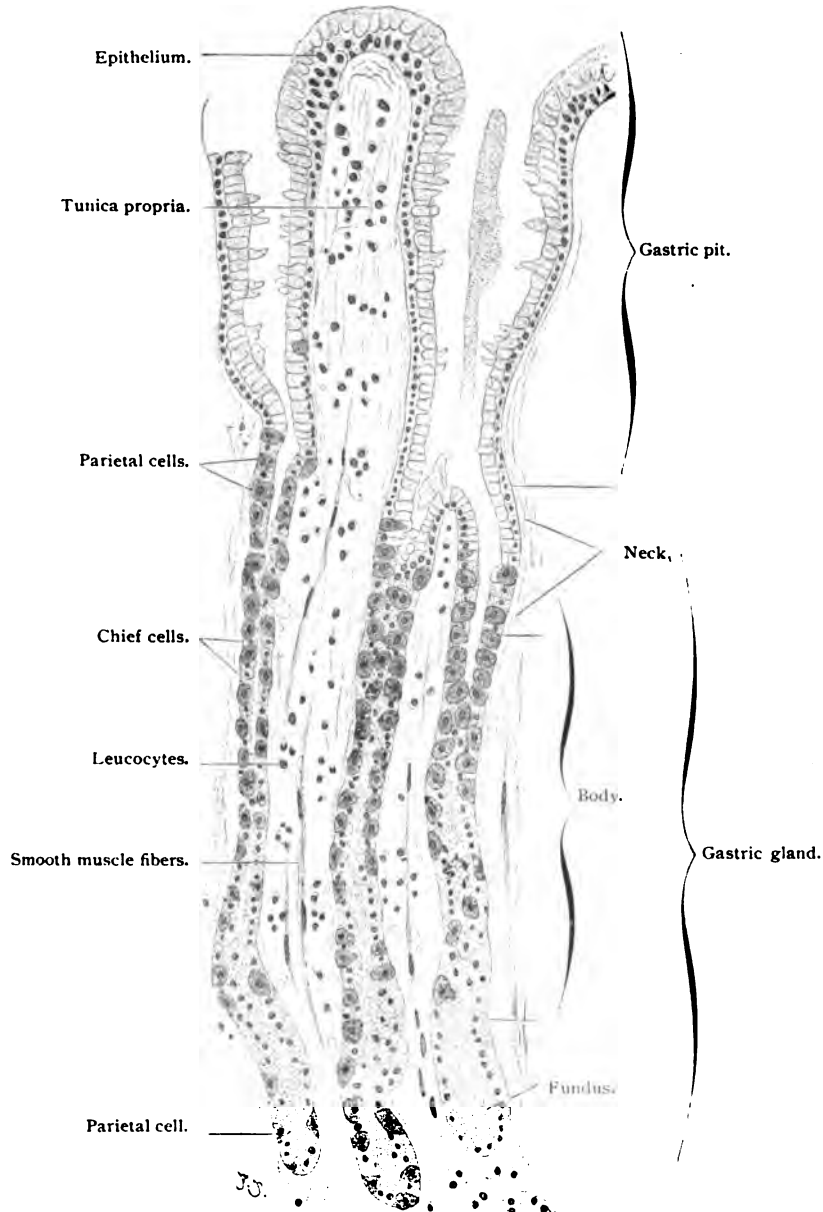

FIG. 223.—VERTICAL SECTION OF THE MUCOUS MEMBRANE OF A HUMAN STOMACH, SHOWING GASTRIC GLANDS (GLANDULÆ GASTRICÆ PROPRIÆ). $\times 220$.

and an outer portion containing the centrosome and the secretion area. The area varies in size, sometimes being large enough to suggest goblet

cells. It may cause the free surface of the cell to bulge, and in preserved tissue to rupture, but this may be due to reagents. The mucus of the gastric cells responds less readily to mucin stains than that of the intestinal

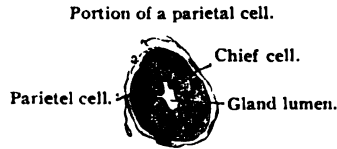

FIG. 224.—TRANSVERSE SECTION OF A HUMAN GASTRIC GLAND. $\times 240$.

goblet cells. It first appears in granular form. The gastric epithelium lines a great many closely adjacent *gastric pits* (*foveolae*) into the bottom of which the glands of the stomach empty. These glands are of three sorts, the *gastric glands*, *cardiac glands*, and *pyloric glands*. None of them extend through the muscularis mucosae into the submucosa. The cardiac glands are limited to the oesophageal end of the stomach, occupying a zone from 5 to 40 mm. wide; the pyloric glands may extend from 6 to 14 cms. from its duodenal end; and the gastric glands occur throughout its body and fundus.

The gastric glands [fundus glands, peptic glands] are straight or somewhat tortuous tubular glands with narrow lumens, several of which empty into a single gastric pit (Fig. 223). The pits are sometimes considered to be the ducts of the glands. The tubules may join one another before entering a pit, so that they may be described as branched. They are somewhat narrowed toward the pits, forming the neck of the glands; their slightly expanded base is called the fundus. Each tubule consists of cells of two sorts, *chief cells*, and *parietal cells*. The chief cells in fresh tissue appear dark and filled with refractive granules; in stained specimens they are clear, cuboidal or low columnar structures enclosing round nuclei. After death the chief cells rapidly disintegrate. Their granules, which are often destroyed by reagents, are coarse toward the lumen and fine in the basal protoplasm. In the absence of food the chief cells enlarge and the granules accumulate, but with prolonged activity the cells

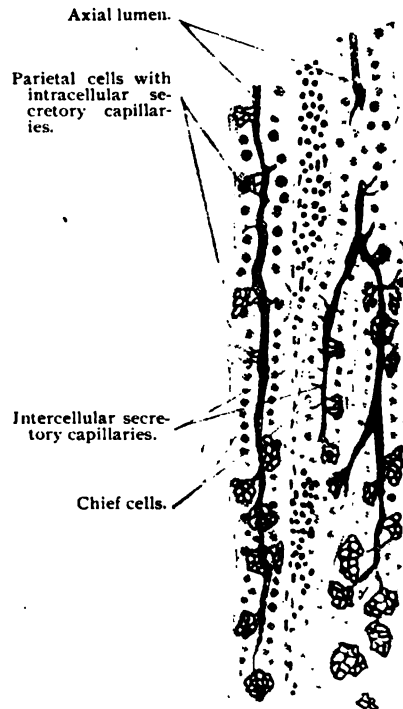

FIG. 225.—GOLGI PREPARATION, SHOWING THE SECRETORY CAPILLARIES IN GASTRIC GLANDS. $\times 230$.

enlarge and the granules accumulate, but with prolonged activity the cells

become small; granules disappear. They do not respond to mucin stains. It is supposed that the granules, called *zymogen granules*, become converted into pepsin. The chief cells form the greater part of the gastric glands,

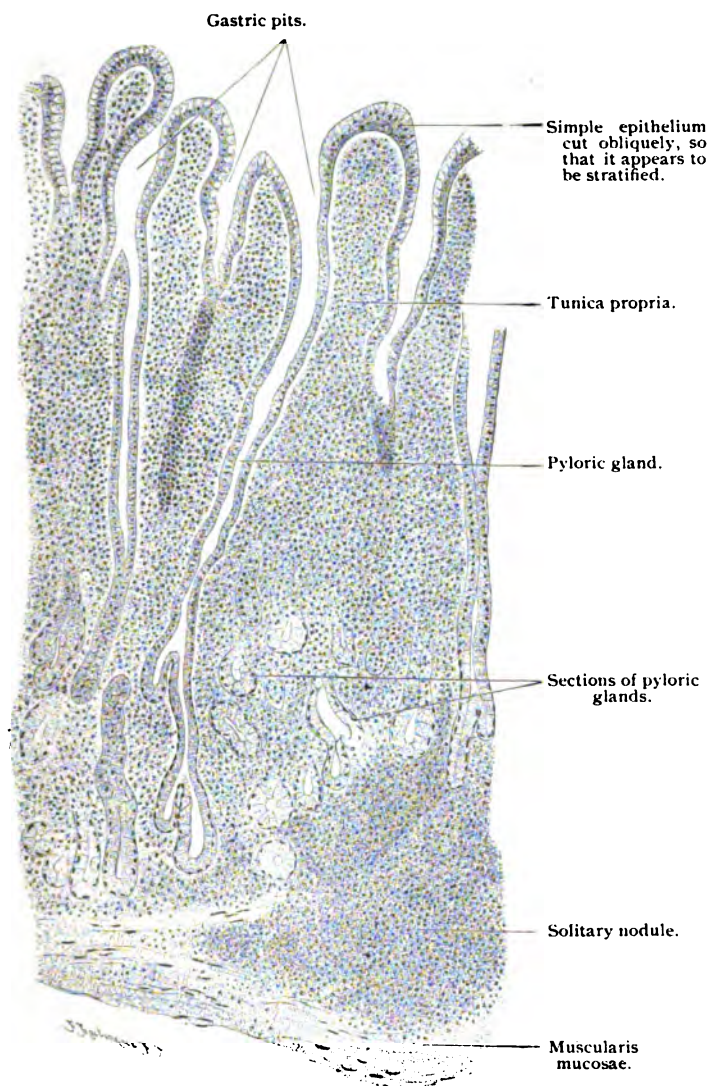

FIG. 226.—VERTICAL SECTION OF HUMAN PYLORIC GLANDS. $\times 90$.

parietal cells being irregularly distributed among them as in Fig. 223. The latter are fewest toward the base of the gland. Like the cells of serous crescents, they appear crowded away from the lumen with which they are often connected only by intercellular secretory capillaries (Fig. 224). The

capillaries form a basket-like network within the protoplasm of the parietal cells, as may be demonstrated by the Golgi method. This produces a black precipitate wherever secretion is encountered (Fig. 225). Short intercellular secretory capillaries are found between but not inside the chief cells. In fresh preparations parietal cells are clearer than chief cells. They do not disintegrate so readily. In preserved specimens they appear as large cells with granular protoplasm which stains deeply with aniline dyes, each cell containing one or two rather large, round nuclei. After fasting, the parietal cells are smaller and their intracellular capillaries

disappear. Following abundant meals they enlarge and may contain vacuoles due to the rapid formation of secretion. They are thought to produce hydrochloric acid, but this is not beyond question.

The cardiac glands (Fig. 221) are much branched tubulo-alveolar mucous glands, often cystic, containing a few chief and parietal cells in tubules. Those furthest from the oesophagus are the least branched and resemble gastric glands.

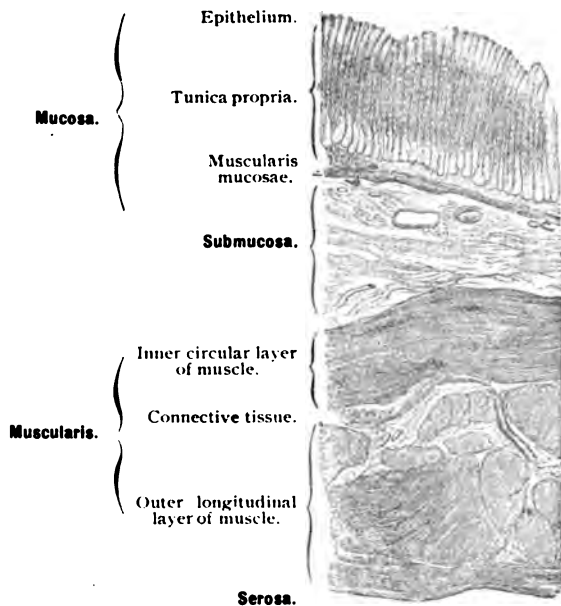

FIG. 227.—TRANSVERSE SECTION OF THE WALL OF A HUMAN STOMACH.

The tunica propria contains glands standing so close together that its tissue is visible only at the base of the glands toward the muscularis mucosae.

The secreting cells of the cardiac glands suggest those in the necks of the gastric glands; their mucous nature is not apparent and has been but recently determined. Although cardiac glands are developed in many animals much more extensively than in man, nothing is known of their special function.

The pyloric glands (Fig. 226) consist of very deep pits and of short winding branched tubules. Gastric glands may be mingled with them. The pyloric gland cells are chiefly mucous, but occasional parietal cells are found among them, and in animals there are dark thin cells apparently produced by compression. The usual type is columnar with a rounded

nucleus near its base, and protoplasm resembling that of chief cells. In structure the pyloric glands are like the duodenal glands, but the latter extend into the submucosa.

The gastric glands are so closely packed that but little reticular and connective tissue of the tunica propria is found between them (Fig. 227). It is sufficient to support the numerous capillaries branching about the glands, the terminal lymphatic vessels and nerves, numerous wandering cells and a few vertical smooth muscle fibers prolonged from the muscularis mucosae (Fig. 223). The lymphatic vessels begin blindly near the superficial epithelium and pass between the glands into the submucosa where they spread out and are easily seen; they continue across the muscularis and pass through the mesentery to join the large lymphatic trunks. Solitary nodules occur in the gastric mucosa, especially in the cardiac and pyloric regions; they may extend through the muscularis mucosae into the submucosa. (The muscularis mucosae may be divided into two or three layers of fibers having different directions.) The submucosa contains its plexus of nerves and many vessels, together with groups of fat cells.

The muscularis consists of a thick inner circular and a thin outer longitudinal layer, together with oblique fibers sometimes described as a third and innermost layer. Owing to the distension and twisting in the development of the stomach the course of the fibers is disturbed, and in small sections they may appear to run in every possible direction. The two layers are clearly marked at the pylorus, where a great thickening of circular fibers produces the sphincter muscle. Longitudinal fibers have been said to be involved in it so that they can act as a dilator of the pylorus.

The serosa consists of connective tissue with well developed elastic nets, and of the peritoneal mesothelium interrupted only at the mesenteric attachments. The serosa contains the vessels and nerves which supply the stomach. The nerves are partly vagus branches (the left vagus supplies the ventral surface and the right vagus the dorsal surface owing to the rotation of the stomach during its development) and partly sympathetic nerves from the cardiac plexus. The distribution of vessels and nerves is similar to that in the intestine, which will be described in detail.

SMALL INTESTINE—DUODENUM.

The mucous membrane of both the small and the large intestine contains many simple tubular glands, which reach but do not penetrate the muscularis mucosae. They are called *intestinal glands* [crypts of Lieberkühn]. Besides these, but in the small intestine only, there are cylindrical, club-shaped or foliate elevations of the epithelium and tunica propria,

called *villi*. Since the villi are from 0.2 to 1.0 mm. in height they may be seen macroscopically under favorable conditions. In Fig. 228, A, which represents an enlarged surface view of the hardened mucosa, the orifices of the intestinal glands and the projecting intestinal villi are clearly indicated. The villi of the duodenum are low (0.2–0.5 mm.) and leaf-like as seen in the reconstruction Fig. 228, B.

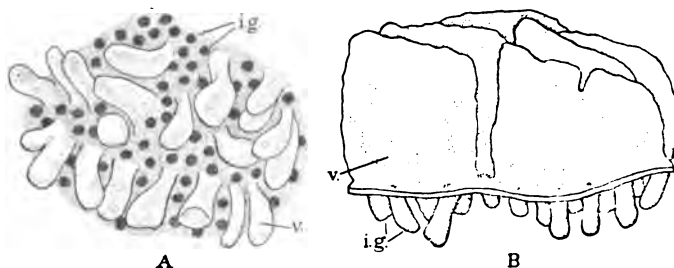

FIG. 228.

A, Surface view of the hardened mucosa of the small intestine (after Koelliker). B, Side view of a wax reconstruction of the epithelium in the human duodenum (Huber). i. g., Intestinal gland; v., villus.

There is no sharper line of separation between the stomach and duodenum than the sphincter muscle of the pylorus. Intestinal glands have been recorded in the stomach, and pyloric glands are said to extend into the duodenum. Moreover the leaf-like duodenal villi resemble the villous folds of the pylorus.

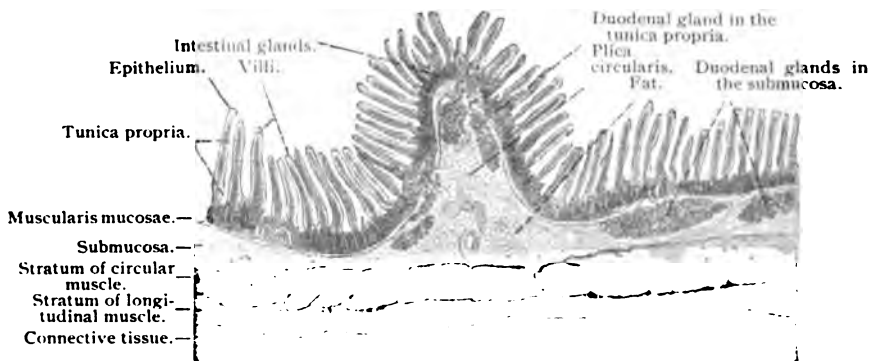

FIG. 229.—LONGITUDINAL SECTION OF THE HUMAN DUODENUM. $\times 16$.

The duodenum differs from the remainder of the small intestine by containing *duodenal glands* [glands of Brunner]. These are branched tubulo-alveolar structures which extend into the submucosa (Fig. 229). To a small extent they branch among the intestinal glands inside the muscularis mucosae, as seen in Fig. 230. Their ducts may either enter the bases

of the intestinal glands, or may pass between them to the surface. In form and position the duodenal glands suggest those of the oesophagus, but in structure they so resemble the pyloric glands as to have been considered identical with them. They produce a mucus which stains with difficulty, and are free from goblet cells. As in the pyloric glands, occasional parietal cells have been observed, found chiefly inside of the muscularis mucosae. The dark cells due perhaps to compression, occur, and there are intercellular secretory capillaries. A structureless basement membrane surrounds the tubules. The duodenal glands are so numerous toward the stomach that the submucosa may be filled with their tubules. They are also abundant near the *duodenal papilla* where the bile and pancreatic ducts enter the descending portion of the duodenum. Beyond this point they become fewer, and disappear before the end of the duodenum is reached. Except for these glands the duodenum is essentially like the remainder of the small intestine, described in the following section.

SMALL INTESTINE—JEJUNUM AND ILEUM.

As already stated, the small intestine is characterized by its glands and the villi which impart a velvety appearance to its surface. In the jejunum the club-shaped or cylindrical villi are more slender and numerous than in the ileum; in the distal portion of the latter they are short and scattered, finally disappearing on the colic surface of the valve of the colon [ileo-caecal valve]. Each villus consists of an epithelial covering and a core of connective tissue, the tunica propria (Fig. 231). There are other and larger elevations in the lining of the small intestine, known as *circular folds* (*plicae circulares*) [valvulae conniventes]. As shown in Fig. 232, their interior is formed by the submucosa and their surface is covered by the entire mucous membrane,—villi, glands, and the muscularis mucosae. Since the tunica muscularis does not enter them they cannot be obliterated by distending the intestine. The circular folds begin in the duodenum



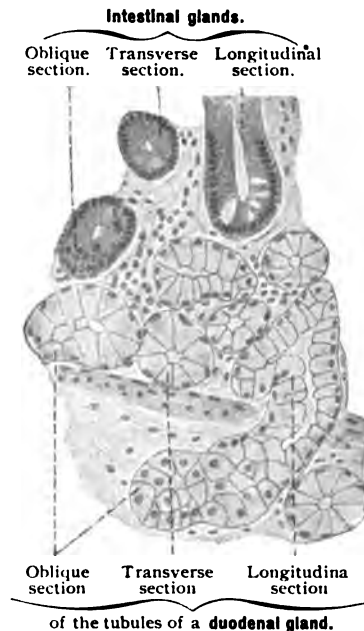

FIG. 230.—FROM A SECTION OF A HUMAN DUODENUM. $\times 240$.

Only the lower half of the mucosa and upper half of the submucosa are sketched. A large portion of the duodenal gland lies above the muscularis mucosae.

(Fig. 229), and beyond the duodenal papilla they are tall and close together. They are also highly developed in most of the jejunum, but distally, as in the ileum, they are lower and further apart. From the last two feet of the ileum, they may be absent. As their name implies, they generally tend to encircle the intestine. They may form short spirals, or branch and connect with one another. Some of them are so oblique as to appear cut transversely in cross sections of the intestine.

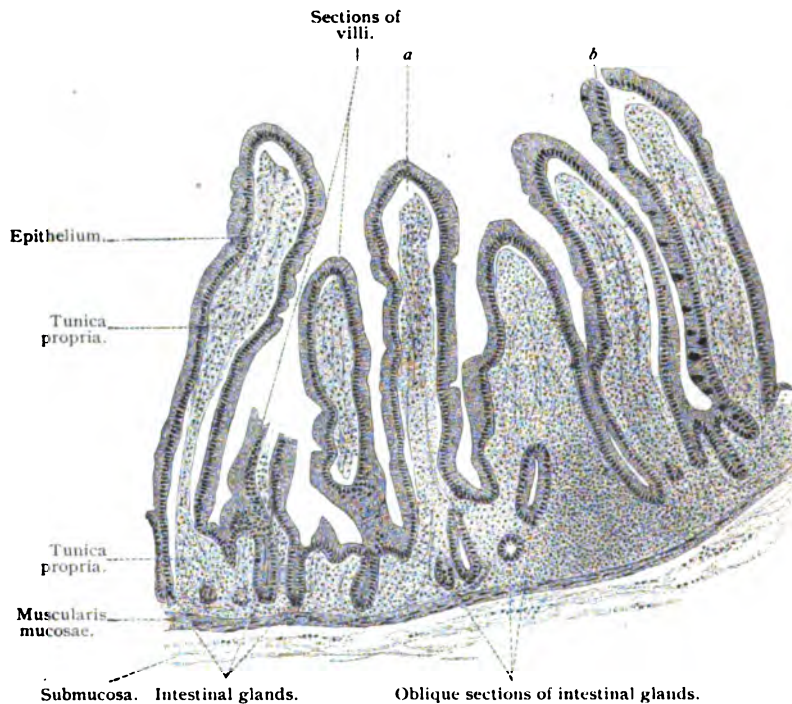

FIG. 231.—VERTICAL SECTION OF THE MUCOUS MEMBRANE OF THE JEJUNUM OF ADULT MAN. $\times 80$.

The space, *a*, between the tunica propria and the epithelium of the villus is perhaps the result of the shrinking action of the fixing fluid. At *b* the epithelium has been artificially ruptured. The goblet cells have been drawn on one side of the villus on the right.

There is only an arbitrary separation between the jejunum and the ileum; the latter contains fewer and shorter villi, and its circular folds are more widely separated.

The entodermal epithelium of the small intestine is of the simple columnar form and contains many goblet cells. Since that portion which covers the villi contains perhaps as many goblet cells as the part which lines the glands, it has been suggested that the latter are more properly termed pits. At the base of the glands, however, there are often some cells containing coarse granules, indicative of a special secretion. Its nature has

not been determined. Such cells, known as cells of Paneth, are invariably present in the ileum, and often in the jejunum; they are not found in the glands of the duodenum, or in those of the large intestine, with the possible exception of the vermiform process. They are shown in Fig. 233.

The sides of the glands are formed of columnar cells and goblet cells, so arranged that the latter are seldom in contact with one another. It is thought that any of the cells may elaborate mucus and become goblet cells, in the manner described and figured on page 33. Mitotic figures are often

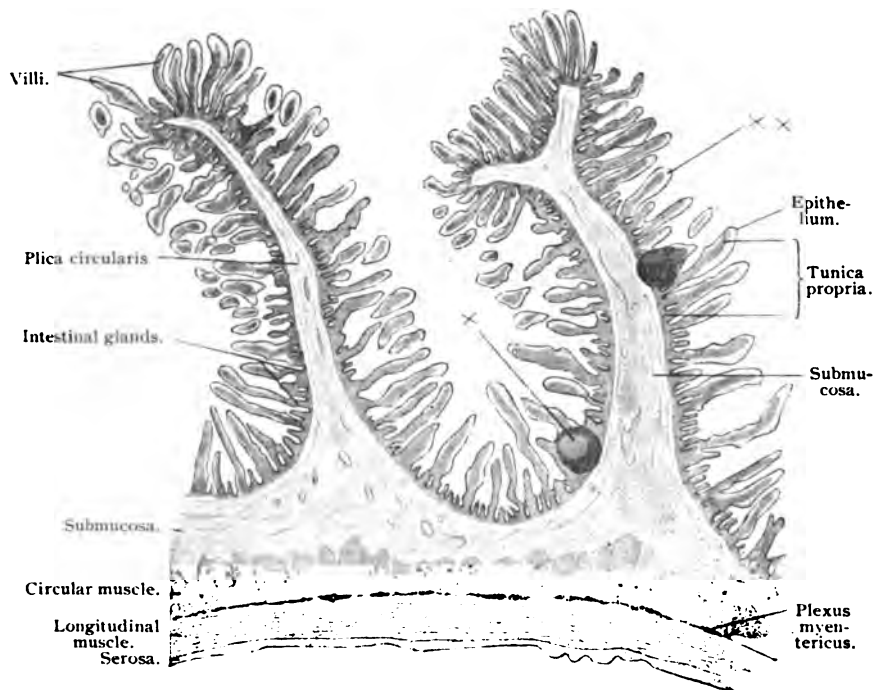

FIG. 232.—VERTICAL LONGITUDINAL SECTION OF THE JEJUNUM OF ADULT MAN. $\times 16$. The plica circularis on the right supports two small solitary nodules, which do not extend into the submucosa; one of them exhibits a germinal center, X. The epithelium is slightly loosened from the connective tissue core of many of the villi, so that a clear space, XX, exists between the two. The isolated bodies lying near the villi (more numerous to the left of the plicae circulares) are partial sections of villi that were bent, therefore not cut through their entire length.

observed in the glands and seldom elsewhere. (In the stomach they occur near the necks of the glands.) From this it is inferred that the outer cells, including those of the villi, are replaced from below, and that the cells toward the fundus of the glands are renewed from above.

The epithelial cells of the villi are taller than in the glands, and the goblet cells are somewhat larger. The columnar cells are covered by a vertically striated top plate or cuticula, which is thinner in the outer part of the glands and is absent from their deeper parts. The striation is con-

sidered due to protoplasmic processes lodged in pores. Terminal bars are also present. The goblet cells have a thin top plate, which in sections is

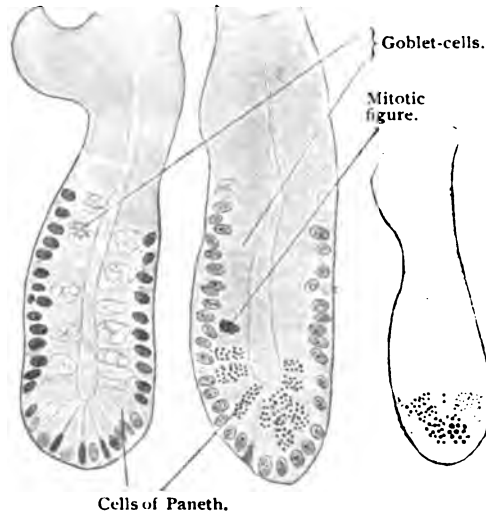

FIG. 233.—THREE INTESTINAL GLANDS FROM SECTIONS OF THE ILEUM, THE ONE ON THE RIGHT FROM A MOUSE, THE OTHER TWO FROM A MAN. $\times 390$.

The left gland was from a preparation fixed in Zenker's fluid, the other two were fixed in a potassium bichromate and formaline mixture.

often ruptured to allow the escape of mucus. This is probably not artificial. Between the epithelial cells there are narrow spaces into which lymphocytes often migrate (Fig. 234), and from which some of them may escape into the lumen of the intestine. The lateral walls of the epithelial cells are described as modified ectoplasm rather than true membranes. Their basal ends rest upon the tunica propria, which is a reticular tissue containing many small round cells in its meshes and supporting a central lymphatic vessel together with numerous blood capillaries (Fig. 235). Smooth

muscle fibers extend into it from the muscularis mucosae, and by contraction they shorten the villus and empty its lymphatic vessel. Eosinophilic cells, plasma cells and phagocytes may also be found in the tunica propria of the villi.

Interest in the villi centers chiefly in their relation to the absorption of nutritive material from the intestinal contents (*chyme*). Fat, probably in combination, is said to be received by osmosis through the cuticula. It appears in vacuoles in the outer part of the cells, as shown in osmic acid preparations, but neither within nor in contact with the cuticula. It extends to the deeper part of the cells and is found in the intercellular spaces between the epithelial cells. It has been said that lymphocytes ingest it there and convey it to the cen-



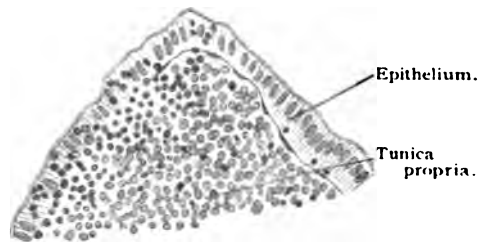

FIG. 234.—FROM A SECTION OF THE SMALL INTESTINE FROM A KITTEN SEVEN DAYS OLD. $\times 250$.

The epithelium on the left contains many wandering leucocytes (lymphocytes). The epithelium on the right contains but three.

tral lymphatic, within which they break down and set free the fat, but this explanation of the transfer is not beyond question. It is well

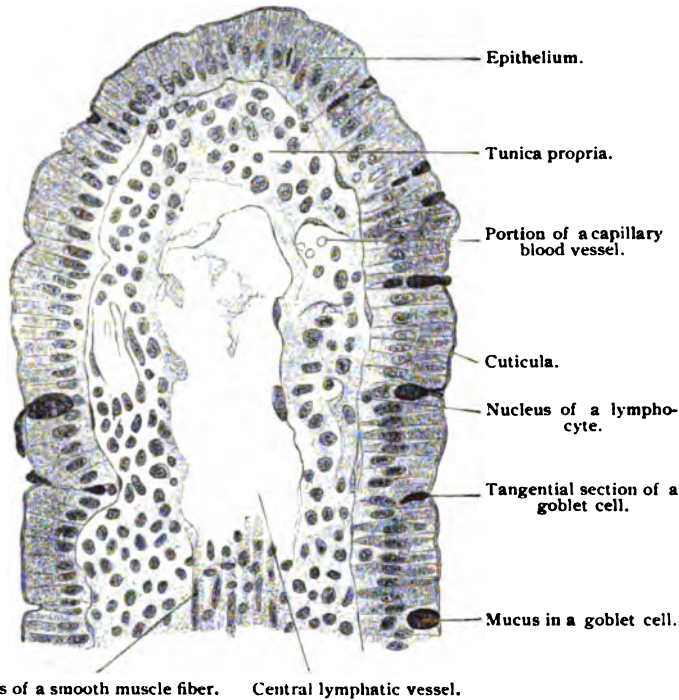

FIG. 235.—LONGITUDINAL SECTION THROUGH THE APEX OF THE VILLUS OF A DOG. $\times 360$.
The goblet cells contain less mucus as they approach the summit of the villus.

known that fat enters the lymphatic vessels so that they become distended and white, their fatty contents being designated *chyle*.

In regard to the absorption of proteid material, the observations of Pio Mingazzini, which have been confirmed by some and denied by others, are of considerable interest. As shown in Fig. 236, he found that the basal protoplasm of the epithelium presented an ordinary appearance before digestion (A), but that after absorption had progressed, hyaline spherules appeared in it (B). As these became numerous they were detached from the cells, forming a reticular mass between them and the tunica propria (C).

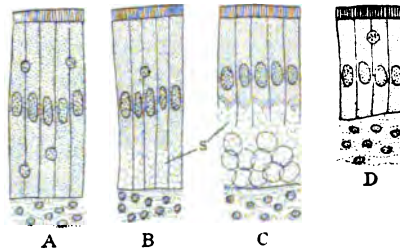

FIG. 236.—STAGES OF INTESTINAL ABSORPTION AS SEEN IN EPITHELIAL CELLS OF VILLI FROM A HEN. (After Mingazzini.)

A and D, The states of repose preceding and following the process. s., Spherules.

After the spherules had broken down and probably been transferred to the blood vessels, the tunica propria entered into its usual relation with the shortened epithelium (D). The basal protoplasm was then restored. Thus proteid absorption was accomplished as a secretory process of the epithelium, the product being eliminated from its basal portion. The spherules accumulate at and near the tips of the villi in spaces which many authorities, including Professor Stöhr, describe as due to the artificial retraction of the tunica propria (Fig. 231, a). The spherules have been considered a coagulum of the fluid squeezed from the reticular tissue. In part they may be the boundaries of the basal ends of epithelial cells on the distal wall of the villus. Often a delicate connective tissue artificially

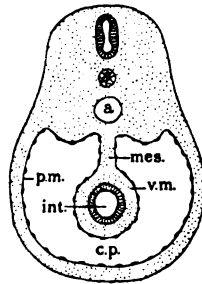

FIG. 237. — DIAGRAM OF A MESENTERY AS SEEN IN CROSS SECTION OF THE ABDOMEN. (After Minot.)
a., Aorta; c. p., cavity of the peritoneum; int., intestine; mes., mesentery; p. m. and v. m., parietal and visceral layers of mesothelium.

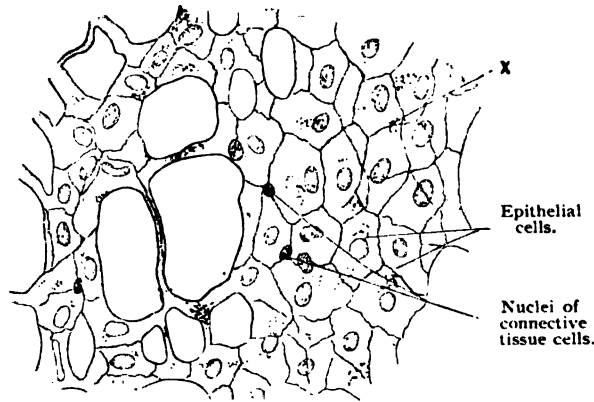

FIG. 238. — SURFACE VIEW OF THE GREATER OMENTUM FROM A RABBIT. $\times 240$.

Thick and thin connective tissue bundles form meshes. The wavy striation of the bundles is obscured since the preparation is mounted in balsam. At X the epithelial cells of the opposite surface are visible.

shrinks from an epithelium, as seen in Fig. 22, p. 23. On the other hand, these considerations are familiar to those who interpret the spherules as the result of proteid absorption. It is well known that a certain amount of proteid is absorbed in the large intestine, and it has recently been found, by Dr. J. L. Bremer, that beneath its epithelium, reticular appearances similar to those in the small intestine occur after proteid digestion.

The muscularis mucosae of the small intestine consists of an inner circular and an outer longitudinal layer of smooth muscle. The submucosa is of loose fibrous connective tissue with few elastic fibers. The muscularis includes an inner circular layer of smooth muscle fibers, and a much thinner outer longitudinal layer. Between them is a narrow but important band of connective tissue. Numerous elastic fibers are found not only

on the surfaces of the muscle layers but also in their interior. Their abundance is directly proportional to the thickness of the musculature.

The serosa consists of connective tissue which is covered with mesothelium except along the line of attachment between the intestine and its *mesentery*. As shown in the diagram, Fig. 237, the mesentery is a thin layer of connective tissue bounded on either side by mesothelium, which serves to suspend the intestine from the median dorsal line of the body cavity. It is present unless adhesions occurring in the course of development have destroyed it, and in the small intestine such adhesions involve only a part of the duodenum. At the *root of the mesentery* (the portion attached to the trunk of the body) the mesothelium extends laterally and with the underlying connective tissue forms the *parietal peritonaeum*. The tunica serosa of the intestine and the lateral parts of the mesentery constitute the *visceral peritonaeum* (this term being applied especially to the former). The mesothelium of the entire peritonaeum consists of flat, polygonal cells shown in surface view in Fig. 238. The outer portions of the cells fit closely, but the deeper parts, containing the nuclei, are joined by intercellular bridges. Beneath the epithelium there is fibrillar connective tissue containing abundant elastic networks parallel with the surface, and having plasma cells and other free forms in its meshes. These cells are found especially along the blood vessels. The connective tissue layer is denser in the parietal than in the visceral peritonaeum. In places where the peritonaeum is freely movable there is a *subserous layer* of loose fatty tissue, but there is no distinct subserous layer in the intestine. The mesothelial layers on the opposite sides of the mesentery are so close together that they may both be seen in a surface preparation by changing the focus, or even simultaneously as at X in Fig. 238. The connective tissue between them is thin except where it surrounds the larger blood and lymphatic vessels and nerves which pass through the mesentery to and from the intestine.

Blood vessels of the small intestine. The arteries pass from the mesentery into the serosa in which their main branches tend to encircle the intestine. Smaller branches from these pass across the muscle layers to the submucosa in which they subdivide freely (Fig. 239, A). In crossing the muscle layers they send out branches in the intermuscular connective tissue. These and the arteries of the serosa and submucosa supply the capillary networks found among the muscle fibers. The capillaries are mostly parallel with the muscles. From the submucosa the arteries invade the mucosa forming an irregular capillary network about the glands, and sending larger terminal branches into the villi. There is usually a single artery for a villus and it has been described as near the center with the veins

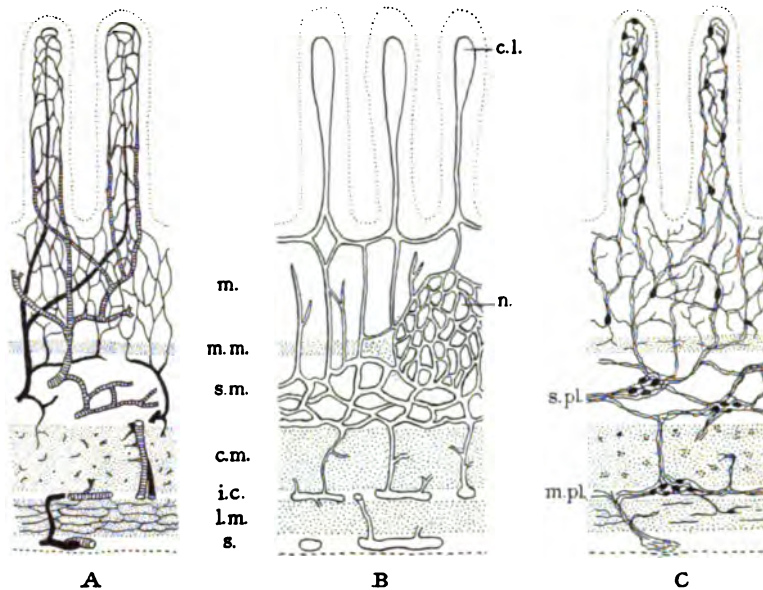

FIG. 239.

A, Diagram of the blood vessels of the small intestine; the arteries appear as coarse black lines, the capillaries as fine ones, and the veins are shaded (after Mall). **B**, Diagram of the lymphatic vessels (after Mall). **C**, Diagram of the nerves, based upon Golgi preparations (after Cajal). The layers of the intestine are *m.*, mucosa; *m.m.*, muscularis mucosae; *s.m.*, submucosa; *c.m.*, circular muscle; *i.c.*, intermuscular connective tissue; *l.m.*, longitudinal muscle; *s.*, serosa. *c.l.*, central lymphatic; *n.*, nodule; *s.pl.*, submucous plexus; *m.pl.*, myenteric plexus.

at the periphery (Fig. 239), or on one side of the villus with a vein on the other. The network of blood vessels in the villi is very abundant as shown

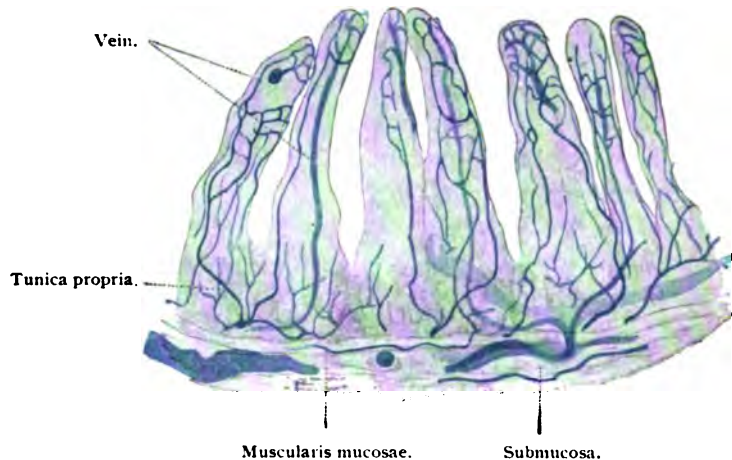

FIG. 240.—VERTICAL SECTION OF THE MUCOUS MEMBRANE OF THE HUMAN JEJUNUM. $\times 50$. The blood vessels are injected with Berlin blue. The vein of the first villus on the left is cut transversely.

in Fig. 240. The veins branch freely in the submucosa and pass out of the intestine beside the arteries. The muscularis mucosae has been described

as forming a sphincter muscle for the veins which penetrate it. No valves occur until the veins enter the tunica muscularis; there they appear, and continue into the collecting veins in the mesentery. They are absent from the large branches of the portal vein which receives the blood from the intestines.

Lymphatic vessels. The intestinal lymphatics [lacteals] appear as central vessels within the villi (Fig. 239, B). Each villus usually contains one, which ends in a blind dilatation near its tip; sometimes there are two or three which form terminal loops. In some stages of digestion the dis-

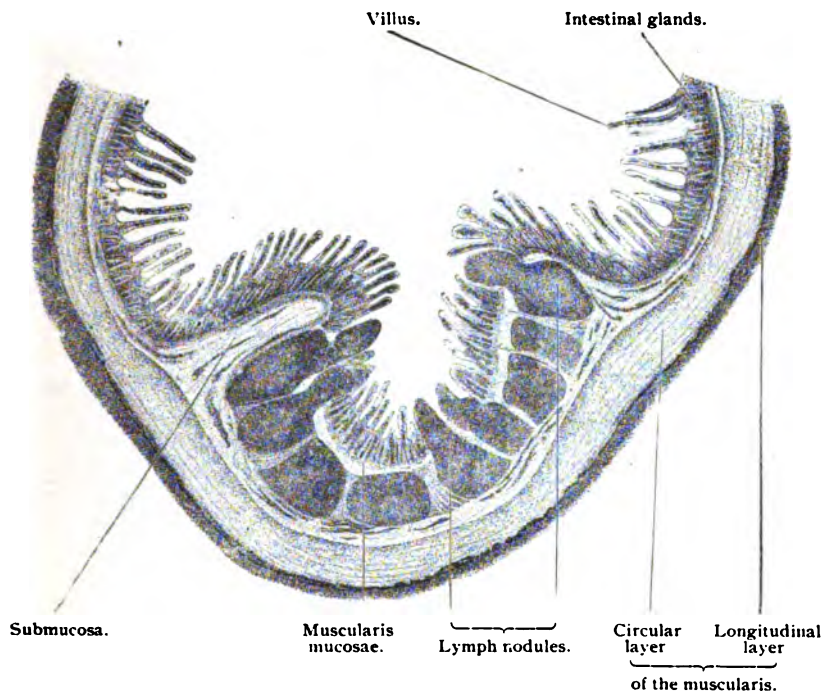

FIG. 241.—TRANSVERSE SECTION OF AGGREGATE NODULES OF THE SMALL INTESTINE OF A CAT. The crests of four nodules were not within the plane of the section. $\times 10$.

tension of these lymphatics is very great and their endothelium is easily seen in sections. When collapsed they are hard to distinguish from the surrounding reticulum. Small lateral branches and a spiral prolongation of the central lymphatic have been found by injection, but these may be tissue spaces. The lymphatics branch freely in the submucosa and have numerous valves. They cross the muscle layers, spreading in the inter-muscular tissue and the serosa, and pass through the mesentery to the thoracic duct.

Lymphoid tissue. The lymphoid tissue of the intestine occurs pri-

marily in the tunica propria, and in three forms,—diffuse lymphoid tissue, solitary nodules, and aggregate nodules. Solitary nodules are seen in Figs. 232 and 244. The latter shows how the nodule which arises in the propria may extend through the muscularis mucosae and spread in the submucosa, thus being as a whole, flask shaped or pyriform. A peripheral section of such a nodule may present only the part beneath the muscularis mucosae. The nodules are surrounded by small vessels, the lymphatics being drawn in Fig. 239, B. Blood vessels may make a similar net, and penetrate the outer portion of the nodule. The germinative centers are similar to those in the lymph glands.

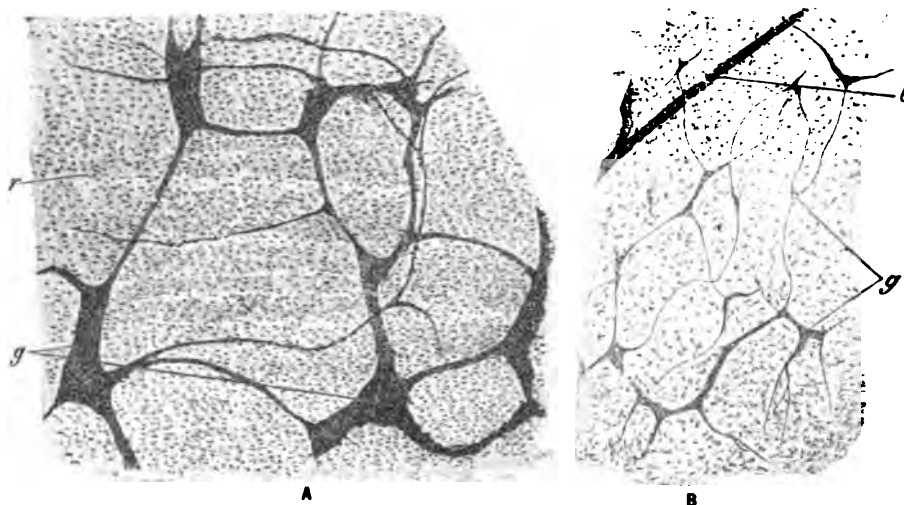

FIG. 242.

A, Surface view of the plexus myentericus of an infant. $\times 50$. g, Groups of nerve cells; f, layer of circular muscle fibers recognized by their rod-shaped nuclei. B, Surface view of the plexus submucosus of the same infant. $\times 50$. g, Groups of nerve cells; b, blood vessel visible through the overlying tissue.

Aggregate nodules [Peyer's patches] are oval macroscopic areas, usually from 1 to 4 cms. long but occasionally much larger, composed of from 10 to 60 nodules placed side by side (Fig. 241). The nodules may be distinct or blended by intervening lymphoid tissue. They distort the intestinal glands with which they are in relation, and immediately above the nodules the villi are partly or wholly obliterated. Thus they appear as dull patches in the lining of the freshly opened intestine. There are from 15 to 30 of them in the human intestine (rarely as many as 50 or 60) and they occur chiefly in the lower part of the ileum on the side opposite the mesentery. A few occur in the jejunum and the distal part of the duodenum. In the vermiform process diffuse aggregate nodules are always present, but they do not occur elsewhere in the large intestine.

Nerves. The small intestine is supplied by branches of the superior mesenteric plexus of the sympathetic system. This plexus is ventral to the aorta, and sends branches through the mesentery into the serosa. The manner in which they penetrate the other layers, forming the myenteric plexus [Auerbach's plexus] in the intermuscular connective tissue, and the submucous plexus [Meissner's plexus] in the submucosa is shown in Fig. 239, C. In surface view, obtained by stripping the layers apart, these plexuses are seen in Fig. 242. Their branches supply the smooth muscle fibers. From the submucous plexus the nerves extend into the villi, where nerve cells have been detected by the Golgi method (Fig. 239, C); it has been suspected, however, that some of these 'nerve cells' are portions of the reticular tissue. Their terminations require further investigation. Most of the intestinal nerves are nonmedullated but they include a few large medullated fibers said to have free endings in the epithelium.

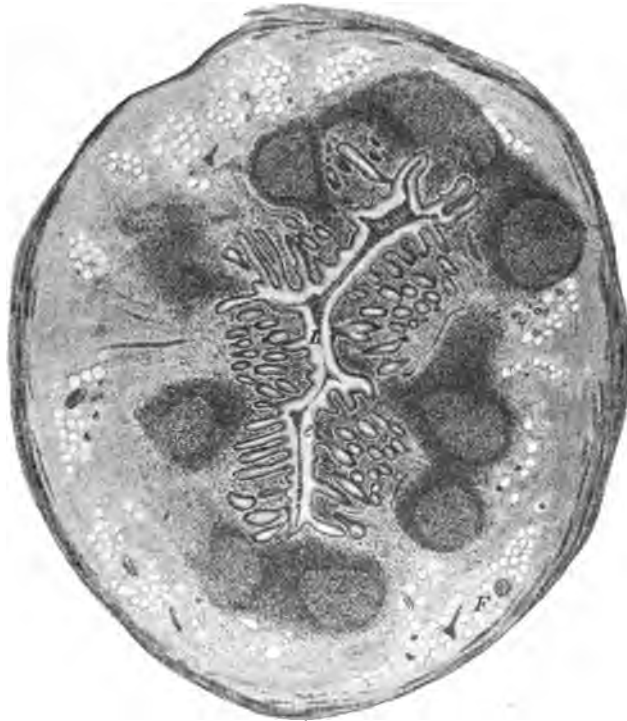

FIG. 243.—TRANSVERSE SECTION OF THE HUMAN VERMIFORM PROCESS. $\times 20$. (Sobotta.)
Note the absence of villi and the abundance of nodules. Clear spaces in the submucosa are fat cells.
Only a part of the circular layer of the muscularis has been drawn.

LARGE INTESTINE—VERMIFORM PROCESS.

The entire large intestine is characterized by the presence of intestinal glands associated with the absence of villi. In human embryos of from

4 to 6 months there are villi in the large intestine, but they disappear before birth, by becoming flattened out. The vermiform process is distinguished from the colon by its small diameter and by the abundance of lymph nodules in its tunica propria. They are often confluent (Fig. 243). In old age the lumen of the vermiform process is frequently obliterated; this has been recorded in 50% of persons over 60 years old, and appears to be a normal retrogression. The epithelium with its glands, and the nodules disappear and are replaced by an axial mass of fibrous tissue. This is surrounded by the unaltered submucosa, muscularis, and serosa.

LARGE INTESTINE—CAECUM AND COLON.

The intestinal glands of the caecum and colon are longer than those in the small intestine,—sometimes twice as long (0.4–0.6 mm.). They contain more goblet cells, but cells of Paneth are absent. Striated cutic-

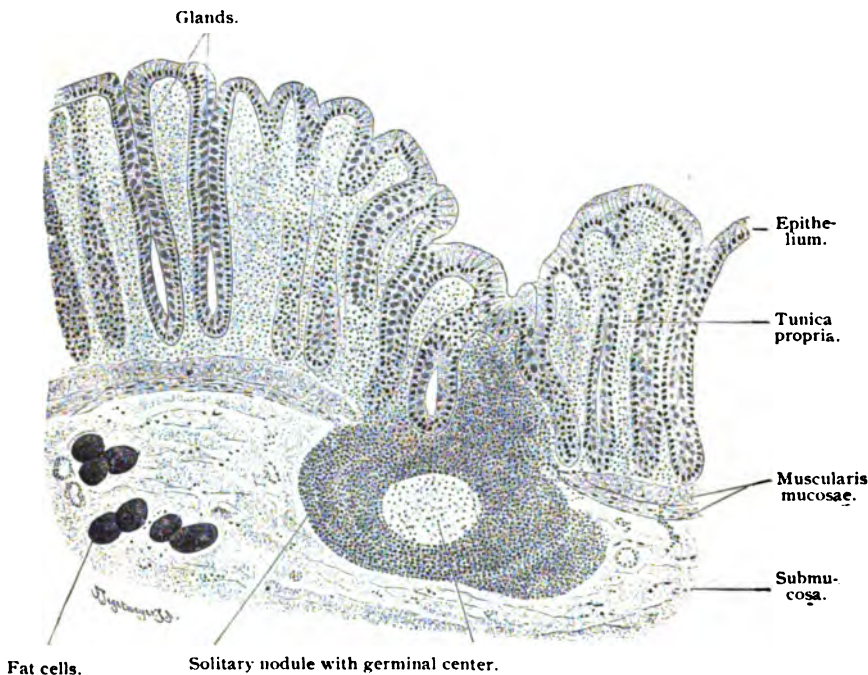

FIG. 244.—VERTICAL SECTION OF THE MUCOUS MEMBRANE OF THE DESCENDING COLON OF AN ADULT MAN. $\times 80$.

Compare the length of the glands with those of the small intestine (Fig. 230), from the same individual and drawn under the same magnification.

ular borders appear near the outlets of the glands and are well developed upon the columnar cells lining the intestinal lumen. Solitary nodules are numerous, especially in the caecum. Apart from the muscularis, the re-

maining layers resemble those of the small intestine. The outer longitudinal layer of the muscularis is thin except where its fibers are gathered into three longitudinal bands or *taeniae*, nearly equidistant from one another, which terminate in the corresponding layer of the vermiform process. The latter is uniform and not separated into taeniae. Since the longitudinal bands are shorter than the inner layers of the colon, internal transverse folds are produced, called *plicae semilunares*. Inasmuch as the circular muscle layer is included in them, they differ from the *plicae circulares* of the small intestine. They occur at considerable intervals and between two successive plicae the wall of the colon exhibits a saccular dilatation or *haustum*. The valve of the colon (*valvula coli*) is a pair of folds or *labia*, which are similar in structure to the semilunar folds; that is, they include fibers of the circular muscle layer, but the shorter layer of longitudinal fibers passes directly from the ileum to the colon without entering the valves. Figures of the bands, folds, pouches, and valves of the colon may be found in the text-books of anatomy, and to these the student should refer. The serosa of the colon contains lobules of fat which form pendulous projections known as *appendices epiploicae*.

RECTUM AND ANUS.

The rectum agrees in its general structure with the colon, and has even longer glands (0.7 mm.). Its lining presents transverse folds (*plicae transversales*) and in the anal region there are several longitudinal folds, the *rectal columns*. In this region the musculature is highly developed. The muscularis mucosae becomes thicker and enters the columns. The circular layer of the muscularis terminates as a special accumulation of fibers, the *internal sphincter of the anus*. Just beyond it is the external sphincter, a striated muscle of the perineal group. The three taeniae of the colon unite so as to form two in the rectum, a ventral [anterior] and a dorsal [posterior], but by the development of fibers between them the longitudinal layer becomes essentially complete and uniform. It terminates by joining the internal sphincter and neighboring muscles, and by ending in the subepithelial tissue.

A short distance within the internal sphincter the simple columnar epithelium abruptly becomes a thick stratified layer with flat outer cells. Its base rests upon vascular papillae. The rectal glands extend for a short distance into the region of stratified epithelium. The *circumanal glands* which appear as modified sweat glands occur beyond the anus, in the skin.

The vessels and nerves of the large intestine are distributed essentially as in the small intestine, except for the absence of villi. The great abun-

dance of veins in the submucosa of the anal part of the rectum should be noted because of its clinical importance.

LIVER.

The liver is one of the three organic glands which develop from the digestive tube, the others being the pancreas and the lungs.

Development of the liver. The liver arises as a clump of rounded masses of entodermal cells which proliferate from the ventral surface of the "pharynx" just anterior to the yolk sac. It is shown in the diagram Fig. 245, A. The liver at this stage lies between the vitelline veins, in the connective tissue which extends from the mesothelium of the pericardial cavity to the entodermal layer of the yolk sac. Since this connective tissue forms

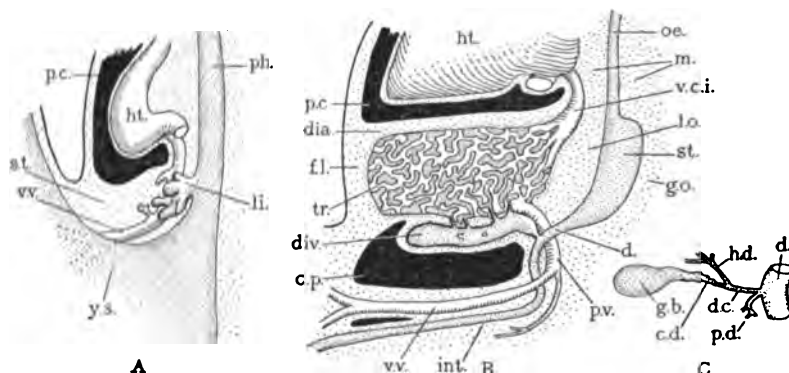

FIG. 245.—DIAGRAMS OF THE DEVELOPMENT OF THE LIVER.

A, The condition in a 4.0 mm. human embryo. B, A 12 mm. pig. C, The arrangement of ducts in the human adult. c. d., Cystic duct; c. p., cavity of the peritoneum; d., duodenum; d. c., ductus chole-
dochus; dia., diaphragm; div., diverticulum; f. l., falciform ligament; g. b., gall bladder; g. o., greater
omentum; h. d., hepatic duct; ht., heart; int., intestine; li., liver; l. o., lesser omentum; m., medias-
tinum; oe., oesophagus; p. c., pericardial cavity; p. d., pancreatic duct; ph., pharynx; p. v., portal
vein; st., stomach; tr., trabecula; v. c. i., vena cava inferior; v. v., vitelline vein; y. s., yolk sac.

a septum across the body, separating the cavity of the yolk sac from that of the pericardium, it is called the *septum transversum*. With further growth the liver becomes divisible into two parts; first, a more or less cylindrical *diverticulum* of the intestine (Fig. 245, B, *div.*); and second, a mass of branched columns of entodermal cells, the *hepatic trabeculae*, which grow out from the diverticulum and form the essential part of the liver (Fig. 245, B, *tr.*). The trabeculae are not irregular detached islands as seen in single sections, but through anastomosis with one another they form a single complex network of solid cellular cords. At first they are connected with the diverticulum by several strands of cells, as in B, but later all of these atrophy and disappear except one, which forms a permanent communication between the trabeculae and the diverticulum. After acquiring

a lumen it is known as the *hepatic duct*, C, *h.d.* The diverticulum becomes enlarged at its distal end to form the *gall bladder*, *g.b.* This has a tapering *neck* leading to the *cystic duct*, *c.d.* After receiving the hepatic duct, the diverticulum forms the *common bile duct* (ductus choledochus) which enters the duodenum. (Just before the entrance it is joined by the *pancreatic duct*, *p. d.*)

From its development the liver is seen to be an entodermal organic gland with branched and anastomosing terminal pieces. (It develops in the septum in close relation with the vitelline veins.) Before describing the structure of the adult liver the transformations of the septum and of the veins should be considered.

Transformation of the septum transversum. The septum is bounded anteriorly, that is, toward the head, by the mesothelium of the pericardium and of the pleurae. Beneath the mesothelium, striated muscle spreads out in the septum transversum, producing the *diaphragm*. Ventrally the septum extends from the liver to the subcutaneous tissue of the abdominal wall; dorsally it passes from the liver to the lesser curvature of the stomach and the first part of the duodenum. Posteriorly, as shown in Fig. 245, B, a rupture occurs through it so that the cavity of the peritoneum extends from side to side between the diverticulum and the small intestine. (The gall bladder is thus provided with a *serous coat*, similar to that of the intestine, and it extends over the sides of the liver. It forms the lateral walls of the connective tissue layers passing from the liver to the stomach, the diaphragm and ventral body wall. (These connective tissue layers with their mesothelial covering are mesenteric structures known as the *ligaments of the liver*.) The primary ones which represent the original septum transversum are the *falciform ligament* between the liver and ventral abdominal wall and diaphragm, in the median plane; the *lesser omentum* between the liver and the duodenum and lesser curvature of the stomach, also in the median plane (the blood vessels to the liver and the common bile duct are within the lesser omentum); and finally, the *right* and *left triangular ligaments* between the liver and the diaphragm. The triangular ligaments are compressed dorso-ventrally, so that their line of attachment to the liver is across the body from right to left. The relation of the right triangular ligament to the coronary ligament will be described with the

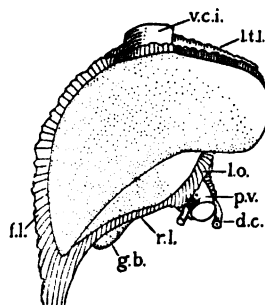

FIG. 246.—THE LEFT SIDE OF AN ADULT LIVER. (Compare with Fig. 244, B.)

d. c., Ductus choledochus; g. b., gall bladder; f. l., falciform ligament; l. o., lesser omentum; l. t. l., left triangular ligament; p. v., portal vein; r. l., round ligament; v. c. l., vena cava inferior.

blood vessels. Surrounding the entire liver close to the hepatic trabeculae, the septum transversum produces the dense *fibrous capsule* [capsule of Glisson]. The fibrous capsule is covered by the tunica serosa everywhere except at the mesenteric or ligamentous attachments. Thus the transverse septum produces the diaphragm, the falciform and triangular ligaments, the lesser omentum, the fibrous capsule of the liver and the connective tissue portion of the serosa. It also gives rise to the connective tissue found within the liver.

Development of the veins of the liver. As seen in Fig. 245, A, the liver at once comes into close relation with the vitelline veins. The latter branch about the ramifications of the hepatic trabeculae producing *sinusoids* (described on page 125). At first there are two vitelline veins, a right and a left, one on either side of the intestinal tract. They anastomose with one another dorsal to the duodenum as shown in Fig. 247, A. Ventral to a

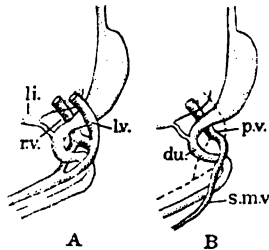

FIG. 247.

The formation of the portal vein p. v., from the right and left vitelline veins, r. v. and l. v.; du., duodenum; li., liver; s. m. v., superior mesenteric vein.

more distal portion of the duodenum they fuse and thus proceed to the yolk sac. By the obliteration of the portions of these veins indicated in Fig. 247, B, the *portal vein* is formed, and its adult relations to the duodenum are explained. It receives the blood from the intestines, stomach, spleen and pancreas, through branches which develop later, and conveys it to the liver. It follows the hepatic duct and its branches into the liver, where it is resolved into sinusoids. These unite anteriorly to form that part of the *vena cava inferior* which passes

from the liver to the right atrium of the heart. As may be seen in Fig. 245, this part of the vena cava is essentially a persistent portion of the vitelline veins. Three other veins connect with the vitelline sinusoids in the liver, namely the *right subcardinal vein* which forms a large part of the vena cava inferior, and the *right and left umbilical veins*.

The distal portion of the vena cava inferior is derived from the right vein of a pair which pass up the back near the aorta; their position may be understood since their anterior parts persist as the azygos and hemiazygos veins of the adult. In the embryo these veins are prolonged posteriorly (in part) as the right and left subcardinal veins, shown in the cross section, Fig. 248. This figure indicates also that the liver fuses with the dorsal wall of the abdominal cavity on the right side of the body (at x). No corresponding adhesion occurs on the left. After the fusion has taken place, the right subcardinal vein anastomoses with the hepatic sinusoids, and all of the blood from the limbs which it formerly took to the heart by way of

the azygos vein, now passes to the vitelline portion of the inferior vena cava. The original connection between the right subcardinal vein and the azygos vein is destroyed. (In short the vena cava inferior represents a combination of different veins.) The part from the hepatic sinusoids to the heart is derived from the original vitelline veins as shown in Fig. 245, B. The distal part includes another vein secondarily joined to the former through the adhesion of the right lobe of the liver to the dorsal abdominal wall. This adhesion is of fundamental importance. It appears on the dorsal surface of the adult liver (Fig. 249, *c. l.*) as a somewhat triangular area, uncovered by peritoneum, known as the coronary ligament. This ligament is in reality an extension downward of the right triangular ligament. It is usually described, however, as interposed between the right and left tri-

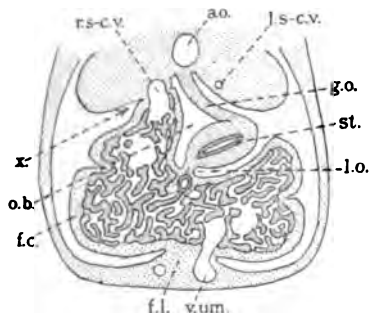

FIG. 248. — CROSS SECTION OF A MAMMALIAN EMBRYO, TO SHOW THE ADHESION, X, BETWEEN THE RIGHT LOBE OF THE LIVER AND THE DORSAL ABDOMINAL WALL.

ao., Aorta; f. c., fibrous capsule and serosa; f. l., falciform ligament; g. o., greater omentum; l. o., lesser omentum; l. s-c. v., left subcardinal vein; o. b., omental bursa; r. s-c. v., right subcardinal vein; st., stomach; v. um., left umbilical vein.

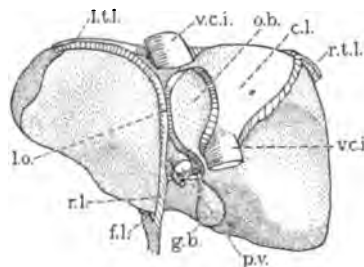

FIG. 249. — DORSAL SURFACE OF THE ADULT LIVER.

c. l., Coronary ligament; f. l., falciform ligament; g. b., gall bladder; l. o., lesser omentum; l. t. l., left triangular ligament; o. b., caudate lobe bounding the omental bursa ventrally; p. v., portal vein; r. l., round ligament; r. t. l., right triangular ligament; v. c. i., vena cava inferior.

angular ligaments. The coronary adhesion leads to the formation of the foramen epiploicum [of Winslow] and bounds the *superior recess* of the *omental bursa* (Figs. 248 and 249, *o.b.*). The foramen and bursa are further described in text books of anatomy. The development of the vena cava is figured with the veins of the Wolffian body, on page 246.

The umbilical veins, one on either side, pass from the umbilical cord through the lateral abdominal walls to the liver, which they enter through the septum transversum. They connect with the sinusoids. The right umbilical vein subsequently becomes small and loses its connection with the liver (Fig. 248). The left umbilical vein is gradually shifted to the median ventral line and passes from the umbilicus to the liver along the free margin of the falciform ligament. It maintains a distinct channel across the liver, apparent on the lower hepatic surface. From the ventral margin to the

lesser omentum, the umbilical vein is on the left of the gall bladder from which it is separated by the quadrate lobe. After the umbilical cord is severed the vein becomes a fibrous strand, known as the *round ligament of the liver*, Fig. 249, *r. l.* It extends from the umbilicus along the free margin of the falciform ligament, and under the liver to the lesser omentum. From this point to the vena cava the umbilical vein is called the *ductus venosus*. It follows the hepatic attachment of the lesser omentum, and there it forms after birth, the *ligament of the ductus venosus*.

Development of the connective tissue and hepatic artery. The history of the liver has been described to that point where it consists of a great network of entodermal trabeculae connected with the intestine by a single

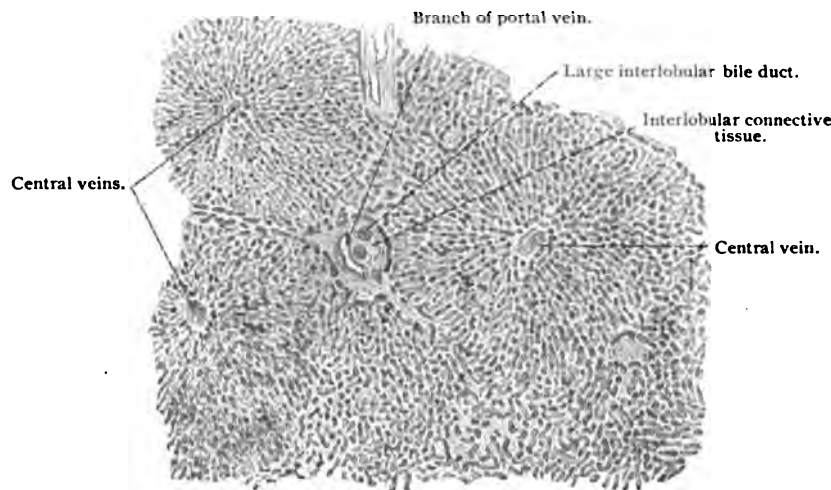

FIG. 250.—FROM A TANGENTIAL SECTION OF THE HUMAN LIVER. $\times 40$.
The three central veins in cross section mark the centers of three lobules, which are not sharply separated at the periphery from their neighbors. Below and at the right the lobules are cut obliquely and their boundaries are not.

duct. Its trabeculae are separated by a very small amount of connective tissue from the endothelium of the sinusoids. The latter are essentially subdivisions of the portal vein which reunite in the vena cava inferior. Later in development the connective tissue around the principal branches of the portal vein increases so as to be conspicuous; to a less extent that which surrounds the main hepatic branches of the vena cava is also increased. (Since the portal branches are associated with the bile ducts they may be distinguished from the caval branches.) Moreover the hepatic artery which develops rather late, grows into the connective tissue along the bile ducts. It supplies the fibrous capsule and the connective tissue layers with capillaries, which empty into the adjacent sinusoids and into the portal capillaries limited to the connective tissue. Thus there is a

capillary circulation in the liver, in addition to the sinusoidal, but the former is essentially confined to the connective tissue.

Microscopic appearance of the adult liver. In sections of the adult human liver there will be seen clumps of connective tissue which contain branches of the portal vein, hepatic artery, and bile ducts, the last being easily distinguished by their columnar or cuboidal epithelium (Fig. 250). Lymphatic vessels and nerves (non-medullated fibers but no nerve cells) may also be found in this connective tissue. There is a tendency for the connective tissue areas to anastomose with one another. Pathologically

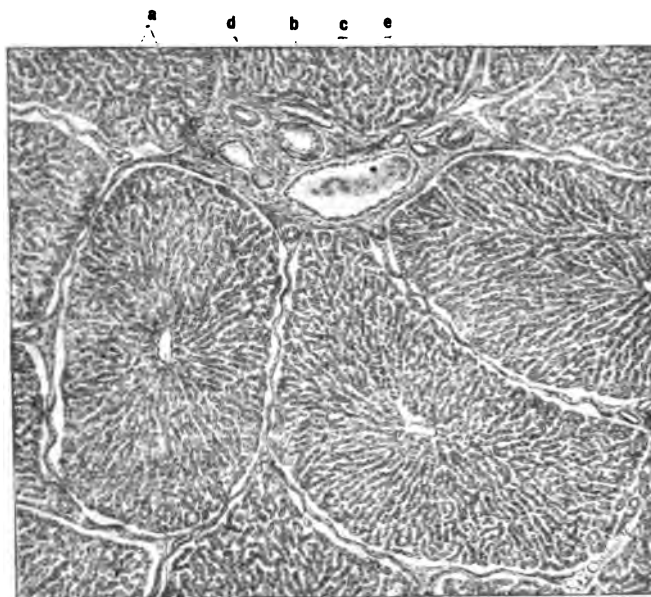

FIG. 251.—LIVER OF A PIG. (Radasch.)

The lobules have artificially shrunk from the interlobular tissue, a; b, bile duct; c, hepatic artery; d, interlobular vein (a branch of the portal); e, trabeculae; f, central vein.

in man, but normally in certain animals, as in the pig, this anastomosis is complete and polygonal areas of hepatic trabeculae are thus made prominent (Fig. 251). These are the *lobules* of the liver, and the connective tissue around them is the interlobular connective tissue, containing *interlobular veins* (the branches of the portal). In the center of each lobule is a large sinusoid, the *central vein* (sometimes there are two). Toward it the sinusoids converge from the interlobular veins on all sides (Fig. 252), and from it the hepatic trabeculae radiate. The central veins open, usually at right angles, into the larger *sublobular veins* (Fig. 253). The latter, being derived from sinusoids, have notably little connective tissue

in their walls. The sublobular veins unite to form the hepatic tributaries

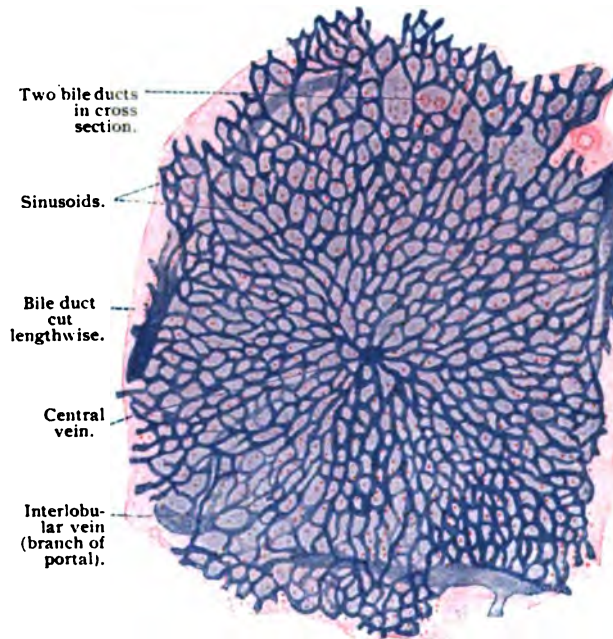

FIG. 252.—FROM A SECTION OF THE HUMAN ADULT LIVER INJECTED THROUGH THE PORTAL VEIN.

of the vena cava inferior. The path of the blood through the liver is then briefly as follows: portal vein, interlobular veins, sinusoids, central veins, sublobular veins, hepatic veins, vena cava inferior. The hepatic artery through capillaries connects with the interlobular veins and with the sinusoids at the periphery of the lobules. Certain pathological conditions suggest that the cells near the center of

the lobules are not as well nourished as those at the periphery.

Hepatic cells. The hepatic cells are arranged in anastomosing tra-

FIG. 253.—FROM A VERTICAL SECTION OF A CAT'S LIVER, INJECTED THROUGH THE VENA CAVA INFERIOR.

The central veins and the sublobular vein into which they empty are cut longitudinally. $\times 15$.

beculae as shown in Fig. 254. Near the central veins they form terminal loops. The cells composing the trabeculae are polygonal or cuboidal with an exoplasmic layer which sometimes resembles a cell membrane. The cells contain round nuclei which are variable in their staining capacity;

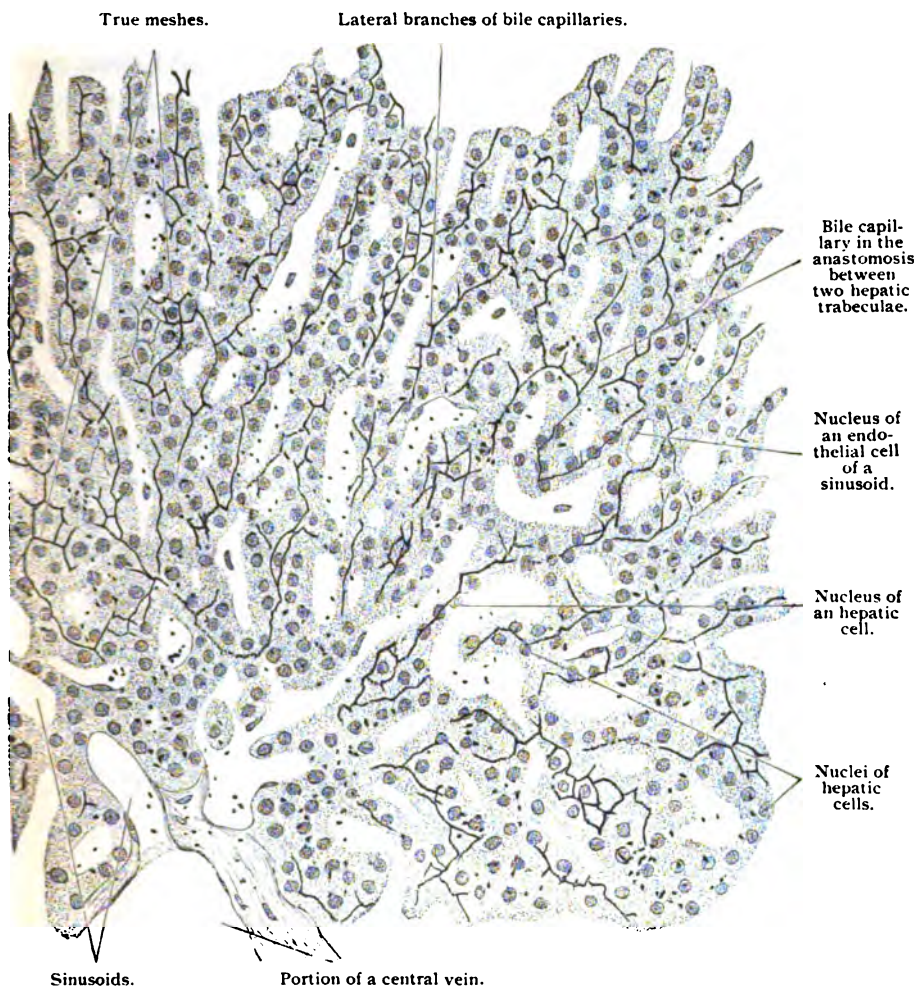

FIG. 254.—FROM A CROSS SECTION OF A HUMAN HEPATIC LOBULE. $\times 300$.
Golgi preparation. The boundaries of the hepatic cells could not be seen. The black dots are precipitates of the silver.

they may be dark or pale. Often a cell contains two nuclei, and rarely large cells with several nuclei produced by amitosis, have been found. The protoplasm is granular. It often contains brown pigment, especially toward the central vein. Near the periphery of the lobule the cells may contain fat vacuoles of varying size, found normally in well nourished

individuals. Pathologically the vacuoles may be large and have a wider distribution. Glycogen (page 51) occurs in granules and larger masses, especially after abundant meals. In the fasting condition the cells are relatively small, dark, and obscurely outlined, but during digestion they

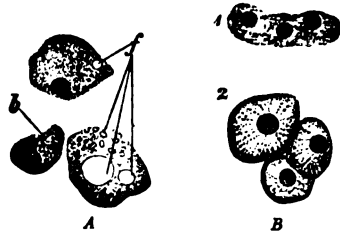

FIG. 255.—LIVER CELLS OF MAN. $\times 560$.
A, Isolated liver cells containing smaller and larger fat drops. f.; b., imprint from contact with a blood vessel. B, From a section; 1, empty cells; 2, cells filled with secretion.

become larger, with a clear central part and dark periphery (Fig. 255). In man both conditions may be found in one liver. The *bile*, secreted by the hepatic cells, frequently contains drops of fat and pigment granules such as occur within the cells. It is eliminated through the bile capillaries.

Bile capillaries. The hepatic trabeculae, as they proliferate from the diverticulum, form a network of solid cords.

Within the cords a slender lumen develops later, apparently beginning at the periphery of the lobule and extending toward the center. It causes such cords as consist of only two rows of cells to resemble the tubules of other glands, as shown in the diagram Fig. 256. In uninjected sections the lumen, if cut across, appears as a minute circle midway along the line of contact between two hepatic



FIG. 256.—DIAGRAM OF A TUBULE OF THE LIVER (DISREGARDING THE ANASTOMOSES WITH ADJOINING TUBULES).

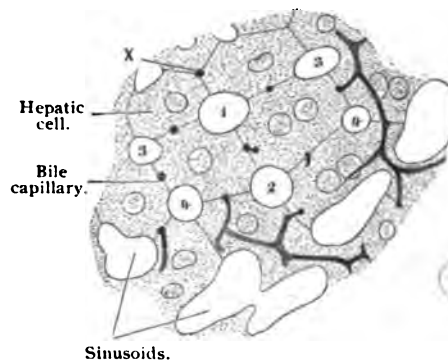

FIG. 257.—SECTION OF THE LIVER OF A RABBIT WITH THE BILE CAPILLARIES INJECTED. $\times 560$. (Not a Diagram.) Two of the cells are each in contact with four sinusoids (1, 2, 3, 4) and four bile capillaries. X, a bile capillary where three cells meet.

cells. Its sharp contour is ascribed to a cuticular formation belonging to the cells which bound it. In longitudinal view it appears as a dark intercellular line suggesting a cell wall. Both views are shown in the injected specimen Fig. 257, where, however, those seen longitudinally seem to dis-

regard cell boundaries; this is because they lie in intercellular spaces turned toward the observer, the cells beneath presenting an uncut surface. Sometimes (as at *x*) a lumen occurs at the angle where three hepatic cells meet, but usually sinusoids are found at the corners of the cells and as seen in the figure, a lumen tends to be placed as far from the blood vessels as possible.)

A *bile capillary*, as the lumen is called, follows the trabeculae, branching and anastomosing as they do (Fig. 254). Between the hepatic cells, the bile capillaries send off branches at right angles. These *intercellular capillaries* are similar in diameter and structure to the *trabecular capillaries*. They are unbranched and end blindly before reaching the vascular surface of the cells (Fig. 254). In cases of pathological obstruction of the bile ducts, however, the intercellular capillaries are said to be prolonged to that surface and to rupture, so that bile enters the tissue spaces and the vessels, producing jaundice.)

Intracellular bile capillaries also occur; several have been found to extend from the trabecular capillary into a single hepatic cell. As seen in

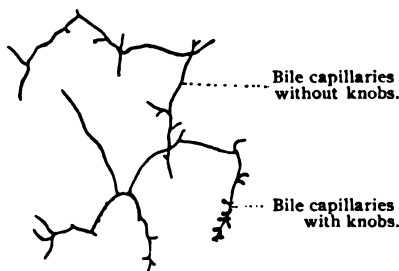

FIG. 259.—FROM A GOLGI PREPARATION OF THE LIVER OF A DOG. $\times 490$.

intracellular capillaries, care must be taken to exclude surface views of intercellular forms.

Sinusoids and perivascular tissue. The endothelium of the sinusoids is separated from the hepatic cells by a thin layer of reticular tissue. With special methods this tissue is seen to consist of innumerable fine fibers free

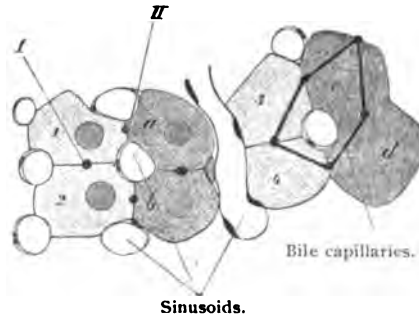

FIG. 258.—FROM A RABBIT'S LIVER. $\times 570$.

The cells 1, 2, a and b, are cut in halves; their four bile capillaries (including I and II) may be intercellular branches of trabecular bile capillaries shown in the group 3, 4, c and d. The latter are seen in surface view, the plane of section there being between the cells. The actual arrangement can be determined only by reconstruction.

from elastic elements. The meshes of the reticular tissue are drained by the lymphatic vessels of the capsule and interlobular tissue; the reticular tissue itself contains no vessels. Unlike other reticular tissue, that of the lobules is free from cells in its meshes. In the embryo, however, it contains large numbers of erythroblasts and is for a time an important source of blood corpuscles. A few nerve fibers which terminate upon the hepatic cells, have been found in it.

The endothelium of the sinusoids is easily penetrated by injections, which spread in the reticular tissue, and even enter the hepatic cells. The

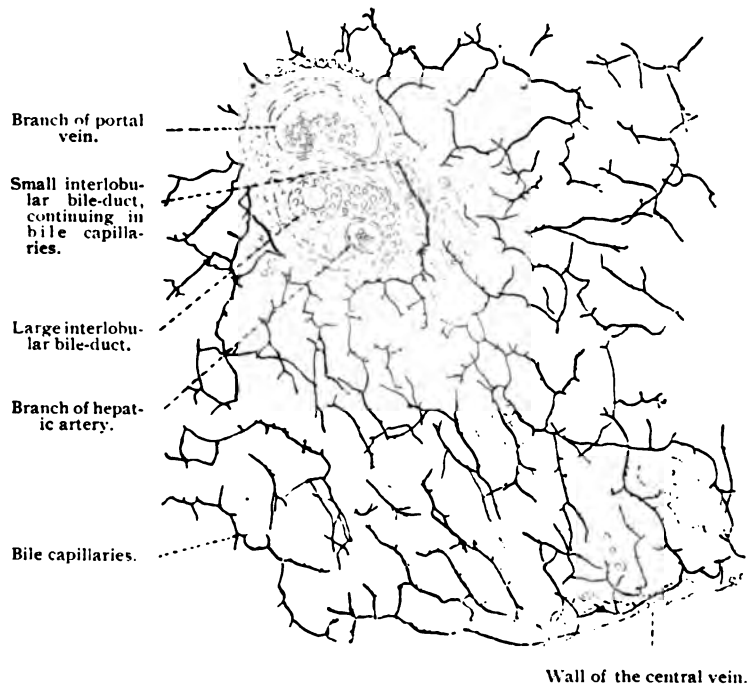

FIG. 260.—GOLGI PREPARATION OF THE LIVER OF A DOG. $\times 240$.

blood vessels are not supposed to extend into the cells; the injection mass probably invades the trophospongium or other intracellular canals. In chloride of gold preparations the endothelial cells of the sinusoids appear stellate and have been mistaken for connective (reticular) tissue cells. They are phagocytic. Often they are called the *stellate cells* [of Kupffer].

The ducts of the liver. The ducts in an island of interlobular connective tissue drain the bile capillaries from all the surrounding lobules. If lines are drawn connecting the central veins with one another they will bound areas (*structural units*) comparable with the lobules of other organs:

in their centers the ducts are found. The actual connection between the trabeculae and bile ducts is very difficult to observe in ordinary sections, although it is easily seen after the ducts have been injected, or in Golgi preparations (Fig. 260). The transition from hepatic cells to the low cuboidal cells of the small ducts occurs abruptly at the borders of the lobule. The cuticula of the bile capillaries is continuous with that of the ducts. The larger interlobular ducts have a simple columnar epithelium. They are said to anastomose with one another.

The *cystic*, *hepatic*, and *common bile ducts* all have a simple columnar epithelium, containing occasional goblet cells. It rests on an elastic tunica propria, surrounded in turn by a submucosa. In the cystic duct the mucosa is thrown into coarse transverse folds, containing muscle fibers, known as the *spiral valve*. In the hepatic and common bile ducts especially, branched mucous glands extend into the connective tissue layer (*glandulae mucosae biliosae*). Outside of them is a tunica muscularis consisting chiefly of circular fibers. These form a sphincter around the bile duct at the duodenal papilla (and there are similar sphincters around the outlets of the pancreatic ducts). The parts of the ducts exposed on the under surface of the liver are covered by a serosa.

In the *gall bladder* the mucosa forms a network of folds. The columnar epithelial cells are twice the height of those in the common bile duct. Goblet cells are absent and glands are infrequent. Solitary nodules may be found in the mucosa. The muscular layer is of obliquely circular fibers in a plexiform layer. Among them are groups of sympathetic nerve cells, which innervate the muscle. There are also medullated nerve fibers in the gall bladder which terminate in its epithelium. The subserous portion of the serosa is highly developed and contains large lymphatic vessels.

The *vasa aberrantia* of the liver are blind ducts which extend beyond the territory of the trabeculae. They are found about the left lobe, and especially around the vena cava, the porta hepatis and the left triangular ligament, and represent portions of the liver from which the hepatic cells have degenerated and disappeared.

The *porta hepatis*, meaning 'gate of the liver' is the place where the vessels enter and the ducts leave, thus corresponding with the hilus of other organs. There the lymphatic vessels and the nerves are very numerous. The latter, chiefly non-medullated, form networks around the vessels and ducts. They extend into the capsule and interlobular tissue, chiefly supplying the blood vessels. Some, however, continue into the lobules to the hepatic cells. The lymphatic vessels anastomose freely in the capsule and in the interlobular tissue, these sets connecting with one another. They do not enter the lobules.

PANCREAS.

The pancreas is a large entodermal gland consisting of lobes and lobules and resembling in its general structure the parotid gland. It arises

as two distinct out-growths of the digestive tract, as seen in Fig. 261, A. The smaller of these, called the *ventral pancreas*, develops from the ductus choledochus near its intestinal orifice. Its duct, called the *pancreatic duct* [of Wirsung], opens beside the common bile

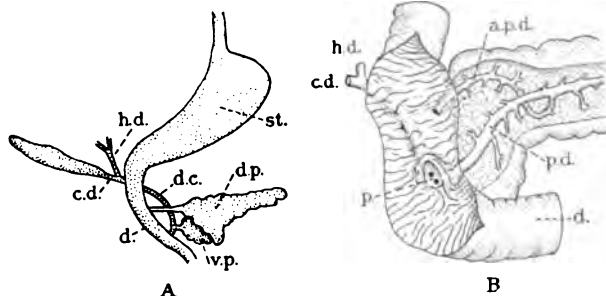

FIG. 261.—A, DIAGRAM OF THE PANCREAS FROM A 15 MM. HUMAN EMBRYO. B, DISSECTION OF THE DUODENUM AND PANCREAS OF AN ADULT. (After Schiomer.)

a. p. d., Accessory pancreatic duct; c. d., cystic duct; d., duodenum; d. c., ductus choledochus; d. p., dorsal pancreas; h. d., hepatic duct; p., duodenal papilla; p. d., pancreatic duct; st., stomach; v. p., ventral pancreas.

duct at the base of the *duodenal papilla*. The papilla is a hollow elevation of the mucosa, which has been spread open in Fig. 261, B. The larger part of the pancreas grows out separately, from the dorsal wall of the duodenum between the papilla and the stomach. The duct of this *dorsal pancreas* is the *accessory pancreatic duct* [of Santorini]. The dorsal pancreas fuses with the ventral so as to make a single gland of uniform structure, the former producing its body and tail, and the latter contributing to the head. The two ducts anastomose as shown in Fig. 261, B, and the outlet of the ventral duct becomes predominant. The intestinal end of the



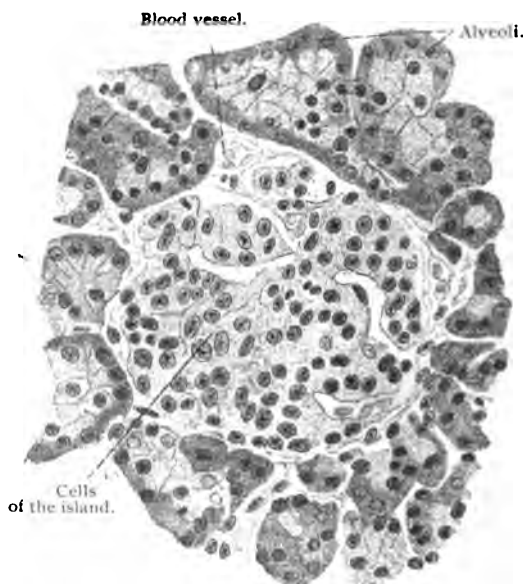

FIG. 262.—AN ISLAND OF THE PANCREAS WITH THE SURROUNDING ALVEOLI, FROM AN ADULT. X 400.

accessory duct is sometimes obliterated, but it may remain pervious and be of clinical importance in case of obstruction of the main duct. It opens about an inch above the papilla. (In the pig, which is often studied embryologically, the dorsal pancreas enters the duodenum distal to the papilla; its duct persists whereas that of the ventral pancreas is obliterated.)

As is true of most glands, the developing tubules of the pancreas are at first solid, but in the pancreas alone certain portions of the proliferating tubules become detached from the rest, forming islands of solid cords of cells. These islands [of

Langerhans] were not found in a human embryo of 28 mm.

(53 days) but have been recorded at 54 mm. (73 days).

They are then round or oval masses of cells rich in finely granular eosinophilic protoplasm, which are still connected with the developing alveoli. Later they become detached, and by the invasion of capillaries of large diameter they are irregularly subdivided into cords as seen in Fig. 262. The islands are said to appear first in the tail and body of the pancreas, and later in the head where they are always relatively fewer.

In an early stage they are

at the periphery of the lobules which are bounded by abundant connective tissue, but subsequently they are surrounded by the proliferating alveoli which reduce the connective tissue to interlobular septa (Fig. 263). (It is not now supposed that the islands arise from connective tissue, or that they are produced in adult life by the degeneration of alveoli. The islands have neither ducts nor lumen. Their secretion, which is internal, is received by the blood vessels. It is essential for the metabolism of sugar as shown by experiment. After removal of the pancreas, sugar appears in the urine; on the other hand if the pancreatic ducts are tied the alveoli degenerate but the islands remain intact, and sugar does not appear in the urine. Thus the islands constitute an organ within but functionally independent of the pancreas.)

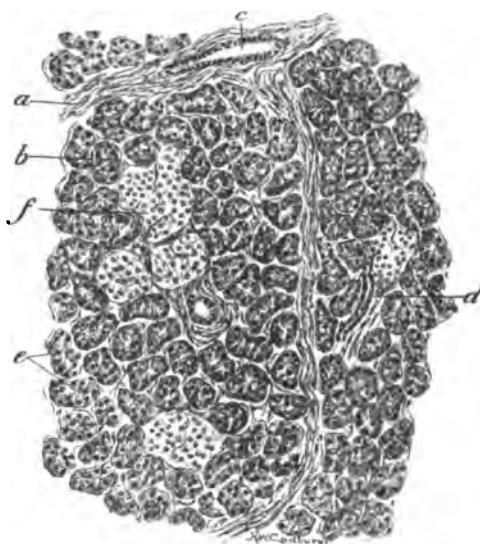

FIG. 263.—SECTION OF HUMAN PANCREAS, SHOWING SEVERAL ISLANDS, f.

a, Interlobular connective tissue containing an interlobular duct; b, capillary; c, interlobular duct; d, alveoli. (Radasch.)

In sections of the adult pancreas the islands are areas from .07 to 0.3 mm. in diameter, occupied by cords or groups of polygonal cells, the boundaries of which are often indistinct.

The nuclei, round or oval, contain chromatin in many small granules, together with a few larger ones. The protoplasm is finely granular and in certain of the cells only, it is said to stain intensely with saffranin. Sometimes the protoplasm appears reticular. The islands may be separated from the alveoli by a considerable layer of connective tissue in which the elastic elements are infrequent, or by a thin basement membrane. Sometimes even the latter is absent. The endothelium of the capillaries is surrounded by a very small amount of reticular tissue.

The pancreatic and accessory pancreatic ducts are lined with simple columnar epithelium which is surrounded by an inner dense, and an outer loose layer of connective tissue. The latter contains some smooth muscle fibers

which are gathered into sphincters at the outlets of the ducts. Occasional goblet cells, and small glands resembling mucous glands,

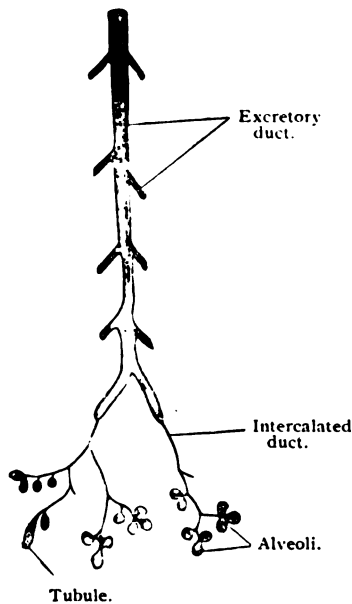

FIG. 264.—DIAGRAM OF THE PANCREAS.

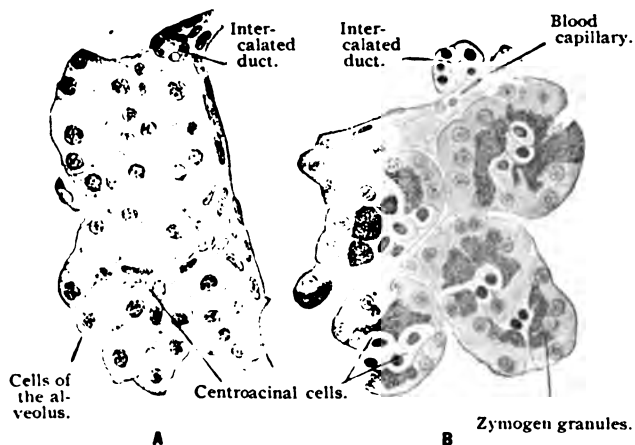

FIG. 265.—FROM SECTIONS OF A HUMAN PANCREAS. $\times 500$.

In section **A** the granules are wanting, the elements of the intercalated duct are flat and dark; in section **B** the granules are distinct, the cells of the intercalated duct are cubical and clear.

have been found in the mucosa. (The epithelial cells become lower in the smaller ducts, and are cuboidal or flattened parallel with the long axis in the intercalated ducts.) There are no secretory ducts in the pancreas. The long intercalated ducts terminate in the alveoli (or acini) in a peculiar manner. (As seen in Fig. 265, the cells of the duct seem prolonged into the center of the alveolus, where they are known as centro-acinal cells.) In development the duct is not invaginated into the alveolus, but the latter develops so as to consist of two layers, only the outer of which produces the pancreatic secretion. Sometimes the inner cells are lacking. The lumen of the intercalated ducts and alveoli is very small and in many parts of a section it cannot be seen. Intercellular secretory capillaries extend from it between the centro-acinal cells to the secreting cells, as seen in Fig. 266. They may be prolonged between the latter, but they do not reach the basement membrane.

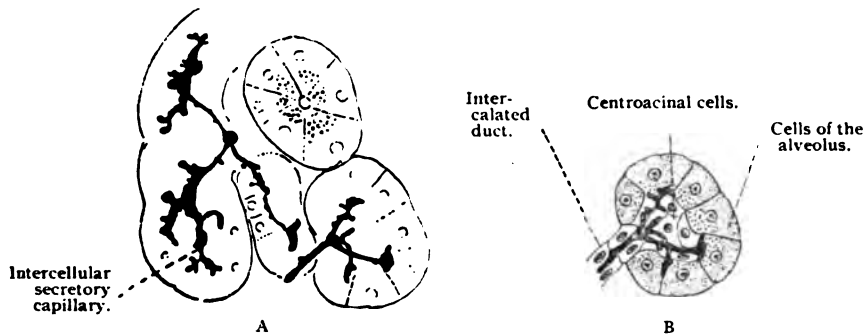

FIG. 266.—A, FROM A SECTION OF THE PANCREAS OF ADULT MAN $\times 320$; B, AN INTERPRETATION OF THE RIGHT LOWER PORTION OF A.

The secreting or *pancreatic cells* are mostly arranged in alveoli but in part they form tubules. Toward the lumen their protoplasm contains a zone of coarse granules of *zymogen*, which accumulate while the cell is inactive and are eliminated during secretion. Apparently they are transformed into fluid as they are discharged, for they are not found free in the intestine. In fresh specimens the granules are refractive and easily seen, but in preserved tissue they are readily destroyed so that the granular zone appears reticular. The granules are soluble in water, and are darkened by osmic acid. The basal protoplasm of the pancreatic cells is vertically striated. It contains the round nucleus with coarse masses of chromatin. Within the pancreatic cells there have been found 'paranuclei' of unknown nature, thought to be functionally important. After the discharge of secretion the cells become smaller and their boundaries more distinct. The pancreatic cells rest upon basement membranes containing 'basket cells.'

The blood and lymphatic vessels and the nerves resemble those of the salivary glands. The capillaries have notably wide meshes so that considerable portions of the alveoli are not in contact with them. The nerves end around the blood vessels, ducts and pancreatic cells. They are chiefly nonmedullated sympathetic fibers from the coeliac plexus, associated with scattered nerve cells within the pancreas. Lamellar corpuscles may be found in the connective tissue.

DEVELOPMENT OF THE RESPIRATORY TRACT.

The respiratory system, consisting of the larynx, trachea, bronchi, and lungs, arises as a gland-like subdivision of the entodermal tract. Beginning opposite the third or fourth branchial arch, two longitudinal

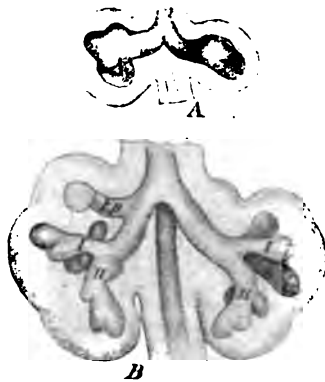

FIG. 267.—RECONSTRUCTIONS OF THE LUNGS OF YOUNG EMBRYOS, SEEN FROM THE VENTRAL SURFACE.

A, A younger stage than B; ep, apical bronchus; I, II, primary bronchi. (His.)

grooves develop, one on either side of the embryonic 'pharynx.' They deepen posteriorly and unite, thus separating the ventral *trachea* from the dorsal oesophagus. The trachea and oesophagus open anteriorly into the pharynx of the adult. (The anterior end of the trachea, with the epiglottis, thyreoid, cricoid and other cartilages which develop in the connective tissue around it, constitutes the larynx.) Posteriorly the trachea bifurcates, as seen in the front view of the embryo, Fig. 267, A, and these primary subdivisions or *bronchi*, further subdivide as shown in B. In side view the right lung of an older embryo is shown in Fig. 268; the left lung has been cut away. (The entodermal outpocket-

ings are seen to lie in abundant connective tissue which is invaded by blood vessels from three sources,—the pulmonary arches, the left atrium and the thoracic aorta.) Some branches which grow from the azygos veins are not shown.

The *pulmonary arches* are two arteries, one on either side, extending from the ventral to the dorsal aorta. Approximately midway in its course each sends a branch to the lung of the corresponding side. The part of the arch between this branch and the dorsal aorta is early obliterated on the right side, but on the left it persists until birth as the *ductus arteriosus* (Fig. 268, d.a.). After birth it is reduced to a fibrous cord which sometimes retains a minute lumen. The spiral division of the ventral aorta into the proximal parts of the permanent aorta and pulmonary artery, has been referred to

in connection with the heart. The *pulmonary artery* of the adult leaves the heart as a subdivision of the ventral aorta; it divides into right and left *rami*, apparently simple vessels, but in reality each of them consists of the proximal part of a pulmonary arch together with a branch of that arch. In Fig. 268, there is no indication that the left ramus, *l.r.* includes a part of the left pulmonary arch.

The *pulmonary veins* grow out from the left atrium as a single vein with four main branches. By expansion of the atrium the proximal part of the vein is incorporated in its wall and the four branches, two from each lung, then open separately. The capillary subdivisions of the veins anastomose with those of the pulmonary artery to form the principal blood supply of the lungs.

The small *bronchial arteries* which supply the connective tissue of the lungs are branches of the thoracic aorta, one or two on each side. Their capillaries join those of the *bronchial veins* derived from the azygos veins. In part they connect with the pulmonary veins. Since the bronchial arteries convey 'arterial blood' whereas the pulmonary arteries contain 'venous blood,' the former may be compared physiologically with the hepatic artery in the liver.

The *connective tissue* in which the entodermal part of the lungs ramifies, occurs as a pair of lateral swellings of the mediastinum. The *mediastinum* is the connective tissue surrounding the oesophagus and extending between the heart and the dorsal aorta. It is bounded on either side by the mesothelium of the body cavity, and so has the structure of a broad mesentery of the heart. The pair of mediastinal swellings or 'pulmonary wings' project into that portion of the coelom which connects the median pericardial cavity, on either side of the mediastinum, with the peritoneal cavity. These portions of the coelom become cut off, first from the pericardium and later from the peritoneum, thus producing two closed sacs, the *pleural cavities*. Each of these is lined with a continuous layer of mesothelium, which, with the underlying connective tissue, con-

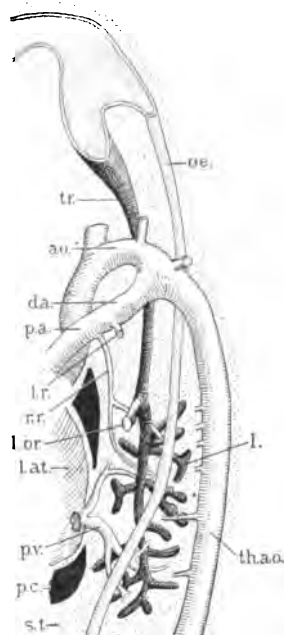

FIG. 268.—RECONSTRUCTION OF A PART OF A HUMAN EMBRYO OF 13.8 MM. (Dr. F. W. Thyng.)

ao., Aorta; d. a., ductus arteriosus; l., entodermal part of the lung; l. at., left atrium; l. br., left bronchus; l. r., left ramus of pulmonary artery; p. a.: r. r., its right ramus; oes., oesophagus; p. c., pericardial cavity; p. v., pulmonary vein; s. t., septum transversum; th. ao., thoracic aorta; tr., trachea.

stitutes the *pleura*. The parietal pleura is the part attached to the body wall; the pulmonary pleura covers the lungs; other subdivisions are the mediastinal, pericardial, and diaphragmatic pleurae. The lung is connected with the mediastinum by a short and broad stem of connective tissue, across which the bronchi, vessels and nerves extend. This is the *root* of the lung.

Development of the alveoli. Fig. 269, A, from an embryo of four months, shows a portion of the lung adjacent to the pleura. The terminal subdivisions of the bronchi are lodged in an abundant, vascular connective tissue. They are lined with a simple cuboidal epithelium and are gland-like in form. This appearance is retained until birth when they become distended with air. Then their cuboidal cells are flattened, and many of them are transformed into thin non-nucleated plates (Fig. 269, B). The

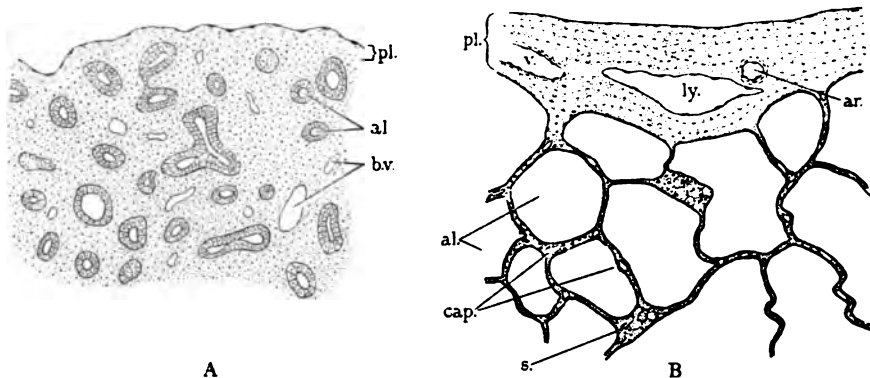

FIG. 269.—SECTIONS OF THE VISCERAL PLEURA, *pl.*, AND ADJACENT ALVEOLI, *al.*, FROM THE LUNG OF A FOUR MONTHS EMBRYO, A, AND FROM AN ADULT, B.

ar., Artery; *b. v.*, blood vessel; *cap.*, capillary; *ly.*, lymphatic vessel; *s.*, surface view of alveolar wall; *v.*, vein.

connective tissue between the alveoli is compressed into strands scarcely wider than the diameter of a capillary. In fact the capillaries which they contain are in contact with the respiratory epithelium of both of the adjacent alveoli. A section of the adult lung is essentially a network of these slender partitions, scattered among which are islands of connective tissue containing the bronchi and vessels. There are also connective tissue septa, dividing the lung into *lobules*.

(Summary. The lungs develop as a branched entodermal gland with the trachea and bronchi as its ducts. The terminal alveoli become greatly distended and their cells form flat plates adapted for respiration but not for secretion. The lungs have two sets of blood vessels, both capillary in type,—the pulmonary and the bronchial vessels. The connective tissue forms a peripheral layer which is part of the pleura, and a large mass at the

root of the lung. Within the lung it forms interlobular septa, and the thin interalveolar layers, but it is most conspicuous around the bronchi. In the following sections the structure of the respiratory tract will be considered beginning with the larynx, and proceeding posteriorly.)

LARYNX.

The mucous membrane of the larynx is a continuation of that of the pharynx, and likewise consists of an epithelium and tunica propria. A submucosa connects it with the underlying parts. In most places the epithelium appears to be stratified and columnar, but it is said to be pseudo-stratified, with nuclei at several levels. It is difficult to determine whether or not all of the cells are in contact with the basement membrane. This type of epithelium, which occurs also in the trachea, is ciliated. The stroke of the cilia is toward the pharynx. (A stratified epithelium with squamous, non-ciliated outer cells is found on the vocal folds [true vocal cords], the anterior surface of the arytaenoid cartilages and the laryngeal surface of the epiglottis.) The distribution of the two sorts of epithelium anterior to the vocal folds is subject to individual variation. The squamous epithelium often occurs in islands. The tunica propria consists of numerous elastic fibers and fibrillar connective tissue, which in the lower animals forms a dense membrana propria under the epithelium. It also includes reticular tissue containing a variable number of leucocytes; solitary nodules may be found in the ventricle of the larynx [sinus of Morgagni]. Papillae in the tunica propria are chiefly in the region of the squamous epithelium. At the free border and on the under surface of the vocal folds, the papillae unite to form longitudinal ridges. On the laryngeal surface of the epiglottis there are only isolated papillae, against which rest the short taste buds.

The submucosa contains mixed, branched, tubulo-alveolar glands, measuring from 0.2 to 1.0 mm; they are abundant in the ventricle but are absent from the middle part of the free border of the vocal folds.

The cartilages of the larynx are mostly of the hyaline variety, resembling those of the ribs. To this class belong the thyreoid, cricoid, the greater part of the arytaenoid, and often the small triticeous cartilages. Elastic cartilage is found in the entire epiglottis, the cuneiform and corniculate cartilages, the apex and vocal process of the arytaenoids, and generally the median part of the thyreoid. In women this portion is not involved in the ossification (chiefly endochondral) which begins in the thyreoid and cricoid cartilages between the twentieth and thirtieth years. The triticeous cartilages (nodules in the lateral hyothyreoid ligaments, named from their resemblance to grains of wheat) are sometimes composed of fibro-cartilage.

The blood vessels form two or three networks parallel with the surface, followed by a capillary plexus just beneath the epithelium. The lymphatic vessels similarly form two communicating networks, of which the more superficial consists of smaller vessels and is situated beneath the capillary plexus. The nerves form a deep and a superficial plexus which are associated with microscopic ganglia. Non-medullated fibers end either beneath the epithelium in bulbs and free endings with terminal knobs, or within the epithelium in free ramifications and in taste buds. Below the vocal folds, subepithelial nerve endings and buds are absent, but many intraepithelial fibers occur which encircle individual taste cells. The nerves and vessels of the larynx are numerous, except in the dense elastic tissue of the vocal folds. The ventricular folds [false vocal cords] consist of loose fatty, glandular tissue rich in vessels.

TRACHEA.

The trachea consists of a mucosa, submucosa, and a fibrous outer layer containing the tracheal cartilages. The *outer layer* is continuous with the tissue of the mediastinum. It forms the perichondrium surrounding the succession of hyaline C-shaped cartilages, the free ends of which are toward the oesophagus. In the interval between these ends, there is a layer of transverse smooth muscle fibers, usually accompanied by bundles of outer longitudinal fibers. As in the intestine, elastic fibers are abundant among the muscle cells. The tracheal cartilages may become partly calcified in old age.

The *submucosa* is a layer of loose fatty connective tissue, continuous on its outer side with the perichondrium. It contains the bodies of the branched, mixed *tracheal glands*. On the dorsal or oesophageal wall of the trachea, these glands are larger than elsewhere and extend into or through the muscle layers.

The *mucosa* is separated from the *submucosa* by a distinct dense layer of elastic fibers, chiefly longitudinal. This layer has been compared with the muscularis mucosae of the intestine. Between it and the epithelium there is a thin layer of tissue, containing elastic fibers and having leucocytes in its meshes. A basement membrane is found beneath the epithelium. As in the larynx the epithelium is pseudo-stratified and columnar, with cilia proceeding from distinct basal bodies. It contains goblet cells. On the oesophageal surface there have been found areas of non-ciliated, stratified epithelium, with connective tissue papillae beneath, and squamous cells on its surface.

BRONCHI AND BRONCHIOLES.

The primary bronchi have the same structure as the trachea. In their subdivisions changes occur, the C shaped cartilages being replaced by irregular plates found on all sides of the tube (Fig. 270). These diminish in size and thickness as the branches of the bronchi become smaller, and disappear in those about 1 mm. in diameter. Branched tubulo-alveolar

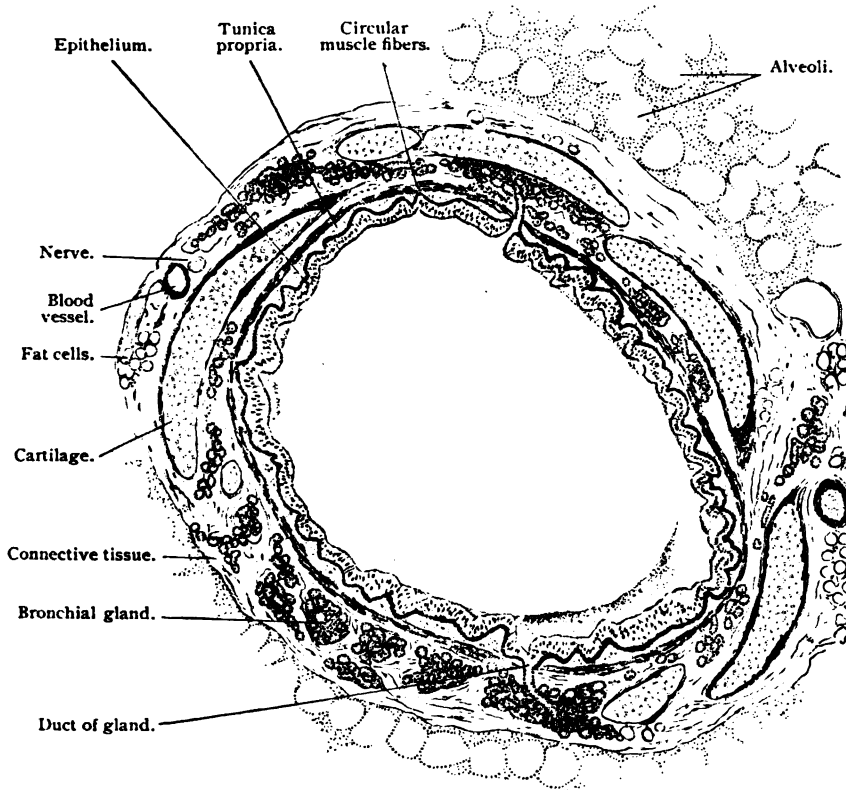

FIG. 270.—CROSS SECTION OF A BRONCHUS 2 MM. IN DIAMETER, FROM A CHILD.

glands occur as far as the cartilages extend. They are situated in a loose connective tissue layer containing many nerves, blood and lymphatic vessels, together with small lymph glands. The bodies of the *bronchial glands* lie outside of a rather loose smooth muscle layer with fibers chiefly circular. The mucosa is thrown into longitudinal folds. It consists of a pseudo-stratified ciliated epithelium in the larger bronchi, changing gradually to a simple epithelium in the small ones. The stroke of the cilia, as in the trachea, is toward the pharynx. The epithelium contains goblet

cells, and rests on a tunica propria which has many elastic fibers and lymphocytes. The latter may accumulate in nodules.

Bronchioles are the small subdivisions of the bronchi, measuring from 0.5 to 1.0 mm. in diameter. They are free from cartilage and glands but have a columnar ciliated epithelium throughout. Obviously the distinction between the smaller bronchi and the bronchioles is arbitrary. The terminal branches of the latter are called *respiratory bronchioles*.

RESPIRATORY BRONCHIOLES, ALVEOLAR DUCTS, ALVEOLAR SACS, ALVEOLI.

An arrangement of the ultimate branches of a bronchiole is shown in the diagram, Fig. 271. The *respiratory bronchioles*, 0.5 mm. or less in diameter, at their beginning contain a simple columnar ciliated epithelium.

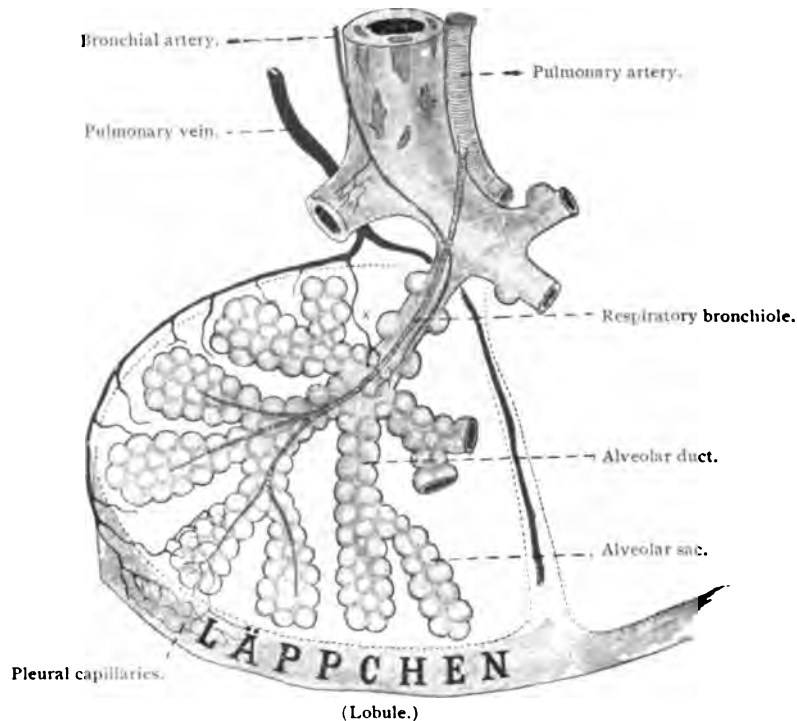

FIG. 271.—DIAGRAM OF A LOBULE OF THE LUNG, SHOWING THE BLOOD VESSELS AND THE TERMINAL BRANCHES OF A BRONCHIOLE.

Further in their course the goblet cells disappear, cilia are lost, the cells become cuboidal, and among them are found thin, non-nucleated plates of different sizes. These plates together with the isolated cuboidal cells remaining among them constitute the *respiratory epithelium*. The tran-

sition from the cuboidal to the respiratory epithelium occurs irregularly, so that a bronchiole may have cuboidal epithelium on one side and respiratory epithelium on the other; or one sort of epithelium may form an island in the midst of the other. Hence the respiratory bronchioles contain a mixed epithelium (Fig. 272, A). The respiratory epithelium steadily gains in extent until the cuboidal epithelium has disappeared.

At irregular intervals along the bronchioles the respiratory epithelium forms hemispherical outpocketings or *alveoli*. The *alveolar ducts*, from 1 to 2 mm. long, differ from the respiratory bronchioles in that they contain only the respiratory epithelium and are thickly beset with alveoli.

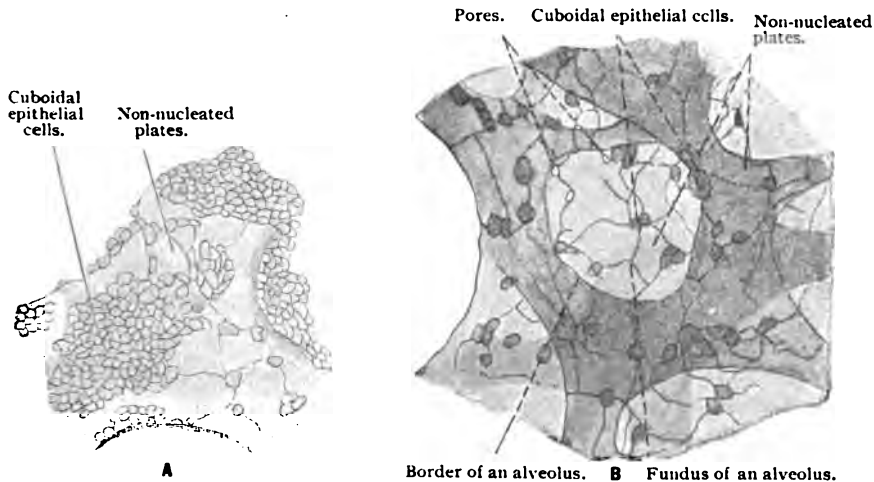

FIG. 272.—FROM SECTIONS OF THE HUMAN LUNG. $\times 240$.
A, Mixed epithelium of a respiratory bronchiole; **B**, an alveolus sketched with change of focus; the border of the alveolus is shaded; it is covered by the same epithelium as that of the (clear) fundus of the alveolus; the nuclei of the cells are invisible. (Silver nitrate preparation.)

The layer of smooth muscle fibers may be traced to the end of the alveolar ducts, where it terminates. Since the muscles do not extend over the alveoli, but merely surround the main shaft of the duct, the layer is greatly interrupted, and some consider that it ends in the course of the duct. The respiratory bronchiole may be continued as a single alveolar duct or may divide into two or more.

The alveolar ducts branch to produce *alveolar sacs* [infundibula] which are cavities in the center of clusters of alveoli. The sacs resemble the ducts as shown in Fig. 271. According to Professor Miller, who has made reconstructions of these structures in the human lung, an atrium or round cavity should be recognized between the alveolar duct and the alveolar sacs. The alveolar duct opens sometimes into five atria from each of

which several alveolar sacs proceed (Fig. 273). If the student in examining this figure questions why the atria are not alveolar ducts, and the alveolar ducts are not respiratory bronchioles, it may be said that these terms are variously employed by different histologists, and that atria are not recognized by German writers. It seems questionable that the final ramifi-



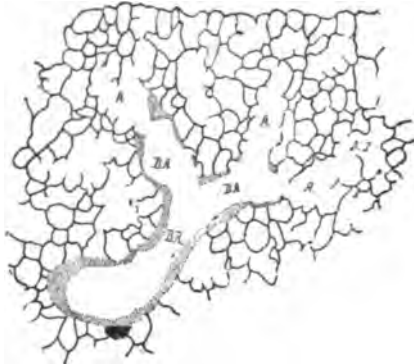

FIG. 273. — CAMERA LUCIDA DRAWING FROM A SECTION OF A CALF'S LUNG. (Miller.)

The stippling indicates smooth muscle and cuboidal epithelium; the lines, respiratory epithelium. B. R., Respiratory bronchiole; D. A., alveolar duct; A., atrium; A. S., alveolar sac.

cations of the lung are so definitely arranged as to justify the cumbersome nomenclature in current use.

Fig. 273 shows, however, exactly what may be expected in any section of the lung, namely (1) *alveoli*; (2) spaces bounded by alveoli (alveolar sacs, atria, alveolar ducts, the last being supposed to have muscle fibers associated with them); (3) small bronchioles with alveoli along their walls, therefore consisting of a mixed epithelium (respiratory bronchioles); and (4) bronchioles with no respiratory epithelium.

The *alveolar walls* have been described as consisting of respiratory epithelium (Fig. 272, B). The non-nucleated plates are presumably derived from the flattened nucleated cells scattered among them, and large plates arise from the fusion of small ones. In amphibia, nuclei in small amounts of protoplasm are found attached to the edges of the plates, and projecting into the connective tissue between the capillaries.

The abundant capillary network of the alveolar walls is shown in Fig. 274; lymphatic vessels are absent. Elastic tissue is highly developed around the alveoli and forms rings encircling their outlets. In inspiration an alveolus may expand to three times the diameter to which it returns during expiration (0.1 to 0.3 mm.).

Pores have been described, leading from one alveolus to another (Fig. 272, B).

The *pleura* is essentially similar to the peritoneum, consisting of a connective tissue layer covered with a flat epithelium (mesothelium). Per-

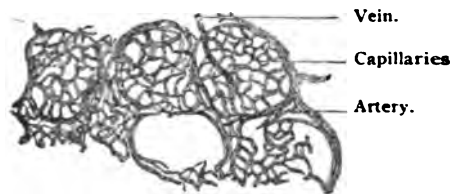

FIG. 274. — FROM A SECTION OF THE LUNG OF A CHILD, INJECTED THROUGH THE PULMONARY ARTERY. $\times 50$.

Of the five alveoli drawn the three upper ones are fully injected.

manent apertures (stomata) in the epithelium probably do not exist. The connective tissue of the pulmonary pleura contains many elastic fibers; these are less abundant in the parietal pleura. Fat is found, sometimes forming folds (*plicae adiposae*) and the vascular elevations suggestive of synovial villi are called *pleural villi*. These may be sought toward the median wall, beneath the lung. The nerves of the pleura, derived from the phrenic, sympathetic and vagus are said to possess small ganglia. In the parietal pleura typical lamellar corpuscles and some of their varieties (Golgi-Mazzoni corpuscles) have been found. The blood vessels of the pleura are said to include branches both of the pulmonary and the bronchial vessels. Lymphatic vessels are numerous and small lymph glands occur.

Septa extend from the pleura into the lung thus dividing its superficial portion into lobules from 1 to 3 cms. in diameter. They are visible on the surface as polygonal areas bounded by pigmented lines. Since these lobules consist of smaller subdivisions also called lobules, the former are designated as secondary and the latter as primary lobules (*structural units*).

In the connective tissue between the secondary or larger lobules, *lymphatic vessels* make their way to the pleura and thence over the surface of the lung to its root. These lymphatic vessels constitute the superficial system. The deep lymphatic vessels begin along the small bronchioles and the adjoining vessels, and they accompany the arteries, veins, and bronchi to the root of the lung. To some extent the superficial and deep systems communicate. No lymphatic vessels are found beyond the alveolar ducts, within the lobules. Along the larger bronchi and toward the root of the lung lymph glands are numerous.

Black pigment is generally abundant along the course of the lymphatic vessels. It is not melanin but soot, which is absent from the lungs at birth but accumulates with age, especially in certain environments. It penetrates the pulmonary epithelium chiefly in the smallest bronchioles, apparently passing between the cells. Some of it is taken up by phagocytes. Having entered the lymphatic vessels it becomes distributed along their courses.

The *blood vessels* accompany the bronchi. In the primary or ultimate lobules the arteries are central, producing a terminal branch for each atrium or alveolar sac (Fig. 271). The veins arising from the alveolar capillaries pass over the peripheral surface of the structural units as shown in the figure. The distribution of the bronchial vessels has already been noted.

The *nerves* of the lung include a *pulmonary plexus* from the sympa-

thetic system, which, entering at the root, accompanies the bronchi and vessels; to them it is chiefly distributed. Small ganglia are found within it. The vagus also sends important branches to the lung, which mingle with the perivascular and peribronchial nerves. They contain both medullated and non-medullated fibers.

URINARY ORGANS.

WOLFFIAN BODY.

The *Wolffian body* or *mesonephros* is the "kidney" of adult amphibia and of certain fishes. It is one of the largest organs found in the human embryo of the second month, but subsequently its renal functions are performed by another structure of later development,—the *kidney* (*metanephros*). As the Wolffian body degenerates it becomes transformed in the male into the *ductus deferens* and the *epididymis*, essential portions of the genital tract. Some vestigial remnants may produce pathological growths. In the female the entire organ is vestigial, with pathological possibilities. During its development and regression the Wolffian body is a controlling factor in the arrangement of the large veins of the abdomen.

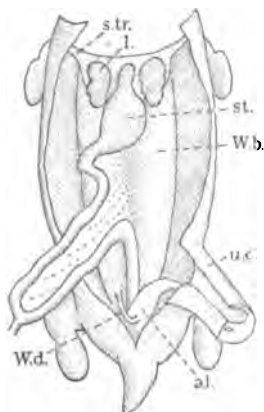

FIG. 275.—DISSECTION OF A HUMAN EMBRYO OF 35 DAYS. (After Coste.)

al., Allantois; l., lung; st., stomach; s. tr., septum transversum; u. c., umbilical cord; W. b., Wolffian body; W. d., Wolffian duct.

In an embryo of 35 days (Fig. 275) the Wolffian bodies are seen as a pair of long, rounded elevations, one on either side of the root of the mesentery. They extend the length of the abdominal cavity and each empties through its *Wolffian duct* into the allantois (described on p. 193).

The excretion of the Wolffian bodies accumulates in the allantois, which in man is a slender but very long tube. In the pig at a certain stage, it is an elongated, thin-walled sac many times the size of the entire embryo; the large amount of fluid which it contains is due to an unusual development of the Wolffian bodies. After the urogenital sinus opens to the exterior, the contents of the allantois may mingle with the amniotic fluid in which the embryo is immersed.

Development of the Wolffian body. In a previous section (p. 22) the development of the mesoderm has been described to that stage when it presents a series of segments (protovertebræ), connected by stalks (*nephrotomes*) with the layers which line the body cavity. From several

of the anterior nephrotomes there arise rounded elevations which grow posteriorly and unite with one another to form a longitudinal cord of cells on either side of the body. This later becomes hollow and is known as the *Wolffian duct*. In a rabbit embryo it is shown in Fig. 276, A. As the Wolffian duct extends posteriorly it lies so close to the ectoderm that the latter has been said to participate in its formation. Finally it reaches and fuses with the entodermal allantois. The posterior nephrotomes are not thought to contribute to the formation of the duct. As seen in Fig. 276, B, they become separated both from the segments (*my*) and the coelomic

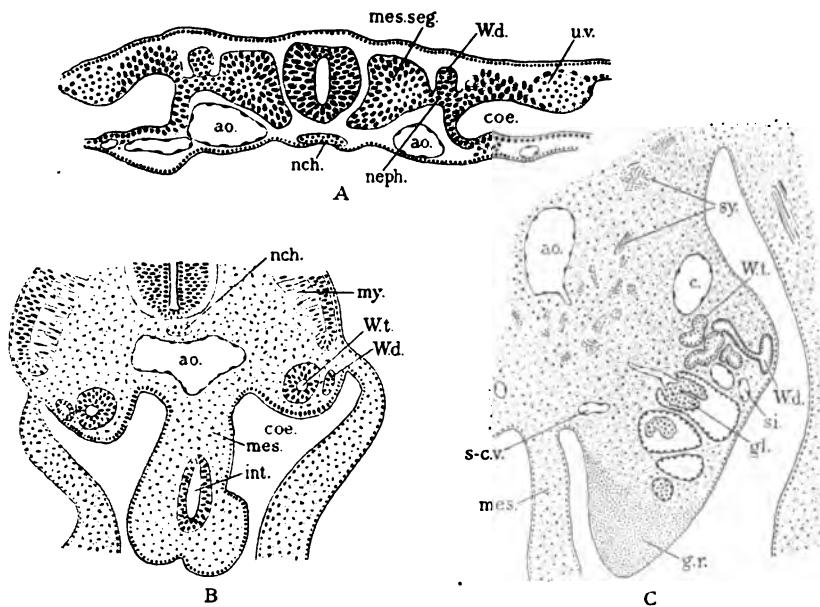

FIG. 276.—A, TRANSVERSE SECTION OF A RABBIT EMBRYO OF NINE DAYS; B, HUMAN EMBRYO, 4 MM.; C, HUMAN EMBRYO, 10 MM.

ao., Aorta; c., posterior cardinal vein; coe., coelom; gl., glomerulus; g. r., genital ridge; int., intestine; mes., mesentery; mes. seg., mesodermic segment; my., myotome; nch., notochord; neph., nephrotome; s-c. v., subcardinal vein; sl., sinusoid; sy., sympathetic nerves; u. v., umbilical vein; W. d., Wolffian duct; W. t., Wolffian tubule.

epithelium. The nephrotomes form vesicles (*W.t.*) which become tubular and coiled; each acquires connection with the Wolffian duct (Fig. 276, C). By branching or fission the tubules become more numerous than the corresponding segments.

The aorta sends a succession of branches to the ventro-median border of the Wolffian body. There they terminate in round knots of capillaries known as *glomeruli* (Fig. 276, C). A glomerulus is at first lodged in a cup shaped depression on one side of a Wolffian tubule, at its blind end. The tubule then grows around the glomerulus so that the latter appears

invaginated into its globular distal extremity (Fig. 277). The tubule is said to form the *capsule* of the glomerulus, consisting of an outer and an inner layer between which is an extension of the lumen of the tubule. The layers are continuous with one another at the stalk of the glomerulus. There the efferent vessel may be found near the afferent artery as in the figure, or, as has been described in the pig, several radiating efferent vessels may leave the capsule at different points. Whether these all emerge through one crescentic aperture in the capsule, or whether, by coalescence of its edges between the vessels, they leave through separate openings, has not been determined. The stalk and its tubule may both be on one side of the capsule, and not at its opposite poles as in the figure. From the blood

circulating through the glomerulus, fluid "filters" into the tubule, forming the greater part of the urine.

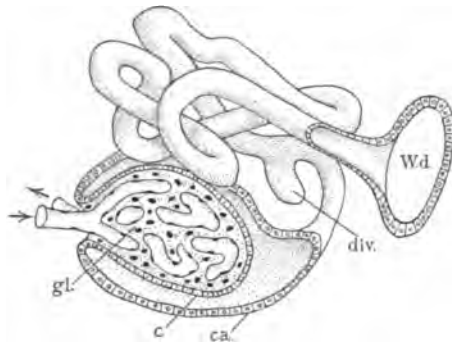

FIG. 277.—RECONSTRUCTION OF A WOLFFIAN TUBULE FROM A HUMAN EMBRYO OF 10.2 MM. (Except the glomerulus, after Kollman.)

c., inner layer, and c. a., outer layer of the capsule of the glomerulus; div., diverticulum; gl., glomerulus; W. d., Wolffian duct.

The tubules, starting from the ventro-medial glomeruli, follow a convoluted course to the Wolffian duct. In the pig two tubules have been found to unite before entering the duct, and near the glomeruli they may fork so as to connect with two capsules. A blind diverticulum is shown in Fig. 277. The tubules are lined throughout with simple epithelium. It is flat in the

capsule where, in the pig, it is said to be thinner in the outer layer; the reverse condition has been figured for the human embryo. The remainder of the tubule may be divided into conducting and secretory portions. The latter, found in the middle part of the tubule, has low columnar epithelium with dark basal protoplasm and a clear vacuolated appearance toward the lumen. These cells are supposed to excrete a portion of the urine. The conducting tubules have a cuboidal epithelium without indications of glandular activity. The secreting and conducting portions of the kidney tubules have been more thoroughly studied than those of the Wolffian tubules.

Veins of the Wolffian body. Early in embryonic life two vessels arise from the vitelline veins close to their entrance into the atrium and grow forward into the head, one on either side. These are the *anterior cardinal veins*, and from each of them a *posterior cardinal vein* grows along the

aorta toward and into the tail. (Veins and arteries in its path contribute to its formation.) *Duct of Cuvier* is the name of the single vessel on each side which conveys the blood from the cardinal veins to the right atrium; the left duct of Cuvier crosses the dorsal surface of the heart in the atrio-ventricular groove. The early arrangement of the cardinal veins is shown in Fig. 278, A. A Wolffian body has developed in the path of each posterior cardinal vein, and has been a factor in causing the vein to form the elongated loop shown in the figure. The dorso-lateral limb of the loop

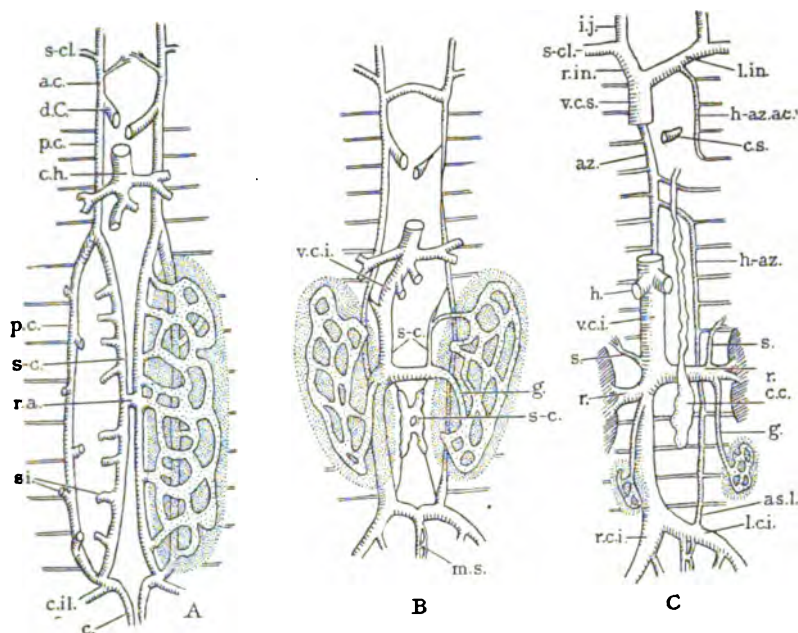

FIG. 278.—THE TRANSFORMATION OF THE POSTERIOR CARDINAL VEINS OF MAN, C REPRESENTING THE ADULT. THE WOLFFIAN BODY IS DOTTED.

a. c., anterior cardinal; as. l., ascending lumbar; az., azygos; c., caudal; c. c., cisterna chyli; c. h., common hepatic; c. il., common iliac; c. s., coronary sinus; d. C., duct of Cuvier; g., spermatic or ovarian; h., hepatic; h-az., hemiazygos; h-az.ac., accessory hem azygos; i. j., internal jugular; l. c. l., left common iliac; l. in., left innominate; m. s., median sacral; p. c., posterior cardinal; r. a., renal anastomosis; r. c. l., right common iliac; r. in., right innominate; s., suprarenal; s-c., subcardinal; s-cl., subclavian; sl., sinusoids; v. c. l., vena cava inferior; v. c. s., vena cava superior.

is the main stem of the posterior cardinal vein; it receives the *intersegmental veins* (lumbar and intercostal). The ventro-medial limb of the loop is the *subcardinal vein* found near the root of the mesentery, as seen in the cross section, Fig. 276, C. Sinusoids extending among the Wolffian tubules connect the cardinal and subcardinal limbs with one another. (They are shown only on the right of Fig. 278, A.) The sinusoids are less numerous in mammals than in selachians and reptiles.

The hepatic veins (Fig. 278, A) are ventral to the subcardinals, which are at the root of the mesentery. When, however, the right lobe of the

liver fuses with the dorsal body wall making the coronary ligament, the right subcardinal connects with the hepatic system, as shown in Fig. 278, B, thus making the inferior vena cava. The vena cava consists of the right subcardinal vein from the liver to an anastomosis between the two subcardinals, known as the renal anastomosis; beyond this point it is continued through Wolffian sinusoids into a portion of the posterior cardinal. The part of the subcardinals distal to the anastomosis is apparently the source of the cisterna chyli, and the associated lymphatic vessels (Fig. 161, p. 138).

With the formation of the vena cava and the regression of the Wolffian body, the network of Wolffian sinusoids becomes separated from the veins which entered it posteriorly, and from those which drained it anteriorly. From the network one large vein is differentiated (derived in part from the posterior cardinal) called the *spermatic* or *ovarian* vein according to sex; the remnants of the sinusoids are tributaries of this vein. The kidneys come to lie opposite the renal anastomosis, from which the renal veins grow out to enter them. The reduction of the posterior cardinal veins to form the azygos system of the adult, and the formation of the superior vena cava from the anterior cardinals are shown in Fig. 278.

The arteries of the Wolffian body are a series of branches of the aorta, each of which supplies one or more glomeruli. They pass between the posterior cardinal and the subcardinal veins as seen in Fig. 276, C. The vessels formed by the union of the capillaries of a glomerulus empty into the Wolffian sinusoids. With the regression of the mesonephros one of these arteries,—the future *spermatic* or *ovarian*—sends branches into the neighboring genital gland (Fig. 276, C, g. r.). There it unites with veins which grow in from the Wolffian sinusoids to make a capillary circulation.

PRONEPHROS.

Anterior to the Wolffian body there occurs, in the lower vertebrates especially, another renal organ known as the *pronephros*. Its development precedes that of the Wolffian body. The pronephric tubules are segmental structures derived from the nephrotomes and characterized by retaining their connection with the coelom and by having their glomerulus (*glomus*) on the side of the tubule instead of at the end. Since the Wolffian duct is considered to be primarily the duct of the pronephros it is often called the pronephric duct; the Wolffian tubules become connected with it secondarily.

In mammals the pronephros is scarcely distinguishable. Its tubules are said to begin with the 4th or 5th segment and to extend to the 9th in sheep or the 11th in rabbits. They are transient structures imperfectly formed. In human embryos of 3 to 5 mm. one or two rudimentary pro-

nephric tubules have been described. In one case a detached portion of the Wolffian duct opposite the 6th, 7th and 8th segments has been thought to be associated with the pronephros.

KIDNEY.

The kidney develops after the Wolffian body has been formed. It arises in two parts, one an outgrowth of the Wolffian duct; and the other, a mass of dense mesenchyma which is said to be derived from the posterior nephrotomes. In this mesenchyma tubules are formed, which have at one end glomeruli similar to those of the Wolffian body, but smaller. The tubules follow a contorted course and acquire their openings into the outgrowth of the Wolffian duct. The kidney is a more complex organ than the Wolffian body, yet it is constructed on a similar plan.

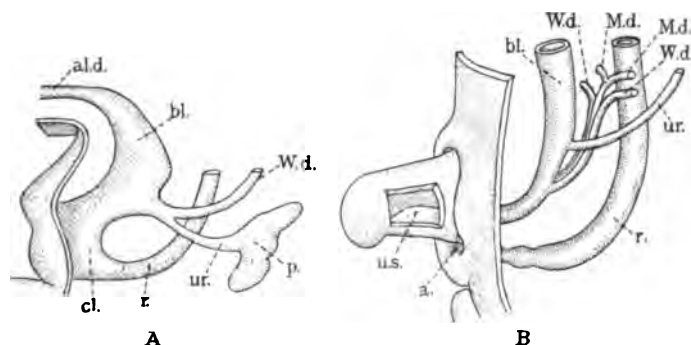

FIG. 279.—THE DEVELOPMENT OF THE RENAL PELVIS AND URETER. (After Keibel.)
A, Human embryo of 11.5 mm. (4½ weeks); **B**, 25 mm. (8½-9 weeks). **a.**, Anus; **al. d.**, allantoic duct; **bl.**, bladder; **cl.**, cloaca; **M. d.**, Müllerian duct; **r.**, rectum; **ur.**, ureter; **u. s.**, urogenital sinus; **W. d.**, Wolffian duct.

Development. An outpocketing of each Wolffian duct near its entrance into the allantois becomes elongated and dilated at its distal end (Fig. 279, A). The tubular part becomes the *ureter* and the lobed terminal expansion is the *renal pelvis*. As the allantois expands to become the *bladder*, a portion of the Wolffian duct is taken up into its wall so that the ureters acquire orifices independent of the Wolffian ducts; the latter are carried toward the median line and the outlet of the bladder, as shown in Fig. 279, B. The figure shows their permanent relation to the ureters.

In later stages the lobes of the renal pelvis become deeper and form the *major* and *minor calyces*. In the adult there are usually two major calyces, one at either end of the pelvis, and from these most of the minor calyces grow out; the others spring directly from the main pelvic cavity. There are about eight in all. From the minor calyces the *collecting tubules*

grow out. Each tubule has an enlarged extremity (Fig. 280) which divides into two branches with a U-shaped crotch, like a tuning-fork. The



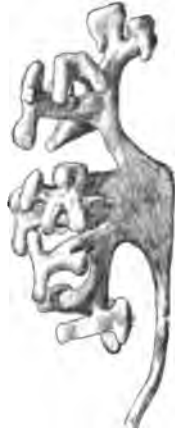

FIG. 280.—RECONSTRUCTION OF THE URETER, RENAL PELVIS, AND ITS BRANCHES IN A 20 MM. HUMAN EMBRYO. (Huber, Amer. Journal of Anat., Suppl. to vol. iv.)

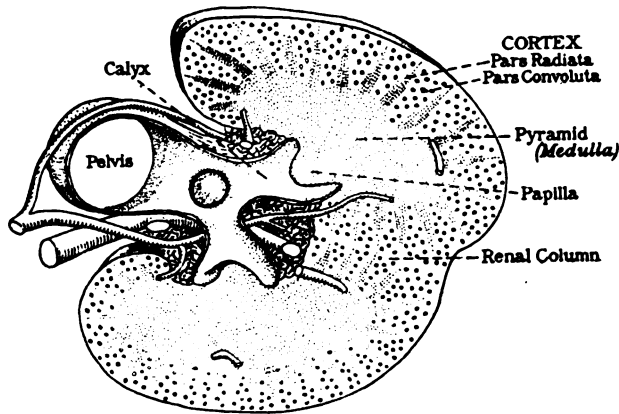

FIG. 281.—CROSS SECTION OF AN ADULT KIDNEY. (With modifications, after Brödel.)

branches subdivide repeatedly in the same manner, so as to make pyramidal masses of straight tubules radiating from the calyces. From 2 to 9 primary pyramids are said to fuse to form a macroscopic *pyramid* of the

adult kidney (Fig. 281). The nipple-like apex of the pyramid projects into the renal calyx forming a *renal papilla*. Each papilla is covered by the pelvic epithelium, which is continuous with that which lines the collecting tubules. The trunks of these tubules near the papilla are called *papillary ducts* and their outlets are named *foramina*. Each papilla has from 15 to 20 foramina. Sometimes two papillae project into one calyx.

The renal pyramids constitute the *medulla* of the kidney.

Except toward their apices they are surrounded by *cortical substance*. The cortex forms the peripheral part of the kidney, and it also dips down between the pyramids almost to the pelvis. In this way the cortex forms

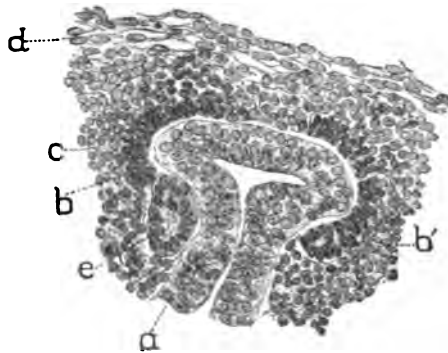

FIG. 282.—FROM A SECTION OF A KIDNEY OF AN 18 MM. HUMAN EMBRYO. X 233. (Huber, Amer. Journal of Anat., Suppl. to vol. iv.)

a., Primary collecting tubule, with dilated extremity; b, b', inner layer, and c., outer layer of dense mesenchyma; d., loose mesenchyma; e., vesicle, the beginning of a renal tubule.

the *renal columns* [of Bertini], one of which is shown in Fig. 281. The outgrowing collecting tubules derived from the pelvis do not stop at the base of the pyramid but continue in tapering cones through the cortex

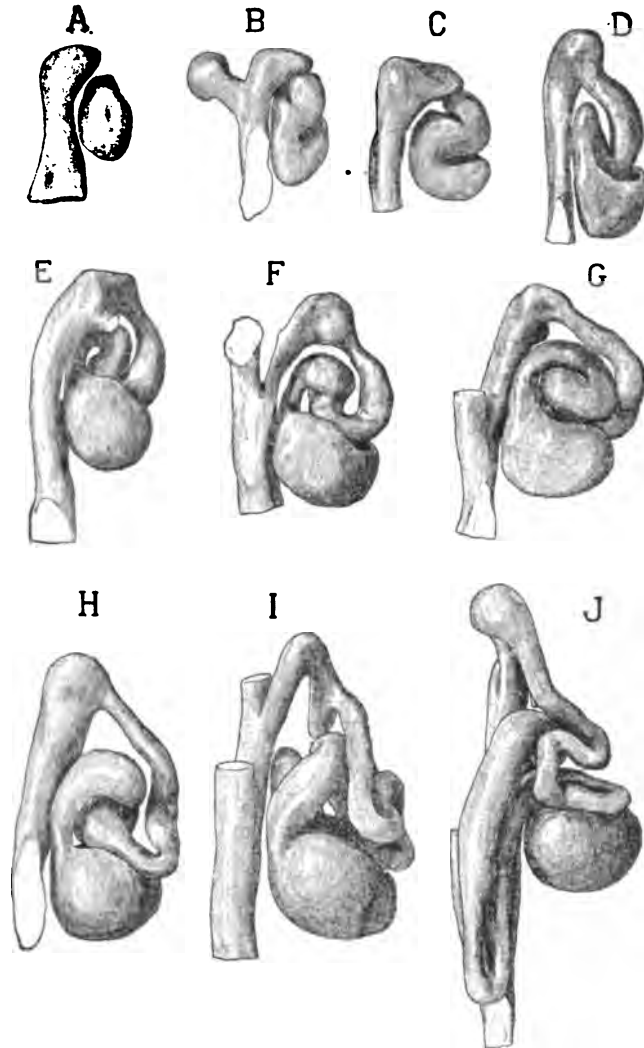

FIG. 283.—A SERIES OF MODELS SHOWING SUCCESSIVE STAGES IN THE DEVELOPMENT OF A URINIFEROUS TUBULE, INCLUDING THE ASSOCIATED PORTION OF THE COLLECTING TUBULE. From a human embryo of the seventh month. $\times 160$. (Huber, Am. Jour. of Anat., Suppl. to vol. iv.)

almost to its surface. They constitute an essential part of its *radiate portion* (*pars radiata*) [medullary rays, pyramids of Ferrein].

Thus far the development of the outgrowth of the Wolffian duct has been considered. The dense mesenchyma which surrounds the pelvis

has the following history. It becomes subdivided into masses enveloping the enlarged tips of the branching collecting tubules. Some of its cells become arranged so as to form vesicles as shown in the section Fig. 282, and in the reconstruction Fig. 283, A. In these the vesicle is independent of the collecting tubule. In B and C it has become elongated making an S-shaped tubule, and has united with the collecting tubule. A glomerulus develops in the lower curve of the S and, as shown in the figures, it gradually becomes enclosed in its capsule—the terminal part of the tubule. The glomeruli begin to form near the surface of the kidney and become buried in the advancing cortex; the oldest glomeruli are nearest the medulla.

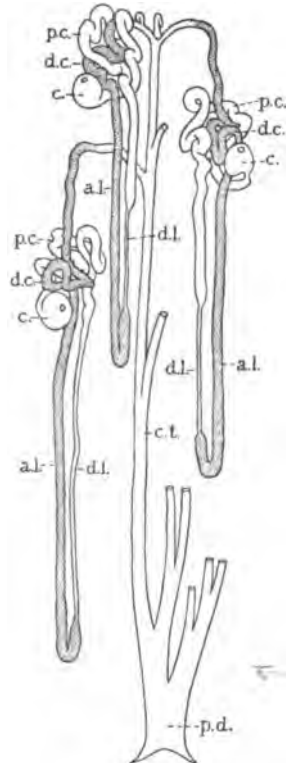

FIG. 284. — DIAGRAM OF THREE URINIFEROUS TUBULES AND THEIR RELATION TO A COLLECTING TUBULE. (Huber.)

- a. l., Ascending limb of Henle's loop; c., capsule; c. t., collecting tubule; d. c., distal convoluted tubule; d. l., descending limb; p. c., proximal convoluted tubule; p. d., papillary duct.

Between the capsule and the collecting tubule, the tubule of mesenchymal origin becomes contorted or convoluted. One of the loops in the midst of the coil elongates downward toward the medulla, lying close beside and parallel with the collecting tubules. This *Henle's loop* (shown only in J of Fig. 283) is lodged in the radiate part of the cortex and extends into the medulla.

Three tubules of the adult, with capsules situated in the outer, middle, and inner part of the cortex respectively, are shown in the diagram Fig. 284. Each capsule connects with a *proximal convoluted tubule* which is continuous with the *descending limb* of Henle's loop, after having extended toward the surface of the kidney in the convolute part of the cortex. The descending limb is essentially a straight tube of small diameter, owing to the flatness of its cells and not to a narrowing of the lumen. The portion of the proximal convoluted tubule which descends in a straight course to join

the descending limb is called the 'end segment' or '*spiral tubule*.' The descending limb generally becomes of large diameter before it turns to become the *ascending limb* of Henle's loop. This returns to the immediate neighborhood of its capsule, where it forms the *distal convoluted tubule* [intercalated tubule]. By means of the 'junctional' or 'arched collecting tubule' the distal convoluted joins the straight *collecting tubule*. The

uriniferous tubule has no branches between the capsule and the collecting tubule, but there are many branches connected with the latter, as shown in the figure. The rounded "tuning fork" crotches have become angular.

The straight tubules, including Henle's loops and the collecting tubules, constitute the medulla and radiate part of the cortex. The remainder of the cortex (*pars convoluta*) [labyrinth] contains the capsules together with proximal and distal convoluted tubules and arched collecting tubules.

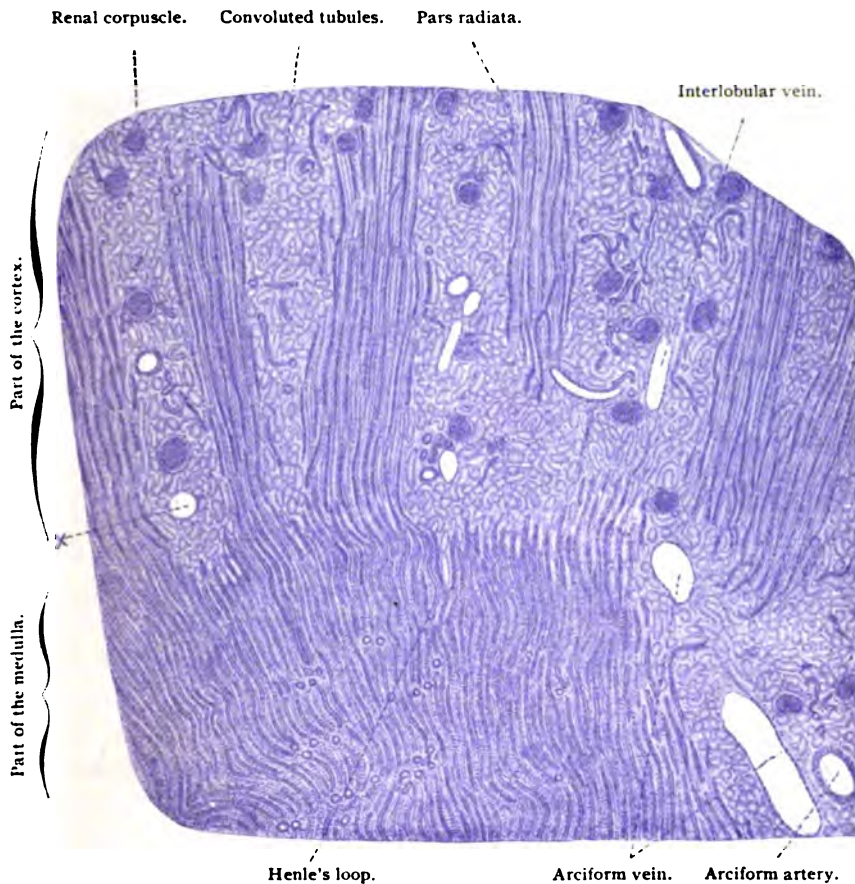

FIG. 285.—PART OF A RADIAL SECTION OF A HUMAN KIDNEY. $\times 25$.

At X a renal corpuscle has dropped out.

Since a radial section of the kidney shows both the cortex and the medulla, it is the kind made for pathological examination. Under low magnification such a section is shown in Fig. 285. The *renal corpuscles* [Malpighian corpuscles] are the glomeruli together with their capsules. With higher magnification the various tubules of the radiate portion may

Radial section of kidney showing cortex and medulla. The renal corpuscles are seen in the cortex. The medulla is composed of the radiate portion and the pyramids. The renal pelvis is seen in the center.

be identified (Fig. 286); they may be studied to better advantage, however, in tangential sections of the kidney, one through the cortex and one through the medulla. In these the tubules appear in cross section. The radiate parts of the cortex are seen as islands of circular sections surrounded by the irregular convoluted tubules and renal corpuscles. The greater part of such an island is shown in Fig. 287.

Finer structure of the renal tubules. (The renal tubules are lined throughout with simple epithelium. In the inner layer of the capsule of the glomerulus, it is a flat syncytial layer blending with the small amount of perivascular connective tissue beneath. The outer layer of the capsule is also flat and is composed of polygonal cells.)

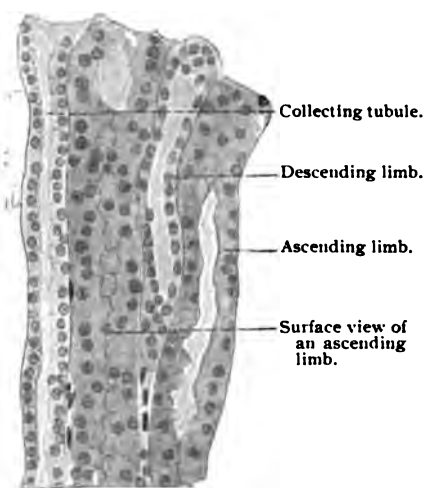

FIG. 286.—TUBULES OF THE PARS RADIATA.
From a radial section of a human kidney. $\times 240$.

(Terminal bars which occur in all other divisions of the renal tubules have not been demonstrated in the capsule.) The flat epithelium of the outer layer of the capsule changes at the 'neck' of the capsule to the low columnar epithelium of the proximal convoluted tubule. Here cell boundaries are indistinct. The nuclei are toward the base of the cells which rest on a structureless basement membrane continuous with that of the capsule. The protoplasm contains granules arranged in vertical rows which toward the base of the cell appear as rods (Fig. 289). In certain animals plaitings in the cell wall have been found to cause a rodded appearance in these

cells. Toward the irregular lumen there is a 'brush border' (Fig. 289) suggestive of short non-motile cilia. It is uncertain whether this is normal or due to disintegration. Clear spaces are sometimes seen in the outer part of the cells. (The lumen is wide and the cells are low after copious urine production; reverse conditions occur when the urine is scanty. It is in the two convoluted portions of the tubules that urea and pigments are believed to be excreted; the fluid part of the urine comes chiefly from the glomeruli.)

The descending limb both in the radiate cortex and in the medulla (Figs. 287 and 288) is a thin walled conducting tube from 9 to 16 μ in diameter. (The proximal convoluted tubule measures from 40 to 60 μ). Cell boundaries are absent. Often in sections the flat nucleus causes

a local thickening of the cell, but this is perhaps a post mortem appearance. The descending limbs may suggest capillaries as seen in the figures.

The ascending limbs, 23–28 μ in diameter, resemble the distal convoluted tubules said to measure from 39 to 44 μ . The cells in the distal convoluted tubule are taller than in Henle's loop and they may have basal

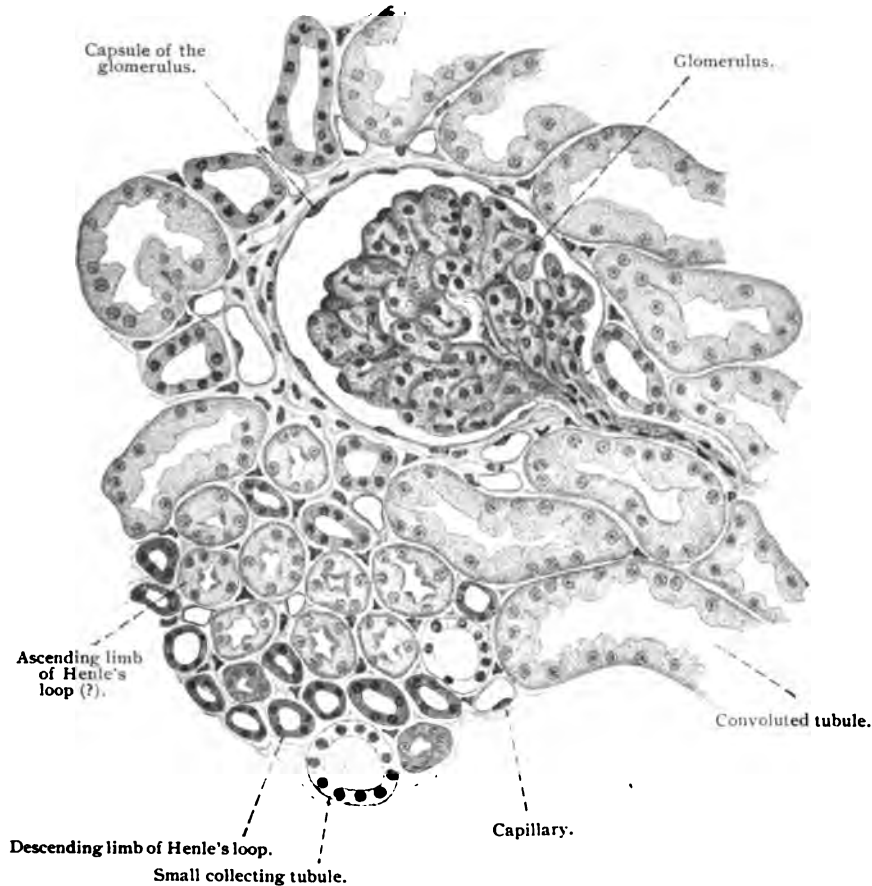

FIG. 287.—FROM A SECTION THROUGH THE CORTEX OF A HUMAN KIDNEY (PARALLEL WITH THE SURFACE).

The pars radiata is seen in the lower left corner. $\times 200$. (Schaper.)

striations. Thus they are much like the proximal convoluted tubules except that their markings are less distinct and their size is smaller.

The collecting tubules are a distinct type, having a round, well defined lumen and distinct cell walls. The round nuclei are arranged with striking regularity. The cells are columnar in the papillary ducts which may be 0.3 mm. in diameter. Although some cells of the collecting tubules appear darker than others, they are thought to form only conducting tubes.

From the preceding account it is evident that some parts of the urinary tubules are easily recognizable and that others are not. The capsules, descending limbs and the collecting tubules have distinctive characters.

FIG. 288.—FROM A TRANSVERSE SECTION THROUGH THE MEDULLA OF A HUMAN KIDNEY. $\times 320$. (Schaper.)

In the medulla, since convoluted tubules are absent, the ascending limbs (including the part of the descending limb which is of large diameter) are likewise easily identified. In the cortex the proximal and distal convoluted tubules wind about one another and cannot be absolutely distinguished except by reconstructions.

In Fig. 287, the tubules labelled *ascending limb* (?), found in the radiate part of the cortex, have also been labelled distal convoluted and end segment of the proximal convoluted; they cannot be distinguished from these in a single section, but their position in the radiate portion is in favor of regarding them as ascending limbs.



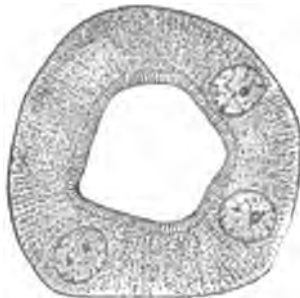

FIG. 289.—CROSS SECTION OF A CONVOLUTED TUBULE FROM A RABBIT. (Szymonowicz.)

The *connective tissue* about the kidney forms a fatty capsule, *capsula adiposa*, which surrounds the renal pelvis, and its calyces except where they receive the papillae. A dense fibrous capsule, *tunica fibrosa*, is closely applied to the outside of the kidney, from which it may be stripped off. It contains elastic fibers which increase in abundance with age, and also smooth muscle fibers. Within the kidney each tubule is surrounded by a small amount of connective tissue, in part reticular. It is more abundant

around the vessels, in the papillae, and about the renal corpuscles than elsewhere. The normal amount should be carefully studied since an increase in this "interstitial tissue" is indicative of disease.

Lobes and lobules. In embryonic life the kidney is divided into *lobes*, bounded by the renal columns and indicated by grooves upon the outer surface (Fig. 290). The grooves become obliterated during the first year. (In the ox similar grooves are permanent; in most mammals they never exist, as the kidney has but one lobe, papilla and pyramid.) The *lobules* or *structural units* of the kidney are the areas centering around each radiate division of the cortex, by which they are drained. They are not bounded by connective tissue septa.

Blood vessels. The kidney has a capillary circulation. The renal artery, from the aorta, passes to the *hilus* or notch on the medial border of the kidney. It divides into several branches most of which pass over the ventral surface of the pelvis into the fat around the calyces (Fig. 281). (As *interlobar arteries* they pass to the boundary layer between the cortex and medulla where they are designated arciform arteries (Fig. 291).) These send *interlobular arteries* through the convolute part of the cortex and their terminal branches enter the fibrous capsule. It will be noted that the kidney is exceptional in having its arteries at the periphery of its lobules. From the interlobular arteries small stems pass to the *glomeruli*, each of which receives a single twig (Fig. 292). This is resolved into a knot of capillary loops, the endothelium of which seems to blend with the surrounding syncytium and possibly with the inner layer of the capsule. The glomerulus often appears lobed, due to the arrangement of its vascular loops. The capillaries unite to form a single efferent vessel which divides into small branches on leaving the capsule. These spread among the convoluted and straight tubules of the cortex and some continue into the medulla. The latter is supplied by other straight branches (*arteriolae rectae*) from the interlobular, efferent and arciform arteries as shown in Fig. 291. The veins of the medulla begin around the papillae and as *venulae rectae* empty into the arciform veins. The cortical veins are the *interlobular* vessels which are beside the corresponding arteries. They arise from converging veins in the renal capsule which on surface view form a stellate figure (*venae stellatae*). The interlobular veins drain the capillaries of the cortex, but have no direct relation with the glomeruli. *Interlobar veins* follow the arteries, passing out from the hilus of the kidney over the ventral surface of the renal pelvis.

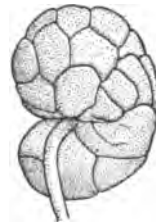

FIG. 290.—KIDNEY OF A CHILD AT BIRTH (After Hertwig).

Lymphatic vessels are said to occur within the cortex and to follow the blood vessels out at the hilus. The cortical lymphatics also pass through

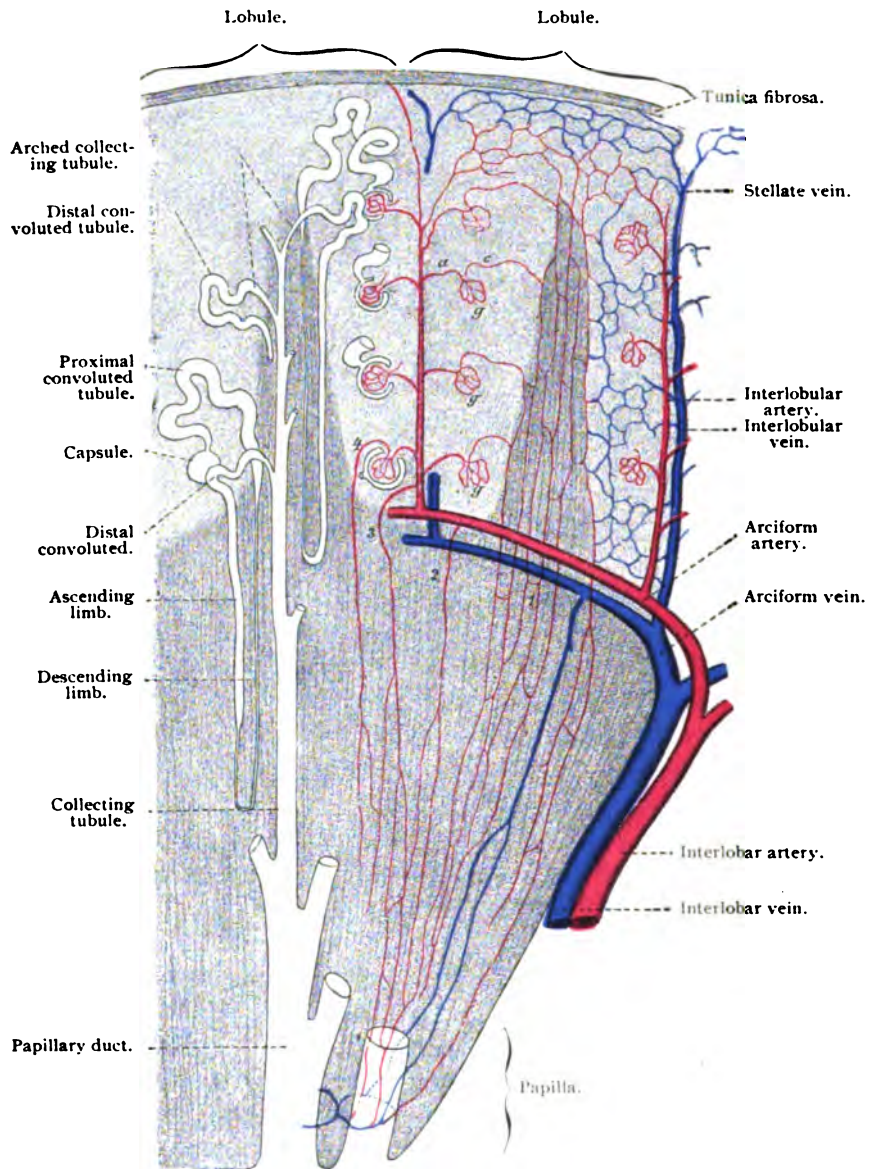

FIG. 291.—DIAGRAM OF THE COURSE OF THE RENAL BLOOD VESSELS.

the tunica fibrosa to connect with a network in the adipose capsule. They proceed to neighboring lymph glands.

The nerves are medullated and non-medullated. There is a sympathetic plexus at the hilus associated with small ganglia, and from it

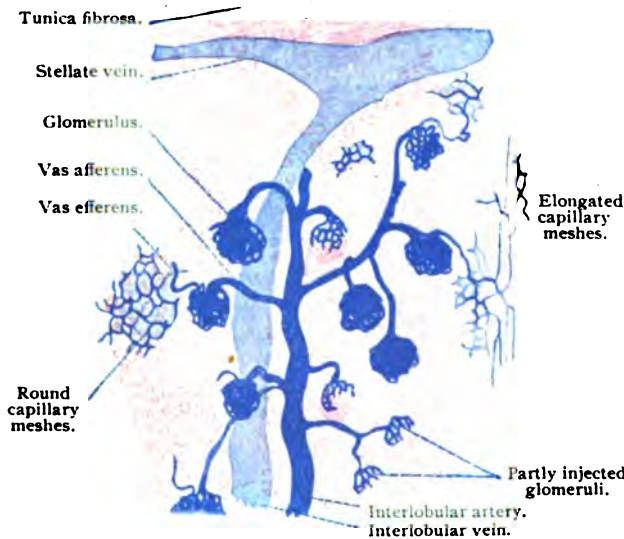

FIG. 292.—FROM A SECTION OF THE INJECTED CORTEX OF AN ADULT HUMAN KIDNEY. X 30.

interlacing nerves extend into the kidney around the vessels (Fig. 293). Fine branches supply the epithelial cells, especially those of the convoluted

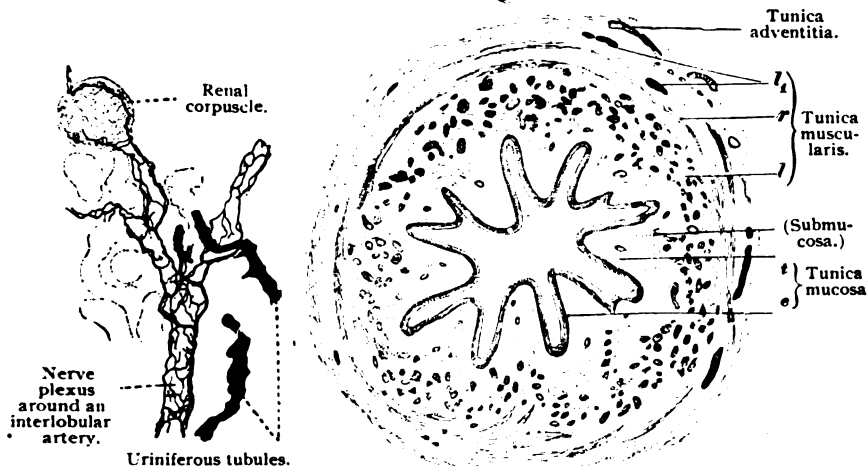

FIG. 293.—FROM THE KIDNEY OF A MOUSE. GOLGI PREPARATION. X 180.

FIG. 294.—TRANSVERSE SECTION OF THE LOWER HALF OF A HUMAN URETER. X 15.

e., Epithelium; t., tunica propria; l, inner longitudinal muscle bundles; r, circular layer of muscle bundles; l., outer longitudinal muscle bundles.

tubules. They form plexuses beneath and above the basement membrane and have free intercellular endings.

RENAL PELVIS AND URETER.

The renal pelvis and ureter both consist of a mucosa (and submucosa), muscularis and adventitia (Fig. 294). The mucosa includes the epithelium and tunica propria, the latter blending with the submucosa. In sections



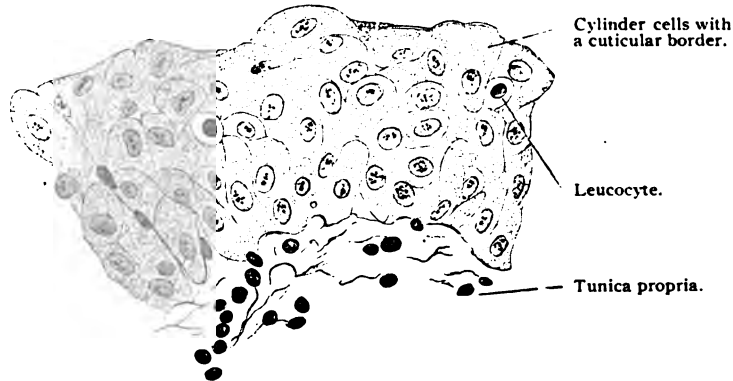

FIG. 295.—VERTICAL SECTION OF THE MUCOUS MEMBRANE OF A HUMAN BLADDER. $\times 560$.

the epithelium resembles that of the moderately contracted bladder (Fig. 295), and its cells when found detached in urine are not distinguishable from bladder cells. The epithelium is stratified but consists of few layers. The basal cells are rounded, those of the middle layer are club shaped or conical with rounded ends, and the outer cells are columnar, cuboidal,



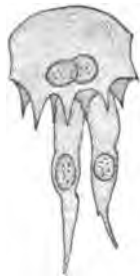

FIG. 296.—A SUPERFICIAL EPITHELIAL CELL AND TWO CLUB-SHAPED CELLS FROM A CONTRACTED BLADDER. (Koelliker.)

or somewhat flattened. Their lower surface may be indented by the rounded ends of several underlying cells, as is particularly the case in the contracted bladder (Fig. 296). Two nuclei are often found in a superficial cell and in some animals they are known to arise by amitosis. Leucocytes frequently enter the epithelium. In some animals mucous glands have been found extending into the tunica propria, and there are gland-like pockets in man. Some of these have no lumen and it is said that none are true glands. Capillary blood vessels, which are abundant in the mucosa, are found directly beneath the epithelium and present the deceptive appearance of becoming intra-

epithelial. The tunica propria consists of fine connective or reticular tissue with few elastic fibers. It contains many cellular elements and some leucocytes and passes without a definite boundary into the loose connective tissue of the submucosa.

The tunica muscularis is not compact since there is considerable connective tissue among its smooth muscle bundles. The latter form an inner longitudinal and an outer circular layer. In the lower half of the ureter there is a third, outer longitudinal layer. Around the papillae of the kidney the circular fibers form a "sphincter." The part of the ureter which passes obliquely through the wall of the bladder has only longitudinal fibers ending in the tunica propria of the bladder. By contracting they open the outlet of the ureter. The adventitia consists of loose fibro-elastic connective tissue.

Lymphatics and blood vessels are numerous. There are sympathetic nerves to the muscles, and free sensory endings in the tunica propria and epithelium.

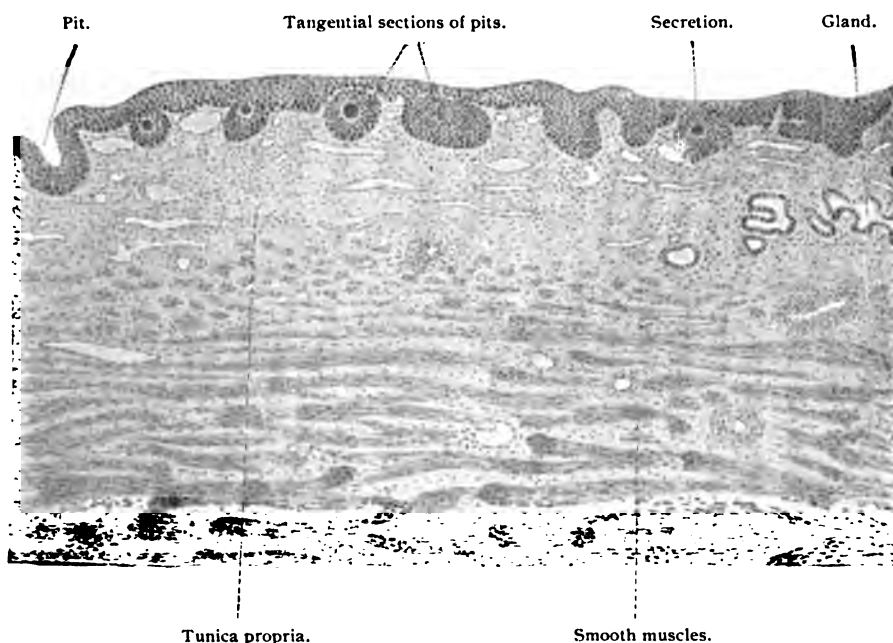

FIG. 297.—SECTION THROUGH THE FUNDUS OF THE URINARY BLADDER OF AN ADULT MAN. $\times 48$.

BLADDER.

The development of the bladder from the proximal end of the allantois has been described on page 193. Since the allantois is a part of the entodermal tract, the epithelium of the bladder is entodermal whereas that of the ureter is mesodermal. There is however no demarcation between the layers in the adult, since both produce the same sort of "transitional epithelium."

The bladder consists of a mucosa, submucosa, muscularis and serosa

The epithelium of the mucosa is two-layered in the distended bladder, the outer cells having terminal bars; in the contracted condition it becomes several-layered and the bars form a net extending into the epithelium. Some of the superficial cells have a cuticular border; they often contain two nuclei and their darkly granular protoplasm has been considered suggestive of secretory activity. Round or oval pockets extend into the tunica propria (Fig. 297). Some have no lumen or are detached from the epithelium, but others are pits containing a colloid substance. The pits are the first stages of gland formation. In the adult, branched tubules lined with cylindrical epithelium may sprout from the bottom of the pits, thus forming true glands. Their occurrence is limited to the fundus (the dorsally bulging lower part of the bladder) and to the neighborhood of the urethral outlet. In the latter position they present transitions to well developed prostatic glands.

The tunica propria sometimes contains solitary nodules. It blends with the submucosa, as in the ureter, and contains lymphatic and blood vessels, the latter extending very close to the epithelium.

The muscularis consists of smooth muscle fibers arranged in three interwoven layers, which are seldom separable in sections. They are an inner longitudinal, middle circular and outer longitudinal layer. The circular fibers are strengthened at the beginning of the urethra to form the "internal sphincter" of the bladder, a muscle not always distinct.

The serosa is a connective tissue layer covered with mesothelium. In the non-peritoneal part of the bladder it is replaced by an adventitia or fibrous layer.

Non-medullated nerves, with scattered groups of ganglion cells, are found outside of and among the muscles. Medullated fibers terminate around the ganglion cells; others pass through the ganglia to intra-epithelial sensory endings.)

URETHRA (IN THE FEMALE).

The male urethra will be described with the genital organs; only its upper portion is homologous with the urethra of the female which is exclusively the outlet of the urinary tract. The epithelium has been variously described as stratified, with outer squamous cells, or as pseudo-stratified, and columnar. It may be of different form in different individuals. The lumen is irregularly crescentic with longitudinal folds, as seen in Fig. 298.) Branched tubular urethral glands are found only in small numbers except near the outlet. Their secretion is mucoid, but is not typical mucus. In the submucosa there are many thin walled veins constituting the corpus spongiosum.) It is comparable with the upper

part of the more highly developed corpus cavernosum urethrae of the male. (Compare with Fig. 322, p. 283). The muscularis consists of inner longitudinal and outer circular smooth muscle fibers, among which the veins extend. Connective tissue with many elastic fibers is abundant in the muscularis. The striated *constrictor urethrae* is outside of the smooth muscle layer, as shown in the figure.

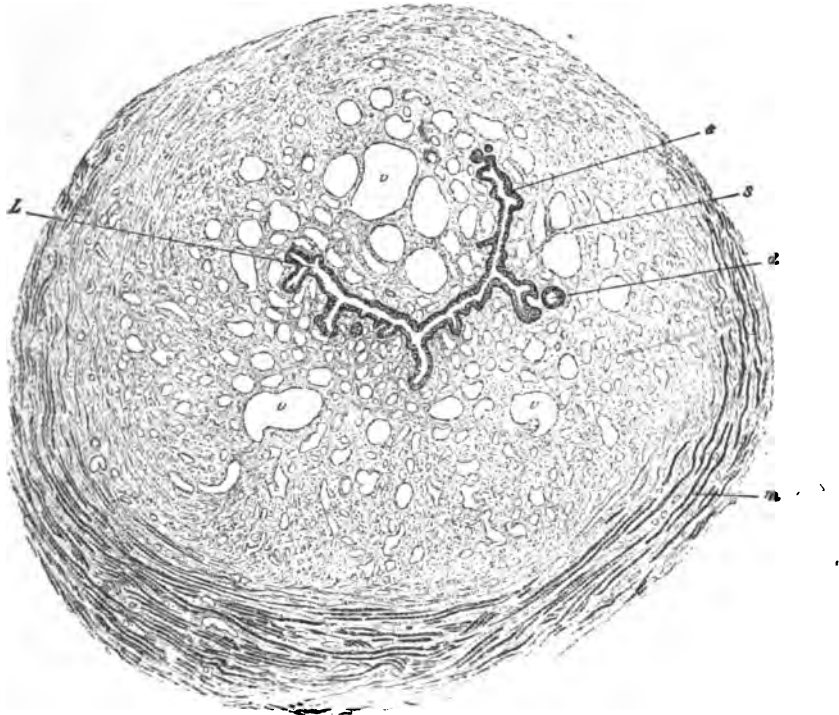

FIG. 298.—CROSS SECTION OF THE FEMALE URETHRA. (Koelliker.)

d., Gland-like diverticulum; e., epithelium; L., lumen of the urethra; m., striated muscle; s., corpus spongiosum, containing venous spaces, v., and smooth muscle.

MALE GENITAL ORGANS.

DEVELOPMENT.

The Wolffian body becomes an important part of the male genital organs and its duct serves to transmit the products of the testis to the urogenital sinus. Another duct, parallel with the Wolffian and close beside it, develops later, and is called the *Müllerian duct*. It arises as an inpocketing of the coelomic epithelium near the anterior end of the Wolffian body. The orifice into the peritoneal cavity becomes surrounded by irregular folds known as *fimbriae*. As the Müllerian duct grows poste-

riorly by the elongation of its blind end, it lies in contact with the Wolffian duct as seen in Fig. 299, but the Wolffian duct is said not to contribute toward its formation. The two Müllerian ducts reach the bladder side by side and acquire openings into it, between those of the Wolffian ducts. Near the bladder the two Müllerian ducts fuse with one another so that their distal part is represented by a single median tube on either side of which is a Wolffian duct (Fig. 279. B, page 249). In the female the united portion becomes the *vagina* and *uterus*, and the separate parts are the *uterine* [Fallopian] *tubes*. In the male the united portion becomes a small blind pocket, the *prostatic utricle*, opening into the prostatic urethra. Each fimbriated extremity persists in the *appendix testis*, and the remain-

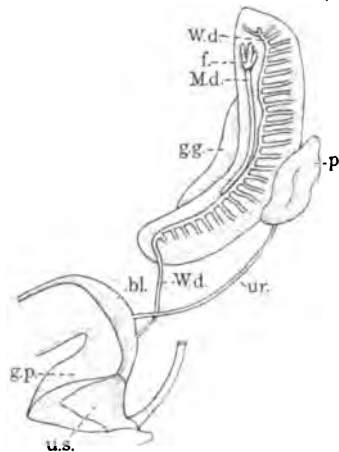

FIG. 299.—FROM A RECONSTRUCTION OF A 13.6 MM. HUMAN EMBRYO. (F. W. Thyng.)

bl., Bladder; f., fimbriae; g. g., genital gland; g. p., genital papilla; M. d., Müllerian duct; p., penes; r., rectum; u. r., ureter; u. s., urogenital sinus; W. d., Wolffian duct.

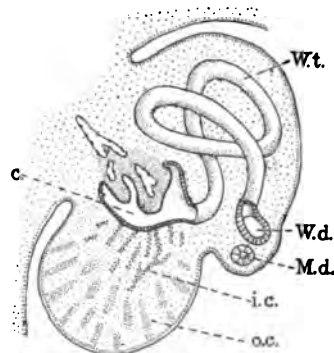

FIG. 300.—DIAGRAM OF THE DEVELOPMENT OF THE TESTIS, BASED UPON FIGURES BY MAC-CALLUM AND B. M. ALLEN.

c., glomerular capsule; i. c., inner or sex cords; M. d., Müllerian duct; o. c., outer or rete cords; W. d., W. t., Wolffian duct and tubule.

ing portion of the ducts, except for occasional fragments, becomes obliterated. Thus only the two extremities of the Müllerian ducts are ordinarily permanent in the male (Fig. 301).

The *genital glands* in either sex begin as a thickening on the ventromedial border of each Wolffian body (Fig. 299). A section of this *genital ridge* is shown in Fig. 276, C, page 245. The ridge is a dense mass of mesoderm covered by the peritoneal mesothelium which here consists of columnar cells. In forming the testis, cords of cells which later become tubules, appear in the dense mesenchyma (Fig. 300). These are considered to be invaginations of the peritoneal layer rather than segregations of mesenchyma. The cords near the surface of the genital ridge become the *convoluted tubules* of the testis (*tubuli contorti*) and their con-

tinuations into the substance of the organ are the *straight tubules* (*tubuli recti*). Both the convoluted and straight tubules (Fig. 301) arise from the cords of cells in the outer part of the genital ridge. The cords in the interior of the ridge are similar and have recently been described as the posterior extensions of the rudimentary peripheral cords formed in the anterior end of the genital ridge. These inner cords produce a net of anastomosing tubes, the *rete testis*, into which the straight tubules empty. The tubes of the rete acquire openings into the glomerular capsules of

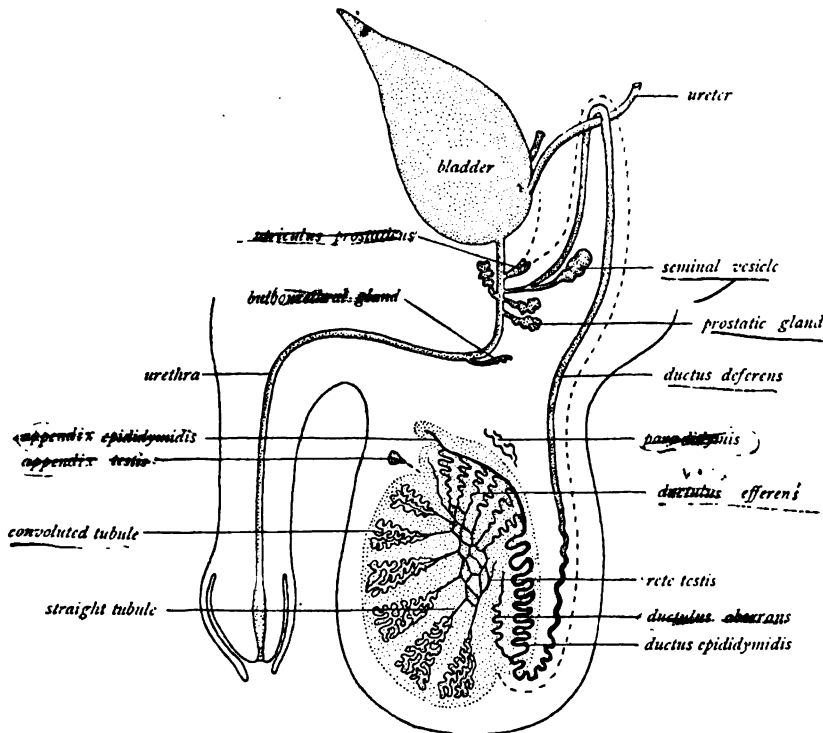

FIG. 301.—DIAGRAM OF THE MALE SEXUAL ORGANS. (Modified from Eberth, after Waldeyer.)
(The course of the Müllerian duct is indicated by dashes.)

the Wolffian body (Fig. 300). The glomeruli atrophy and disappear. The products of the convoluted tubules thus pass in turn through the straight tubules and rete testis into the Wolffian tubules.

Of the Wolffian tubules about fifteen persist as the *ductuli efferentes*. Each of these is a greatly convoluted tube which if straightened measures 8 inches (20 cms.). When coiled it forms a conical mass or *lobule of the epididymis*, with its apex toward the rete, and its base toward the Wolffian duct which it enters (Fig. 301). The Wolffian duct which passes along the dorsal surface of the testis, is also greatly convoluted so that it

measures about 20 feet when straight (6-7 meters). Together with the efferent ducts this coiled mass constitutes the *epididymis*. Along the testis the Wolffian duct is called the *ductus epididymidis* and from the testis toward the urogenital sinus it is named the *ductus deferens*. Near its termination a saccular outgrowth, like a distended gland, develops from each Wolffian duct. It is called the *seminal vesicle*, and that portion of the Wolffian duct between the duct of the vesicle and the urethra is named the *ejaculatory duct*. Thus the Wolffian duct is arbitrarily divided in the adult into three parts, the ductus epididymidis, ductus deferens, and ductus ejaculatorius; an out-pocketing forms the seminal vesicle.

It has been noted that only about fifteen of the Wolffian tubules persist as efferent ducts. Some of the others become detached, producing the *paradidymis*; and some which are partly detached remain as blind tubes extending from the rete or ductus epididymidis,—they are called *ductus aberrantes*. The one of these labelled in Fig. 301 is quite constant and may be from 5 to 30 cms. in length. The *appendix epididymidis* in the figure contains a tube connected with the Wolffian duct. The nature of this appendix is obscure; it has been thought a derivative of the Müllerian duct.

The urethra. At an early stage (Fig. 299) the allantois is arbitrarily divisible into a 'temporary bladder' which extends to the genital ducts, and a urogenital sinus which receives both urinary and sexual outlets and extends to the surface of the body. A portion of the urogenital sinus is ectodermal having formed from a depression in the outer surface; its inner part is entodermal and the boundary between these portions is no longer apparent. At a later stage the 'temporary bladder' forms the permanent bladder together with a limited portion of the urethra. In the female it forms the entire urethra, but in the male only that portion of the prostatic urethra which extends to the genital ducts. The remainder of the male urethra is urogenital sinus. By the anatomists the male urethra is divided into the *prostatic*, *membranous* and *cavernous* [penile] portions.

The penis and scrotum. In Fig. 299 the outer portion of the urogenital sinus is seen to be a cleft-like space in an elevation known as the *genital papilla* (or tubercle). In Fig. 302, A, the papilla has lengthened to form the *penis*; its enlarged distal end is the *glans*. On the lower surface of the penis the urogenital sinus has an elongated opening. Apart from the condition of arrested development called hypospadias, the opening is bridged over, except at its distal end; thus it forms the cavernous part of the urethra. The embryonic penis is covered with a layer of skin described as forming two lateral folds, the *lesser genital folds*. They meet beneath the penis as the urogenital sinus becomes closed, and a *raphe*

(seam) remains to indicate their place of fusion. A reduplication of the lesser folds over the glans forms the *prepuce*. Outside of these folds there are two larger elevations of skin, one on either side of the root of the penis. They extend toward the anus, between which and the penis they fuse in the median line forming a continuation of the raphe already mentioned. These *larger genital folds* thus produce the scrotum.

Descent of the testes. The peritoneal cavity sends a prolongation, the *processus vaginalis*, over the pubic bone into each half of the scrotum. The testis and epididymis at this stage lie behind the peritoneum of the abdominal cavity (Fig. 302, B). A large retroperitoneal column of connective tissue, the *gubernaculum testis*, extends from the posterior end of each testis into the depth of the scrotum. For reasons still obscure, such as unequal growth or the shortening of this cord, the testes pass down in front of the pubic bones, into the scrotum (Fig. 302, C). The Wolffian

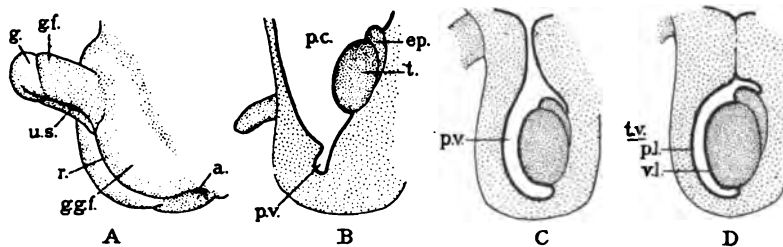

FIG. 302.—A, DIAGRAM OF THE EMBRYONIC EXTERNAL GENITAL ORGANS IN THE MALE; B, C, D, DIAGRAMS OF THE DESCENT OF THE TESTIS. (After Eberth.)

a., Anus; ep., epididymis; g., glans penis; g. f., lesser genital folds; g. g. f., greater genital folds; p. c., peritoneal cavity; p. v., processus vaginalis; r., raphe; t., testis; t. v., tunica vaginalis (p. l., parietal; v. l., visceral layer); u. s., urogenital sinus.

duct is bent over the ureter as shown in Fig. 301. Except on its dorsal border the testis is closely invested by the peritoneum of the processus vaginalis. Later the distal part of the processus becomes separated from the abdominal cavity by the obliteration of its stalk. The part remaining about the testis is the *tunica vaginalis*, having a parietal and a visceral layer as shown in Fig. 302, D. The descent of the testes is completed shortly before birth and the obliteration of the stalk of the processus follows.

TESTIS.

Sustentacular and sexual cells. Among the cells of the cords which develop in the genital ridges there are some which are larger than the rest, and are further characterized by abundant clear protoplasm and large round nuclei. Two of these sexual cells are shown in Fig. 303, from a testis at birth. At this stage the lumen of the convoluted tubules is imper-

factly developed or absent. The sexual cells multiply slowly by ordinary mitosis, until puberty when their increase in number becomes rapid. In a somewhat smaller form with round nuclei containing abundant chromatin, in granules or encrusted at the nuclear membrane, they are called *spermatogonia*. From them the mature sexual cells are derived. The cells which in Fig. 303 constitute the larger part of the tubule are called *sustentacular cells* (Sertoli's cells, vegetative, or follicular cells). They form a syncytium and with the increase in the number of spermatogonia their protoplasm is resolved into a network of strands. Their nuclei are radially compressed into ovoid shapes and lie in columns of protoplasm extending from the periphery of the tubule toward its lumen and moulded by the surrounding cells. Each nucleus has a distinct nucleolus apart from which its chromatic material is very scanty. Usually the nuclei are in the lower half of the branching protoplasmic columns,

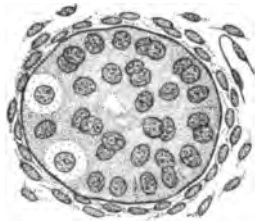

FIG. 303.—CROSS SECTION OF A CONVOLUTED TUBULE OF THE TESTIS AT BIRTH. (Eberth.)

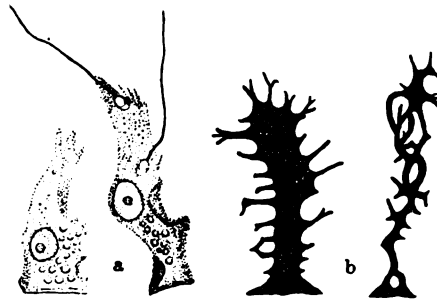

FIG. 304.—SUSTENTACULAR CELLS. a., Isolated (Koelliker); b., Golgi preparations. (Böhm and von Davidoff.)

the polygonal bases of which are in contact with one another beneath the spermatogonia. Within the protoplasm fat droplets occur, together with brown granules; crystalloid bodies in pairs may also be found. The appearance of the sustentacular cells in ordinary sections is shown in Figs. 305 and 309, in which it is evident that they may be recognized by their characteristic nuclei.

There are two views as to the origin of the sexual cells. According to the first they arise from the mesoderm quite like the cells of other organs; the second regards them as a race of undifferentiated cells set apart from the outset of development. In the worm, *Ascaris*, it has been observed that the fertilized ovum divides into two cells, one of which produces only somatic cells (those of the various tissues) and the other divides into a somatic and a sexual cell. In the mitoses which follow, the sexual cell at first continues to give rise to a somatic and a sexual cell, but later its products are wholly sexual. In certain fishes large cells situated in the entoderm and mesoderm before the genital glands have formed, are regarded as sexual cells (germ

cells). Later they are scattered about in the mesothelium of the abdominal cavity and finally they migrate into the genital ridges to become spermatogonia in the male, or the corresponding oogonia in the female. Similar cells have been found in reptiles and in the older mammalian embryos. The early segregation of the sex cells has been cited in favor of the opinion that acquired characters cannot be transmitted; the cells have been considered as quite independent of the body in which they are lodged, which serves as their "trustee." It has not been established, however, that these cells in mammals are earlier or more completely separated from the rest of the body than are those of other organs.

Although in consideration of the variety of cells to which it may give rise the fertilized ovum is classed as the least differentiated of cells, yet the sexual cells which unite to produce it are highly differentiated both in form and function.

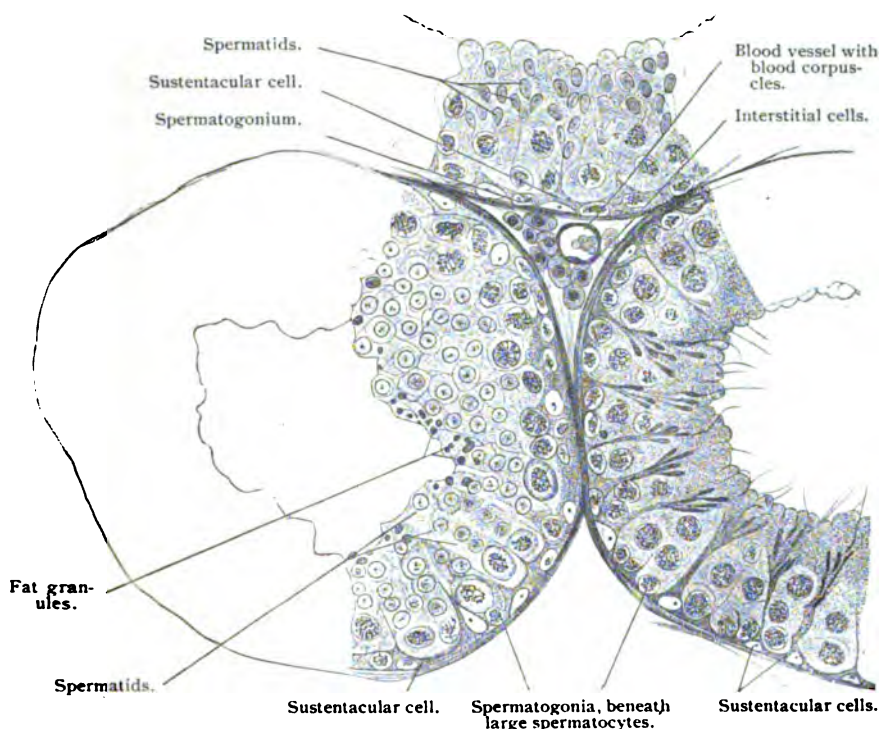

FIG. 305.—CROSS SECTIONS OF SEMINIFEROUS (CONVOLUTED) TUBULES OF A MOUSE. $\times 360$.

Neither of them normally has the power for further mitosis, yet when combined they produce a cell in which this capacity is unsurpassed. The rate of cell division falls as the embryo grows, and is restored only in the sexual cells differentiated for this purpose.

The development of the mature sexual cells in the male, the *spermatozoa*, occurs in the convoluted tubules of the testis, beginning at puberty and continuing throughout life. With advancing age the rate diminishes. Since about 60,000 spermatozoa occur in a cubic millimeter of seminal fluid, it has been estimated that 340 billions are produced in a lifetime.

The process of their formation from spermatogonia is known as spermatogenesis. In place of the name spermatozoon which was applied to seminal filaments when they were considered parasitic organisms, the term *spermium* has been proposed.

Spermatogenesis. The spermatogonia which are found at the periphery of the convoluted tubules, divide by ordinary mitosis for a variable number of times. Some of the resulting cells move toward the lumen and increase considerably in size. The chromatin in the nucleus of each forms a thread which is resolved into one half the usual number of chromosomes. Before this takes place the chromatin may be gathered at one side of the nucleus, a condition named *synapsis*; ordinarily it appears as a convoluted thread or spireme. The reduced number of chromosomes in man is said to be twelve, in favor of which the drawing copied as Fig. 306 has recently been published. The chromosomes are seldom so arranged as to allow a conclusive count. Instead of being of the usual



FIG. 306.—PRIMARY SPERMATOCYTE, HUMAN, SHOWING 12 (?) CHROMOSOMES. (After Duesberg.)

elongated form they are block-like bodies which in certain animals are each clearly groups of four granules or subdivisions. They become ring-shaped before dividing in halves (the ring-shaped arrangement characterizing the *heterotypic* form of mitosis) and each half contains two of the four granules. The cells produced by this division are somewhat smaller and pass toward the lumen. Within their nuclei the chromatin returns to the spireme form, and possibly to a network. The chromatic thread again is resolved into twelve chromosomes, each in some animals consisting of two granules. In the mitosis which follows, these divide into single granules and each of the cells produced receives twelve. They then form a network in a small nucleus, the entire cells being reduced in size. These cells border upon the lumen. The generations of cells which have been described are named as follows. Those which proceed from spermatogonia, and which first present the reduced number of chromosomes are called *primary spermatocytes*. They are large cells in the outer part of the tubule, sometimes with vacuolated protoplasm containing rows of granules. Each of them divides into two *secondary spermatocytes* (praespermatids) which are similar cells, though smaller and nearer the lumen. They also have the reduced number of chromosomes. Every secondary spermatocyte divides into two decidedly smaller *spermatids*, giving them the reduced number of chromosomes. The spermatids without further division are transformed into spermatozoa. Thus each primary spermatocyte produces spermatozoa.

Stages in the transformation of a spermatid into a spermatozoon are shown in the diagram Fig. 307. The twelve (?) chromosomes of the spermatid disappear in a dense chromatic network which becomes an apparently homogeneous mass. This deeply staining nucleus passes to one end of the protoplasm of the spermatid and becomes the essential part of the head of the spermatozoon. In man it is a flattened structure, oval on surface view, and pyriform with its apex forward, when seen on edge (Fig. 308). The head is at the anterior end of the spermatozoon which during its development is directed toward the basal layers of the convoluted tubule. The anterior end of the head is probably covered by a thin layer of protoplasm, known as the *galea capitis*. The archoplasm of the spermatid (known as the *idiozome*) is said to leave the centrosome and to enter the protoplasm of the galea capitis where it forms the *perforatorium*. If

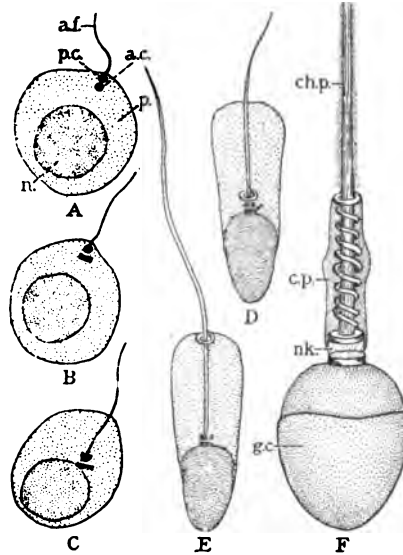

FIG. 307.—DIAGRAMS OF THE DEVELOPMENT OF SPERMATOZOA. (After Meves.)

a. c., anterior centrosome; a. f., axial filament; c. p., connecting piece; ch. p., chief piece; g. c., galea capitis; n., nucleus; nk., neck; p., protoplasm; p. c., posterior centrosome.

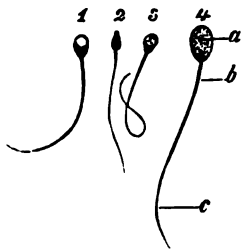

FIG. 308.—SPERMATOZOA: 1, 2, 3, HUMAN; 4, FROM A BULL.

a, Head; b, connecting piece, and c, chief piece of the tail. 1, 3, and 4, Surface views; 2, side view. $\times 360$.

this exists in man it is in the form of a cutting edge following the outline of the front of the head; in other animals the perforatorium may be a slender spiral or barbed projection which enables the spermatozoon to penetrate the ovum.

The protoplasm of the spermatid forms an elongated mass at the posterior end of the nucleus. It contains the centrosome which soon divides in two. Of these the anterior forms a disc which becomes adherent to the nuclear membrane. The posterior centrosome also becomes a disc after giving rise to a motile *axial filament* which grows out from it like a cilium. The disc-like centrosome attached to the anterior end of the filament becomes thin in such a way that its peripheral portion is detached, and as a ring surrounding the filament it passes to the posterior limit of

the protoplasm. The protoplasm between the two parts of the posterior centrosome is reduced to a thin layer in which a spiral filament develops, winding about the axial filament. The axial filament, which consists of fine fibrils in some forms at least, distal to the centrosome ring is surrounded by a thin membrane which terminates or becomes very thin near the extremity of the filament. This membrane which in salamanders forms a conspicuous undulating frill, is thought to be a product of the filament and not an extension of the protoplasm. In man it is inconspicuous. In fact most of the detail which is seen in ordinary sections containing spermatozoa is shown in Fig. 308.

Mature spermatozoa are divided into three parts, the *head*, *neck*, and *tail*. The head ($3-5\ \mu$ long and $2-3\ \mu$ wide) includes the nucleus, galea capitis and perforatorium. The neck consists of the anterior centrosome and the substance, not traversed by the axial filament, between it

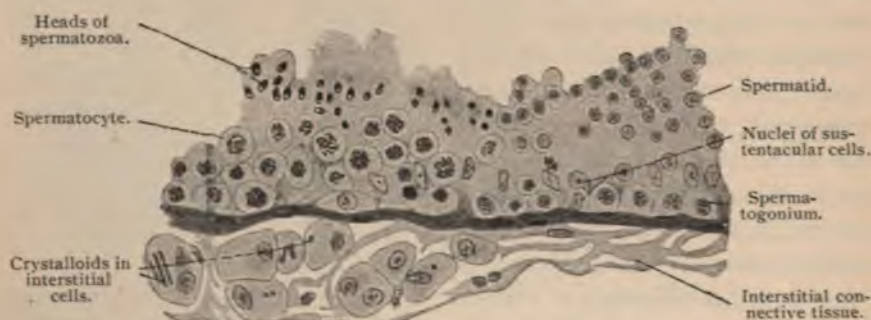

FIG. 309.—FROM A LONGITUDINAL SECTION THROUGH A CONVOLUTED TUBULE OF A HUMAN TESTIS. $\times 360$.

and the posterior centrosome. The neck in man is not constricted as in some forms, yet it is a place where the head may become detached. The tail includes three parts, the *connecting piece*, *chief piece* and *end piece*. The connecting piece ($6\ \mu$ long and scarcely $1\ \mu$ wide) consists of protoplasm, axial and spiral filaments and the two parts of the posterior centrosome. The chief piece ($40-60\ \mu$ long) is axial filament with a surrounding membrane, and the end piece ($10\ \mu$) is a prolongation of the filament. In the convoluted tubules the heads of the spermatozoa are attached to, or buried in the protoplasm of the sustentacular cells which are supposed to nourish them. Their tails project into the lumen. Later they become detached and float in the albuminous fluid secreted in small quantity by the tubules. They pass through the straight tubules and rete to the epididymis, in which they accumulate and where they first become motile. Their motility is greater, however, in the seminal fluid which is a mix-

ture of the products of the epididymis, vesicles, prostate and bulbo-urethral glands. Then by an undulating movement of the tail the head is propelled *against* such a current as is made by a cilia, at a rate of $\frac{1}{8}$ of an inch in a minute. Water inhibits the motion, which is favored by alkaline fluids; it occurs also in those faintly acid. Spermatozoa may retain their activity three days after death and in the female urogenital tract they may live a week or more. In addition to normal spermatozoa,



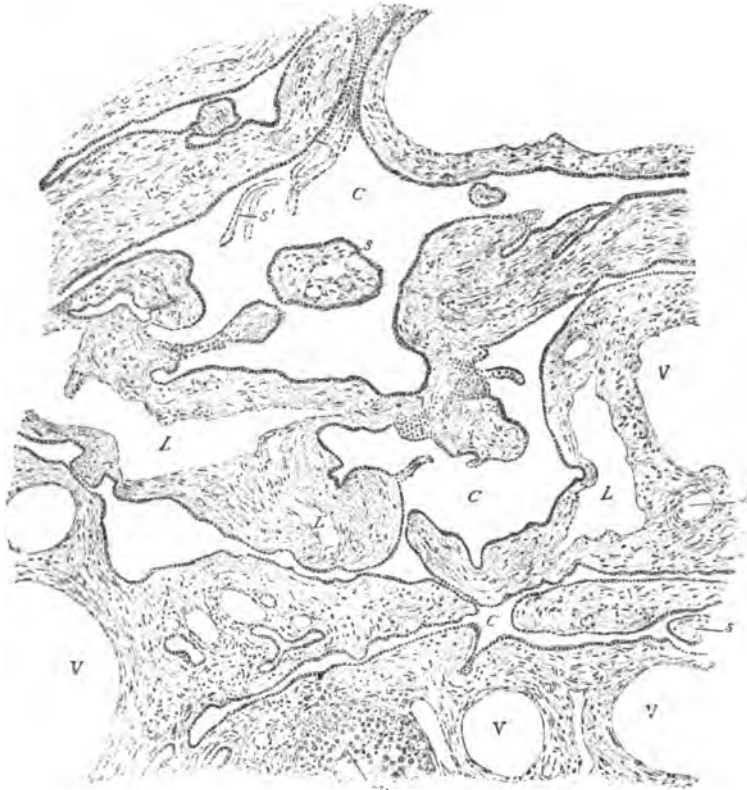

FIG. 310.—SECTION OF THE HUMAN RETE TESTIS. $\times 96$. (Kölliker.)
A, Artery; C, rete tubules; L, lymphatic vessels; s, connective tissue partly surrounded by rete tubules;
Sk, part of a convoluted tubule, to the left of which are sections, probably of straight tubules; V, vein.
(From Bailey's "Histology.")

giant forms and some with two heads or two tails occur, but these are of unknown significance.

The convoluted tubules of the testis consist therefore of a complex stratified ciliated epithelium, the basal cells being spermatogonia and the superficial cells, spermatozoa. The columnar sustentacular cells are scattered through this epithelium. Spermatogenesis occurs in "waves" along these tubules as is seen when they are cut lengthwise (Fig. 309).

The superficial cells show alternating areas of mature and immature spermatozoa. In cross sections all the superficial cells may be of one stage, which differs from that of the adjoining tubule (Fig. 305). Toward the periphery of the testis the convoluted tubules ($140\ \mu$ in diameter) present many loops and they may anastomose forming a network. Blind endings are also observed, and investigators disagree as to the nature of the usual termination. As they pass toward the epididymis they receive branches at acute angles and their windings diminish. Sexual cells disappear, leaving only the sustentacular cells in the form of a simple

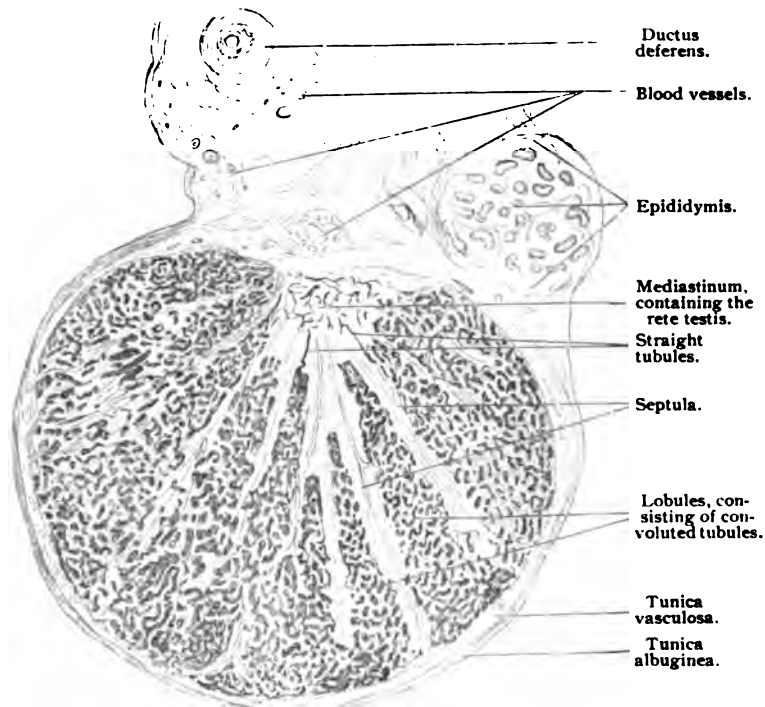

FIG. 311.—CROSS SECTION OF THE TESTIS OF A CHILD AT BIRTH. $\times 10$.

columnar epithelium. This flattens abruptly to form the lining of the straight tubules.

A distinction between the *rete* and *straight tubules* seems superfluous histologically since both are lined with a simple epithelium of low cells. In some places these are very flat, suggesting endothelium; in others they are columnar. The characteristic dilatations of the rete tubules are shown in Fig. 310. They contain spermatozoa and immature sexual cells together with pigment granules and broken down cells.

Connective tissue of the testis. The rete possesses no basement mem-

branes, such as surround the convoluted tubules, but is imbedded in a mass of connective tissue known as the *mediastinum testis* (Fig. 311). From the mediastinum, layers of tissue, the *septula testis*, extend radially toward the periphery of the testis, dividing the convoluted tubules into pyramidal lobules with apices toward the rete. The periphery of the testis is covered with a dense connective tissue layer, the *tunica albuginea*. It contains numerous elastic fibers which increase with age. The visceral layer of the tunica vaginalis rests upon its outer surface. The inner portion of the albuginea is very vascular, forming a distinct layer at birth (the *tunica vasculosa*). Connective tissue extends from the septula among the convoluted tubules. Immediately surrounding them there is a delicate basement membrane followed by a layer of closely interwoven elastic fibers, and flat cells. In the looser connective tissue between the tubules

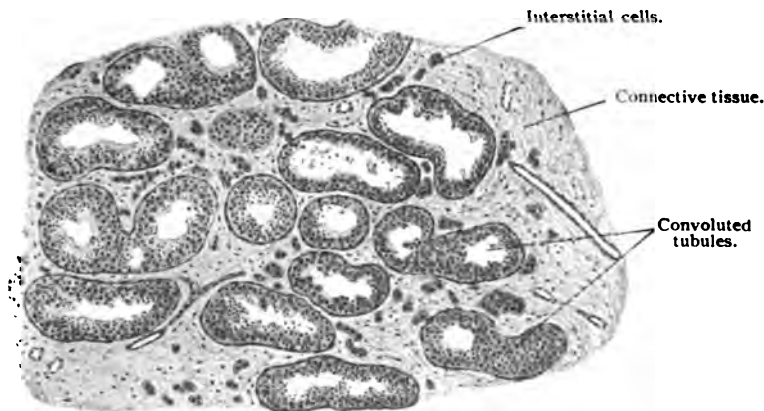

FIG. 312.—FROM A CROSS SECTION OF THE TESTIS OF A MAN TWENTY-TWO YEARS OLD. $\times 50$.

there are clumps of *interstitial cells*, shown in Figs. 312 and 309. They are said to arise from mesenchymal cells of the genital ridge. Sometimes they retain protoplasmic processes, but more often they are rounded or polygonal structures in close contact and without distinct cell boundaries. In their abundant protoplasm there are pigment and other granules, fat droplets, and rod shaped crystalloids. (Rod and spindle shaped crystalloids are also found in the spermatogonia at all ages, and after puberty octahedral forms occur. Rod shaped forms in the sustentacular cells have already been mentioned. The composition and significance of all these are unknown, but they are not considered post mortem formations.)

The interstitial cells, although not intimately related with the vessels, are thought to produce an internal secretion, and there is evidence that upon it the sexual instinct depends. During senile atrophy of the testis

the interstitial cells at first increase; later they are destroyed. At the same time the basement membrane becomes thickened and hyaline, fat droplets accumulate, and the sexual cells disappear, leaving the sustentacular cells.

The vessels and nerves of the testis enter the mediastinum and tunica albuginea, having followed the ductus deferens in the spermatic cord. The convoluted tubules are surrounded by capillary networks derived from branches of an artery to a Wolffian glomerulus, and are drained by capillary branches of the Wolffian sinusoids. The main stems of these vessels are called *internal spermatic*. Lymphatic vessels are numerous in the tunica albuginea and they extend among the tubules. Nerves from the spermatic plexus accompany the blood vessels; the presence of intra-epithelial endings has not been established with certainty.

EPIDIDYMIS.

The efferent ducts which pass from the rete to the duct of the epididymis are lined with an epithelium in which groups of columnar cells alter-

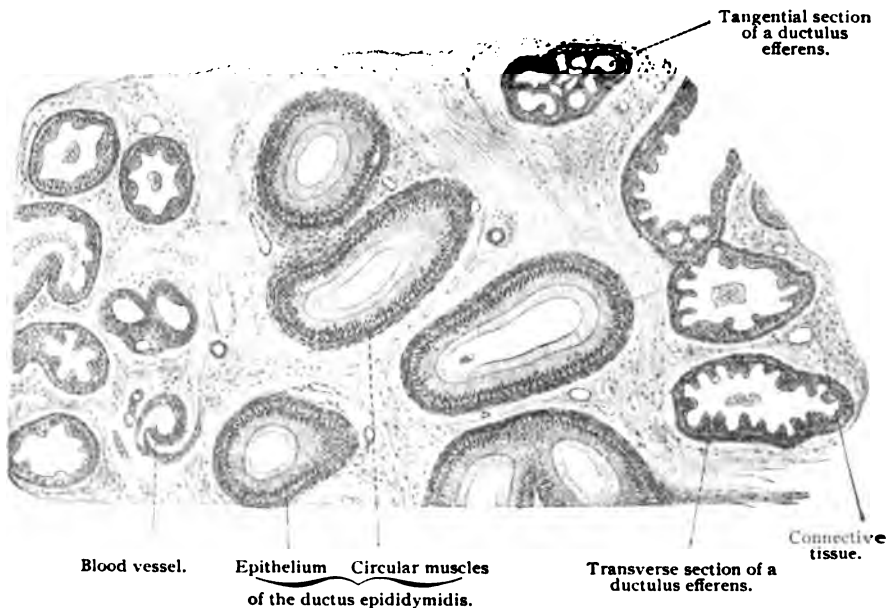

FIG. 313.—FROM A SECTION OF THE HEAD OF A HUMAN EPIDIDYMIS, SHOWING SECTIONS OF THE DUCTUS EPIDIDYMIS IN THE CENTER AND OF DUCTULI EFFERENTES ON THE SIDES. $\times 50$.

nate with those which are cuboidal (Figs. 313 and 314). Thus the inner surface of the epithelium has depressions suggesting glands, but the basal surface is free from outpocketings. The epithelium is generally simple, although in the tall parts it may appear 2 or 3 layered. The cells con-

tain fatty, pigment, and other granules, and produce a secretion which may appear in vesicular masses on the surface of the cells. Often the tall cells and occasionally the short ones are ciliated. The cilia vibrate so as to produce a current toward the ductus epididymidis. The epithelium rests on a striated basement membrane which is surrounded by a layer of circular smooth muscles, several cells thick. The muscle layer is thickest toward the ductus epididymidis. Among the muscle cells there are elastic fibers which, like those of the ductus epididymidis and deferens, first appear at puberty. There are no glands in the efferent ducts, but the irregularities in the epithelium are thought to be due to glandular activity. Before puberty and in old age these irregularities are slight.

The ductus epididymidis consists of a two-rowed epithelium with rounded basal cells and tall outer columnar cells. The latter contain secretory granules and sometimes pigment, and have in the middle of their upper surfaces long non-motile hairs which in sections are usually

matted in conical processes (Fig. 33, *b*, p. 31). The epithelium may contain round cavities opening into the lumen or forming closed cysts. The delicate membrana propria and a thick circular muscle layer complete the wall of the ductus, the convolutions of which occur in a loose connective tissue. Toward the ductus

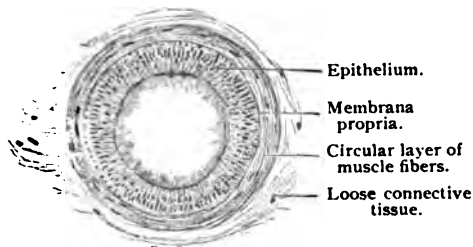

FIG. 315.—TRANSVERSE SECTION OF A HUMAN DUCTUS EPIDIDYMIDIS. $\times 80$.

deferens the muscle layer thickens. There are no glands in the ductus epididymidis but its cells produce considerable secretion in which the spermatozoa become active.

The blood vessels of the epididymis, which are few in comparison with those of the testis, lie in part so close to the efferent ducts as to cause the tunica propria to bulge toward the epithelium. The nerves, besides peri-

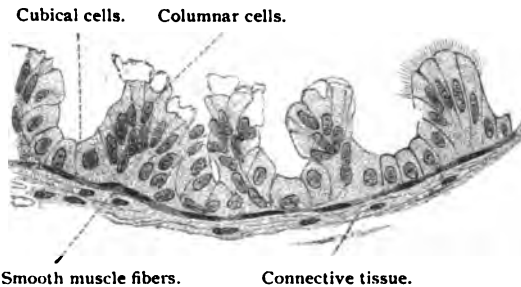

FIG. 314.—TRANSVERSE SECTION OF A DUCTULUS EFFERENS TESTIS OF AN ADULT MAN.

The right-hand end of the illustration is schematic. No cilia could be seen, although those of the epithelium of the epididymis were well preserved. $\times 360$.

vascular nets, form a thick *plexus myospermaticus* provided with sympathetic ganglia. It is found in the muscular layer and occurs more highly developed in the ductus deferens and seminal vesicles. Its fibers supply chiefly the smooth muscles, and to a less extent, the mucosa.

DUCTUS DEFERENS.

The ductus deferens begins as a convoluted tube continuous with the ductus epididymidis; it becomes straight and passes to its termination in the ductus ejaculatorius. Shortly before reaching the prostate it exhibits a spindle shaped enlargement, about $1\frac{1}{2}$ in. long and $\frac{3}{8}$ in. wide, known as the *ampulla* (Fig. 317). The ductus deferens consists of a

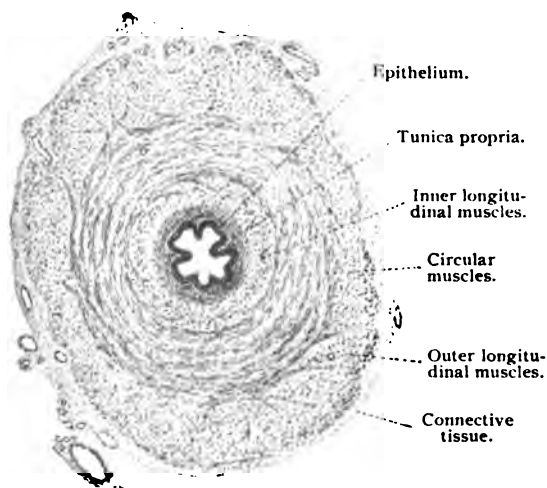

FIG. 316.—CROSS SECTION OF THE HUMAN DUCTUS DEFERENS. $\times 24$.

tunica mucosa, muscularis and adventitia. The epithelium is generally in two rows, the tall inner cells producing round masses of secretion. Toward the epididymis it may also have non-motile cilia. Toward the ampulla it may be several rowed, resembling the epithelium of the bladder. It rests on a connective tissue tunica propria which is surrounded by the three layers of the muscularis.

The inner and outer layers are longitudinal and generally less developed than the middle circular layer. The adventitia is a loose elastic connective tissue, blending with that of the *spermatic cord* which contains numerous arteries, veins, lymphatics, nerves, striated muscle fibers of the cremaster muscle, and the rudiment of the processus vaginalis.

In the ampulla the longitudinal folds which are low in the ductus deferens, become tall and branched so that they partly enclose irregular spaces (*diverticula*). Similar folds occur in the seminal vesicles. It is doubtful whether in either place any of them should be considered glands. Around the ampulla the musculature is irregularly arranged; the longitudinal layers separate into strands which terminate toward the ejaculatory ducts.

SEMINAL VESICLES AND EJACULATORY DUCTS.

The seminal vesicles grow out from the ductus deferentes at the prostatic ends of their ampullae. Each consists of a number of saccular expansions arranged along the main outgrowth which is irregularly coiled. The lining of the sacs is honeycombed with folds as shown in Figs. 317 and 318. The epithelium is generally simple or two-layered, the height of the cells varying with the distention of the vesicles by secretion. Granules occur in the cells, which produce a clear gelatinous secretion in sago-

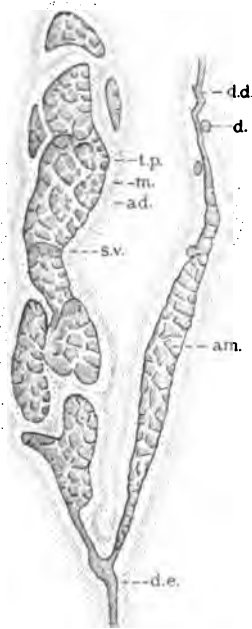

FIG. 317.—SEMINAL VESICLE AND DUCTUS DEFERENS. (This is natural size.) (After Eberth.)

ad., Adventitia; am., ampulla; d., diverticulum; d. d., ductus deferens; d. e., ductus ejaculatorius; m., muscularis; s. v., seminal vesicle; t. p., tunica propria.

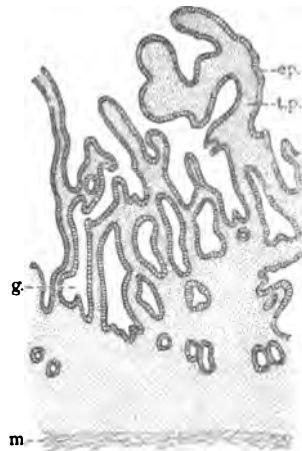

FIG. 318.—VERTICAL SECTION OF THE WALL OF A SEMINAL VESICLE. (After Kölliker.)

ep., Simple epithelium; g., gland-like depression; m., muscularis; t. p., tunica propria.

like masses. Spermatozoa are generally found in the human vesicles, but except during sexual excitement they are absent from the vesicles of rodents; this and other facts indicate that the function of the organ is primarily glandular. Pigment granules in varying quantity occur in the epithelial cells and in the underlying connective tissue. They may impart a brownish color to the secretion.

The *ductus ejaculatorii* on their dorso-median side are beset with a series of appendages which do not project externally, but are wholly en-

closed in the connective tissue wall of the duct. Some of these appendages show the same structure as the seminal vesicles and therefore might be described as accessory seminal vesicles; others are simply convolutions of alveolo-tubular glands, which may be compared with prostate glands. The mucous membrane of the ductus ejaculatorii is like that of the seminal vesicles, except that its folds are not so complicated. Muscle fibers occur only around the appendages. The wall of the duct itself consists of an inner dense layer of connective tissue with circular strands, and an outer loose layer (adventitia).

APPENDICES AND PARADIDYMIS.

The *appendix testis* [hydatid of Morgagni, sessile hydatid] is a small vascular nodule of connective tissue covered with peritoneum of the tunica vaginalis, except at its stalk of attachment. It contains one or more fragments of a small canal, closed at both ends, occasionally having blind outpocketings. The canals are lined with simple columnar epithelium sometimes ciliated. The peritoneal cells over a portion of its surface are columnar and have been interpreted as the evaginated end of the Müllerian duct.

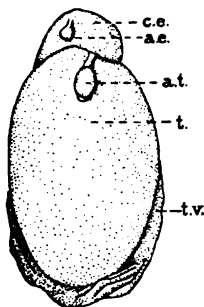

FIG. 319.—FRONT VIEW OF A TESTIS, $\frac{1}{2}$ natural size. (After Eberth.)

a. e., Appendix epididymidis; a. t., appendix testis; c. e., caput epididymidis; t., testis; t. v., tunica vaginalis.

The *appendix epididymidis* [stalked hydatid] is not always present. Among 105 cases examined by Toldt it was found 29 times. It consists of loose vascular connective tissue covered by the vaginalis, and contains a dilated canal lined with columnar epithelium sometimes ciliated. The canal has no connection with the tubules of the epididymis. Its embryonic history is obscure.

Cysts found in the vicinity of the epididymis may arise from pockets of the tunica vaginalis.

The *paradidymis* is found "frequently but not always in older embryos and children, as an elongated, whitish structure on the ventral side of the spermatic cord. It is sometimes just above the head of the epididymis, sometimes higher, but always in front of the venous plexus. A second, lower part of the paradidymis is found in late childhood, but not as a rule in the adult. It is a macroscopic coiled canal with outpocketings, found behind the head of the epididymis and in front of the pampiniform plexus." (Eberth.) The upper portion represents the anterior part of the Wolffian body, which is not involved in the formation of the testis. It contains pigment derived from the degenerated Wolffian glomeruli. Cilia, which occur at birth, later disappear. The lower section may connect with the tubules of epididymis and contain spermatozoa, or it may be completely detached. Its tubules are made of columnar epithelium, simple or stratified, sometimes ciliated, and they show elevations suggesting those of the efferent ducts. Often they become cystic.

PROSTATE.

The prostate consists of from 30 to 50 branched alveolo-tubular serous glands, which grow out from the prostatic urethra, and surround

it together with the ejaculatory ducts and the prostatic utricle. The prostatic urethra is embryologically the neck of the bladder, and as the glands grow out they become surrounded by the smooth muscle fibers of the bladder or urethra. The smooth muscle of the adult prostate forms a quarter of the bulk of the organ, and together with an elastic connective tissue it unites the numerous glands in a compact mass.

The glandular epithelium is simple and either cuboidal or columnar. It may appear stratified as it passes over the folds in the walls of the tubules. Near the outlet of the larger ducts the epithelium is like that of the bladder and prostatic urethra. In the prostatic alveoli, of older persons especially, round or oval colloid masses from 0.3 to 1.0 mm. in diameter occur; as seen in sections (Fig. 321) they exhibit concentric layers. Their reactions on treatment with iodine solutions suggest amyloid. These concretions are probably deposited around fragments of cells. Octahedral crystals also occur in the prostatic secretion, which is a thin milky emulsion, faintly acid; it has a characteristic odor which is absent from the other constituents of the seminal fluid.

The smooth muscle fibers are found everywhere between the prostatic lobules; toward the urethra they thicken to form the internal sphincter of the bladder. Smooth muscle is also abundant on the surface of the prostate and it borders upon the striated fibers of the sphincter of the membranous urethra. The prostate is abundantly supplied with blood and lymph vessels. The numerous nerves form ganglionated plexuses from which non-medullated fibers pass to the smooth muscles; others of the nerves have free endings; still others, both in the outer and inner parts of the gland in dogs and cats, end in cylindrical lamellar corpuscles.

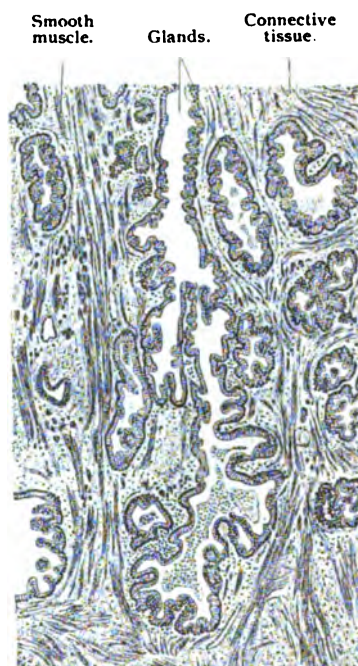

FIG. 320.—FROM A SECTION OF THE PROSTATE OF A MAN TWENTY-THREE YEARS OLD. $\times 50$.

URETHRA AND PENIS.

The form of epithelium found in the bladder extends through the prostatic to the membranous part of the urethra. Its outer cells grad-

usually become elongated and it changes to the simple or few layered columnar epithelium of the cavernous portion. In the dilatation of the urethra near its distal end, the *fossa navicularis*, the epithelium becomes stratified with its outer cells squamous; the underlying papillae of the tunica propria become prominent, and the whole is the beginning of the gradual transition from mucous membrane to skin.

Glands. Small groups of mucous cells are scattered along the urethra and in the cavernous part, especially on the upper wall, they form pockets called *urethral glands* [of Littré]. Often these pockets are on the sides

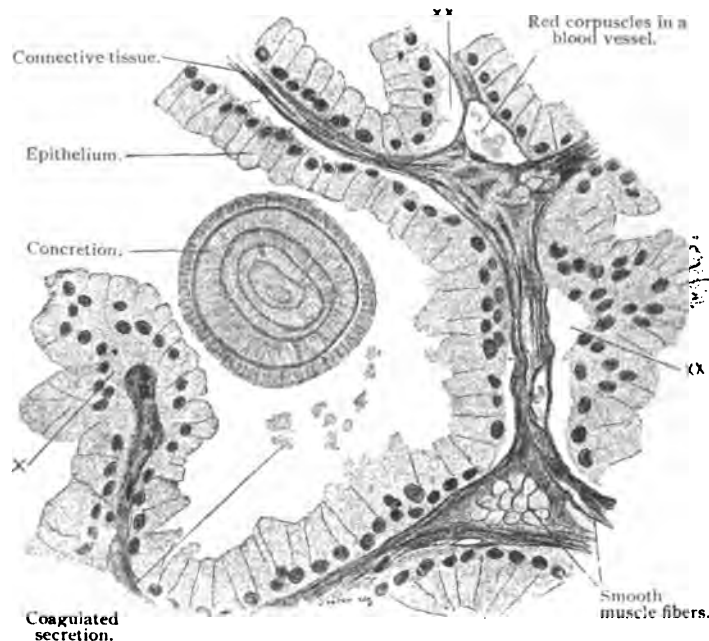

FIG. 321.—FROM A SECTION OF THE PROSTATE OF A MAN TWENTY-THREE YEARS OLD. $\times 360$. The epithelium is cut obliquely at X, and has artificially separated from the connective tissue at XX.

of epithelial pits so that the glands are branched. Non-glandular pits also occur, known as *urethral lacunae*, and the “paraurethral ducts” near the external orifice are large lacunae of various sorts.

The two principal glands empty by irregularly dilated ducts, an inch and a half long, into the beginning of the cavernous urethra. The bodies of these *bulbourethral glands* are found one on either side of the membranous urethra, in close relation with striated and smooth muscle fibers. The end pieces, which are partly alveolar and partly tubular, anastomose. They consist of mucous cells, with intercellular secretory capillaries, and produce a clear, glairy mucus, discharged during sexual excitement. The

ducts, surrounded by thin rings of smooth muscles, consist of simple low epithelium. They may connect directly with the end pieces, or a secretory duct may intervene.

The *muscularis* of the prostatic part of the urethra consists of an inner longitudinal and an outer circular layer of smooth muscles. Both layers continue throughout the membranous part; the circular layer ends in the beginning of the cavernous urethra leaving only oblique and longitudinal bundles in its distal part.

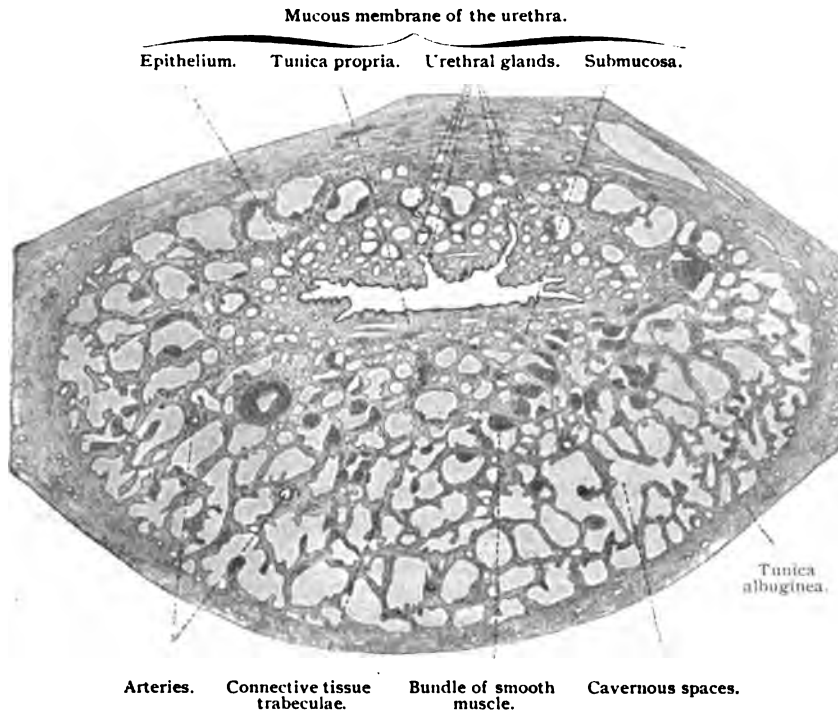

FIG. 322.—TRANSVERSE SECTION OF THE PARS CAVERNOSA URETHRAE OF MAN. $\times 28$.

Corpus cavernosum urethrae. In the submucosa of the cavernous urethra there are many veins (Fig. 322) which become larger and more numerous in and beyond the muscularis. This vascular tissue which surrounds the urethra is limited by a dense elastic connective tissue layer, the *tunica albuginea*, and the structure which is thus bounded is the *corpus cavernosum urethrae*. Toward the perineum it ends in a round enlargement, the *bulbus urethrae*, and distally it terminates in the *glans penis*. The urethra enters the upper surface of this corpus cavernosum near the bulbus. Branches of the internal pudendal [pudic] artery, namely, the arteria bulbi and the urethral arteries, penetrate the albuginea, and the for-

mer pass the length of the cavernous body and end in the glans. These arteries have particularly thick walls of circular muscle and in cross sections the intima may be seen to form coarse rounded projections into the lumen. These contain longitudinal muscles and circular subdivisions of the inner

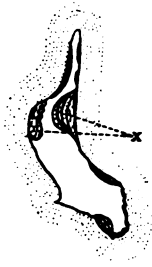

FIG. 323.—CROSS SECTION OF AN ARTERY OF THE BULBUS URETHRAE, SHOWING THICKENINGS OF THE INTIMA AT X. Elastic tissue stain. (After Eberth.)

elastic membrane (Fig. 323). The arteries in the corpus cavernosum produce capillaries found chiefly toward the albuginea. The capillaries empty into thin walled venous spaces which appear as endothelium-lined clefts, in a connective tissue containing many smooth muscle fibers. The cavernous body is permeated with these veins which, at times of sexual excitement, become distended with blood, reducing the tissue between them to thin trabeculae.

Some arteries connect directly with the venous spaces, and such as appear coiled or C shaped in a collapsed condition are called *arteriae helicinae*. The *venae cavernosae* have such very thick walls that they resemble arteries. They contain an abundance of inner longitudinal muscle fibers and since these are not evenly distributed but occur in columns, the lumen of the veins is usually crescentic or stellate in cross section. Emissary veins pass out through the albuginea and empty into the median dorsal vein of the penis.

The *corpora cavernosa penis* are a pair of structures similar to the cavernous body of the urethra, and are found side by side above it (Fig. 324). The septum between them is perforated distally so that they communicate with one another. Each is surrounded by a very dense albuginea, 1 mm. thick, divisible into an outer longitudinal and an inner circular layer of fibrous tissue. The septum is formed by the union of these tunicae. The cavernous or erectile tissue of which the corpora are composed, is essentially like that around the urethra.

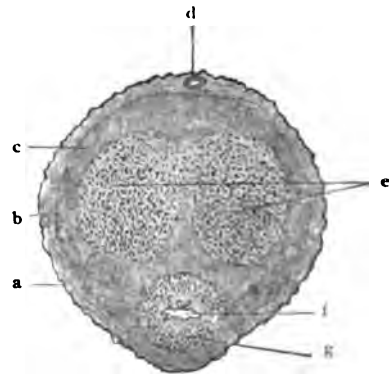

FIG. 324.—CROSS SECTION OF A PENIS.
a., Skin; b., subcutaneous tissue; c., sub-fascial tissue; d., dorsal vein; e., corpora cavernosa penis; f., urethra; g., corpus cavernosum urethrae. (Bailey.)

All three cavernous bodies are surrounded by subcutaneous tissue and fascia, containing blood vessels, lymphatics and nerves, especially along the upper surface of the penis. The lymphatic vessels form a superficial and a deep set, the latter receiving branches from the urethra. The

principal sensory nerves are the medullated *dorsal nerves of the penis*. They terminate in many tactile corpuscles in papillae of the skin, in bulbous and genital corpuscles in the deeper connective tissue, and in lamellar corpuscles found near or in the cavernous bodies. Free endings also occur. The sympathetic nerves are from a continuation of the prostatic plexus. They constitute the cavernous plexus, which includes the *major cavernous nerves* accompanying the dorsal nerves of the penis and the *minor cavernous nerves* which enter the roots of the corpora cavernosa penis. The sympathetic nerves supply the numerous smooth muscles of the trabeculae and cavernous blood vessels. They are said to be joined by fibers from the lower spinal nerves, the *nervi erigentes*.

FEMALE GENITAL ORGANS.

DEVELOPMENT.

During early embryonic development sex is indistinguishable and perhaps undetermined. Since it is well known that the sex of mature insects may be largely controlled by the amount of nutriment which the larva receives, it has been thought that the sex of mammals may become established in the course of their embryonic development. All attempts to find the controlling factors have failed and it is possible that the sex is determined when the egg becomes fertilized.

In both the male and female there are similar primitive sexual cells, genital ridges, Wolffian and Müllerian ducts, elongated urogenital sinuses and prominent genital papillae. The structures shown in Fig. 299, page 264, may belong with either sex. The two Müllerian ducts reach the allantois side by side, between the Wolffian ducts. They fuse with one another, beginning at a short distance from their outlets and extending toward the allantois (Fig. 325, a detail from Fig. 279, B, page 249). The fused portion becomes divisible into the *vagina* below and the *uterus* above; a thick layer of smooth muscle in the mesenchyma surrounding the Müllerian ducts characterizes the uterus (Fig. 326). A fold of membrane, the *hymen*, which is found in the adult at the orifice of the vagina, may mark the termination of the Müllerian ducts. Some authorities, however, consider that more or less of the vagina is an outpocketing of the urogenital sinus and that the hymen has nothing

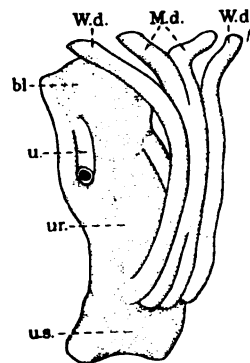

FIG. 325.—RECONSTRUCTION SHOWING THE FUSION OF THE MÜLLERIAN DUCTS. (After Keibel.)

bl., Bladder; M.d., Müllerian duct; u., ureter; ur., urethra; u.s., urogenital sinus; W.d., Wolffian duct.

to do with the Müllerian ducts. This opinion seems to rest on the inconclusive evidence that persistent Wolffian ducts in the adult may open into the vagina at some distance above the hymen.

The portions of the Müllerian ducts which do not fuse remain as the *uterine tubes* (Fallopian tubes). Each opens freely through its fimbriated extremity into the abdominal cavity. Cystic appendages of the fimbriae have been described, and rarely there are accessory openings into the peritoneal cavity. The uterine tubes, instead of being vertical as in the embryo, tend to become horizontal. The change in position is associ-

ated with the partial descent of the ovaries. The ovarian ligament and the round ligament of the uterus represent the lower portion of the genital ridge and the gubernaculum testis of the male. The round ligament is a cord of connective tissue, containing smooth and striated muscle fibers.

The Wolffian tubules in the female remain as from 8 to 20 *transverse ducts*, corresponding with the ductuli efferentes. They follow a tortuous course from the *longitudinal duct* (a part of the Wolffian) to the ovary, near which they terminate, sometimes in small cystic enlarge-

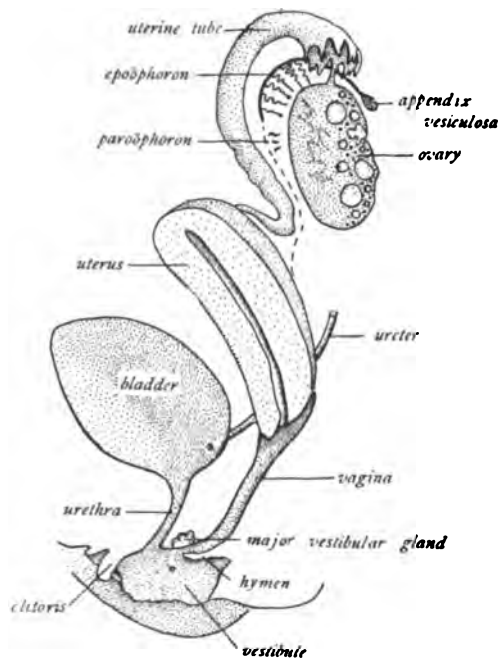

FIG. 326.—DIAGRAM OF THE FEMALE GENITAL ORGANS.

ments. The longitudinal duct, which corresponds with the ductus epididymidis, ends blindly at both ends. In from 20 to 60 % of cases it terminates distally in a little cyst, the *appendix vesiculosa*, which is lodged in a nodule of tissue attached to the broad ligament by a slender pedicle. Sometimes there are two or three such appendices. The structure consisting of the transverse and longitudinal ducts, which corresponds with the epididymis, is called the *epoöphoron* [no longer parovarium or organ of Rosenmüller]. It is a functionless remnant of the Wolffian body lodged in the mesentery of the uterine tube, where it may easily be found. The *paroöphoron*, a small vestige of Wolffian tubules, occurs nearer the uterus

than the epoophoron; it has been found in various mammals and detected in the human adult. Except for the longitudinal duct, the Wolffian duct is ordinarily obliterated in the female. Fragments may persist in the musculature of the uterus and these "canals of Gaertner" sometimes open into the vagina.

The *ovary*, like the testis, develops from the middle part of the genital ridge. The upper end of the ridge is said to be reduced to the band of tissue (*fimbria ovarica*) connecting the ovary with the uterine tube (Fig. 326); except for its ovarian attachment this fimbria resembles the others. The ovary is covered by a layer of columnar peritoneal cells containing scattered large sexual cells. From this layer, cords including cells of both sorts, extend into the deeper tissue of the genital ridge (Fig. 327); toward the epoophoron their arrangement has been found to suggest a rete. Instead of forming tubules which empty into the Wolffian body as in the male, the sexual cords of the female produce detached islands of cells. The islands become subdivided into groups usually containing a single sexual cell, and known as *primary follicles*. Their later history will be considered with the adult ovary. The rete cords become vestigial or disappear.

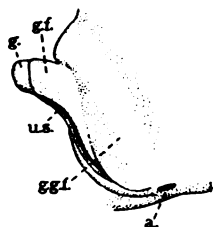

FIG. 328.—DIAGRAM OF THE EXTERNAL GENITAL ORGANS OF A FEMALE EMBRYO.

a., Anus; g., glans clitoridis; g.l., lesser genital folds (*labia minora*); g.g.f., greater genital folds (*labia majora*); u.s., urogenital sinus (*vestibule*).

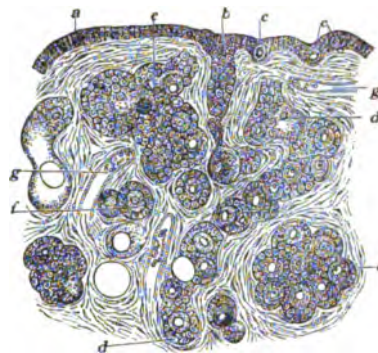

FIG. 327.—PART OF THE OVARY AT BIRTH. (After Waldeyer.)

a, Epithelium; b, epithelial cord; c, sexual cell; d, detached cord; e, group of follicles; f, a single primary follicle; g, blood vessel. (From McMurrich.)

The urogenital sinus which receives the urethra and vagina becomes a shallow space called the *vestibule* (Fig. 326). The genital papilla, tipped by its *glans*, becomes relatively shorter as the female embryo develops. It forms the *clitoris*, analogous with the penis, and is covered by the lesser genital folds, the *labia minora*. (Compare Fig. 328 with Fig. 302, page 267.) The labia form a prepuce for the clitoris but do not unite beneath it making a raphe; they remain separate, as parts of the lateral boundaries of the vestibule. The larger genital folds, *labia majora*, likewise remain separate. They receive the ends of the round ligaments of the uterus which correspond with the guber-

macula testis, and sometimes the peritoneal cavity is prolonged into them forming a processus vaginalis. In late stages of development they become large enough to conceal the clitoris and labia minora which previously projected between them.

Ovary.

The ovary is an oval body about an inch and a half long, covered by a modified portion of the peritoneum. Along its *hilus* it is attached to a mesentery, the *mesovarium*, which is a subdivision of the broad ligament of the uterus. The epithelium of the mesentery is continuous with that of the ovary, and the mesenteric connective tissue joins the mass which forms the central part of the ovary. This tissue, rich in elastic

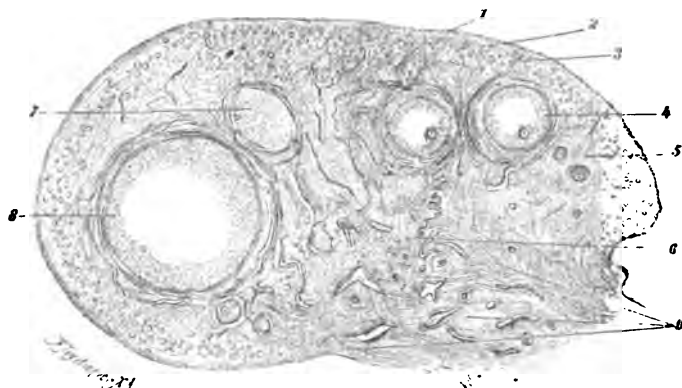

FIG. 329.—CROSS SECTION OF THE OVARY OF A CHILD EIGHT YEARS OLD. $\times 10$.
1, Germinal epithelium; 2, tunica albuginea; 3, peripheral zone with primary follicles; 4, vesicular follicle; 5, stroma ovarii; 6, mediastinum; 7, 8, peripheral sections of vesicular follicles; 9, hilus, containing large veins.

fibers and tortuous blood vessels accompanied by strands of smooth muscle fibers, is sometimes called the medulla of the ovary but may perhaps be better named the *mediastinum*. The peripheral part, except at the hilus, consists of the connective tissue *stroma ovarii* together with the primary and large vesicular *follicles* which it surrounds. Just beneath the ovarian epithelium it forms a dense layer consisting of two or more strata, the *tunica albuginea*.

The formation of follicles. The germinal or peritoneal epithelium of the ovary consists of a single layer of small cells which may become low columnar or flat. Even after birth sexual or "egg cells" may be found in it (Fig. 330). The egg cells divide by ordinary mitosis in the epithelium and in the detached islands of peritoneal cells in the stroma. At sexual maturity nearly all of these islands have been separated into pri-

primary follicles, each being a single egg cell surrounded by a simple layer of flat cells derived from the peritoneum. Sometimes a follicle contains two or more egg cells, all but one of which may atrophy; or the egg cell may have two nuclei the significance of which is obscure. The number of follicles in an ovary has been estimated to be from 8,000 to 16,000. Some consider that no new ones are formed after birth, but others believe that they may be produced in the adult. At all events only about 200 of them become mature; the others degenerate at various stages of development.

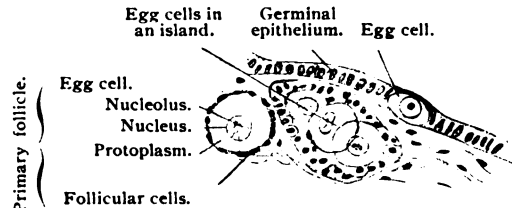

FIG. 330.—FROM A SECTION OF THE OVARY OF A CHILD FOUR WEEKS OLD. $\times 240$.

With further growth the follicular cells become columnar and then stratified (Fig. 331); the egg cells enlarge as their protoplasm becomes charged with nutritive material (yolk granules or deutoplasm). The connective tissue around the follicle is compressed to form a distinct layer, the *theca folliculi*. Later the theca is divisible into a dense fibrous *tunica externa*, and a vascular *tunica interna* containing many cells with abun-

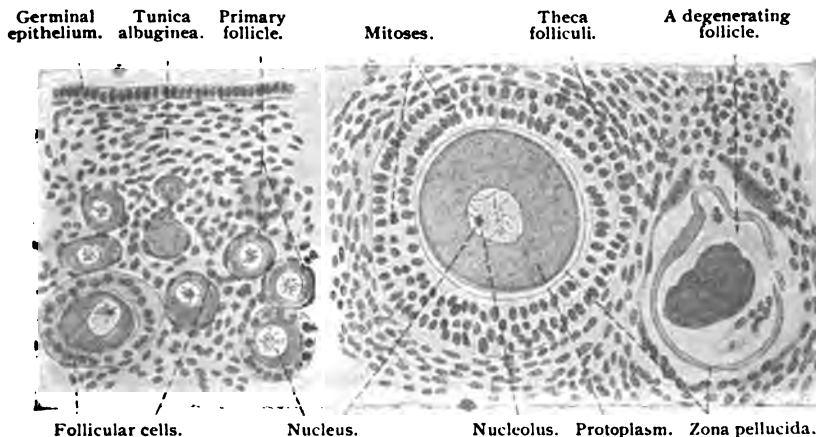

FIG. 331.—FROM A SECTION OF A RABBIT'S OVARY. $\times 240$.

dant protoplasm (Fig. 332). A delicate membrana propria is found between it and the follicular cells. (After the follicles have attained a certain size a crescentic cleft appears among their stratified cells. By distention of the cleft and enlargement of the follicle the condition shown in Fig. 332 is produced. These *vesicular follicles* [Graafian follicles] vary in diameter from 0.5 to 12.0 mm. Besides the theca, the follicle includes

a *stratum granulosum* or peripheral layer of follicular cells, and the *cumulus oophorus* or heap of such cells containing the immature ovum. The cumulus is connected with one side of the follicle although in certain

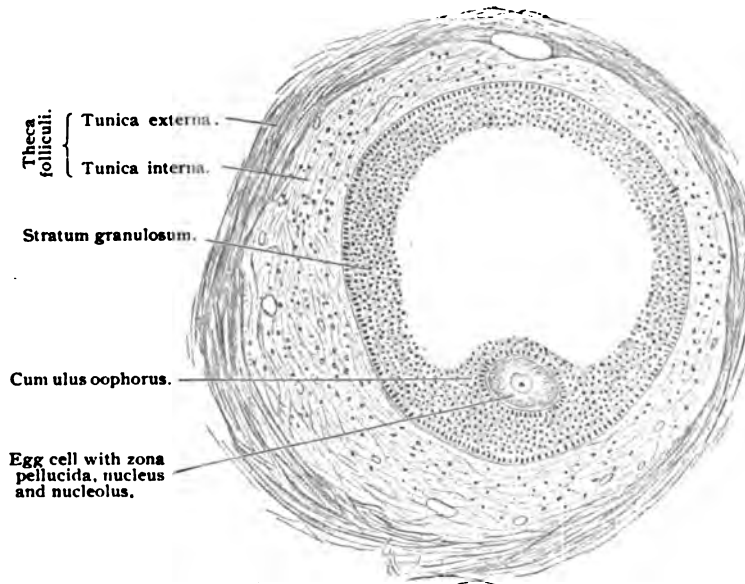

FIG. 332.—SECTION OF A LARGE VESICULAR FOLLICLE OF A CHILD EIGHT YEARS OLD. $\times 90$.
The clear space within the follicle contains the liquor folliculi.

sections (such as a horizontal section near the top of the cumulus in Fig. 332) it would appear completely detached. The columnar cells of the cumulus adjacent to the ovum are radially arranged, forming the *corona radiata*. The cavity of the follicle, at first crescentic, becomes so distended with fluid as to be nearly spherical. The fluid, or *liquor folliculi*, is an aqueous transudate from the blood vessels. Certain appearances (Call-Exner bodies) in the stratum granulosum have been ascribed to cells undergoing liquefaction, and also to spaces containing a dense liquor.

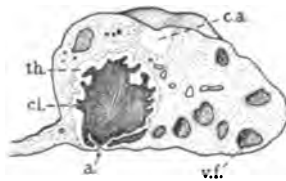

FIG. 333.—OVARY, CUT ACROSS, SLIGHTLY REDUCED.

a., Aperture through which the ovum escaped; c.a., corpus albicans; cl., blood clot in a corpus luteum of ovulation; th., theca folliculi; v.f., vesicular follicle. (After Rieffel.)

The structure of the egg cell within the cumulus will be considered under oogenesis.

Ovulation and the corpus luteum. Around the mature vesicular follicle the tunica interna becomes very thick and cellular, forming elevations toward the stratum granulosum. At this stage the follicle is large, being about 12 mm. in diameter, and one surface of it is so close to the ovarian

epithelium as to cause it to bulge macroscopically and then to rupture. Through the opening thus made the liquor folliculi and the egg cell, surrounded by more or less of its corona, are expelled into the peritoneal cavity. The discharge of the ovum from the follicle is known as *ovulation*. Blood escapes from the tunica interna and forms a clot within the empty follicle (Fig. 333). On all sides the clot is surrounded by proliferating cells which contain a yellow fatty pigment; thus they form a *corpus luteum*. The lutein cells increase in size and number and the clot which may show haematoidin crystals, is gradually absorbed. Between the lutein cells there are strands of vascular connective tissue as shown in Fig. 334. If pregnancy does not occur the corpus luteum attains its maximum development in 12 days and degenerates within a few weeks.

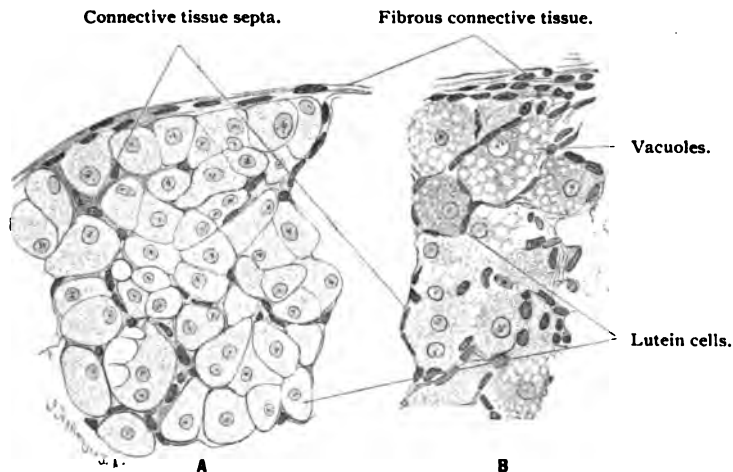

FIG. 334.—A, PORTION OF A CORPUS LUTEUM OF A RABBIT. B, PORTION OF A CORPUS LUTEUM OF A CAT. X 260.

In B the lutein cells have become fatty and contain large and small vacuoles.

Connective tissue increases and the lutein cells disintegrate; the newly formed vessels are obliterated and the mass becomes a nodule of dense "scar tissue," the *corpus albicans*. If however, ovulation is followed by pregnancy the corpus luteum enlarges even to a diameter of from 1.5 to 3 cms., reaching the height of its development in five or six months. It persists until the end of pregnancy. Thus the corpus luteum of pregnancy must be distinguished from the corpus luteum of ovulation.

As to the origin of the granular, vacuolated lutein cells there is a difference of opinion. Some consider that they arise from the stratum granulosum, and others from the tunica interna. They have been compared with the interstitial cells of the testis, and there is experimental evidence that they produce an internal secretion without which an embryo cannot develop within the uterus.

Many follicles degenerate without discharging their egg cells. Cells from the stratum granulosum and leucocytes are said to invade them and after absorbing the egg protoplasm they disintegrate. The zona pellucida, a clear layer around the egg cell, becomes conspicuously folded and persists for some time (Fig. 331). The basement membrane of the stratum granulosum has been said also to thicken and become convoluted. These degenerating or *atretic follicles* are finally reduced to inconspicuous scars or they disappear. After the menopause the degeneration of the egg cells becomes general.

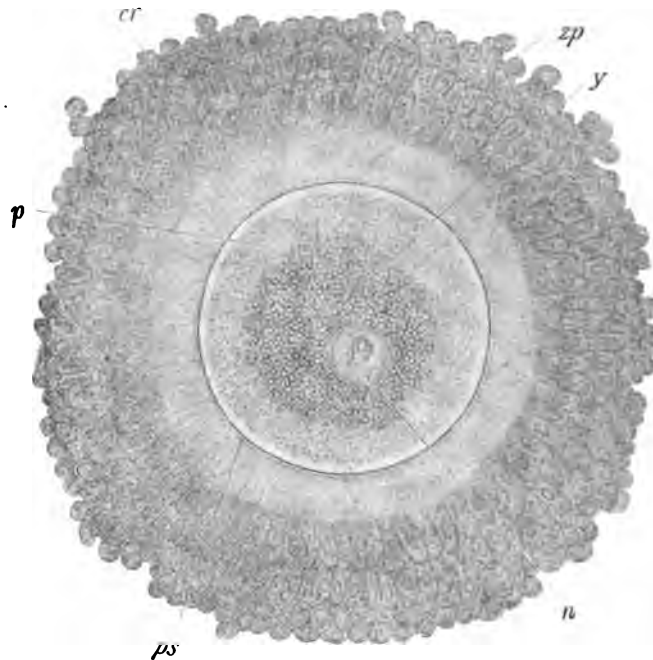

FIG. 335. — THE OVUM AS DISCHARGED FROM A VESICULAR FOLLICLE OF AN EXCISED OVARY OF A WOMAN THIRTY YEARS OF AGE. Examined fresh in liquor folliculi. (Nagel.)

c. r., Corona radiata; n., nucleus; p., granular protoplasm; p. s., perivitelline space; y., yolk; z. p., zona pellucida. (From McMurrich's "Embryology.")

Oogenesis. The maturation of the ovum is comparable with that of the spermatozoon. Just as an indefinite number of generations of spermatogonia produced by ordinary mitosis, terminates in primary spermatocytes, so the *oogonia* terminate in *primary oocytes*. Both the primary spermatocyte and oocyte give rise by two reduction divisions, in which one half the somatic number of chromosomes is involved, to four mature sexual cells. In case of the ovum, however, only one of the four is capable of fertilization.

The sexual cells in the germinal epithelium and in the islands of the

ovary are chiefly oogonia. The vesicular follicles contain oocytes which may be recognized by their great size (about $200\ \mu$ in diameter). As seen in Fig. 335, the nucleus is large and vesicular [and is often called the germinative vesicle]. It contains a nucleolus [germinative spot] which in fresh liquor folliculi exhibits amoeboid movements. The nucleus has a distinct membrane; usually it is near the center of the cell, but it may migrate to the periphery. The central part of the protoplasm contains coarse granules of yolk derived from the follicular cells; it is surrounded by a finely granular zone, and this is followed by a very narrow layer free from granules. The protoplasm of oocytes may contain a "yolk nucleus," a structure formed by the centrosome and archoplasm or idiozome. Yolk nuclei are not found in mature ova. The oocytes probably possess no distinct cell wall. They are surrounded by a broad, clear, radially striated band, the *zona pellucida*. The striations are said to be canals containing processes of the follicular cells. It is still doubtful whether the zona is a product of the oocytes or of the follicle. The egg cell may become separated from it by a narrow *perivitelline space* as shown in Fig. 335.

When the primary oocyte divides into the secondary oocytes the nuclear material is equally distributed between them. One of them, however, receives nearly all the protoplasm; consequently the other is a small cell and is known as the first *polar globule*. In becoming a mature ovum the secondary oocyte divides for the second and last time, thus giving rise to the ovum and second polar globule. The first polar globule may divide in two. Thus the primary oocyte produces a mature ovum, and three polar globules which from their lack of protoplasm are generally functionless. As they occur in the mouse they are shown beneath the zona pellucida in Fig. 336. It is unknown when the polar globules are formed in man, whether in the ovary before ovulation, or later. In the mouse one forms in the ovary and the other in the uterine tube.

Fertilization. The ovum passes from the peritoneal cavity into the fimbriated end of the uterine tube, and in the upper part of the tube it may be fertilized. The process in man is unknown, but from observations in other animals it is probable that several spermatozoa enter the zona pellucida, and that only one passes into the protoplasm of the ovum. It loses its tail piece as it enters. The head is resolved into twelve (?) chromosomes which become arranged beside the twelve (?) in the nucleus of the ovum. The centrosomes

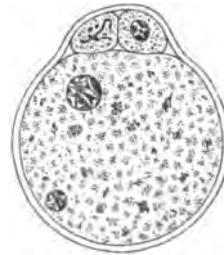

FIG. 336.—OVUM OF WHITE MOUSE, SURROUNDED BY ZONA PELLUCIDA.

Above the ovum are two polar globules; within it are two nuclei, one belonging to the ovum, the other being derived from the head of the spermatozoon. $\times 500$. (After Sobotta, from Minot's "Embryology.")

of the fertilized ovum may be derived from that of the spermatozoon, or from that of the ovum, or arise anew; the evidence is conflicting. Each of the two cells into which the fertilized ovum divides, receives one half of each of the twenty-four chromosomes, twelve from either parent, and in all subsequent mitoses 24 (?) chromosomes appear. This remarkable distribution of chromatin has caused it to be considered the bearer of hereditary qualities. The spermatozoon, however, contributes protoplasm to the fertilized ovum and possibly the centrosome also.

Vessels and nerves. Branches of the ovarian and uterine arteries follow a tortuous course from the hilus to the capillary networks of the tunica interna. They branch freely in the stroma. The veins form a dense plexus at the hilus. Thin walled lymphatic vessels arise in the tunica externa of the corpora lutea and larger follicles, and become more numerous toward the hilus. Their course is independent of the blood vessels, perivascular lymphatics being absent. There are no lymphatics in the albucine. Medullated and non-medullated nerves supply chiefly the vessels, but they form terminal nets in the thecae. It is uncertain whether any extend among the follicular cells. Ganglion cells have been recorded near the hilus, but in man the existence of an ovarian ganglion is denied. The principal nerve supply is the *plexus of the ovarian artery*.

EPOOPHORON.

The tubules of the epoophoron presumably vary in structure. They have been described as cords of cells and as tubules lined with simple cuboidal or columnar epithelium, sometimes ciliated. A layer of circular muscles may surround them and internal longitudinal fibers have been found. The epoophoron is of interest as a source of cysts of the broad ligament. Peritoneal cysts may also occur.

UTERINE TUBES.

Each uterine tube is about 5 inches long and extends from its orifice in the abdominal cavity to its outlet in the uterus. It is divided into the fimbriated funnel or *infundibulum*; the *ampulla* or distensible outer two thirds, the lumen of which is about a quarter of an inch in diameter; the *isthmus* or narrow inner third, not sharply separated from the ampulla; and the *uterine portion* which extends across the musculature of the uterus to the uterine orifice. The tube includes a tunica mucosa, (submucosa), muscularis, and serosa. The mucous membrane is thrown into folds which are low in the isthmus but are tall and branch in the ampulla, the lumen of which they seem to fill (Fig. 337). The branches may anastomose; glands are absent. The ampulla has been compared with a seminal vesicle; in it the ovum is probably fertilized normally and the

development of large embryos within it is not a rare occurrence. The epithelium is chiefly simple columnar and ciliated, the stroke of the cilia being toward the uterus. Small areas of flat non-ciliated cells may occur near the infundibulum and non-ciliated cells have been found in the isthmus. The tunica propria is a vascular tissue often containing lymphocytes. It extends into the folds. In some places the presence of strands of longitudinal smooth muscles (a muscularis mucosae) separates the mucosa from a submucosa. The muscularis consists of a thick inner layer of circular fibers and a thin outer longitudinal layer. The layers are thin toward the infundibulum where the longitudinal fibers may be absent. The loose inner tissue of the serosa is sometimes called the adventitia. Abundant elastic fibers occur in it, and

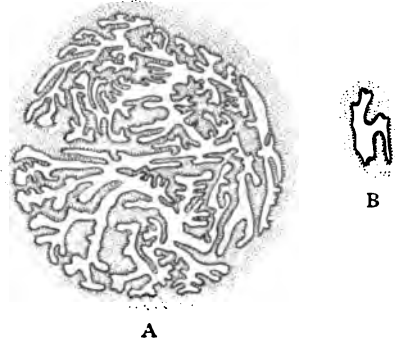

FIG. 337.—THE MUCOSA OF THE UTERINE TUBE
A, NEAR ITS FIMBRIATED END; B, NEAR THE
UTERUS. (After Orthmann.)

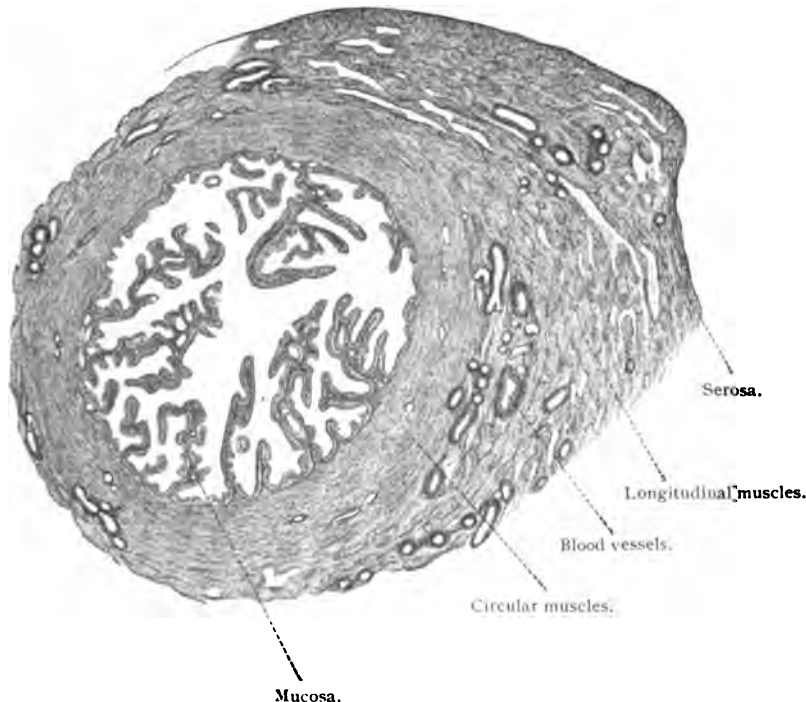

FIG. 338.—CROSS SECTION, NEAR THE AMPULLA, OF A UTERINE TUBE FROM AN ADULT WOMAN.

except in childhood and old age they are numerous in the muscularis also. Blood vessels are highly developed between the muscle layers and in the mucosa. The lymphatics form large vessels in the mesentery of the tube. Nerves supply the muscles and after branching freely in the mucosa ascend to the epithelium.

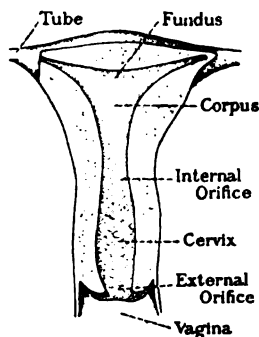

FIG. 339.—THE DORSAL HALF OF A VIRGIN UTERUS, $\frac{2}{3}$ natural size. (After Rieffel.)

The uterus is a muscular, pyriform organ, flattened dorso-ventrally. It is about two and a half inches long, receiving the uterine tubes at its upper end or fundus, and ending below in the vagina. It is divided into *fundus*, *corpus* and *cervix*. The triangular cavity of the corpus and fundus opens into the *canal of the cervix* through the *internal orifice*; the canal communicates with the vagina through the *external orifice* of the uterus. The lining of the cervix presents a feather-like arrangement of folds on its dorsal and its ventral surface; these are the *plicae palmatae*. The walls of the uterus consist of a tunica mucosa, muscularis and serosa.

The thick muscularis consists chiefly of interwoven circular and oblique fibers. A thinner outer longitudinal layer continuous with that of the tube, is more or less separated from the circular layer by connective tissue containing many large blood vessels. The outer layer borders upon the serosa and is sometimes considered as belonging with the subserous

tissue. Inside of the circular layer an inner longitudinal layer is described by Professor Stöhr, and the three layers are said to be quite distinct in the cervix. More generally only two layers are recognized, an inner oblique

UTERUS.

The uterus is a muscular, pyriform organ, flattened dorso-ventrally. It is about two and a half inches long, receiving the uterine tubes at its upper end or fundus, and ending below in the vagina. It is divided into *fundus*, *corpus* and *cervix*. The triangular cavity of the corpus and fundus opens into the *canal of the cervix* through the *internal orifice*; the canal communi-

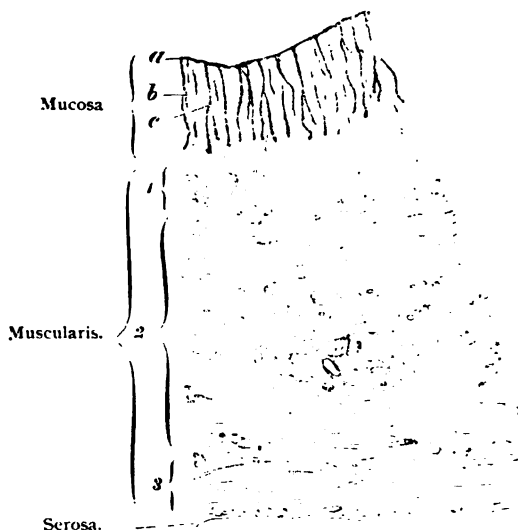

FIG. 340.—FROM A TRANSVERSE SECTION OF THE MIDDLE OF THE UTERUS OF A GIRL FIFTEEN YEARS OLD. $\times 10$.

a, Epithelium; b, tunica propria; c, glands; 1, inner muscular layer; 2, middle muscular layer; 3, outer muscular layer.

and circular, and an outer longitudinal. The uterine muscles are smooth sometimes branched. During pregnancy they increase in number and in length to three or four times their ordinary dimensions. Except in the peripheral part of its lower half the uterus contains little elastic tissue. There the elastic elements are at right angles with the course of the muscle fibers. They increase during the first half of pregnancy and decrease in the latter half (except in the outer connective tissue).

There is no submucosa; epithelial pits or uterine glands extend to the muscle layer and occasionally enter it. They are vertical tubes, sometimes branched, which have a tortuous course in their deeper part. Often two or three unite so as to have a common outlet. Their distance from one another, the extent of their flexures and their relation to the muscularis are features subject to pathological changes. Cystic dilatations are common especially in older persons. The glands produce no specific secretion. They are lined with simple columnar epithelium sometimes ciliated, in all respects like that of the uterine cavity.

Often cilia are absent from the uterine epithelial cells, which is said not to be due to faulty preservation but to the fact that the ciliated cells occur singly or in groups. According to a recent estimate only $\frac{1}{15}$ or $\frac{1}{20}$ of the cells are ciliated; and from observations on certain animals it is suggested that cilia are present only in certain functional conditions, at other times being absent.

In the cervix, mucus-producing cells occur, especially in the out-pocketings of epithelial pits, thus forming the branched *cervical glands*. They discharge a secretion which occludes the canal of the cervix during

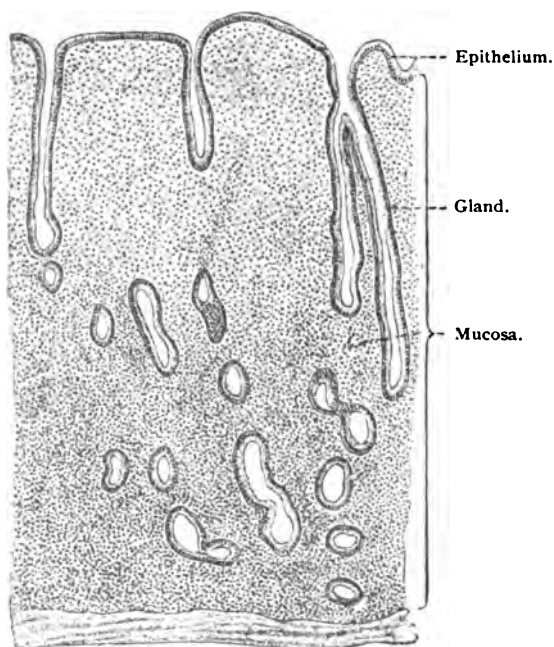

FIG. 341.—MUCOUS MEMBRANE OF THE RESTING UTERUS OF A YOUNG WOMAN. $\times 35$. (After Böhm and von Davidoff.)

pregnancy. Often they produce macroscopic retention cysts, due to the accumulation of secretion [ovules of Naboth, named for the Leipzig anatomist who mistook their nature in 1707]. When empty of secretion the cervical glands are said to resemble the uterine glands. Toward the external orifice of the uterus the epithelium becomes stratified, resting on papillae and having its outer cells squamous. Such epithelium is found in the vagina, and after the first child-birth it may extend into the lower half of the cervix.

The tunica propria of the uterus is a very vascular reticular tissue with abundant nuclei. It contains many free lymphocytes and its lymphatic vessels form a wide meshed network with blind extensions. They empty into a network of larger vessels in the subserous tissue. Medullated nerves are said to extend to the epithelium and many nonmedullated fibers supply the muscularis. Ganglion cells detected within the uterus by the Golgi method are believed to be not more ganglionic than those of the intestinal villi found by the same method. In the utero-vaginal plexus which is the source of the sympathetic nerves of the uterus, ganglion cells have been found in the vicinity of the cervix.

MENSTRUATION.

Menstruation is the periodic degeneration and removal of the superficial part of the mucosa of the uterus, accompanied by haemorrhage from the vessels of the tunica propria. For four or five days before the discharge occurs, the thickness of the mucosa increases due to the congestion of its vessels and the proliferation of the reticular tissue. The glands become wider, longer, and more tortuous, opening between irregular swellings of the superficial epithelium. Red corpuscles pass out between the endothelial cells of the distended vessels and form subepithelial masses. This stage of tumefaction is followed by one of haemorrhage and desquamation lasting about four days. The epithelium of the surface and outermost parts of the glands becomes reduced to granular débris, or it may be detached in shreds. The underlying vessels rupture and add to the blood which had escaped by diapedesis. In the stage of regeneration which requires about seven days, the epithelium spreads from the glands over the exposed reticular tissue, the congestion diminishes, and the mucosa returns to its resting condition. In about twelve days the cycle begins anew. The cervix takes no part in menstruation except that the secretion of its glands may increase during the stage of congestion.

Beginning at puberty (12-15 years) menstruation takes place normally once in 28 days for 33 years, more or less. During pregnancy it is interrupted, although the time when it should occur may be indicated by slight uterine con-

tractions and also by those which cause the delivery of the child. Thus the duration of pregnancy is described as ten menstrual cycles. The significance of menstruation is still obscure. In mammals generally, a period of congestion accompanied by uterine changes which are sometimes closely comparable with those of menstruation, precedes sexual intercourse and ovulation. Ovulation ordinarily occurs at that time, independently of coitus. (In the rabbit and ferret, also in pigeons, ovulation may fail to occur in the absence of the male.) In the bitch ovulation takes place when the external bleeding "is almost or quite

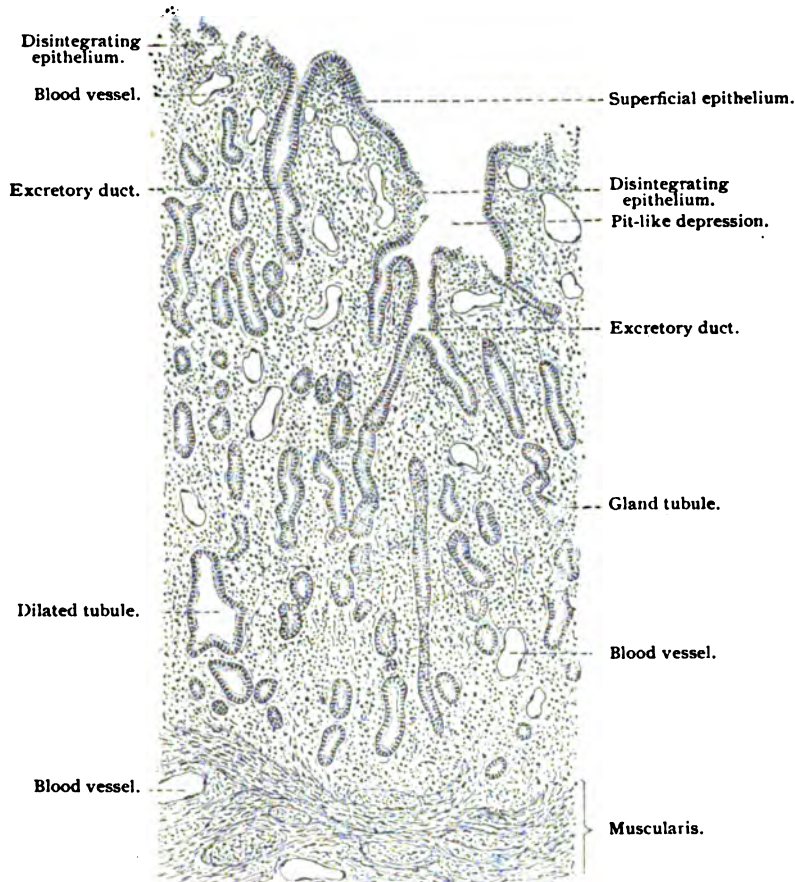

FIG. 342.—MUCOUS MEMBRANE OF A VIRGIN UTERUS DURING THE FIRST DAY OF MENSTRUATION. $\times 30$. (Schaper.)

over," and this is the time of coitus. Domestication in various animals causes an increased frequency of the congestive cycles, sometimes unaccompanied by ovulation. It is generally accepted that human ovulation is independent of coitus and to some extent of menstruation. The spermatozoa of rabbits retain their activity and are capable of fertilizing the ovum for about ten days, and it is perhaps true that if human ovulation takes place within some such period after coitus, fertilization may occur. The ovum is said to take four days in the rabbit and eight or ten in the bitch to pass through the tube to the uterus. The

condition of the mucosa of the human uterus when the fertilized ovum enters it is unknown. The stage of development of many young human embryos suggests that their growth began nearer the time of the first menstruation which lapsed than the last which occurred. This may be due to the frequency of human menstruation, which may still be preparatory to coitus as in other mammals.

THE DEVELOPMENT OF THE DECIDUAL MEMBRANES.

Before describing the mucosa of the uterus during pregnancy, it is necessary to consider the membranes of the embryo which are in contact with it. Fig. 343, A, represents a blastodermic vesicle in which the three germ layers are present. (The formation of such a vesicle by the segmentation of the ovum has been figured on page 19.) In a thickened portion of the outer layer of the vesicle a cleft occurs, which in B has widened and become the *amniotic cavity*. It is bounded below by the

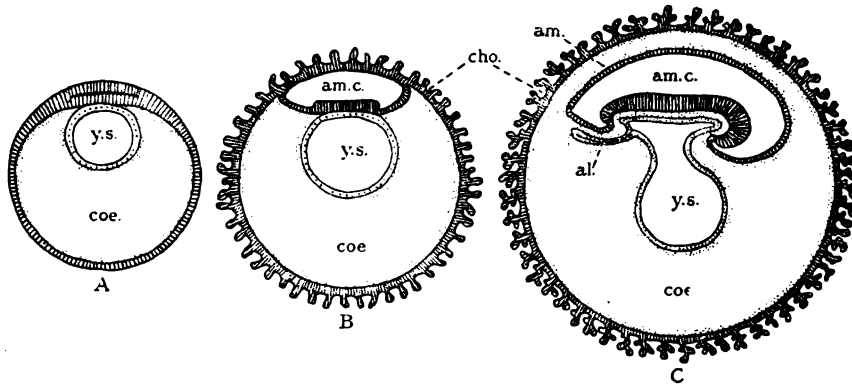

FIG. 343.—THREE DIAGRAMS OF THE HYPOTHETICAL DEVELOPMENT OF THE HUMAN DECIDUAL MEMBRANES. (After Minot.)

al., Allantois; am., amnion; am. c., amniotic cavity; cho., chorion; coe., coelom; y. s., yolk sac. The mesoderm is stippled, the ectoderm is shaded with lines and the endoderm with dots.

ectoderm which covers the body of the embryo, and above by a layer which is soon divided into two parts by an extension of the body cavity. This has occurred in C. The inner layer or *amnion* consists of ectoderm toward the embryo and mesoderm away from it. It is a membrane continuous with the skin of the embryo. The outer layer or *chorion* surrounds the entire vesicle and is characterized by shaggy villi. It consists of ectoderm [trophoblast] on its peripheral surface and mesoderm within. A stalk of mesenchymal tissue surrounding the allantois extends from the embryo to the chorion. It lodges the *umbilical* (allantoic) *vessels* through which the blood of the embryo passes to the chorionic villi and back to the embryo. These villi enter into close relation with uterine mucosa, being bathed in maternal blood, and the embryo receives such nutriment as is absorbed through their walls. Human embryos of the stage C are

well known, but the youngest which have been obtained are more advanced than B; therefore the stages A and B are hypothetical.

In further development the amniotic cavity enlarges so that the amnion is in contact with the inner surface of the chorion (Fig. 344). The yolk sac and its attenuate stalk are brought close to the allantois. The mesenchymal tissue surrounding the yolk stalk and allantois and covered by a layer of ectoderm, forms the *umbilical cord*. At first it contains an extension of the body cavity around the yolk stalk but later this is obliterated by adhesions. The ectoderm of the cord is continuous distally with that of the amnion and proximally with the epidermis of the embryo. There is an abrupt transition from the skin with its capillaries to the non-vascular covering of the cord, which at birth is about 8 mm. from the abdominal wall.

Only one side of the chorionic vesicle becomes implanted upon the uterine mucosa. The villi on that side of the vesicle proliferate and constitute the *chorion frondosum*. Elsewhere the villi become scattered and low, finally disappearing; the resulting smooth part of the chorion is called the *chorion laeve*.

The appearance of a human embryo at a stage intermediate between the last two diagrams considered, is shown in Fig. 345. The greater part of the villous chorion has been cut away together with half of the thin smooth amnion, thus exposing the embryo with its umbilical cord and yolk sac.

Relation between the membranes and the uterus. That portion of the uterine mucosa against which the chorionic vesicle rests and into which its villi proliferate, is called the *decidua basalis* [serotina]. A portion which grows over the vesicle completely enclosing it is the *decidua capsularis* [reflexa]. The remainder of the mucosa is the *decidua vera* (Fig. 346). As the embryo increases in size so as to fill and distend the uterine cavity, the decidua capsularis becomes thin, degenerates, and is resorbed so that in the last half of pregnancy the chorion laeve rests directly upon the decidua vera (Fig. 346, B). The chorion frondosum together with the inseparable part of the decidua basalis into which its villi have grown, form the *placenta*. Thus the placenta consists of a uterine and a fetal portion. It is a discoid mass of vascular tissue which at birth is about

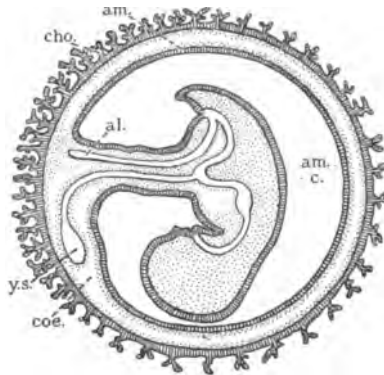

FIG. 344.—DIAGRAM OF THE FORMATION OF THE UMBILICAL CORD, LETTERED AS IN FIG. 343.

7 inches in diameter, 1 inch thick, and weighs a pound. The distal end of the cord is usually but not always inserted near its center. From the end of the cord the amnion spreads over the placenta and is lightly adherent to it; the free surface of the amnion is smooth and glistening. The



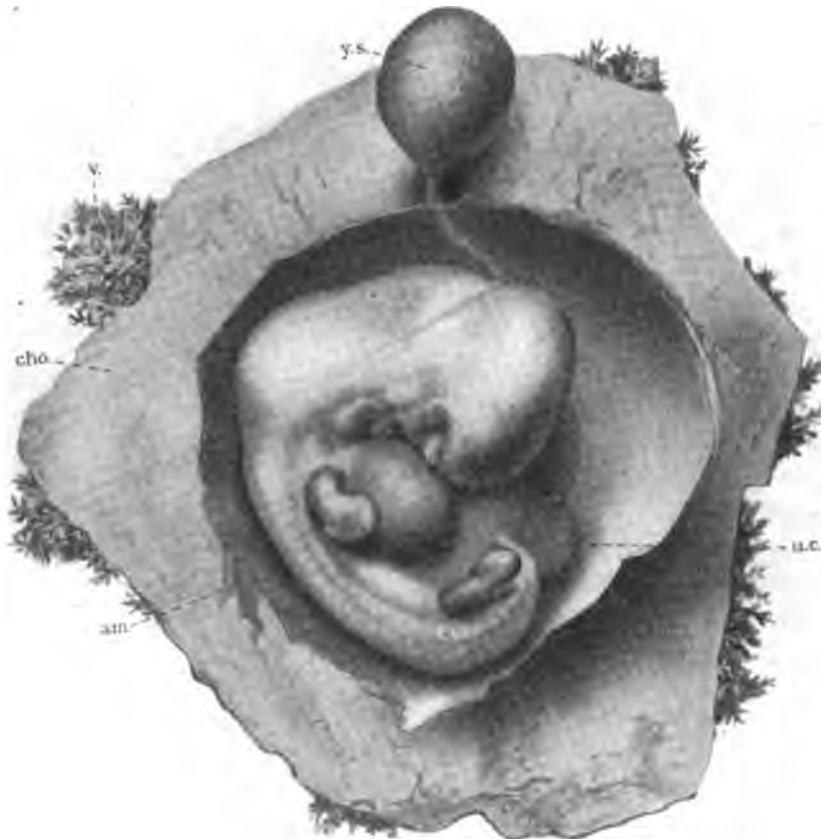

FIG. 345.—A NORMAL HUMAN EMBRYO OF 10.0 MM., REMOVED SURGICALLY WITH THE UTERUS, SIX WEEKS AFTER THE LAST MENSTRUATION.

The embryo has been exposed by cutting away most of the chorion, *cho.*, and part of the amnion, *am.*; *u.c.*, umbilical cord; *v.*, chorionic villi; *y.s.*, yolk sac.

chorion laeve, beginning at the placental margin, continues clear around the cavity of the uterus and, as before mentioned, the amnion adheres to it. The amniotic cavity is filled with fluid in which the embryo is immersed. Shortly before birth the cervix dilates and the membranes thus exposed, rupture. The amniotic fluid escapes and the child follows,

its umbilical cord extending through the vagina to the placenta. In the course of half an hour the placenta and membranes are expelled, the sac which they form being inverted in the process. Thus the smooth or amniotic surface of the placenta is exposed. The very thin membranes attached to its margin consist of amnion, chorion and fragments of decidua vera. The denuded uterine mucosa is gradually restored to its normal condition, as after menstruation. Epithelium spreads over its surface from the bases of the glands. In the following account the histology of the decidua vera and adjacent membranes will be considered first, then the placenta and finally the cord.

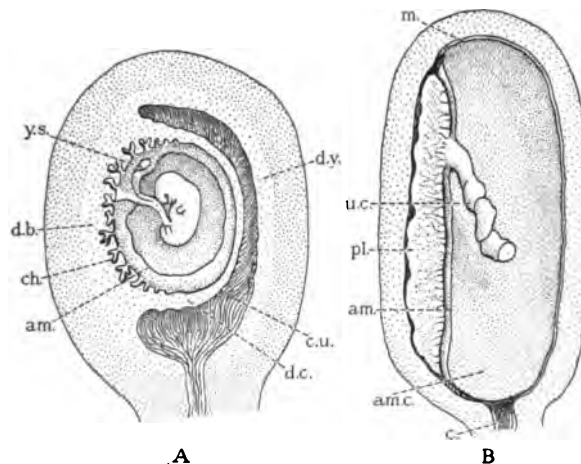

FIG. 346.—THE UTERUS AND DECIDUAL MEMBRANES IN EARLY PREGNANCY, A, AND IN LATE PREGNANCY, B. THE CORD HAS BEEN CUT AND THE EMBRYO REMOVED FROM B.

am., Amnion; am. c., amniotic cavity; c., cervix; ch., chorion; c. u., cavity of the uterus; d. b., decidua basalis; d. c., decidua capsularis; d. v., decidua vera; m., amnion and chorion laeve drawn as one line; pl., placenta; u. c., umbilical cord; y. s., yolk sac.

DECIDUA VERA, AMNION, AND CHORION LAEVE.

On the upper surface of the section Fig. 347, is seen the amnion, having its simple cuboidal or flat epithelium toward the embryo, and its mesodermic connective tissue toward the chorion. Adhesions in the form of slender strands bind it to the connective tissue of the chorion. The chorionic epithelium forms a layer over the surface of the vera; it presents slight irregularities but is without villi. The superficial uterine epithelium has degenerated; it disappeared in an earlier stage. The modified mucosa or decidua vera is divisible into a superficial *compact layer* and a deep *cavernous layer*. After the epithelium of the glands in the compact layer degenerated and was resorbed, the connective tissue came together obliterating the gland cavities. The compact layer is therefore

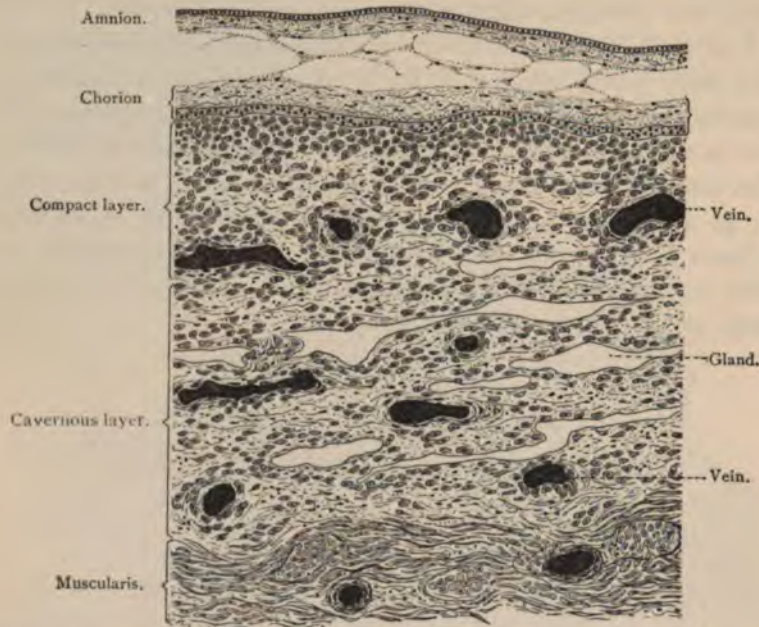

FIG. 347.—VERTICAL SECTION THROUGH THE WALL OF A UTERUS ABOUT SEVEN MONTHS PREGNANT, WITH THE FETAL MEMBRANES IN SITU. Between amnion and chorion are threads of gelatinous connective tissue. $\times 30$. (Schaper.)

without glands. The cells of the tunica propria have enlarged, and become

decidual cells (Fig. 348). These cells which occur only in pregnancy are flattened, round, oval or branched structures of large size (.03 to 0.1 mm.). Usually they contain a single nucleus but often there are two or more, and in giant forms there may be 30 or 40. The cavernous layer of the mucosa contains slender clefts parallel with the muscularis. These are glands which have been stretched laterally; some of them retain areas of normal epithelium, but in many the epithelium has degenerated and from some it has wholly disappeared. The connective tissue is but slightly modified. Throughout the decidua but especially in the superficial portion, the vessels are greatly distended.

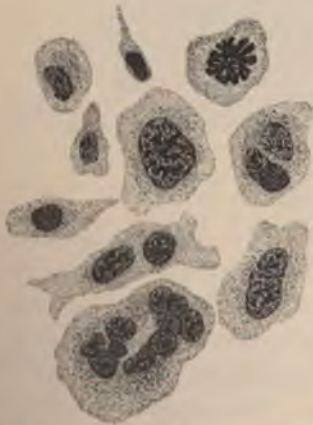

FIG. 348.—DECIDUAL CELLS FROM THE MUCOUS MEMBRANE OF A HUMAN UTERUS ABOUT SEVEN MONTHS PREGNANT. Below a "giant-cell," above to the right a cell with a karyokinetic figure. $\times 250$. (Schaper.)

PLACENTA.

The chorionic villi, the interlacing branches of which form the fetal portion of the placenta, are shaped as shown in Fig. 349. The finding of such structures in a uterine discharge or curetting is diagnostic of pregnancy. The villi in the earliest stages are composed entirely of epithelium, but they soon acquire a core of the chorionic mesenchymal tissue in which are the terminal branches of the umbilical vessels. The epithelium is very early divisible into two layers. The outer layer consists of densely staining protoplasm containing dark round or flattened nuclei. Since cell boundaries are lacking, this is called the *syncytial layer*. Mitoses are seldom seen in it. Generally its nuclei are in a single layer but they

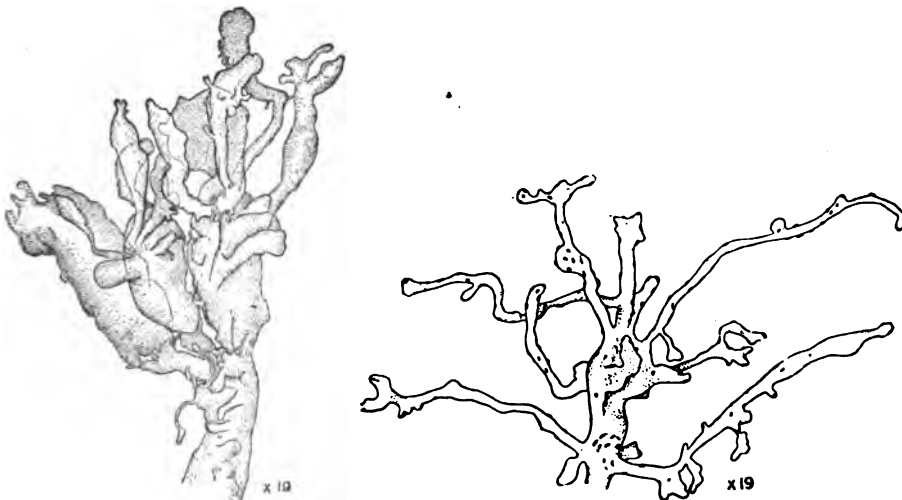

FIG. 349.—ISOLATED TERMINAL BRANCHES OF CHORIONIC VILLI; THAT ON THE LEFT IS FROM AN EMBRYO OF TWELVE WEEKS; ON THE RIGHT AT FULL TERM. (Minot.)

may accumulate in “knots” or “proliferation islands,” especially in late stages. The knots project from the surface of the villi so that in certain planes of section they appear completely detached and suggest multinucleate giant cells. The syncytial layer perhaps completely invests the villi at first, but later it is interrupted in many places.

The deeper layer of the chorionic epithelium consists of distinct cells with round nuclei and clear protoplasm. Although this is a single layer at the base of young villi, it produces great masses of cells at their tips. These columns or caps of cells in which the villi terminate, fuse with one another next the decidua, and the uterine tissue seems to be dissolved as this mass of epithelium proliferates. All the superficial epithelium of

the decidua basalis degenerates and disappears, and the distal parts of



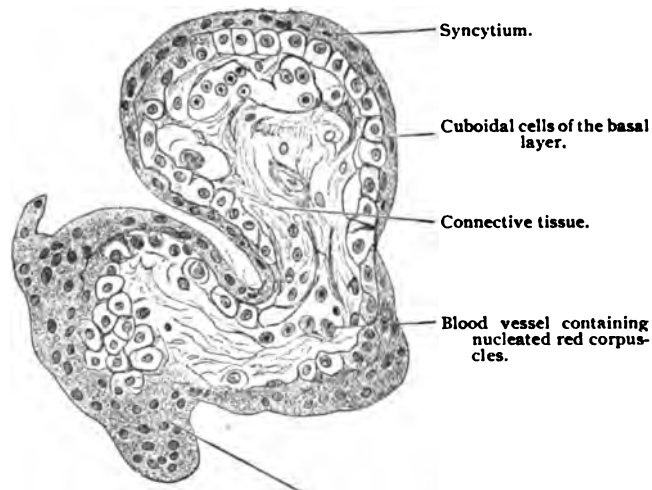

Oblique section of the epithelium.

FIG. 350.—CROSS SECTION OF A HUMAN CHORIONIC VILLUS OF THE FOURTH WEEK OF PREGNANCY.

the blood vessels in the tunica propria are destroyed. The uterine blood escapes into the intervillous spaces, bounded by the syncytium, or where this is deficient, by the basal cells. The maternal blood circulates in the

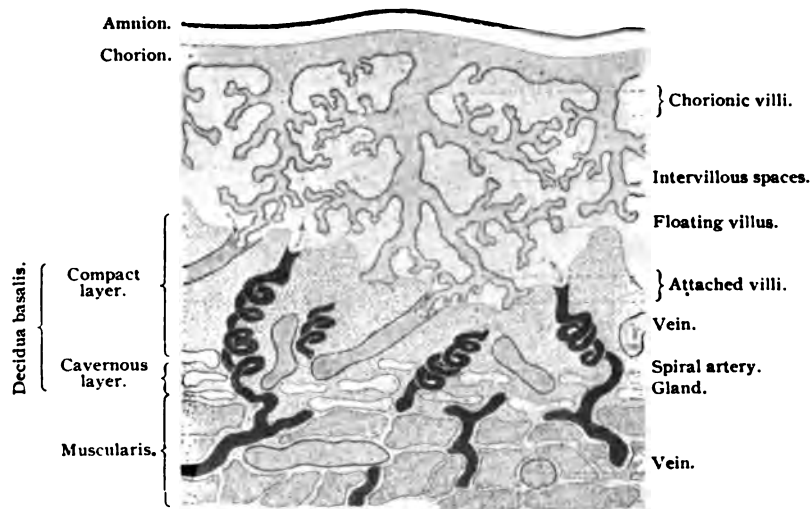

FIG. 351.—DIAGRAM OF THE HUMAN PLACENTA AT THE CLOSE OF PREGNANCY. (Schaper).

intervillous spaces as shown in the diagram Fig. 351, and does not clot.

So extraordinary is this that attempts have been made to detect an endothelial covering for the villi, but without success. (The syncytial layer has been considered endothelial or otherwise of maternal origin, but this view is not accepted.)

The placenta at birth, being an inch thick, presents in cross section a vast number of the branches of villi cut in various planes. In the villi of Fig. 352 it is seen that the epithelium is in places hardly distinguishable from the connective tissue. This thin portion may represent the basal layer and the dark clumps of nuclei scattered over its surface may arise from the syncytium, but the reverse relation of the two types of epithelium to the original layers is sometimes stated. Within the villus are the blood vessels of the embryo; their blood never mixes with the maternal

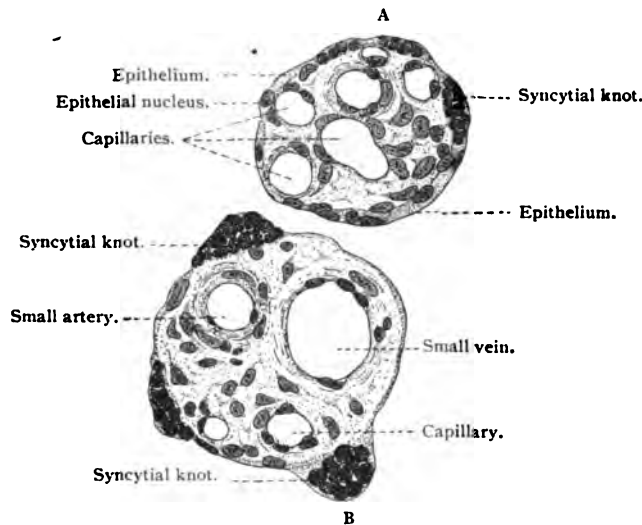

FIG. 352.—CROSS-SECTION THROUGH A SMALLER (A) AND A LARGER (B) CHORIONIC VILLUS OF A HUMAN PLACENTA AT THE END OF PREGNANCY. $\times 250$. (Schaper.)

blood which surrounds the villi, as is easily seen in the early stages when the fetal blood contains nucleated red corpuscles.

The embryonic surface of the placenta is shown in Fig. 353. Along the chorionic epithelium there are generally areas of hyaline material which stain deeply with eosin and have the appearance of fibrin. In the outer part of the placenta also, the villi may seem to terminate in hyaline masses attributable to the degeneration of the inner epithelium. The hyaline masses [canalized fibrin] are a conspicuous feature of the mature placenta.

The decidua basalis consists of compact and cavernous layers, thinner but similar to those of the vera (Fig. 354). It sends septa into the fetal part of the placenta dividing it into coarse lobes or "cotyledons."

The maternal arteries are in the septa but the veins are in the spaces between them.

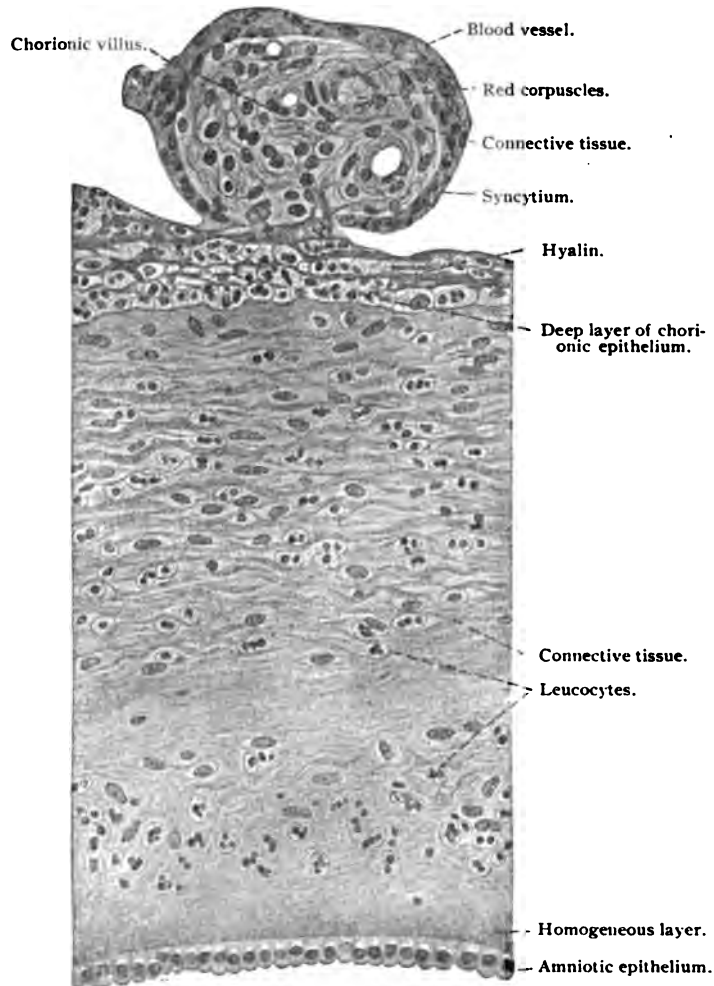

FIG. 353.—FROM A CROSS-SECTION OF A MATURE HUMAN PLACENTA. $\times 260$.

UMBILICAL CORD.

The umbilical cord is a translucent glistening white or pearly rope of tissue about two feet in length, extending from the umbilicus to the placenta. It consists of mucous tissue (p. 37) covered with epithelium and containing at birth three large blood vessels, two arteries and a vein (Fig. 355, B). The parallel arteries generally wind around the vein making sometimes forty revolutions. The surface of the cord shows corresponding spiral markings and often irregular protuberances called

false knots. (True knots, tied by the intrauterine movements of the embryo, are very rare.) There are no lymphatic vessels or capillaries



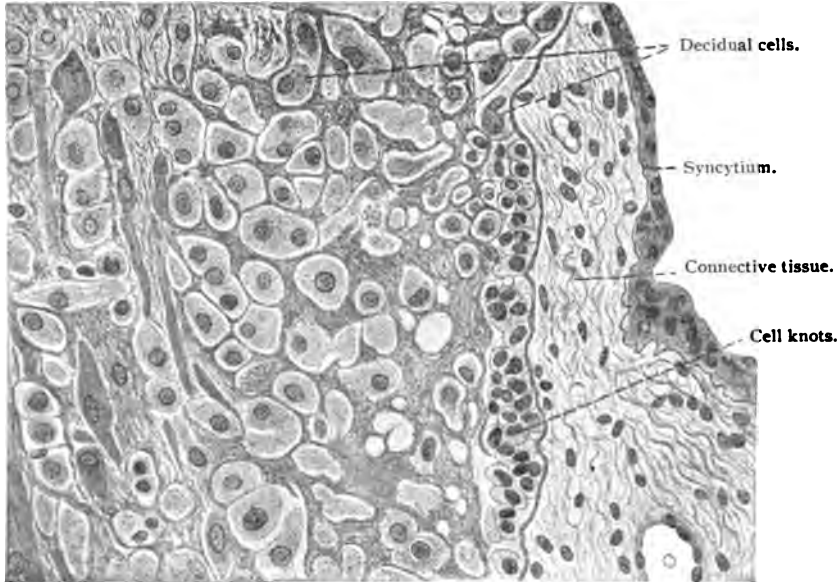

354.—FROM A CROSS SECTION OF A MATURE HUMAN PLACENTA. $\times 260$.

in the cord and the vessels do not anastomose. The arteries contain many muscle fibers but very little elastic tissue and they are usually found

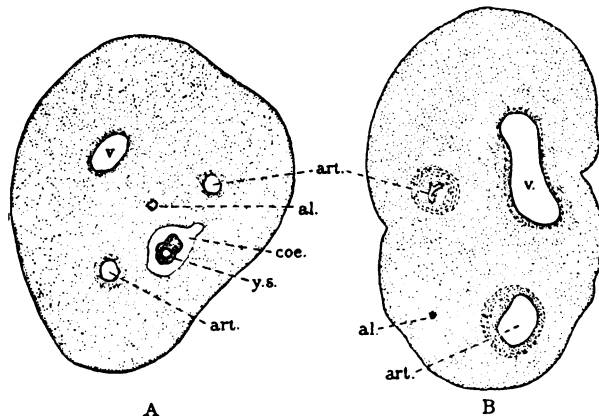

FIG. 355.—CROSS SECTIONS OF UMBILICAL CORDS. A, $\times 20$, from an embryo of 2 mos.; B, $\times 3$, at birth. al., Allantois; art., artery; coe., coelom; v., vein; y. s., yolk stalk.

collapsed in sections; their contraction is of interest since nerves have been traced into the cord for only a very short distance. The vein generally remains open.

The umbilical arteries arise within the embryo as the principal terminal branches of the aorta; parts of them in the adult are called the common iliac and hypogastric [internal iliac] arteries. They end in the capillaries of the chorionic villi. The single umbilical vein is due to a fusion of two; within the body only the left remains, passing from the umbilicus along the under surface of the liver (as the ductus venosus) to the vena cava inferior.

The *allantois* which the umbilical vessels accompany, extends the entire length of the cord as a slender tube or strand of cells. At birth it is rudimentary but may be found usually between and equidistant from the arteries. It is more conspicuous when Mallory's stain is used. Within



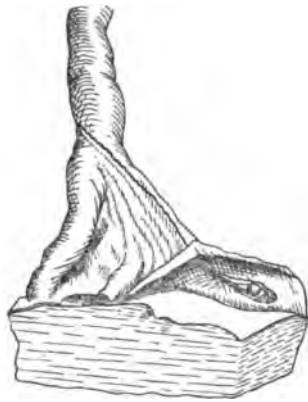

FIG. 356.—YOLK SAC AND PERSISTENT VITELLINE VESSELS, EXPOSED BY REFLECTING THE AMNION AT THE DISTAL END OF THE CORD. (Lönnberg.)



FIG. 357.—PART OF A HUMAN AMNIOTIC VILLUS. X 330.

Ep., Epitrichium; S. C., stratum corneum; S. g., stratum granulosum; S. G., stratum germinativum; M. B., homogeneous layer; F. T., fibrous tissue; A. T., areolar tissue.

the body the allantois dilates to make the bladder, and if its prolongation into the cord remains tubular, urine may escape at the umbilicus (through a "urinary fistula").

The *yolk stalk*, surrounded by an extension of the body cavity, is found in young umbilical cords (Fig. 355, A). The loop of intestine from which the yolk stalk springs may also extend into the cavity of the cord, and if it has not been drawn into the abdomen at birth, umbilical hernia results. If the cavity of the yolk stalk remains pervious the intestinal contents may escape at the umbilicus (fecal fistula). Ordinarily the stalk and its vitelline vessels, together with the coelom of the cord, have been obliterated before birth and no trace of them remains in sections of the cord.

The *yolk sac* may be found with almost every placenta, as a very small cyst adherent to the amnion in the placental area. If the distal end of the cord is gently stretched a wing-like fold appears (Fig. 356), differing from all others by containing no large vessels; the fold indicates the direction of the yolk sac which may be exposed by stripping the amnion from the chorion. It may be beyond the limits of the placenta.

Amniotic villi are irregular, flat, opaque spots on the amnion near the distal end of the cord. They are often present and may suggest a diseased condition. As seen in Fig. 357 they are areas of imperfectly developed skin; since epithelial elevations occur abundantly over the cords of certain mammals, these structures of unknown significance are probably normal.

VAGINA AND EXTERNAL GENITAL ORGANS.

The *vagina* consists of a mucosa, (submucosa), muscularis and fibrosa. Its epithelium is thick and stratified, its outer cells being squamous and easily detached. It rests upon the papillae of the tunica propria, and is thrown into coarse folds or *rugae*. Glands are absent. The tunica propria is a delicate connective tissue with few elastic fibers, containing a variable number of leucocytes. Occasionally there are solitary nodules, above which numerous leucocytes wander into the epithelium. The submucosa consists of strong elastic and looser white fibers. The muscularis includes an inner circular and a small outer longitudinal layer of smooth muscle. The fibrosa is a firm connective tissue, well supplied with elastic elements. Blood and lymphatic vessels are found in the connective tissue layers, and wide veins form a close network between the muscle bundles. There is a ganglionated plexus of nerves in the fibrosa.

The mucous membrane of the vestibule differs from that of the vagina in possessing glands. The numerous *lesser vestibular glands*, 0.5-3 mm. in diameter, produce mucus; they occur chiefly near the clitoris and the outlet of the urethra. The pair of *large vestibular glands* [Bartholin's] also produce mucus; they correspond with the bulbourethral glands in the male and are of similar structure. The hymen consists of fine fibered, vascular connective tissue covered with mucous membrane. The clitoris is a somewhat erectile body, resembling the penis. It includes two small *corpora cavernosa*. The glans clitoridis contains a thick net of veins. It is not, as in the male, at the tip of a corpus cavernosum urethrae which begins as a median bulb in the perineal region; the bulbus in the female exists as a pair of highly vascular bodies, one on either side of the vestibule. Each is called a *bulbus vestibuli*. The labia minora contain sebaceous glands, 0.2-2.0 mm. in size, which are not connected with hair follicles; they first become distinct between the third and sixth years. The labia majora have the structure of skin.

SKIN.

The skin (*cutis*) consists of an ectodermal epithelium, the *epidermis*, and a mesodermal connective tissue, the *corium* (Fig. 358). The ectoderm is at first a single layer but soon it becomes double, the outer cells



FIG. 358.—SKIN FROM THE OCCIPUT OF AN EMBRYO OF 2½ MONTHS. (After Bowen.)

The outer layer of dark cells is the *epitrichium*.

staining more deeply, and being notably larger than the inner cells. Their characteristic dome shape is seen in the figure. The outer layer has been named

the *epitrichium* since the hairs which grow up through the underlying epithelium do not penetrate it, but cause it to be cast off. The *epitrichium* has been found on the umbilical cord and in places on the amnion. It may possibly be related with the chorionic syncytium. The

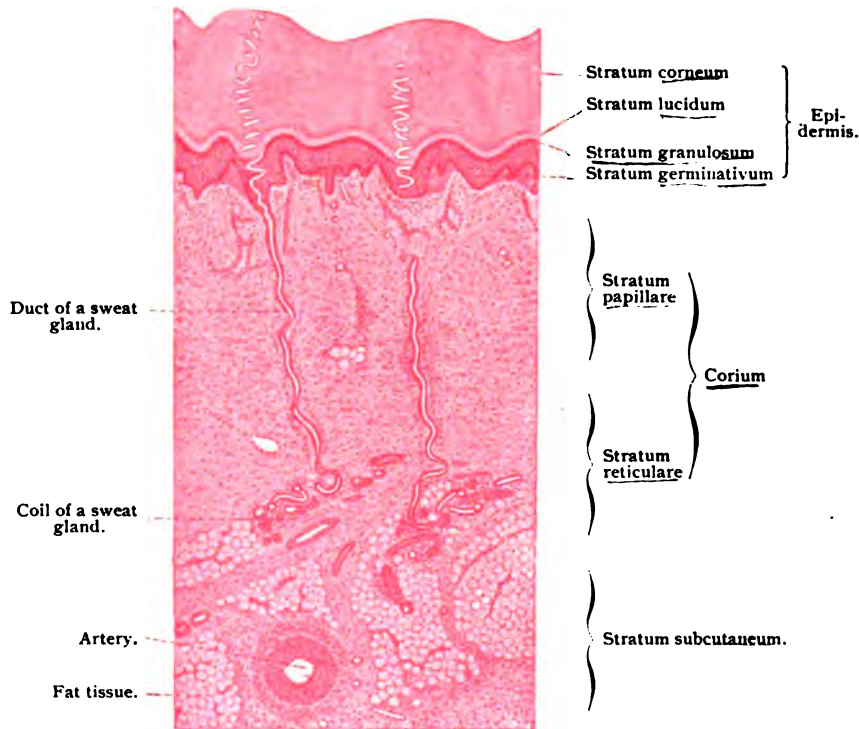

FIG. 359.—VERTICAL SECTION FROM THE SOLE OF THE FOOT OF AN ADULT. X 25.

deeper layer of ectoderm becomes stratified, and it gives rise to the hairs, nails, and enamel organs. It also produces two types of glands, the *sebaceous glands* which are usually connected with hairs, and the *sweat*

glands. These are widely distributed through the skin; locally the ectoderm forms the *mammary glands*, *ceruminous glands* of the ear, *ciliary glands* of the eyelids, and other special forms. The greater part of the surface of the skin presents many little furrows which intersect so that they bound rectangular spaces. On the palms and soles the furrows are parallel for considerable distances, being separated from one another by slender ridges along the summits of which the sweat glands open. The ridges are most highly developed over the pads of tissue at the finger tips and in the interdigital spaces at their bases. Here the tactile function is most perfect. The pads are very prominent in the embryo and correspond with the "walking pads" of carnivora. Similar structures occur on the soles.

Corium. The corium is a layer of densely interwoven bundles of connective tissue extending from the epidermis to the fatty, areolar sub-

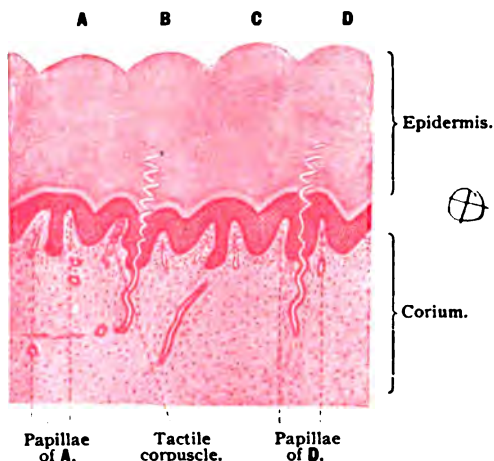

FIG. 360.—VERTICAL SECTION FROM THE SOLE OF THE FOOT OF AN ADULT, SHOWING FOUR RIDGES (A-D) WITH A PAIR OF PAPILLAE BENEATH EACH. BETWEEN THE PAPILLAE OF D IS THE DUCT OF A SWEAT GLAND. $\times 25$.

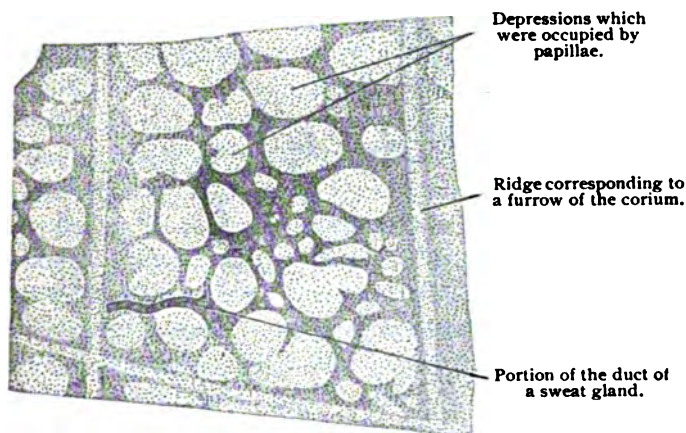

FIG. 361.—EPIDERMIS FROM THE SKIN OF THE DORSUM OF THE HUMAN FOOT, SEEN FROM THE LOWER SURFACE. $\times 120$.

cutaneous tissue (Fig. 359). Its epidermal surface exhibits *papillae* which are tallest and most numerous on the palms and soles. Their height may be 0.2 mm. In the skin of the face they are poorly developed and in old

age they tend to disappear entirely. As seen in Fig. 360 they may be definitely arranged beneath the ridges of the finger tips, forming a double row under each; the grooves between the ridges correspond with epithelial depressions between the papillae. In Fig. 361, which represents the under surface of the epidermis, the relation of the papillae to the rectangular markings may be seen. The papillae are formed of *tunica propria*, a cellular connective tissue; and each papilla contains terminal capillary loops or a tactile corpuscle (Fig. 126, p. 105). The corpuscles are most

numerous in the sensitive finger tips where they may occupy one papilla in every four.

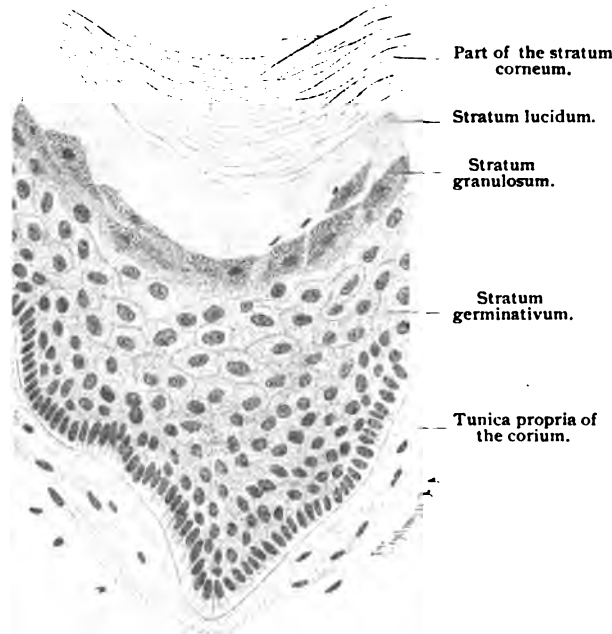

FIG. 362.—FROM A SECTION THROUGH THE SKIN OF THE SOLE OF THE FOOT OF AN ADULT MAN. X 360.

Beneath the papillae the connective tissue bundles are closely interwoven but toward the subcutaneous tissue they form a coarse network [hence the corium is sometimes divided into a stratum papillare and a deeper stratum reticulare]. The subcutaneous tissue is areolar, with large areas of fat cells;

where the fat forms a continuous layer it is called the *panniculus adiposus*. Columns of areolar tissue which extend to the hair follicles and glands of the skin, may become paths for infection from the surface to the subcutaneous tissue. The elastic fibers of the skin are said to form a subepithelial net, a thick plexus of fine fibers beneath the papillae, and layers of coarse fibers along the vessels in the deeper part of the corium and in the fascia. The subcutaneous tissue contains relatively little elastic tissue. In the skin of the face and joints, elastic elements are most abundant; in old age, throughout the skin, they decrease notably. Smooth muscle fibers constitute the arrector muscles of the hairs; as a membranous layer they occur only in the *tunica dartos* of the

scrotum, and in the nipple. Striated muscle fibers in the skin of the face represent the insertions of the muscles of expression. The vessels and nerves of the corium are described on page 327.

Epidermis. The epidermis is stratified epithelium, the many layers of which are divisible into a *stratum germinativum* and a *stratum corneum*. The former includes a basal row of columnar cells without membranes, which rest on the papillae of the corium. Although mitoses are seldom seen, these cells multiply and produce the several layers of polygonal cells which overlie them. The latter are connected by numerous slender intercellular bridges, as seen in Fig. 31, p. 30. Because of this striking feature the stratum germinativum was formerly called the stratum spinosum [and rete Malpighii]. The transition to the stratum corneum or outer layer of horny flat cells is quite abrupt, except in the thick skin of the palms and soles. An incomplete layer of coarsely granular cells may intervene. In the corneum the cells acquire a horny exoplasmic membrane; the bridges become short stiff spines; the protoplasm and nucleus are dried and shrunken and in the outermost cells the nucleus may wholly disappear. The cells become flatter toward the surface, from which they are constantly being desquamated.

The process of cornification presents a more elaborate picture in sections of the palms and soles. Passing outward from the stratum germinativum there is a darkly staining, coarsely granular layer, one or two cells thick, which is followed by a clear somewhat refractive band in which the cell outlines are indistinct. This layer seems saturated with a dense fluid formed by dissolution of the underlying granules. In haematoxyline and eosine specimens the granular layer or *stratum granulosum* is followed by a pink and then by a bluish band, which are subdivisions of the clear *stratum lucidum*. They are followed by a thick stratum corneum. Except in the palms and soles the granulosum is thin and the lucidum is absent. Chemically the coarse granules of the stratum granulosum resemble keratin (from which they differ by dissolving in caustic potash); they are therefore called kerato-hyalin granules. Their diffuse product in the stratum lucidum is named eleidin. In the corneum it becomes pareleidin, which, like fat, blackens with osmic acid, but the reaction occurs more slowly. The pareleidin is not due to fat entering the skin from oily secretions on its outer surface.)

The color of the skin is due to fine pigment granules in and between the lowest layers of epidermal cells; a few smaller granules occur in the corium. Pigmented connective tissue cells are found near the anus, but they are generally infrequent and are absent from the palms and soles. The possibility of the mesenchymal origin of epithelial pigment

is stated on page 46. It is probable that the epidermal pigment arises in the cells in which it occurs. The origin of the granules found between the epithelial cells is obscure.

NAILS.

The nails are areas of modified skin consisting of corium and epithelium. The corium consists of fibrous and elastic tissue, the bundles



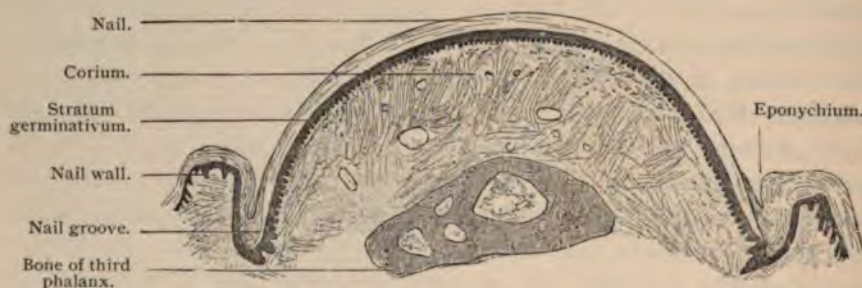

FIG. 363.—DORSAL HALF OF A CROSS SECTION OF THE THIRD PHALANX OF A CHILD. $\times 15$.
The ridges of the nail bed in cross section appear like papillae.

of which in part extend vertically from the periosteum of the phalanx to the epithelium, and in part run lengthwise of the finger. In place of papillae the corium of the nail forms narrow longitudinal ridges which are low near the root of the nail but increase in height toward its free distal border; there they abruptly give place to the papillae of the skin. At the proximal end or root of the nail the corium has tall papillae.

The epithelium consists of a *stratum germinativum* and a *stratum corneum*, but the latter corresponds with a thick stratum lucidum. In the embryo the horny substance is entirely covered by a looser layer, the *eponychium*, and this name is applied in the adult to the skin-like tissue which overlaps the root and sides of the nail (Fig. 363). The eponychium is the stratum corneum of the adjoining skin. Although the nail cells are formed by the entire underlying stratum germinativum, as is shown by the increasing thickness of the nail toward its distal edge, yet the principal production is at its proximal *root* beneath the crescentic white area, the *lunula*. The opacity of the nail at the lunula has been attributed to keratohyalin; an imperfect stratum granulosum occurs there. The pink color of the outer portion is due to blood beneath, which is seen through the transparent stratum lucidum. The cells of the nail may be separated by heating to

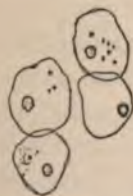

FIG. 364.—CELLS OF A HUMAN NAIL. $\times 240$.

boiling a fragment placed in a strong solution of caustic potash. The cells retain their nuclei as is seen in Fig. 364. The forward movement of the nail is due to the production of new cells from behind.

HAIR.

The hairs arise as local thickenings of the epidermis. They soon become round columns of ectodermal cells extending downward into the corium (Fig. 365). As the columns elongate the terminal portion becomes enlarged, forming the *bulb* of the hair, and a mesodermic *papilla* occupies the center of the bulb. On that side of the epithelial column which from its obliquity may be called the lower surface, there are found two swellings (Fig. 366 and 368). The outer is to become a *sebaceous gland* discharging its secretion into the epithelial column; the inner or deeper swelling is called the hair matrix and its cells, which increase by mitosis—contribute to the growth of the column. (The lower swelling is often described as the place of insertion of the arrector pili muscle.) Beginning near the bulbous the core of the column separates from the peripheral cells; the latter become the *outer sheath* of the hair. The core forms the *inner sheath* and the shaft of the hair. The cells of the shaft become cornified just above the bulbous, and they are surrounded by the inner sheath as far as the sebaceous gland. Beyond this point the inner sheath degenerates so that in later stages the distal part of the shaft is immediately surrounded by the outer sheath. As new cells are added to the hair from below, the shaft is pushed toward the surface. The central cells in the outer end of the column degenerate, thus producing a “hair canal” which is prolonged laterally in the epidermis (Fig. 369). The shaft enters the canal, breaks up the overlying epitrichium, and projects from the surface of the body (Fig. 370). That portion of the hair which remains beneath the epidermis is called its *root*. In addition to the epithelial sheaths, the root of all larger hairs possesses a *connective tissue sheath* derived from the corium. This serves for the insertion of a bundle of smooth muscle fibers which arise in connection with the elastic elements of the superficial part of the corium. Since this muscle by contraction causes the hair to stand on end it is called the *arrector pili*. Its insertion

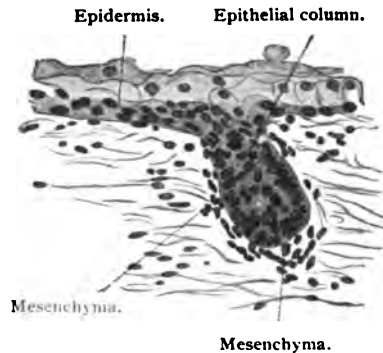

FIG. 365. — VERTICAL SECTION OF THE SKIN OF THE BACK OF A HUMAN FETUS OF FIVE MONTHS. $\times 230$.

Epidermis.

Cells of the hair canal.

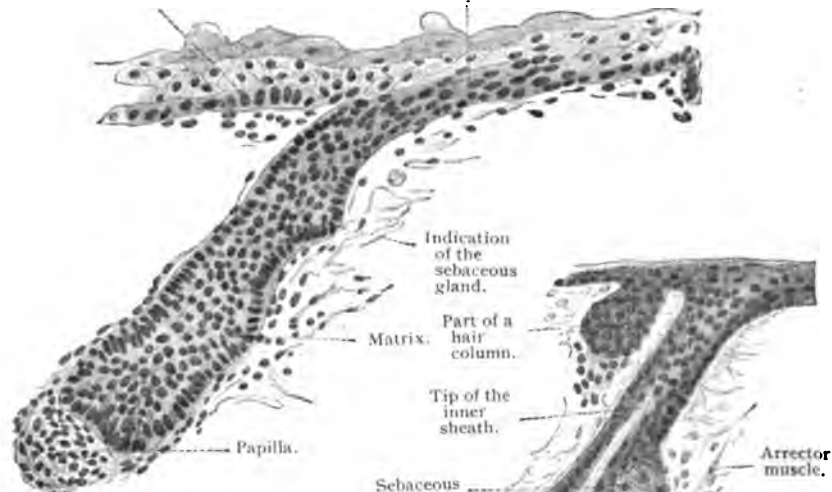

FIG. 366.—VERTICAL SECTION OF THE SKIN OF THE GLUTEAL REGION OF A HUMAN FETUS OF FIVE MONTHS. $\times 230$.

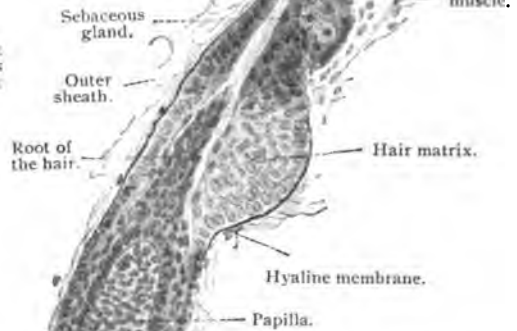

FIG. 367.—VERTICAL SECTION OF THE SKIN OF THE BACK OF A HUMAN FETUS OF FIVE AND A HALF MONTHS. $\times 230$.

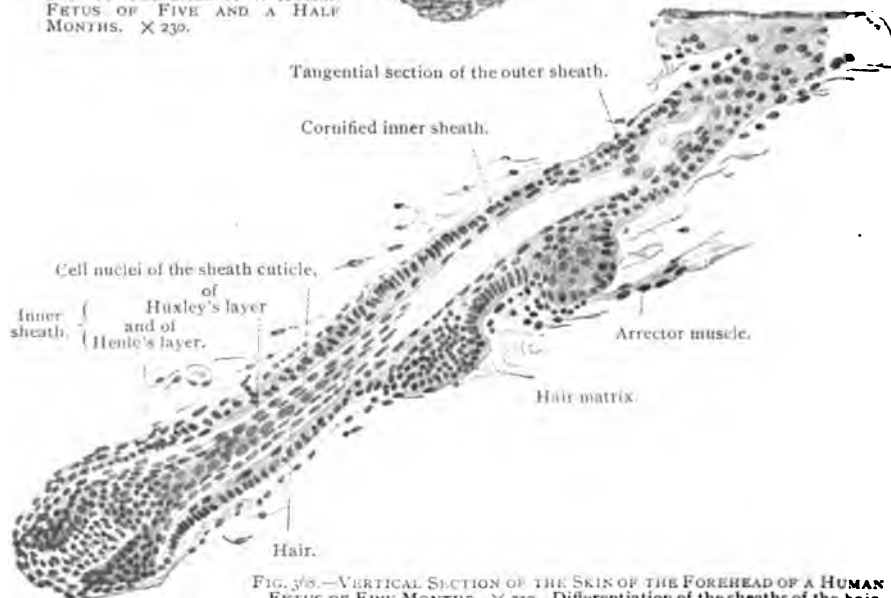

FIG. 368.—VERTICAL SECTION OF THE SKIN OF THE FOREHEAD OF A HUMAN FETUS OF FIVE MONTHS. $\times 230$. Differentiation of the sheaths of the hair.

is always below the sebaceous gland and on the lower surface of the hair as shown in Fig. 370. The hairs which cover the body of the embryo and which to a variable extent persist after birth, are soft and downy; they are known as *lanugo*. Arrector muscles are absent from the *lanugo* of the nose, cheeks and lips, and also from the eyelashes (cilia) and nasal hairs (vibrissae).

In describing the development of hairs it has been stated that a hair consists of a papilla, bulb, and shaft; and that the part of the shaft beneath

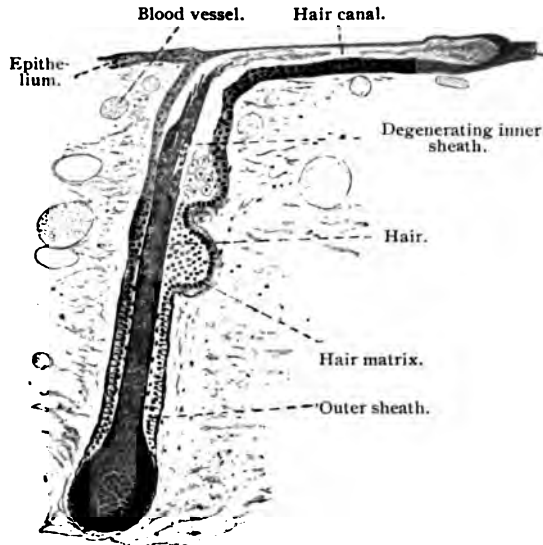

FIG. 369.—VERTICAL SECTION OF THE SKIN OF THE BACK OF A HUMAN FETUS OF FIVE AND A HALF MONTHS. $\times 120$. The staining with iron haematoxylin has made the horny parts so black their details are invisible.

the epidermis is covered with a connective tissue sheath, an outer epithelial

sheath, and below the sebaceous gland, with an inner epithelial sheath. The finer structure of the shaft and its sheaths is shown in the cross section, Fig. 371, and the longitudinal section, Fig. 372; it is described in the following paragraphs.

The *connective tissue sheath* is derived from the corium. It is found

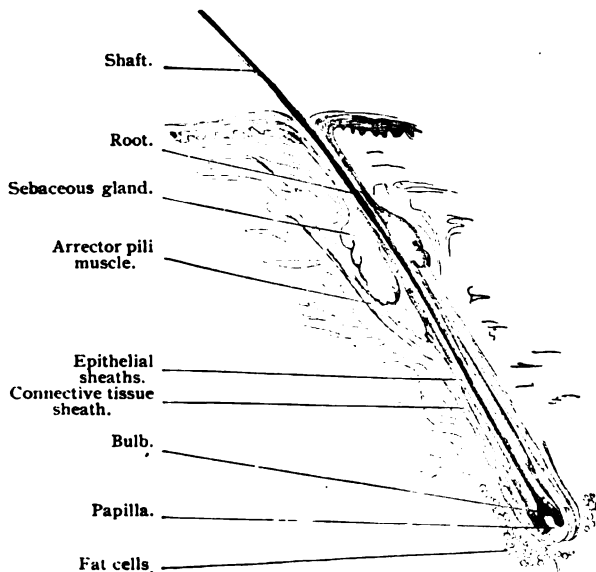

FIG. 370.—FROM A THICK SECTION OF THE HUMAN SCALP. $\times 20$.

about the larger hairs where it may be divisible into three layers. The

outer layer is a loose connective tissue with longitudinal bundles, containing elastic fibers and numerous vessels and nerves. The middle layer, which is thicker, consists of circular bundles of connective tissue without elastic fibers. The inner layer together with the basement membrane of the outer epithelial sheath may form a single, transparent *hyaline membrane*. The connective tissue portion of the membrane is sometimes longitudinally fibrous; the epithelial part is homogeneous and provided with small pores.

The *outer epithelial sheath* is an inpocketing of the epidermis. The stratum corneum extends to the sebaceous gland; the stratum granulosum continues somewhat deeper, but only a thinned stratum germinativum can be followed to the bulb.

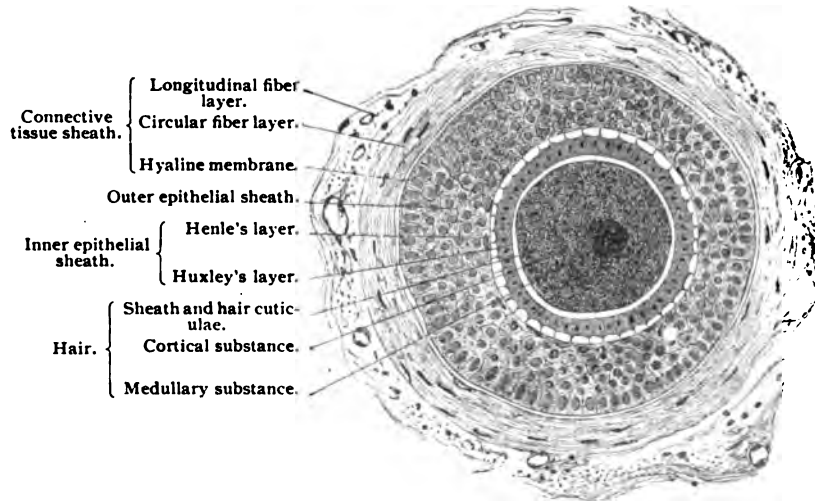

FIG. 371.—FROM A HORIZONTAL SECTION OF THE HUMAN SCALP. $\times 240$.
Cross section of a hair and its sheaths in the lower half of the root.

The *inner epithelial sheath* extends from the sebaceous gland to the bulb. It begins as a layer of cornified cells below the termination of the stratum granulosum; it is, however, not a continuation of that layer. Toward the bulb the inner sheath is divisible into three layers. The outer or Henle's layer consists of one or two rows of cells with occasional atrophic nuclei; for the most part they are non-nucleated. The middle or Huxley's layer is a row of nucleated cells, and the inner layer or cuticula of the sheath is formed of non-nucleated cornified scales. Toward the bulb both the cuticula and Henle's layer are nucleated and the three layers become indistinguishable as seen in Fig. 372. Kerato-hyalin granules which occur in Huxley's and Henle's layers extend nearer the papilla in the latter.

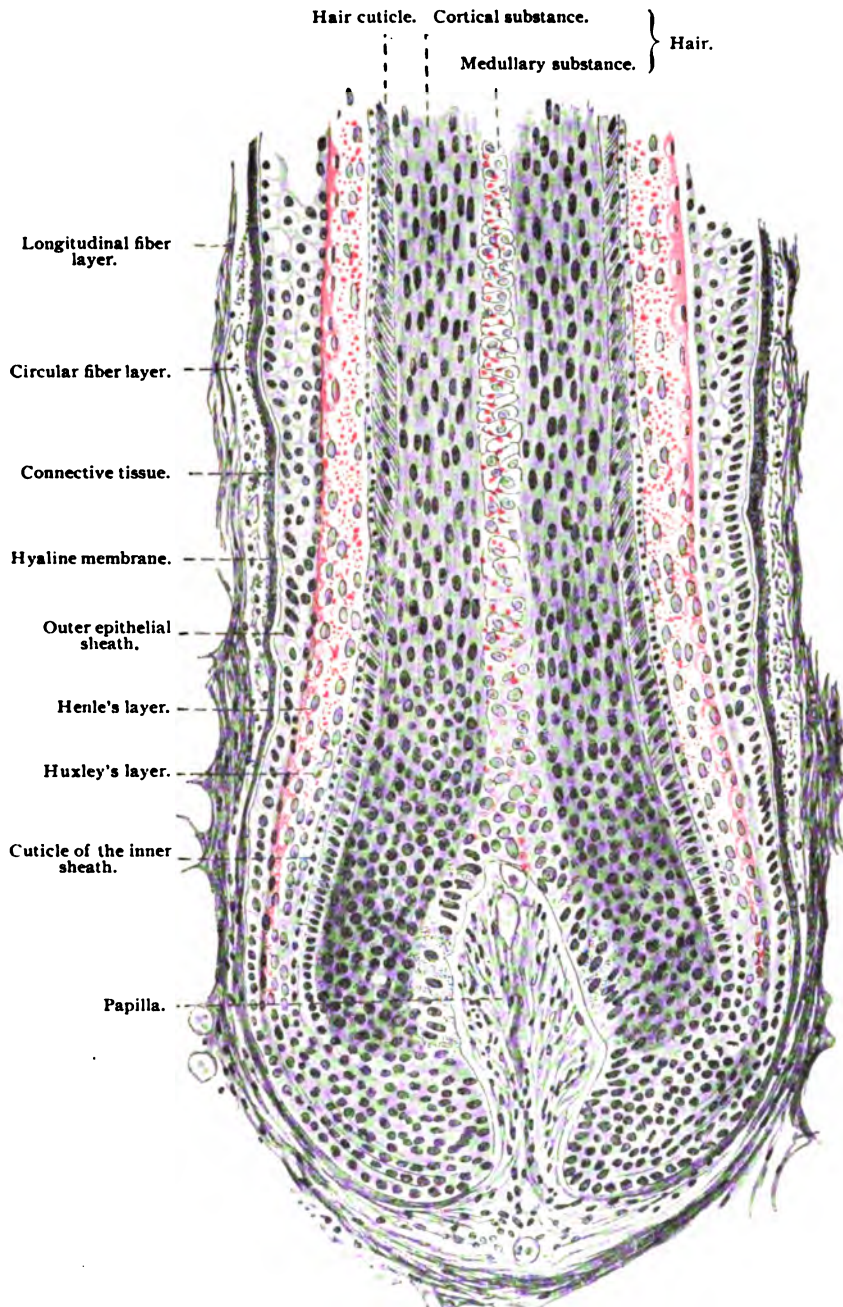

FIG. 372.—LONGITUDINAL SECTION OF THE LOWEST DIVISION OF THE ROOT OF A HAIR; the keratohyaline granules are colored red. From a vertical section of the human scalp. $\times 200$.

The *shaft* of the hair is entirely epithelial. Its surface is covered by a thin *cuticula* which is formed of transparent scales directed from the center of the shaft outward and upward, and overlapping like shingles. These are non-nucleated cornified cells. The greater portion of the shaft is included in the *cortex*. Toward the bulb the cortex consists of soft cells, but distally they become cornified, elongated and compact; their nuclei are then linear. Except in white hairs pigment occurs both between and in these cells. Very small intercellular air spaces are found in the cortex of fully developed hairs. The *medulla* when present, occupies the center

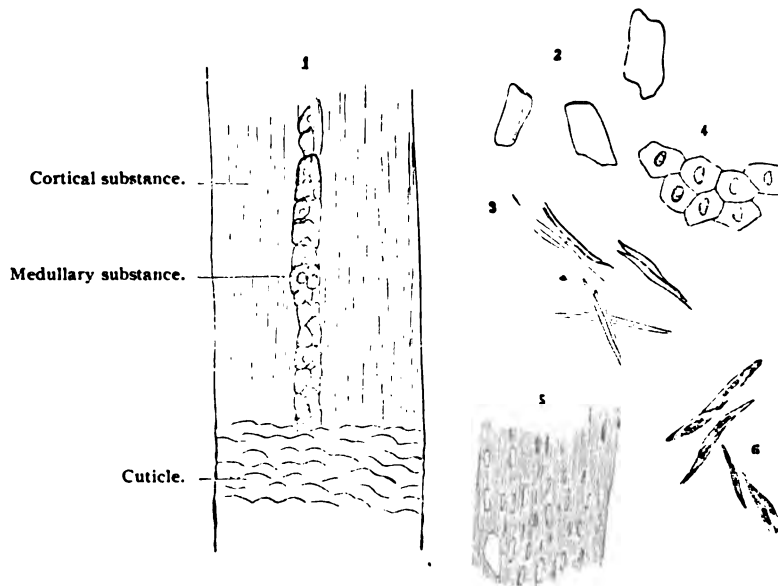

FIG. 373.—ELEMENTS OF A HUMAN HAIR AND ITS SHEATH. $\times 240$.
1, White hair; 2, scales of the cuticle; 3, cells of the cortical substance of the shaft; 4, cells of Huxley's layer; 5, cells of Henle's layer, having the appearance of a fenestrated membrane; 6, cells of the cortical substance of the root.

of the shaft. It is generally a double row of cells containing keratohyalin granules and degenerate nuclei. A medulla is found only in large hairs and it terminates before reaching their tips.

The shedding of hairs. Shortly before and after birth there is a general shedding of hair. In the adult the loss and renewal of hairs is not periodic but constant. The life of a hair in the scalp may last 1600 days. The process of removal begins with a thickening of the hyaline membrane and circular fiber sheath. The matrix ceases to produce the inner sheath and consequently the cuticula and hair. The bulbus becomes cornified, forming a solid frayed end of the shaft as seen in Figs. 375 and 376. The

increase of undifferentiated cells in the outer sheath and matrix forces the degenerating hair with its inner sheath outward (Fig. 376). The cornified bulb remains near the sebaceous gland at the outer limit of the matrix; after a variable time the hair falls out. The deep portion of the outer sheath, emptied of its hair, collapses and shortens, drawing the atrophic papilla upward. The matrix cells proliferate causing the epithelial cord to return to its former depth and a new hair develops in the old sheath. This hair in growing toward the surface may complete the expulsion of its predecessor.

FIG. 374. — FOUR STAGES IN THE SHEDDING OF A HAIR, FROM A SECTION OF THE NASAL SKIN OF 7½ MONTHS EMBRYO. X 50.
X, beginning of the new hair.

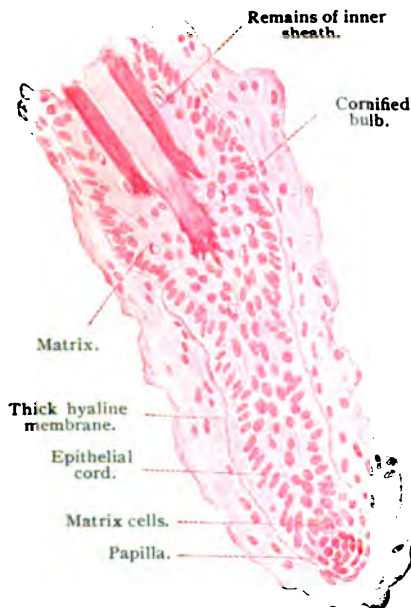

FIG. 375.—LOWER PART OF FIG. 374, A.
X 230.

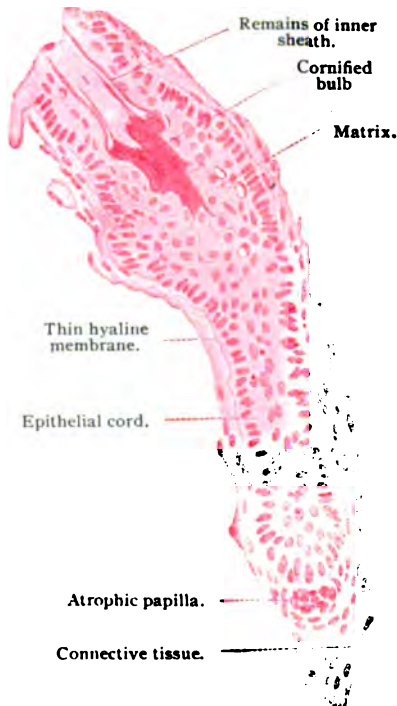

FIG. 376.—LOWER PART OF FIG. 374, B.
X 230.

SEBACEOUS GLANDS.

The sebaceous glands are simple, branched or unbranched alveolar structures situated in the superficial layer of the corium and usually appended to the sheath of a hair (Fig. 370). In connection with the lanugo, a large gland may be associated with a very small hair (Fig. 377), and in exceptional cases as at the margin of the lip or on the labia minora, they occur independently of hairs. They vary in size from 0.2 to 2.2 mm., the largest being found in the skin of the nose where the ducts are macroscopic. None are found in the palms or soles where hairs also are absent.

The short duct is a prolongation of the outer sheath of the hair and is formed of stratified epithelium, the number of layers of which decreases toward the alveoli. The alveoli consist of small cuboidal basal cells, and

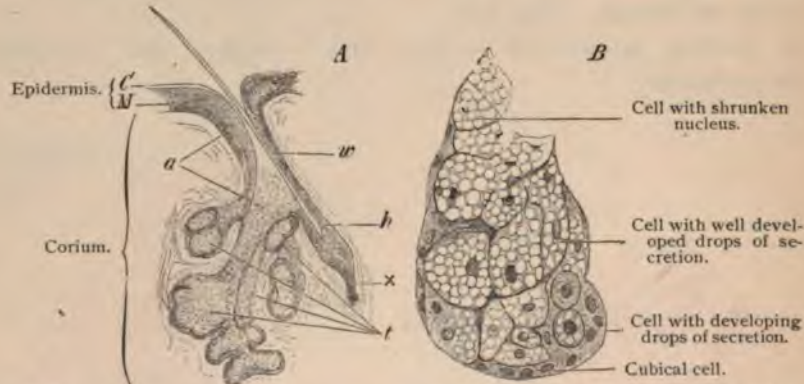

FIG. 377.—A, FROM A VERTICAL SECTION THROUGH THE ALA NASI OF A CHILD. $\times 40$. C, Stratum corneum; M, stratum germinativum; t, sebaceous gland consisting of four sacks, a, duct of the same; w, lanugo hair, about to be shed, h, sheath of the same, at the base of which a new hair, x, is forming. B, FROM A VERTICAL SECTION OF THE SKIN OF THE ALA NASI OF AN INFANT. $\times 240$. Sack of a sebaceous gland containing gland cells in various stages of secretion.

of large rounded inner cells in all stages of fatty metamorphosis. As the cell becomes full of vacuoles the nucleus degenerates, and the cell is cast off with its contained secretion. This in life is a semi-fluid material composed of fat and broken down cells.

Glandulae praeputiales are sebaceous glands without hairs which are sometimes, but not always, found on the glans and praeputium penis. The designation "Tyson's glands" is not justified since Tyson described the epithelial pockets $\frac{1}{2}$ to 1 cm. long which regularly occur near the frenulum praeputii. Praeputial glands and crypts are not found in the embryo. The praeputium is united to the outer surface of the glans by an epithelial mass, which often persists after birth and is broken up by the formation of concentric epithelial pearls. Glands and crypts are absent from the praeputium and glans clitoridis.

SWEAT GLANDS.

The *glandulae sudoriparæ* are long unbranched tubes terminating in a simple coil (described by Oliver Wendell Holmes as resembling a fairy's intestine, Fig. 378). The coil is found in the deep part of the corium or in the subcutaneous tissue (Fig. 359). The duct pursues a straight or somewhat tortuous course to the epidermis which it enters between the connective tissue papillae. Within the epidermis its spiral windings are pronounced; it ends in a pore which may be detected macroscopically.

The epithelium of the ducts consists of two or three layers of cuboidal cells; it has an inner cuticula, and an outer basement membrane covered by longitudinal connective tissue fibers. Within the epidermis its walls are made of cells of the strata through which it passes. The secretory portion of the gland (3.0 mm. long according to Huber) forms about three-fourths of the coil, the duct constituting the remainder. The secretory epithelium is a simple layer of cells, varying from low cuboidal to columnar according to the amount of secretion which they contain. Those filled with secretion present granules, some of which are pigment and fat. The product is eliminated through intra- and intercellular secretory capillaries.



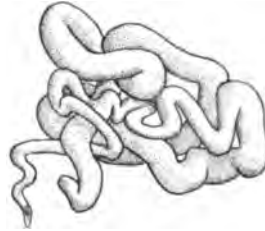

FIG. 378.—MODEL OF THE COILED PART OF A SWEAT GLAND FROM THE SOLE OF THE FOOT. (After Huber.)

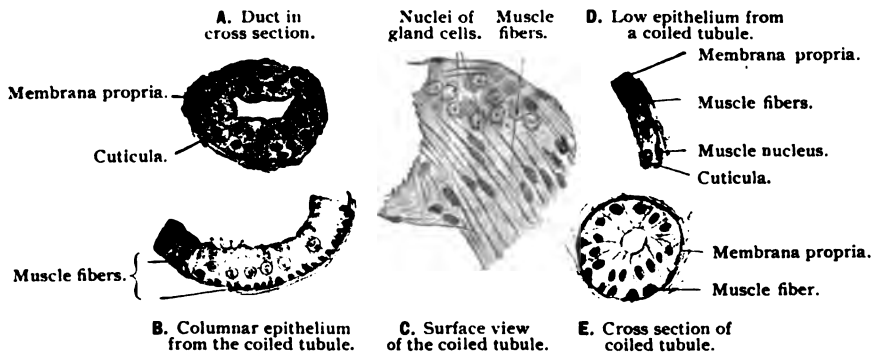

FIG. 379.—A-D, FROM A SECTION OF THE SKIN OF THE AXILLA; E, FROM THE FINGER TIP OF A MAN OF 23 YEARS. $\times 230$. E is not a true cross section.

It is ordinarily a fatty fluid for oiling the skin, but it becomes the watery sweat under the influence of the nerves. The gland cells are not destroyed by either form of activity. The secretory tubule is surrounded by a distinct basement membrane, within which there is a row of small longitudinally elongated cells described as muscle fibers. They do not form

a complete membrane, and they appear as a continuation of the basal layer of cells of the ducts.

Sweat glands are distributed over the entire skin except that of the glans and the inner layer of the praeputium penis. They are most numer-

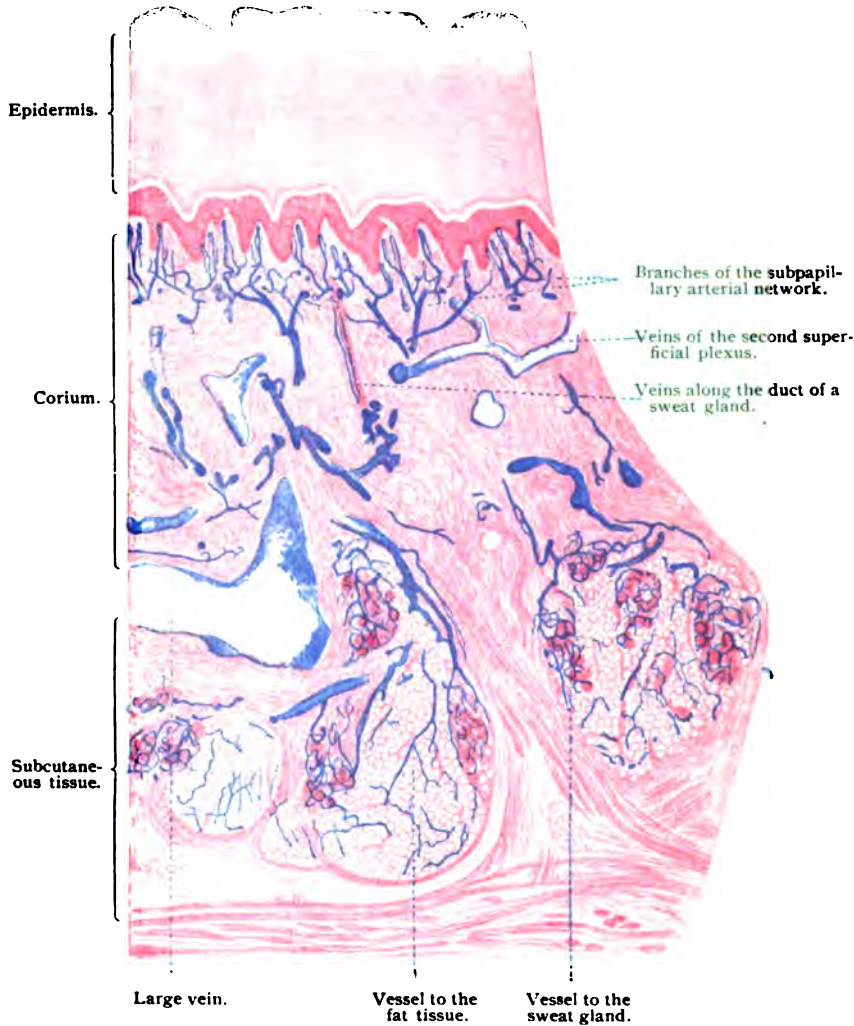

FIG. 380.—PART OF A VERTICAL SECTION OF THE INJECTED SKIN OF THE SOLE OF THE FOOT. X 20.
The veins are not completely filled by the injection.

ous in the palms and soles. In the axilla there are large forms with 30 mm. of coiled tube. They acquire their large size at puberty and have been considered as sexual "odoriferous" glands. In the vicinity of the anus there are branched sweat glands, and large unbranched "circum-anal glands" together with other modified forms.

VESSELS AND NERVES OF THE SKIN.

The arteries proceed from a network above the fascia and branch as they ascend toward the surface of the skin. Their branches anastomose, forming a horizontal plexus in the lower portion of the corium. From this plexus branches extend to the lobules of fat and to the coils of the sweat glands, about which they form "baskets" of capillaries. Other branches pass to the superficial part of the corium where they again anastomose before sending terminal arteries into the papillae. The superficial plexus is called subpapillary, and from it the branches to the sebaceous glands and hair sheaths are derived. The papilla of a hair receives an independent branch. The veins which receive the blood from the superficial capillaries form a plexus immediately beneath the papillae, and sometimes another just below the first and connected with it. The veins from these plexuses accompany the arteries and the ducts of the sweat glands to the deeper part of the corium, where they branch freely, receiving the veins from the fat lobules and sweat glands. Larger veins continue into the subcutaneous tissue where the main channels receive specific names.

The *lymphatic vessels* form a fine meshed plexus of narrow vessels beneath the subpapillary network of blood vessels. It empties into a wide meshed subcutaneous plexus. There are lymphatic vessels around the hair sheaths and both sorts of glands.

The *nerves* form a wide meshed plexus in the deep subcutaneous tissue, and secondary plexuses as they ascend through the skin. The sympathetic, non-medullated nerves supply the numerous vessels, the arrector pili muscles, and the sweat glands; an epilamellar plexus outside of the basement membrane sends branches through the membrane to terminate in contact with the gland cells. Medullated sensory nerves end in the various corpuscles already described (page 105), and in free terminations, some being intraepithelial. Medullated fibers to the hairs lose their myelin and form elongated free endings with terminal enlargements in contact with the hyaline membrane. (The nerves to the tactile hairs of some animals penetrate the hyaline membrane and terminate in tactile menisci among the cells of the outer sheath.) There are no nerves in the hair papilla. The corium beneath the nails is rich in medullated nerves, the non-medullated endings of which enter the Golgi-Mazzoni type of lamellar corpuscle (having a large core and few lamellae), or they form knots which are without capsules. Elsewhere the skin contains tactile corpuscles in its papillae and lamellar corpuscles in the subcutaneous tissue, together with free endings in the corium and epidermis (as far out as the stratum granulosum).

MAMMARY GLANDS.

milk line-

anastomosing

In young mammalian embryos generally, the mammary glands are first indicated by a thickened line of ectoderm extending from the axilla to the groin. Later much of the line disappears, leaving a succession of nodular thickenings corresponding with the nipples. In some mammals this row of nipples remains, in others only the inguinal thickenings, and in still others only those toward the axilla. Thus in man there is normally only one nipple on each side. In an embryo of 25 cms. (Fig. 381) several solid cords have grown out from the ectodermal proliferation. There are ultimately from 15 to 20 of these in each breast and they branch as they extend through the connective tissue. At birth the nipple has become everted, making an elevation, and at that time the glands in either sex may discharge a little milky secretion similar to the *colostrum* which

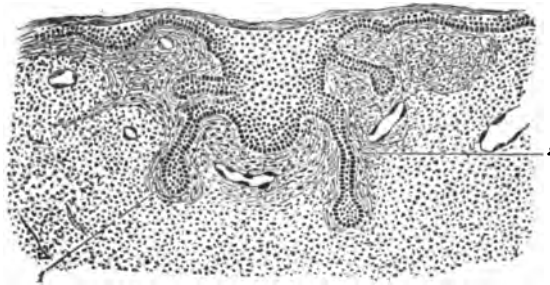

FIG. 381.—SECTION THROUGH THE MAMMARY GLAND OF AN EMBRYO OF 25 CMS.
1, Connective tissue of the gland. (After Basch, from McMurrich.)

precedes lactation. The glands grow in both sexes until puberty, when those in the male atrophy and only the main ducts persist. In the female enlarged terminal alveoli are scarcely evident until pregnancy. The glands until then are discoid masses of connective tissue and fat cells, showing in sections small scattered groups of duct-like tubes.

Toward the end of pregnancy each of the 15 or 20 branched glands forms a mammary lobe and its alveolo-tubular end pieces are grouped in lobules. The secretory epithelium is a simple cuboidal or flattened layer in which fat accumulates at the seventh or eighth month. It first appears as granules at the basal end of the cell, where it is received in combination from the surrounding tissue. This fat is not produced by the gland cell. The lumen of the alveoli contains leucocytes which have passed between the epithelial cells, from the connective tissue. Some of them degenerate; others receive fat from the gland cells, either in combination, or in drops which are devoured by phagocytic action. The fatty leucocytes

grow to considerable size and are called colostrum corpuscles. (Beneath the alveolar epithelium there are basal or basket cells which have been compared with the muscle fibers of sweat glands.) A basement membrane separates them from the connective tissue which contains many mononuclear leucocytes and eosinophilic cells.

Tunica propria.

After the birth of the child the gland cells become larger and are filled with stainable secretory granules and fat droplets; the latter are near the lumen and are often larger than the nucleus (Fig. 383). After two days of lactation some of the gland cells are flat and empty of secretion. Others are tall columnar, with a rounded border toward the lumen;

Branch of an excretory duct.

Connective tissue.

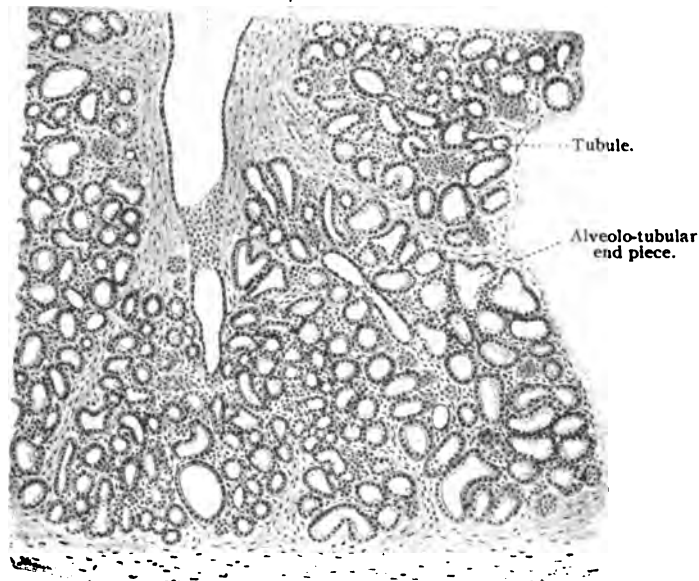

FIG. 382.—SECTION OF A HUMAN MAMMARY GLAND AT THE PERIOD OF LACTATION. X 50.

often they contain two nuclei. (The fat within them is not a degeneration as in sebaceous glands, nor a secretion produced by the nucleus; it is a product of protoplasmic activity, and may fill the cell several times before it perishes.) Transitions between the low empty cells and the columnar forms occur, but mitoses are absent from the lactating gland. Mitotic divisions are numerous during pregnancy.

(Milk consists of fat droplets, 2–5 μ in diameter, floating in a clear fluid containing nuclein derived from degenerating nuclei, and occasionally a leucocyte or colostrum corpuscle.) The interstitial connective tissue, greatly reduced by the enlarged glands, also contains very few leucocytes and eosinophilic cells.

At the end of lactation the connective tissue increases and the leucocytes reappear; as during pregnancy, they form colostrum corpuscles. The lobules become smaller and the alveoli begin to disappear. In old persons all the end pieces and lobules have gone and only the ducts remain.



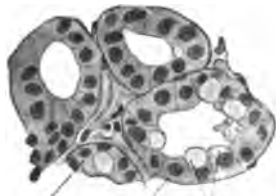

Gland cell. Membrana propria. Oil drops.

FIG. 383.—FROM A SECTION OF THE MAMMARY GLAND OF A NURSING WOMAN. X 250.

The ducts are lined with simple columnar epithelium, surrounded by a basement membrane and generally by circular connective tissue bundles. Toward the nipple each duct forms a considerable spindle shaped dilatation, the sinus lactiferus. The epithelium of the outer part of the ducts is stratified and squamous.

The skin of the nipple and of the areola at its base contains pigment in the deepest layers of its epidermis. The corium forms tall papillae and contains smooth muscle fibers, some of which extend vertically through the nipple and others are circularly arranged around the ducts. There are tactile corpuscles in the nipple, which becomes rapidly elevated upon irritation, due to muscular rather than to vascular action. There are many sweat and sebaceous glands in the areola and occasional rudimen-

[dim. 4 area] ... Cuckoo 9: Khina boy.

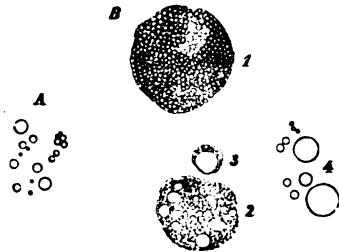

FIG. 384.—A., MILK GLOBULES FROM HUMAN MILK. X 500. B., ELEMENTS OF THE COLOSTRUM OF A PREGNANT WOMAN. X 500.

1, Cell containing uncolored fat globules; 2, cell containing minute colored fat globules; 3, leucocyte; 4, milk globules.



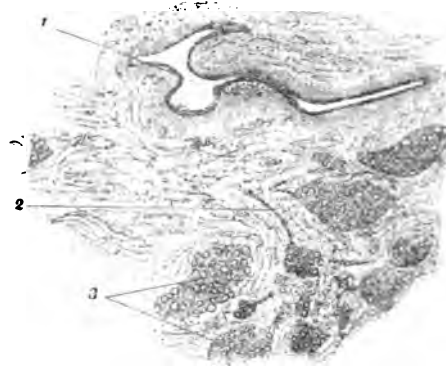

FIG. 385.—FROM A THICK SECTION OF THE MAMMARY GLAND OF A WOMAN LAST PREGNANT TWO YEARS BEFORE. X 50.

1, Large excretory duct; 2, small excretory duct; 3, gland lobules, separated from one another by connective tissue.

tary hairs. The areolar glands [of Montgomery] are branched tubular glands having a lactiferous sinus and otherwise resembling the constituent mammary glands. Their funnel shaped outlets are surrounded by large sebaceous glands. The areolar glands are regarded as transitions between sweat glands and mammary glands.

Blood vessels enter the breast from several sources and form capillaries around the alveoli. Lymphatic vessels are found in the areola, around the sinuses, and in the interlobular tissue. The collecting vessels pass chiefly toward the axilla; a few penetrate the intercostal spaces toward the sternum. The nerves are like those of sweat glands.

SUPRARENAL GLANDS.

The suprarenal glands are two flattened masses of strands of cells, without lumen or ducts, situated in the retroperitoneal tissue above the kidneys. The right is generally described as triangular and the left as crescentic. They are between one and two inches long, not quite so wide, and about a quarter of an inch thick. On section they present macroscopically a yellowish *cortical substance* which becomes dark brown toward the center of the gland. (In the thicker portions there is a vascular medullary substance also dark colored, related to the cortex as seen in Fig. 386.) In many lobes the medulla is lacking so that the deep portions of the cortex of the two sides are in contact. The suprarenal glands produce a secretion received by the blood (some have said by the lymphatic vessels also). (Death follows the removal of the glands, and their pathological conditions may be fatal. Intravenous injection of suprarenal extract causes a great rise in blood pressure.)

The development of the suprarenal gland indicates a radical difference between the cortex and medulla. In the sharks these components form separate organs. The interrenal gland which corresponds with the cortex, consists of cords of mesodermal cells and has apparently a sinusoidal circulation. The medulla is represented by a peculiar development of the sympathetic ganglia. (In mammals the medulla likewise arises by the development of *chromaffine cells* in relation with the sympathetic nerves. The position of the involved nerves, between the aorta and the Wolffian body, is shown in Fig. 276, C, page 245. The sympathetic portion of the gland becomes surrounded by dense mesenchyma in which the cords of the cortex are differentiated.) Opinions are divided as to whether this mesenchyma is derived from the Wolffian body or from the coelomic epithelium. As the kidneys attain their permanent position the suprarenal glands are found above them; they are structurally as independent of the kidneys as are the liver and spleen.



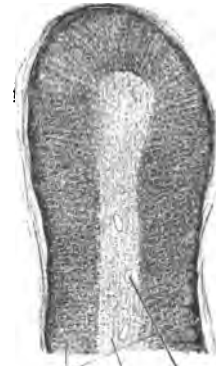

Cortex. Medulla. Vein.

FIG. 386.—SECTION OF THE SUPRARENAL BODY OF A CHILD. $\times 15$.

The *cortical substance* consists of cuboidal cells which in the outermost zone are arranged in rounded masses; in the middle zone they form cylindrical columns; and in the deepest layer the cords unite in an irregular network. (The cortex is therefore divided into a *zona glomerulosa*, *zona fasciculata* and *zona reticularis* (Fig. 387).) The cells of the cortex are about $15\ \mu$ in diameter and contain fat droplets causing the macroscopic yellow appearance. (The drops are especially large in the *zona fasciculata* (Fig. 388), and are small or even absent in the *zona reticularis*.) The dark brown color of the latter is due to pigment which becomes con-

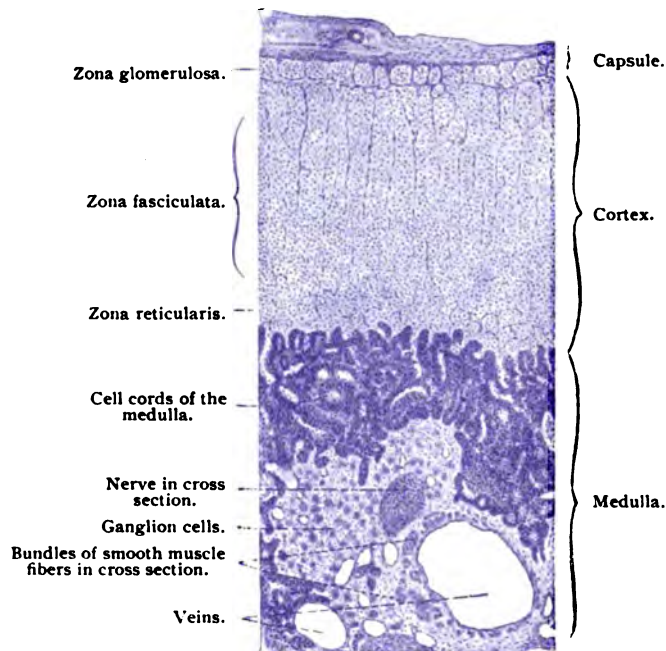

FIG. 387.—SECTION OF A HUMAN SUPRARENAL GLAND. $\times 50$.

spicuous only in the adult. Besides vacuoles the protoplasm of the outer cells contains granules; the nuclei of the glomerular zone may be denser than those of the fascicular layer. The cell columns are in close relation with the endothelium of the blood vessels. They have no basement membrane, and are separated from the vessels by a very slight amount of reticular tissue.

The *medullary substance* consists of chromaffine cells arranged in elongated strands which unite and form a network. The cells are very delicate and easily become stellate by shrinkage even in well fixed preparations. They have round nuclei and granular protoplasm but their specific

characteristic is an affinity for chromic acid or chromium salts, by which they are colored brown. (Similar cells occur in some sympathetic ganglia and in the glomus caroticum.)

The *capsule* of the suprarenal glands is connective tissue, said to contain smooth muscle fibers, blood and lymphatic vessels, nerves and small ganglia. It sends prolongations into the interior. Elastic fibers are found in the medulla but they are very few or absent in the cortex.

The *arteries* divide in the capsule into many small branches which penetrate the cortex and there form a long-meshed capillary network; toward and within the medulla the meshes become round. Some arteries pass directly from the capsule to the medulla, without branching in the cortex.

The larger of the numerous veins which arise in the medulla are accompanied by longitudinal bundles of smooth muscle fibers. Before leaving at the *hilus* they unite to form the *suprarenal vein*. (Lymphatic vessels have been recorded in the capsule and medulla.)

The numerous mostly non-medullated nerves, of which a human suprarenal gland receives about thirty small bundles, proceed chiefly from the coeliac plexus and pass with the arteries from the capsule

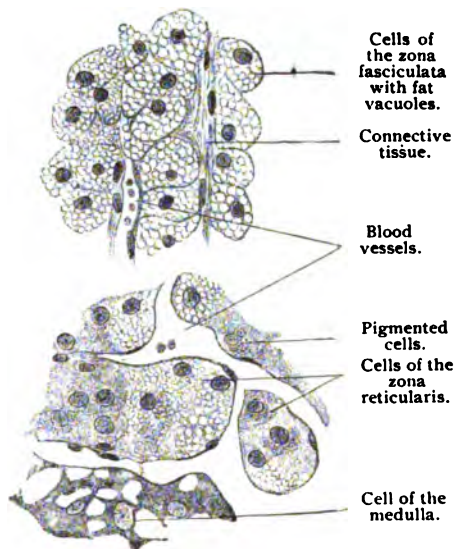

FIG. 388. — FROM A SECTION OF THE SUPRARENAL GLAND OF AN ADULT. $\times 360$.

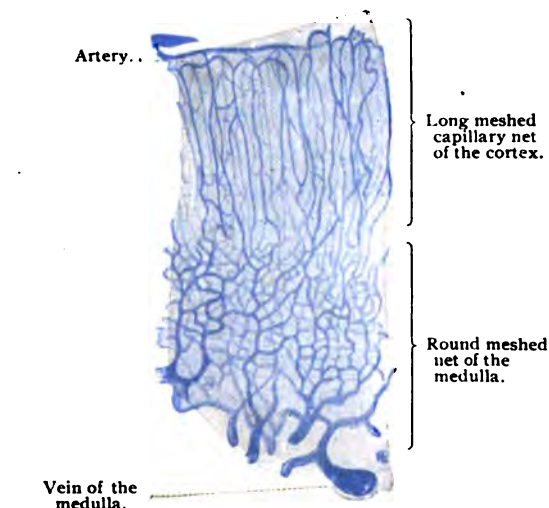

FIG. 389. — FROM AN INJECTED SECTION OF THE SUPRARENAL GLAND OF A CHILD. $\times 50$.

into the medulla. Branches from the plexus in the capsule descend between the cell groups of the cortex and terminate on the surface of the cells in the two outer zones; they do not enter between the separate cells. The plexus in the zona reticularis is more abundant, but here also only groups of cells are supplied. (In the medulla the nerves are extraordinarily abundant and each cell is surrounded by fibers.) Groups of sympathetic ganglion cells may be found, but these rarely occur in the cortex. A part of the nerves terminate in the walls of the vessels.

In the vicinity of the ductus deferens and in the broad ligament of the uterus, suprarenal bodies may occur, consisting only of cortical substance. Groups of chromaffine cells have been found in relation with the parophoron and paradidymis.

BRAIN AND SENSE ORGANS.

BRAIN.

DEVELOPMENT AND GENERAL ANATOMY.

In a previous section the formation of the medullary tube from the primitive ectoderm has been described, and it has been stated that the posterior portion of the tube becomes the spinal cord and that the anterior portion forms the brain. In a human embryo of 4.0 mm., the tube still opens freely through a large anterior neuropore, the extent of its connection with the epidermal ectoderm being indicated in Fig. 390, A. The tube has become bent in two places; the posterior or neck bend is near the junction of the cord and brain, the line of separation between which must be arbitrarily drawn both in the embryo and in the adult; the anterior or head bend occurs in a part of the tube called the *mid-brain* (*mesencephalon*). In front of the mid-brain is the *fore-brain* (*prosencephalon*) and behind it is the *hind-brain* (*rhombencephalon*). The entire brain is therefore divided into fore-brain, mid-brain, and hind-brain. In an early stage the fore-brain produces two lateral outpocketings, one on either side, called the optic vesicles. Each expands distally to form the retina of an eye and its connection with the fore-brain becomes reduced to a slender stalk. In later stages the depression on the inner wall of the brain which marks the position of the stalk is called the *optic recess*.

The hind-brain soon becomes rhomboid or kite-shaped as seen from its dorsal surface. This is due to a widening of the cavity of the medullary tube; its lateral walls spread apart and the roof plate becomes thin and transparent. The dilated cavity of the hind-brain is called the *fourth ventricle*; the cavity of the mid-brain in the adult is a slender passage called the *aqueduct* [of Sylvius]; it becomes vertically expanded in the

fore-brain to form the *third ventricle*. These two ventricles and the aqueduct are continuous with the central canal of the spinal cord and represent the original cavity of the medullary tube.

In an embryo of 10 mm. (Fig. 390, B) the hind-brain may be subdivided into the *myelencephalon* posteriorly and the *metencephalon* anteriorly. The constriction between the hind-brain and mid-brain is called the *isthmus*. The *mesencephalon* remains undivided; the fore-brain is represented by the *diencephalon* posteriorly and the *telencephalon* anteriorly. Thus there are six fundamental subdivisions of the brain. Their further development is illustrated in the median sagittal sections of the brain, Figs. 392 and 393, and may be briefly described as follows.

The myelencephalon becomes the *medulla oblongata*. It transmits the fibers passing between the cord and the brain; it receives the sensory roots of the *vagus* and *glossopharyngeal* nerves and contains the groups of cell bodies from which their lateral roots arise [the lateral root of the *vagus* being called the accessory nerve]. It also contains the cell bodies from which arise the ventral roots which make the *hypoglossal nerve*. (These nerves are shown in Fig. 113, p. 96, and in Fig. 391, B.) The medulla also includes groups of cell bodies, the processes of which do not leave the central nervous system. Such groups are called *nuclei*; the gray substance in most of the ventral portion of the brain is in the form of separate nuclei and not in continuous columns as in the cord.

The metencephalon produces the *pons* ventrally and the *cerebellum* dorsally. The pons receives the sensory roots of the *trigeminal*, *intermediate* and *acoustic* nerves; it gives rise to the lateral roots of the tri-

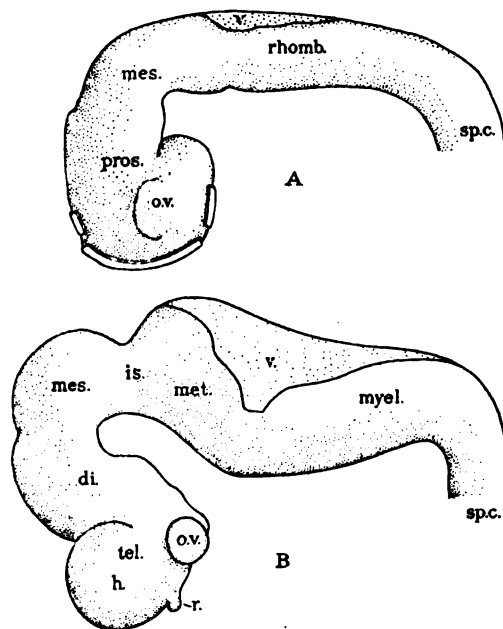

FIG. 390.—A, THE BRAIN OF A 4.0 MM. HUMAN EMBRYO (after Bremer); B, THE BRAIN OF A 10.2 MM. EMBRYO (after His). Except the isthmus, *is.*, the principal subdivisions of the brain are indicated by prefixes of the term *encephalon*; *sp.c.*, spinal cord; *h.*, hemisphere; *o.v.*, optic vesicle; *r.*, rhinencephalon; *v.*, roof of the fourth ventricle.

geminus and intermedius (facial) and to the ventral root which makes the *abducens*. The pons transmits the ascending and descending fibers between the cord and the anterior portion of the brain, together with fibers to and from the medulla. Many fibers of the pons pass through the lateral wall of the brain-tube into the cerebellum, forming a large bundle on each side, called the *brachium pontis* (Fig. 391). The cerebellum also receives on each side a bundle from the anterior part of the brain, the *brachium conjunctivum*, and another from the medulla, the *restiform body*. These three bundles not only contain fibers to the cerebellum but also those passing from it. The cerebellum (Fig. 393) is a large lobular mass

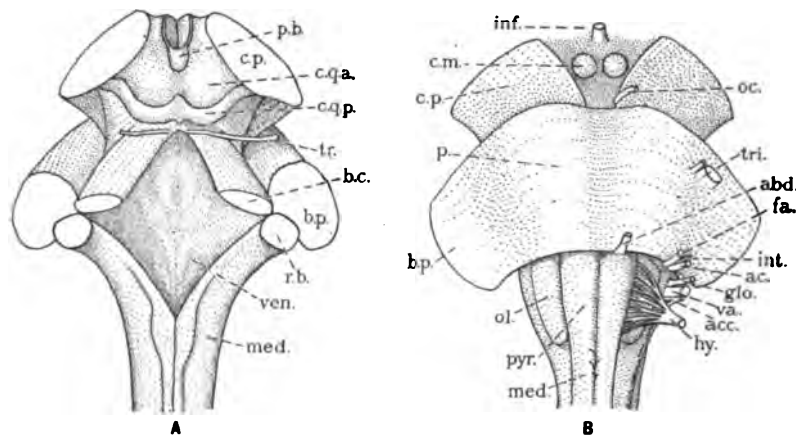

FIG. 391.—A, DORSAL AND B, VENTRAL VIEW OF THE POSTERIOR PART OF THE ADULT BRAIN. THE CEREBELLUM AND ROOF OF THE FOURTH VENTRICLE HAS BEEN REMOVED FROM A.

b. c., Brachium conjunctivum; b. p., brachium pontis; c. m., corpus mamillare; c. p., cerebral peduncle; c. q. a. and c. q. p., anterior and posterior corpora quadrigemina; inf., infundibulum; med., medulla; ol., olive; p., pons; p. b., pineal body; pyr., pyramid; r. b., restiform body; ven., floor of fourth ventricle. The nerves are—oc., oculomotor; tr., trochlear; tri., trigeminal; abd., abducens; int., intermedius; fa., its facial portion; ac., acoustic; gl., glossopharyngeal; va., vagus, acc., its accessory portion; hy., hypoglossal.

of nerve tissue, consisting of an arborizing *medulla* of white substance, and a *cortex* composed of special forms of nerve cells.

The isthmus presents on its dorso-lateral surfaces the brachia conjunctiva. Beneath the floor of the central cavity or aqueduct it contains the motor cells from which the fibers of the *trochlear* nerve arise. After crossing to the opposite side above the aqueduct, these fibers emerge from the dorsal surface of the isthmus. Ventrally the tracts of fibers extending between the hind-brain and the fore-brain form projecting elevations which diverge as they pass forward; the elevations are called the *peduncles* of the cerebrum.

The mesencephalon forms dorsally four rounded elevations, the *corpora quadrigemina*. The superior or anterior pair receives fibers from

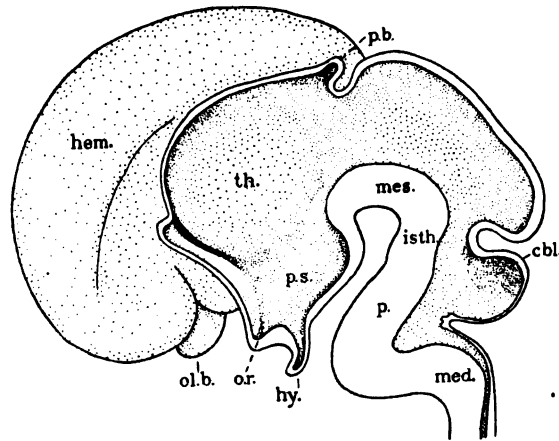

FIG. 392.—SAGITTAL SECTION OF THE BRAIN OF A THREE MONTHS EMBRYO. (After His.)

cbl., Cerebellum; hem., hemisphere; hy., hypophysis (posterior lobe); isth., isthmus; med., medulla oblongata; mes., mesencephalon; ol. b., olfactory bulb; o. r., optic recess; p., pons; p. b. pineal body; p. s., pars subthalamica; th., thalamus.

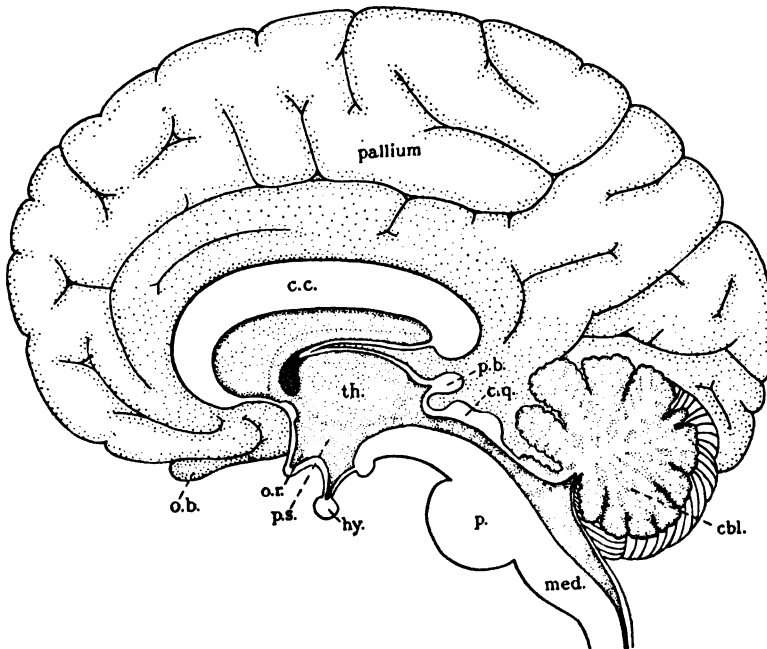

FIG. 393.—MEDIAN SAGITTAL SECTION OF AN ADULT BRAIN.

cbl., Cerebellum; c. c., corpus callosum; c. q., corpora quadrigemina; hy., posterior lobe of the hypophysis; med., medulla oblongata; ol. b., olfactory bulb; o. r., optic recess; p., pons; p. b., pineal body; p. s., pars subthalamica; th., thalamus.

the optic tract, and gives rise to some which connect with the motor cells of the nerves to the eye muscles; others pass down the spinal cord close beside the median ventral fissure. Thus the anterior corpora are centers of optic reflexes. The posterior or inferior corpora, which are smaller, are in relation through an intervening group of neurones, with the acoustic nerves; thus they are centers of auditory reflexes. The mesencephalon gives rise to the ventral root which forms the *oculomotor nerve*. The cerebral peduncles which begin in the isthmus extend under the mesencephalon.

The diencephalon has on its median dorsal surface the *pineal body* [epiphysis]. This is a small nodular structure which is thought to represent a rudimentary median eye, such as is more clearly indicated in reptiles. The upper part of the lateral walls of the diencephalon are each thickened by a mass of nerve tissue called the *thalamus*. The thalami of the two sides bulge inward so that their most prominent parts adhere across the third ventricle. Fibers from the retina connect with nerve cells in the thalamus, the latter sending their processes to the hemispheres; thus the thalami have an important relation with the optic tracts. The walls of the diencephalon below the thalamus form the *pars mamillaris hypothalami*. This part of the hypothalamus includes the two *mamillary bodies* found side by side on the ventral wall of the diencephalon (Fig. 391, B).

Telencephalon. The fibers from the posterior part of the brain pass outside of the thalami to terminate in the dorso-lateral walls of the telencephalon. As seen in Fig. 390, B, this part of the fore-brain forms a hemispherical outpocketing on either side, into each of which a prolongation of the third ventricle extends; the extensions are called *lateral ventricles* (and are counted as the first two). The *hemispheres* enlarge, growing back so as to cover the posterior portion of the brain. Their walls, which externally are subdivided by grooves into convolutions, constitute the *pallium* of the hemispheres. The *olfactory bulb* is the expanded termination of the part of the hemispheres which receives the olfactory nerves. The entire olfactory tract is called the *rhinencephalon*. The *corpus striatum* is a deep portion of the hemisphere found outside of the thalamus; anteriorly it forms the outer wall of the beginning of the lateral ventricle. The hemispheres are connected with one another by a great transverse commissure, the corpus callosum, through which fibers pass from one to the other. The principal subdivisions of the hemisphere are therefore the pallium, rhinencephalon, corpus striatum and corpus callosum.

Besides the hemispheres, the telencephalon forms the *pars optica hypothalami*. This includes the optic recess in front on either side, and

the *infundibulum* in the mid-ventral line. (The infundibulum terminates in an expansion which is the *posterior lobe of the hypophysis*. This body, together with the *anterior lobe* derived from the oral ectoderm but later severed from it) is lodged in the sella turcica of the sphenoid bone.

The development of the brain is summarized in the following table (after His).

Hind-brain	{	Myelencephalon	Medulla oblongata.
		Metencephalon.....	{ Pons. Cerebellum.
		Isthmus	Isthmus.
Mid-brain.....		Mesencephalon.....	{ Cerebral peduncles. Corpora quadrigemina.
Fore-brain	{	Diencephalon.	{ Mamillary part of the hypothalamus. Thalamus. Pineal body.
			{ Optic part of the hypothalamus. Hypophysis (posterior lobe).
			Hemisphere: Pallium. Rhinencephalon. Corpus striatum. Corpus callosum.
		Telencephalon.....	

MEDULLA OBLONGATA.

Before considering the medulla the student should review the arrangement of fiber tracts in the spinal cord (Fig. 147, p. 121). The cerebro-spinal fasciculi, both ventral and lateral, consist of the fibers which descend from the hemispheres. These four fasciculi of the cord arise from two in the medulla, which there produce a pair of ventral swellings (*pyramids*) shown in Fig. 391, B. In the section, Fig. 395, it is seen that the pyramids are in the position of the ventral cerebro-spinal tracts of the cord. In the lower or posterior part of the medulla the greater number of fibers in each pyramid crosses through the ventral commissure to the opposite side; thence they proceed across the gray substance to the lateral cerebro-spinal fasciculus, which they form (Fig. 394). The crossing is called the *decussation of the pyramids*, or, since these fibers terminate about motor cells, it is called the motor decussation. The relatively small number of pyramidal fibers which do not decussate in the medulla, form the ventral cerebro-spinal fasciculi of the spinal cord.

The fibers from the spinal ganglia ascend to the medulla in the cuneate and gracile fasciculi. Within the medulla their fibers terminate, but their course toward the hemispheres is prolonged by a second group or "relay" of nerve cells, the bodies of which form four nuclei. These nuclei

appear as additional columns or horns on the dorsal part of the gray **H** (Fig. 395); the inner pair are the *nuclei of the gracile fasciculus*, and the outer ones are *nuclei of the cuneate fasciculus*. In them the fibers from the cord terminate and others arise which cross beneath the central canal to the opposite side of the medulla (Fig. 395). Then they pass forward in right and left bundles known as *lemnisci* or fillets. The *decussation of the lemnisci* occurs higher up in the medulla (that is, more anteriorly) than that of the pyramids; and, after crossing, the fillets remain internal to the pyramids.

With the sensory and motor decussions the resemblance between

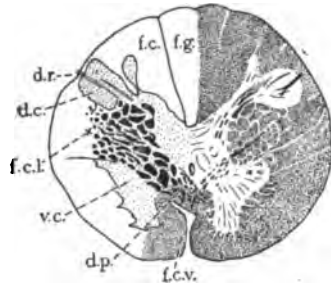

FIG. 394.—SECTION OF THE CORD AT THE LEVEL OF THE FIRST CERVICAL NERVE.

The right half of the section shows the effect of Weigert's stain, the myelinated portions being dark; the left half shows the gray substance stippled and the white is blank. f.c., Fasciculus cuneatus; f.c.l., fasciculus cerebro-spinalis lateralis; f.c.v., fasciculus cerebro-spinalis ventralis; f.g., fasciculus gracilis; d.c., dorsal column; d.p., decussation of the pyramids; d.r., dorsal root of first cervical nerve; v.c., ventral column.

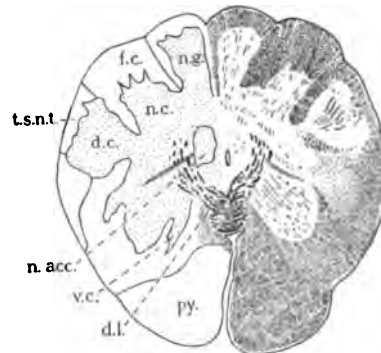

FIG. 395.—SECTION OF THE MEDULLA. (After Dejerine.)

d.c., Dorsal column; d.l., decussation of the lemnisci; f.c., fasciculus cuneatus; n.acc., nucleus of the accessory portion of the vagus; n.c., cuneate nucleus; n.g., gracile nucleus; py., pyramid; t.s.n.t., spinal tract of the trigeminal nerve; v.c., ventral column.

the medulla and spinal cord is lost. The gray substance no longer forms an **H**, and the dorsal fiber tracts have become ventral; the central canal expands to make the fourth ventricle, as seen in Fig. 396. The lemnisci form vertical bands of white substance on either side of the median ventral *raphe*. The pyramids cause protrusions of the ventral surface. Dorsal to each there is a large nucleus, the *olive*, which also makes an external elevation (Fig. 391, B). Its gray substance forms a convoluted capsule; it receives fibers from the cord and cerebellum, and gives rise to some which cross through the median raphe and ascend to the cerebellum in the restiform body. The *restiform body*, which forms the dorso-lateral portion of sections of the upper part of the medulla, contains olivary fibers, those

of the cerebello-spinal fasciculus of the cord, some from the gracile and cuneate nuclei, and some from other nuclei in relation with the sensory roots of the cranial nerves.

The cerebral nerves of the medulla (and pons also) are arranged in general as follows. The ventral roots arise from groups of cell bodies,—the *nuclei* of the nerves, situated beneath the floor of the ventricle near the median line. The nucleus of the hypoglossal nerve is seen in Fig. 396. The lateral roots arise from nuclei more deeply placed and further from the median line; their fibers may pass upward and inward toward the ventricle before turning downward and outward to leave the brain. The *nucleus ambiguus* (Fig. 396) gives rise to the lateral roots of the vagus and glossopharyngeus. Like the motor cells of the spinal cord, those of the brain are also in connection with descending fibers of the pyramidal tract. The dorsal roots on entering the brain generally divide into a short ascending branch and a longer descending one. The *tractus solitarius* (Fig. 396) contains the descending fibers of the vagus and glossopharyngeus; the large *spinal tract* composed of the descending fibers of the trigeminus is shown in Figs. 395 and 396. The dorsal root fibers end in nuclei corresponding with the gracile and cuneate nuclei of spinal nerves. Fibers from the internal nuclei of the cerebral sensory nerves join the lemniscus and proceed toward the hemispheres.

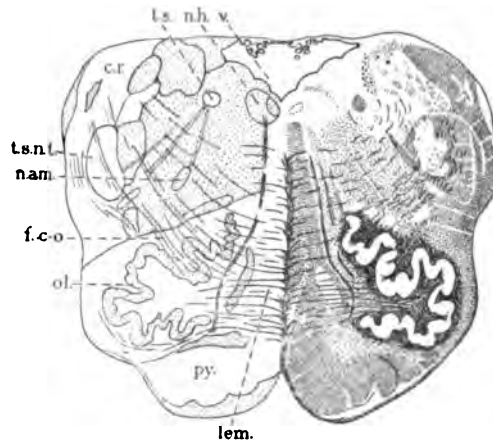

FIG. 396.—SECTION OF THE MEDULLA. (After Dejerine.)
c. r., Corpus restiforme; f. c. o., cerebello-olivary fibers; lem., lemniscus; n. am., nucleus ambiguus; n. h., nucleus hypoglossi; ol., olive; py., pyramid; t. s., tractus solitarius; t. s. n. t., tractus spinalis nervi trigemini; v., fourth ventricle.

PONS.

The ventral swelling characteristic of the pons is due to the transverse fibers of the brachium pontis (Fig. 391). These cross beneath and through the pyramidal bundles. Some of them arise from numerous groups of nerve cells scattered among them, the *nuclei pontis*, and pass to the same or opposite side of the cerebellum; others descend from the cerebellum to the same or opposite side of the pons. The fibers of the lemniscus and

pyramidal or cerebrospinal tract traverse the pons, together with a bundle which ascends beyond the trigeminal fibers and then turns back to enter the cerebellum through the brachium conjunctivum. (This group of fibers ascending to the cerebellum is found in the superficial ventro-lateral fasciculus of the cord, and is known as Gowers' bundle.) The brachium conjunctivum contains fibers from the cerebellum, which decussate in the mid-brain; some of them terminate in nuclei which send branches through

the pons and down the lateral bundles of the cord; others pass into the cord directly

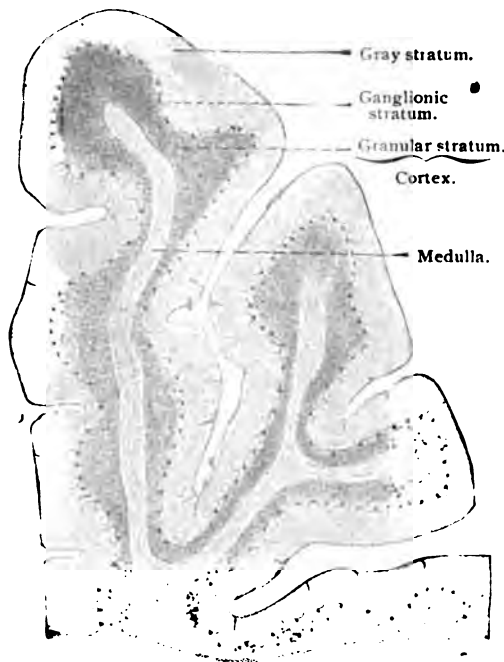

FIG. 397.—FROM A SAGITTAL SECTION OF THE CEREBELLUM OF AN ADULT MAN. $\times 12$.

CEREBELLUM.

The medullated nerve fibers of the brachia and restiform body form an arborizing *medulla* which extends into the small subdivisions of the cerebellum as shown in Fig. 397. This medulla of white substance is surrounded by a *cortex* consisting of an inner *granular stratum*, a middle *ganglionic stratum* (presenting in section a single row of large cell bodies), and an outer *gray stratum*.

The inner granular stratum, which is rust-colored, consists of many layers of small cells which by ordinary methods show relatively large nuclei and very little protoplasm. With the Golgi method it appears that besides neuroglia cells, two sorts of nerve cells are present, the *small* and *large granule cells*; the former (Fig. 398) are multipolar ganglion cells with short dendrites having claw-like terminations, and a slender non-medullated neuraxon which ascends perpendicularly to the outermost layer and there divides in T-form into two branches. The branches run lengthwise of the transverse folds or convolutions of the cerebellum so that they are cut across in sagittal sections (Fig. 398); they are parallel with the surface and have free unbranched endings (Fig. 399). The small granule cells form the bulk of the granular stratum. The less

frequent large granule cells (Fig. 398) are more than twice the size of the small ones; their branched dendrites reach even into the gray stratum, and their neuraxon, going in the opposite direction, is soon resolved into very numerous branches which penetrate the entire granular stratum.

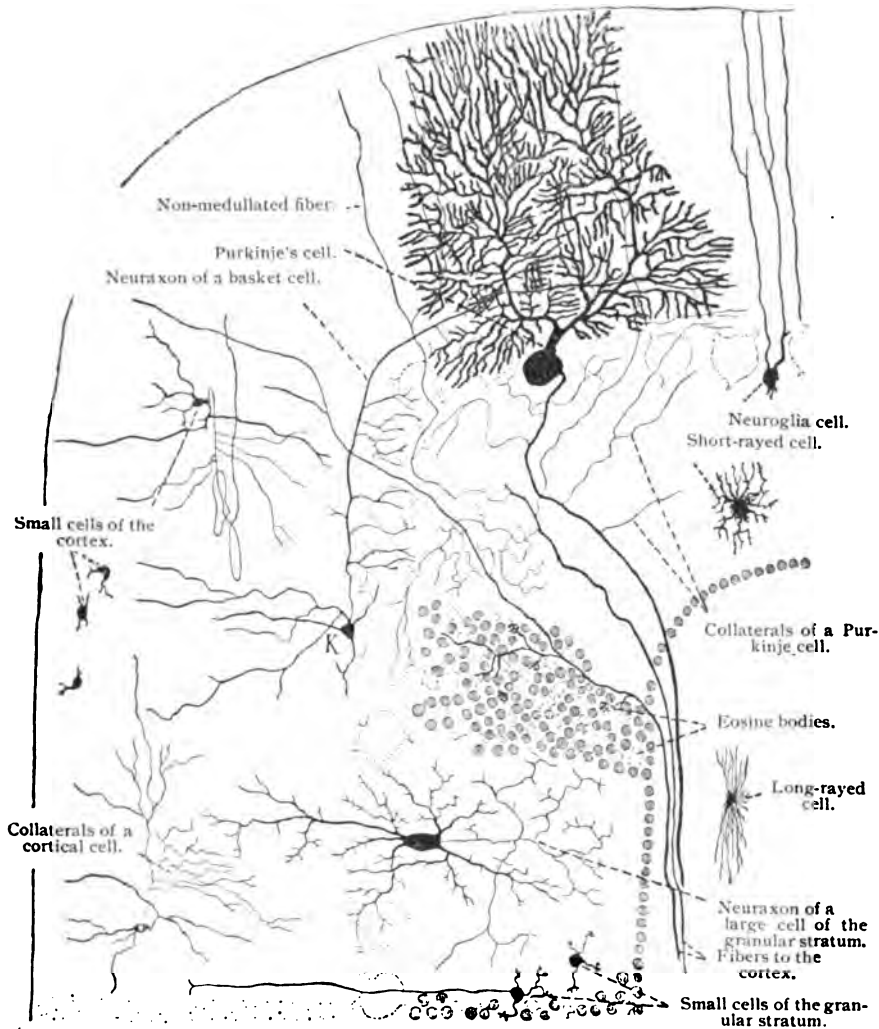

FIG. 398.—DIAGRAM OF A SAGITTAL SECTION OF THE CEREBELLUM. Except the large granule cell, which is from a kitten, the cells are drawn from Golgi preparations from an adult man. K, large cortical or basket cell.

The granular layer also contains a thick network of medullated fibers which proceed chiefly from the white substance. A part of these fibers end in the "eosine bodies" of the granular stratum, which are heaps of

stainable particles found between the small cells (Fig. 400). Another part of the fibers forms bundles, parallel with the surface, running between

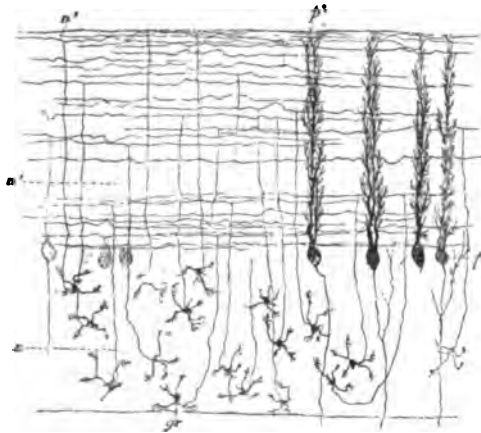

FIG. 399.—DIAGRAM OF A SECTION OF THE CEREBELLUM LENGTHWISE OF THE CONVOLUTIONS. GOLGI'S METHOD. (Kölliker.)
gr., Cells of the granular stratum; n., their neuraxons in the granular layer and n', in the gray stratum; p., p', Purkinje's cells. (From Bailey's "Histology.")

the granular and ganglionic strata in the sagittal direction; they send branches into the gray layer. A small portion of the granular stratum is formed by the medullated neuraxons of the cells in the ganglion layer.

The middle ganglionic stratum consists entirely of a single layer of very large multipolar ganglion cells called *Purkinje's cells*. Their oval or pear-shaped bodies send two large dendrites into the gray stratum, where they form an extraordinary arborization (Fig. 398). Their many

branches do not extend in all directions but are confined to the sagittal plane, that is, to a plane at right angles with the long axes of the convolutions. When the convolutions are cut lengthwise, Purkinje's cells appear as in Fig. 399. From the deep surface of the cell bodies the neuraxons arise, and as medullated fibers they pass through the granular stratum to the white substance. Within the granular layer they produce collateral fibers which branch and in part return to Purkinje's cell bodies.

The outer gray stratum, of gray color, contains two sorts of nerve cells, the *large* and the *small cortical cells*. The large cortical or *basket cells* are multipolar ganglion cells the dendrites of which chiefly pass toward the surface. Their long neuraxons, thin at first but later becoming thicker, run parallel with the surface in the sagittal plane. They send occasional collaterals toward the surface, and at intervals produce fine branches which descend and terminate in baskets

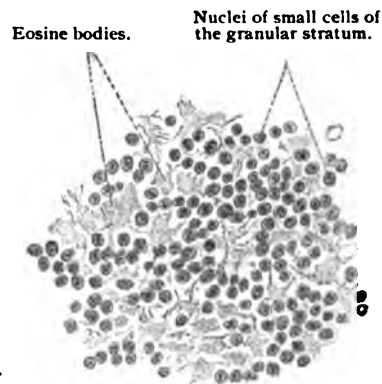

FIG. 400.—FROM A THIN SECTION OF THE CEREBELLUM OF AN ADULT. $\times 400$.

around the cell bodies of Purkinje's cells (Fig. 398). Often the basket surrounds also the beginning of their neuraxons.

The small cortical cells, distinguished from the basket cells since their neuraxons are not in relation with Purkinje's cells, may be divided into two types connected by intermediate forms. The cell bodies of the first type are nearly or quite as large as those of the basket cells. Its two to five dendrites lie in the sagittal plane like those of Purkinje's cells; its slender neuraxon, 1 mm. long or more, sometimes forms loops, and is characterized by abundant branches in its proximal part. The terminal branches are few. The second type is in general somewhat smaller; the shorter neuraxons of its cells branch in their immediate vicinity. The elements of the first type form the bulk of the relatively numerous small cortical cells, and are found throughout the gray stratum, though they are more abundant in its superficial part. The second type appears everywhere in the gray stratum.

The medullated nerve fibers found in the gray layer are prolongations from the granular stratum. In part they proceed toward the surface where, after losing their myelin, they end in branches among the dendrites of Purkinje's cells; in part they run between the bodies of Purkinje's cells lengthwise of the convolutions.

The neuroglia of the cerebellum consists of short-rayed stellate cells found in all the layers; of long-rayed cells found in the white substance; and of peculiar cells with small bodies found at the outer boundary of the granular layer. These send only a few short processes inward, but many long processes straight out to the free surface, where they end in triangular expansions. In this way a thick peripheral neuroglia layer is produced.

As long as the cerebellar cortex is not fully developed it, presents a series of peculiarities which are lacking in the adult. Thus in embryos and young animals the partly developed gray stratum is covered by a superficial granular layer, the cells of which later become nerve and neuroglia cells of the cortex.

HEMISPHERES.

The ascending fibers of the lemniscus and the descending cerebrospinal or pyramidal tracts, continue from the medulla through the pons and peduncles of the cerebrum into the hemispheres. They enter them on each side between the thalamus and the lentiform nucleus (a subdivision of the corpus striatum) as seen in Fig. 401. (The fibers of the ascending tract have received accessions from the cerebral nerves, the thalamus, corpora quadrigemina, and other special nuclei near which they pass.) Many of the fibers which arise in the gracile and cuneate nuclei terminate

before reaching the hemispheres and their course is prolonged by a new set of nerve cells.

The central portion of the hemispheres is a mass of white substance. The peripheral zone of gray in which these fibers arise or terminate is called the cortex; it is divided into four ill-defined layers, an outer molecular or neuroglia layer, a layer of small pyramidal cells, a layer of large pyramidal cells, and next the white substance, a layer of polymorphous cells. From the pyramidal cells the fibers of the descending tract arise. The layers are shown in Figs. 403 and 404.

The molecular layer which in ordinary sections appears finely punctate or reticular contains, besides many neuroglia cells, a network of medullated

fibers parallel with the surface, the *tangential fibers*. The Golgi method shows that these fibers are partly neuroglia and partly the dendrites of pyramidal cells. The "cells of Retzius" found in this layer have irregular bodies, and processes some of which are parallel with the surface; their branches, together with other processes from the cell body, descend into the pyramidal layer (Fig. 402). These cells are probably neuroglia.



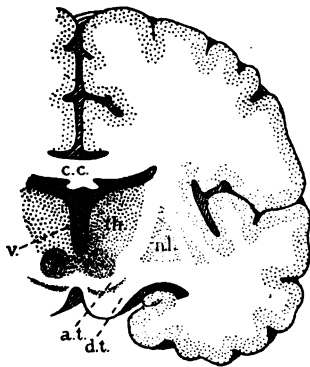

FIG. 401. — TRANSVERSE SECTION OF THE BRAIN. About $\frac{1}{2}$ natural size. The gray substance is stippled; the white is blank. a. t., Ascending tract, including the fillet; c. c., corpus callosum; d. t., descending tract, entering the hemisphere from the cerebral peduncle; n. l., nucleus lentiformis; th., thalamus; v., third ventricle.

The layer of small pyramidal cells is characterized by large ganglion cells with pyramidal bodies measuring 10–12 μ . Since they taper into a dendritic process their length cannot be definitely determined. The chief dendrite, after producing small lateral branches, enters the molecular layer

where it arborizes freely; its terminal branches often show small, irregular projections. Lesser dendrites proceed from the sides and basal surface of the pyramidal cell body. The neuraxon always arises from the basal surface, and after producing branched collaterals it generally enters the white substance where it may divide in two (Fig. 402, 3). Sometimes the neuraxon turns toward the molecular layer, joining the tangential fibers; infrequently an inverted pyramidal cell is found. The neuraxons and collaterals are medullated.

The layer of large pyramidal cells contains those with bodies 20–30 μ long (the "giant pyramidal cells" of the anterior central convolution measure even 80 μ). The very large neuraxon always goes to the white substance, after sending out several collaterals in the gray.

The layer of polymorphous cells includes oval or polygonal cells which lack a chief dendrite directed toward the surface; their slender

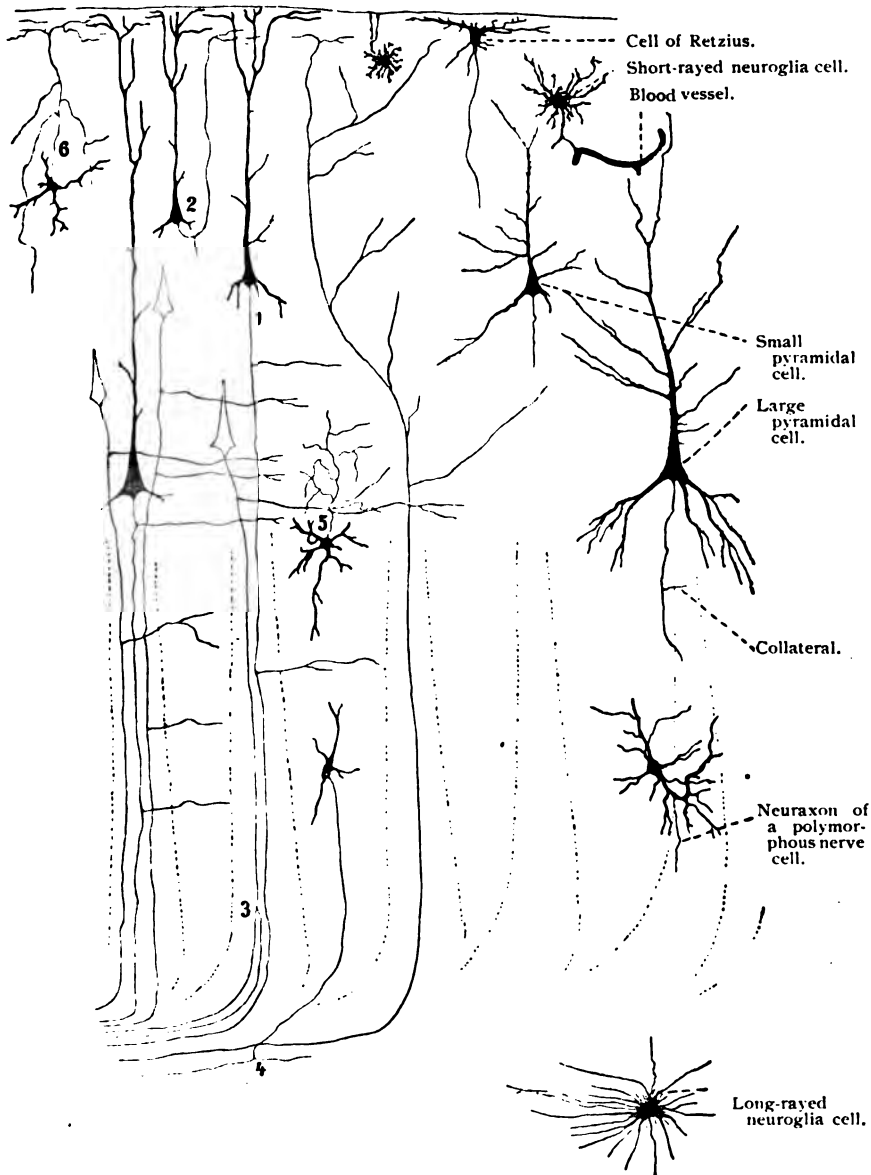

FIG. 402.—DIAGRAM OF THE CEREBRAL CORTEX. The cells on the right are drawn from Golgi preparations of an adult man. X 120. The left portion of the diagram is X 60.

neuraxons produce collaterals, and enter the white substance where they may divide into two branches in T form. Polymorphous cells with

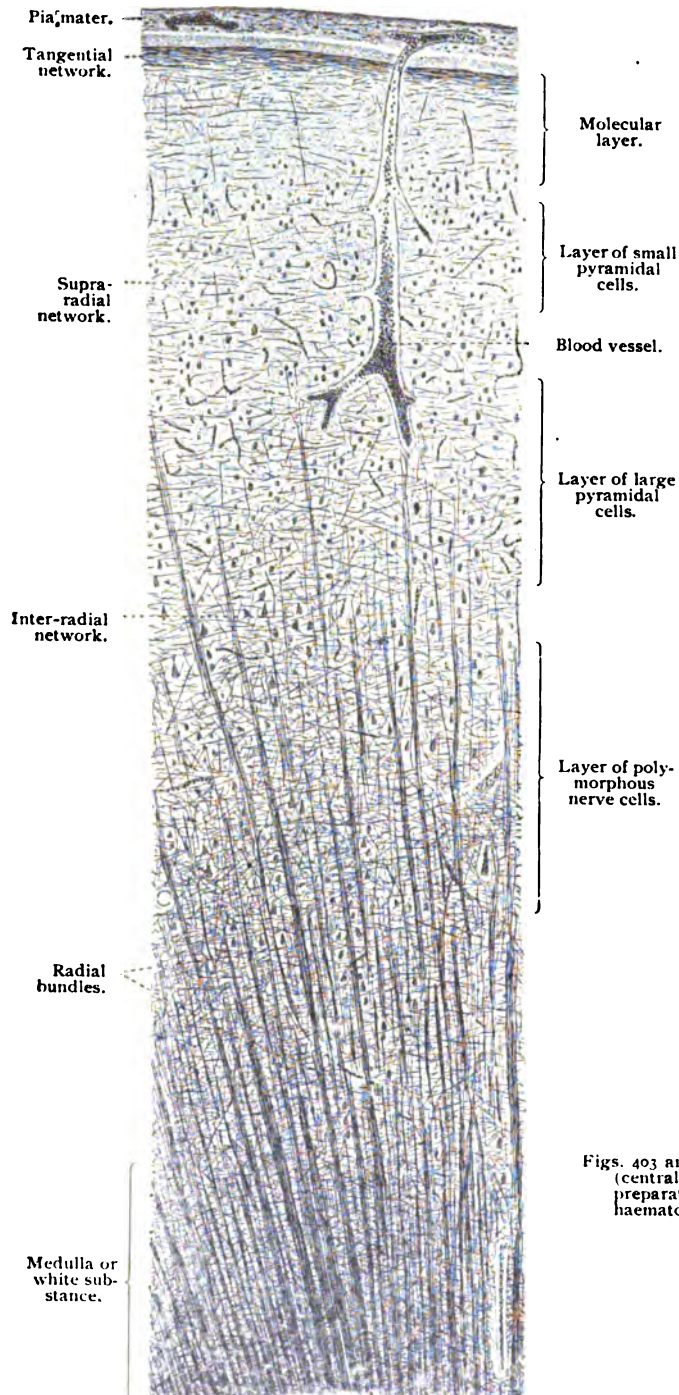

FIG. 403.



FIG. 404.

Figs. 403 and 404 are from vertical sections of the cortex (central convolution) of an adult. Fig. 403 is a Weigert preparation; Fig. 404 is from a section stained with haematoxyline and eosine. $\times 45$.

branched neuraxons limited to the vicinity of the cell body are found in this layer and in the pyramidal layers also. The neuraxon may branch in the molecular layer (Fig. 402, 6).

Many medullated fibers are found in the deeper pyramidal and polymorphous layers. They are grouped in tapering radial bundles which are resolved into separate fibers toward the layer of small pyramidal cells (Fig. 403). The bundles include the descending medullated neuraxons of the pyramidal cells, and the ascending medullated fibers from the white substance, which end after branching repeatedly in the supra-radial and tangential networks. The medullated collaterals of the pyramidal cells run at right angles with the radial bundles; they form an inter-radial network, or a band of fibers which near the calcarine fissure is macroscopic. A similar supra-radial band may be detected elsewhere in thick sections.

In the gyrus hippocampi and its hook (uncus) the tangential fibers are so abundant as to form a considerable layer, the *substantia reticularis alba*. The hippocampus [Ammon's horn], olfactory bulb, and some other areas of the cortex, differ in details from the central region which has been described; these peculiarities are considered in the larger special works on the nervous system.

The *neuroglia* of the hemispheres, like that of the cord, is at first a syncytium with strands extending from the ventricle to the periphery. Later, the syncytium is divisible into short-rayed neuroglia cells found chiefly in the gray substance, long-rayed cells found chiefly in the white, and ependymal cells lining the ventricles. The ependymal layer is continuous through the aqueduct with that of the fourth ventricle and central canal. In early stages its cells have cilia-like processes which are in part retained in the adult. The short-rayed cells, which are characterized by knotted, branching processes, are often in close relation with the blood vessels; they may serve to transfer the nutritive and myelin-forming material from the vessels to the nerve fibers. The periphery of the cerebral cortex is particularly rich in neuroglia fibers.

HYPOPHYSIS.

The development of the two lobes of the *hypophysis* [pituitary body], the anterior from the oral ectoderm and the posterior from the telencephalon, has already been described (Fig. 185, p. 165). The smaller posterior lobe, which is at the tip of the infundibulum, contains fine branching nerve fibers which form a delicate network, together with cells closely resembling bipolar and multipolar ganglion cells, and many blood vessels. The nature of the cells is, however, uncertain. The larger anterior lobe consists of loose connective tissue with many blood

vessels and nerves, and of solid branched epithelial cords varying in caliber and frequently anastomosing. Near its border toward the posterior lobe a few of the columns are hollow, and sometimes they contain masses similar to the colloid of the thyroid gland. This does not come from the granules which occur in varying quantity in all the epithelial cells, giving them sometimes a lighter and sometimes a darker appearance. The granules in some cells are eosinophilic; most of them are not, and a portion may be fat. Ciliated epithelial cells have been recorded. (The part of the anterior lobe which is near the posterior is sometimes called "medullary substance"; in children it may be represented by a cleft-like cavity containing colloid). From the relation of the hypophysis to certain diseases, it is quite certain that it produces an important internal secretion.



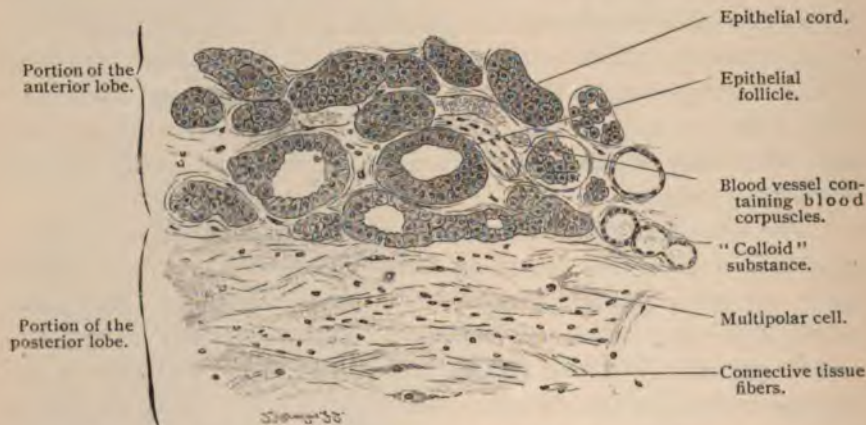

FIG. 405.—PORTION OF A HORIZONTAL SECTION OF A HUMAN HYPOPHYSIS, showing the boundary line between the anterior and the posterior lobes. Two gland follicles on the left each contain a dark epithelial cell. X 220.

PINEAL BODY.

The pineal body [epiphysis] is a median dorsal outpocketing of the diencephalon, which has preserved its original epithelial character. It consists of a layer of neuroglia cells thrown into folds and is covered by a connective tissue capsule sending prolongations between the folds. In the pineal body there is found generally "brain sand," *acervulus cerebri*, which consists of round or mulberry-like concretions 5μ to 1 mm. in diameter. In specimens preserved in glycerin or balsam they show distinct concentric layers. They consist of an organic matrix containing calcium carbonate and magnesium phosphate, and are sometimes surrounded by a thick connective tissue capsule.

Not infrequently, especially in old age, there are found in the brain substance round or elongated bodies distinctly stratified, which are colored

violet by tincture of iodine and sulphuric acid, and therefore are related to amyloid. These *corpuscula amylacea* are found almost always in the walls of the ventricles of the brain, and also in many other places both in the gray and white substance and in the optic nerve. They have a homogeneous capsule with occasional processes, composed of neuroglia cells transformed by amyloid infiltration.

MENINGES.

The meninges are connective tissue membranes investing the central nervous system. They are usually divided into three layers, the *dura mater*, *arachnoid*, and *pia mater*.

The *dura mater spinalis*, or dura mater of the cord, consists of compact fibrous connective tissue with many elastic fibers, flat connective tissue cells and plasma cells. Its inner surface is covered by a layer of flat cells forming a mesenchymal epithelium. It has few nerves and blood vessels. The *dura mater cerebri* or dura mater of the brain, includes the periosteum of the inner surface of the cranium and consists of two lamellae. The inner is like the dura mater of the cord but contains more elastic fibers; the outer corresponds with the periosteum of the vertebral canal and consists of the same elements as the inner layer, but its fibers run in a different direction. It contains many blood vessels, some of which extend into the cranial bones. The very large thin-walled veins of the dura are called *sinuses*. The dura has many nerves, some ending freely and others supplying the vessels.

The arachnoid of the cord and brain is but loosely connected with the dura, being generally limited externally by a mesenchymal epithelium. Between the arachnoid and the dura there is a capillary cleft containing a very small amount of fluid. This *subdural space* in the rabbit and dog is in communication with the deep cervical lymphatic vessels and glands, with the lymphatic spaces around the peripheral nerves, with the lymphatic vessels of the nasal mucosa, with the tissue spaces in the dura, and with those around the *arachnoid granulations*.

The arachnoid granulations [Pacchionian bodies] are elevations or outpocketings of the arachnoid in definite places, especially along the sides of the superior sagittal sinus. Covered by a thin portion of the dura and by the endothelium of the vessel, they project into the cavity of the sinus.

The *subarachnoid space* between the arachnoid and the pia mater, is traversed by strands and layers of tissue and bounded by mesenchymal



FIG. 406. — ACERVULUS FROM THE PINEAL BODY OF A WOMAN SEVENTY YEARS OLD. $\times 50$.

epithelium. It connects with the lymph spaces of the peripheral nerves, with the lymph vessels of the nasal mucosa, and with the ventricles of the brain through apertures in the roof of the fourth ventricle. It contains an abundant fluid called the *liquor cerebrospinalis*. (The direct connection of the subdural and subarachnoid spaces with *both* lymphatic vessels and tissue spaces, is not in accord with recent embryological studies and requires further investigation.)

The pia mater of the cord and brain is a delicate vascular connective tissue which extends into their substance along with its blood vessels. Its nerves may remain outside. Pericellular lymphatic spaces around the nerve cells, and the epicerebral space between the pia and the brain, do not communicate directly with the lymphatic vessels. The blood vessels form narrow-meshed capillaries in the gray substance and coarser ones in the white. Capillaries in the cerebral cortex empty into veins which

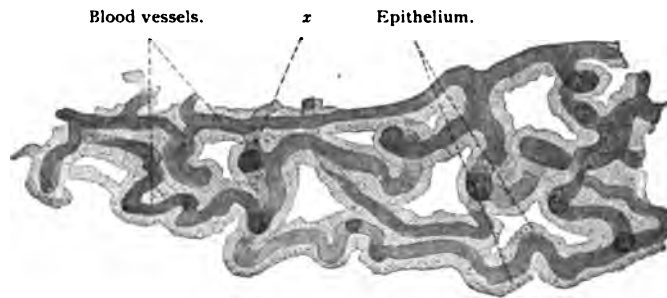

FIG. 407.—PORTION OF THE PLEXUS CHORIOIDEUS OF AN ADULT MAN. $\times 80$.
x, Blood vessel in optical section. The large dots in the epithelium are not nuclei, but pigment and fat granules.

arise in the white substance beneath, and from there pass through the cortex to the pia; the blood in the capillaries therefore passes through the entire cortex before emptying into the veins. The blood vessels generally have a second so-called "adventitial sheath" consisting of a mesenchymal epithelium. Within the sheath is an "adventitial lymph space" connecting with the subarachnoid space; outside of it is a perivascular tissue space.

Chorioid plexuses. In certain places where the wall of the medullary tube is very thin, as in the roof of the fourth ventricle, it becomes invaginated into the central cavity by the vascular pia, thus forming a chorioid plexus. The epithelial cells of the brain covering the plexus, contain pigment granules and sometimes fat droplets. The chorioid plexuses extending into the third, fourth, and both lateral ventricles, are essentially similar in structure. A part of the network of blood vessels within them is shown in Fig. 407.

EYE.

DEVELOPMENT AND GENERAL ANATOMY.

The eyes first appear as a pair of *optic vesicles*, which are lateral out-pocketings of the fore-brain. They are shown in the model, Fig. 390, A (p. 325) and in section in Fig. 409, A. The vesicles are connected with the brain by the *optic stalks*, which become relatively slender as the vesicles enlarge. The epidermal ectoderm immediately overlying the vesicles, thickens and becomes invaginated (Fig. 409, B and C). The invaginated portion then becomes detached in the form of a vesicle, the inner wall of which is distinctly thicker than the outer; this "lentic vesicle" becomes the lens of the eye. Meanwhile, as seen in B and C, that layer of the optic vesicle which is toward the surface is pressed in, transforming the vesicle into the *optic cup*. At first the cup is not complete, being deficient on its lower side (Fig. 408). The *arteria centralis retinae* is seen passing through the indentation, which begins on the lower surface of the stalk and extends to the free margin of the cup; the cleft is sometimes called the "chorioid fissure." Distal to the point of entrance of the artery into the optic cup the edges of the fissure fuse; the artery then appears to perforate the base of the cup, and it retains this relation in the adult. The artery is shown in section in Fig. 409, D.



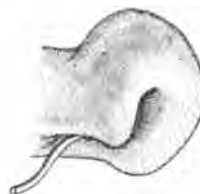

FIG. 408.—OPTIC CUP AND STALK OF A HUMAN EMBRYO OF 6.9 MM. (After Kollmann.)

The two layers of the optic cup, the inner of which is toward the lens, are normally in contact with one another, although in sections they are often more or less separated. They constitute the *retina*, which includes a thin outer pigmented layer, and a thick inner visual layer composed of several strata of nerve cells and fibers. The stimulus of light is received by tapering projections extending from the outer surface of the visual layer toward the pigmented layer; to reach them the rays of light must traverse the strata of the visual layer. In explanation of the fact that the sensory processes are turned away from the light it is stated that the outer surface of the skin ordinarily receives stimuli, and that through the infolding which makes the medullary tube and the outpocketing which makes the optic vesicle, the sensory surface of the retina is seen to be continuous with the outer surface of the skin. Since in mammals the optic vesicles begin to form before the related portion of the medullary groove has closed, they appear as depressions in a thickened epidermal ectoderm.

Nerve fibers grow from the inner surface of the visual layer toward

the central artery and vein of the retina, around which they pass out of the optic cup (Fig. 409, D). They grow beneath and among the cells of the optic stalk to the brain, which they enter. These fibers which constitute the *optic nerve*, cause the obliteration of the optic stalk. It is shown in the figure that the optic nerve at its origin interrupts the retinal layers, producing a "blind spot." The part of the nerve which forms the blind spot, with the vessels in the center, is called the *papilla of the optic nerve*.

The lens (Fig. 409, D) loses its central cavity by the elongation of the cells in its posterior layer. These become the *fibers of the lens*. The anterior layer remains throughout life as a simple epithelium, called the *epithelium of the lens* (Fig. 410). The lens becomes covered by an elastic *capsula lentis* and in embryonic life it possesses a *vascular capsule* (Fig. 409, E) containing branches of the central artery. The vascular layer covering the anterior surface of the lens is designated the *pupillary membrane*, and it disappears shortly before birth. Its occasional persistence interferes with vision.

Between the lens and the retina there is a peculiar tissue, mucoid in appearance and resembling mesenchyma in form. Since processes from the retina and from the lens have been found extending into it, it is considered to be essentially ectodermal. Its blood vessels become obliterated and it forms the *vitreous body* of the adult, consisting of a *stroma* and a *humor*. Extending through it, from the papilla of the optic nerve toward the lens, is the *hyaloid canal*, which in the embryo lodged the *hyaloid artery* (a prolongation of the central artery). Sometimes this artery is represented in the adult by a strand of tissue. The vitreous body is surrounded by a fibrous layer called the hyaloid membrane.

A cavity forms in the tissue in front of the lens and becomes filled with a watery tissue fluid (aqueous humor). It is bounded by a mesenchymal epithelium. The portion of the cavity which is anterior to the retinal cup and lens is called the *anterior chamber of the eye*; the smaller part within the retinal cup but in front of the lens and the fibrous covering of the vitreous body, is the *posterior chamber* (Fig. 309, E, c.p.).

The retinal cup is surrounded by two layers of mesenchymal origin. The inner *tunica vasculosa* corresponds with the pia mater and forms the *chorioid* coat of the eye; the outer *tunica fibrosa* corresponds with the *dura* and forms the *sclera*, into which the muscles of the eye are inserted. The portion of the retinal cup which forms a curtain, circular in front view, between the anterior and posterior chambers, is called the *iris*. It consists of the tunica vasculosa together with a thin pigmented prolongation of the retina over its posterior surface (Fig. 410). This *pars iridica retinae* is

rudimentary and without visual function. The iris is covered by the mesenchymal epithelium of the chambers. At the attached border of the iris the vascular coat contains important muscle fibers and is there thickened to form the *ciliary body*. This is also covered by a rudimentary pigmented layer on its inner surface, the *pars ciliaris retinae*. At the *ora serrata* (Fig. 425) an abrupt thickening of the visual layer of the retina marks the bound-

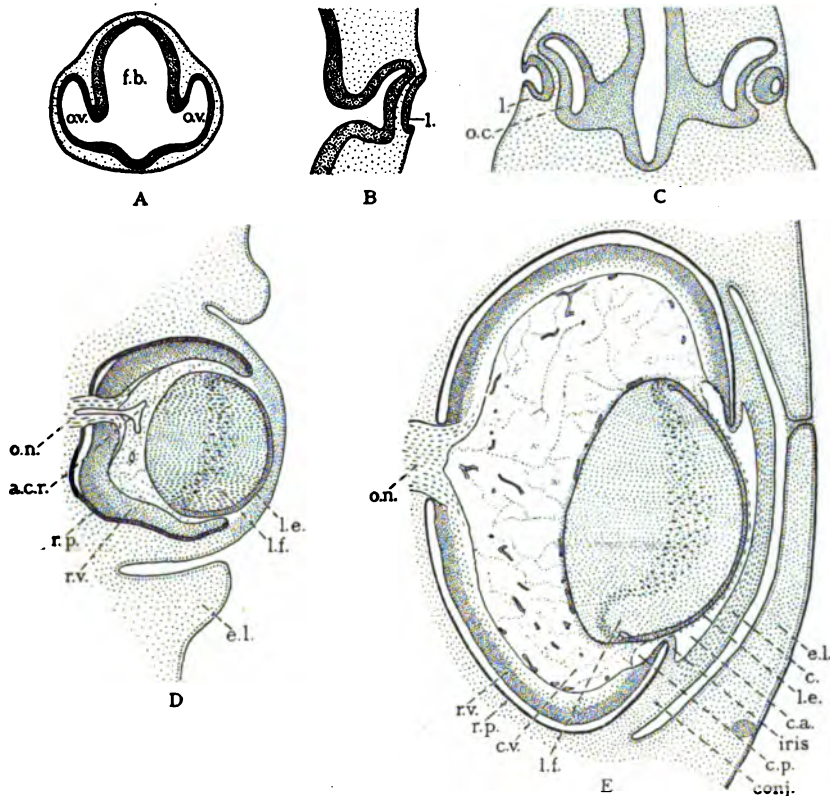

FIG. 409. — SECTIONS OF RABBIT EMBRYOS TO SHOW THE DEVELOPMENT OF THE EYE. A, 9½ days, 3.0 mm.; B, 10½ days, 5.4 mm.; C, 11 days, 5.0 mm.; D, 14 days, 18 hours, 12.0 (?) mm.; E, 20 days, 29 mm.

a. c. r., Arteria centralis retinae; c., cornea; c. a., anterior chamber; conj., conjunctiva; c. p., posterior chamber; c. v., corpus vitreum; e. l., eyelid; f. b., fore-brain; l., lens; l. e., lens epithelium; l. f., lens fibers; o. c., optic cup; o. n., optic nerve; o. v., optic vesicle; r. p., pigmented layer of the retina; r. v., visual layer of the retina.

dary between its ciliary and optic portions. The *pars optica retinae* extends from the ora to the optic nerve, covered successively by the chorioid and sclera.

The *cornea* is the tissue in front of the anterior chamber, consisting of a non-vascular mesenchymal tissue bounded posteriorly by mesenchymal

epithelium and anteriorly by the epidermal ectoderm. The cornea is extremely transparent. The epidermal ectoderm extends from the cornea over two folds which form the eyelids. They have met in Fig. 409, D, and fused temporarily. Externally the lids are covered by skin, internally by the conjunctiva palpebrarum, or conjunctiva of the lids. The latter is continuous with the conjunctiva bulbi which forms the opaque, vascular

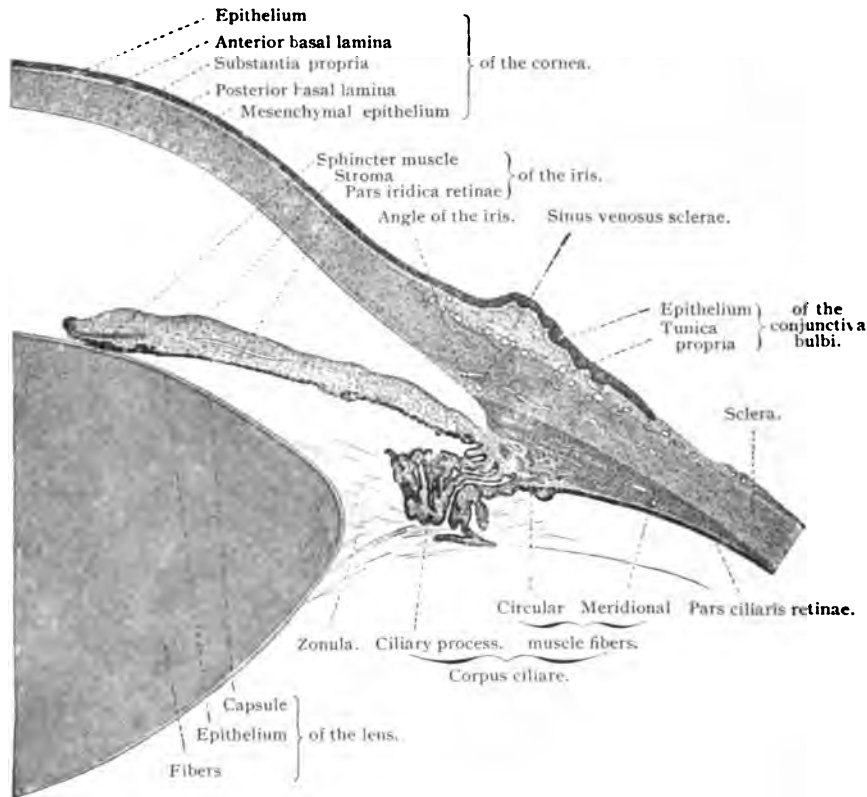

FIG. 410.—MERIDIONAL SECTION OF A PART OF THE EYE. $\times 15$.
The radial fibers of the ciliary muscle cannot be distinguished with this magnification.

“white of the eye.” It surrounds the cornea, the epithelium of the two structures forming an uninterrupted layer.

The parts of the eye to be examined histologically are therefore the retina, the optic nerve, the lens, and the vitreous body, all of which are ectodermal; then the tunica vasculosa including the choroid, ciliary body, and iris; next the tunica fibrosa, including the sclera and cornea; and finally the accessory structures,—the lids, conjunctivae and glands.

RETINA.

The retina extends from the papilla of the optic nerve to the pupillary border of the iris, and is divisible into three parts; the *pars optica retinae* includes all which is actually connected with the optic nerve and which therefore is sensitive to light. It covers the deeper portion of the optic cup, ending near the ciliary body in a macroscopic sharp, irregular line bounding the ora serrata. The *pars ciliaris* and the *pars iridica retinae* are the rudimentary layers covering the ciliary body and iris respectively.

The *pars optica retinae* in a fresh condition is a transparent layer colored reddish by the "visual purple." In sections it presents many layers arranged as seen in Fig. 411, the cells of which are related to one another as in the diagram, Fig. 412. The outer layer of the optic cup forms the pigmented epithelium of the retina, which consists of a simple layer of six-sided cells. Toward their outer surface (that next the chorioid, where the nucleus lies) they are poor in pigment, whereas in their inner portion they contain numerous rod-shaped ($1-5\ \mu$ long) brown granules of the pigment "fuscin." In albinos the pigment is lacking. From the inner surface of the pigmented epithelium numerous processes extend between the rods and cones.

The *visual cells*, which are found along the outer surface of the inner retinal layer, are of two sorts, *rod cells* and *cone cells*. In both, the nucleus is found in the inner half of the cell, and the outer non-nucleated half projects through a membrane, the *membrana limitans externa*. This causes the visual cells to appear divided into two layers, their nucleated parts beneath the limiting membrane constituting the *outer nuclear layer* (or outer granular layer), and the non-nucleated parts outside of the membrane forming the *layer of rods and cones*.

The rods are four times as numerous as the cones. They are regularly placed so that three or four rods are found between every two cones (Fig. 411). The rods are elongated cylinders ($60\ \mu$ long and $2\ \mu$ thick) consisting of a homogeneous outer segment in which the visual purple is found exclusively, and a finely granular inner segment. In the outer third of the inner segment there is said to be an ellipsoid, vertically striated structure (which in some lower vertebrates is very distinct). The portion of the rod cells below the limiting membrane is a slender thread, expanding to surround the nucleus which is characterized by from one to three transverse bands. Beneath the nucleus the protoplasm again becomes thread-like and terminates in a small club-shaped enlargement without processes (Fig. 412).

The cones likewise consist of an outer and an inner segment. The

conical outer segments are shorter than those of the rods. The inner segments are thick and somewhat dilated so that the entire cone is flask-shaped. Moreover, the inner segment contains a vertically striated "fiber apparatus." The nuclei of the cone cells are situated just beneath the limiting membrane; below the nuclei the protoplasm forms a fiber ending in an expanded pyramidal base.

Beneath the outer nuclear layer there is a zone of fibers called the *outer reticular layer* [outer molecular layer]. It contains but few nuclei. The basal fibers of the visual cells are sometimes described as forming its outer part; more specifically they are called Henle's fiber layer. The

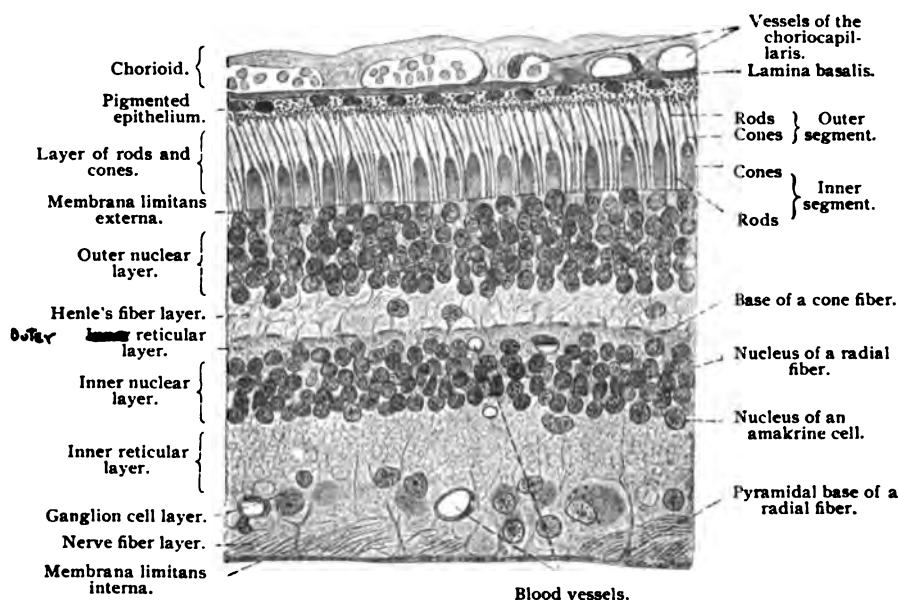

FIG. 411.—VERTICAL SECTION OF A HUMAN RETINA. $\times 36$.

remaining portion is a dense network of the branching processes from underlying nerve cells. Occasionally a cell body is displaced outward from the deeper layer and comes within the reticular layer. One of such "subepithelial ganglion cells" is seen in Fig. 412, x. The nervous elements are supported by a fibrillar network derived from non-nervous ectodermal cells, corresponding with neuroglia. Some of the supporting cells found in the reticular layer are concentrically arranged (Fig. 412, oo).

The *inner nuclear layer*, which underlies the outer reticular layer, contains the cell bodies of both nerve and sustentacular cells. The nuclei of the latter belong chiefly with *radial fibers* [Müller's fibers]; these extend from the inner surface of the retina to the membrana limitans externa,

which they form. Slender fibers which arise from the outer surface of this membrane and surround the bases of the rods and cones in the form of baskets, may be regarded as prolongations of the radial fibers. The inner ends of the radial fibers form pyramidal expansions which unite with one another to make a *membrana limitans interna*,—the innermost layer of the retina. Throughout their course the radial fibers give off lateral expansions and processes, for the support of the nervous elements; these are especially numerous in the outer nuclear layer. Their nuclei are among those of the inner nuclear layer. The nerve cells of this layer are chiefly small bipolar, ganglion cells constituting the *ganglion retinae*. The dendritic process of each extends into the outer reticular layer, where

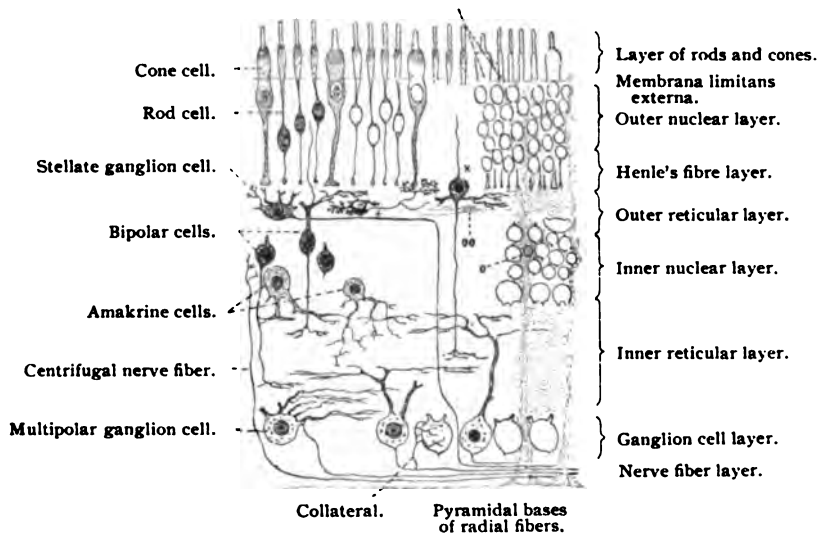

FIG. 412.—DIAGRAM OF HUMAN RETINA. SUPPORTING SUBSTANCE RED.

by forking it breaks up into very fine fibers parallel with the surface. They form a subepithelial feltwork and have been said actually to anastomose. All the bipolar ganglion cells send their longest dendrite between the visual cells where it ends in a little thickening near the *membrana limitans*. The neuraxons of the bipolar cells pass into the underlying inner reticular layer and there break up in fine varicose branches.

The inner nuclear layer near its outer boundary contains stellate cells, sometimes large, which send many dendrites into the subepithelial feltwork where they anastomose. Their neuraxons extend horizontally, and may pass inward to join the fibers of the optic nerve (which is denied by some) or they may terminate in horizontal branches which ascend to the

bases of the visual cells (Fig. 412,+). Toward the inner surface of the inner nuclear layer there are large ganglion cells which send branched processes into the inner reticular layer. Neuraxons of these "amakrine cells" have not been found. Some fibers extending out from the brain through the optic nerve terminate in free endings within the inner nuclear layer.

The *inner reticular layer* consists of a very fine supporting network, lodging the processes of the bipolar and amakrine cells, together with the dendrites of large multipolar cells of the ganglion layer beneath.

The *ganglion cell layer* or *ganglion of the optic nerve* consists of a single layer of large multipolar cells containing Nissl bodies. Giant forms

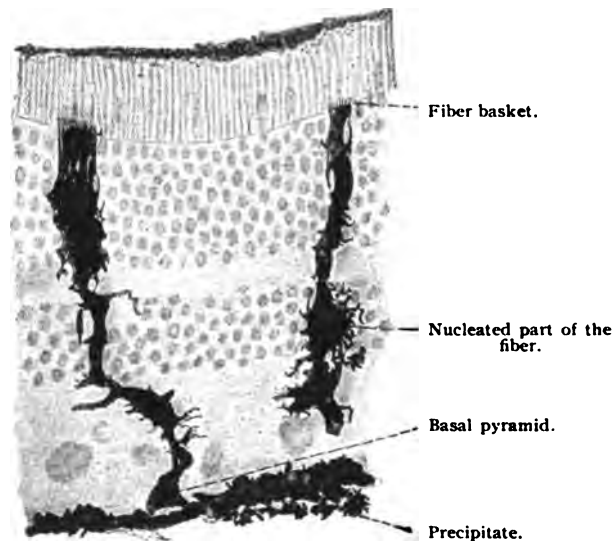

FIG. 413.—GOLGI PREPARATION OF RADIAL FIBERS IN A THICK SECTION OF THE HUMAN RETINA. The fine processes of the fibers in the outer nuclear layer appear as a compact mass. $\times 360$.

occur at quite regular intervals. "Twin cells" have been described as joined by a short bridge, only one of the pair having a neuraxon. The branched dendrites of these ganglion cells extend into the inner reticular layer; their neuraxons pass toward the papilla of the optic nerve and except for the internal limiting membrane which covers them, they form the innermost layer of the retina. Collaterals have been detected returning from this *nerve fiber layer* to branch about the cell bodies of the ganglion layer. The nerve fiber layer also contains the centrifugal fibers which terminate in the inner nuclear layer. The fibers are all non-medullated.

Summary. The elaborate subdivision of the retina into eleven layers should not be allowed to obscure the essential features, namely, that it

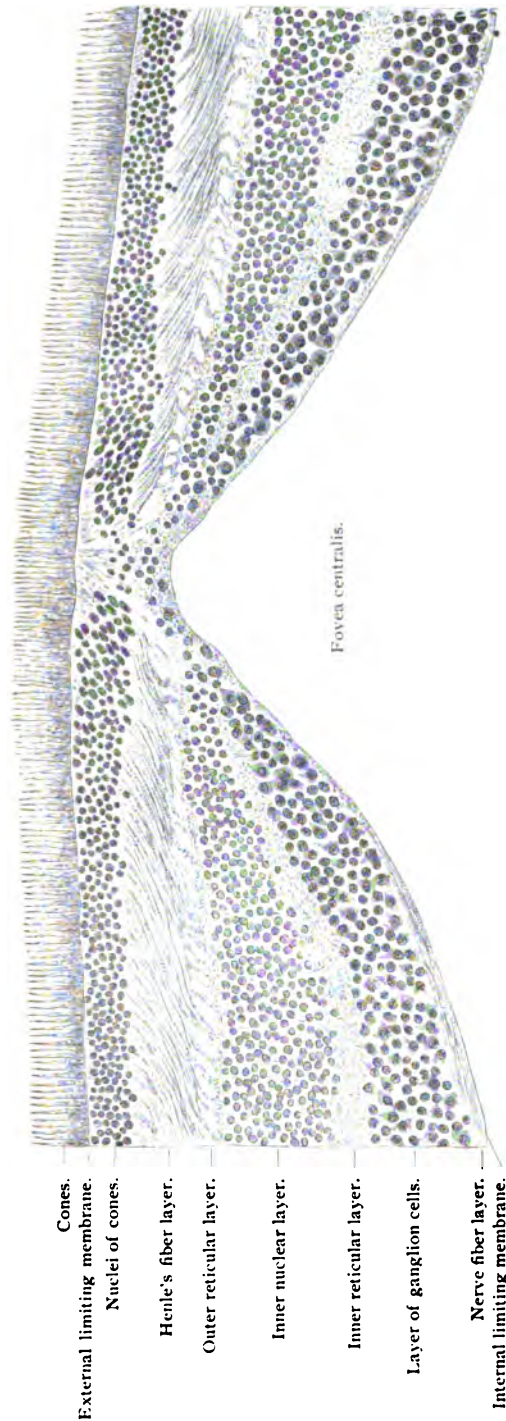

FIG. 414.—HORIZONTAL SECTION THROUGH THE MACULA AND THE FOVEA OF A MAN SIXTY YEARS OLD. $\times 135$. (Schaper.)

The nerve fiber layer, like all the layers, is thicker on the side toward the papilla of the optic nerve than on the opposite side; in the latter situation the nerve fibers are seen in transverse section as minute dots. The section is not through the exact center of the fovea, for there only cone cells are present; no remnants of the confluence of the inner granule and ganglion cell layers are found.

consists of an outer pigmented and an inner visual layer. The latter includes an outer layer of visual cells,—rod cells and cone cells. The bipolar cells of the ganglion retinae receive dendritic fibers which have free endings between the visual cells. They give rise to branching neuraxons which communicate with the ganglion cells of the optic nerve. The neuraxons of the latter converge at the papilla of the nerve and extend to the brain. The retina also receives fibers from the brain. It contains an ectodermal supporting tissue, blood vessels in its inner layers, and nerve cells perhaps commissural, the significance of which is still obscure.

Macula lutea and fovea centralis. When vision is centered upon a particular object the eyes are so directed that the image of the object falls upon the *macula lutea* or yellow spot of the retina, within which there is a depression, the *fovea centralis*. The macula receives straight slender fibers from the papilla of the optic nerve which is close by on its median side; other coarser optic fibers diverge as they pass the macula, forming an ellipse around it. The retinal layers of the macula are arranged as show in Fig. 414. At its border the number of rod cells diminishes and within the macula they are entirely absent. The nuclei of the numerous cone cells, which are here somewhat smaller than elsewhere, form an inner nuclear layer of twice the usual thickness. The basal portions of the cone cells make a broad Henle's fiber layer and slope away from the fovea. The bipolar cells of the ganglion retinae are so numerous that their nuclei may form nine rows. The ganglion cells of the optic nerve are also abundant. All of these strata become thin toward the fovea, the deepest part of which contains scarcely more than the cone cells. In some individuals the slope of the sides of the fovea is less steep than in the figure; its depth is variable. The macula and fovea are saturated with a yellow pigment soluble in alcohol.

Pars ciliaris retinae. The optic nerve fibers and their ganglion cells disappear before reaching the ora serrata. The cone cells extend further than the rods, but the last of them appear to lack outer segments. By the thinning of the reticular layer the nuclear layers become confluent (Fig. 415). Near the ora serrata large clear spaces normally occur in the outer nuclear layer and they may extend into the deeper layers (Fig. 415). The radial sustentacular cells form a simple columnar epithelium as the other layers disappear, and they constitute the visual layer of the pars ciliaris. The pigmented epithelium is apparently unmodified as it extends from the optic to the ciliary portion. Along the inner surface of the visual layer of the ciliary retina the cells produce horizontal fibers closely packed, which form a refractive hyaline membrane.

Zonula ciliaris. Some fibers arising from the pars ciliaris immedi-

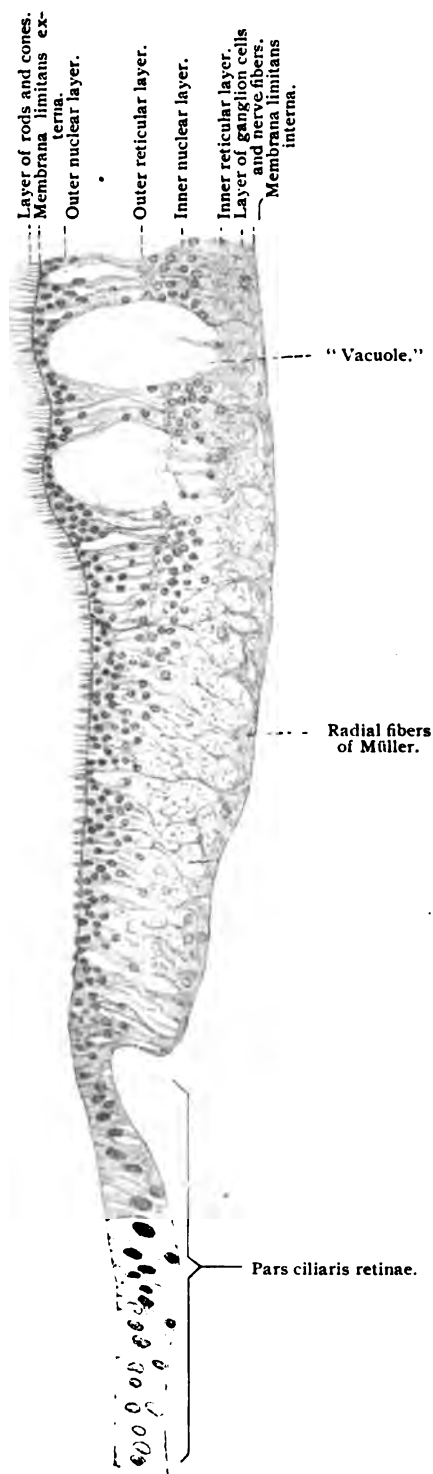

FIG. 415.—MERIDIONAL SECTION OF THE ORA SERRATA AND THE ADJACENT PORTION OF THE PARS CILIARIS RETINAE OF A MAN THIRTY-SEVEN YEARS OF AGE. X 180. (Schaper.)

ately in front of the ora serrata enter the vitreous body, but a much larger number pass between the ciliary processes to the lens. They are attached to the borders of its capsule, overlapping slightly its anterior and posterior surfaces. Thus they form the zonula ciliaris [suspensory ligament] which holds the lens in place (Fig. 410). The zonula is not a continuous layer, nor does it consist of two laminae, one to the anterior and the other to the posterior surface of the lens with a space between them. It consists rather of numerous bundles, between which and the vitreous body, and among the bundles themselves, there are *zonular spaces* [canals of Petit] which communicate with the posterior chamber.

OPTIC NERVE.

In its intraorbital portion the optic nerve is surrounded by prolongations of the meninges. On the outside is the dural sheath, consisting of

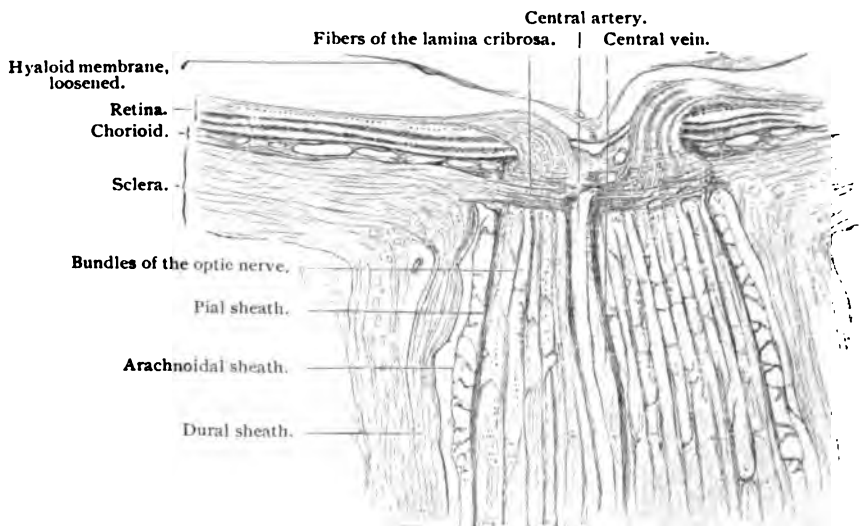

FIG. 416.—LONGITUDINAL SECTION OF THE OPTIC ENTRANCE OF A HUMAN EYE. $\times 15$. Above the lamina cribrosa is seen the narrowing of the optic nerve, due to its loss of myelin. The central artery and vein have been for the most part cut longitudinally, but above at several points transversely.

thick outer longitudinal and inner circular bundles of connective tissue with many elastic fibers. Internally it is connected with the arachnoid layer by few dense strands of tissue, and the arachnoid joins the pial sheath by many branched trabeculae. The pia surrounds the entire nerve and sends anastomosing layers among the bundles of nerve fibers. The latter are slender and medullated but without a neurolemma; they are supported by long-rayed *neuroglia* cells which extend between the individual fibers, but are most numerous at the periphery of the bundles and of the entire

nerve. Thus the optic nerve differs from the peripheral nerves and resembles a cerebral commissure.

At the posterior surface of the eye the dura blends with the sclera. Continuous with both is the dense elastic *lamina cribrosa* which is perforated by the optic nerve fibers. The chorioid and the pia are also in relation with the lamina (Fig. 416). As the optic nerve passes the lamina, its fibers lose their myelin and radiate into the nerve fiber layer of the retina. The central artery and vein of the retina enter the optic nerve in its distal half, and appear at the fundus of the eye in the center of the optic papilla. Their branches spread in the inner layers of the retina, outside of the *membrana limitans interna*.

LENS.

The lens is a biconvex structure having an anterior and a posterior pole, and a vertical equatorial plane. It is enclosed in a thick transparent elastic *capsule* which is $6.5\text{--}25\ \mu$ thick in front, and $2\text{--}7\ \mu$ thick behind. Within the capsule the anterior surface of the lens is formed by the *lens epithelium*, a single layer of cells $2.5\ \mu$ thick at the pole but becoming taller

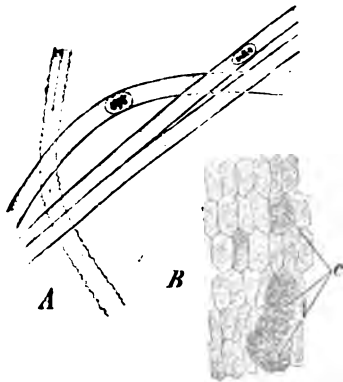

FIG. 417.—LENS FIBERS OF A NEW-BORN INFANT.

A, Isolated lens fibers, three with smooth, one with dentate borders. $\times 240$. B, Human lens fibers cut transversely; C, section through club shaped ends. $\times 560$.

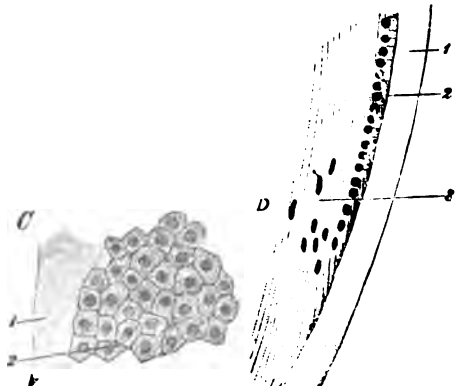

FIG. 418.—CAPSULE AND EPITHELIUM OF A LENS OF ADULT MAN.

C, Inner aspect. D, Lateral aspect, from a meridional section through the equator of the lens; 1, capsule; 2, epithelium; 3, lens fibers. $\times 240$.

at the equator. There they are continuous with the elongated *lens fibers* of the posterior layer, which collectively are called the *substantia lentis*. New fibers are formed by the mitosis of cells at the periphery of the posterior layer. The lens fibers are generally six-sided prisms, somewhat enlarged at one or both ends. The central fibers have lost their nuclei; their boundaries are wavy or notched. These, which were the first to

form, constitute a dense mass, the *nucleus of the lens*. The outer fibers of the *cortical substance* are softer. They have smooth borders, and nuclei which are chiefly in the equatorial plane. Their protoplasm is transformed into a clear fluid substance, said to be chiefly a globulin. The fibers are united to one another by a small amount of cement substance, which is more abundant at the poles; after maceration of the lens it generally radiates from either pole, forming a stellate figure around each. These have three rays in older embryos and ordinarily nine rays in the adult. The lens fibers all run in the meridional direction from the anterior stellate rays to the posterior. The nearer the anterior pole they arise, the further from the posterior pole they terminate, and vice versa, since no fiber is long enough to extend from one pole to the other. The fibers of the cortical substance are said to form about 2000 radial lamellae comparable with the segments of an orange. Owing to the differences in consistency of fibers of various ages, concentric lamellae may be separated in hardened lenses.

VITREOUS BODY.

The corpus vitreum consists of the fluid *vitreous humor* and loose fibrous strands of *stroma*. Although some recent pathological cases suggest that the latter are arranged like the septa of an orange, it has not been established that they have any definite arrangement. The cells of the vitreous body are round forms, probably leucocytes, and stellate or spindle shaped forms representing the connective tissue which invaded the vitreous body with the blood vessels. The latter have atrophied and been resorbed. Opaque flakes which occur normally and float into the field of vision as "*muscae volitantes*," have been ascribed to fragments of degenerated tissue; vacuolated degenerating cells have been observed. Crystals may form and settle in the lower part of the bulb. The vitreous body is bounded by a very resistant thick fibrous layer which does not justify the term *hyaloid membrane*.

TUNICA VASCULOSA.

Chorioid. Between the sclera and the chorioid there is a loose tissue containing many elastic fibers and branched pigment cells, together with flat non-pigmented cells. In separating the sclera from the chorioid this layer is divided into the *lamina fusca* of the sclera and the *lamina supra-chorioidea*. Internal to the latter is the *lamina vasculosa* which forms the greater part of the chorioid. It contains many large blood vessels imbedded in a loose elastic connective tissue, some of its cells being branched and pigmented; others without pigment are flat and arranged in layers surround-

ing the vessels. A thin inner layer of blood vessels, the *lamina choriocapillaris*, consists of a very close network of wide capillaries. The choriocapillaris is separated from the pigmented epithelium of the retina by a structureless elastic lamella which may be $2\ \mu$ thick. This *lamina basalis* shows the imprint of the polygonal retinal cells on its inner surface and is associated with fine elastic networks toward the choriocapillaris.

Between the vascular lamina and the choriocapillaris there is a boundary layer of fine elastic networks generally without pigment. Here in ruminants and horses there are many wavy bundles of connective tissue which give to the eyes of those animals a metallic luster. Such a layer is known as the *tapetum fibrosum*. The similarly iridescent *tapetum cellulosum* of the carnivora is formed of several layers of flat cells which contain numerous fine crystals.

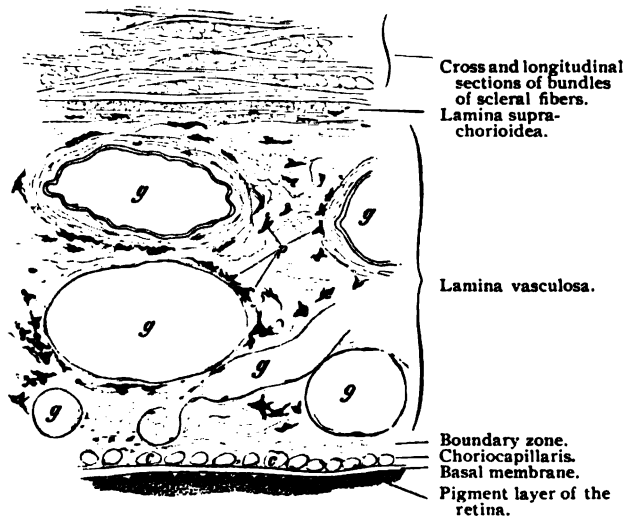

Fig. 419.—VERTICAL SECTION THROUGH A PART OF THE HUMAN SCLERA AND THE ENTIRE THICKNESS OF THE CHORIOID. $\times 100$.

g, Large vessels; p, pigment cells; c, cross sections of capillaries.

The *ciliary body* encircles the eye as a muscular band, attached to the inner surface of which there are from 70 to 80 meridional folds, the *ciliary processes* (Fig. 410). The equator of the eye is vertical, like that of the lens, and the meridians are antero-posterior. The processes begin low at the ora serrata and rise gradually to a height of 1 mm., terminating abruptly near the border of the lens. Each process consists of fibrillar connective tissue containing numerous elastic fibers and blood vessels, and is bounded toward the pars ciliaris retinae by a continuation of the lamina basalis which forms intersecting folds. The ciliary processes, which are compressible, may serve to prevent the increase of intraocular pressure during the contraction of the ciliary muscle. The *ciliary muscle* is a band of

smooth muscle fibers about 3 mm. broad and 0.8 mm. thick anteriorly; it arises beneath the sinus venosus of the sclera and tapers toward the ora serrata (Fig. 410). It consists of two sets of fibers, the *meridional* and

circular. The meridional fibers as seen in section (p. 356), form a triangular group converging toward the sinus venosus. Their numerous outermost bundles mixed with elastic tissue are applied to the scleral surface. Anteriorly the bundles become gradually shorter and more radially placed so that those in the front of the muscle are perpendicular to the sclera. The radial fibers are classed as a separate group by Professor Stöhr. The circular fibers

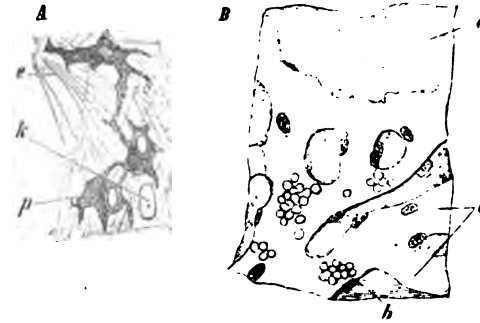

FIG. 420.—A, FROM A TEASED PREPARATION OF A HUMAN CHOROID. $\times 240$. p, Pigment cells; e, elastic fibers; k, nucleus of a flat non-pigmented cell; the cell body is invisible.

B, PORTION OF A HUMAN CHORIOCAPILLARIS AND THE ADHERENT LAMINA BASALIS. $\times 240$. c, Wide capillaries, some of which contain (b) blood corpuscles; e, lamina basalis, showing a fine "lattice work."

which vary in number indifferent individuals form that part of the ciliary muscle which is nearest to the equator of the lens.

The *iris* consists of its *stroma* anteriorly and the *pars iridica retinae*

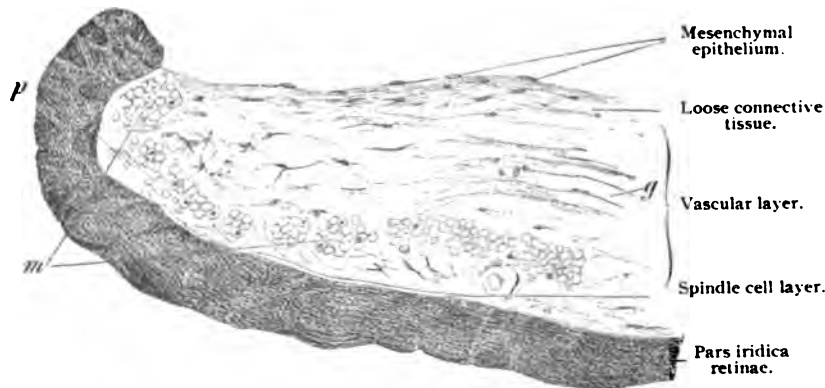

FIG. 421.—VERTICAL SECTION OF THE PUPILLARY PORTION OF A HUMAN IRIS. $\times 100$. About one-fifth of the entire width of the iris is shown.

g, Blood vessel, with thick connective tissue sheath; m, sphincter pupillae muscle cut transversely; p, pupillary border of the iris.

posteriorly, and is covered by the mesenchymal epithelium of the chambers of the eye. The anterior epithelium is a simple layer of flat polygonal cells [unfortunately named endothelium]. The stroma consists anteriorly

of a network of stellate cells in part pigmented. It is followed by a vascular layer of fine loose connective tissue with few elastic fibers. Its stellate cells, which in blue eyes are not pigmented, form elongated polygonal meshes. The vessels are radial, and have a thick connective tissue externa but a very weak circular musculature. Among the vessels near the free border of the iris, there are smooth muscle fibers which form a band 1 mm. wide encircling the pupil. This is the *sphincter muscle of the pupil*. A few radial muscle fibers also occur among the vessels. The *dilator muscle of the pupil* is behind the vascular layer. It is a continuous layer of radially arranged smooth muscle fibers, beginning near the pupil and extending to the ciliary body. The contractile portion of the spindle shaped muscle cells forms a membrane-like layer resting against the pars iridica retinae, with which the pigmented nucleated portion of the cells seems to unite. These muscle cells have been thought to arise from the outer layer of the retinal cup. Except in albinos both layers of the retina are here heavily pigmented, and apart from their embryological development they would be regarded as a single layer.

TUNICA FIBROSA.

The sclera consists of interwoven bundles of connective tissue, chiefly meridional and longitudinal. Elastic tissue accompanies the bundles and is especially abundant at the insertions of the ocular muscles. The flat irregular cells of the connective tissue are surrounded by tissue spaces as in the cornea. Next to the chorioid, the sclera forms a pigmented *lamina fusca* which has already been described. The sclera becomes thinner anteriorly where it is absolutely continuous with the transparent cornea. The corneal boundary is oblique, being bevelled at the expense of its anterior surface.

The cornea (Fig. 422) consists of an outer epithelium, external basal membrane, substantia propria, internal basal membrane, and mesenchymal epithelium bounding the anterior chamber. The corneal epithelium, about .03 mm. thick, is stratified and consists of a basal layer of clearly outlined columnar cells followed by three or four rows of cuboidal cells and several layers of flattened superficial cells. The outer cells retain their nuclei. Peripherally the epithelium is continuous with that of the conjunctiva bulbi. The anterior basal membrane [Bowman's] is an almost homogeneous layer, sometimes as much as .01 mm. thick. Superficially it connects with the epithelial cells by bands and processes. Beneath it blends with the substantia propria, of which it is a modification. Since it is not formed of elastic substance the name "anterior elastic membrane" is not justified.

The substantia propria consists of delicate straight connective tissue fibrils which are united in bundles of an almost uniform thickness by a

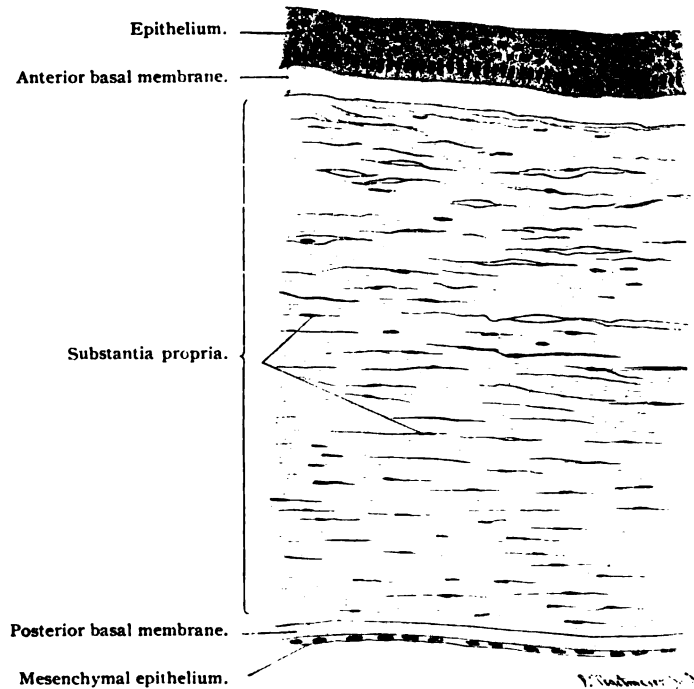

FIG. 422.—VERTICAL SECTION OF A HUMAN CORNEA. $\times 100$.



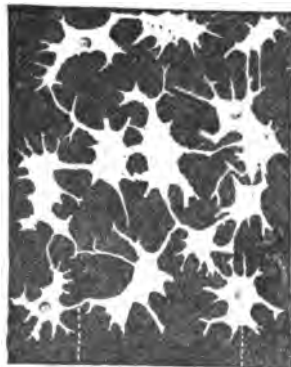

FIG. 423.—CORNEAL SPACES AND CANALICULI (IN WHITE) FROM A HORIZONTAL SECTION OF THE CORNEA OF AN OX. Silver preparation. $\times 240$.



FIG. 424.—CORNEAL CELLS FROM A HORIZONTAL SECTION OF THE CORNEA OF A RABBIT. $\times 240$.

(fluid?) interfibrillar cement. The bundles are cemented together, forming superposed flat lamellae parallel with the surface. The layers are

connected by an interlamellar cement substance, and by occasional oblique fiber-bundles. The latter so-called arcuate fibers are to be found especially between the anterior layers. In the cement substance, there is a system of branched canaliculi, dilated in places to form oval spaces. The latter are between lamellae but the canaliculi extend among their constituent fiber-bundles. Within the spaces there are flat stellate anastomosing cells, the branches of which extend into the canals and tend to unite with those of neighboring cells at right angles. The cells and their processes are more or less surrounded by tissue fluid. Leucocytes enter the canals and are normally found in the cornea; if the cornea is inflamed they become abundant. Blood vessels and lymphatic vessels are absent.

The posterior basal membrane [Descemet's membrane] is a clear elastic lamina, $6\ \mu$ thick. Its inner surface in the adult shows hemispherical elevations. The mesenchymal epithelium is a simple layer of flat polygonal cells. The iris sends connective tissue prolongations over the peripheral part of the inner corneal surface. Collectively they are called the *ligamentum pectinatum* of the iris. As compared with those of the ox and horse, in man they are rudimentary.

BLOOD VESSELS.

The central vessels of the retina supply a part of the optic nerve and the retina; the ciliary vessels supply the rest of the eye. These two sets of vessels anastomose with one another only at the entrance of the optic nerve (Fig. 425).

The *ciliary arteries* are (1) the *short posterior ciliary arteries* to the chorioid; and (2) the *long posterior ciliary arteries* which with (3) the *anterior ciliary arteries* supply chiefly the ciliary body and iris. The three groups will be considered in turn.

1. After supplying the posterior half of the surface of the sclera, some twenty branches of the short posterior ciliary arteries penetrate the sclera around the optic nerve. They form the capillaries of the lamina choriocapillaris. At the entrance of the optic nerve they anastomose with branches of the central artery of the retina (*c*) and thus form the *circulus arteriosus nervi optici*. At the ora serrata they anastomose with recurrent branches of the long posterior ciliary and the anterior ciliary arteries.

2. The two long posterior ciliary arteries also penetrate the sclera near the optic nerve (*r*). They pass, one on the nasal and the other on the temporal side of the eye, between the chorioid and sclera to the ciliary body. There each artery divides into two diverging branches extending along the

Circulus Arteriosus Major.

ciliary border of the iris. By the anastomosis of these four branches a vascular ring is formed, the *circulus iridis major* (2), from which numerous branches proceed to the ciliary processes (3) and to the iris (4). Near

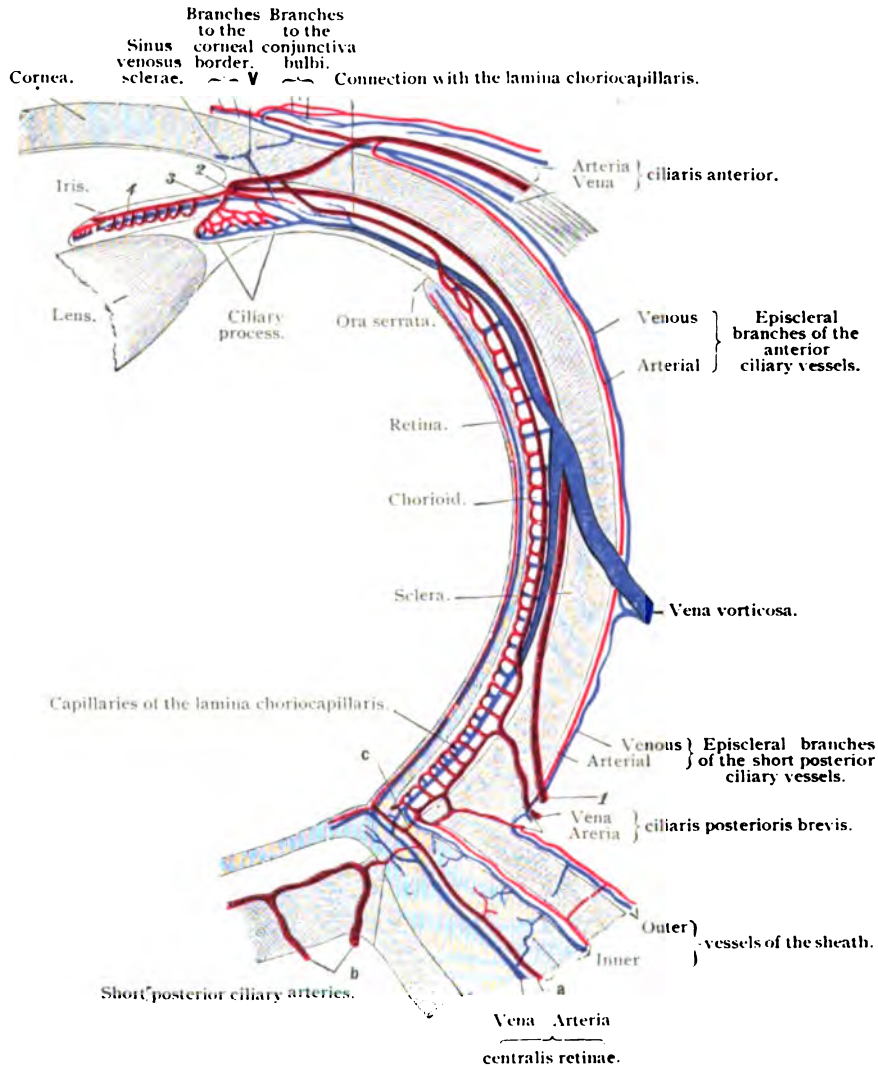

FIG. 425.—BLOOD VESSELS OF THE EYE. (After Leber.)

The retina, optic nerve, and tunica fibrosa are stippled; the tunica vasculosa is blank. V, Connection of the anterior ciliary artery with the *circulus iridis major*.

the pupillary border of the iris the arteries form an incomplete ring, the *circulus iridis minor*.

3. The anterior ciliary arteries arise from those supplying the recti

muscles, penetrate the sclera near the cornea, and in part join the circulus iridis major, in part supply the ciliary muscle, and in part through recurrent branches, connect with the lamina choriocapillaris. Before penetrating the sclera the anterior ciliary arteries give off posteriorly branches for the anterior half of the sclera, and anteriorly branches for the conjunctiva bulbi and the corneal border. The cornea itself is without vessels, but at its border, between the anterior lamellae of the substantia propria, there are terminal loops.

The *veins* generally proceed toward the equator, uniting in 4 (less often in 5 or 6) *venae vorticosae*. These pass directly through the sclera and empty into one of the *ophthalmic veins*. Besides the *venae vorticosae* there are small veins accompanying the short posterior and the anterior ciliary arteries. The short ciliary veins receive branches from the ciliary muscle, the episcleral vessels, the conjunctiva bulbi and the periphery of the cornea. The episcleral veins also connect with the *venae vorticosae*. Within the sclera near the cornea there is a circular vein receiving small branches from the capillaries of the ciliary muscle. This *sinus venosus sclerae* [canal of Schlemm] connects with the anterior ciliary veins.

Arteria centralis retinae. From 15 to 20 mm. from the eye the central artery of the retina passes to the axis of the optic nerve and proceeds to the optic papilla. There it divides into two branches directed upward and downward respectively, and these by further subdivision supply the entire pars optica retinae. The branches are chiefly in the inner layers but may extend into the outer reticular layer; they are absent from the fundus of the fovea centralis. Within the optic nerve the artery sends out numerous little branches which anastomose with small vessels which have entered the sheaths from the surrounding fat; and also with branches of the short posterior ciliary arteries (Fig. 425, b).

The central vein of the retina receives two main branches at the optic papilla and follows the artery along the axis of the optic nerve.

CHAMBERS AND SPACES OF THE EYE.

The eye contains no lymphatic vessels but is provided with communicating tissue spaces, bounded by mesenchymal cells or epithelia. These include the canaliculi of the cornea and sclera; and the *anterior chamber* of the eye which through the capillary interval between the lens and iris connects with the *posterior chamber*, and the latter is prolonged into the *zonular spaces*. Irregular extensions of the anterior chamber, associated with the pectinate ligament of the iris, are called *spaces of the angle of the iris* [spaces of Fontana]. They are but slightly developed in man. Pos-

teriorly the tissue spaces include the *hyaloid canal* of the vitreous body; the very narrow *perichorioideal space* between the chorioid and sclera; the subdural and subarachnoid spaces of the optic sheaths, named the *intravaginal spaces*; and finally the *interfascial space* [of Tenon] which surrounds most of the sclera and is prolonged as a supradural space around the optic nerve. These spaces may be filled from the subarachnoid of the brain. They contain a "filtrate from the vessels." The interfascial and perichorioideal spaces hold but little fluid; acting as bursae, they may facilitate the movements of the eye.

NERVES.

Apart from the optic nerve, the eye is supplied by the *short ciliary nerves* from the ciliary ganglion, and the *long ciliary nerves* from the nasociliary branch of the ophthalmic nerve. The ciliary nerves penetrate the sclera near the optic nerve and send branches containing ganglion cells to the vessels of the chorioid. The nerves pass forward between the chorioid and sclera to the ciliary body, where they form a circular ganglionated plexus, the *plexus gangliosus ciliaris*. Its branches extend to (1) the ciliary body, (2) the iris and (3) the cornea.

FIG. 125.—FROM A SECTION OF THE HUMAN CORNEA.
X 240.

a, A dividing nerve penetrating the anterior basal membrane; s, subepithelial plexus beneath the cylindrical cells; n, fibers of the intrapitheeal plexus ascending between the epithelial cells.

The nerves of the ciliary body form a delicate network on its scleral surface; they supply its muscle fibers and those of the vessels with slender motor endings, and between the ciliary muscle bundles they have branched free endings, perhaps sensory.

The medullated nerves of the iris lose their myelin and form plexuses as they pass toward the pupillary margin. A sensory plexus is found just beneath the anterior surface, and motor fibers supply the sphincter, dilator and vascular muscles. The existence of ganglion cells in the human iris is denied.

The nerves of the cornea enter it from the *plexus annularis* in the sclera just outside. The annular plexus also sends fibers into the conjunctiva, where they end in networks, and in bulbous corpuscles (Fig. 128, p. 106) situated in the connective tissue close to the epithelium. Such corpuscles may be found 1 or 2 mm. within the corneal margin. The corneal nerves become non-medullated and form plexuses between the

lamellae throughout the stroma. They extend into the epithelium and there form a very delicate plexus with free intercellular endings.

EYELIDS.

The eyelids or *palpebrae* (Fig. 427) are covered with thin skin provided with fine lanugo hairs; small sweat glands extend into the corium. The latter contains pigmented connective tissue cells, which are rare elsewhere in the corium. The subcutaneous tissue is very loose, having many elastic fibers and few or no fat cells. Near the edge of the lid there are two or three rows of large hairs, the eyelashes or *cilia*, the roots of which extend obliquely, deep into the corium. Since they are shed in from 100 to 150 days they occur in various stages of development. They are provided with small sebaceous glands, and the *ciliary glands* [of Moll] open close beside or into their sheaths. The ciliary glands are modified sweat glands with simpler coils which may show successive constrictions; "a branching of the tubules has been observed."

The central portion of the eyelids is muscular. Beneath the subcutaneous tissue there are striated bundles of the *orbicularis palpebrarum* extending lengthwise of the lid. A subdivision of this muscle found behind the roots of the cilia is called the *musculus ciliaris Riolani*. Posterior to the orbicularis muscle are found the terminal radiations of the tendon of the *levator palpebrae*. A part of these are lost in connective tissue; another part associated with smooth muscle fibers, is inserted into the upper border of the *tarsus* and forms the *superior tarsal muscle*. This occurs in the upper lid, but correspondingly in the lower lid the radiations from the *inferior rectus* muscle contain smooth muscle fibers, forming the *inferior tarsal muscle*.

The inner portion of the lids consists of the conjunctival epithelium and the underlying connective tissue including the *tarsus*. This is a plate of dense connective tissue which gives firmness to the lid. It begins at the free edges and extends over the adjacent two-thirds of the lid close to the conjunctiva. Imbedded in its substance in either lid there are about 30 *tarsal glands* [Meibomian], which consist of a wide excretory duct opening along the palpebral border and of small acini with short stalks which enter it from all sides. In structure they resemble sebaceous glands. At the upper end of the tarsus and partly enclosed in its substance, there are branched tubular *accessory lachrymal glands*. They occur chiefly in the medial (nasal) half of the lid.

The tunica propria of the palpebral conjunctiva contains plasma and lymphoid cells; the latter invade the epithelium beneath which in some animals they form nodules. The stratified epithelium of the skin gradually

changes to that of the conjunctiva, which has several basal layers of cuboidal cells and a superficial layer of short columnar cells. The latter are

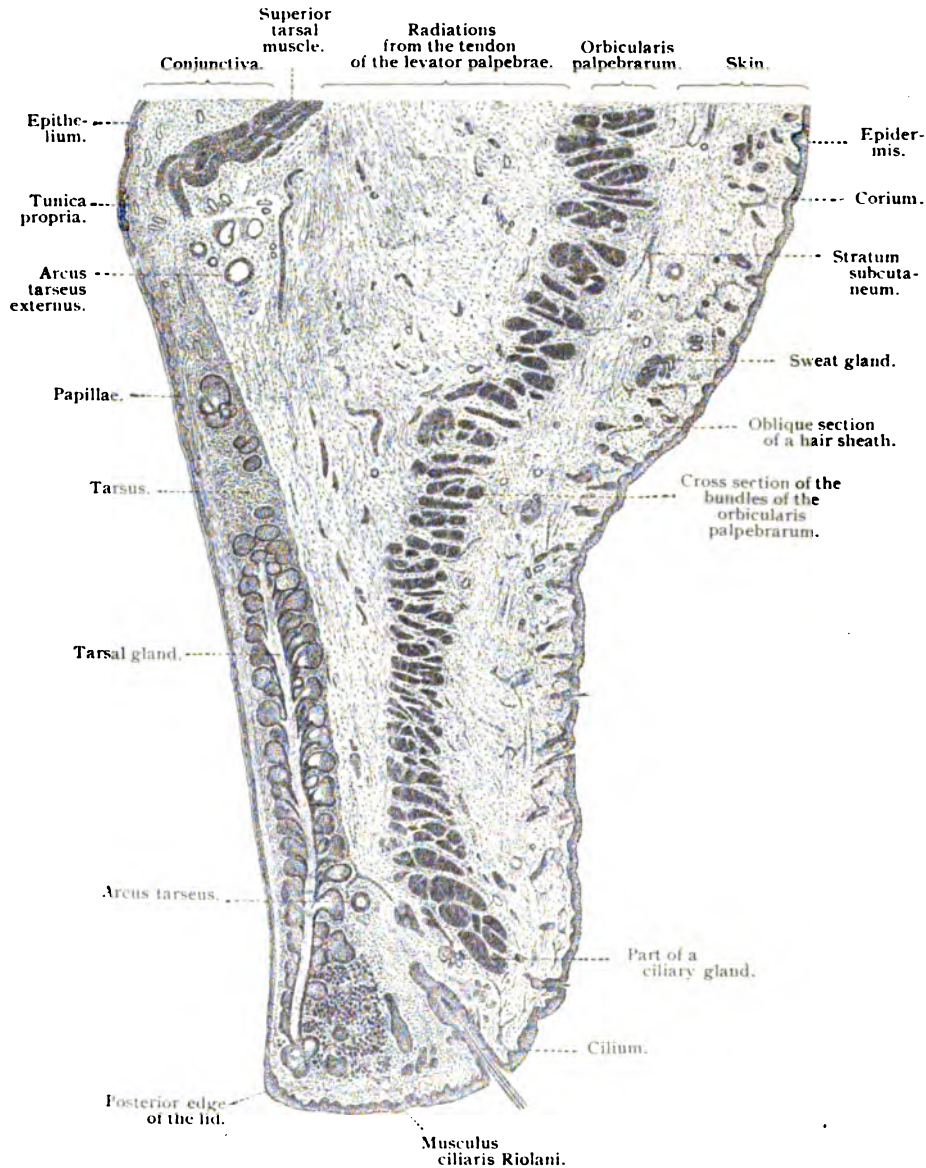

FIG. 427.—SAGITTAL SECTION OF THE UPPER LID OF A SIX MONTHS CHILD. The outlet of the tarsal gland was not in the plane of section. $\times 15$.

covered by a thin cuticula, and goblet cells are found among them. The transition from the superficial squamous cells to the columnar form may

occur at the posterior edge of the lid or quite high on the conjunctival surface. Toward where the palpebral conjunctiva arches to form that of the bulb, its epithelium is so folded that in sections it may seem to form glands.

The conjunctiva bulbi is similar to that of the lid. Its outer epithelial cells, however, become squamous toward the cornea and over the exposed portion of the eye. Its basal cells contain pigment, except in the European races. The yellow color, often most pronounced near the medial border of the cornea and known as *pinguecula*, is said not to be due to fat or to an epithelial pigment; it accompanies a thickening of the connective tissue layer. The tunica propria forms well marked papillae near the cornea. Its lymphocytes may form nodules, as many as twenty having been found in the human conjunctiva bulbi. Occasional mucous glands occur. (It may be noted that the entire anterior covering of the bulb of the eye is named by some the *conjunctiva bulbi*, which accordingly is divided into the *conj. sclerae* and the *conj. corneae*.)

At the medial angle of the lids there is a thin fold of connective tissue covered with stratified epithelium; this *plica semilunaris* is a rudimentary third lid. The nodular elevation of tissue at the medial angle, the *caruncula lacrimalis*, resembles skin except that a stratum corneum is lacking; it contains fine hairs, sebaceous and accessory lachrymal glands, and in its middle part small sweat glands.

The blood vessels of the lids proceed from branches approaching the lateral and medial angles of the eye. They form an arch, the *arcus tarsus externus*, at the upper border of the tarsus (Fig. 427). They extend into the conjunctiva bulbi, and near the margin of the cornea they pass inward to unite with the anterior ciliary vessels (Fig. 425). The lymphatic vessels form a close network beneath the palpebral conjunctiva and a loose one in front of the tarsus. Whether the lymphatic vessels of the conjunctiva bulbi end blindly toward the cornea or connect with the canaliculi, has not been determined. The nerves form a very thick plexus in the tarsus and supply the tarsal glands. There are free endings in the conjunctival epithelium, and bulbous corpuscles in the connective tissue beneath.

LACHRYMAL GLANDS.

The lachrymal glands are compound tubular glands with several excretory ducts. These are lined with a double row of epithelial cells, the superficial layer being columnar. The excretory ducts pass gradually into long intercalated ducts with a low epithelium. These terminate in tubules presenting two forms of cells and surrounded by a *membrana propria*. The cells of one form are tall when filled with secretion, which occupies the superficial half of the cell; when empty they are shorter.

The cells of the other form are low when full of secretion, which gathers in a large round mass, leaving only a thin basal layer of protoplasm. Inter-cellular secretory capillaries and secretory granules have been demonstrated. Between the gland cells and the basement membrane there are occasional flat cells, a continuation of the deeper layer of the epithelium

of the duct. The blood vessels and nerves are similar to those of the oral glands.

The two *lachrymal ducts* which at the medial angle of the eye connect with the *nasolachrymal duct*, must not be mistaken for the excretory ducts of the lachrymal glands. The former consist of stratified epithelium with squamous cells and an elastic tunica propria. They are surrounded by striated muscle

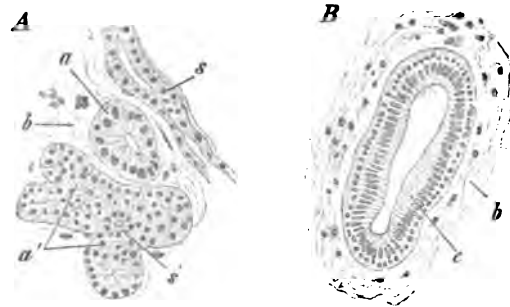

FIG. 428.—FROM A SECTION OF A HUMAN LACHRYMAL GLAND. X 420.

A, Gland body; a, tubule cut across; a', group of tubules cut obliquely; s, intercalated tubule; s', intercalated tubule in cross section; b, connective tissue. B, cross section of an excretory duct; e, two-rowed cylindrical epithelium; b, connective tissue.

fibers, chiefly longitudinal. The lachrymal sac, which is provided with small branched tubular glands, and the nasolachrymal duct, are lined with two-rowed columnar epithelium and a lymphoid tunica propria, which is separated from the underlying periosteum by a dense plexus of veins.

EAR.

DEVELOPMENT AND GENERAL ANATOMY.

The ear is divided into three parts: the *external ear*, including the auricle which projects from the surface of the body, and the external auditory meatus which is the passage leading to the tympanic membrane or "drum"; the *middle ear*, including the tympanic cavity and the chain of three bones extending across it; and the *internal ear* which is a system of epithelial ducts in connection with the terminal branches of the acoustic nerve, found imbedded in the temporal bone.

The internal ear begins as a local thickening of the epidermal ectoderm near that portion of the medullary tube which later becomes the pons. The thickened areas are invaginated as shown in Fig. 429 A and B, and the pockets thus produced become separated from the epidermis in the form of *vesicles* [otocysts]. From near the center of the medial surface

of each, an ascending tubular outgrowth, the *endolymphatic duct*, arises, and its blind termination becomes enlarged to form the *endolymphatic sac*. The duct is seen in section in Fig. 429, C, and its upper end projects above the rest of the vesicle in Fig. 430, A. In the adult it terminates just beneath the dura.

In two places the medial and the lateral walls of the upper half of the vesicle approach one another, and after fusing they become thin and rupture so that two *semicircular ducts* are formed (Fig. 430, B and C). The space encircled by each duct may be regarded as a hole in the vesicle.

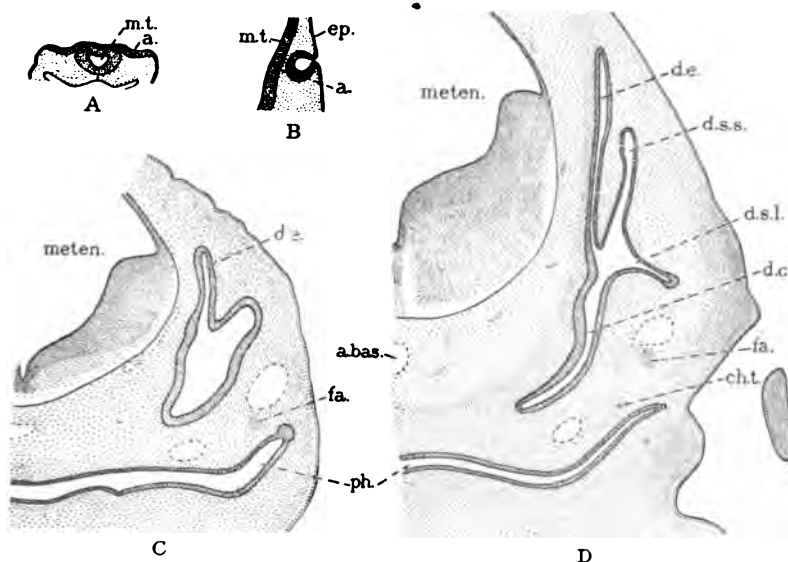

FIG. 429.—SECTIONS OF RABBIT EMBRYOS TO SHOW THE DEVELOPMENT OF THE EAR. $\times 9$.
A, 9 days, 3.8 mm.; B, 10 days, 3.4 mm.; C, 12½ days, 7.5 mm.; D, 14 days, 10 mm. a., Ectodermal epithelium which forms the membranous internal ear; a. bas., basilar artery; ch. t., chorda tympani; d. c., cochlear duct; d. e., endolymphatic duct; d. s. l., lateral semicircular duct; d. s. s., superior semicircular duct; ep., epidermis; fa., facial nerve; meten., metencephalon; m. t., medullary tube; ph., pharynx.

The two ducts in question are the *superior* and *posterior semicircular ducts* respectively. The third or *lateral semicircular duct* forms soon afterwards. In Figs. 429 D and 430 B it is a horizontal shelf-like projection of the vesicle, the center of which is to become perforated so that its rim forms the duct. The portion of the vesicle which receives the terminal openings of the three semicircular ducts is called the *utricle*. Since at one of their ends the superior and posterior ducts unite in a single stalk before entering the utricle, there are but five openings for the three ducts (Fig. 430 D). Near one end of each duct there is a dilatation or *ampulla*, where nerves terminate.

While the formation of the semicircular ducts is occurring in the upper part of the vesicle, the lower portion elongates and its end becomes coiled, eventually making two and a half revolutions. The coiled tube is the *ductus cochleae*; its distal end is the *caecum cupulare* and at its proximal end is the *caecum vestibulare* (Fig. 430 D, c. v.). A dilated sac formed at its proximal or upper end opposite the caecum vestibulare is the *sacculus*; in the adult the connection between the sacculus and ductus cochleae is relatively narrow and is called the *ductus reuniens* (Fig. 439). The portion of the original vesicle between the sacculus and utriculus, from which the endolymphatic duct arises, becomes a comparatively slender tube, the *ductus utriculo-saccularis* (Fig. 439).

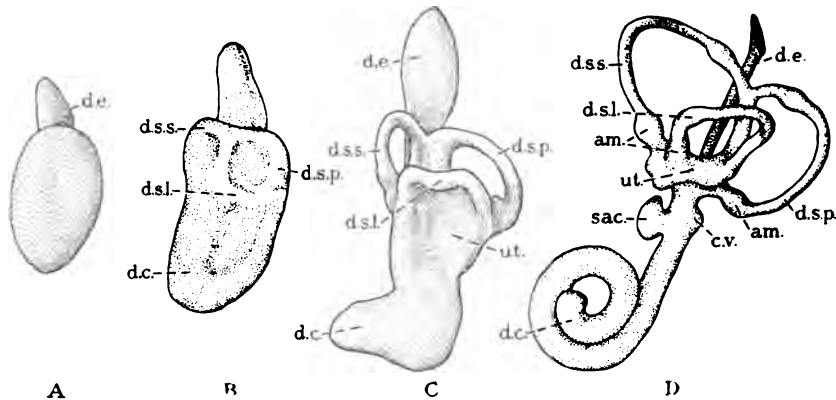

FIG. 430.—LATERAL OR EXTERNAL SURFACES OF MODELS OF THE MEMBRANOUS PORTION OF THE LEFT INTERNAL EAR FROM HUMAN EMBRYOS. Different enlargements. (After His, Jr.)

A, from an embryo of 6.9 mm.; B, 10.2 mm.; C, 13.5 mm.; and D, 22 mm. am., ampulla; c. v., caecum vestibulare of d. c., cochlear duct; d. e., endolymphatic duct; d. s. l., d. s. p., and d. s. s., lateral, posterior, and superior semicircular ducts; sac., sacculus; ut., utriculus.

The ectodermal vesicle thus produces a complex system of connected epithelial ducts, which are the superior, posterior, and lateral semicircular ducts, the utriculus, the utriculo-sacculary duct with the endolymphatic duct connected with it, the sacculus, ductus reuniens and ductus cochleae. They all contain a fluid called *endolymph*. The acoustic nerve terminates in branches between the epithelial cells in certain parts of the ducts. Round areas of neuro-epithelium are called *maculae acusticae*; there is one in the sacculus and another in the utriculus. Elongated areas are *cristae* and there is one in each of the three ampullae. The axis or *modiolus*, about which the cochlear duct is wound, contains the nerves which send terminal fibers to the *spiral organ* of the adjoining epithelium. In this they form a line of terminations along the medial wall of the cochlear duct, following its windings from base to cupula.

The *mesenchyma* immediately surrounding the system of ducts

becomes mucoid in appearance and cavities lined with mesenchymal epithelium are formed within it. They contain a tissue fluid called *perilymph*. Around the semicircular ducts the perilymph spaces are so large that the tissue between them is reduced to strands as shown in Fig. 431; these are sometimes called *ligaments*. The perilymph spaces around the semicircular ducts are irregularly arranged and communicate with one another at various points, but those around the cochlear duct form a single tube. It arises from the other spaces at the base of the cochlea and covers the lateral or outer surface of the ductus cochleae as it ascends to the

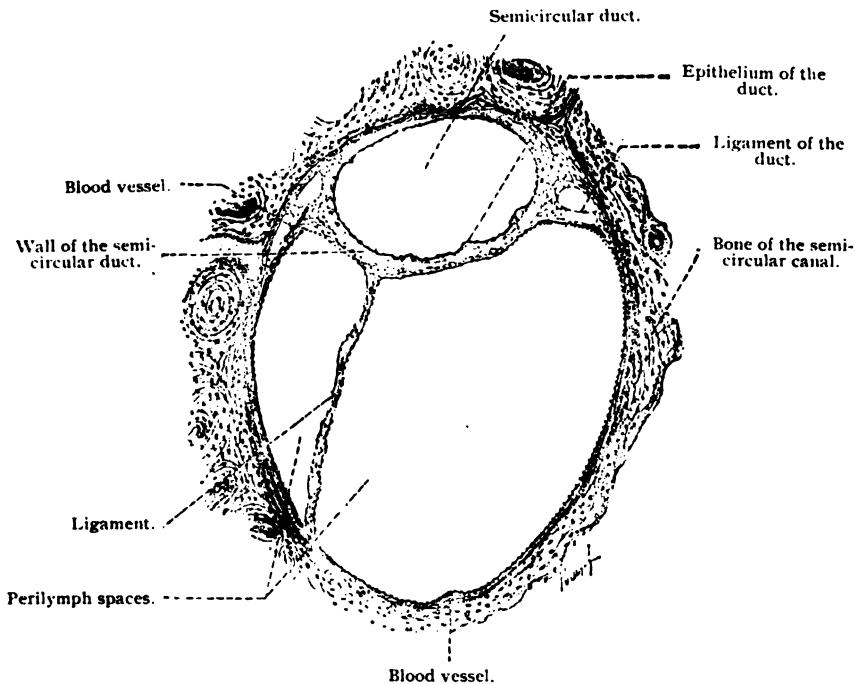

FIG. 431.—CROSS SECTION OF A SEMICIRCULAR DUCT AND THE ADJACENT PERILYMPH SPACES TOGETHER WITH THE SEMICIRCULAR CANAL OF BONE IN WHICH THEY ARE LODGED. From a human adult. $\times 50$. (Bohm and von Davidoff.)

cupula; there it turns and descends along the medial or inner surface of the ductus cochleae, ending blindly at the base not far from its origin. The ascending perilymph space excavated in the mesenchyma around the cochlear duct is the *scala vestibuli*. The descending space with which it connects at the cupula is the *scala tympani*. The arrangement of the cochlear duct and its scalae is shown in the section through the axis of the spiral, Fig. 432. The upper side of the figure is directed forward and outward in relation to the body.

The temporal bone develops from the mesenchyma surrounding the

of the malleus lying near it becomes imbedded in its mesenchymal layer, and its inner entodermal layer is made by the expansion of the tympanic cavity. The enlargement of the tympanic cavity continues after birth when it invades the spaces formed within the mastoid part of the temporal bone.

In spite of these modifications the course of the spiracular cleft is retained in the adult. The ectodermal depression and its surrounding elevations constitute the external ear; the pharyngeal outpocketing persists as the auditory tube and the tympanic cavity of the middle ear. It opens freely into the pharynx and contains air.

SACculus, UTRICULUS, AND SEMICIRCULAR DUCTS.

The walls of all these structures consist of three layers. On the outside there is connective tissue with many elastic fibers and occasional pigment cells. This is followed by a narrow basement membrane said to form small nodular elevations toward the third and innermost layer, the simple flat epithelium. Near the maculae and cristae the connective tissue and the basement membrane become thicker; the epithelial cells are columnar with a cuticular border. In the neuro-epithelium of these areas there are two sorts of cells, sustentacular and hair cells. The sustentacular or fiber cells extend clear across the epithelium and are somewhat expanded at both ends; they contain oval nuclei. Hair cells, which

receive the stimuli, are columnar cells limited to the superficial half of the epithelium; they have large spherical nuclei near their rounded basal ends, and a clump of fine agglutinated filaments projecting from their free surface. The nerves lose their myelin as they enter the epithelium and ascend to the bases of the hair cells. There they bend laterally, forming a dense network which appears as a granular layer in ordinary preparations; the granules are optical sections

FIG. 434. — OTOCONIA FROM THE SACCULUS OF AN INFANT. X 560.

and varicosities. The horizontal fibers terminate like their occasional branches, by ascending between the hair cells, on the sides of which they form pointed free endings. They do not reach the free surface of the epithelium. This surface is covered by a continuation of the cuticula, a "membrana limitans," which is perforated by the hairs. Over the two maculae there is a soft substance containing very many crystals of calcium carbonate, 1-15 μ long, which are named otoconia. (Large "ear stones" of fishes are called otoliths.) Over the cristae of the semicircular ducts there is a gelatinous substance, transparent in fresh preparations, but coagulated and rendered visible by reagents.

The "ligaments" of the ducts, the thin periosteum of the bony semi-circular canals, and the perilymph spaces lined with mesenchymal epithelium are seen in Fig. 431.

COCHLEA.

The relation between the ductus cochleae and the scalae tympani and vestibuli is shown in Fig. 435. The ductus is triangular in cross section, being bounded on its peripheral surface by the thick periosteum of the bony wall of the cochlea; on its apical surface (toward the cupula) by the *membrana vestibularis* [Reissner's membrane]; and on its basal or medial surface by the *lamina spiralis*. These three walls may be described in turn.

The peripheral wall of the cochlear duct is formed by the dense fibrous periosteum attached to the bone, together with a large mass of looser tissue

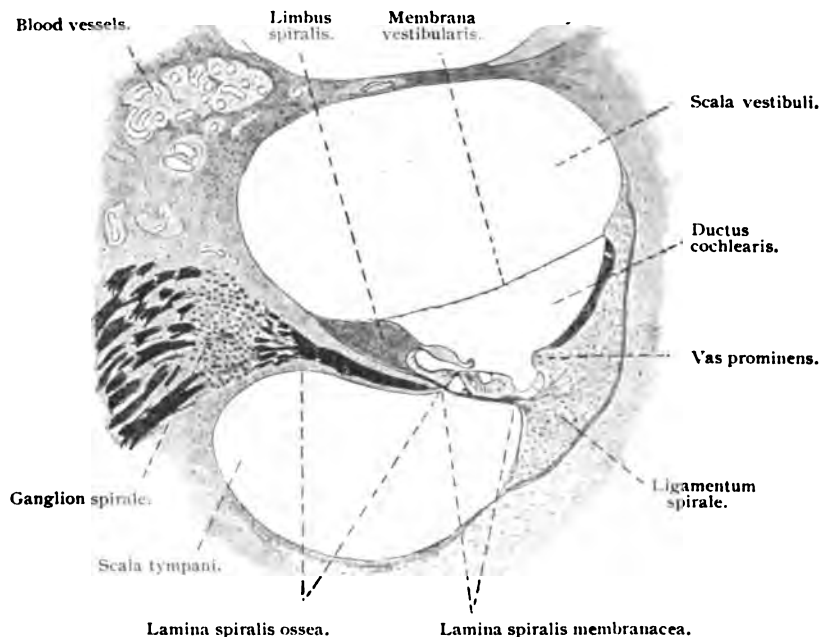

FIG. 435.—THE PORTION OF FIGURE 432 MARKED "SCALA VESTIBULI" AND "SCALA TYMPANI." $\times 50$.

crescentic in cross section, the *ligamentum spirale* (Fig. 435). The spiral ligament is covered by a layer of cuboidal epithelial cells belonging to the cochlear duct. Close beneath the epithelium there are blood vessels which are said to give rise to the endolymph. The thick plexus which they form is described as a band, the *stria vascularis*, which terminates more or less distinctly with the *vas prominens*. The latter occupies a low elevation of tissue which has its maximum development in the basal coil of the cochlea (Fig. 435).

The apical wall or *membrana vestibularis* consists of a thin layer of connective tissue bounded on one side by the mesenchymal epithelium of the scala vestibuli, and on the other by the simple flattened ectodermal epithelium of the cochlear duct.

The basal wall or *lamina spiralis* extends from the modiolus peripherally to the bony wall of the cochlea. Near the modiolus it lies between the two scalae but peripherally it is between the ductus cochleae and the scala tympani. Toward the modiolus it contains a plate of bone perforated for the passage of vessels and nerves; this part is the *lamina spiralis ossea*. The peripheral portion is the *lamina spiralis membranacea*.* Both parts

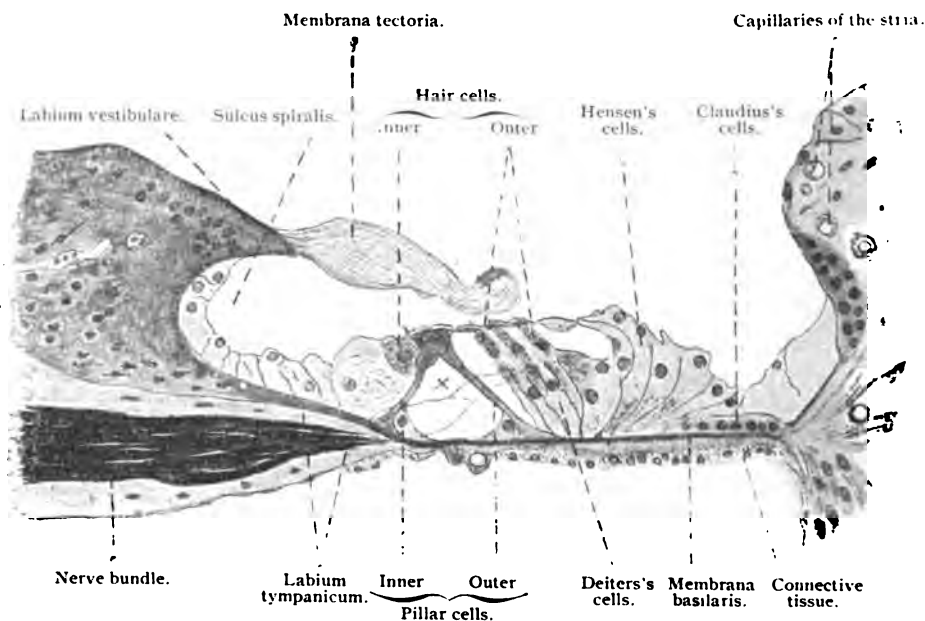

FIG. 436.—PORTION OF FIGURE 435. $\times 240$. x, Intercellular "tunnel" traversed by nerve fibers.

are covered below by the mesenchymal epithelium of the scala tympani, and above by the epithelium of the cochlear duct including its complex neuro-epithelium known as the *spiral organ* [of Corti].

Where the *membrana vestibuli* meets the osseous spiral lamina there is an elevation of tough connective tissue called the *limbus spiralis* (Fig. 435). It consists of abundant spindle-shaped cells and blends below with the periosteum of the spiral lamina. Superficially it produces irregularly hemi-

* The familiar term *lamina spiralis membranacea* employed by Professor Stöhr is not included among the *Nomina Anatomica*. In place of it is *lamina basilaris*. Whether the latter should be considered synonymous with the former, or should refer to the entire basal layer into a portion of which a *lamina spiralis ossea* projects, is not apparent.

spherical papillae found within the cochlear duct near the vestibular membrane. Further within the ductus cochleae there is a row of flat elongated forms directed from the modiolus toward the periphery; these are sometimes called Huschke's auditory teeth (Fig. 438). The papillae are covered by a simple layer of flat epithelium. As the limbus extends from the vestibular membrane toward the peripheral part of the cochlea, it terminates abruptly in an overhanging *labium vestibulare* beneath which is an excavation, the *sulcus spiralis* (Fig. 436). The basal wall of the sulcus is the *labium tympanicum*, found at the peripheral edge of the osseous spiral lamina. As the epithelium of the limbus passes over the labium vestibulare into the sulcus, it becomes cuboidal. A remarkable formation, non-nucleated, soft and elastic, projects from the labium vestibulare over the neuro-epithelium of the membranous spiral lamina. It is called the *membrana tectoria* and is considered to be a cuticular formation of the labial cells to which it is attached.

1. The lamina spiralis membranacea, or lamina basilaris (?), consists of four layers. The mesenchymal
 2. epithelium of the scala tympani is followed by a layer
 3. of delicate connective tissue prolonged from the periosteum of the scala. Its spindle cells are at right angles with the fibers of the overlying membrana basilaris. This membrane, which is beneath the epithelium of the cochlear duct, consists of coarse straight fibers extending from the labium tympanicum to the ligamentum spirale. They cause it to appear finely striated (Fig. 437). Peripherally (beyond the bases of the outer pillar cells) the fibers are thicker and are called "auditory strings"; they are shortest in the basal part of the cochlea and longest toward the apex, corresponding in length with the basal layer of the cochlear duct. These fibers have been thought to vibrate and assist in conveying sound waves to the nervēs.

The epithelial cells covering the basilar layer, present rows of highly modified forms extending up and down or lengthwise of the cochlear duct, and constituting the *spiral organ* [of Corti]. Next to the cuboidal epithelium of the sulcus spiralis there is a single row of *inner hair cells* (Fig. 436). These are short columnar cells which do not reach the bottom of the epithelium; each has about forty long stiff hairs on its free surface. The inner hair cells are followed peripherally by two rows of *pillar cells*, the *inner* and *outer*, which extend the whole length of the cochlear duct. As seen in cross section they are in contact above, but are separated below



FIG. 437.—SURFACE VIEW OF THE LAMINA SPIRALIS MEMBRANACEA OF A CAT. $\times 240$. Drawn with change of focus.

a. Epithelium (cells of Claudius) of the ductus cochlearis in focus; f, fibers of the membrana basilaris in focus; b, nuclei of the underlying connective tissue.

by a triangular intercellular space or "tunnel." The space is filled with soft intercellular substance. Thus they rest upon the basilar membrane in Λ -form. The inner pillar cells are said to be more numerous than the outer. Both forms are stiff bands with triangular expanded bases, which are associated with nucleated masses of protoplasm within the "tunnel." The "heads" or upper ends interlock, since the inner pillars are concave to receive the convex surface of the outer pillars. From the superficial surface of both, *plates* extend peripherally or outward, that of the inner pillar partly covering the head-plate of the outer pillar (Fig. 438). The

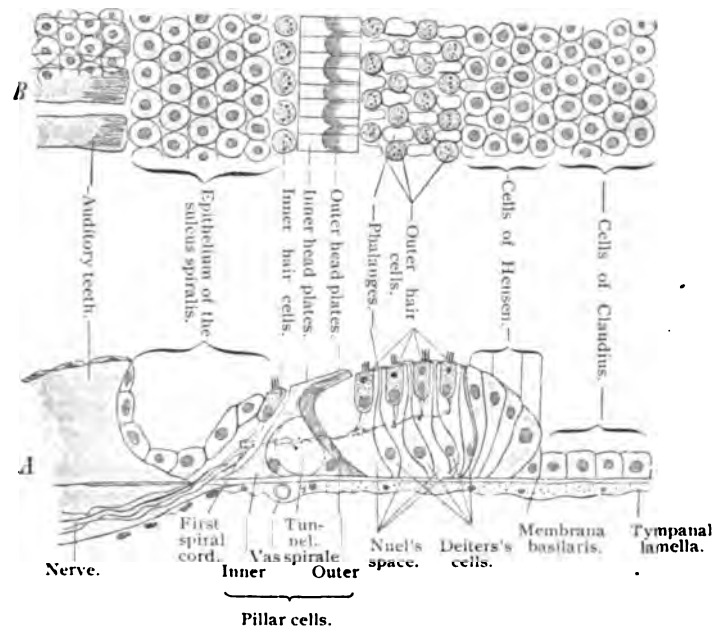

FIG. 438.—DIAGRAM OF THE STRUCTURE OF THE BASAL WALL OF THE DUCT OF THE COCHLEA. **A**, View from the side. **B**, View from the surface. In the latter the free surface is in focus. It is evident that the epithelium of the sulcus spiralis, lying in another plane, as well as the cells of Claudius, can be seen distinctly only by lowering the tube. The membrana tectoria is not drawn. The spiral nerve bundles are indicated by dots.

dark bodies in the heads of both pillars, and in the basal part of the outer ones, are not nuclei.

On the peripheral side of the outer pillars there are several rows (usually four) of *outer hair cells* separated from one another by *sustentacular cells* (Deiters's cells). The outer hair cells have shorter hairs than the inner ones, which otherwise they resemble. They do not extend to the basilar membrane, thus leaving unoccupied the communicating intercellular (Nuel's) spaces between the deeper portions of the sustentacular cells. Nuel's spaces connect with the tunnel. The sustentacular cells

are slender bodies each containing a stiff filament. They have a cap-like cuticular border so that they remotely resemble the distal phalanges of the fingers. The spaces between the "phalanges" are occupied by the outer hair cells. The cuticular expansions connect with one another forming a reticular membrane, into the apertures of which the hair cell processes extend. The sustentacular cells resemble the pillar cells, but their transformation into stiff fibers has not proceeded so far; the cuticular border is comparable with the head plate. The most peripheral of the sustentacular cells are followed by elongated columnar cells (cells of Hensen) which gradually shorten and pass into the undifferentiated epithelium of the cochlear duct. The low cells following Hensen's cells are the cells of Claudius. They are said to have branching bases which extend deep into the underlying tissue. In both the columnar and the low forms there are single stiff filaments which are less developed than in the sustentacular cells. The centrosomes of all these cells lie near their free surfaces.

NERVES AND VESSELS OF THE LABYRINTH.

The *acoustic nerve* is a purely sensory nerve passing between the pons and internal ear through a bony canal, the *internal auditory meatus*. It is divided into vestibular and cochlear portions (Fig. 432). The *vestibular nerve* proceeds from the *vestibular ganglion* and has four branches; the *utricle nerve* and the *superior*, *lateral*, and *posterior ampullary nerves*. Their terminations have already been described (p. 384). The *cochlear nerve*, which has a *sacculus* branch, proceeds from the *spiral ganglion* lodged within the modiolus at the root of the lamina spiralis (Figs. 432 and 435). The ganglion cells remain bipolar like those of embryonic spinal ganglia. The neuraxon and the single peripheral dendrite are medullated except near the cell body. The peripheral fibers extend through the lamina spiralis ossea, within which they form a wide meshed plexus, and after losing their myelin they emerge from its free border through the *foramina nervosa*. In continuing to the spiral organ they curve in the direction of the cochlear windings, thus producing spiral strands. Those nearest the modiolus are on the axial side of the pillar cells; the middle ones are between the pillars, in the tunnel; and the outer ones are beyond the pillar cells. From these bundles delicate fibers pass to the hair cells, on the sides of which they terminate.

The *internal auditory artery* is a branch of the basilar artery. It arises in connection with branches which are distributed to the under side of the cerebellum and the neighboring cerebral nerves, and passes through the internal auditory meatus to the ear. It divides into vestibular and cochlear branches. The *vestibular artery* supplies the vestibular nerve

and the upper lateral portion of the sacculus, utriculus and semicircular ducts. The *cochlear artery* sends a vestibulo-cochlear branch to the lower and medial portion of the sacculus, utriculus, and ducts. This branch also supplies the first third of the first turn of the cochlea. The capillaries formed by the vestibular branches are generally wide meshed, but near the maculae and cristae the meshes are narrower. The terminal portion of

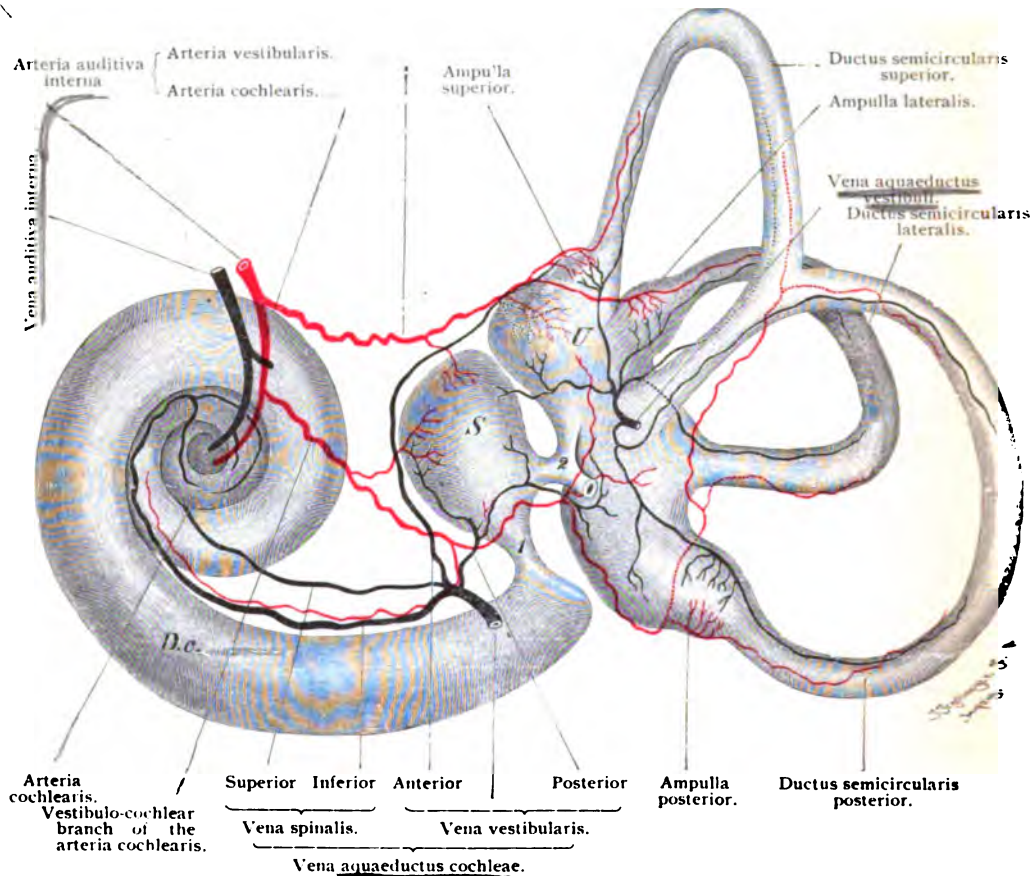

FIG. 439.—DIAGRAM OF THE BLOOD VESSELS OF THE RIGHT HUMAN LABYRINTH. MEDIAL AND POSTERIOR ASPECT.

D. C., Ductus cochlearis; S., sacculus; U., utriculus; 1, ductus reuniens; 2, ductus utriculo-saccularis. The saccus endolymphaticus is cut off.

the cochlear artery enters the modiolus and forms three or four spirally ascending branches. These give rise to about thirty radial branches distributed to three sets of capillaries (Fig. 440); 1, those to the spiral ganglion; 2, those to the lamina spiralis; and 3, those to the outer walls of the scalae and the stria vascularis of the cochlear duct.

The veins of the labyrinth form three groups. (I.) The *vena aquae-*

ductus vestibuli receives blood from the semicircular ducts and a part of the utriculus. It passes toward the brain in a bony canal along with the ductus endolymphaticus, and empties into the superior petrosal sinus. (2.) The *vena aquaeductus cochleae* receives blood from parts of the utriculus, sacculus and cochlea; it passes through a bony canal to the internal jugular vein. Within the cochlea it arises, as shown in Fig. 440, from small vessels including the *vas prominens* (*a*) and the *vas spirale* (*b*). Branches derived from these veins pass toward the modiolus. (There are no vessels in the

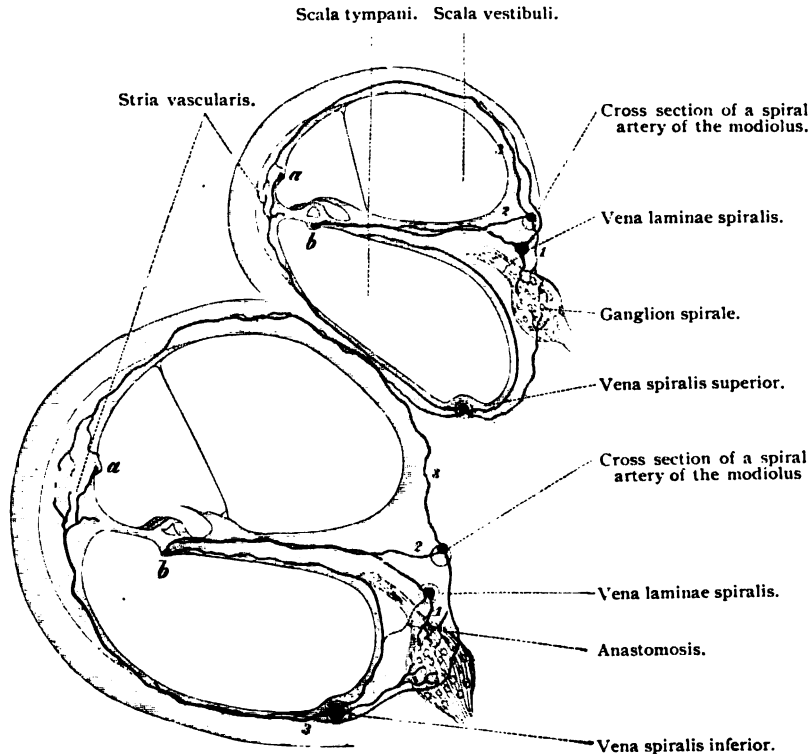

FIG. 440.—DIAGRAM OF A SECTION OF THE FIRST (BASAL) AND SECOND TURNS OF THE COCHLEA.
a, Vas prominens; b, vas spirale.

vestibular membrane of the adult, and the vessels in the wall of the scala tympani are so arranged that only veins occur in the part toward the membranous spiral lamina; thus the latter is not affected by arterial pulsation. Within the modiolus the veins unite in an *inferior spiral vein* which receives blood from the basal and a part of the second turn of the cochlea, and a *superior spiral vein* which proceeds from the apical portion. These two spiral veins unite with vestibular branches to form the *vena aquaeductus cochleae* (Fig. 439). 3. The *internal auditory vein* arises within the

modiolus from the veins of the spiral lamina; these anastomose with the spiral veins (Fig. 440). It receives branches also from the acoustic nerve and from the bones, and empties "in all probability, into the vena spinalis anterior." (The transverse and petrosal sinuses are often said to receive this vein; and the vena aquaeductus vestibuli has been described as entering the inferior instead of the superior petrosal sinus.)

Lymphatic spaces within the internal ear are represented by the perilymph spaces which communicate through the aquaeductus cochleae with the subarachnoid space; the connecting structure or "ductus perilymphaticus" is described as a lymphatic vessel. The *sacculus endolymphaticus* which is the dilated distal end of the endolymphatic duct, is in contact with the dura, and there are said to be openings between it and the subdural space. In the internal ear perivascular and perineural spaces are found, and they probably connect with the subarachnoid space.

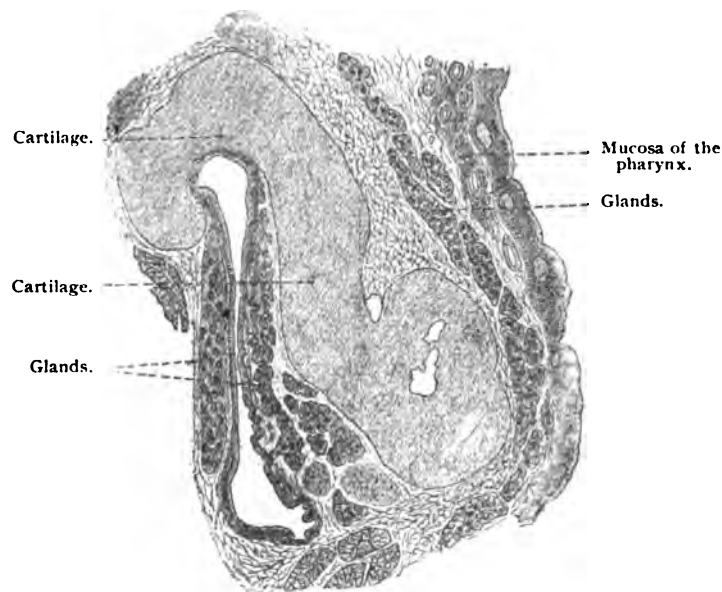

FIG. 441.—CROSS SECTION OF THE CARTILAGINOUS PART OF THE AUDITORY TUBE. $\times 12$.
(Böhm and von Davidoff.)

MIDDLE EAR.

The *tympanic cavity*, which contains air, is lined with a mucous membrane closely connected with the surrounding periosteum. It consists of a thin layer of connective tissue covered generally with a simple cuboidal epithelium. In places the epithelial cells may be flat, or tall with nuclei in two rows. Cilia are sometimes widely distributed and are usually to be

found on the floor of the cavity. In its anterior part, small alveolar mucous glands occur very sparingly. Capillaries form wide meshed networks in the connective tissue, and lymphatic vessels are found in the periosteum.

The auditory tube includes an *osseous part* toward the tympanum, and a *cartilaginous part* toward the pharynx. Its mucosa consists of fibrillar connective tissue, together with a ciliated columnar epithelium which becomes stratified as it approaches the pharynx. The stroke of the cilia is toward the pharyngeal orifice. In the osseous portion the mucosa is without glands and very thin; it adheres closely to the surrounding bone. Along its floor there are pockets containing air, the *cellulae pneumaticae*. In the cartilaginous part the mucosa is thicker; near the pharynx it contains many mucous glands (Fig. 441). Lymphocytes are abundant in the surrounding connective tissue, forming nodules near the end of the tube and blending with the pharyngeal tonsil. The cartilage, which only partly surrounds the auditory tube, is hyaline near its junction with the bone of the osseous portion; it may contain here and there coarse fibers which are not elastic. Distally the matrix contains thick nets of elastic tissue, and the cartilage is consequently elastic.

EXTERNAL EAR.

Between the middle ear and the external ear is the *tympanic membrane*, which consists, from without inward, of the following *strata*: the *cutaneum*, *radiatum*, *circulare* and *mucosum* (Fig. 442). The stratum cutaneum is a thin skin without papillae in its corium, except along the handle or *manubrium* of the malleus. There it is a thicker layer containing the vessels and nerves which descend along the manubrium and spread from it radially. In addition to the venous plexus which accompanies the artery in that situation, there is a plexus of veins at the periphery of the membrane. The latter receives vessels both from the stratum cutaneum and the less vascular stratum mucosum. The radiate and circular strata consist of compact bundles of fibrous and elastic tissue arranged so as to suggest tendon. The fibers of the radial layer blend with the perichondrium of the hyaline cartilage covering the manubrium. Peripherally the fiber layers form a fibro-cartilaginous ring which connects with the surrounding bone. The stratum mucosum is a thin layer of connective tissue covered with a simple non-ciliated flat epithelium

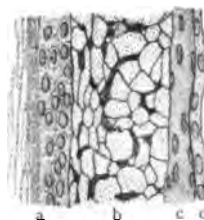

FIG. 442.—CROSS SECTION OF THE MEMBRANA TYMPANI BELOW THE MANUBRIUM. X 450. (After Kölliker.)

- a, Stratum cutaneum (showing the corneum and germinativum); b, stratum radiatum, its fibers cut across; c, stratum circulare; d, stratum mucosum.

continuous with the lining of the tympanic cavity. Peripherally, in children, its cells may be taller and ciliated. As a whole the tympanic membrane is divided into *tense* and *flaccid* portions. The latter is a relatively small upper part in which the fibrous layers are deficient.

The *external auditory meatus* is lined with skin continuous with the cutaneous layer of the tympanic membrane. In the deep or osseous portion the skin is very thin, without hair or glands except along its upper wall. There and in the outer or cartilaginous part *ceruminous glands* are abundant. "They are branched tubulo-alveolar glands" (Huber) which in many respects resemble large sweat glands. Their ducts are lined with

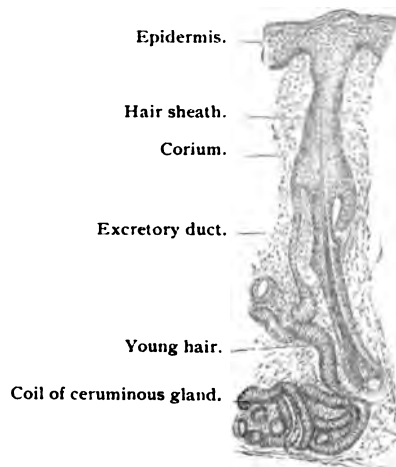

FIG. 443.—FROM A VERTICAL SECTION THROUGH THE SKIN OF THE EXTERNAL AUDITORY MEATUS OF AN INFANT. $\times 50$. The excretory duct opens into the hair follicle.

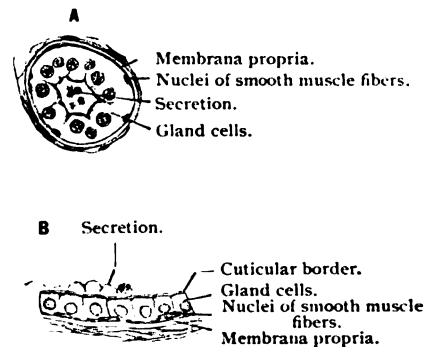

FIG. 444.—TUBULES OF THE CERUMINOUS GLANDS. A, Cross section, from an infant; B, longitudinal section, from a boy 12 years old.

stratified epithelium. The coils consist of a single layer of secreting cells, general cuboidal, surrounded by smooth muscle fibers and a well defined basement membrane. They differ from sweat glands in that their coils have a very large lumen especially in the adult, and their gland cells, often with a distinct cuticular border, contain many pigment granules and fat droplets. Their narrow ducts in adults end on the surface of the skin close beside the hair sheaths; in children they empty into the sheaths (Fig. 443). The secretion consists of pigment, fat, and fatty cells, the latter derived probably from the hair sheaths.

The cartilage of the external auditory meatus and of the auricle is elastic.

NOSE.

The nasal cavities are formed by the invagination of a pair of epidermal thickenings similar to those which give rise to the lens and auditory vesicle. The pockets thus produced in the embryo are called "nasal pits" (Fig. 187, *n*, p. 166). Their external openings remain as the *nares* of the adult. Temporarily, from the third to the fifth month of fetal life, they are closed by an epithelial proliferation. Each nasal pit acquires an internal opening, *choana*, in the roof of the pharynx. The choanae are at first situated near the front of the mouth, separated from one another by a broad *nasal septum* (Fig. 445). As the latter extends posteriorly it is joined by the *palate processes* which grow toward it from the sides of the maxillae. Thus the choanae recede toward the back of the mouth while the embryonic condition of cleft palate is being removed.

The lateral walls (not the medial) of the nasal cavities produce three curved folds one above another; they are concave below, and in them the *conchae* [turbinate bones] develop. The nasal mucosa covers these and extends into the sphenoid, maxillary, and frontal sinuses, and the ethmoidal cells. The boundary between the epithelium of the nasal pit and that of the pharynx early disappears, and the extent of each in the adult is uncertain. (Presumably the olfactory neuro-epithelium is derived from the nasal pit.) In man the olfactory region is limited to the superior and middle concha and the part of the septum which is opposite them. This

regio olfactoria is covered by a yellowish-brown membrane which may be distinguished macroscopically from the reddish mucosa of the *regio respiratoria*. The latter includes the remainder of the nose. The two regions may be considered in turn.

The *vestibule* or cavity of the projecting cartilaginous portion of the nose is a part of the respiratory region which is lined with a continuation of the skin. Its stratified epithelium has squamous outer cells and rests upon a *tunica propria* with *papillae*. It contains the sheaths of coarse hairs (*vibrissae*) together with numerous sebaceous glands. The extent of the squamous epithelium is variable; frequently it is found on the middle concha, less often on the inferior concha.

The remainder of the respiratory mucosa consists of a pseudo-stratified epithelium with several rows of nuclei. It may contain few or many

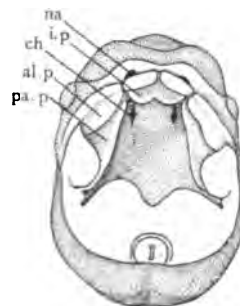

FIG. 445.—THE ROOF OF THE MOUTH OF A HUMAN EMBRYO OF 8 WEEKS. $\times 4$. (After Kollmann.)

na, Naris; ch, choana; al. p., l. p., and pa. p., alveolar, intermaxillary, and palate processes.

goblet cells. The tunica propria is well developed, being even 4 mm. thick on the inferior concha. It consists of fibrillar tissue with many elastic elements especially in its deeper layers. Beneath the epithelium it is thickened to form a homogeneous membrana propria perforated with small holes. Lymphocytes are present in variable quantity, sometimes forming solitary nodules and often entering the epithelium in great numbers. Branched

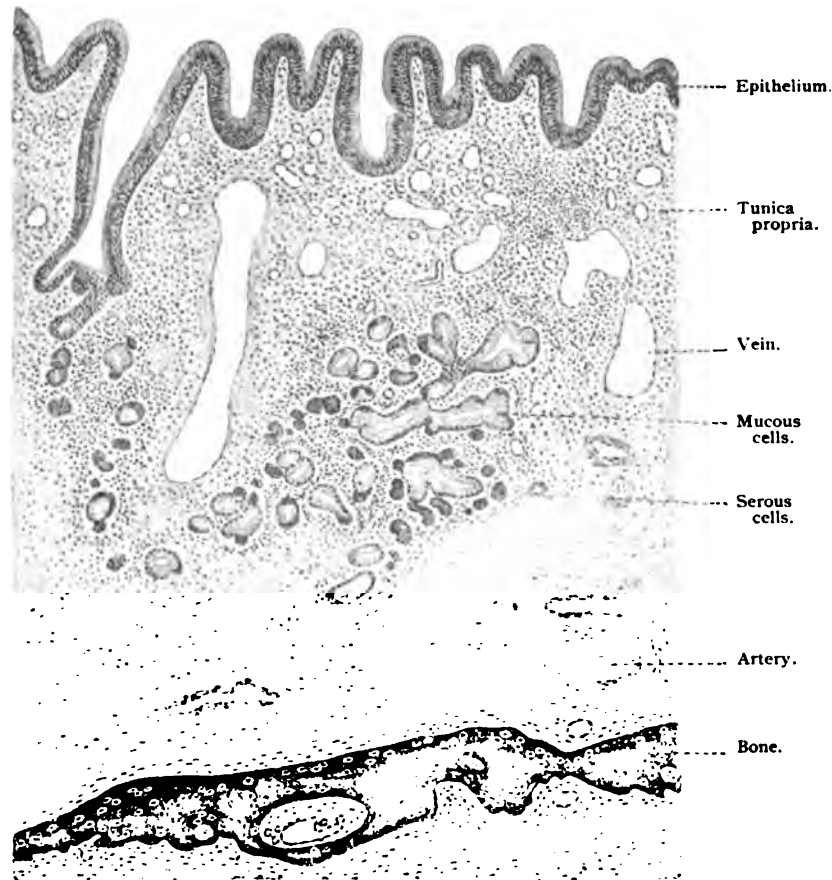

FIG. 446.—VERTICAL SECTION THROUGH THE MUCOSA OF THE INFERIOR CONCHA OF MAN. $\times 48$. On the left is a funnel-shaped depression receiving an excretory duct; nearby on the right is the section of a large vein.

alveolo-tubular mixed glands extend into the tunica propria. Their serous portions have intercellular secretory capillaries. Both mucous and serous cells contain a trophospongium. The glands often empty into funnel shaped depressions which are macroscopic on the inferior concha, and are lined with the superficial epithelium. The mucosa of the several paranasal sinuses is thin (-0.02 mm.), with less elastic tissue and but

few small glands. A pocket which extends into the lower part of the median septum and is named the *vomero-nasal organ* [Jacobson's organ], is in man the rudimentary remnant of an important sense organ supplied



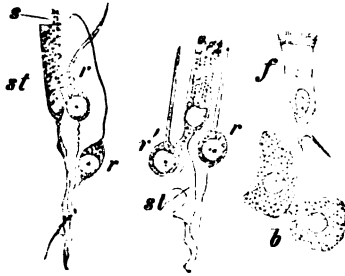

FIG. 447.—ISOLATED CELLS OF THE OLFACTORY MUCOSA OF A RABBIT. $\times 560$.
st, Supporting cells; s, extruded mucus resembling cilia; r, olfactory cells, from r', the lower process has been torn off; f, ciliated cell; b, cells of olfactory glands.

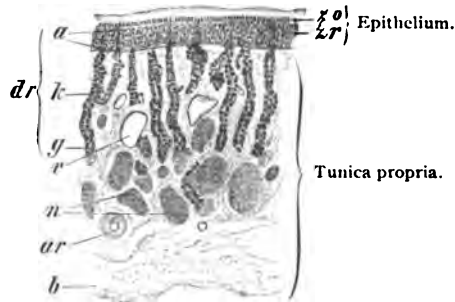

FIG. 448.—VERTICAL SECTION OF THE OLFACTORY MUCOSA OF A RABBIT. $\times 50$.
zo, Zone of oval; zr, zone of round nuclei; dr, olfactory glands; a, excretory duct; k, body; g, fundus; n, sections of the olfactory nerves; v, vein; ar, artery; b, connective tissue.

by the olfactory nerves. From the fifth month of fetal life it is lined with a tall columnar epithelium which is not olfactory.

In the *regio olfactoria* the mucosa consists of a tunica propria and an *olfactory epithelium*. The latter consists of *sustentacular cells* and *olfactory cells*. The superficial halves of the sustentacular cells are cylindrical, and contain yellowish pigment together with small mucoid granules often arranged in vertical rows (Fig. 447). The more slender lower halves have dentate or notched borders, and branched basal ends which unite with those of neighboring cells thus forming a protoplasmic network.

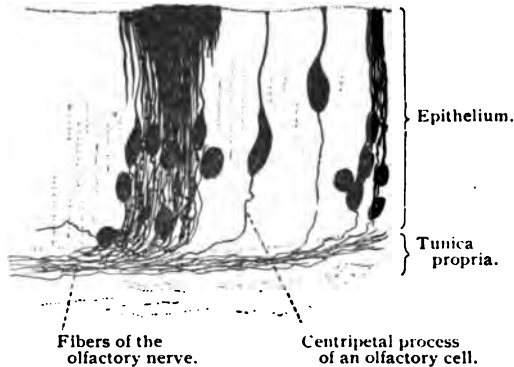

FIG. 449.—GOLGI PREPARATION OF THE OLFACTORY REGION OF A YOUNG RAT.

Their nuclei, generally oval, are in one plane and in vertical sections they form a narrow "zone of oval nuclei" (Figs. 448 and 450). The olfactory cells generally have round nuclei containing nucleoli. They occur at different levels and so form a broad "zone of round nuclei." From the protoplasm which is gathered immediately about the nucleus,

each olfactory cell sends a slender cylindrical process towards the surface, where it terminates in small hairs. Basally the olfactory cells pass directly into the axis cylinders of the olfactory nerves (Fig. 449). Thus they are ganglion cells, their basal processes being neuraxons. Cells intermediate between the olfactory and sustentacular forms may be found. At the free surface of the olfactory epithelium there are terminal bars, and small masses of mucus sometimes suggesting cilia. The mucus is the product of the sustentacular cells. Near the tunica propria there is a network of so-called "basal cells" (Fig. 450).

The tunica propria is a network of coarse fibrous tissue and fine

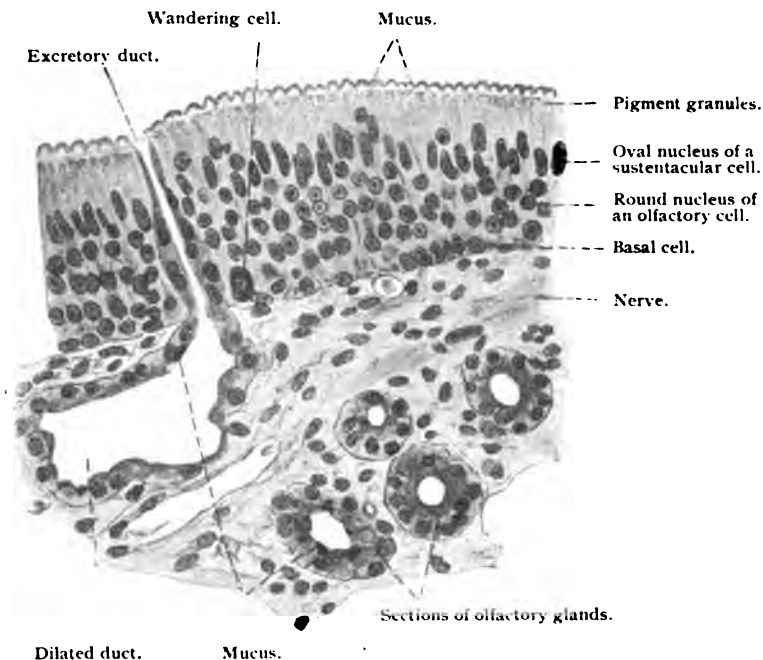

FIG. 450.—VERTICAL SECTION THROUGH THE OLFACTORY REGION OF AN ADULT. $\times 400$.

elastic fibers associated with many connective tissue cells. In some animals (for example, the cat) it forms a structureless membrane next to the epithelium. (It surrounds the numerous olfactory glands [Bowman's glands]. In man these are branched cavities consisting of excretory ducts extending through the epithelium, and of gland bodies beneath. Oblique sections of the ducts have been mistaken for "olfactory buds." The glands in man appear to be serous but they sometimes contain mucus in small quantity. They are found not only in the olfactory region but also in the adjoining part of the respiratory region.

The nerves of the nasal mucosa consist of groups of non-medullated olfactory fibers, which unite in larger bundles in the tunica propria and pass through the lamina cribrosa of the ethmoid to enter the olfactory bulb. They are covered by prolongations of the dura. Medullated branches of the trigeminal nerve occur both in the olfactory and respiratory mucosa. After losing their myelin they form terminal ramifications in the tunica propria and may ascend into the epithelium. Thus they differ from the olfactory fibers which generally do not branch.

The arteries are found in the deeper layers of the tunica propria, and they form a thick capillary network just beneath the epithelium. The veins are very numerous, especially at the inner end of the inferior concha where the tunica propria resembles cavernous tissue. Lymphatic vessels form a coarse meshed network in the deeper connective tissue. Injections of the subarachnoid space follow the perineural sheaths of the olfactory nerves into the nasal mucosa.

PART II.

THE PREPARATION AND EXAMINATION OF MICROSCOPICAL SPECIMENS.

The following directions are limited to those of fundamental importance which are likely to be employed by students who are beginning their histological studies. Further information may be obtained from "The Microtometist's Vade-mecum" by A. B. Lee (3d ed., 1903, Blakiston, Philadelphia) and from Mallory and Wright's "Pathological Technique" (3d ed., 1904, Saunders, Philadelphia). The latter is particularly adapted to the needs of medical students.

FRESH TISSUES.

Certain transparent tissues may be studied advantageously in a fresh condition. They are merely spread in a thin layer upon a clean glass slide, and after a drop of tap water and then a clean cover glass have been placed upon them, they are ready for the microscope. (The glass slides and covers are to be washed with water, using soap if necessary, and sometimes alcohol or strong acids, but all trace of these must be removed. Linen cloths, because of their small quantity of lint, are the proper towels for drying the glassware. Covers and slides as received from the dealers are never ready for use, and some which remain hazy after thorough washing are worthless.) The fresh tissue is spread upon the slide with needles, being 'teased' into small fragments or drawn out into a thin film. Pure water causes some swelling of the tissue so that dilute solutions of common salt are preferable. A 0.6 per cent. solution has recently been found to cause less distortion than the somewhat stronger solutions formerly recommended. The tissue having been spread in the center of the slide and a drop or two of salt solution placed upon it, the cover glass is lowered so that air bubbles are not caught beneath it. Especially with the larger slides which are to be preserved permanently this should be done as follows. The square or oblong cover glass is held over the specimen and its left edge is first brought in contact with the slide; a needle held in the left hand keeps this edge in position. Another needle held in the right hand with its

point beneath the right edge of the cover enables one to have perfect control of it while it is being lowered. The contact between the cover and the mounting medium (salt solution in this case) spreads gradually from left to right as the cover is lowered, expelling the air as it advances. If bubbles are caught in the medium, the cover may be alternately raised and lowered a little until they escape, but once the cover is flat upon the specimen it should not be lifted.

Connective tissue, medullated nerves, fat, desquamated epithelial cells and blood should be examined in the fresh state by every student as showing certain features better than the preserved specimens. Chorionic villi may be identified in this way, and the cells in urine are studied unstained. A drop of acetic acid (from 1 to 5 per cent.) placed upon connective tissue causes the white fiber to swell and disintegrate, but renders the elastic tissue and the nuclei more distinct. A few drops of stain may be placed upon the tissue for some minutes and then washed off in order to bring out the nuclei. Methylene blue (1 per cent. aqueous solution) and methyl green (1 per cent. solution in 20 per cent. alcohol) or the haematoxyline solutions may be used for this purpose. If sections are overstained a more dilute solution or shorter application is indicated, but if the section is pale, prolonged staining or stronger solutions are required. Thus the time limits given with the various dyes are only approximate as the response of different tissues is not uniform, and different samples of a given solution vary in their staining capacity.

ISOLATION.

Some tissues cannot properly be separated into their elements in the fresh condition but may be shaken or teased apart after preliminary treatment. Epithelial cells become separable after remaining from 5 to 24 hours in 33 per cent. alcohol (40 cc. of 95 per cent. alcohol and 60 cc. of water). The pieces of epithelium used should be small (5-10 mm. square). The same treatment prolonged for one or two weeks is employed in isolating the nerve cells of the spinal cord. Muscle cells may be pulled apart after remaining some hours in a fresh 35 per cent. solution of potassium hydrate. The muscle fibers should be examined in a few drops of the same solution, since they disintegrate if it is diluted. They may however be transferred to solutions of potassium acetate which neutralizes the potash and prevents further maceration. The elements of nails may be scraped off from fragments boiled in a test tube containing a concentrated solution of potassium hydrate. Immersion in cold concentrated sulphuric acid is recommended for the same purpose.

Another solvent for the intercellular substances of muscle is a saturated

solution of potassium chlorate in nitric acid. (About 5 gr. of potassium chlorate should be added to 20 cc. of nitric acid.) The muscle fibers should be separable in from 1 to 6 hours. They should be washed in distilled water for an hour or a few days so as to remove the acid, and then may be examined in water or in glycerine.

Other macerating fluids are 10 to 20 per cent. nitric acid, diluted either with water or with salt solution; $\frac{1}{800}$ to $\frac{1}{8}$ of 1 per cent. of chromic acid; and water, by which the pulpy portion of organs may be removed from the connective tissue framework. Complex but valuable methods for demonstrating the connective and reticular networks have been described by Mall and Flint. They involve digestion of the tissues with pancreatic extract.

SECTIONING FRESH MATERIAL.

Since the cutting of freehand sections of fresh tissue held between pieces of pith is no longer practised, the most rapid method for obtaining sections is by means of the *freezing microtome*. Small blocks of fresh tissue not over 5 mm. thick are moistened with water and placed upon the carrier of the microtome, where they are frozen by a jet of carbon dioxide proceeding from a cylinder of the liquefied gas. Sections 10–15 μ thick may be chiselled from the frozen tissue and placed in a dish of water, in which they unroll. Then they are floated upon a slide and may be stained by ordinary methods. Frozen sections may be made from tissue hardened in formaline as well as from fresh material. In some cases this method is of special value in studying normal tissue; for rapid diagnosis of pathological conditions it is indispensable.

Descriptions of the freezing and other microtomes with full directions for their use will be found in Mallory and Wright's "Pathological Technique." The use of the instruments, however, is seldom learned except by personal demonstration in the laboratory.

FIXATION.

The *fixation* of tissues is the process by which post mortem changes are prevented, mitosis, for example, being checked at once and the mitotic figure permanently preserved. The *hardening* of the tissue is completed subsequently by immersion in alcohol. Small blocks of the desired tissue (about 1 cc. in volume and preferably less than 1 cm. thick) should be dropped without handling into a considerable quantity of the fixing fluid. Contact between the fingers and the peritoneum is sufficient to destroy the thin mesothelium. It is often advisable to place a piece of absorbent cotton beneath the tissue so that the fixing fluid may have access to its

lower surface. Tubular organs should be cut open before being put in the fluid, and their contents together with blood upon the surface of the block may be washed away with salt solution. Membranes may be kept flat and smooth by being tied across the end of a short tube or a detached bottle neck. After being used once the fixing fluids should be thrown away, except alcohol, which can be put to other uses. The following mixtures are those most frequently used.

Zenker's Fluid is kept in stock as glacial acetic acid and the following solution, in preparing which the water is heated and the ingredients are stirred with a glass rod. (Metal instruments should not be put in Zenker's fluid.)

Bichromate of potassium.....	25 gr.
Sodium sulphate	10 gr.
Mercuric chloride (corrosive sublimate)	50 gr.
Water	1000 cc.

Shortly before using, Zenker's fluid is to be completed by adding 5 cc. of glacial acetic acid to 100 cc. of the solution. The blocks of tissue placed in it should be from 4 to 6 mm. thick; after remaining in the fluid from 10 to 24 hours they are to be placed in running water (or in water frequently changed) for the same length of time. Then they are transferred to 80 per cent. alcohol.

The transfer of tissues from water to alcohol or vice versa is one of the commonest procedures. The abrupt change from water to strong alcohol causes violent diffusion currents which may distort the tissues; therefore graded percentages of alcohol are used, 50 per cent., 70 per cent., 80 per cent., 95 per cent., and absolute alcohol being always at hand. (Sometimes 90 per cent. also is used.) These may be prepared from the commercial 95 per cent. alcohol by adding water in the following proportions:

Ninety per cent.,—	475 cc. of 95 per cent. and 25 cc. of distilled water.
Eighty per cent.,—	425 " " " " 75 " " "
Seventy per cent.,—	370 " " " " 130 " " "
Fifty per cent.,—	265 " " " " 235 " " "

Tissues may generally be transferred between water and 50 per cent. alcohol without injury. In passing from 50 per cent. to absolute they may be placed successively in 70 per cent., 80 per cent., and 95 per cent., remaining in each only long enough to become saturated. Stains may be rated according to the alcohol they contain; the transition from 80 per cent. to an aqueous stain should be graded as from 80 per cent. to water. It is a general principle that all these transfers should be gradual for the best results. Nevertheless abrupt transitions are often made, and ordinarily the tissue preserved in Zenker's fluid and washed in water is next immersed in 80 per cent alcohol.

The chief fault of Zenker's fluid is its tendency to form a precipitate of mercuric chloride (corrosive sublimate) within the tissue. The precipitate is dissolved out by the addition of enough tincture of iodine to the 80 per cent. alcohol to give it a mahogany color. The color fades as the iodine combines with the sublimate and it should be renewed until for two days there is no perceptible change in its color. This may require a week or more. Then the tissue is transferred to 80 per cent. alcohol which is renewed as long as it becomes discolored by the iodine. In 80 per cent. alcohol the tissue may remain for months but it gradually deteriorates. The prolonged action of iodine causes some loss in staining capacity; nevertheless the treatment with iodine is an essential routine part of this method of fixation, and it should be thorough enough to remove the precipitate. The latter appears in sections as dark blotches resembling pigment. They may be dissolved after sections have been cut and attached to the slide by immersing the slide in the iodine solution and then rinsing it in 80 per cent. alcohol.

Tellyesniczky's Fluid is employed like Zenker's fluid but since it contains no mercuric chloride, the after-treatment with iodine is unnecessary. This fluid is a 3 per cent. aqueous solution of bichromate of potassium to which glacial acetic acid should be added shortly before using (5 cc. of acetic acid to 100 cc. of the solution). Tissues may remain in it for two or more days. The reagent is washed out in running water, and the tissue is transferred to 80 per cent. alcohol.

Formaline is a 40 per cent. aqueous solution of formaldehyde gas. Ten per cent. aqueous solutions of formaline, which are 4 per cent. solutions of formaldehyde, are used for the preservation of small embryos and of various tissues. *Small human embryos obtained by practitioners should be placed at once in 10 per cent. formaline and forwarded to an embryological laboratory.* Tissues should remain in the 10 per cent. formaline for 24 hours or somewhat longer, and then are transferred to 80 per cent. alcohol in which they generally shrink. (Frozen sections may be made from the material taken directly from formaline and rinsed in water.) Instead of transferring the tissue from the formaline to 80 per cent. alcohol, some histologists recommend placing it at once in absolute alcohol for 2 days, after which it is immersed in 80 per cent. Formaline is used as a fixing agent in many solutions, especially the following.

Orth's Fluid is *Müller's Fluid* with the addition of formaline. Müller's fluid is a slow fixing solution, in large quantities of which objects may be left from 1 to 6 weeks; after washing 4 to 8 hours in running water they are put through graded alcohols in which the tissue is hardened; or the tissue may be both fixed and hardened by remaining in the fluid for six months.

It is a solution of 30 grams of sodium sulphate and 60 grams of potassium bichromate in 3000 cc. of water. To make Orth's fluid, 10 cc. of formaline are added to 100 cc. of Müller's fluid shortly before using. Small blocks of tissue should remain in it for 3 or 4 days, when, after washing thoroughly in running water, they are put in 80 per cent. alcohol.

Alcohol. The higher grades of alcohol are important fixing fluids, although for most purposes inferior to Zenker's fluid or formaline. Tissue may be put directly into 95 per cent. or absolute alcohol, a piece of absorbent cotton being under it. The alcohol should be changed after 3 or 4 hours, and after 3 or 4 days the tissue is transferred to 80 per cent. Some histologists recommend passing the fresh tissue through graded alcohols before putting it in absolute; this causes less shrinkage but is said to fix imperfectly. One may begin with 80 per cent.

Specimens should be kept in 80 per cent. or 90 per cent. alcohol after they have been preserved. They macerate in the weaker alcohols and lose their staining capacity in those which are stronger.

DECALCIFICATION.

Specimens which contain bone or calcareous material cannot be sectioned until they have been decalcified, which can be done only after they have been fixed, and hardened for a few days in alcohol. They are then placed in considerable amounts of dilute nitric acid (3 to 5 cc. of concentrated nitric acid in 100 cc. of water). This should be renewed for 3 or 4 days, until the bone can be cut with a scalpel or be penetrated easily with a needle. The acid is removed from the tissue by immersion in running water for a day, and the block is returned to the alcohol.

Phloroglucin is sometimes added to the decalcifying fluid to protect the tissue, and the nitric acid may be diluted with alcohol. The following solution has been recommended:

Phloroglucin	1
Nitric acid	5
Alcohol	70
Water	30

A slight addition (1 or 2 per cent.) of nitric or hydrochloric acid to 80 per cent. alcohol may be used in decalcifying small embryos.

IMBEDDING.

Imbedding is the process by which blocks of fixed, hardened, and decalcified tissues are prepared for sectioning. Sometimes the tissue is stained before being imbedded, as will be described later; often all the staining is done after the sections have been cut. Imbedding consists in

surrounding and infiltrating the tissue with a firm substance which can readily be cut into thin sections. Celloidin and paraffin are used, each having its peculiar advantages.

To imbed in celloidin one needs graded alcohols, a mixture of equal parts of ether and absolute alcohol, a thin and a thick solution of celloidin, and vulcanized fiber blocks of such size as can be clamped in the carrier of the microtome.

Thick celloidin consists of 30 grams of Schering's dry granular celloidin dissolved in from 200 to 250 cc. of an equal mixture of ether and absolute alcohol. It has a thick syrupy consistency and becomes constantly denser as the ether evaporates. It should be kept in a tightly closed preserve jar. Thin celloidin contains twice as much "ether and absolute" as the thick.

The piece of hardened tissue is trimmed to the size and shape desired and is put successively in 95 per cent., absolute, and absolute and ether, remaining 24 hours in each. Then it is immersed in thin celloidin and finally in thick celloidin, in each of which it stays from 24 hours to a week or even longer. The success of the process depends largely upon the thorough penetration of the celloidin into the tissue. The time required in the celloidin varies with the penetrability of the tissue and the size of the piece. After remaining in the thick celloidin long enough the tissue is taken out with a mass of adherent celloidin and is pressed gently against the roughened surface of a block of vulcanized fiber. The celloidin should cover the tissue and spread out at its base upon the block. As soon as a film has formed over its surface, the block and attached specimen are dropped into 80 per cent. alcohol in which the mass becomes firm. It is ready for sectioning in 6 hours. While the block is clamped in the sliding microtome with which sections from 10 to 15 μ should be cut, it is kept moistened with 80 per cent. alcohol; the knife also should be wet with the same. Sections are immediately transferred to a dish of 80 per cent. alcohol in which they unroll, and where they remain until it is desired to stain them. Each section is surrounded by celloidin which it is not desirable to remove; the sections would then be too fragile. Therefore they are not to be placed in absolute alcohol. In case the tissue was not properly imbedded it may be returned to ether and absolute, and again be put through the celloidins.

To imbed in paraffin the block of hardened tissue is immersed for from 6 to 12 hours in the following fluids successively: 95 per cent.; absolute; a mixture of equal parts of chloroform and absolute; chloroform. Then it is transferred to chloroform saturated with paraffin, which may be kept warm by placing on top of the paraffin bath; in this mixture it remains about 4 hours and then is put in melted paraffin. Hard paraffin which melts at 50° is ordinarily used, but if this is brittle when cut into the

microscopic sections at the temperature of the room, a grade with a lower melting point should be used. The melted paraffin should be in a paraffin bath or in a thermostat maintained at a temperature but slightly above the melting point of the paraffin. The tissue should not remain in hot paraffin longer than is required; it is generally left 2 hours in one cup and then is transferred to another in which it remains for two hours longer. The purpose of this transfer is to free the tissue from chloroform, most of which remains in the first cup.

The imbedding frame in which the paraffin is to be cooled, is a box the bottom of which is made by a glass plate and the sides of which are of metal in two L shaped pieces. By sliding the latter back and forth in relation to one another, the size of the space which they enclose can be varied. Before using the frame the inside surfaces of the metal pieces together with that surface of the glass on which they rest are rubbed with glycerine and the frame is warmed by placing it for a few minutes on the top of the paraffin bath. Melted paraffin is then poured into it, and the tissue, removed from the cup by means of a spatula, is added. It sinks to the bottom and may be placed in any desired position by means of needles warm enough to prevent the paraffin from solidifying over their surface. The paraffin is then quickly cooled by lowering the frame into a basin of cold water so that the latter surrounds the metal pieces. Water must not reach the upper surface of the paraffin until it has solidified; then the frame is placed under water and in a few minutes the glass plate and metal pieces may be detached from the solid paraffin. As soon as it is thoroughly cool it may be sectioned. ⊗

Before the imbedded object is attached to a block of vulcanized fiber, superfluous paraffin is cut away leaving the tissue rising from a broad base of paraffin and completely surrounded by a thin layer. The base is placed upon a heated spatula which rests upon the fiber block. When the paraffin has melted somewhat, the spatula is withdrawn and the base is pressed down upon the block, to which it adheres securely when the paraffin has solidified again. The fiber block is then clamped in a "precision" microtome. If a rotary microtome is used the paraffin is attached to a metal disc in place of a fiber block. Sections should be from 6 to 10 μ thick, but under favorable conditions they may be made 2 μ thick. If the paraffin on both sides of the tissue is trimmed parallel with the knife blade, the successive sections adhere to one another by their edges forming *ribbons*. Thus the sections may easily be kept in order. The first one cut is attached to the upper left hand corner of the slide, and the others follow like lines upon a printed page. Sections mounted in this way are called *serial sections*. Paraffin sections, as they are taken from the microtome, are laid

in shallow boxes. Before being stained they must be attached to slides as follows.

To attach paraffin sections to a slide, a mixture of equal parts of glycerine and white of egg is used, which may conveniently be called albumen. Its two ingredients should be stirred together thoroughly and filtered, after which a small lump of camphor is added as a preservative. It is kept in a capped bottle with a glass rod for a dropper. A drop or two are placed upon a clean slide and rubbed evenly with the finger over all that area upon which sections may be placed. It should be free from bubbles and should make a layer thick enough to allow the finger to glide easily over the surface of the slide. Then a few drops of water are placed upon it, forming a layer over the albumen deep enough to float the paraffin sections, strips of which are placed upon the water. The shiny side of the ribbon should rest upon the water. The slide is then held for a moment over the flame of an alcohol lamp so that the water is heated and the sections become flat and smooth. The paraffin must not be melted. This manipulation with a large slide bearing several rows of serial sections, requires some skill; the water should not come in contact with the fingers holding the slide and if the albumen layer ends abruptly before reaching the border of the slide, the water will not spread beyond it. Surface tension is such that enough water can be put upon the slide to float the sections freely. After the flattening process the water is cautiously drained off by a moist sponge held at the corner of the slide. The sections settle down upon the albumen and may be arranged in straight lines with needles applied to the paraffin but not to the sections themselves. After this the slide is held vertically in contact with filter paper to drain off any water which may remain. The slide is then placed in a drying oven which is not warm enough to melt the paraffin. It is well to let the sections remain there over night but a few hours may be sufficient to dry them thoroughly.

In preparing large numbers of slides, each bearing only one or two paraffin sections, fragments of the ribbon containing the desired number of sections are floated in a basin of water warm enough to flatten but not to melt them. Slides rubbed with albumen are dipped into the water beneath the sections which are held in place upon them with a needle. The slides are drained and dried in the usual way.

STAINING AND MOUNTING.

The staining of paraffin sections is accomplished by placing the slides to which the sections have been attached, in pairs back to back, in tube-like vials containing stains. One should have a dozen such vials containing various alcohols, xylol, stains, etc., the sections being passed from one to the

other. The reagents are kept tightly corked and can be used for some time before being renewed. The separate stains are to be described in the following section. For staining large numbers of paraffin sections pans have been made with vertically grooved sides, resembling wooden slide boxes. In these 25 or 50 slides may be stained at once, one fluid being poured out of the pan and another substituted. Staining solutions can be used repeatedly and are not to be thrown away.

Before paraffin sections are stained, the paraffin is to be removed by immersing the slide in xylol; it is then transferred in turn to a mixture of equal parts of xylol and absolute alcohol, then to absolute, 95 per cent., and through graded alcohols to that which corresponds with the solvent of the stain. After being stained the sections must be *dehydrated, cleared and mounted*. They are dehydrated in 95 per cent., and then in absolute alcohol. They are transferred to the mixture of xylol and absolute, and then into xylol in which they should become perfectly clear. Since the sections are thin and easily penetrated, they need to remain only a few minutes in each of these reagents. After the section has been cleared the xylol is drained from the slide, the borders of which (up to the specimen) may be wiped dry; the section itself should not become dry before a drop or two of damar is placed upon it and the cover glass is lowered as described under fresh tissue. The slide may be used at once although the damar does not become solid for some time.

Damar is a resin derived from trees of the genus *Damara*; for mounting microscopic objects it should be dissolved in xylol and filtered. The solution should be perfectly clear and nearly colorless. By evaporation of the xylol it thickens, but it may be diluted at any time by adding more xylol. When ready for use it should have the consistency of rather thin syrup. Damar is preferable to balsam since the latter gradually becomes yellow after it has been used.

The staining of celloidin sections is performed in a series of small shallow staining dishes. The sections are taken from 80 per cent. alcohol and transferred through graded alcohols to water or the solvent of the stain. Then they are immersed in the stains, washed in alcohol or water, dehydrated, cleared, and mounted. They are transferred from dish to dish with bent metal or glass needles. Because celloidin is dissolved in the strongest alcohols, the sections are dehydrated in 95 per cent. Since this extracts stains the sections are passed through it rapidly and are placed in the clearing fluid, either oil of bergamot or oil of origanum (*oleum origani cretici*). In this they should quickly become clear; if opaque spots remain, the section may be returned to 95 per cent. for further dehydration. The clearing oils may be used repeatedly and are not to be thrown away; the

alcohol cannot be used twice. The section is mounted by taking it from the oil upon a spatula, and transferring it to the center of a slide upon which it should be spread out flat. The oil around it is wiped away and several layers of filter paper are placed directly upon the section; the finger is rubbed over them so that the section is further flattened. Remove the filter paper, and mount in damar as with paraffin sections.

The handling of large numbers of celloidin sections is facilitated if they are placed in a perforated cup which fits into another ordinary cup. The ordinary cups contain the various reagents and the sections are transferred from one to the other in the perforated cup. The latter may be obtained as Hobb's tea infusers, and the solid lemonade cups are of proper size to receive them.

GENERAL STAINS.

Haematoxyline and eosine. Haematoxyline is a dye obtained from logwood, which stains nuclear structures blue. Eosine is an aniline dye staining protoplasm red. This and all aniline dyes used in histological stains should be prepared by Grübler in Germany.

There are many solutions of haematoxyline among which is the following:

Haematoxyline crystals.....	1 gr.
Saturated aqueous solution of ammonia alum.....	100 cc.
Water	300 cc.

Dissolve the crystals in the water, which may be heated, and add the alum solution. Put the mixture in a bottle and drop in a crystal of thymol to prevent the growth of mould. A loose plug of cotton is used for a stopper and in this condition the solution is kept in the light for 10 days to *ripen*. It changes color during this process of oxidation, after which it is ready for use and is kept tightly stoppered. It deteriorates in a few months. If a strong solution is desired the amount of water may be reduced.

Another haematoxyline solution in common use is *Delafield's*. It is made by dissolving 4 gr. of haematoxyline crystals in 25 cc. of 95 per cent. alcohol, and then adding 400 cc. of a saturated aqueous solution of ammonia alum. This is kept unstoppered for 3 or 4 days and then is filtered. 100 cc. each of 95 per cent. alcohol and of glycerine are added. It should not be used until it has become dark colored by remaining in the light for several days. Then it is to be filtered and tightly stoppered.

Eosine is sold in two forms, one soluble in water, the other in alcohol. In connection with the haematoxyline stain, a $\frac{1}{10}$ to 1 per cent. aqueous solution may be used; or a 1 per cent. solution of alcoholic eosine, made in 60 per cent. alcohol.

To stain with haematoxyline and eosine the sections are placed in the

haematoxyline solution from 2 minutes to an hour. They are then placed in water changed repeatedly for half an hour or longer (they may remain in it over night). As seen under the microscope the nuclei should be deeply stained but the protoplasm should be nearly free from color. Stain in eosine for 1 to 5 minutes; dehydrate, clear, and mount. For paraffin sections this means treatment with 95 per cent., absolute and xylol, xylol, and damar. For celloidin sections, 95 per cent., oil of origanum, and damar.

Methylene blue and eosine is highly recommended, especially for tissues fixed in Zenker's fluid and sectioned in paraffin. Stain in a 5 or 10 per cent. aqueous solution of eosine for 20 minutes or longer, overstaining the tissue since the eosine is partly lost in the subsequent treatment. Wash out the excess of stain in water, and transfer to Unna's alkaline methylene blue diluted with three or four times as much water. Unna's blue is made by dissolving 1 gr. of methylene blue and 1 gr. of potassium carbonate in 100 cc. of water. Sections should be stained in the diluted solution for 10 to 15 minutes. Then they are washed in water and dehydrated and decolorized in 95 per cent. alcohol, moving the section about so that the stain may be washed out evenly. The pink color returns and when, as seen under the microscope, the blue is limited to the nuclei the section is cleared in xylol and mounted in damar.

Borax carmine and Lyons blue is perhaps the best general stain for embryos. Dissolve 4 gr. of borax in 100 cc. of hot distilled water. When cool stir in 6 gr. of the best carmine and then add 100 cc. of 70 per cent. alcohol. After 24 hours, filter. The Lyons blue may be used in 1 per cent. alcoholic solution, made with 50 per cent. or 95 per cent. alcohol. Generally it is desirable to dilute it somewhat with alcohol before using.

Before imbedding the tissue, it is stained in borax carmine from 24 to 48 hours, larger blocks of tissue requiring more time than small ones. After being placed in water for 5 minutes (a step which some omit), the tissue is transferred to acid alcohol (0.5 cc. of hydrochloric acid in 100 cc. of 70 per cent. alcohol). In this the excess of stain comes out but the tissue acquires a deeper color. After remaining in the acid alcohol from 15 minutes to an hour the tissue is washed thoroughly in 70 per cent. alcohol and is imbedded and sectioned in paraffin in the ordinary way. After the sections have been attached to the slide they are stained in Lyons blue, rinsed in alcohol, dehydrated, cleared and mounted.

SPECIAL STAINS.

An attempt to present all of the *important* histological stains would exceed the desired limits of this book. The four modifications of Golgi's

method, the very important but complex Weigert stain for myelin, and the iron haematoxyline stain for cytological details are omitted with many others. Since they are so well described in Mallory and Wright's Technique, which the medical student who intends to understand bacteriological and histological methods should possess, it seems best to limit this account to the stains which the beginner may employ.

Elastic fibers are stained dark purple or almost black with Weigert's resorcin-fuchsin. Other parts of the tissue should be nearly colorless. The stain is prepared by heating until it boils, in an evaporating dish, 2 gr. of fuchsin and 4 gr. of resorcin in 200 cc. of water. Then 25 cc. of liquor ferri sesquichlorati are added and the mixture is boiled for 5 minutes. It is cooled and filtered in order to collect the precipitate. The dish in which the boiling took place is dried, together with whatever precipitate remained in it, and after the precipitate upon the filter paper is also dry it is placed with the paper in the dish. 200 cc. of 95 per cent. alcohol are added and boiled to dissolve the precipitate; the paper is removed. When the solution has cooled it is again filtered to collect the filtrate. 4 cc. of hydrochloric acid, and enough 95 per cent. alcohol to make up 200 cc. of stain, are added.

In this solution paraffin or celloidin sections may be stained from 20 minutes to an hour; then they are washed in alcohol, dehydrated, cleared, and mounted. If the stain has affected other parts of the tissue than the elastic fibers, the sections should be washed in alcohol containing "a few crystals of picric acid," or in alcohol containing 1 per cent. of hydrochloric acid.

White fibers of connective tissue may be stained by Mallory's aniline blue. Fibrils of connective and reticular tissue, amyloid, and mucus stain blue; nuclei, protoplasm, muscle, nerves and neuroglia fibres stain red; red corpuscles and myelin stain yellow. Paraffin or celloidin sections of material fixed in Zenker's fluid are stained 5 minutes or longer in a $\frac{1}{10}$ per cent. aqueous solution of acid fuchsin. They are transferred directly to a stain consisting of 0.5 gr. of aniline blue soluble in water, and 2 gr. of orange G, dissolved in a 100 cc. of a 1 per cent. aqueous solution of phosphomolybdic acid. In this they remain 20 minutes or longer. They are washed in several changes of 95 per cent. alcohol, cleared, and mounted.

Fat may be stained red in frozen sections of fresh material or of that hardened in formaline, by means of a saturated solution of Scharlach R. in 70 per cent. alcohol. The frozen sections are transferred from water to the stain, which has been filtered and is kept tightly stoppered, since evaporation of the alcohol causes a precipitation of the stain. The sections remain in the stain from 15 minutes to over night; then they are washed in

water, stained with haematoxyline and mounted in glycerine which clears them. They are not dehydrated in alcohol since strong alcohol dissolves the fat and its stain.

Osmic acid in 1 per cent. aqueous solution stains fat in fresh tissues dark brown or black; myelin responds like fat both to osmic acid and Scharlach R. The fat is blackened in tissues preserved in a mixture of 2 parts of Müller's fluid (p. 404) and 1 part of the 1 per cent. osmic acid solution. Tissues should remain in it for about a week, after which they are transferred to dilute alcohol (50-70 per cent.) for a few days. They may then be imbedded in paraffin in the usual way, since the stained fat is rendered insoluble in alcohol; it dissolves in xylol however, so that the sections should be cleared in chloroform and mounted in damar dissolved in chloroform.

Blood may be stained for the study of leucocyte granules and blood plates with Wright's stain which should be prepared as follows: After 0.5 gr. of sodium bicarbonate has been completely dissolved in 100 cc. of distilled water, add 1 gr. of Grüber's methylene blue (either the form called BX, Koch's, or Ehrlich's rectified). "The mixture is next to be steamed in an ordinary steam sterilizer at 100° C. for one hour, counting the time after steam is up. The heating should not be done in a pressure sterilizer, or in a water bath, or in any other way than as stated." After the steaming the mixture is taken from the sterilizer and allowed to cool, the flask being placed in cold water if desired. When cold it is poured into a large dish or flask. To 100 cc. of the mixture add about 500 cc. of a $\frac{1}{10}$ per cent. solution of Grüber's yellowish eosine soluble in water. The amount of the eosine solution should be determined by the appearance of the mixture which it forms, the whole being stirred if in a dish, or shaken if in a flask, while the eosine is added. The color changes from blue to purple, and a yellowish metallic scum forms on the surface, "while on close inspection a finely granular black precipitate appears in suspension." The solution is then filtered and the precipitate is allowed to become perfectly dry upon the filter paper. The stain is made by dissolving 0.5 gr. of the precipitate in 100 cc. of *pure methyl* alcohol. The stain need not be filtered, and like the precipitate it keeps indefinitely. If by evaporation of the alcohol it becomes too concentrated, as is shown by the formation of precipitates when it is used, it should be filtered and a small quantity of methyl alcohol added.

Blood is obtained usually from a needle puncture in the lobule of the ear. Two cover glasses, perfectly clean and dry, should be at hand. When the blood is flowing freely, the center of one of the covers is touched to a small drop as it emerges, and is then immediately inverted and dropped upon the other cover. The blood should spread evenly between the two

cover glasses, forming a film which cannot be too thin. The covers are then drawn rapidly apart, sliding over one another, and the blood dries from exposure to the air. It remains stainable for weeks.

To stain the blood film, the cover glass may be held in the forceps devised for this purpose (cover-glass forceps), with the film uppermost. Stain sufficient to cover it is poured upon it, and after one minute several drops of distilled water are added to the stain, until a delicate metallic scum forms upon the surface. The stain should *not* be so diluted as to become transparent. After two or three minutes, the stain is washed off. The preparation appears blue. Distilled water is placed upon it to extract the excess of stain and the color changes to orange, or pink if the decolorization proceeds further. The general color of the specimen is due to that of the red corpuscles which at first are blue. When they have become orange or pink as is desired, the water is removed by applying several layers of filter paper, and the preparation is mounted in damar. The process of decolorizing may be watched through the microscope by placing the cover glass (with the film side up) on a slide. Thicker portions of the film which remain blue when the thinner parts are orange, should be disregarded. The leucocytes are figured on page 147.

Intercellular cement spaces and the boundaries of endothelial cells may be blackened by a $\frac{1}{8}$ to 1 per cent. solution of silver nitrate, which acts chiefly upon free surfaces. The fresh tissue should be kept flat, the mesentery for example being tied over a bottle neck, while it is immersed in the solution for from 1 to 10 minutes. Then it is placed in distilled water and exposed to direct sunlight. As soon as it becomes brown (usually in 5 or 10 minutes) it is washed in dilute salt solution and slowly hardened in graded alcohols. Larger blood vessels may be injected through glass tubes with the silver solution, and after sections have been made and exposed to the light, the endothelial cell outlines become dark.

The courses of blood and lymphatic vessels and of ducts are studied by means of injections. Colored fluids, usually such as harden by cooling or otherwise, are forced into them by pressure from a syringe. The syringe is connected by a short rubber tube with a tapering glass tube or *cannula*; the latter is inserted into the vessel which is then tied securely around it. Pressure may also be obtained by having the injection mass in a receptacle which connects with the cannula by a long flexible tube; pressure is increased by elevating the receptacle. The organs to be injected must be fresh; they may be left within the body or removed and injected separately. To avoid undue distension of the vessels and to allow the injection to flow more readily, the efferent vessels may be cut, so that the blood escapes. Sometimes the vessels are washed out by a preliminary injection of salt

solution. The efferent vessels may be tied to cause the smaller side branches to be filled. After the injection has been finished, the tissues may be hardened in alcohol or Müller's fluid, and sectioned in the usual way; thick sections are necessary in order to follow the course of the vessels.

Solutions of Berlin blue or India ink are the simplest injection fluids. Carmine may be prepared by dissolving 1 gr. in the required amount of ammonia and adding 20 cc. of glycerine. The solution is completed by adding 1 gr. of common salt dissolved in 30 cc. of glycerine (or 20 drops of hydrochloric acid in 20 cc. of glycerine). The second solution is to neutralize the first solution, since the ammoniacal fluid tends to spread through the vessel walls.

Gelatin injection masses are used while warm and fluid, and the tissues which receive them must be kept warm in a water bath. Clean sheets of the best French gelatin are soaked in water for several hours, until soft and swollen. Then they are melted over a water bath and an equal quantity of an aqueous solution of Berlin blue, saturated or dilute as desired, is stirred in. The mass is filtered through flannel wrung out in hot water, and is injected while warm.

A carmine mass may be prepared by dissolving from 2 to 4 grs. of the best carmine in the required amount of ammonia. The solution is filtered and stirred into filtered melted gelatin prepared as already described. The amount of gelatin may be from 10 to 50 grs. Twenty-five per cent. acetic acid is then added drop by drop, until the mass becomes bright red and loses its ammoniacal odor. If too much acetic acid is added a precipitate forms and the mass is spoiled. During the process the mixture is kept warm over a water bath and is constantly stirred. It is filtered through warm flannel and may be used at once or allowed to cool and heated when needed.

Prepared injection masses are sold by Grübler.

Many ingenious injection methods have been devised, such as the injection of small living pig embryos by allowing ink to enter the umbilical vein and be distributed through the body by the heart's action; or the injection of vessels with milk and staining the frozen sections with Scharlach R.

THE MICROSCOPE.

It is unfortunate that the price of a microscope is prohibitive to many medical students, and that some who would otherwise purchase instruments at the beginning of their work, wait until an official position entitles them to a discount. The price of microscopes is not always quite as high as is listed, and sometimes when several students buy microscopes at one time they may secure lower rates by having one of their number act as agent.

Within the past ten years the cost of a good instrument has been so reduced



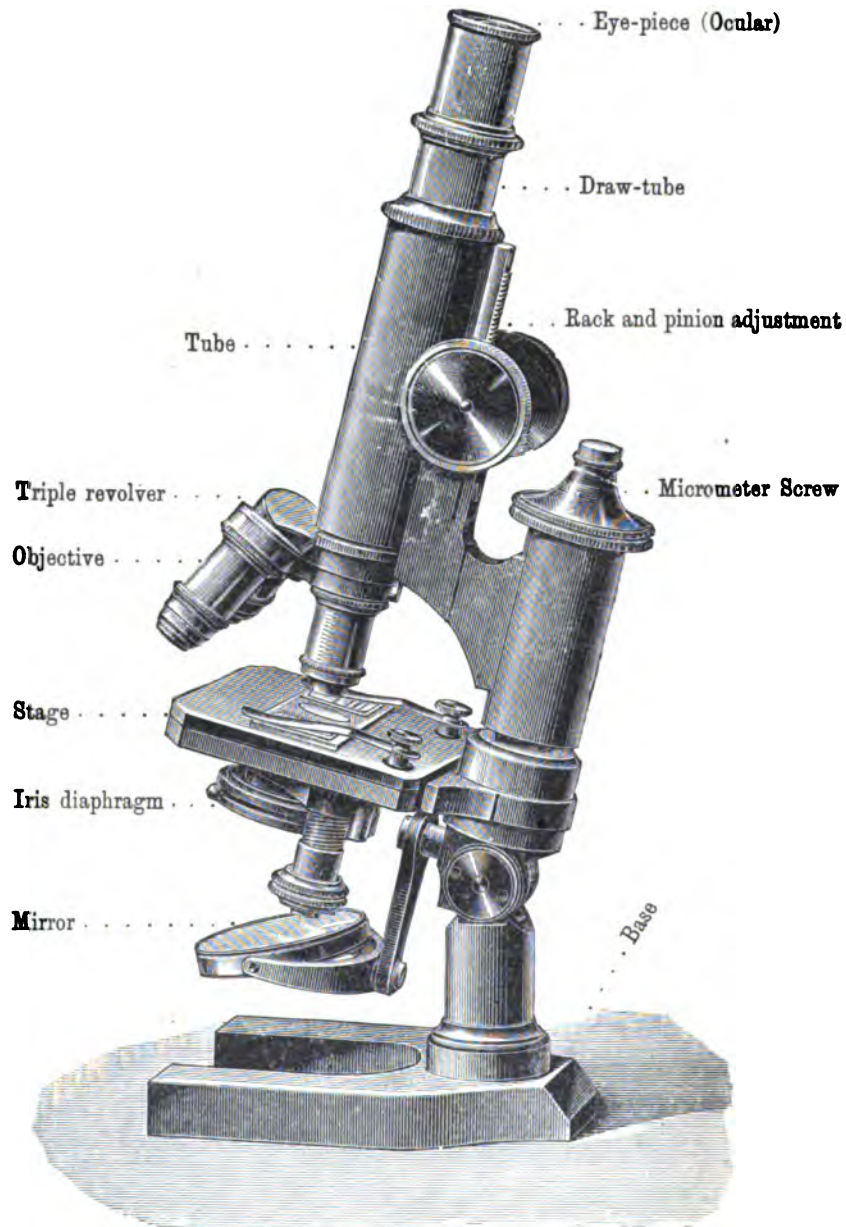

that an increasing proportion of students can enjoy the advantage of having a microscope of their own.

Microscopes of a certain grade are required, and if they cannot be afforded, no instrument should be bought. The necessary equipment, as shown in the figure, is a stand with fine and coarse adjustment ("micrometer screw" and "rack and pinion") and a large square stage. The more expensive round and mechanical stages are not necessary. There should be an Abbé condenser (with iris diaphragm), a triple revolver, a high and a low eye-piece or ocular, and the following objectives: a $\frac{3}{4}$ inch and a $\frac{1}{8}$ or $\frac{1}{4}$ inch, which must be parfocal, together with a $\frac{1}{2}$ inch oil immersion for cytological and bacteriological work, and a 2 inch (very low power) for embryological work. The $\frac{1}{2}$ inch oil immersion is an expensive objective, and its purchase may be postponed. The 2 inch is a cheap objective which is very useful in obtaining a view of an entire section, and for embryological reconstructions it is essential. The price of such an outfit, including the oil immersion objective, is from \$70.00 to \$90.00.

Satisfactory microscopes of American manufacture are made by the Bausch & Lomb Company. A sample submitted by the Spencer Lens Company to the Harvard Embryological Laboratory is also quite satisfactory. The Leitz microscopes, made in Germany, are preferred by some to the American instruments just described; they are not much more expensive. All agree that the Zeiss microscopes (German) are the best (and most expensive). It is undoubtedly true that any of these instruments will fill the requirements of medical students and physicians. If the microscope is purchased by a student unfamiliar with its use, it is well to have the lenses examined by a disinterested microscopist.

For a description of the nature and use of the microscope, the student is referred to the 9th edition of "The Microscope," by Professor S. H. Gage, (Comstock Pub. Co., Ithaca, N. Y.).

For the sake of emphasis it may be said that the microscopist works with his right hand upon the fine adjustment and his left hand upon the slide. As the latter is moved about, bringing different fields into view, the focussing is done with the adjustment and not with the eyes. Both eyes should be open (as will be natural after becoming accustomed to the instrument). Often one acquires the habit of using only the right or the left eye for microscopic work, but it is better to learn to use both.

Always examine a specimen first with a low power and then with a high power objective. In focussing the microscope, have the objective drawn away from the slide and focus down. This should be done cautiously, with a portion of the specimen actually beneath the lens; if there is only cover glass and damar there, the objective will probably be driven down upon the slide. Unless one is sure that stained tissue is in the field, the slide should be moved back and forth as the objective is being lowered.

In working with the Abbé condenser the flat surface of the mirror should be uppermost.

The objectives must never be scratched. Lens paper or fine linen should be used to wipe them. If they are soiled with damar they should be wiped with a cloth moistened with xylol. Since the lenses are mounted in balsam, xylol must be applied to them cautiously.

In lifting the microscope it should never be taken by any part above the stage; the pillar should be grasped below the stage.

DRAWINGS.

Drawings should be made of all the significant structures observed; the structure should be observed however, before any drawing is attempted. In other words a thorough study of the specimen should precede the drawing. The nondescript character of many drawings seems due to the fact that the student had nothing definite in mind to portray. It is true nevertheless that the repeated observation made while a careful drawing is in progress, reveals many details which would otherwise be overlooked.

The drawings should be simple but exact, made and shaded with a hard (6 H) lead pencil having a sharp point. They should not be encumbered with surrounding circles. The parts are to be labelled in one's plainest handwriting (not printing); and the terms should be explicit. A line proceeding from a mass of chromatin within a cell nucleus ought not to be labelled either cell or nucleus but chromatin. Some knowledge of drawing is very desirable although perspective is scarcely involved in histological work. The lightly colored structures should be made lighter and the dark ones darker than they appear, to preserve the contrasts of the stains. The lines should be few and made with assurance,—not pieced out as if one were feeling his way. Every line should correspond with some structure; if a cell has no wall, the even or granular shading representing its protoplasm should end abruptly, but without a bounding line.)

RECONSTRUCTIONS.

There is an important arrangement of mirrors (Abbé's *camera lucida*) for drawing the outlines of sections. It is attached to the microscope so that the image of the section beneath the objective appears spread upon the drawing paper. The paper is on the table beside the base of the microscope. On looking through the camera into the microscope one can see the pencil point, as it is made to trace the outline on the paper. In this way a succession of serial sections may be drawn with uniform magnification. The magnification is determined by substituting a stage micrometer for the slide of sections. The micrometer is a slide upon which 1 mm., with subdivisions

into twentieths or hundredths, has been marked off by scratches in the glass; the subdivisions may be drawn with the camera under the same conditions as the sections, and the enlargement of the subdivisions may then be measured.)

From the camera-drawings of serial sections, wax reconstructions of adult glands or embryonic organs may be made. If the sections are $10\ \mu$ thick and alternate sections have been drawn, magnified 50 diameters, then on the scale of the drawings these alternate sections are 1 mm. apart. Wax plates 1mm. thick are therefore to be made, either by rolling the wax, or by spreading a weighed amount of melted wax in a pan of hot water. It floats and spreads in an even layer, solidifying as the water cools. The outlines of the drawings are then indented upon the wax plates, and the desired portions are cut out and piled up to make the model. In this way reconstructions like those of the ear (p. 380) may be made. The details of the process should be learned from demonstrations in the laboratory.

Graphic reconstructions are usually side views of structures, made from measurements of their transverse sections. Fig. 161, p. 138, is from such a reconstruction. A camera drawing of the side of an embryo (or other structure) is made before it is sectioned. The outline of this drawing is enlarged, and parallel lines equally spaced are ruled across it, corresponding in number and direction with the sections into which it was cut. Often only every other section or every fourth section is used for the reconstruction, and the number of lines to be ruled across the drawing is correspondingly reduced. Camera drawings of a lateral half of every section used in the reconstruction are made, and across each drawing two lines are ruled. The first follows the median plane of the body; and the second is at right angles with it, being drawn so as to touch the dorsal or ventral surface of some structure to be included in the reconstruction. Provided that the camera drawings and side view have been enlarged to the same extent, the perpendicular distance from the middle of the back to the junction of the two lines is marked off on the side view, on the line corresponding with the section in question. The perpendicular distances from the second line to the dorsal and to the ventral surfaces of all structures to be reconstructed are also marked off upon the line in the side view. The same is done in the following section, and the points belonging with a given structure are connected from section to section. Thus the outlines of the organs are projected upon the median plane; two dimensions are accurately shown but the third is lost.

Often it is undesirable to attempt to make the magnification of the sections and of the side view identical; the measurements may be enlarged or reduced as they are transferred for plotting, by means of the draughtsman's *proportional dividers*,—an indispensable instrument for

this method of reconstruction. The corrections for unequal shrinkage of the sections in paraffin and other details can best be explained in the laboratory with the drawings at hand.

INDEX.

A.

Abducens nerve, 96, 336
 Absorption, intestinal, 209
 Accessory lachrymal glands, 375
 nerve, 96, 335
 parotid glands, 187
 thyroid glands, 173
 Acervulus cerebri, 350
 Acetic acid, action on connective tissue, 401
 Acidophiles (*eosinophiles*), 148
 Acinus, 36
 Acoustic nerve, 97, 335, 389
 Adamantoblasts, 70
 Adelomorphous cells (*chief cells*), 200
 Adenoid tissue (*lymphoid tissue*), 39, 154
 Adipose tissue, 41
 Adrenal glands (*suprarenal glands*), 331
 Aggregate nodules, 156, 214
 Agminated nodules (*aggregate nodules*), 156
 214
 Albumen, for attaching sections to slides, 408
 Alcohol, for dehydrating tissues, 409
 for fixation, 405
 for hardening tissues, 403
 Allantois, 193, 310
 Alveolar ducts, 240
 periosteum, 77
 sacs, 240
 Alveoli of the lungs, 236, 240
 Alveolus, 36
 Amakrine cells, 359, 360
 Ameloblasts (*adamantoblasts*), 70
 Amitosis, 14
 Ammon's horn (*hippocampus*), 349
 Amnion, 300, 303
 Amniotic fluid, 244, 302
 villi, 311
 Amoeboid motion, 8
 Amphiaster, 13
 Amphipyrenin, 5
 Ampulla, of the ductus deferens, 278
 of the semicircular ducts, 379
 of the uterine tubes, 294
 Ampullary nerves, 389
 Anal plate, 21
 Anaphase, 12
 Angioblast, 23
 Anisotropic substance, 82
 Annuli fibrosi, 134
 Anterior neuropore, 23
 Anus, 193, 217
 Aorta, 130
 Appendices epiploicae, 217
 Appendix epididymidis, 280

Appendix testis, 80
 vesiculosa, 286
 vermiform (*processus vermiformis*), 215
 Aquaeductus cerebri, 334
 cochleae, 391
 vestibuli, 390
 Aqueous humor, 355
 Arachnoid, 351
 granulations, 351
 Archoplasm, 6
 Areola, 330
 Areolar glands, 330
 tissue, 41
 Arrector pili, 317
 Arteria centralis retinae, 353, 373
 Arteries, 127
 Arterioles, 127
 Articular cartilage, 64
 corpuscles, 105
 Astrosphere, 9
 Atretic follicles, 292
 Atria, of the heart, 133
 of the lung, 241
 Auditory groove, 166
 tube, 116, 382, 393
 vesicle, 353, 378
 Auerbach's plexus (*myenteric plexus*), 95, 215
 Auricle, 382
 of the heart (*atrium*), 133
 Axial filament, 271
 Axis cylinder, 98
 Axolemma, 99
 Axon (*neuraxon*), 93, 94

B.

Bartholin's ducts (*sublinguals*), 190
 glands (*major vestibular*), 311
 Basal body, 31
 Basement membrane, 30
 Basket cells, of cerebellum, 344
 of mammary gland, 329
 of pancreas, 233
 Basophile cells, 47, 148
 Bergamot oil for clearing sections, 409
 Berlin blue for injections, 415
 Bertini, columns of (*renal columns*), 251
 Bile, 226
 Bile capillaries, 226
 ducts, 219, 229
 Bipolar cells, 109
 Bladder, 261
 development, 193
 Blast, 54

- Blastodermic vesicle, 18, 300
 Blood, 140
 arteries, 127
 capillaries, 126, 127
 crystals, 144
 destroying organs, 152
 development of cardinal veins, 220, 246
 of pulmonary veins, 235
 of umbilical veins, 220, 316
 of vitelline veins, 24, 220
 of veins of liver, 220, 247
 forming organs, 152
 heart, 133
 injections of, 414
 islands, 23
 pigments, 46
 plasma, 151
 plates, 150
 red corpuscles, 140
 sinus, 159
 sinusoids, 125
 stains for, 413
 veins, 131
 vessels, 124
 white corpuscles, 145
 Bone, 53
 blood vessels of, 59
 cartilage replaced by bone, 61
 cells, 55
 compact, 57
 corpuscles, 55
 decalcification of, 405
 development of, 54
 lamellar, 57
 marrow, 152
 function of, 153
 red, 154
 yellow, 154
 membrane, 61
 primary, 61
 secondary, 61
 spongy, 57
 Borax carmine, 411
 Border fibrils, 78
 Bowman's glands (*olfactory glands*), 398
 capsule (*capsule of the renal glomerulus*), 254
 membrane (*anterior basal membrane of cornea*), 369
 Brachium conjunctivum, 336
 pontis, 336
 Brain, 91, 334-352
 cerebellum, 342
 development of, 334
 hemispheres, 345
 hypophysis, 349
 medulla oblongata, 339
 meninges, 351
 pineal body, 350
 pons, 341
 Branchial arches, 176
 clefts, 165
 Bridges, intercellular, 30
 Bronchi, 239
 Bronchial arteries, 235
 veins, 235
 Bronchioles, 239
 respiratory, 240
 Brunner's glands (*duodenal glands*), 204
 Bulbous corpuscles, 106
 Bulbourethral glands, 282
 Bulbus urethrae, 283
 vestibuli, 311
 Bursae, 50
 C.
 Caecum, 216
 cupulare, 380
 vestibulare, 380
 Calcification of dentine, 74
 Calcified cartilage, 52
 Calyces of kidney, 249
 Camera lucida, 418
 Canaliculi, of bones, 55
 of the cornea, 82
 Capillaries, blood, 127
 secretory, 36
 Capillary circulation, 125
 Capsule, of cartilage cells, 50
 of Glisson (*capsule of liver*), 220
 of kidney, 252
 of lens, 354, 365
 of liver, 220
 of Tenon (*interfascial space*), 374
 Cardiac ganglion, 94
 glands, of stomach, 200
 oesophageal, 197
 muscle, 80
 development, 80
 fibrils, 81
 intercalated discs, 83
 nuclei, 84
 striations, 82
 veins, 220, 246
 Carmine, for injections, 415
 Carotid gland (*glomus caroticum*), 176
 Cartilage, 50
 articular, 64
 elastic, 52
 epiphyseal, 64
 fibrous, 53
 hyaline, 52
 Caruncula lacrimalis, 377
 Cell, 1
 amoeboid motion of, 8
 differentiation, 15
 direct division, 14
 form, 7
 formation, 9
 indirect division, 9
 size of, 7
 vital phenomena of, 7
 wall, 6
 Celloidin, imbedding in, 406
 Cells, amakrine, 359, 360
 basket, 233, 329, 344
 basophile, 47
 centroacinal, 233
 chromaffine, 114
 chief, 200
 commissural, 91
 decidual, 304

- Cells, Deiters' (*sustentacular cells of cochlea*), 388
 egg, 288
 eosinophilic, 47, 148
 ependymal, 115
 epithelial, 27
 fat, 43
 fiber-producing, 46
 follicular, 268, 289
 giant, 152
 glia, 115
 goblet, 34
 Henson's, 389
 lutein, 291
 mast, 47, 148
 mucous gland, 185
 neuroglia, 115, 349
 of Claudius, 389
 of Kupffer (*stellate cells of hepatic sinusoids*), 228
 of Paneth, 207
 of Purkinje, 344
 of Retzius, 346
 of Sertoli (*sustentacular of testis*), 268
 olfactory, 397
 parietal, 200
 pigmented, 45
 plasma, 47
 polarity of, 33
 polymorphonuclear, 146, 148
 pyramidal, 346
 resting wandering, 47
 serous gland, 185
 sexual, 267, 288
 squamous, 29
 supporting, 179
 sustentacular, 267, 384, 388, 397
 tactile, 103
 taste, 181
 vegetative (*sustentacular*) of the testis, 268
 visual, 357
 Cellulae pneumaticae, 393
 Cement substance, 16
 Central nervous system, 91
 Centroacinal cells, 233
 Centriole, 6
 Centrosome, 5
 Cerebellum, 336, 342
 development of, 335
 Cerebral hemispheres, 345
 nerves, 95
 of medulla and pons, 336, 341
 Cerebrum (*includes fore-brain and mid-brain*), 334
 Ceruminous glands, 313, 394
 Cervical glands of the uterus, 297
 Chief cells, 200
 Choriocapillaris, 367
 Choroid coat of eye, 355, 366
 plexuses, 352
 Chorion, 300
 frondosum, 301
 laeve, 301, 303
 Chorionic villi, 300
 Chromaffine cells, 114
 of suprarenal glands, 331, 332
 Chromatic bodies, 120
 Chromatin, 5
 Chromium, 14
 Chromosomes, 10
 Chyle, 209
 Chyme, 208
 Cilia, 30
 (eyelashes), 375
 Ciliary body, 355, 367
 glands, 375
 muscle, 367
 nerves, 374
 processes, 367
 Circumanal glands, 326
 Circumvallate papillae (*vallate papillae*), 177
 Cisterna chyli, 138
 Clarke, column of (*dorsal nucleus*), 117
 Claudius, cells of, 389
 Clasmatocytes, 47
 Clearing sections, 409
 Clitoris, 287, 311
 Cloaca, 193
 Coccygeal gland (*glomus coccygeum*), 114, 176
 Cochlea, 385
 scala tympani, 385
 scala vestibulae, 385
 Cochlear artery, 390
 duct, 380
 nerve, 389
 Cohnheim's areas, 87
 Coelom, 20
 Coil glands (*sweat glands*), 325
 Collagen, 41
 Collateral nerve fibers, 93
 Collecting tubules of kidney, 249, 257
 Colloid, 173
 Colon, 216
 Colostrum, 328
 Columnar epithelium, 27
 Columns of spinal cord, 115
 Commissural cells, 91
 fibers, 91
 Commissure of spinal cord, 115, 117
 Common bile duct, 219
 Conchae, 395
 Cone cells, 357
 Conical papillae, 117
 Conjunctiva bulbi, 356, 377
 corneae, 377
 palpebrarum, 356, 375
 sclerae, 377
 Connective tissue, 40
 cells, 43
 fibers, 41
 intercellular spaces, 47
 stains, 43, 412
 Contour lines, 72
 Convoluted tubules, of kidney, 252
 of testis, 273
 Corium, 212, 213
 Cornea, 369
 development of, 355
 Corona radiata, 290
 Coronary sinus, 134
 Corpora cavernosa (in female), 311
 penis, 284

- Corpora quadrigemina, 336
 Corpus albicans, 291
 callosum, 338
 cavernosum urethrae, 286
 luteum, 290
 spongiosum, 262
 striatum, 338
 Corpuscles, articular, 105
 bone, 55
 bulbous (of Krause), 106
 colostrum, 329
 cylindrical, 106
 genital, 106
 Golgi-Mazzoni, 243
 Hassall's, 172
 lamellar (Pacinian), 107
 Malpighian, 253
 nerve, 105
 red blood, 140
 renal, 253
 tactile (of Meissner), 105
 thymic, 172
 white blood, 145
 Corpuscula amylacea, 351
 Cortex, 156
 Corti, organ of (*spiral organ*), 387
 Cotyledons of placenta, 307
 Cowper's glands (*bulbourethral glands*), 282
 Cranial nerves (*cerebral nerves*), 95, 341
 Crescents of serous cells, 186
 Cristae, 380
 Crusta, 30
 Crypts of Lieberkühn (*intestinal glands*), 203
 Cumulus oophorus, 290
 Cuboidal epithelium, 27
 Cuticula, 6
 dentis, 73
 Cuticular border, 30
 Cutis (*skin*), 312
 Cuvier, duct of, 247
 Cylindrical corpuscles, 106
 Cystic duct, 219
 Cytomorphosis, 15
 Cytoplasm, 2
- D.**
- Damar, 409
 Decalcification, 405
 Decidua basalis, 301
 capsularis, 301
 reflexa (*capsularis*), 301
 serotina (*basalis*), 301
 vera, 301, 303
 Decidual cells, 304
 membranes, 300
 relation to uterus, 301
 Decussation of the lemnisci [sensory], 340
 of the pyramids [motor], 339
 Dehydration of sections, 409
 Deiters' cells (*sustentacular of cochlea*), 388
 Delafield's hematoxyline, 410
 Demilune, 186
 Dendrite, 93, 94
 Dental canaliculi, 73
 cavity, 67
 fibers, 73
- Dental groove, 68
 papilla, 68, 73
 pulp, 74
 ridge, 68
 sac, 76
 Dentine, 73
 calcification of, 74
 Dermatome, 86
 Dermis (*corium*), 312, 313
 Descemet's membrane (*posterior basal membrane of cornea*), 371
 Diapedesis, 141
 Diaphragm, 219
 Diaphysis, 64
 Diarthrosis, 64
 Diencephalon, 335, 338
 Digestive tube, 193
 development, 193
 Dilator muscle of pupil, 369
 Diplosome, 6
 Direct cell division, 14
 Dispireme, 12
 Diverticulum of the intestine, 218
 Division of cells, direct, 14
 indirect, 9
 Drawing of specimens, 418
 Ducts, 36
 Bartholin's (*sublingual*), 190
 cochlear, 380
 common bile, 219, 229
 cystic, 219, 229
 ejaculatory, 279
 endolymphatic, 370
 Gaertner's, 287
 intercalated, 96
 Müllerian, 263, 285
 of Cuvier, 247
 of Santorini (*accessory pancreatic*), 230
 of Wirsung (*pancreatic*), 230
 perilymphatic, 392
 semicircular, 379, 384
 Stenson's (*parotid duct*), 187
 utricleosaccular, 380
 Wharton's (*submaxillary duct*), 191
 Wolffian, 245, 285
 Ductulus efferens, 266, 276
 Ductus aberrantes, 265
 arteriosus, 234
 cochleae, 380, 385
 deferens, 265, 278
 epididymidis, 265, 277
 reuniens, 380
 venosus, 222
 Duodenum, 203
 Dura mater cerebri, 351
 spinalis, 351
 Dyaster, 12
- E.**
- Ear, 378-394
 development, 778
 external, 393
 internal, 384-392
 middle, 392
 nerves, 389
 vessels, 389

- Ectoderm, 18
 - Efferent ducts of testis, 266, 276
 - Egg cells, 288
 - Ejaculatory ducts, 279
 - Elastic fibers, 40, 41
 - stain for, 412
 - Elastin, 42
 - Embryos, preservation of, 404
 - Enamel, 69
 - development, 68
 - prisms, 70
 - Enamel cells, 69
 - organs, 68, 69
 - pulp, 69
 - End bulb of Krause (*cylindrical end bulbs*), 106
 - End organs of Ruffini (*terminal cylinders*), 106
 - Endocardium, 126
 - Endochondral bone, 63
 - Endolymph, 380
 - Endolymphatic duct, 379
 - sac, 379
 - Endoneurium, 101
 - Endoplasm, 2
 - Endosteum, 57
 - Endothelium, 25, 27
 - Entoderm, 18
 - Entodermal tract, 165
 - Eosine, 410
 - Eosinophiles, 47, 148
 - Ependyma, 115, 117, 122
 - Epicardium, 126
 - Epidermis, 312, 315
 - Epididymis, 276
 - Epithelia, 26-34
 - layers, 28
 - origin, 27
 - shape of cells, 27
 - Epithelioid glands, 35
 - Epithelium, 24
 - basement membrane, 30
 - bridges, 30
 - cilia, 30
 - crusta, 30
 - cuticular border, 30
 - differentiation of cells, 29
 - false, 27
 - glands, 35
 - goblet cells, 34
 - membrana propria, 30
 - neuro-, 31
 - pseudostratified, 28
 - simple, 27
 - secretory processes, 32
 - stratified, 29
 - terminal bars, 29
 - Epitrichium, 312
 - Eponychium, 316
 - Epoophoron, 286, 294
 - Erectile tissue, 284
 - Ergastoplasm, 33
 - Erythroblast, 141, 153
 - Erythrocytes, 140
 - Eustachian tube (*auditory tube*), 382
 - Excretions, 32
 - Axoplasm, 2
 - External auditory meatus, 382, 394
 - External ear, 393
 - Eye, 353-378
 - blood vessels, 371
 - chambers, 354, 373
 - development, 353
 - lacrimal glands, 377
 - lens, 365
 - nerves, 374
 - optic nerve, 364
 - retina, 357
 - spaces, 373
 - tunica fibrosa, 369
 - tunica vasculosa, 366
 - vitreous body, 366
 - Eyelids, 375
- F.
- Facial nerve, 96, 336
 - Falciform ligament, 279
 - Fallopian tubes (*uterine tubes*), 286
 - Fasciculi, cerebrospinalis, 121, 239
 - cuneate, 122, 340
 - gracile, 122, 340
 - lateral cerebrospinal, 122, 339
 - superficial, ventro-lateral, 122
 - ventral cerebrospinal, 122, 339
 - Fat cells, 43
 - crystals, 44
 - pigments, 46
 - stains for, 412
 - tissue, 41
 - Female genital organs, 285
 - Fenestra cochleae, 383
 - vestibuli, 383
 - Fenestrated membrane, 42
 - Ferrein, pyramids of (*pars radiata*), 251
 - Fertilization, 293
 - Fiber cells of ear, 384
 - of Retzius, 346
 - layer of Henle, 358
 - tracts, 121
 - Fibers, elastic, 41
 - of Müller (*radial fibers of the retina*), 358
 - of Sharpey, 56, 76
 - muscle, 79
 - nerve, 90, 97
 - white, 41
 - Fibrin, 150
 - Fibroblasts, 46
 - Fibrocartilage, 53
 - Fibrogia, 43
 - Filar mass, 3
 - Filiform papillae, 177
 - Fillets (*lemnisci*), 340
 - Fimbria ovarica, 287
 - Fixation of tissues, 402
 - Flagellum, 31
 - Foliate papillae, 177
 - Follicle, 37
 - Follicles, atretic, 292
 - formation in ovary, 288
 - Graafian (*vesicular follicles*), 289
 - lymph of ovary (see *lymph nodules*), 289
 - Follicular cells, 268, 289

- Fontana, spaces of (*spaces of the angle of the iris*), 373
 Formaline, 404
 Foramen caecum, 166
 epiploicum, 221
 of Winslow (*epiploicum*), 221
 Fore-brain, 334
 Fossa of Rosenmüller, 167
 Fovea centralis, 362
 Fresh tissues, examination of, 400
 Freezing tissues, 402
 Fundamental tissues, 24
 Fundus glands, 200
 Fungiform papillae, 177
 Funiculi of spinal cord, 116, 122
 Fuscine, 357
- G.
- Galea capitis, 271
 Gall bladder, 219, 229
 Ganglia, 91, 109
 cardiac, 94, 137
 ciliary, 97
 coeliac, 95
 of Wrisberg, 137
 otic, 97
 semilunar, 95
 sphenopalatine, 97
 spinal, 92, 110
 submaxillary, 97
 sympathetic, 112
 Ganglion cells, 109
 bipolar, 109
 multipolar, 109
 unipolar, 109
 Gastric glands, 200
 Gelatin, 41
 injection masses, 415
 Gelatinous substance of spinal cord, 118
 Genital corpuscles, 106
 folds, 266
 organs (female), 285
 decidual membranes, 300, 303
 development, 285
 epoophoron, 294
 external, 311
 ovary, 288
 placenta, 305
 umbilical cord, 308
 uterine tubes, 294
 uterus, 296
 vagina, 311
 organs (male), 263
 appendices, 280
 development, 264
 ductus deferens, 278
 ejaculatory ducts, 279
 epididymis, 276
 paradidymis, 280
 penis, 266, 281
 prostate, 280
 scrotum, 266
 seminal vesicles, 279
 testis, 267
 urethra, 266, 281
 Genital papilla, 193, 266
 ridge, 264
 Germ layers, 20
 origin of tissues from, 26
 Germinal epithelium of ovary, 288
 Giant cells, 152
 Gill clefts, 165
 Glands, 32
 alveolo-tubular, 36
 anterior lingual, 190
 areolar, 330
 Bartholin's (*major vestibular*), 311
 biliary, 229
 Bowman's (*olfactory*), 398
 bronchial, 239
 buccal, 190
 bulbourethral, 282
 cardiac, 200
 ceruminous, 313, 394
 cervical, of uterus, 297
 ciliary, 375
 circumanal, 217
 classification, 34, 37
 compound, 34
 Cowper's (*bulbourethral*), 282
 cytogenic, 34
 duodenal, 204
 ducts of, 36
 epithelial, 35
 epithelioid, 35
 end pieces of, 37
 fundus, 200
 gastric, 200
 genital, 264
 intestinal, 203
 labial, 190
 lacrimal, 377
 lingual, 182, 189
 lumen of, 36
 lymph, 154
 mammary, 313, 328
 Meibomian (*tarsal*), 375
 mixed, 186, 190
 molar, 190
 mucous, 32, 189
 mucous bile, 229
 oesophageal, 197
 cardiac, 197
 of Brunner (*duodenal*), 204
 of Littre (*urethral*), 282
 of Moll (*ciliary*), 375
 of Montgomery (*areolar*), 330
 of the oral cavity, 185
 olfactory, 398
 palatine, 189
 peptic, 200
 praeputial, 324
 pyloric, 200
 sebaceous, 324
 secretory capillaries of, 36
 serous, 32, 187
 simple, 35
 sublingual, 190
 submaxillary, 191
 sudoriparous, 325
 sweat, 325

Glands, tarsal, 375
 tubulo-acinar, 36
 Tyson's, 324
 unicellular, 35
 vestibular, 311
 von Ebner's (*serous glands of the tongue*), 187
 urethral, 262, 282
 Glans penis, 260
 Glia cells, 115
 Glisson's capsule (*capsule of the liver*), 220
 Glomerulus, 126
 of kidney, 252
 of mesonephros, 245
 Glomus caroticum, 114, 167, 176
 coccygeum, 114, 176
 Glossopharyngeal nerve, 96, 335
 nuclei of, 341
 Glycogen, 51
 Goblet cells, 34
 Golgi-Mazzoni corpuscles, 243
 Gowers' bundle, 342
 Graafian follicles, 289
 Grey substance of spinal cord, 119
 types of cells in, 120
 Ground substance, 16
 Gubernaculum testis, 267
 Gustatory organ (*taste buds*), 179
 Gyrus hippocampi, 349

H.

Haematoidin, 144
 Haematoxyline, 401, 410
 Haemin, 144
 Haemoglobin, 140
 derivatives, 46
 Haemolymph glands, 159
 Haemosiderin, 144
 Hair, 317
 bulb, 317
 connective tissue sheaths, 319
 epithelial sheaths, 320
 lanugo, 319
 papilla, 317
 root, 317
 shaft, 322
 shedding of, 322
 Hair cells, 384, 387
 Hardening tissues, 402
 Hassall's corpuscles (*thymic corpuscles*), 172
 Haustrum, 217
 Haversian canal, 56
 Heart, 133
 development of, 133
 epicardium, 134, 135, 136
 myocardium, 134, 136
 muscles, 135, 136
 nerves, 137
 pericardium, 135
 valves, 134, 135
 Heidenhain, ground membrane of, 82
 Hemispheres, 338, 345
 Henle's fiber layer, 358
 layer, 320
 loop, 252

Henle's sheath, 101
 Henson's cells, 389
 Hepatic arteries, 125, 222
 cells, 224
 duct, 219, 222
 trabeculae, 218
 Hind-brain, 334
 Hippocampus, 349
 Horns of spinal cord (*columns*), 115
 Howship's lacunae, 57
 Huxley's layer, 320
 Hyaline cartilage, 52
 Hyaloid artery, 355
 canal, 354
 membrane, 366
 Hyaloplasm, 3
 Hydatid of Morgagni, 280
 sessile, 280
 stalked, 280
 Hymen, 285
 Hypoglossal nerve, 96, 335
 nucleus of, 341
 Hypophysis, 349, 389

I.

Idiozome, 6, 271
 Ileum, 205
 Incisures, 99
 Inclusions, 4
 Incus, 382
 India ink for injections, 415
 Infundibulum of the fore-brain, 339
 of the lungs, 241
 of the uterine tubes, 294
 Injections of vessels and ducts, 414
 Intercalated discs, 83
 Intercellular bridges, 30
 secretory capillaries, 36
 substance, 16
 Interfascial space, 374
 Intermedius nerve, 96, 335
 Internal auditory meatus, 389
 secretions, 35
 Interstitial cells of testis, 275
 Intestinal absorption, 209
 glands, 203
 villi, 204
 Intestine, large, 215
 small, 203
 Involuntary muscle, 77
 cardiac, 80
 smooth, 77
 Iris, 368
 development, 355
 Islands of Langerhans, 231
 Isolation of tissues, 401
 Isotropic substance, 82
 Isthmus, 335, 336

J.

Jacobson's organ (*vomero-nasal organ*), 397
 Jejunum, 207
 Joint cavity, 65
 Joints, 64

K.

- Karyokinesis, 9
- Karyoplasm, 2
- Keratohyalin, 184
- Kidney, 249-259
 - blood vessels, 257
 - connective tissue, 256
 - convolute part of the cortex, 253
 - cortex, 250
 - development, 249
 - labyrinth (*pars convoluta*), 253
 - lobes, 257
 - lymphatic vessels, 258
 - medulla, 250
 - medullary rays (*pars radiata*), 251
 - nerves, 259
 - pyramids, 250
 - radiate part of cortex, 251
 - renal columns, 251
 - renal tubules, 250-256
 - structural units, 257
- Krause's corpuscles (*bulbous corpuscles*), 106
- cylindrical end bulbs (*cylindrical corpuscles*), 106
- ground membrane, 82
- Kupffer's stellate endothelial cells, 228

L.

- Labia majora, 287
- minora, 287
- Labium tympanicum, 387
- vestibulare, 387
- Labyrinth, bony, of the ear, 382
- membranous, of the ear, 382
- of the kidney (*pars convoluta*), 253
- Lachrymal glands, 377
- accessory, 375
- ducts, 378
- sac, 378
- Lacteals, 151, 213
- Lactiferous sinus, 330
- Lacunae, of bone, 55
- of cartilage, 50
- Howship's, 57
- urethral, 282
- Lamellae of bone, 56
- Lamellar corpuscles, 107
- Lamina cribrosa, 365
- chorio-capillaris, 367
- fusca, 366
- spiral, 385
- suprachorioidea, 366
- Langerhans, cells of (deeper layer of the chorionic epithelium), 305
- islands of, 231
- Lanternmann's segments, 99
- Lanugo, 319
- Large intestine, 215
- development, 195
- nerves, 217
- vessels, 217
- Larynx, 237
- Lemniscus, 340
- Lens, 365
- development, 353, 354
- Lentic vesicle, 353
- Lesser omentum, 219
- Leucocytes, 140, 145
- granules of, 147
- varieties of, 149
- Lieberkühn, crypts of (*intestinal glands*), 203
- Ligament, 65
- pectinate, 371
- suspensory, of lens (*zona ciliaris*), 364
- liver (*falciform ligament*), 219
- Limbus spiralis, 386
- Lines of Retzius, 72
- Lingual glands, 182, 189
- papillae, 177
- tonsil, 169, 184
- Linin, 5
- Lipochromes, 46
- Lips, 184
- Liquor amnii, 244, 302
- cerebrospinalis, 352
- folliculi, 290
- Littre, glands of (*urethral glands*), 282
- Liver, 218
- bile capillaries, 226
- capsule, 222
- connective tissue, 222
- development, 218
- ducts, 228
- hepatic cells, 224
- ligaments, 219
- lobules, 223
- perivascular tissue, 227
- secretory units, 229
- sinusoids, 125, 220, 227
- veins, 220
- Longitudinal duct, of epoophoron, 286
- Lumen of glands, 36
- Lungs, 234
- alveoli, 240
- atria, 241
- development, 234, 236
- lobules, 236, 243
- nerves, 243
- pigment, 243
- pleura, 235, 242
- respiratory bronchioles, 240
- structural units, 243
- vessels, 235, 243
- Lunula, 316
- Lutein cells, 291
- Lymph, 15
- follicles, 154
- glands, 154
- function, 158
- nodes (*lymph glands*), 154
- sinus, 156
- vessels, 157
- nodules, 154
- solitary, 154
- aggregate, 156, 214
- vessels, 137
- development, 138
- injections of, 414
- stomata, 140
- valves, 139
- Lymphocytes, 47, 146

Lymphoid tissue, 34, 154
Lyons blue, 411

M.

Macula lutea, 362
 acustica, 380
Malleus, 382
Mallory's connective tissue stain, 412
Malpighian corpuscles (*renal corpuscles*), 253
 corpuscles (*splenic nodules*), 160
Mamillary bodies, 338
Mammary glands, 313, 328
 areola, 330
 development, 328
Margarin crystals, 44
Marrow, bone, 152
Mast cells, 47, 148
Meckel's diverticulum, 195
Mediastinum of the ovary, 288
 of the testis, 275
 of the thorax, 235
Medulla, 156
 oblongata, 335, 339
 spinalis (*spinal cord*), 114
Medullary groove, 18, 91
 plate, 91
 tube, 20, 91
Medullated nerve fibers, 101
Megakaryocyte, 152
Megaloblasts, 141
Meibomian glands (*tarsal glands*), 375
Meissner's corpuscles (*tactile corpuscles*), 105
 plexus (*submucous plexus*), 215
Melanin, 45
Membrana basilaris, of the cochlea, 387
 limitans externa, of the retina, 357, 358
 propria, in general, 30
 limitans interna, of the retina, 359
 vestibularis, of the cochlea, 385
Membrane, bone, 61
 Bowman's (anterior basal membrane of the cornea), 369
 Descemet's (posterior basal membrane of the cornea), 371
 hyaloid, 366
 pupillary, 355
 Reissner's (*membrana vestibularis*), 385
 tympanic, 382, 393
Meninges, 351
Menstruation, 298
Mesencephalon, 334, 336
Mesenchyma, 23, 25
Mesenchymal epithelium, 28
 tissues, 38
Mesentery, 211
Mesoderm, 19
Mesodermic segments, 22
Mesonephros, 244
Mesothelium, 25, 27
Mesovarium, 288
Metaphase, 11
Metencephalon, 335
Methyl green, 401
Methylene blue, 401
 and eosine, 411

Micrometer, 418
Micron, 7
Microscope, 415
Microsome, 2
Microtome, 402
Mid-brain, 334
Milk, 329
Mitome, 3
Mitosis, 9
 anaphase of, 12
 atypical, 14,
 heterotypical, 12, 270
 metaphase of, 11
 prophase of, 9
Mixed glands, 190
Modiolus, 380
Moll, glands of (*ciliary glands*), 375
Monaster, 11
Mononuclear leucocytes, 146
Monospireme, 10
Montgomery's glands (*areolar glands*), 330
Morgagni, hydatid of (*appendix testis*), 280
 sinus of, (*ventricle of larynx*), 237
Morula, 18
Motor cells, 91, 120
 nerves, 90
 endings, 107
Mounting sections, 408
Mouth, 184
 development of, 165
Mucins, 40
Mucoids, 40
Mucous bursae, 50
 glands, 33, 185
 tissue, 39
Mucus, 33
Müllerian duct, 263, 285
Müller's fibers (of the retina), 358
 preserving fluid, 404
Muscle tissue, 25, 77
 cardiac, 80
 comparison of the three types, 85
 contraction, 82
 involuntary, 77
 smooth, 77
 striated, 85
 voluntary, 77
Myenteric plexus, 95, 198, 215

N.

Naboth, ovules of, 298
Nails, 316
Nasal cavity, 357
 septum, 395
Nasolachrymal ducts, 378
Nasmyth's membrane (*cuticula dentis*), 73
Nephrotome, 22
Nerve cells, 90
 commissural, 91
 motor, 91
 sensory, 90
Nerve corpuscles, 105
Nerve endings, 102
 free, 102

Nerve endings, motor, 107
 motor plates, 108
 sensory, 102
 tactile menisci, 102
 Nerve fibers, 90, 97
 afferent, 90
 axis cylinders, 98
 commissural, 98
 motor, 90
 neurolemma of, 98
 non-medullated, 98
 of central nervous system, 122
 reflex path, 94
 Remak's, 98
 sensory, 90
 sheaths of, 98
 fibrils, 97
 plexus, 94
 tissue, 25, 90
 development of, 91
 Nerves, 101
 Nervous system, central, 91
 peripheral, 91
 sympathetic, 94
 Neumann's membrane, 73
 Neural groove, 91
 Neuraxon, 93, 94
 Neuroblasts, 115
 Neuroepithelium, 31
 Neuroglia cells, 115
 Neurokeratin, 90
 Neurolemma, 98
 Neurone theory, 123
 Neuroplasm, 97
 Neutrophiles, 148
 Nissl's bodies, 120
 Nodes of Ranvier, 99
 Nodules, aggregate, 156, 214
 solitary, 154
 Nodus thymicus, 167
 Normoblasts, 141
 Nose, 395
 development, 395
 nerves, 399
 olfactory glands, 398
 vessels, 399
 vestibule, 395
 Notochord, 19, 21
 Nucleolus, 5
 Nucleoplasm, 2
 Nucleus of cells, 4
 of the nervous system, 117
 Nuel's spaces, 388

O.

Oculomotor nerve, 96, 338
 Odontoblasts, 73
 Oesophagus, 196
 Odoriferous glands, 326
 Oils for clearing sections, 409
 Olfactory bulb, 338, 349
 cells, 397
 epithelium, 397
 glands, 398

Olive, 340
 Omental bursa, 221
 Optic cup, 353
 nerve, 354, 364
 recess, 334
 stalk, 353
 vesicle, 20, 334, 353
 Oocytes, 292
 Oogenesis, 292
 Oogonia, 292
 Ora serrata, 355
 Oral plate, 20, 165
 Organ of Corti (*spiral organ*), 387
 of Rosenmüller (*epoophoron*), 286
 Organs, 25
 Orth's fluid, 404
 Osmic acid, 413
 Ossification, 53, 61
 Osteoblast, 54
 Osteoclast, 57
 Otoconia, 384
 Otocyst, 378
 Otoliths, 384
 Ovary, 288
 development of, 287
 follicles, 288
 vessels and nerves, 294
 Ovulation, 290
 Ovum, mature, 290

P.

Pacchionian bodies (*arachnoid granulations*), 351
 Pacinian corpuscles (*lamellar corpuscles*), 107
 Palate processes, 395
 Palatine glands, 189
 tonsils, 167
 Pallium, 338
 Palpebræ, 375
 Pancreas, 230
 dorsal, 230
 islands, 231
 ventral, 230
 Paneth, cells of, 207
 Panniculus adiposus, 314
 Papilla, duodenal, 205, 230
 genital, 193
 of hair, 317
 of optic nerve, 354
 renal, 250
 Papillae, epidermal, 313
 of the tongue, 177
 Paradidymis, 280
 Paraffin, imbedding in, 406
 Paraganglia, 114
 Paramitome, 3
 Paranucleus, 4
 Parathyreoid glands, 167, 175
 Parietal cells, 200
 Paroophoron, 286
 Parotid gland, 187
 Parovarium (*epoophoron*), 286
 Pavement epithelium, 28
 Peduncles of the cerebrum, 336
 Pelvis of kidney, 249

- Penis, 266, 281
 Peptic glands, 200
 Pericardium, 135
 Perichondral bone, 61
 Perichondrium, 51
 Peridental membrane (*alveolar periosteum*), 77
 Perilymph spaces, 381
 Perilymphatic duct, 392
 Perineum, 193
 Perineurium, 101
 Periosteal bone, 61
 Periosteum, 56, 59
 Peritoneum, 211
 Petit, canal of (*zonular spaces*), 364
 Peyer's patches (*aggregate nodules*), 156, 214
 Phagocytes, 8
 Pharyngeal recess, 167
 tonsil, 169
 Pharynx, 184
 development, 165
 Pia mater, 118, 351
 Pigment cells, 45
 Pinguecula, 377
 Pineal body, 338, 350
 Pillar cells of spiral organ, 387
 Pinna (auricle), 382
 Pituitary body (hypophysis), 349
 Placenta, 301, 305
 Plasma, 151
 Plasma cells, 47
 Plasmodium, 6
 Plates, blood, 150
 Pleura, 236, 242
 Pleural villi, 243
 Plexus annularis, 374
 Auerbach's, 215
 cardiac, 94, 137
 chorioid, 352
 coeliac, 95
 gangliosus ciliaris, 374
 Meissner's, 215
 myenteric, 95, 198, 215
 myospermaticus, 278
 pulmonary, 243
 solar, 95
 submucous, 95, 215
 Plica semilunaris of the eyelid, 377
 Plicae adiposae, of pleura, 243
 circulares of small intestine, 205
 palmatae, of uterus, 296
 semilunares, of the large intestine, 217
 transversales, of rectum, 217
 villosae, of stomach, 198
 Polar globule, 293
 Polarity of cells, 33
 Polymorphonuclear leucocytes, 146
 Pons, 335, 341
 Porta hepatis, 229
 Portal vein, 220
 Praeputial glands, 324
 Precartilage, 50
 Premyelocytes, 153
 Primary bone, 61
 follicles, 287
 Primitive streak, 18
 Prisms, enamel, 70
 Processus vaginalis, 267, 288
 vermiformis, 215
 Proliferation islands of the placenta, 305
 Pronephros, 248
 Prosencephalon, 334
 Prostate, 280
 Proteid absorption, 279
 Protoplasm, 2
 Protovertebrae, 22
 Pseudostratified epithelium, 28
 Pulmonary arches, 234
 plexus, 243
 veins, 235
 Pulp, of teeth, 68, 74
 Pupil, of dilatator muscle, 369
 sphincter muscle, 369
 Purkinje's cells, 344
 fibers, 85, 135
 Pyloric glands, 200
 Pylorus, 198
 Pyramids of Ferrein (*pars radiata*), 251
 of the medulla oblongata, 339
 Pyramidal cells, 346
 tracts (*cerebrospinal*), 122, 339, 342, 345
 Pyrenin, 5

R.

- Radial fibers of the retina, 358
 Ranvier, nodes of, 77
 Raphe of the scrotum, 266
 of the medulla oblongata, 340
 Reconstructions, 418
 Rectum, 217
 Red corpuscles, 140
 color, 143
 number, 144
 shape, 142
 Reduction division, 14
 Reflex path of spinal cord, 94
 Reflexa (*decidua capsularis*), 301
 Reissner's membrane (*membrana vestibularis*), 385
 Remak's fibers, 98
 Renal columns, 250
 corpuscles, 253
 pelvis, 260
 pyramids, 250
 tubules, 250
 Respiratory bronchioles, 240
 tract, 234
 Restiform body, 336, 340
 Resting wandering cells, 47
 Rete Malpighii (*stratum germinativum*), 315
 testis, 265
 Reticular tissue, 38
 Reticulin, 39
 Retina, 357
 cones, 357
 development, 353
 fovea centralis, 362
 ganglion retinae, 359
 macula lutea, 362
 pars ciliaris, 355, 362
 pars iridica, 355, 368

- Retina, pars optica, 355, 357
 pigment layer, 353, 357
 rods, 357
 Resorcin-fuchsin, 412
 Retzius, cells of, 346
 lines of, 72
 Rhinencephalon, 338
 Rhombencephalon, 334
 Rhomboidal sinus, 20
 Rosenmüller, organ of (*epoophoron*), 286
 Ruffini's terminal cylinders, 104
- S.
- Saccus endolymphaticus, 392
 Sarcolemma, 79
 Sarcomeres, 82
 Sarcoplasm, 79
 Scala media (*cochlear duct*), 380, 385
 tympani, 381, 385
 vestibuli, 381, 385
 Schlemm, canal of (*sinus venosus sclerae*), 373
 Schreger's lines, 72
 Schwann's sheath, 98
 Sclera, 355, 369
 Sclerotome, 86
 Scrotum, 266
 Sebaceous glands, 312, 324
 Secretion, 32
 internal, 35
 Secretory capillaries, 36
 Sectioning, 402
 Segmentation, 18
 Semicircular ducts, 384
 development, 379
 Seminal fluid, 272
 vesicles, 279
 Sensory decussation, 340
 nerve cells, 90
 fibers, 90
 endings, 102
 Septula testis, 275
 Septum transversum, 218
 Serotina (*decidua basalis*), 301
 Serous glands, 32, 187
 Sertoli's cells (sustentacular cells of the testis), 268
 Serum, 150
 Sexual cells, 267, 288
 Scharlach R, 412
 Sharpey's fibers, 56, 76
 Silver nitrate, 414
 Simple epithelium, 27
 Sinus, coronary, 134
 lactiferous, 330
 urogenital, 193, 265, 287
 venosus, 134
 sclerae, 373
 Sinuses, blood, in haemolymph glands, 159
 lymph, 156
 of the dura, 351
 Sinusoids, 125, 227, 247
 Skin, 312
 corium, 313
 epidermis, 315
 hair, 317
 nails, 316
 nerves, 327
 sebaceous glands, 324
 sweat glands, 325
 vessels, 327
 Small intestine, 203
 blood vessels, 211
 duodenum, 204
 glands, 206
 ileum, 205
 jejunum, 205
 lymphatic vessels, 213
 lymphoid tissue, 213
 mesentery, 211
 nerves, 215
 villi, 204
 Solitary nodules, 154
 Spermatid, 270
 Spermatocytes, 270
 Spermatogenesis, 270
 Spermatogonia, 268
 Spermatozoon, 269
 Spermium, 270
 Spinal cord, 114
 cell bodies, 120
 central canal, 117
 columns, 115
 commissures, 115, 117
 dorsal median septum, 116
 dorsal nucleus, 117
 ependyma, 122
 fasciculi, 122
 funiculi, 122
 gray substance, 119
 neuroglia, 115, 118, 122
 pia mater, 118
 substantia gelatinosa, 118
 sulci, 116
 ventral median fissure, 116
 white substance, 118
 zona spongiosa, 118
 zona terminalis, 118
 Spinal ganglia, 92, 109, 110
 nerves, 93
 Spiracle, 165
 Spiral organ, 380, 386
 Spireme, 12
 Splanchnic nerves, 95
 Spleen, 159
 capsule, 163
 nerves, 163
 nodules, 160, 163
 pulp, 160, 162
 Spongioplasm, 3
 Squamous cells, 29
 Stains, general, 410
 Special, 411
 Staining of celloidin sections, 409
 of paraffin sections, 408
 Stapes, 382
 Stenson's duct (*parotid duct*), 187
 Stomach, 198
 glands, 200
 Stratified epithelium, 29

- Striated muscle (cardiac, 80), voluntary, 85
 Stroma ovarii, 288
 Subarachnoid space, 351
 Subcardinal veins, 220
 Subcutaneous tissue, 313
 Subdural space, 351
 Sublingual glands, 190
 Submaxillary glands, 191
 Substantia adamantina, 67
 alba, 118
 eburnea, 67
 gelatinosa, 118
 grisea, 119
 lentis, 365
 ossea, 67
 Suprarenal gland, 331
 Sustentacular cells, of ear, 384, 388
 of nose, 397
 of taste buds, 179
 of testis, 267
 Sweat glands, 312, 325
 Sylvius, aqueduct of, 334
 Sympathetic ganglia, 112
 nervous system, 91
 Synapsis, 270
 Synarthrosis, 64
 Synchrondrosis, 64
 Syncytium, 6
 Syndesmosis, 64
 Synovia, 67
- T.
- Tactile cells, 103
 menisci, 102
 Taeniae, 217
 Tapetum cellulosum, 367
 fibrosum, 367
 Tarsal glands, 375
 Taste buds, 179
 cells, 181
 Teeth, 67
 cement, 76
 dentine, 73
 enamel, 69
 pulp, 74
 Telencephalon, 335, 338
 Tellyesniczky's fluid, 404
 Tendon, 48
 spindles, 103
 Tenon's capsule (*interfascial space*), 374
 Terminal bars, 29
 corpuscles, 105
 menisci, 102
 Testis, 267
 atrophy, 275
 cells, 267
 connective tissue, 274
 convoluted tubules, 273
 descent of, 267
 interstitial cells, 275
 nerves, 276
 rete, 274
 vessels, 276
 Thalamus, 338
 Thebesius, veins of (*venae minimae*), 136
 Thoracic duct, 148
- Thymus, 167, 169
 Thymic corpuscles, 172
 Thyroid gland, 166, 173
 Tissues, 18
 examination of fresh, 400
 Tomes's fibers (*dental fibers*), 73
 processes, 71
 Tongue, 176
 Tonsils, lingual, 169
 palatine, 167
 pharyngeal, 169
 Top plate, 30
 Trachea, 238
 Triangular ligaments of the liver, 219
 Trigeminal nerve, 96, 335
 Trochlear nerve, 96, 336
 Trophoblast, 300
 Trophospongium, 4
 Tympanic cavity, 385, 392
 membrane, 382, 393
 Tyson's glands, 324
- U.
- Umbilical cord, 301, 308
 vein, 220, 316
 Umbilicus, 193
 Unna's methylene blue, 411
 Urachus, 193
 Ureter, 260
 Urethra, 193
 female, 262
 male, 265, 281
 Uriniferous tubules, 254
 Urogenital sinus, 193, 265, 287
 Uterine tubes, 286, 294
 Uterus, 296
 menstruating, 298
 pregnant, 300
 Utricle, 379, 384
- V.
- Vacuoles, 4
 Vagina, 311
 Vagus nerve, 96, 335
 Valves, of the heart, 135
 of the lymph vessels, 139
 of the veins, 132
 Valvulae conniventes (*circular folds*), 205
 Vas deferens (ductus deferens), 265, 278
 prominens, 385
 Vasa aberrantia of the liver, 229
 vasorum, 130
 Vascular tissue, 25, 124
 Vasomotor nerves, 130
 Vegetative cells (*sustentacular cells*), 268
 Vena cava inferior, 220, 247, 248
 Veins, 131
 cardinal, 220, 246
 portal, 220
 pulmonary, 235
 umbilical, 220, 316
 vitelline, 24, 220
 Ventricles, of the brain, 91, 334, 335, 338
 of the heart, 133

Vermiform process, 215
 Vesicular follicles, 289
 Vestibule, of labyrinth, 382
 of nose, 385
 of vagina, 287
 Vibrissae, 395
 Villi, amniotic, 311
 chorionic, 300, 305
 pleural, 243
 intestinal, 241
 synovial, 67
 Visual cells, 357
 Vitreous body, 354, 366
 humor, 366
 Volkmann's canals, 56

W.

Wax reconstructions, 419
 Weigert's elastic tissue stain, 412
 Wharton's duct (*submaxillary duct*), 191
 jelly (mucous tissue of the umbilical
 cord), 39
 White corpuscles, 145

White fibers, 41
 substance, of the spinal cord, 118
 Winslow's foramen (*foramen epiploicum*), 221
 Wolffian body, 244
 duct, 245, 285
 tubules, 265, 286

X.

Xylol, 409

Y.

Yolk sac, 193, 311
 stalk, 194, 310

Z.

Zenker's fluid, 403
 Zona pellucida, 293
 spongiosa, 118
 terminalis, 118
 Zonula ciliaris, 362, 364
 Zymogen granules, 201, 233

LANE MEDICAL LIBRARY

To avoid fine, this book should be returned on
or before the date last stamped below.

--	--	--

E551 Stöhr, P. 80784
S871L Stöhr's histology.
1906

[illegible]

